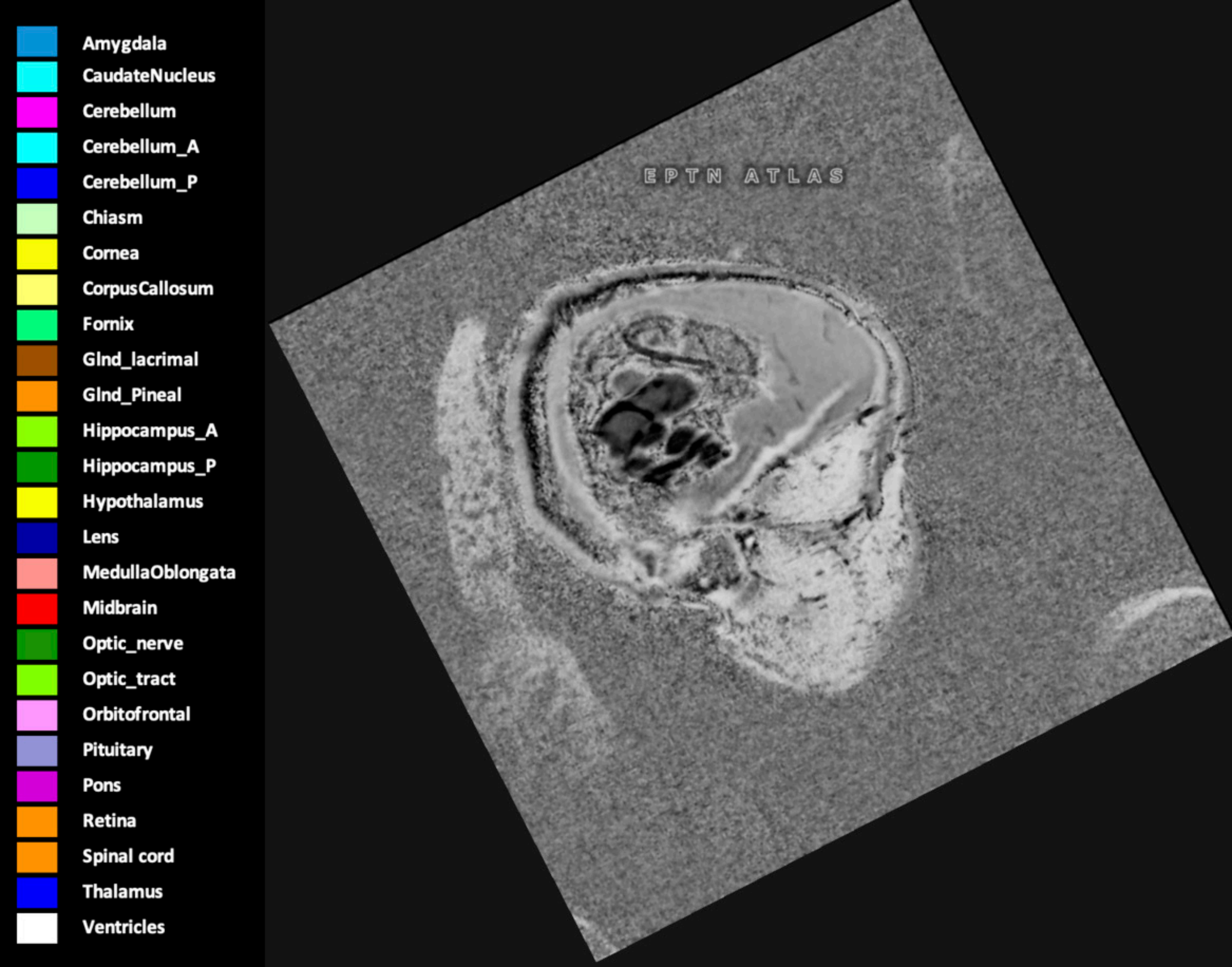
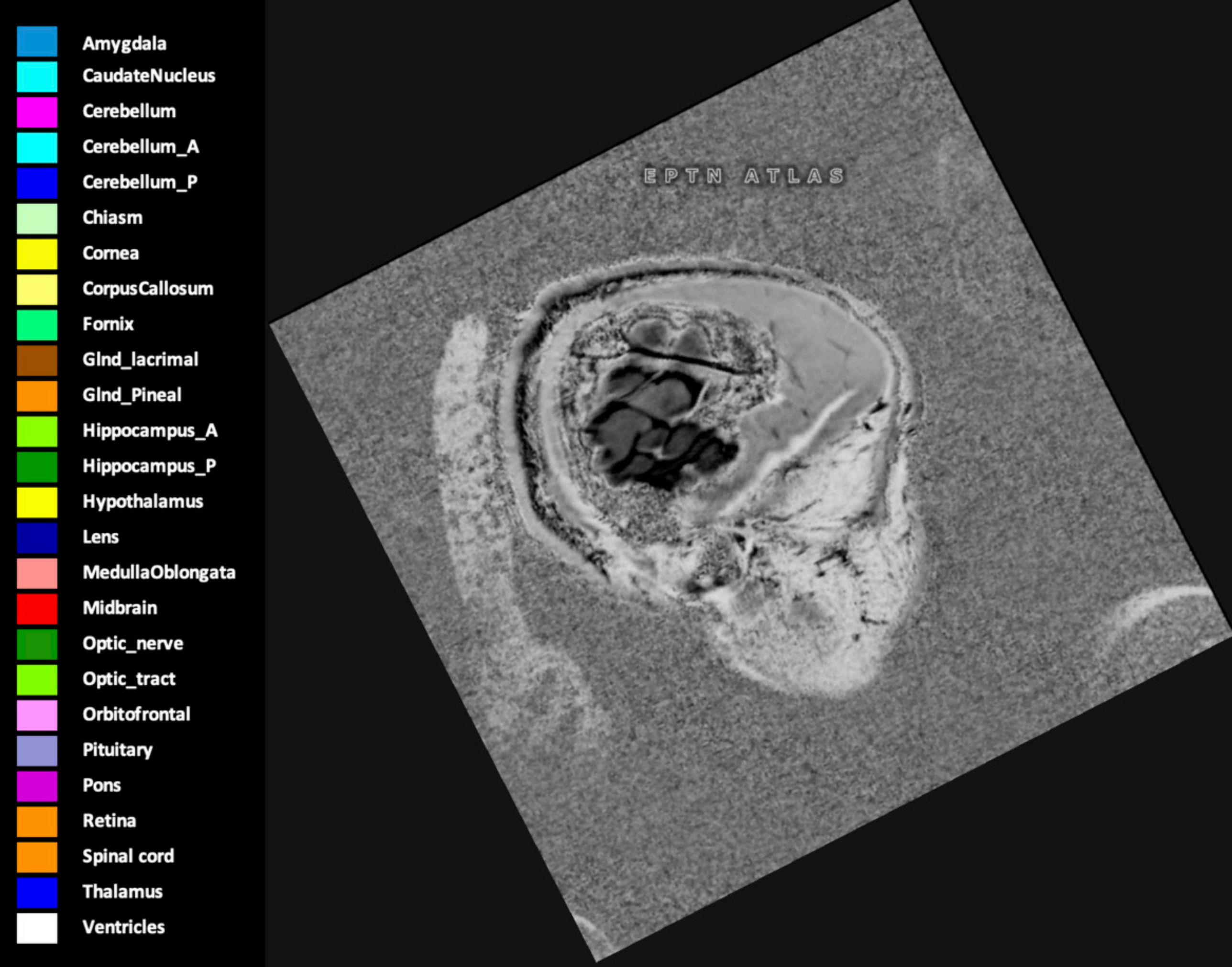
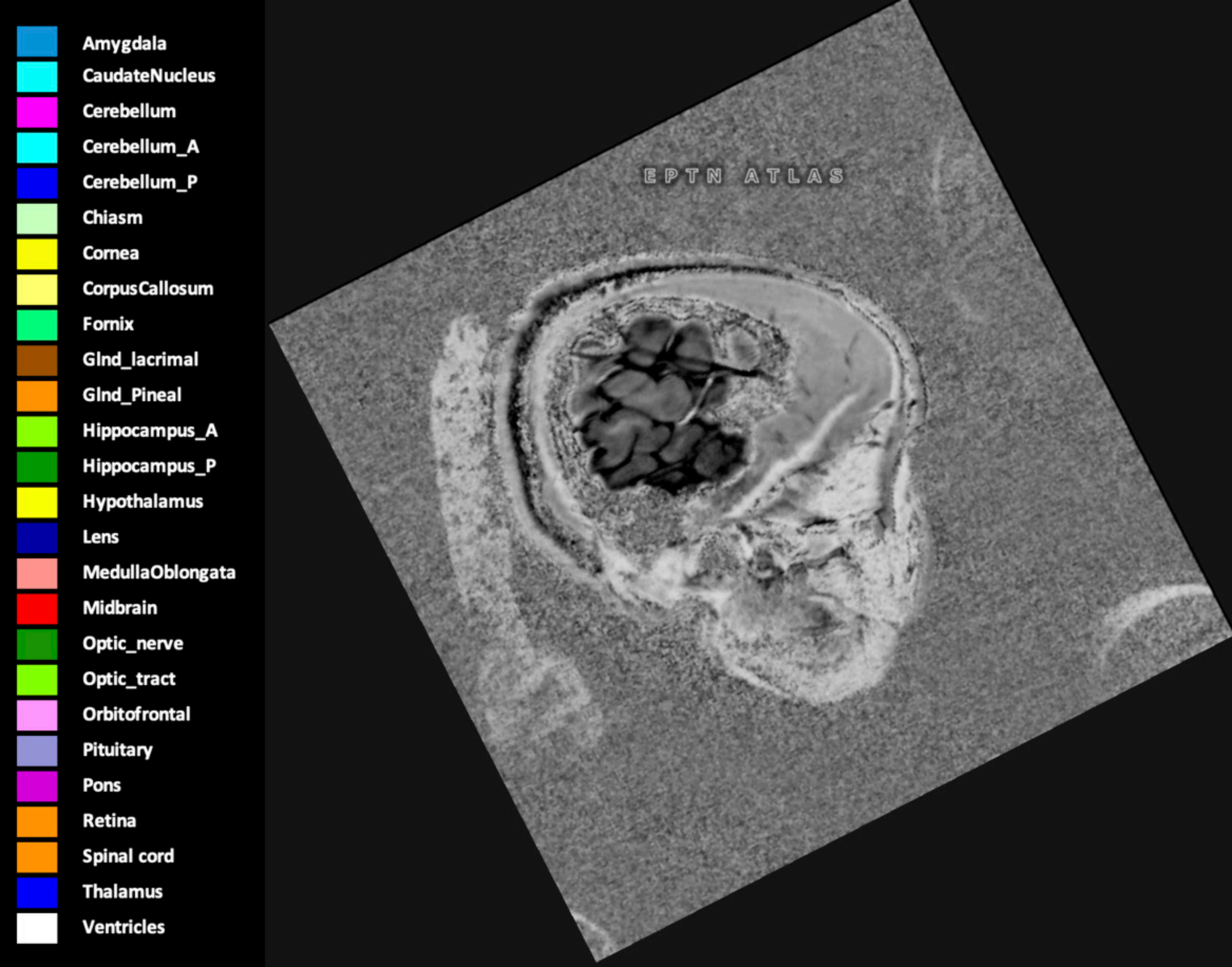
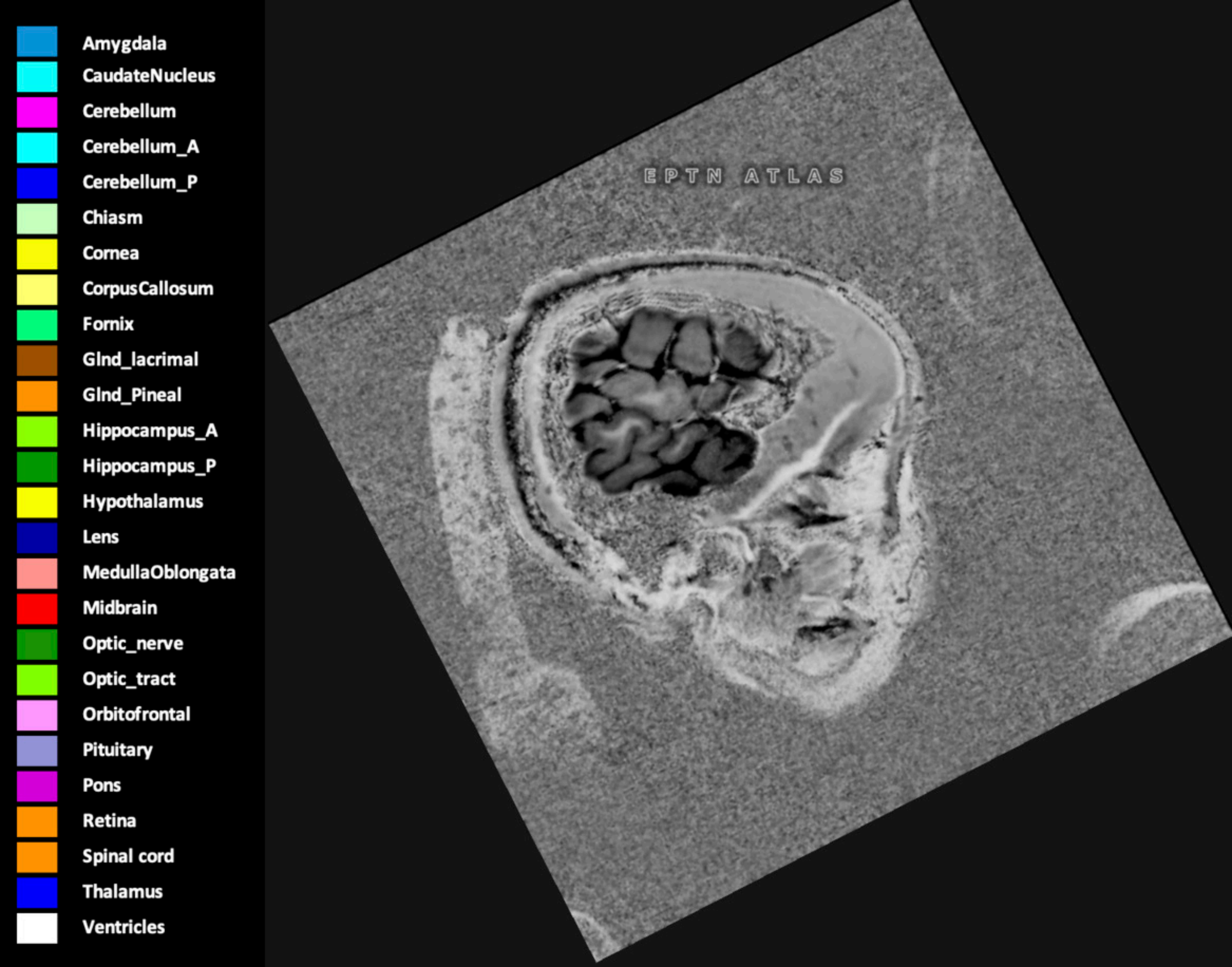
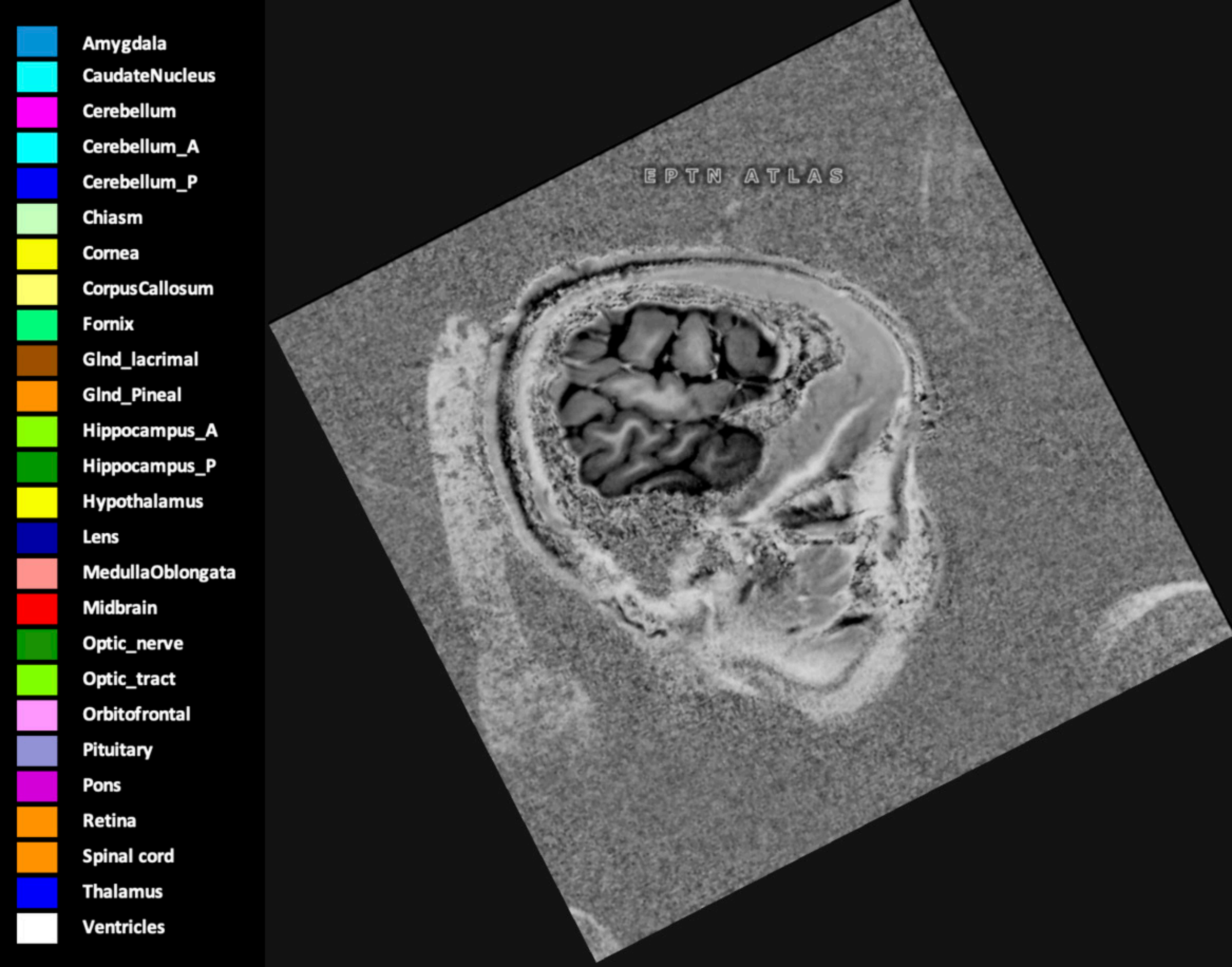

EPTN ATLAS
Amygdala
CaudateNucleus
Cerebellum
Cerebellum_A
Cerebellum_P
Chiasm
Cornea
CorpusCallosum
Fornix
Glnd_lacrimal
Glnd_Pineal
Hippocampus_A
Hippocampus_P
Hypothalamus
Lens
MedullaOblongata
Midbrain
Optic_nerve
Optic_tract
Orbitofrontal
Pituitary
Pons
Retina
Spinal cord
Thalamus
Ventricles

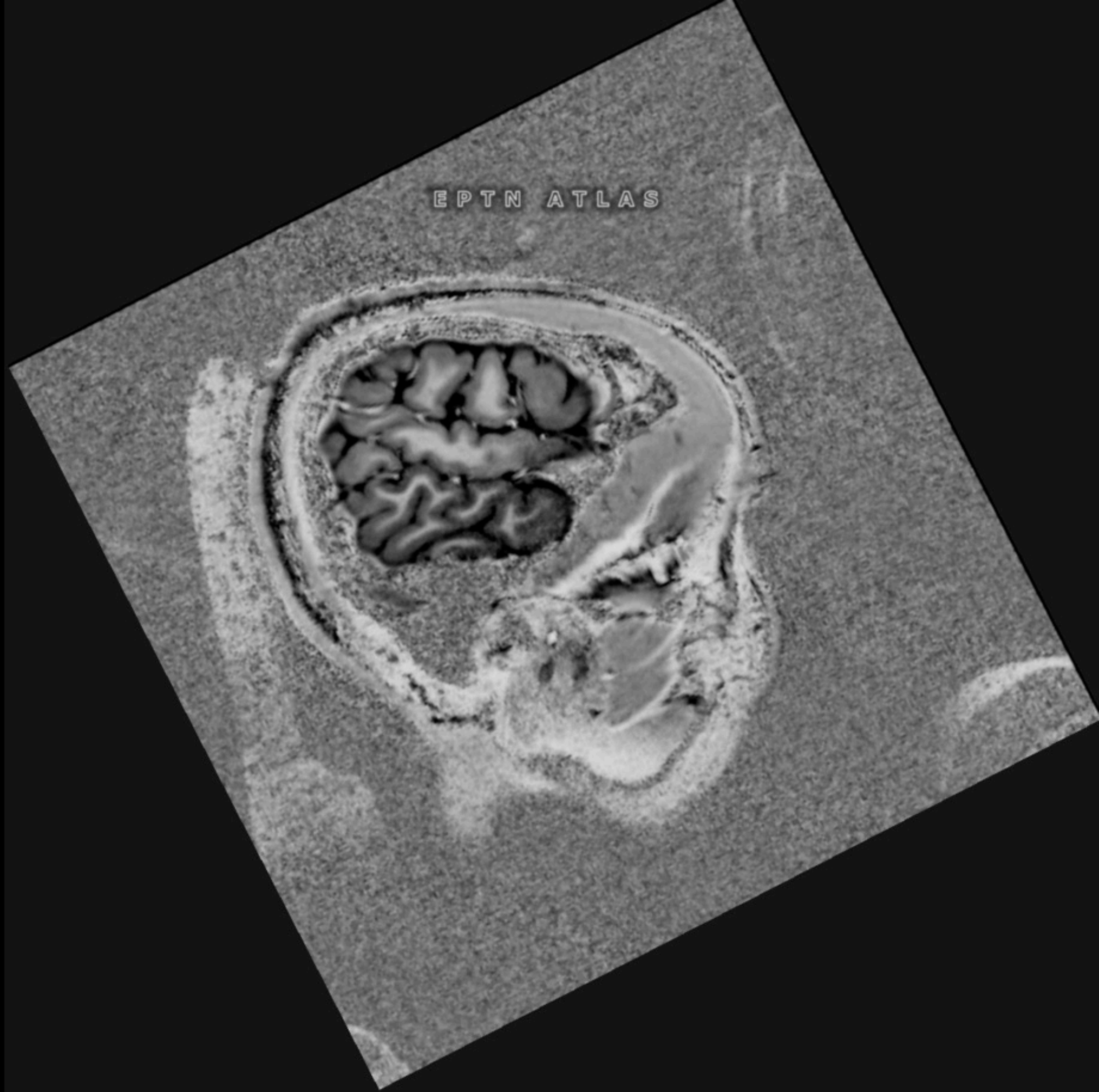

EPTN ATLAS
Amygdala
CaudateNucleus
Cerebellum
Cerebellum_A
Cerebellum_P
Chiasm
Cornea
CorpusCallosum
Fornix
Glnd_lacrimal
Glnd_Pineal
Hippocampus_A
Hippocampus_P
Hypothalamus
Lens
MedullaOblongata
Midbrain
Optic_nerve
Optic_tract
Orbitofrontal
Pituitary
Pons
Retina
Spinal cord
Thalamus
Ventricles


EPTN ATLAS
Amygdala
CaudateNucleus
Cerebellum
Cerebellum_A
Cerebellum_P
Chiasm
Cornea
CorpusCallosum
Fornix
Glnd_lacrimal
Glnd_Pineal
Hippocampus_A
Hippocampus_P
Hypothalamus
Lens
MedullaOblongata
Midbrain
Optic_nerve
Optic_tract
Orbitofrontal
Pituitary
Pons
Retina
Spinal cord
Thalamus
Ventricles

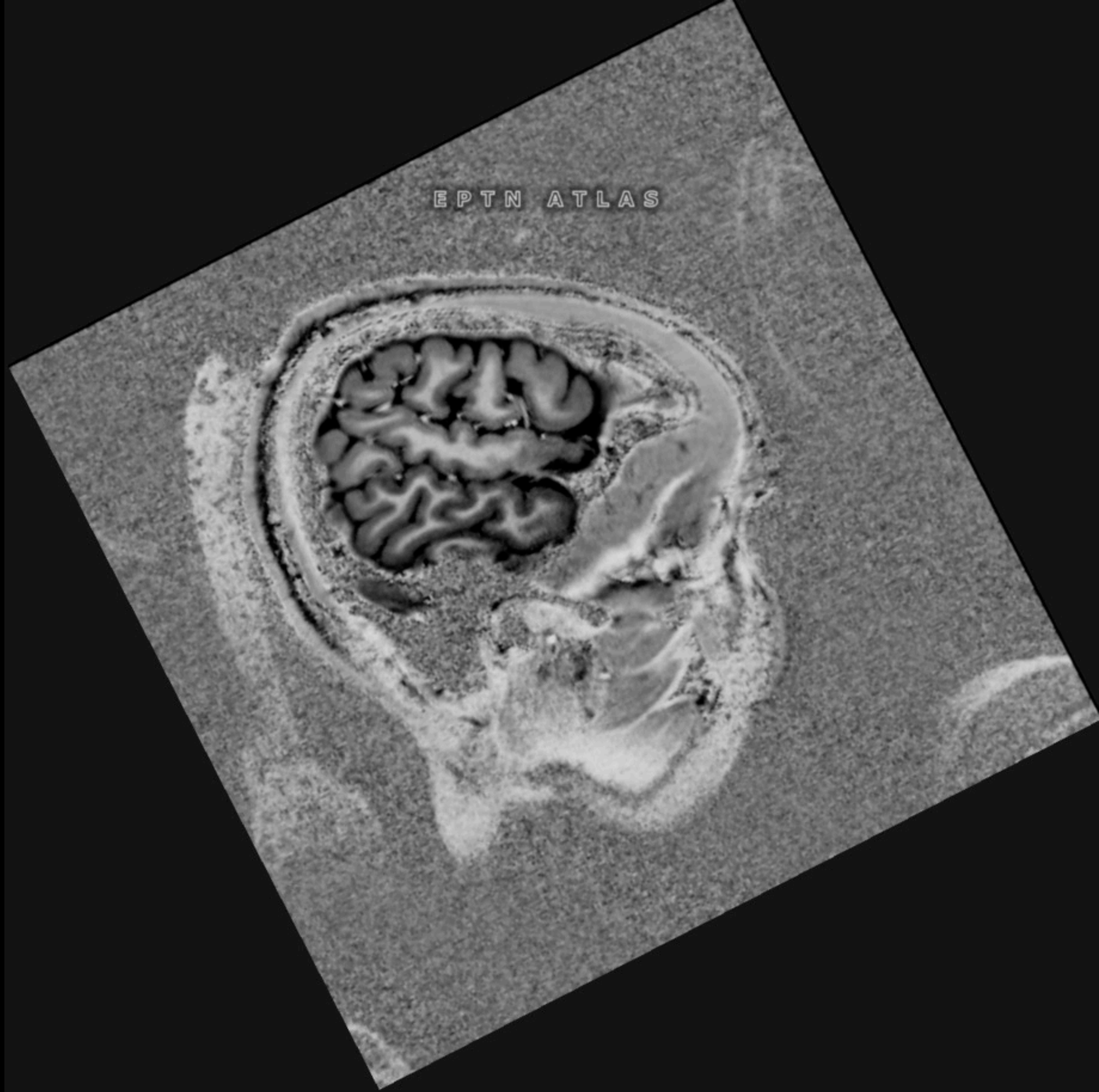

EPTN ATLAS
Amygdala
CaudateNucleus
Cerebellum
Cerebellum_A
Cerebellum_P
Chiasm
Cornea
CorpusCallosum
Fornix
Glnd_lacrimal
Glnd_Pineal
Hippocampus_A
Hippocampus_P
Hypothalamus
Lens
MedullaOblongata
Midbrain
Optic_nerve
Optic_tract
Orbitofrontal
Pituitary
Pons
Retina
Spinal cord
Thalamus
Ventricles


EPTN ATLAS
Amygdala
CaudateNucleus
Cerebellum
Cerebellum_A
Cerebellum_P
Chiasm
Cornea
CorpusCallosum
Fornix
Glnd_lacrimal
Glnd_Pineal
Hippocampus_A
Hippocampus_P
Hypothalamus
Lens
MedullaOblongata
Midbrain
Optic_nerve
Optic_tract
Orbitofrontal
Pituitary
Pons
Retina
Spinal cord
Thalamus
Ventricles

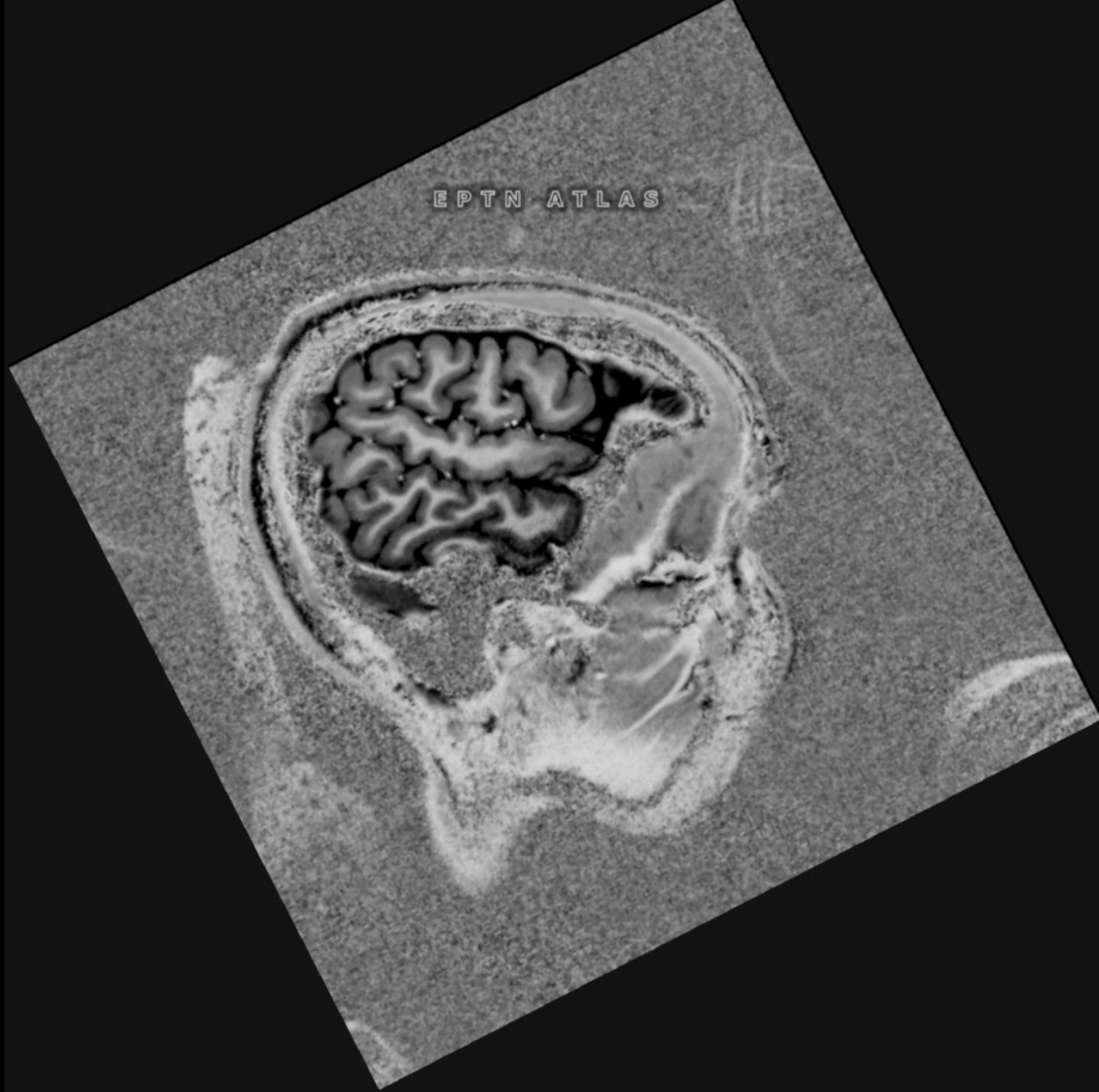
- Amygdala
- CaudateNucleus
- Cerebellum
- Cerebellum_A
- Cerebellum_P
- Chiasm
- Cornea
- CorpusCallosum
- Fornix
- Glnd_lacrimal
- Glnd_Pineal
- Hippocampus_A
- Hippocampus_P
- Hypothalamus
- Lens
- MedullaOblongata
- Midbrain
- Optic_nerve
- Optic_tract
- Orbitofrontal
- Pituitary
- Pons
- Retina
- Spinal cord
- Thalamus
- Ventricles

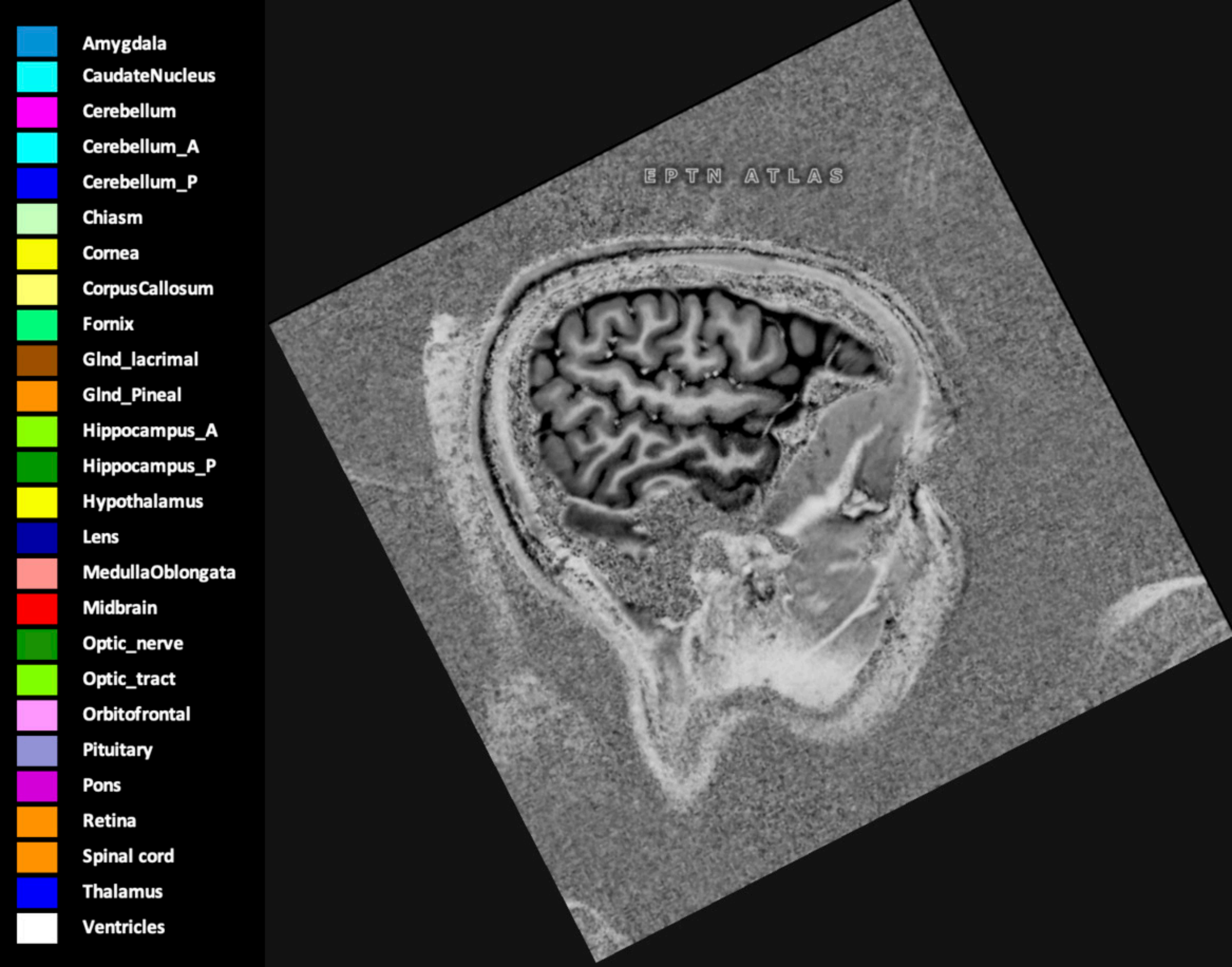


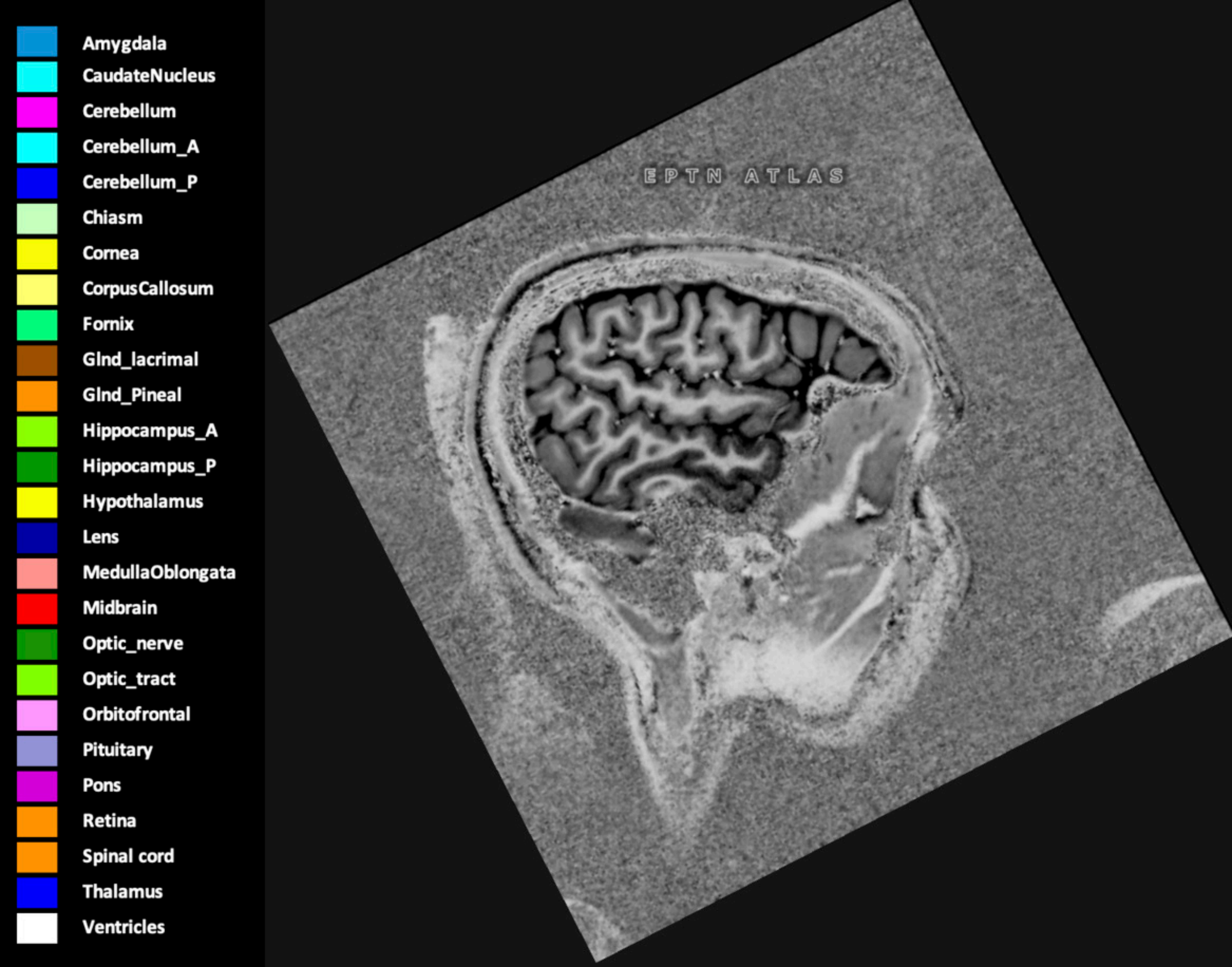
- Amygdala
- CaudateNucleus
- Cerebellum
- Cerebellum_A
- Cerebellum_P
- Chiasm
- Cornea
- CorpusCallosum
- Fornix
- Glnd_lacrimal
- Glnd_Pineal
- Hippocampus_A
- Hippocampus_P
- Hypothalamus
- Lens
- MedullaOblongata
- Midbrain
- Optic_nerve
- Optic_tract
- Orbitofrontal
- Pituitary
- Pons
- Retina
- Spinal cord
- Thalamus
- Ventricles



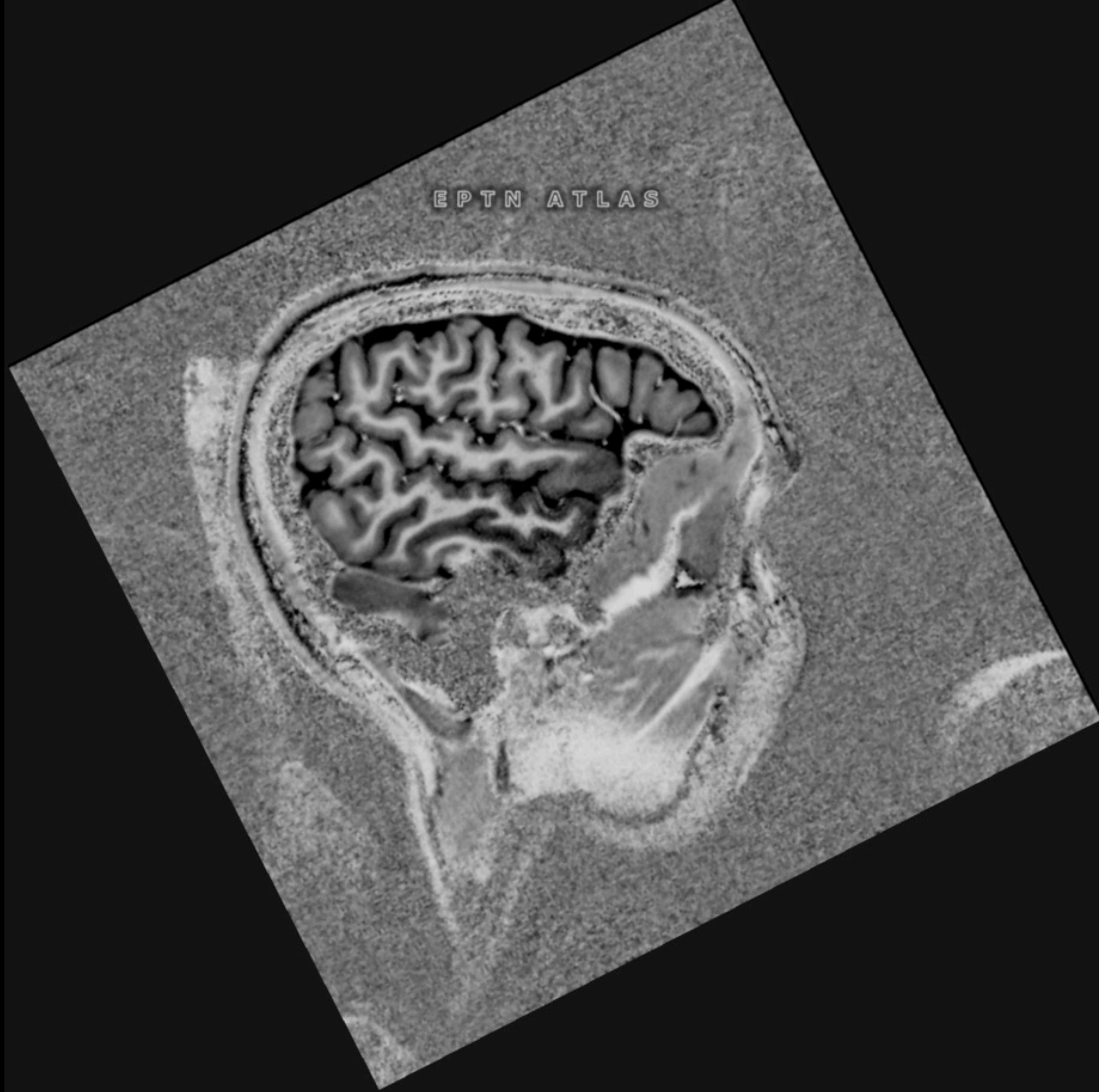
- Amygdala
- CaudateNucleus
- Cerebellum
- Cerebellum_A
- Cerebellum_P
- Chiasm
- Cornea
- CorpusCallosum
- Fornix
- Glnd_lacrimal
- Glnd_Pineal
- Hippocampus_A
- Hippocampus_P
- Hypothalamus
- Lens
- MedullaOblongata
- Midbrain
- Optic_nerve
- Optic_tract
- Orbitofrontal
- Pituitary
- Pons
- Retina
- Spinal cord
- Thalamus
- Ventricles



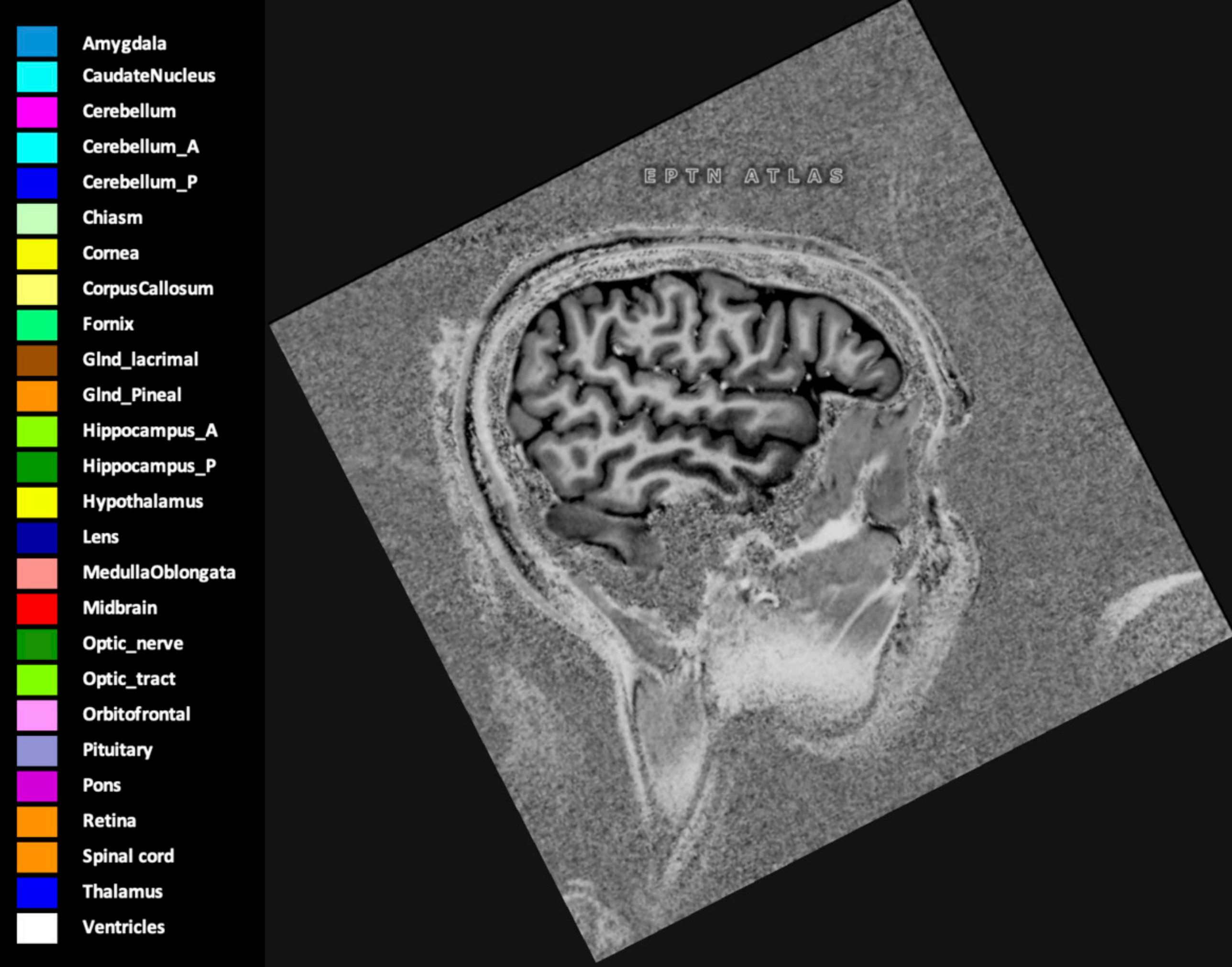

EPTN ATLAS
Amygdala
CaudateNucleus
Cerebellum
Cerebellum_A
Cerebellum_P
Chiasm
Cornea
CorpusCallosum
Fornix
Glnd_lacrimal
Glnd_Pineal
Hippocampus_A
Hippocampus_P
Hypothalamus
Lens
MedullaOblongata
Midbrain
Optic_nerve
Optic_tract
Orbitofrontal
Pituitary
Pons
Retina
Spinal cord
Thalamus
Ventricles


EPTN ATLAS
Amygdala
CaudateNucleus
Cerebellum
Cerebellum_A
Cerebellum_P
Chiasm
Cornea
CorpusCallosum
Fornix
Glnd_lacrimal
Glnd_Pineal
Hippocampus_A
Hippocampus_P
Hypothalamus
Lens
MedullaOblongata
Midbrain
Optic_nerve
Optic_tract
Orbitofrontal
Pituitary
Pons
Retina
Spinal cord
Thalamus
Ventricles

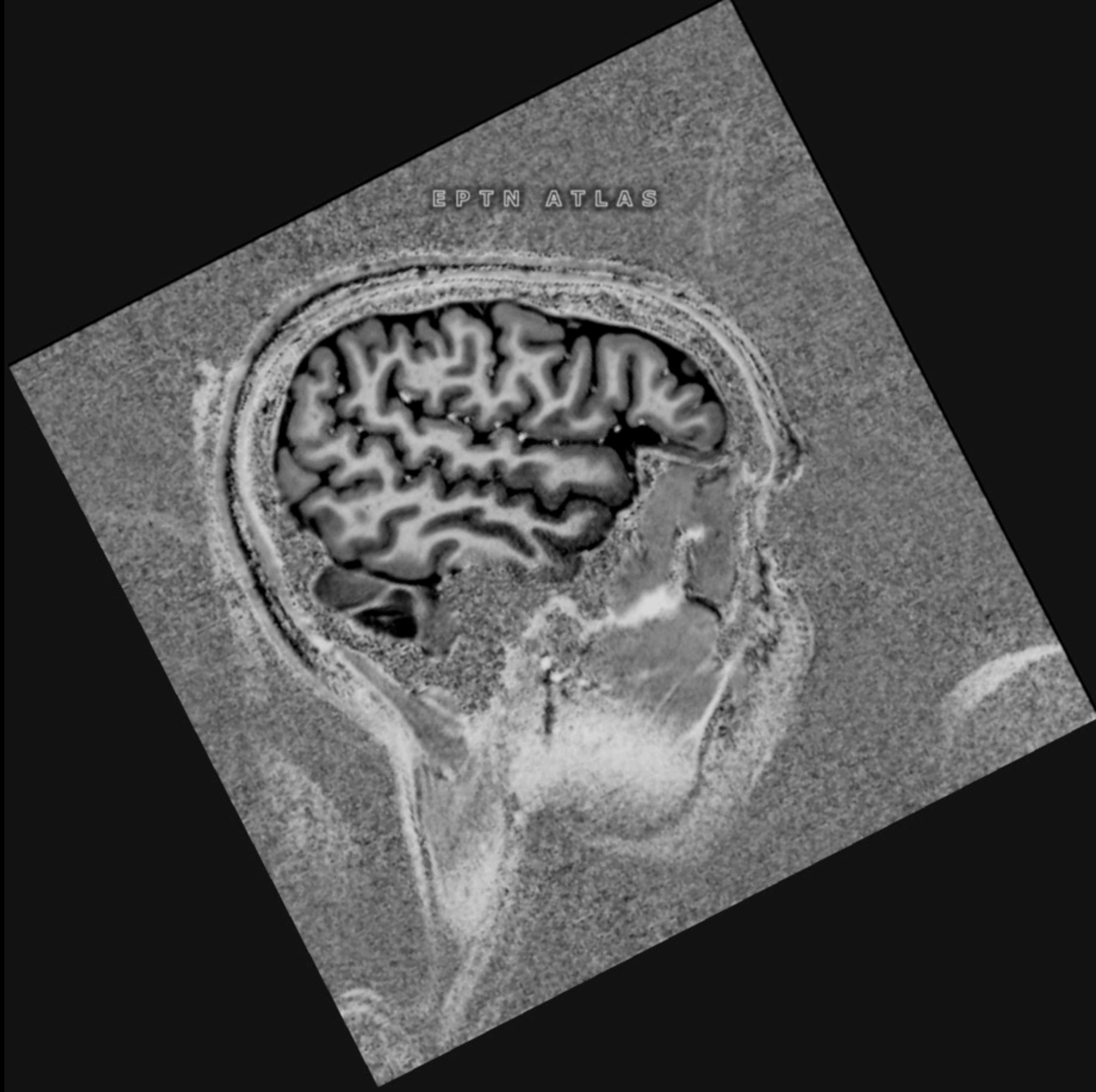
- Amygdala
- CaudateNucleus
- Cerebellum
- Cerebellum_A
- Cerebellum_P
- Chiasm
- Cornea
- CorpusCallosum
- Fornix
- Glnd_lacrimal
- Glnd_Pineal
- Hippocampus_A
- Hippocampus_P
- Hypothalamus
- Lens
- MedullaOblongata
- Midbrain
- Optic_nerve
- Optic_tract
- Orbitofrontal
- Pituitary
- Pons
- Retina
- Spinal cord
- Thalamus
- Ventricles




EPTN ATLAS
Amygdala
CaudateNucleus
Cerebellum
Cerebellum_A
Cerebellum_P
Chiasm
Cornea
CorpusCallosum
Fornix
Glnd_lacrimal
Glnd_Pineal
Hippocampus_A
Hippocampus_P
Hypothalamus
Lens
MedullaOblongata
Midbrain
Optic_nerve
Optic_tract
Orbitofrontal
Pituitary
Pons
Retina
Spinal cord
Thalamus
Ventricles

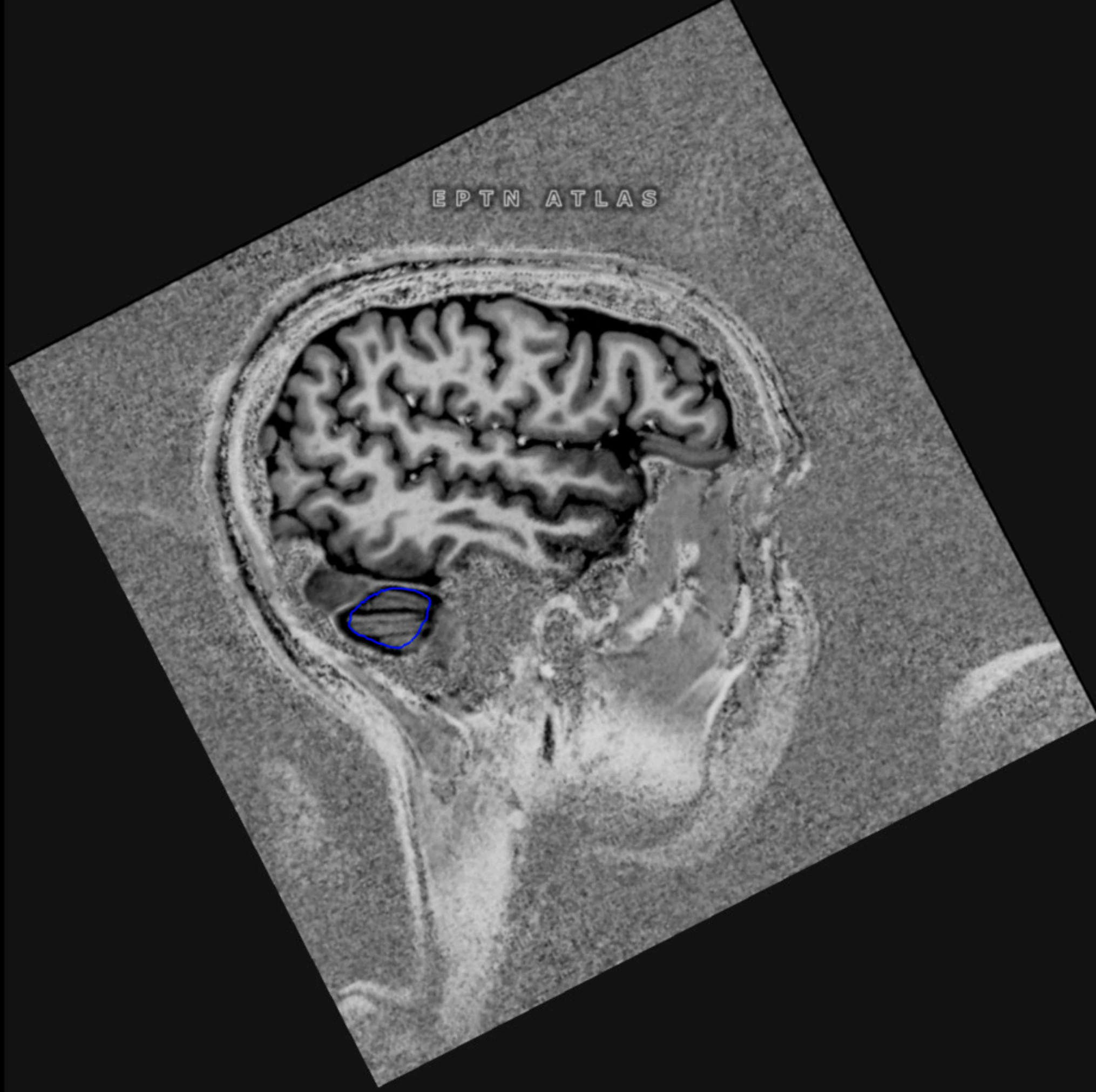

Amygdala
CaudateNucleus
Cerebellum
Cerebellum_A
Cerebellum_P
Chiasm
Cornea
CorpusCallosum
Fornix
Glnd_lacrimal
Glnd_Pineal
Hippocampus_A
Hippocampus_P
Hypothalamus
Lens
MedullaOblongata
Midbrain
Optic_nerve
Optic_tract
Orbitofrontal
Pituitary
Pons
Retina
Spinal cord
Thalamus
Ventricles
EPTN ATLAS

- Amygdala
- CaudateNucleus
- Cerebellum
- Cerebellum_A
- Cerebellum_P
- Chiasm
- Cornea
- CorpusCallosum
- Fornix
- Glnd_lacrimal
- Glnd_Pineal
- Hippocampus_A
- Hippocampus_P
- Hypothalamus
- Lens
- MedullaOblongata
- Midbrain
- Optic_nerve
- Optic_tract
- Orbitofrontal
- Pituitary
- Pons
- Retina
- Spinal cord
- Thalamus
- Ventricles



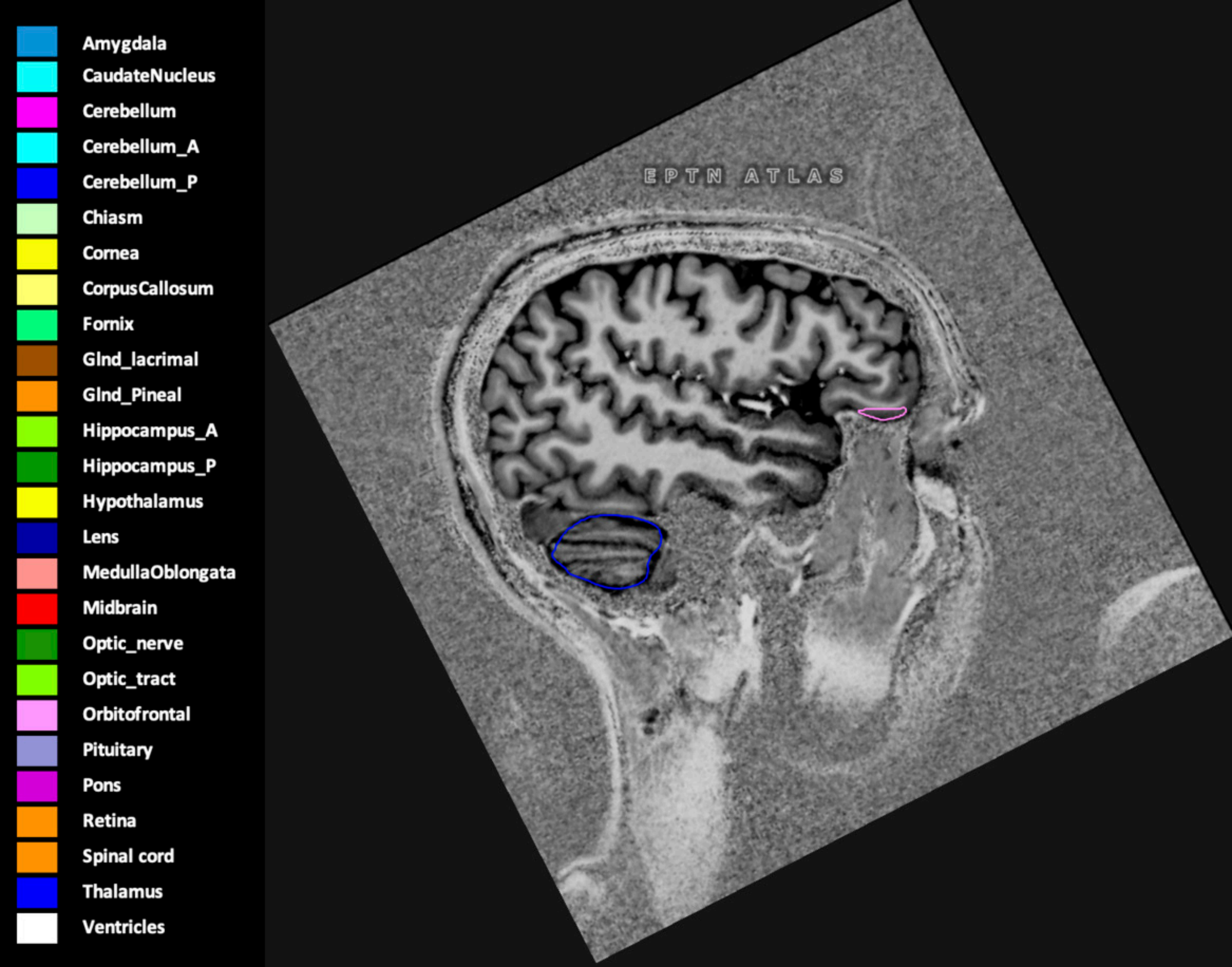

Amygdala
CaudateNucleus
Cerebellum
Cerebellum_A
Cerebellum_P
Chiasm
Cornea
CorpusCallosum
Fornix
Glnd_lacrimal
Glnd_Pineal
Hippocampus_A
Hippocampus_P
Hypothalamus
Lens
MedullaOblongata
Midbrain
Optic_nerve
Optic_tract
Orbitofrontal
Pituitary
Pons
Retina
Spinal cord
Thalamus
Ventricles
EPTN ATLAS

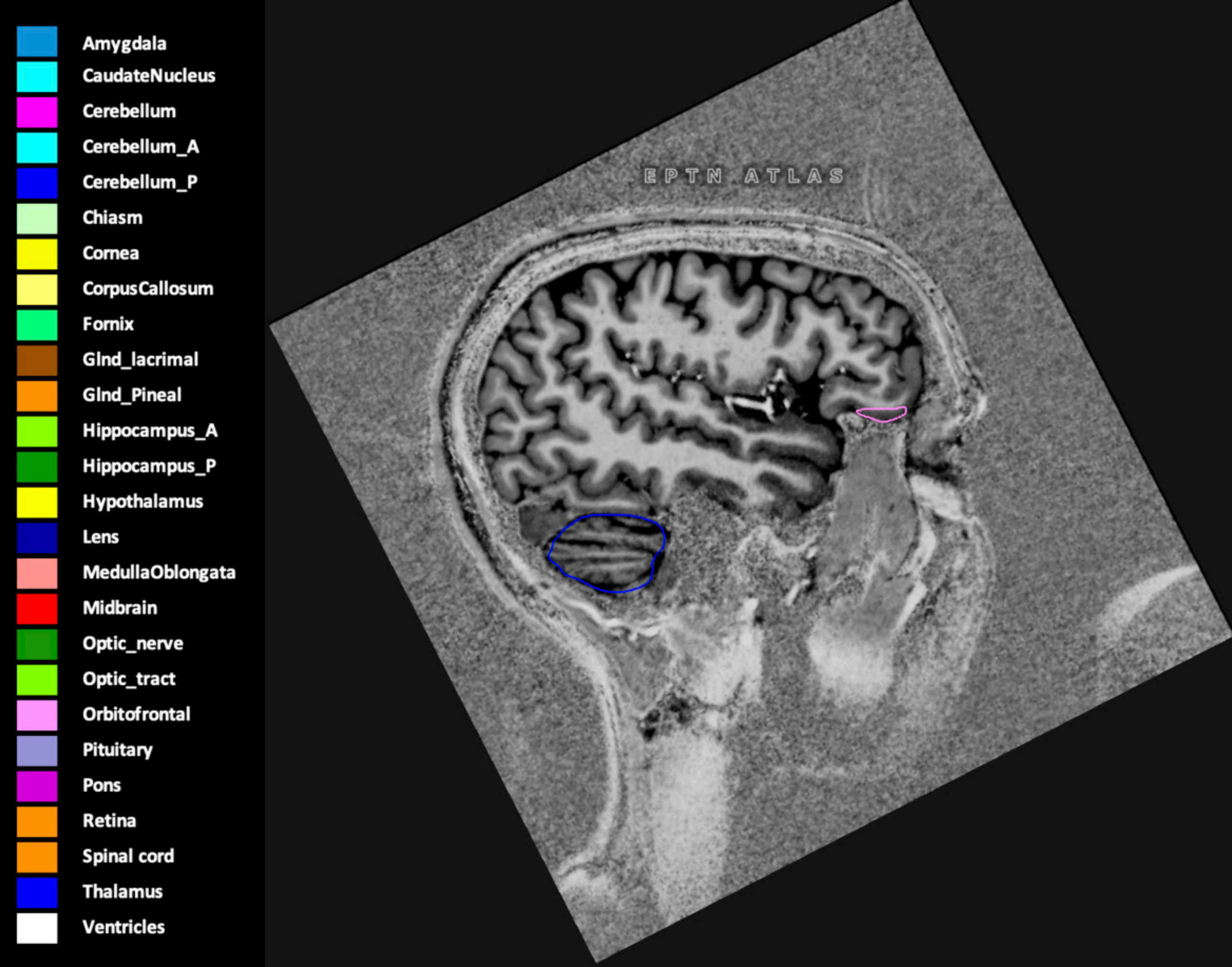
- Amygdala
- CaudateNucleus
- Cerebellum
- Cerebellum_A
- Cerebellum_P
- Chiasm
- Cornea
- CorpusCallosum
- Fornix
- Glnd_lacrimal
- Glnd_Pineal
- Hippocampus_A
- Hippocampus_P
- Hypothalamus
- Lens
- MedullaOblongata
- Midbrain
- Optic_nerve
- Optic_tract
- Orbitofrontal
- Pituitary
- Pons
- Retina
- Spinal cord
- Thalamus
- Ventricles



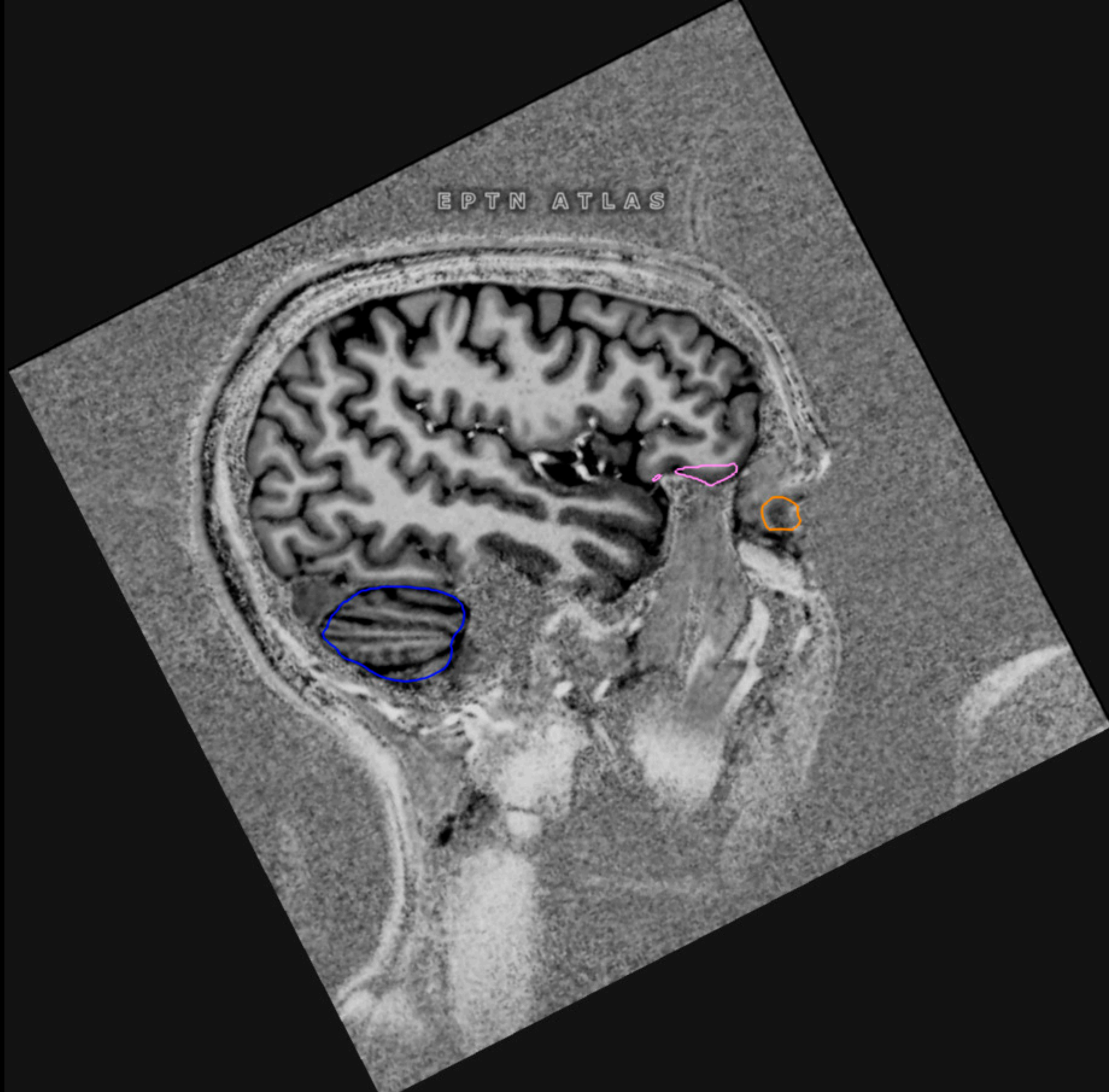

Amygdala
CaudateNucleus
Cerebellum
Cerebellum_A
Cerebellum_P
Chiasm
Cornea
CorpusCallosum
Fornix
Glnd_lacrimal
Glnd_Pineal
Hippocampus_A
Hippocampus_P
Hypothalamus
Lens
MedullaOblongata
Midbrain
Optic_nerve
Optic_tract
Orbitofrontal
Pituitary
Pons
Retina
Spinal cord
Thalamus
Ventricles
EPTN ATLAS


Amygdala
CaudateNucleus
Cerebellum
Cerebellum_A
Cerebellum_P
Chiasm
Cornea
CorpusCallosum
Fornix
Glnd_lacrimal
Glnd_Pineal
Hippocampus_A
Hippocampus_P
Hypothalamus
Lens
MedullaOblongata
Midbrain
Optic_nerve
Optic_tract
Orbitofrontal
Pituitary
Pons
Retina
Spinal cord
Thalamus
Ventricles
EPTN ATLAS

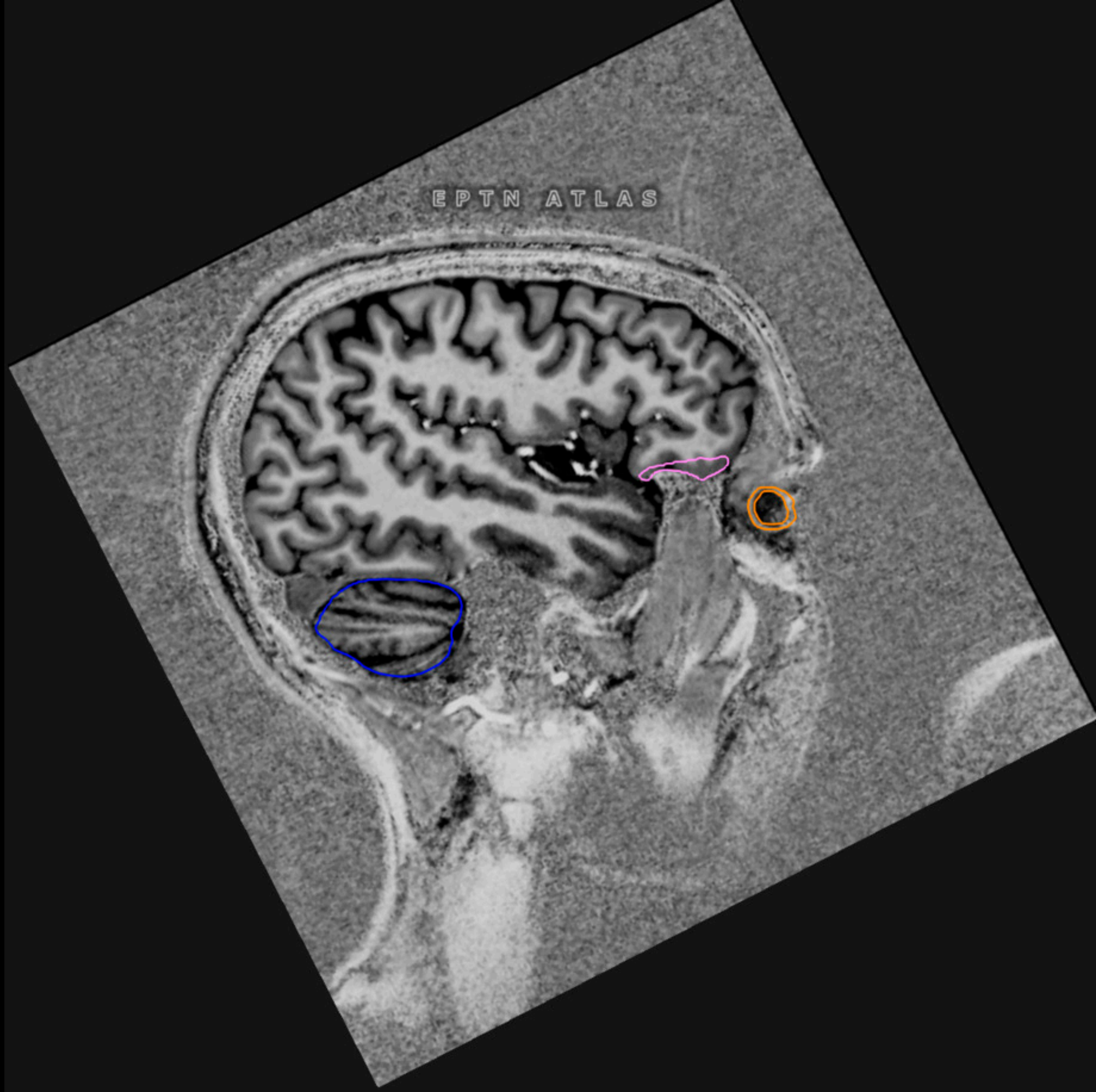

Amygdala
CaudateNucleus
Cerebellum
Cerebellum_A
Cerebellum_P
Chiasm
Cornea
CorpusCallosum
Fornix
Glnd_lacrimal
Glnd_Pineal
Hippocampus_A
Hippocampus_P
Hypothalamus
Lens
MedullaOblongata
Midbrain
Optic_nerve
Optic_tract
Orbitofrontal
Pituitary
Pons
Retina
Spinal cord
Thalamus
Ventricles
EPTN ATLAS


EPTN ATLAS
Amygdala
CaudateNucleus
Cerebellum
Cerebellum_A
Cerebellum_P
Chiasm
Cornea
CorpusCallosum
Fornix
Glnd_lacrimal
Glnd_Pineal
Hippocampus_A
Hippocampus_P
Hypothalamus
Lens
MedullaOblongata
Midbrain
Optic_nerve
Optic_tract
Orbitofrontal
Pituitary
Pons
Retina
Spinal cord
Thalamus
Ventricles

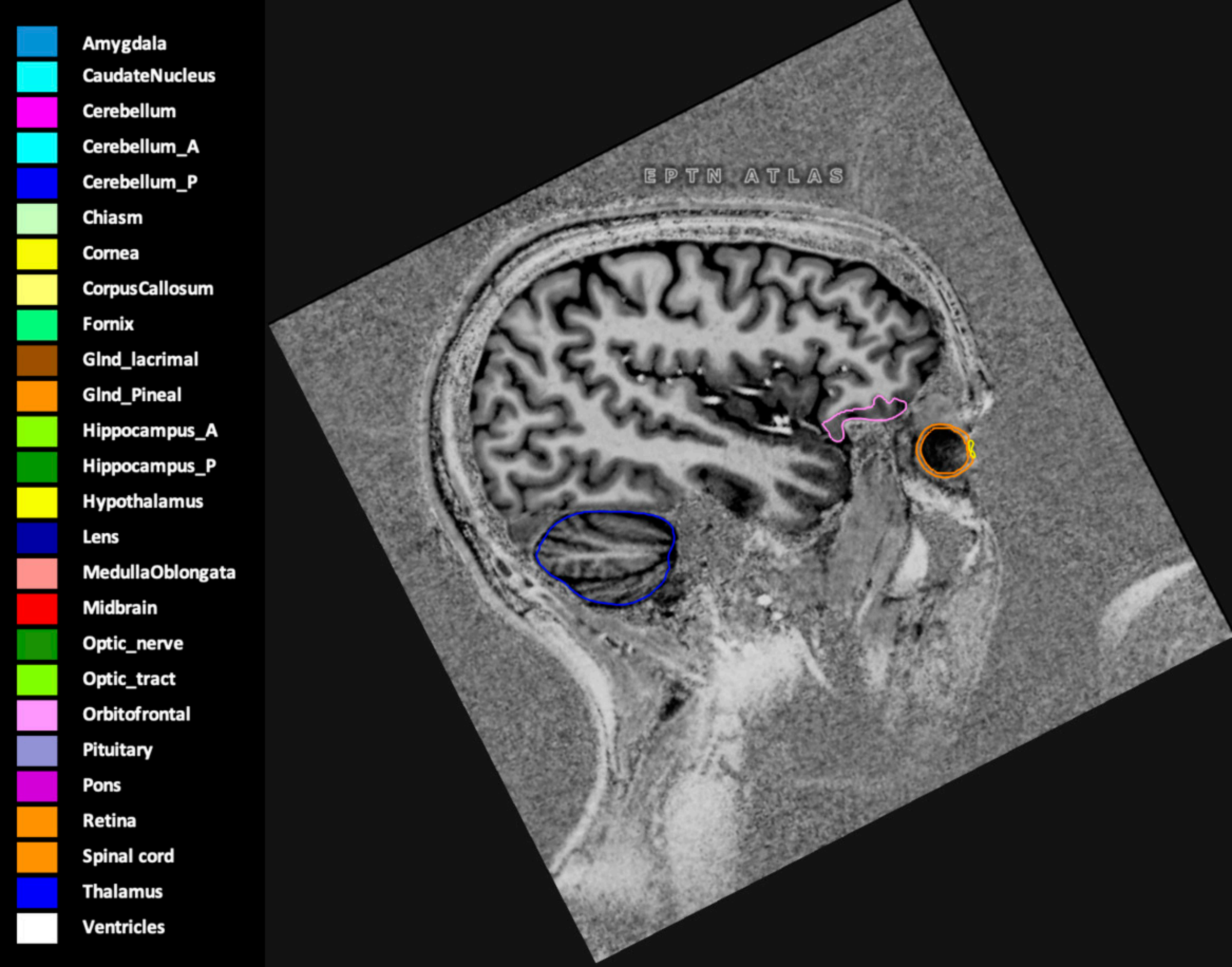
- Amygdala
- CaudateNucleus
- Cerebellum
- Cerebellum_A
- Cerebellum_P
- Chiasm
- Cornea
- CorpusCallosum
- Fornix
- Glnd_lacrimal
- Glnd_Pineal
- Hippocampus_A
- Hippocampus_P
- Hypothalamus
- Lens
- MedullaOblongata
- Midbrain
- Optic_nerve
- Optic_tract
- Orbitofrontal
- Pituitary
- Pons
- Retina
- Spinal cord
- Thalamus
- Ventricles

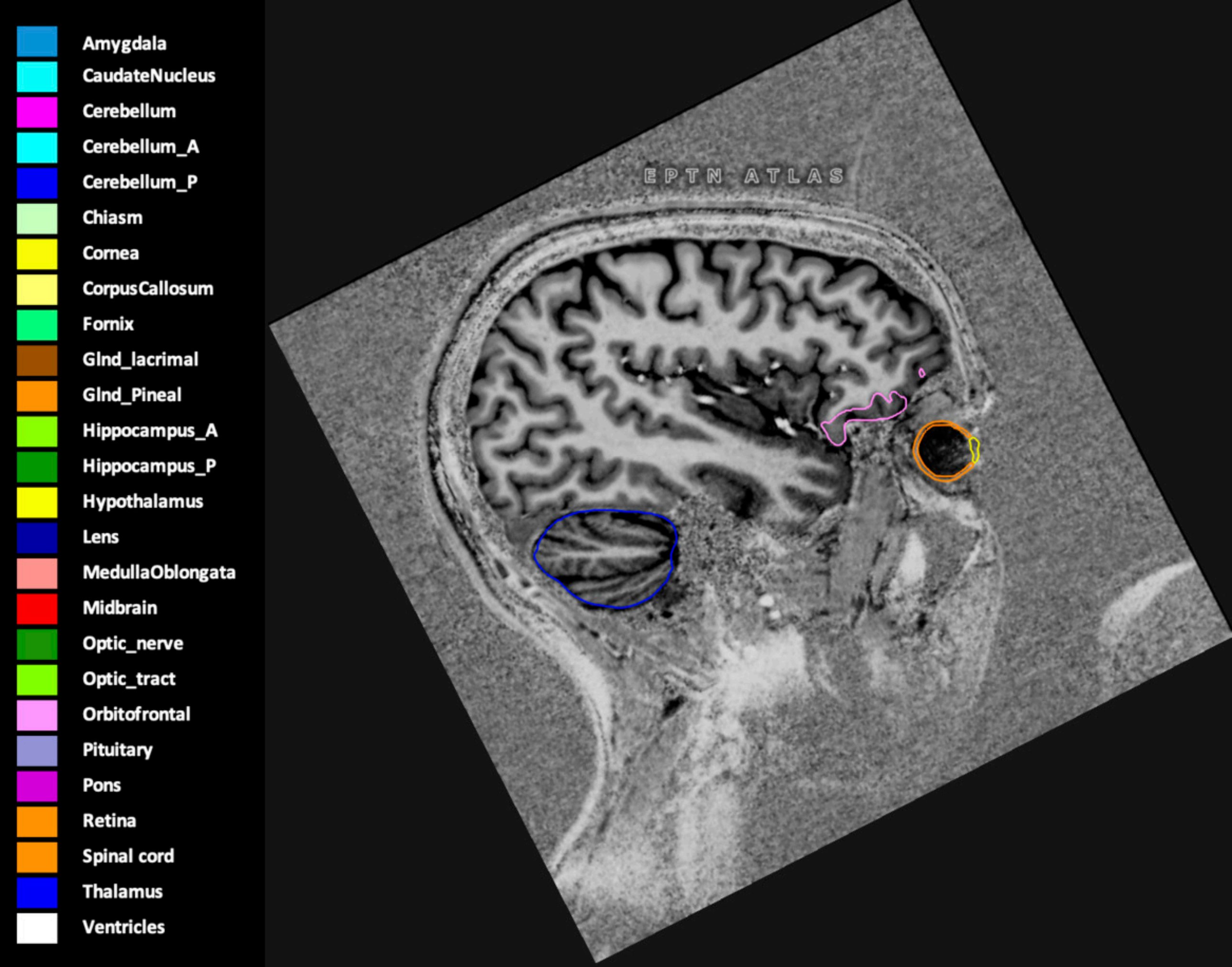


- Amygdala
- CaudateNucleus
- Cerebellum
- Cerebellum_A
- Cerebellum_P
- Chiasm
- Cornea
- CorpusCallosum
- Fornix
- Glnd_lacrimal
- Glnd_Pineal
- Hippocampus_A
- Hippocampus_P
- Hypothalamus
- Lens
- MedullaOblongata
- Midbrain
- Optic_nerve
- Optic_tract
- Orbitofrontal
- Pituitary
- Pons
- Retina
- Spinal cord
- Thalamus
- Ventricles

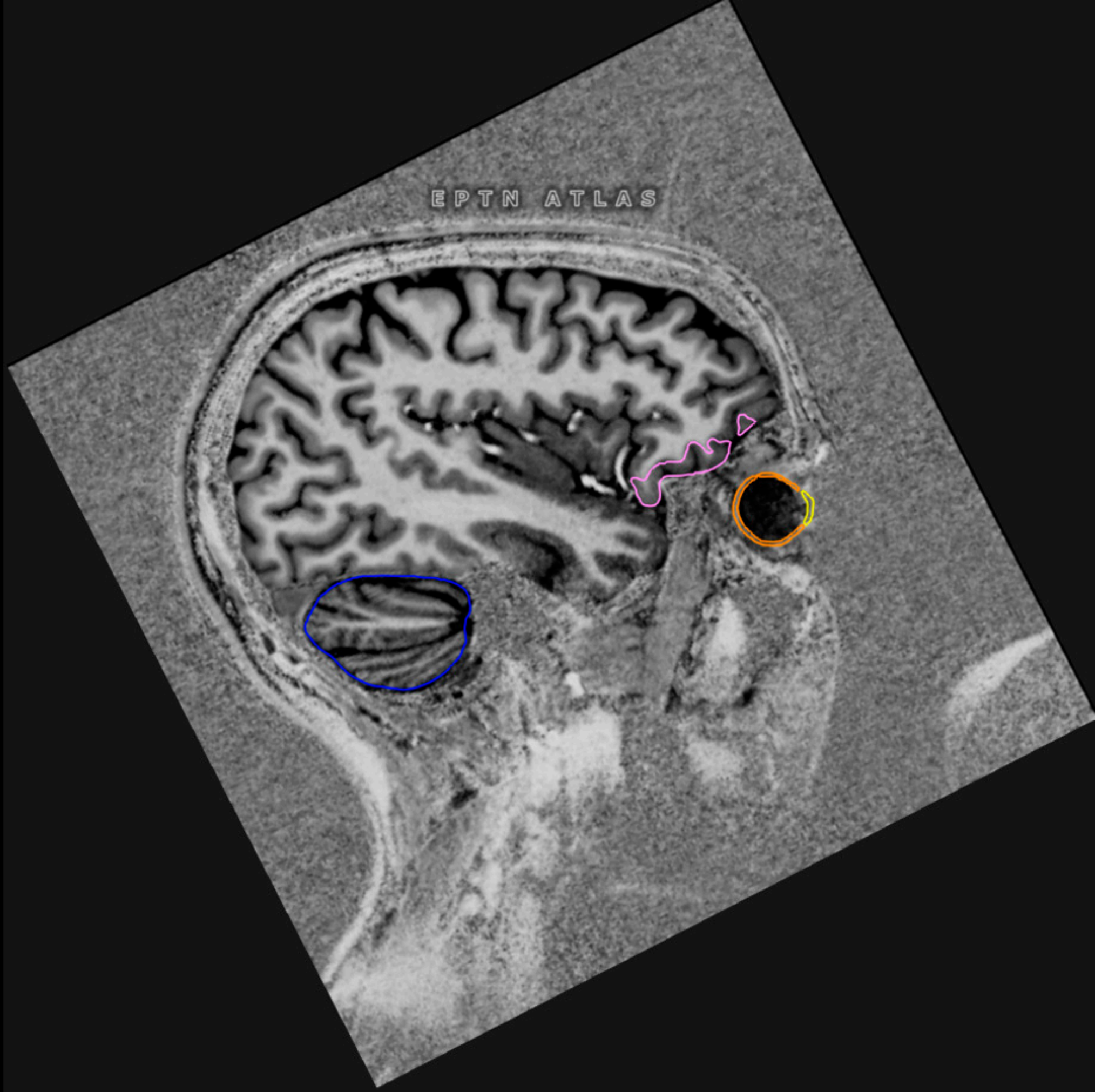



EPTN ATLAS
Amygdala
CaudateNucleus
Cerebellum
Cerebellum_A
Cerebellum_P
Chiasm
Cornea
CorpusCallosum
Fornix
Glnd_lacrimal
Glnd_Pineal
Hippocampus_A
Hippocampus_P
Hypothalamus
Lens
MedullaOblongata
Midbrain
Optic_nerve
Optic_tract
Orbitofrontal
Pituitary
Pons
Retina
Spinal cord
Thalamus
Ventricles

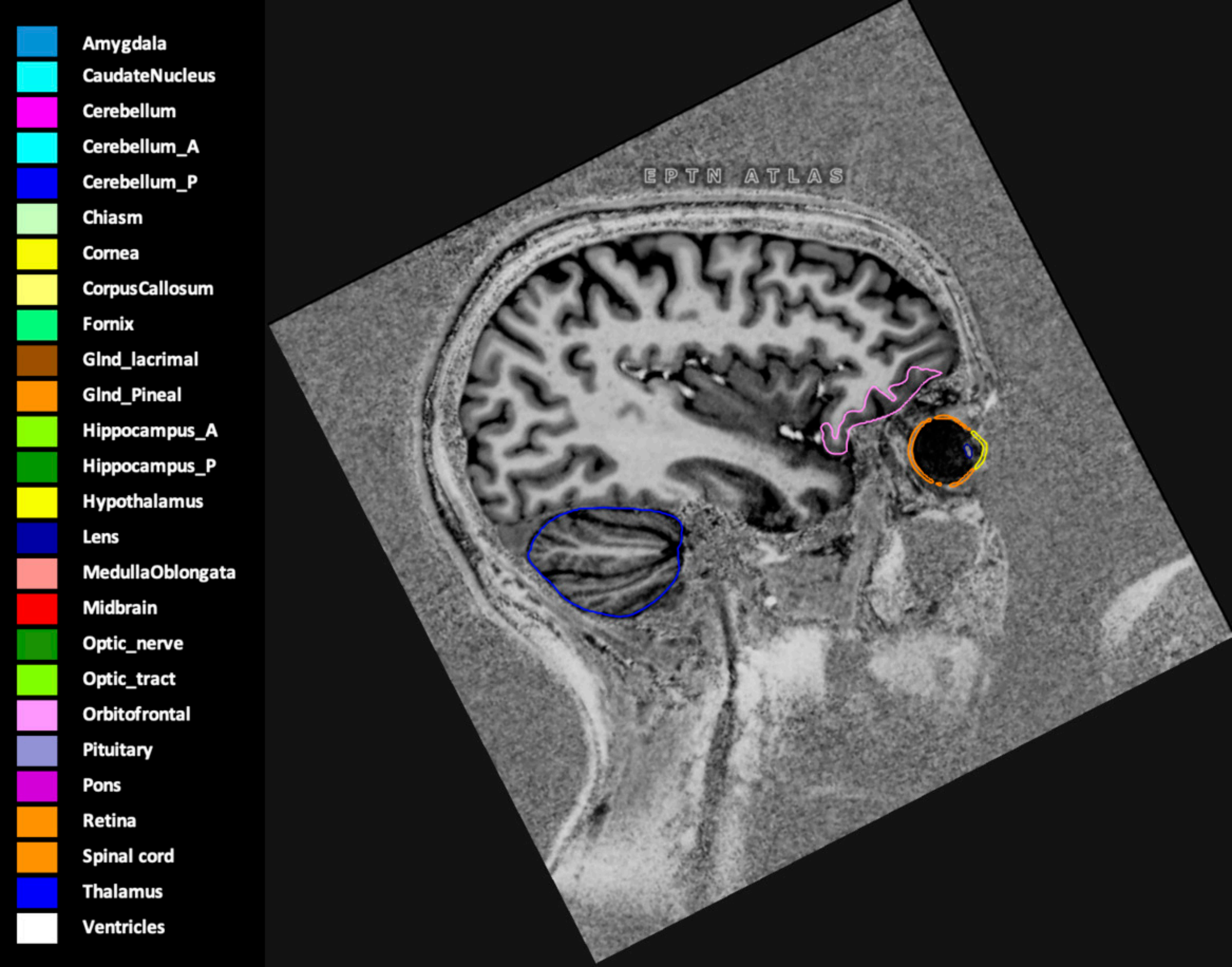

EPTN ATLAS
Amygdala
CaudateNucleus
Cerebellum
Cerebellum_A
Cerebellum_P
Chiasm
Cornea
CorpusCallosum
Fornix
Glnd_lacrimal
Glnd_Pineal
Hippocampus_A
Hippocampus_P
Hypothalamus
Lens
MedullaOblongata
Midbrain
Optic_nerve
Optic_tract
Orbitofrontal
Pituitary
Pons
Retina
Spinal cord
Thalamus
Ventricles

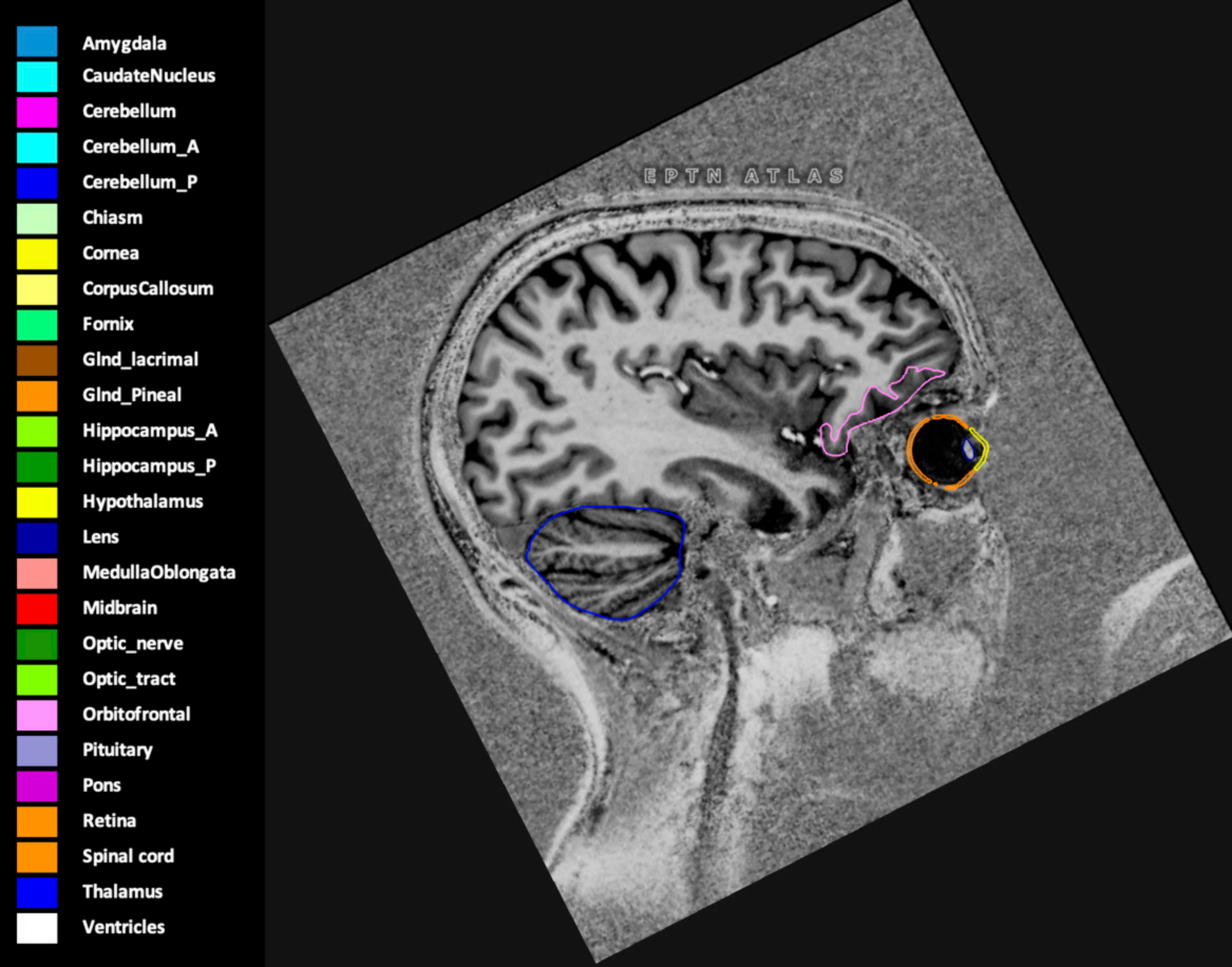

EPTN ATLAS
Amygdala
CaudateNucleus
Cerebellum
Cerebellum_A
Cerebellum_P
Chiasm
Cornea
CorpusCallosum
Fornix
Glnd_lacrimal
Glnd_Pineal
Hippocampus_A
Hippocampus_P
Hypothalamus
Lens
MedullaOblongata
Midbrain
Optic_nerve
Optic_tract
Orbitofrontal
Pituitary
Pons
Retina
Spinal cord
Thalamus
Ventricles

- Amygdala
- CaudateNucleus
- Cerebellum
- Cerebellum_A
- Cerebellum_P
- Chiasm
- Cornea
- CorpusCallosum
- Fornix
- Glnd_lacrimal
- Glnd_Pineal
- Hippocampus_A
- Hippocampus_P
- Hypothalamus
- Lens
- MedullaOblongata
- Midbrain
- Optic_nerve
- Optic_tract
- Orbitofrontal
- Pituitary
- Pons
- Retina
- Spinal cord
- Thalamus
- Ventricles

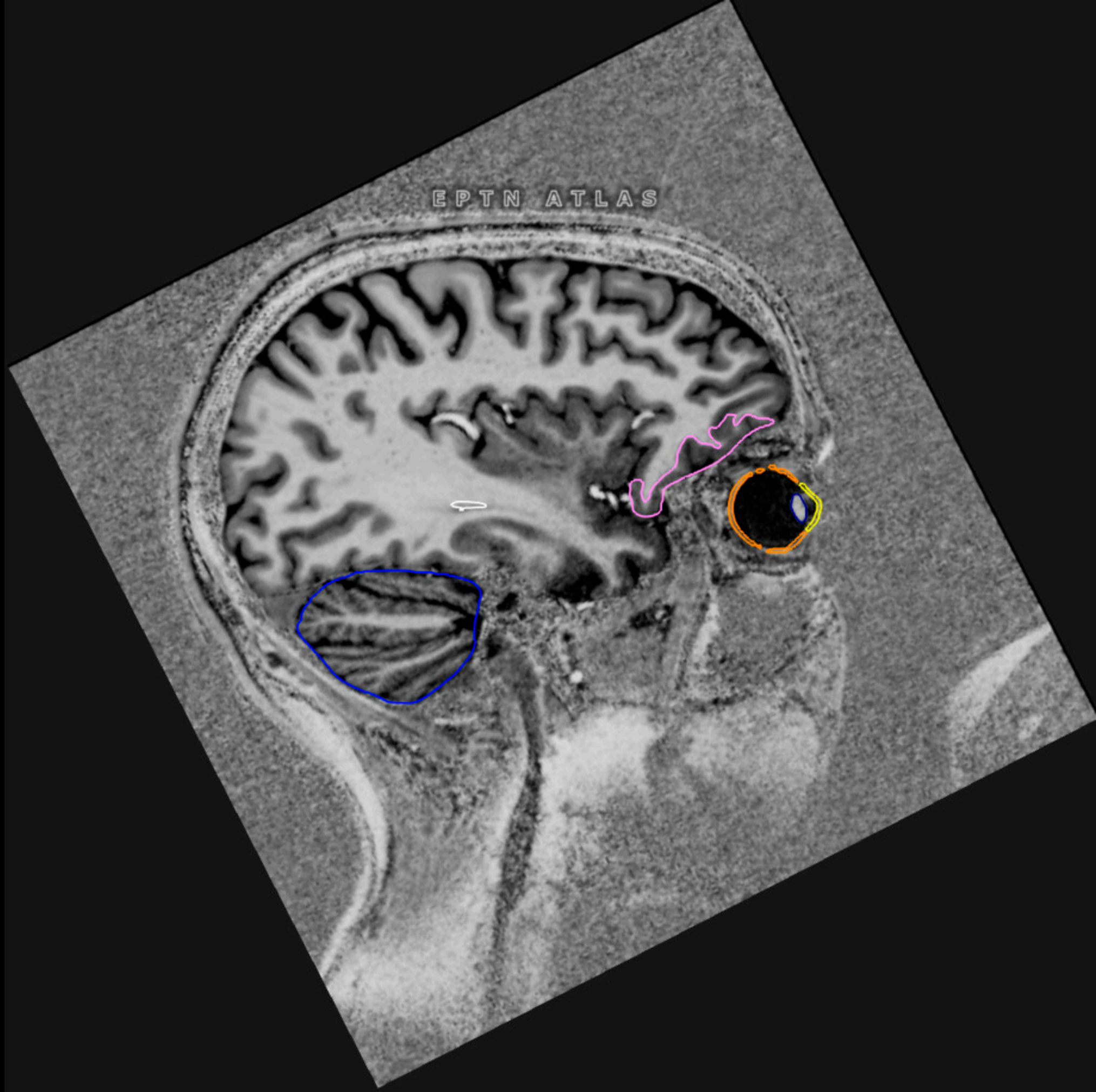


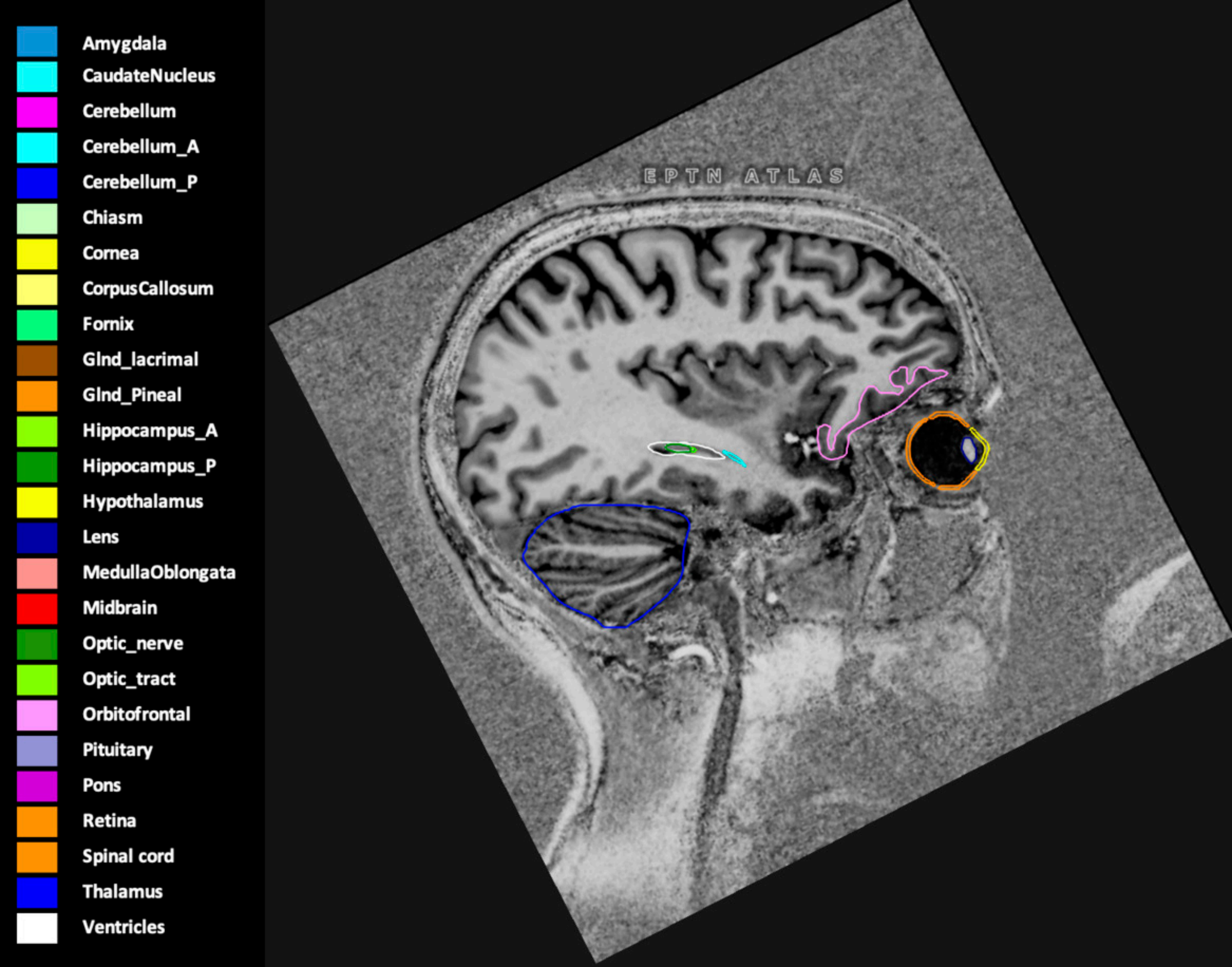

Amygdala
CaudateNucleus
Cerebellum
Cerebellum_A
Cerebellum_P
Chiasm
Cornea
CorpusCallosum
Fornix
Glnd_lacrimal
Glnd_Pineal
Hippocampus_A
Hippocampus_P
Hypothalamus
Lens
MedullaOblongata
Midbrain
Optic_nerve
Optic_tract
Orbitofrontal
Pituitary
Pons
Retina
Spinal cord
Thalamus
Ventricles
EPTN ATLAS

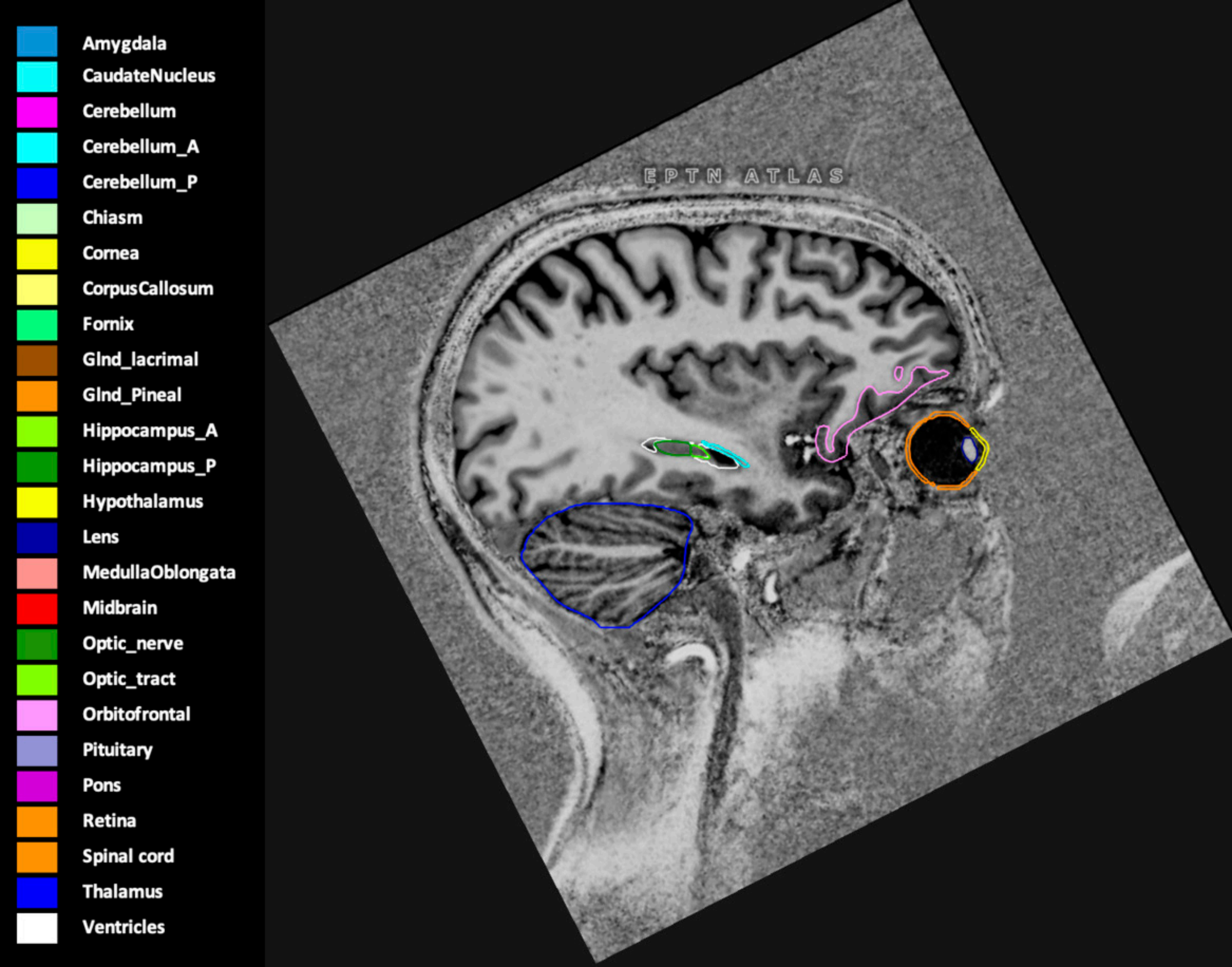

EPTN ATLAS
Amygdala
CaudateNucleus
Cerebellum
Cerebellum_A
Cerebellum_P
Chiasm
Cornea
CorpusCallosum
Fornix
Glnd_lacrimal
Glnd_Pineal
Hippocampus_A
Hippocampus_P
Hypothalamus
Lens
MedullaOblongata
Midbrain
Optic_nerve
Optic_tract
Orbitofrontal
Pituitary
Pons
Retina
Spinal cord
Thalamus
Ventricles

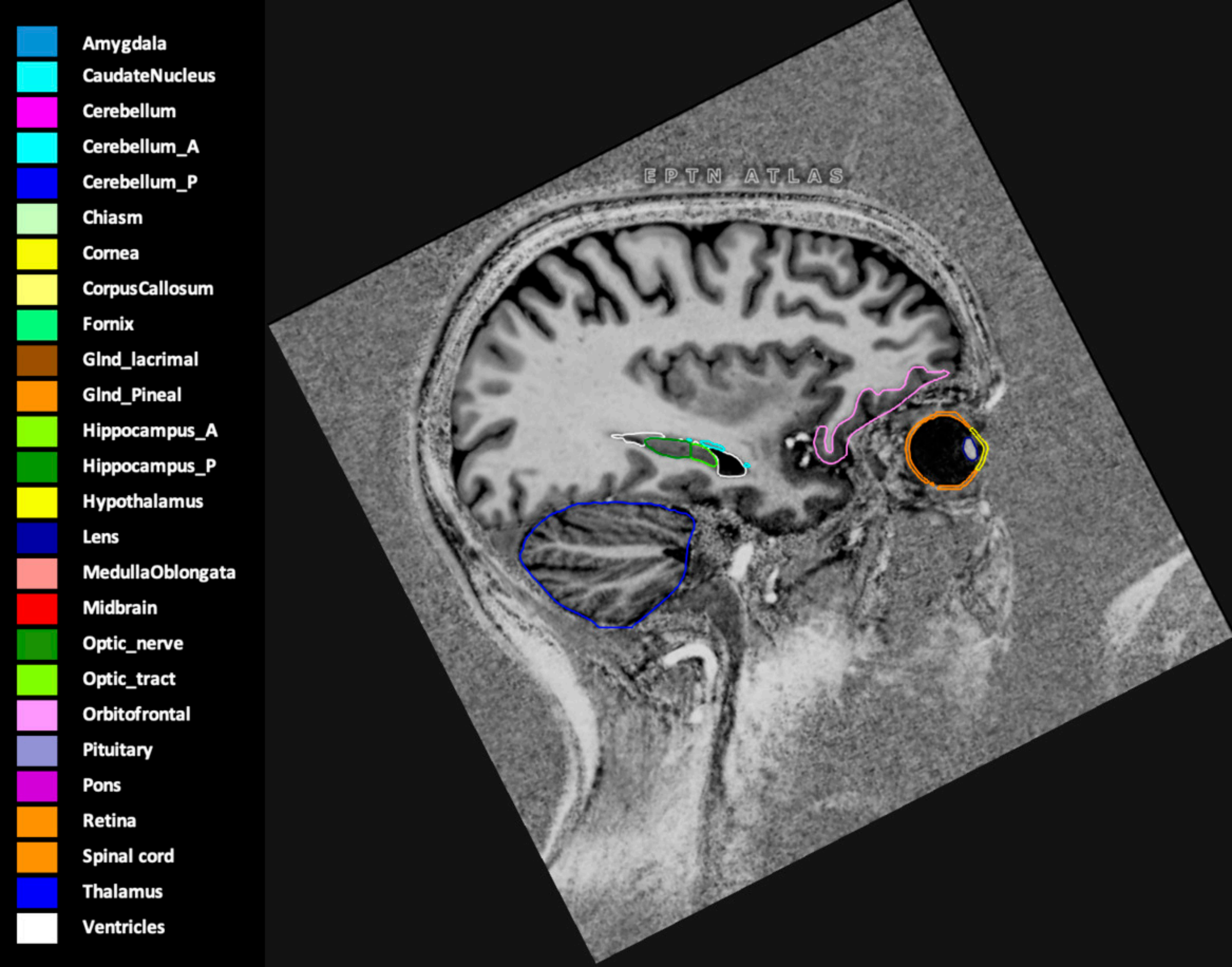

EPTN ATLAS
Amygdala
CaudateNucleus
Cerebellum
Cerebellum_A
Cerebellum_P
Chiasm
Cornea
CorpusCallosum
Fornix
Glnd_lacrimal
Glnd_Pineal
Hippocampus_A
Hippocampus_P
Hypothalamus
Lens
MedullaOblongata
Midbrain
Optic_nerve
Optic_tract
Orbitofrontal
Pituitary
Pons
Retina
Spinal cord
Thalamus
Ventricles

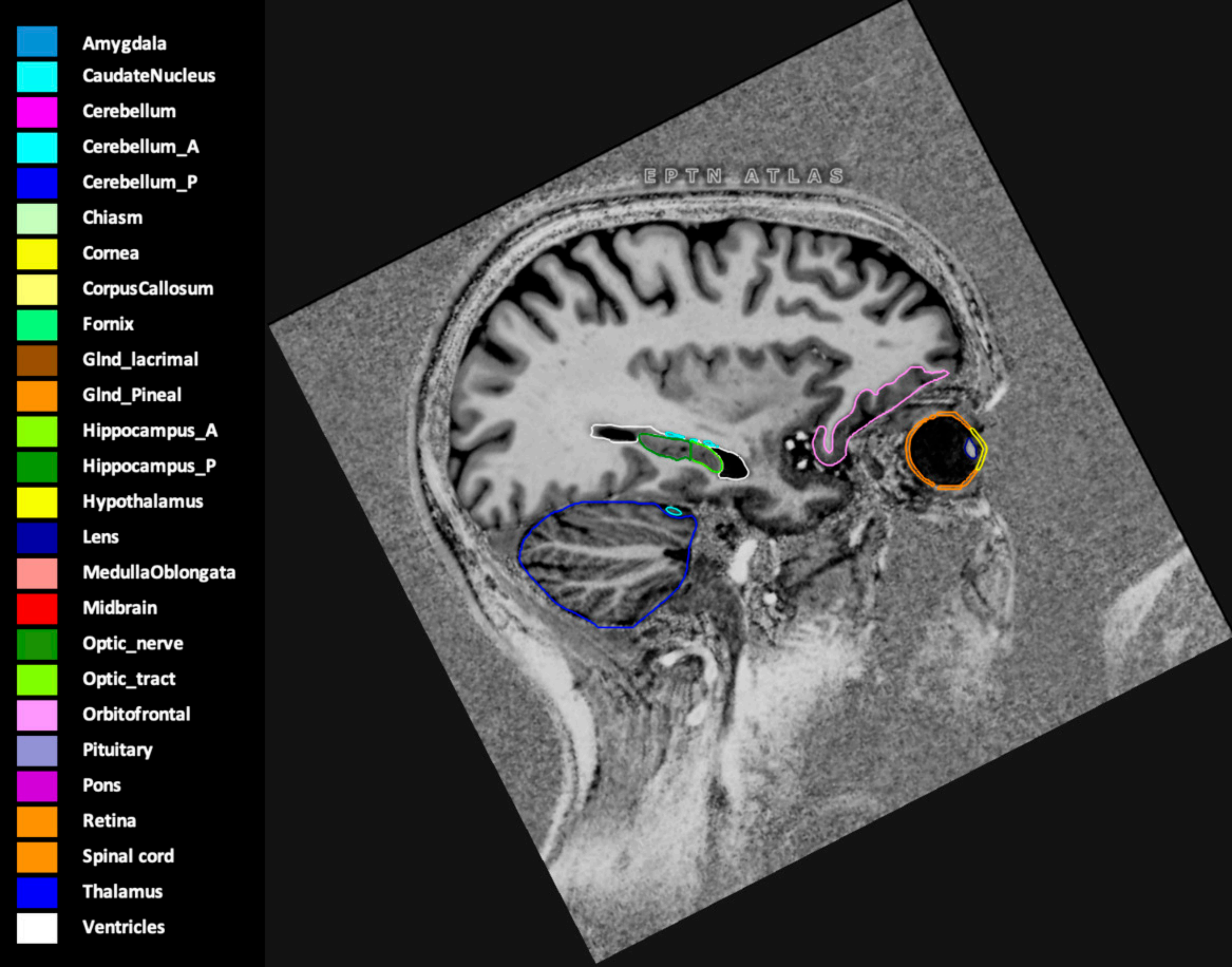
- Amygdala
- CaudateNucleus
- Cerebellum
- Cerebellum_A
- Cerebellum_P
- Chiasm
- Cornea
- CorpusCallosum
- Fornix
- Glnd_lacrimal
- Glnd_Pineal
- Hippocampus_A
- Hippocampus_P
- Hypothalamus
- Lens
- MedullaOblongata
- Midbrain
- Optic_nerve
- Optic_tract
- Orbitofrontal
- Pituitary
- Pons
- Retina
- Spinal cord
- Thalamus
- Ventricles

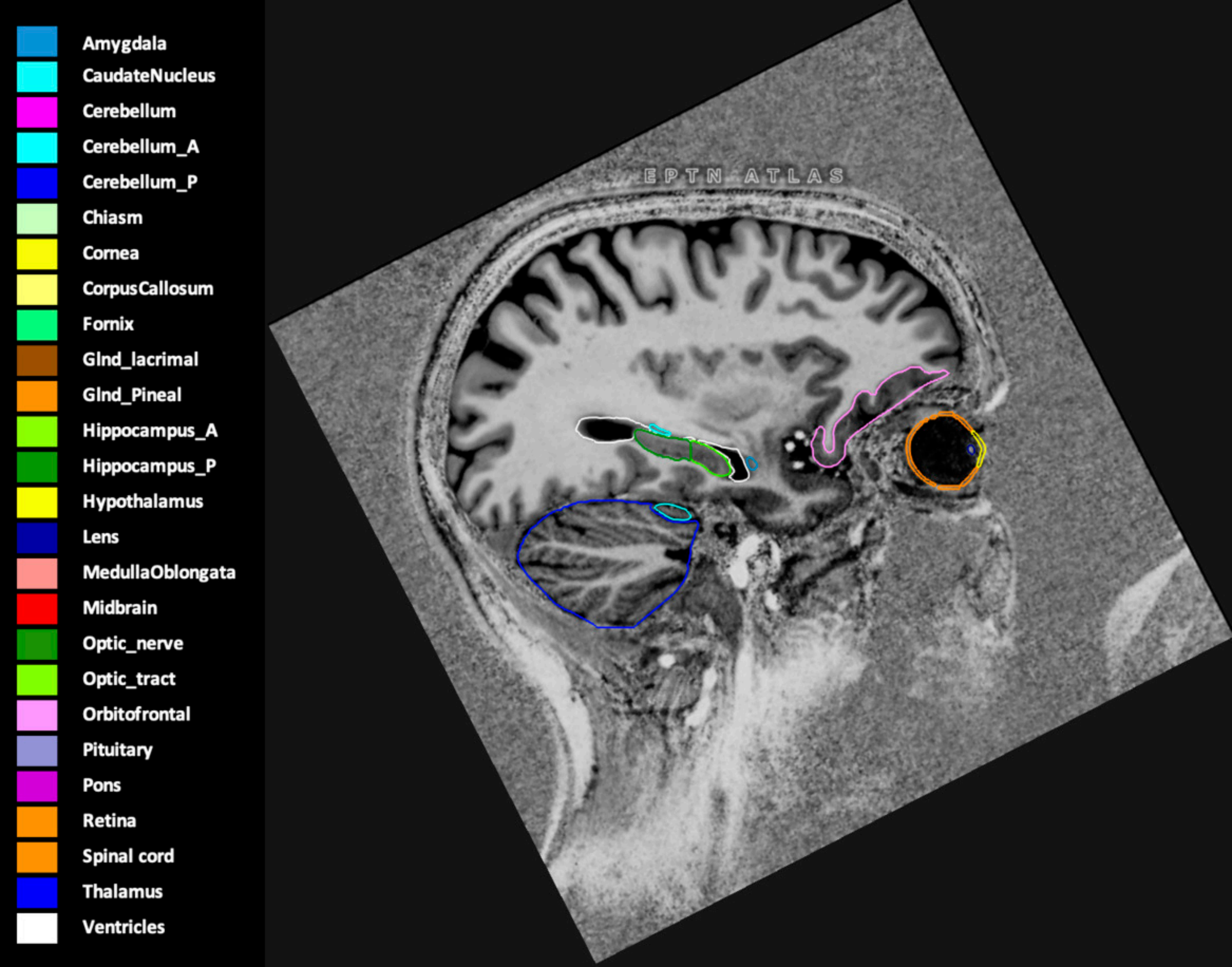


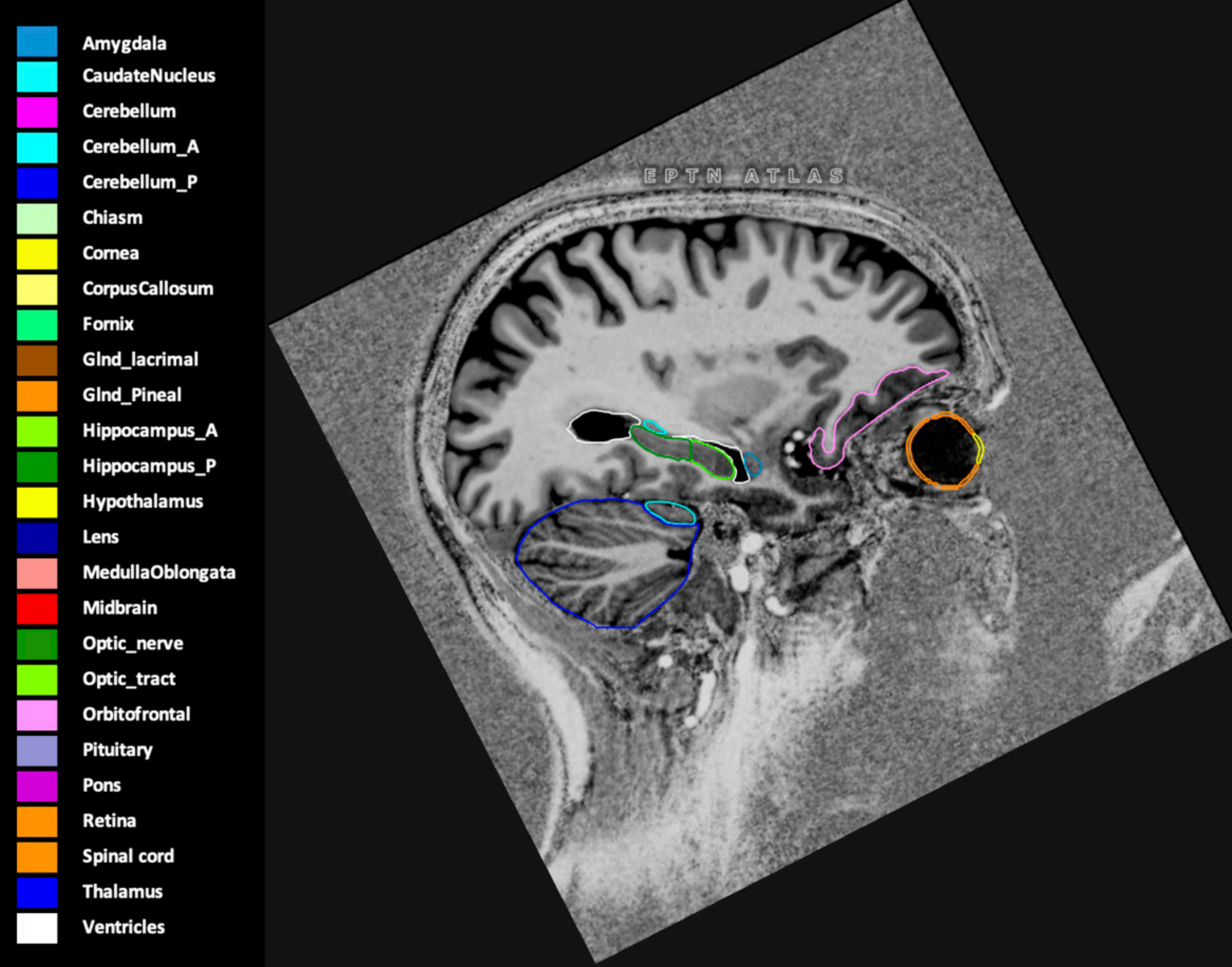

EPTN ATLAS
Amygdala
CaudateNucleus
Cerebellum
Cerebellum_A
Cerebellum_P
Chiasm
Cornea
CorpusCallosum
Fornix
Glnd_lacrimal
Glnd_Pineal
Hippocampus_A
Hippocampus_P
Hypothalamus
Lens
MedullaOblongata
Midbrain
Optic_nerve
Optic_tract
Orbitofrontal
Pituitary
Pons
Retina
Spinal cord
Thalamus
Ventricles

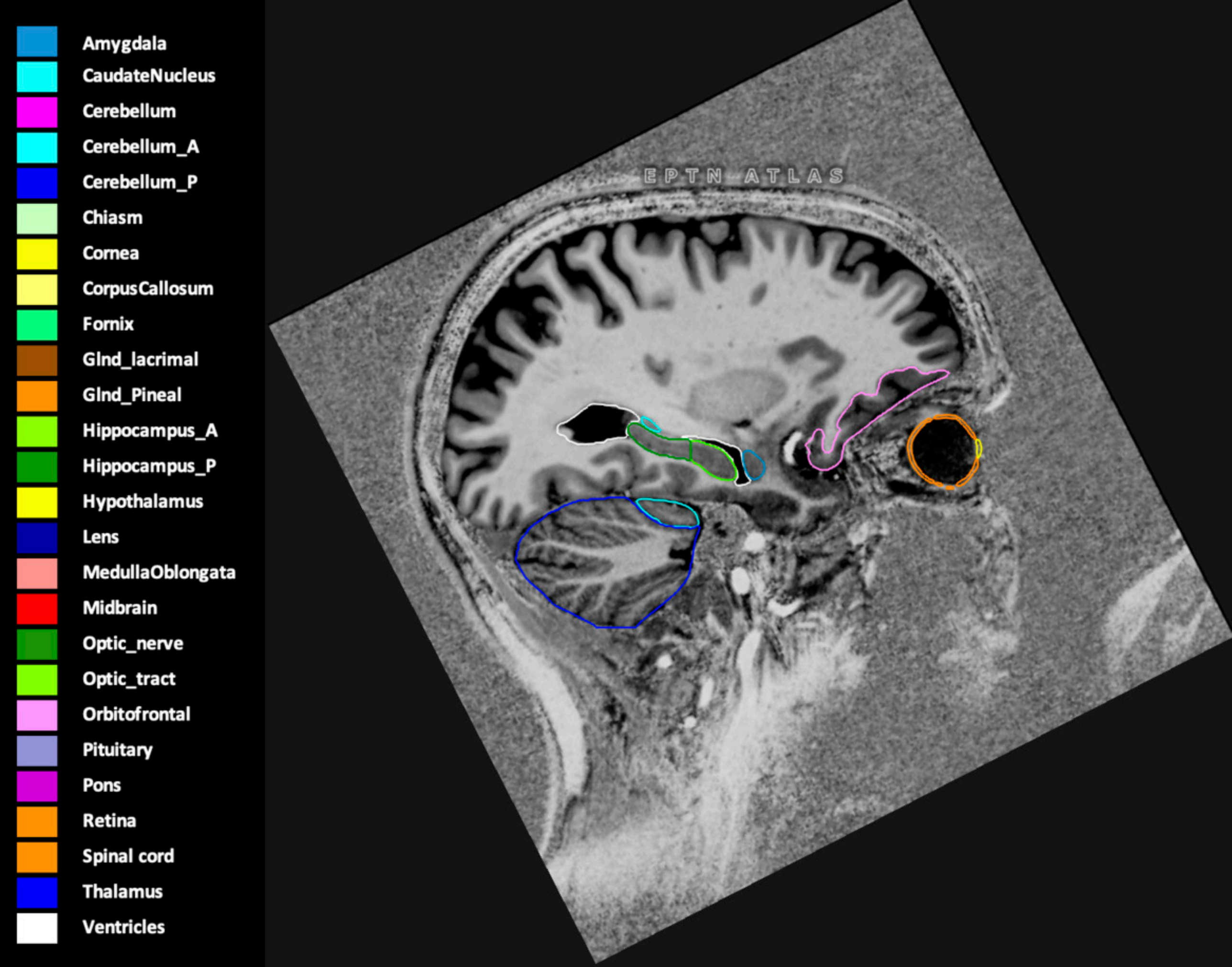

EPTN ATLAS
Amygdala
CaudateNucleus
Cerebellum
Cerebellum_A
Cerebellum_P
Chiasm
Cornea
CorpusCallosum
Fornix
Glnd_lacrimal
Glnd_Pineal
Hippocampus_A
Hippocampus_P
Hypothalamus
Lens
MedullaOblongata
Midbrain
Optic_nerve
Optic_tract
Orbitofrontal
Pituitary
Pons
Retina
Spinal cord
Thalamus
Ventricles

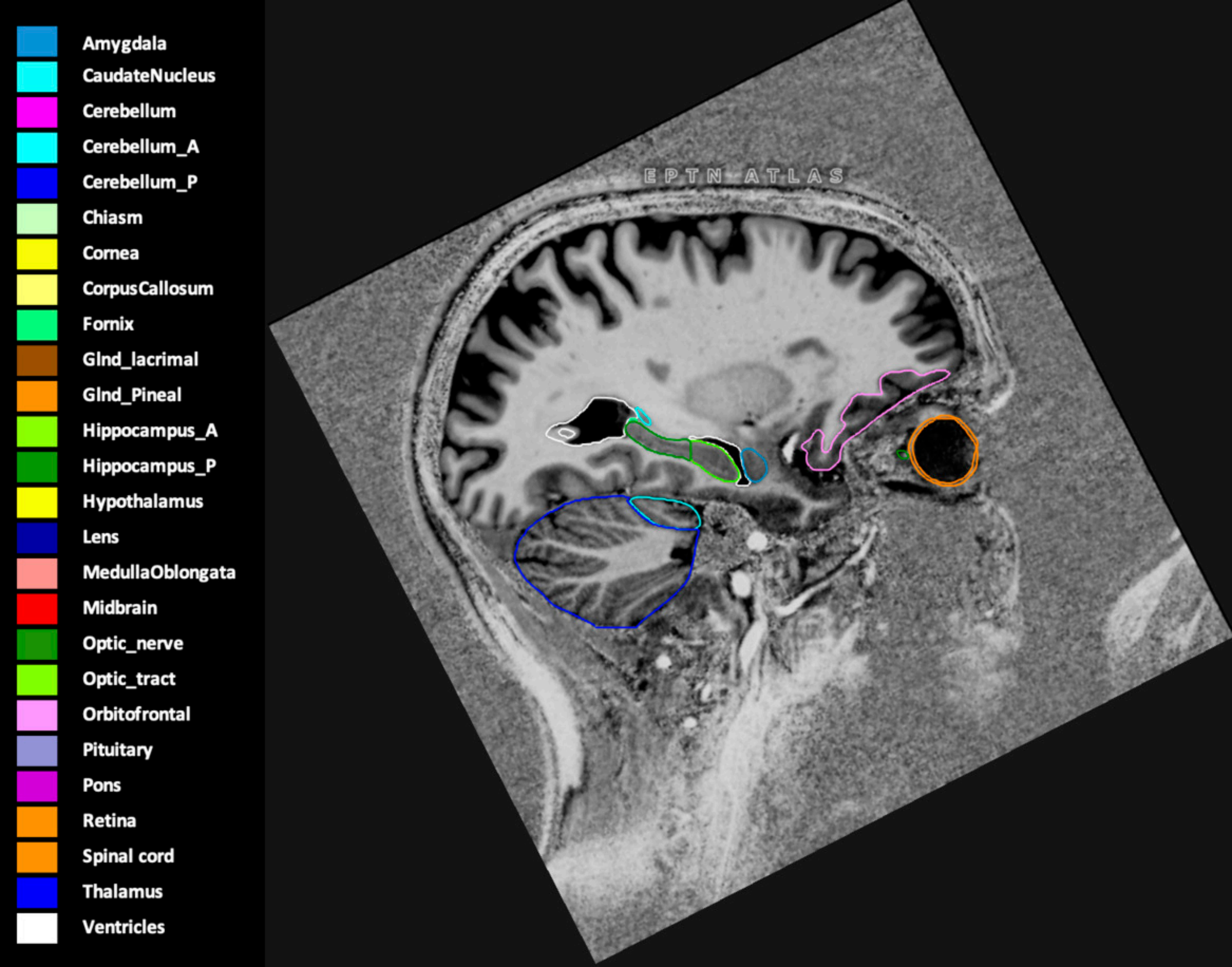

EPTN ATLAS
Amygdala
CaudateNucleus
Cerebellum
Cerebellum_A
Cerebellum_P
Chiasm
Cornea
CorpusCallosum
Fornix
Glnd_lacrimal
Glnd_Pineal
Hippocampus_A
Hippocampus_P
Hypothalamus
Lens
MedullaOblongata
Midbrain
Optic_nerve
Optic_tract
Orbitofrontal
Pituitary
Pons
Retina
Spinal cord
Thalamus
Ventricles

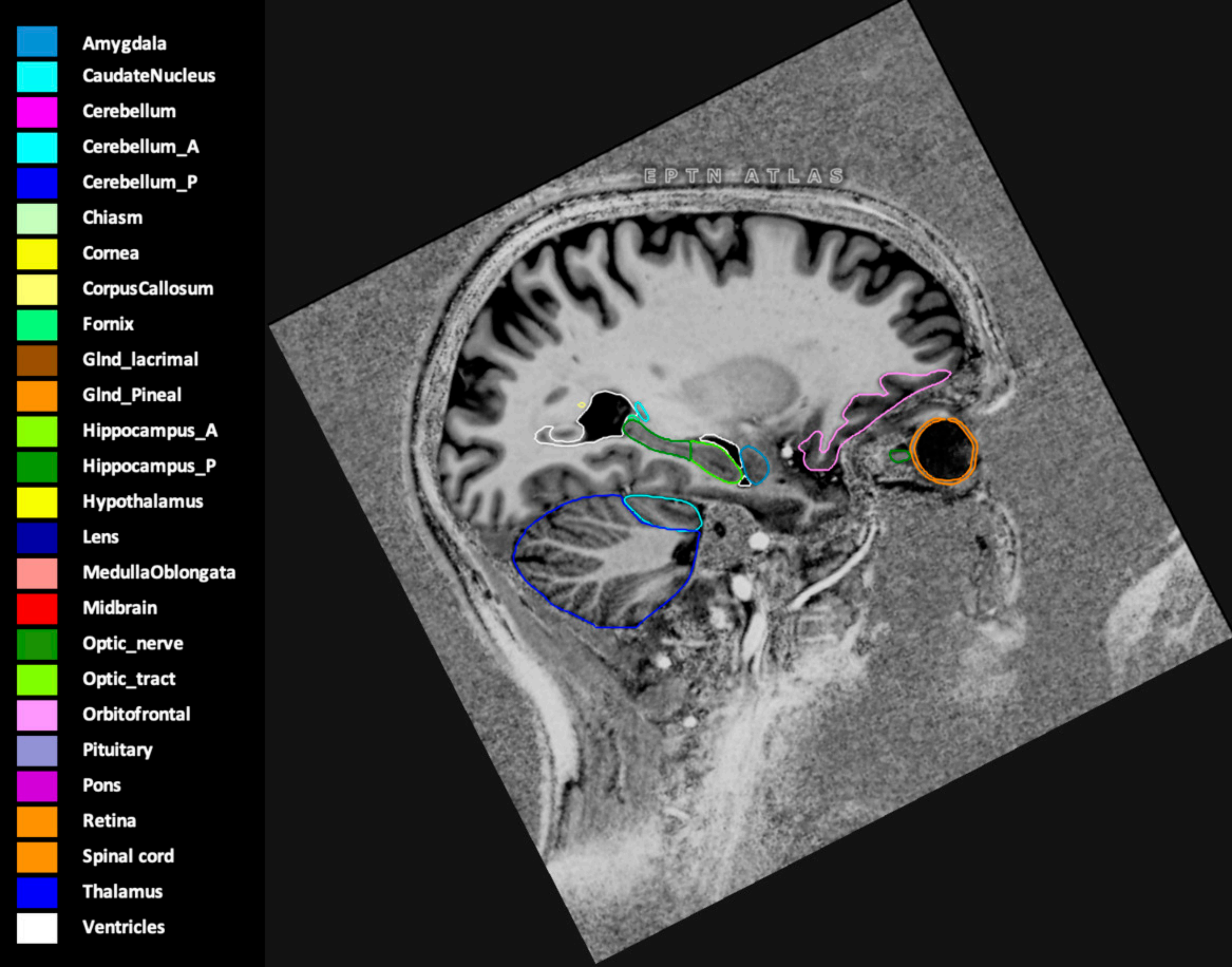

EPTN ATLAS
Amygdala
CaudateNucleus
Cerebellum
Cerebellum_A
Cerebellum_P
Chiasm
Cornea
CorpusCallosum
Fornix
Glnd_lacrimal
Glnd_Pineal
Hippocampus_A
Hippocampus_P
Hypothalamus
Lens
MedullaOblongata
Midbrain
Optic_nerve
Optic_tract
Orbitofrontal
Pituitary
Pons
Retina
Spinal cord
Thalamus
Ventricles

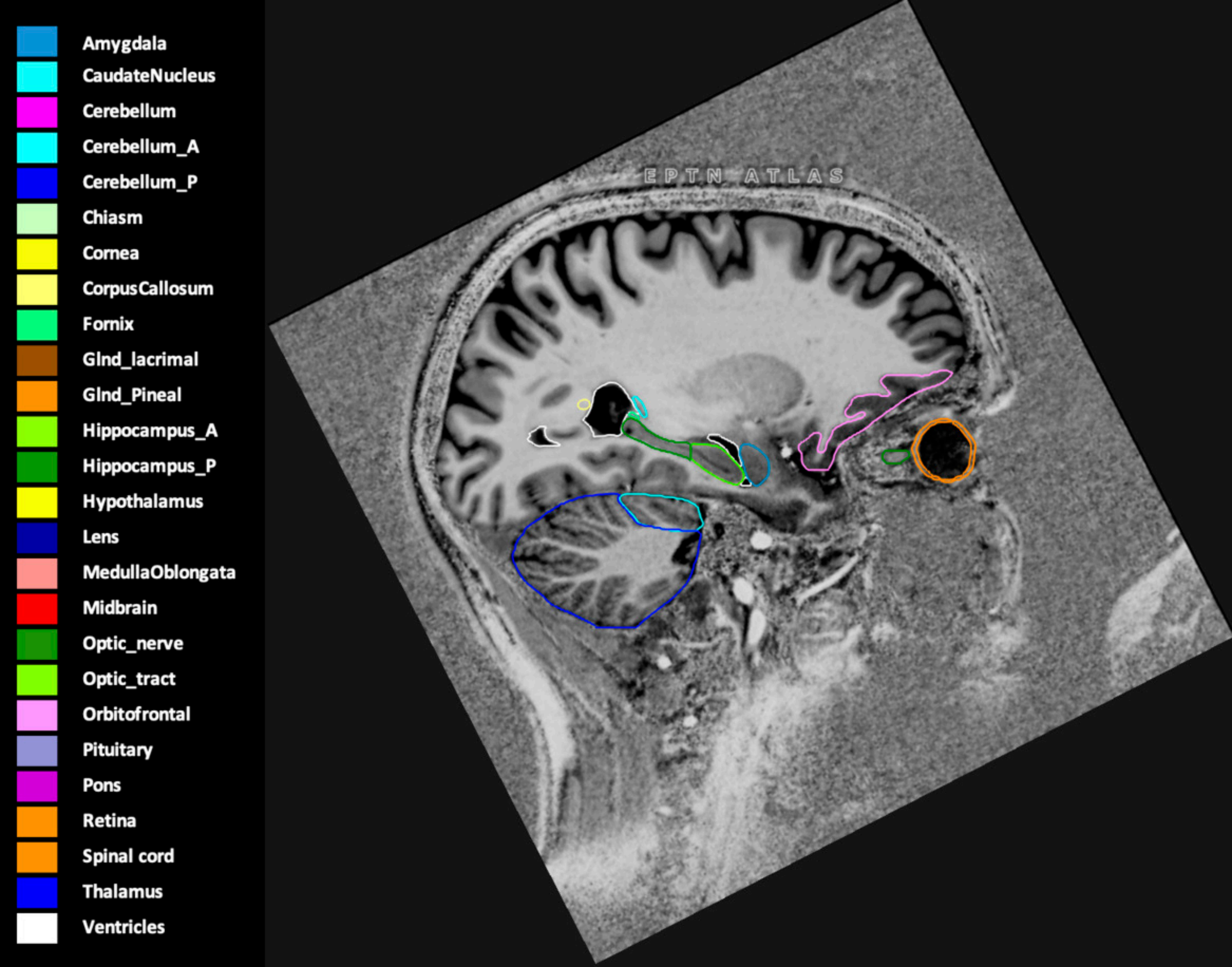

EPTN ATLAS
Amygdala
CaudateNucleus
Cerebellum
Cerebellum_A
Cerebellum_P
Chiasm
Cornea
CorpusCallosum
Fornix
Glnd_lacrimal
Glnd_Pineal
Hippocampus_A
Hippocampus_P
Hypothalamus
Lens
MedullaOblongata
Midbrain
Optic_nerve
Optic_tract
Orbitofrontal
Pituitary
Pons
Retina
Spinal cord
Thalamus
Ventricles

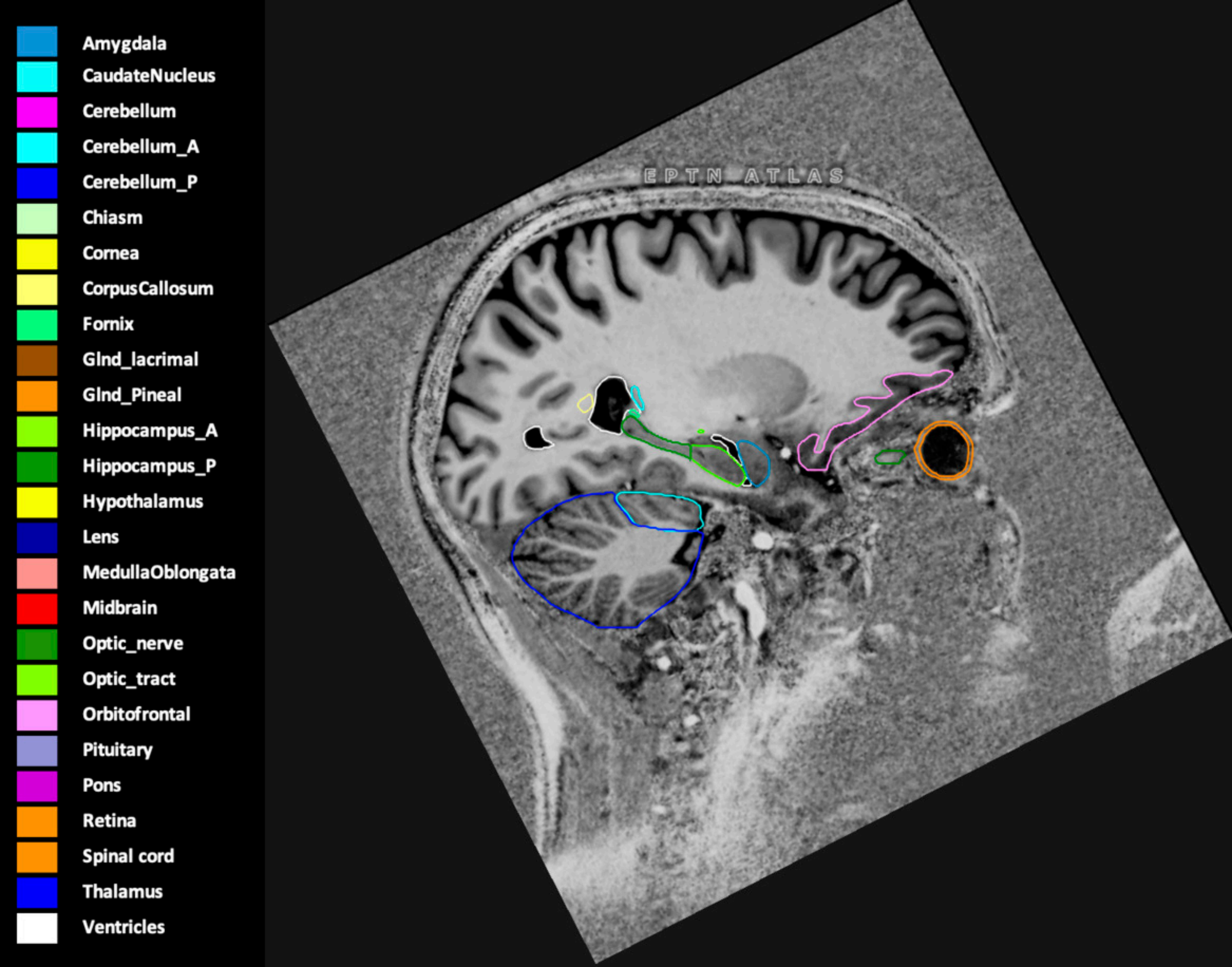

EPTN ATLAS
Amygdala
CaudateNucleus
Cerebellum
Cerebellum_A
Cerebellum_P
Chiasm
Cornea
CorpusCallosum
Fornix
Glnd_lacrimal
Glnd_Pineal
Hippocampus_A
Hippocampus_P
Hypothalamus
Lens
MedullaOblongata
Midbrain
Optic_nerve
Optic_tract
Orbitofrontal
Pituitary
Pons
Retina
Spinal cord
Thalamus
Ventricles

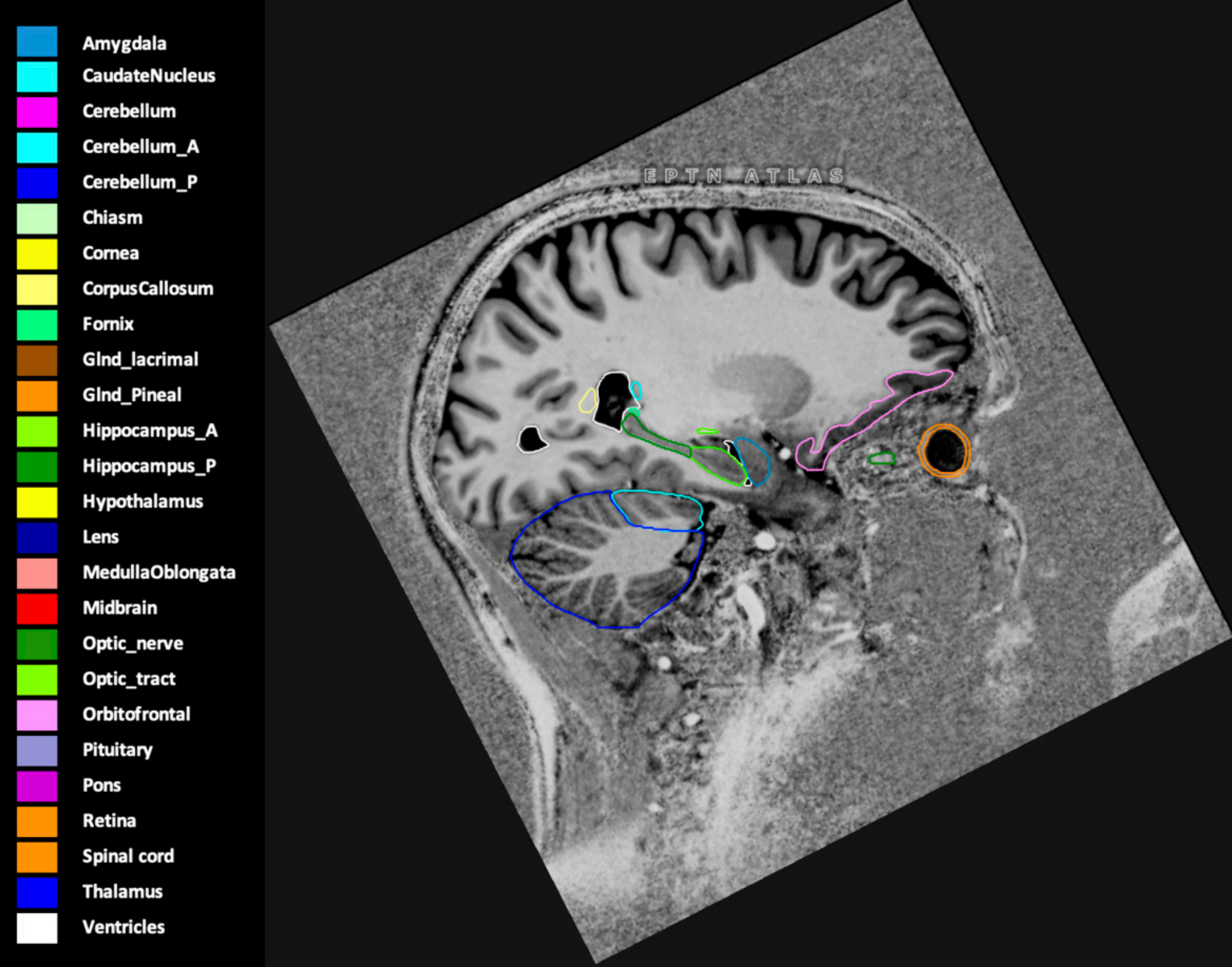

EPTN ATLAS
Amygdala
CaudateNucleus
Cerebellum
Cerebellum_A
Cerebellum_P
Chiasm
Cornea
CorpusCallosum
Fornix
Glnd_lacrimal
Glnd_Pineal
Hippocampus_A
Hippocampus_P
Hypothalamus
Lens
MedullaOblongata
Midbrain
Optic_nerve
Optic_tract
Orbitofrontal
Pituitary
Pons
Retina
Spinal cord
Thalamus
Ventricles

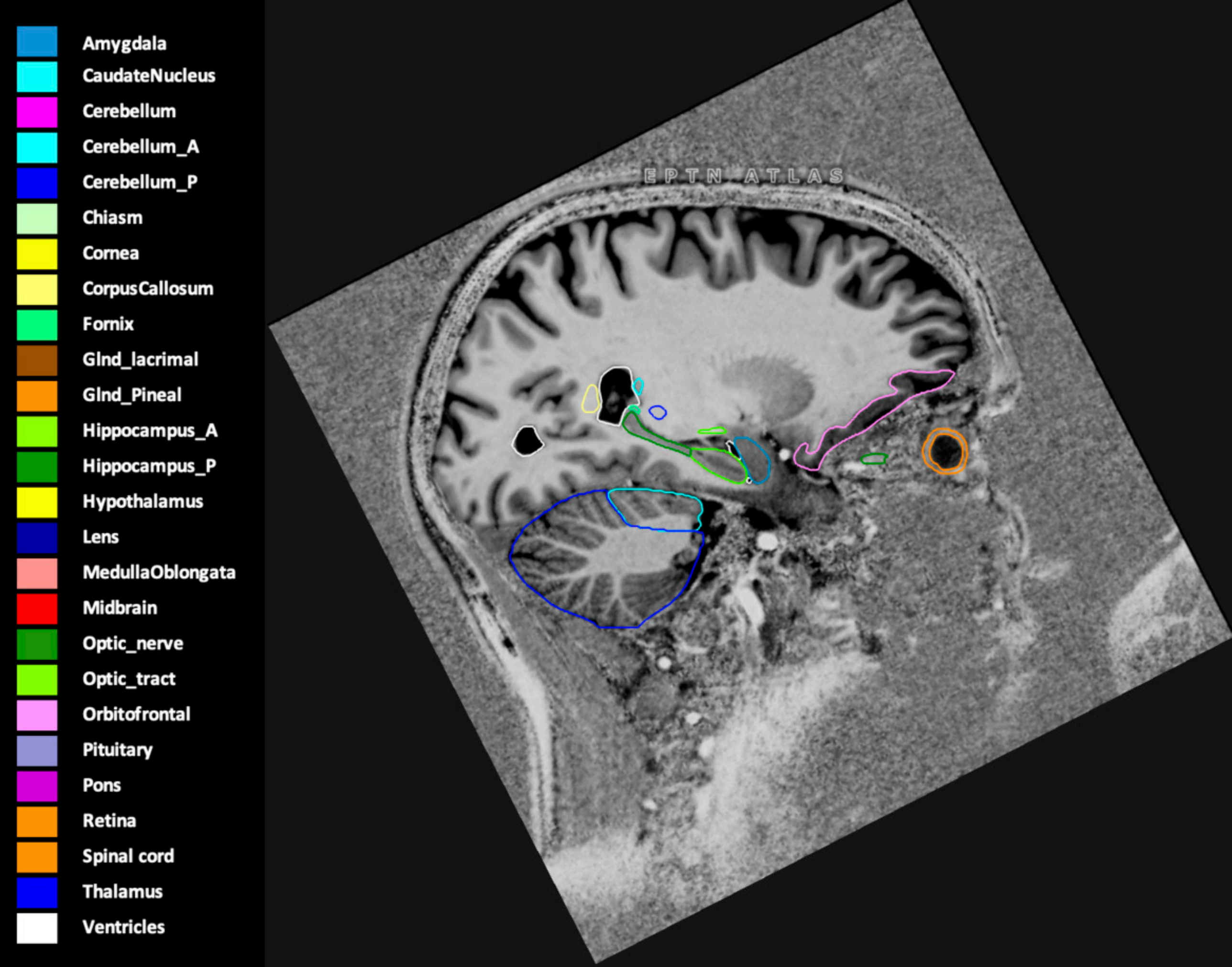

EPTN ATLAS
Amygdala
CaudateNucleus
Cerebellum
Cerebellum_A
Cerebellum_P
Chiasm
Cornea
CorpusCallosum
Fornix
Glnd_lacrimal
Glnd_Pineal
Hippocampus_A
Hippocampus_P
Hypothalamus
Lens
MedullaOblongata
Midbrain
Optic_nerve
Optic_tract
Orbitofrontal
Pituitary
Pons
Retina
Spinal cord
Thalamus
Ventricles

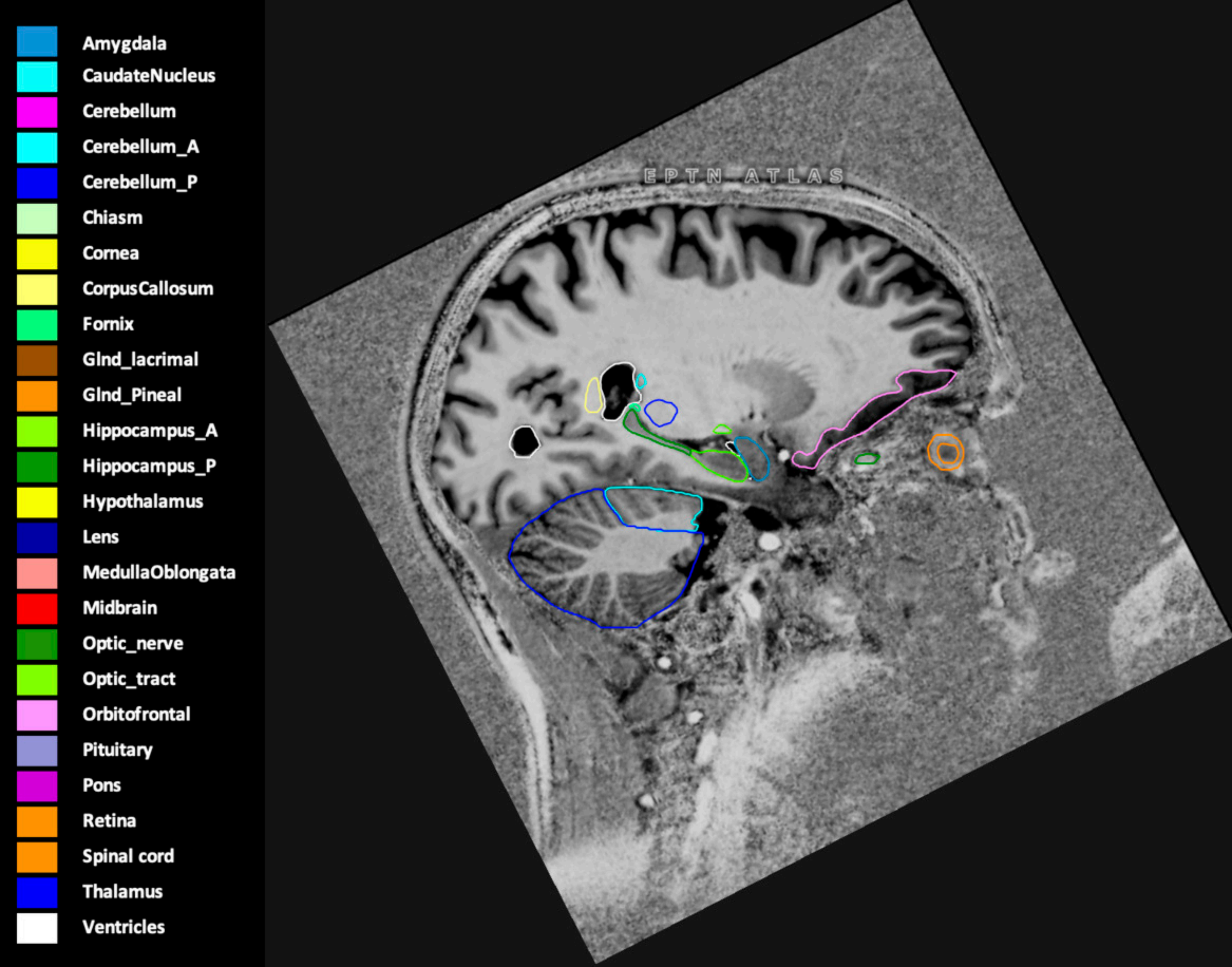

EPTN ATLAS
Amygdala
CaudateNucleus
Cerebellum
Cerebellum_A
Cerebellum_P
Chiasm
Cornea
CorpusCallosum
Fornix
Glnd_lacrimal
Glnd_Pineal
Hippocampus_A
Hippocampus_P
Hypothalamus
Lens
MedullaOblongata
Midbrain
Optic_nerve
Optic_tract
Orbitofrontal
Pituitary
Pons
Retina
Spinal cord
Thalamus
Ventricles

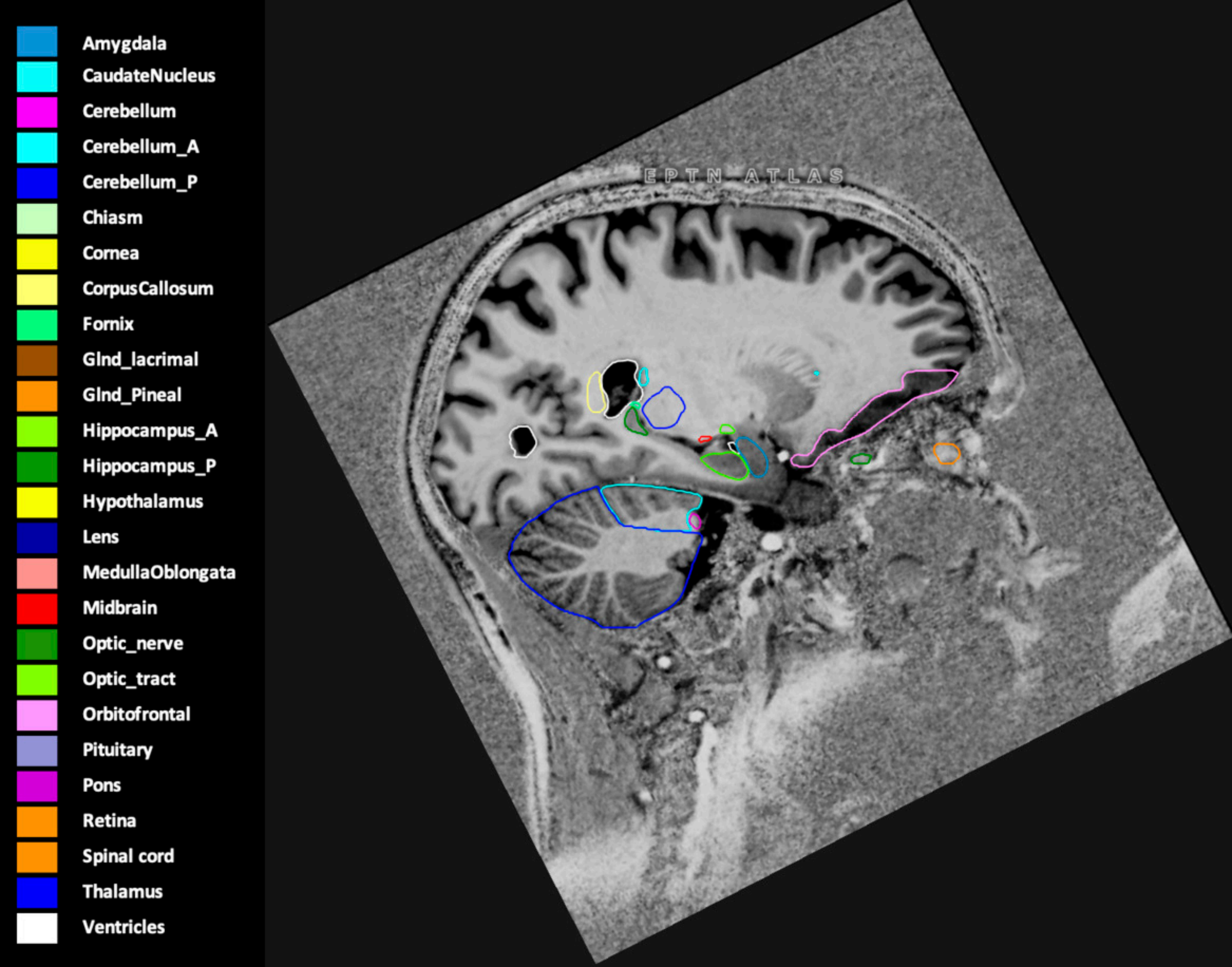

EPTN ATLAS
Amygdala
CaudateNucleus
Cerebellum
Cerebellum_A
Cerebellum_P
Chiasm
Cornea
CorpusCallosum
Fornix
Glnd_lacrimal
Glnd_Pineal
Hippocampus_A
Hippocampus_P
Hypothalamus
Lens
MedullaOblongata
Midbrain
Optic_nerve
Optic_tract
Orbitofrontal
Pituitary
Pons
Retina
Spinal cord
Thalamus
Ventricles

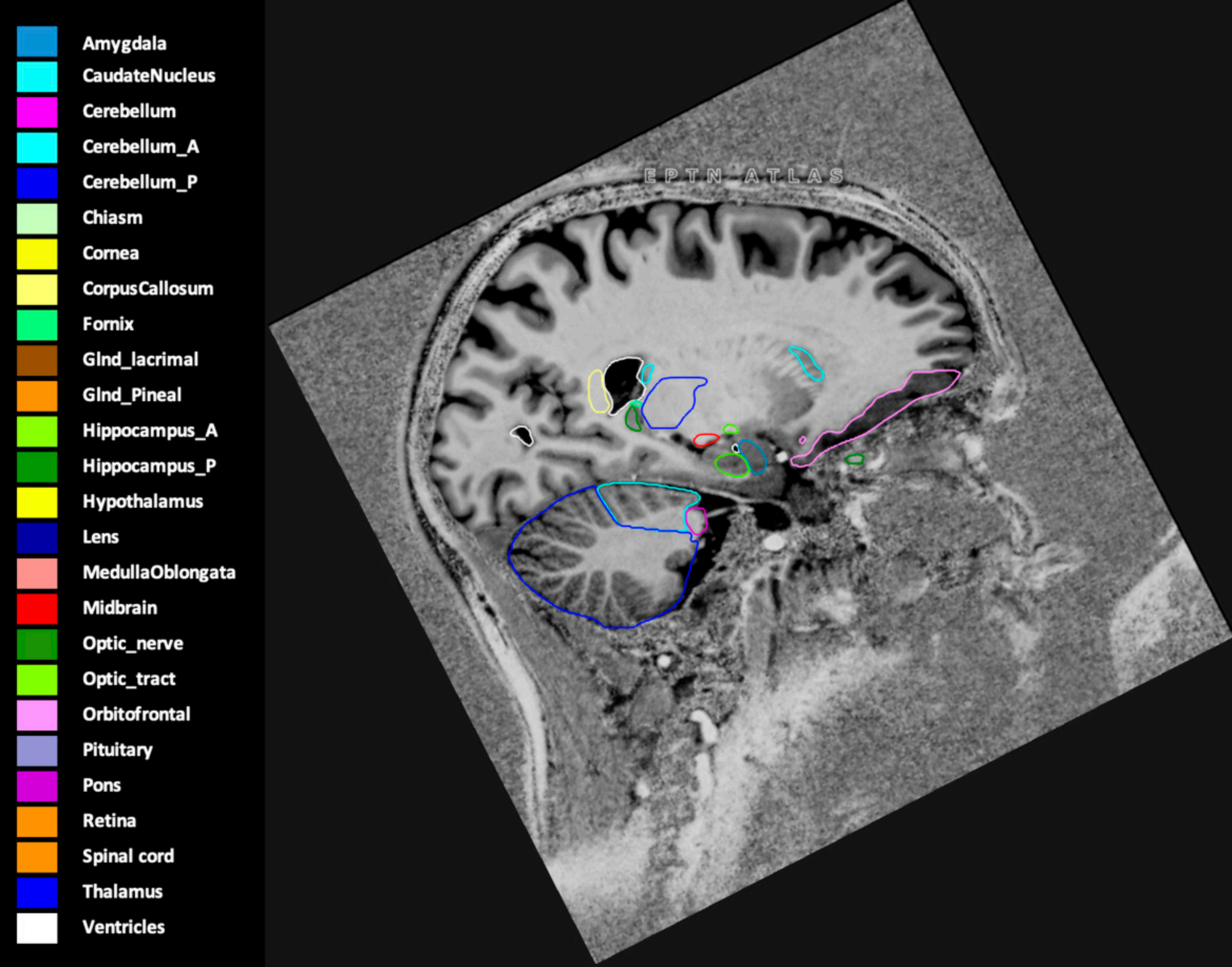

EPTN ATLAS
Amygdala
CaudateNucleus
Cerebellum
Cerebellum_A
Cerebellum_P
Chiasm
Cornea
CorpusCallosum
Fornix
Glnd_lacrimal
Glnd_Pineal
Hippocampus_A
Hippocampus_P
Hypothalamus
Lens
MedullaOblongata
Midbrain
Optic_nerve
Optic_tract
Orbitofrontal
Pituitary
Pons
Retina
Spinal cord
Thalamus
Ventricles

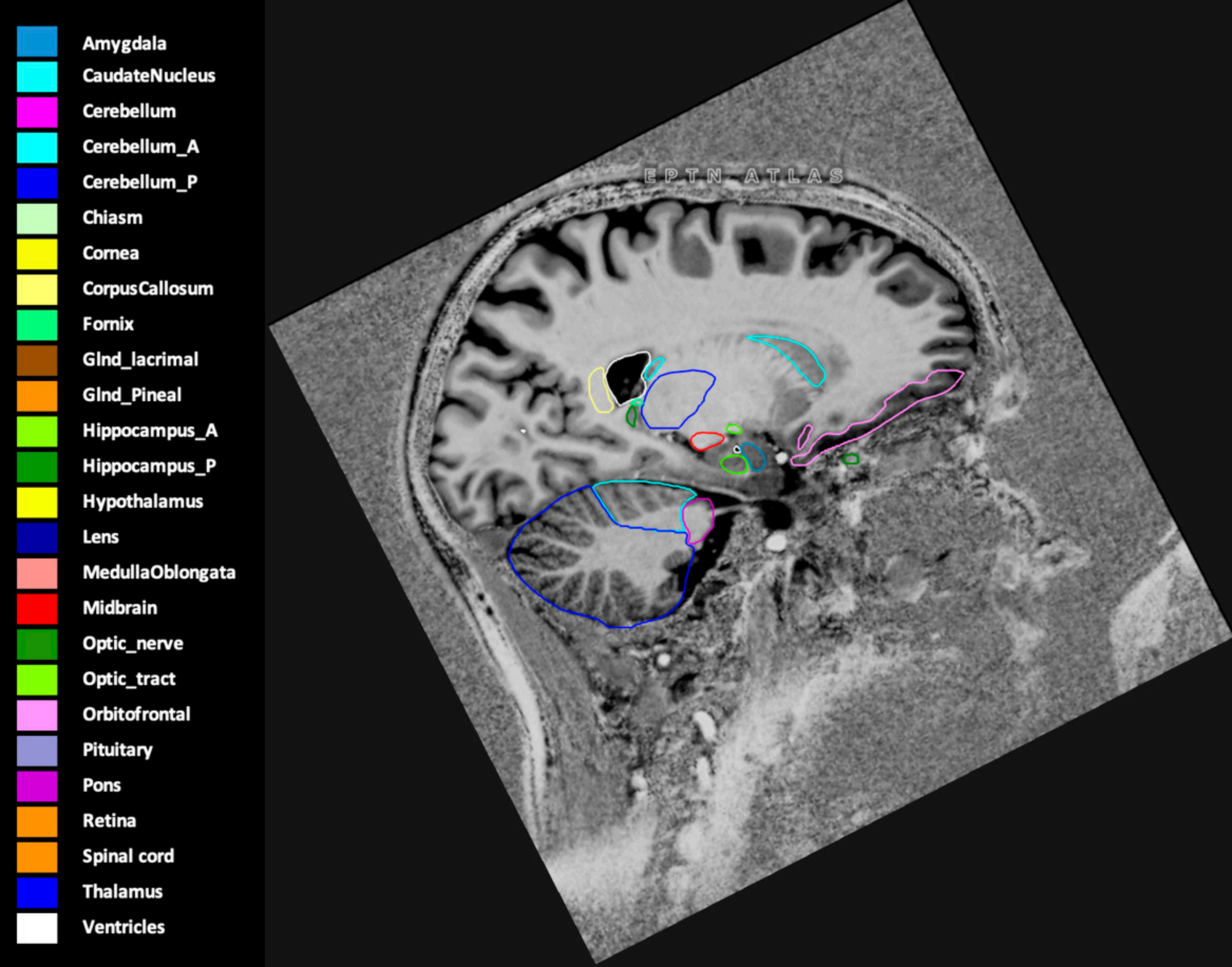

EPTN ATLAS
Amygdala
CaudateNucleus
Cerebellum
Cerebellum_A
Cerebellum_P
Chiasm
Cornea
CorpusCallosum
Fornix
Glnd_lacrimal
Glnd_Pineal
Hippocampus_A
Hippocampus_P
Hypothalamus
Lens
MedullaOblongata
Midbrain
Optic_nerve
Optic_tract
Orbitofrontal
Pituitary
Pons
Retina
Spinal cord
Thalamus
Ventricles

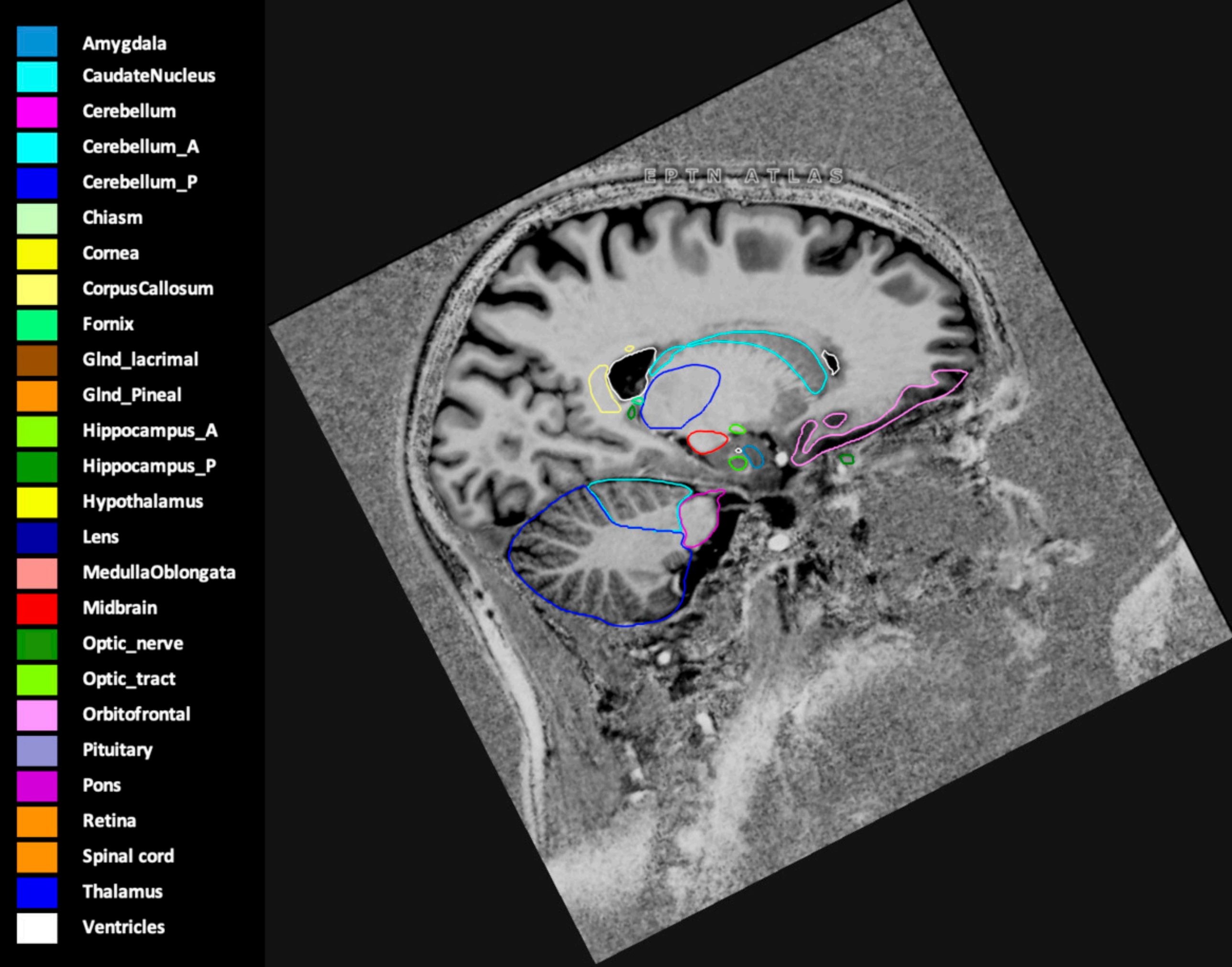

EPTN ATLAS
Amygdala
CaudateNucleus
Cerebellum
Cerebellum_A
Cerebellum_P
Chiasm
Cornea
CorpusCallosum
Fornix
Glnd_lacrimal
Glnd_Pineal
Hippocampus_A
Hippocampus_P
Hypothalamus
Lens
MedullaOblongata
Midbrain
Optic_nerve
Optic_tract
Orbitofrontal
Pituitary
Pons
Retina
Spinal cord
Thalamus
Ventricles

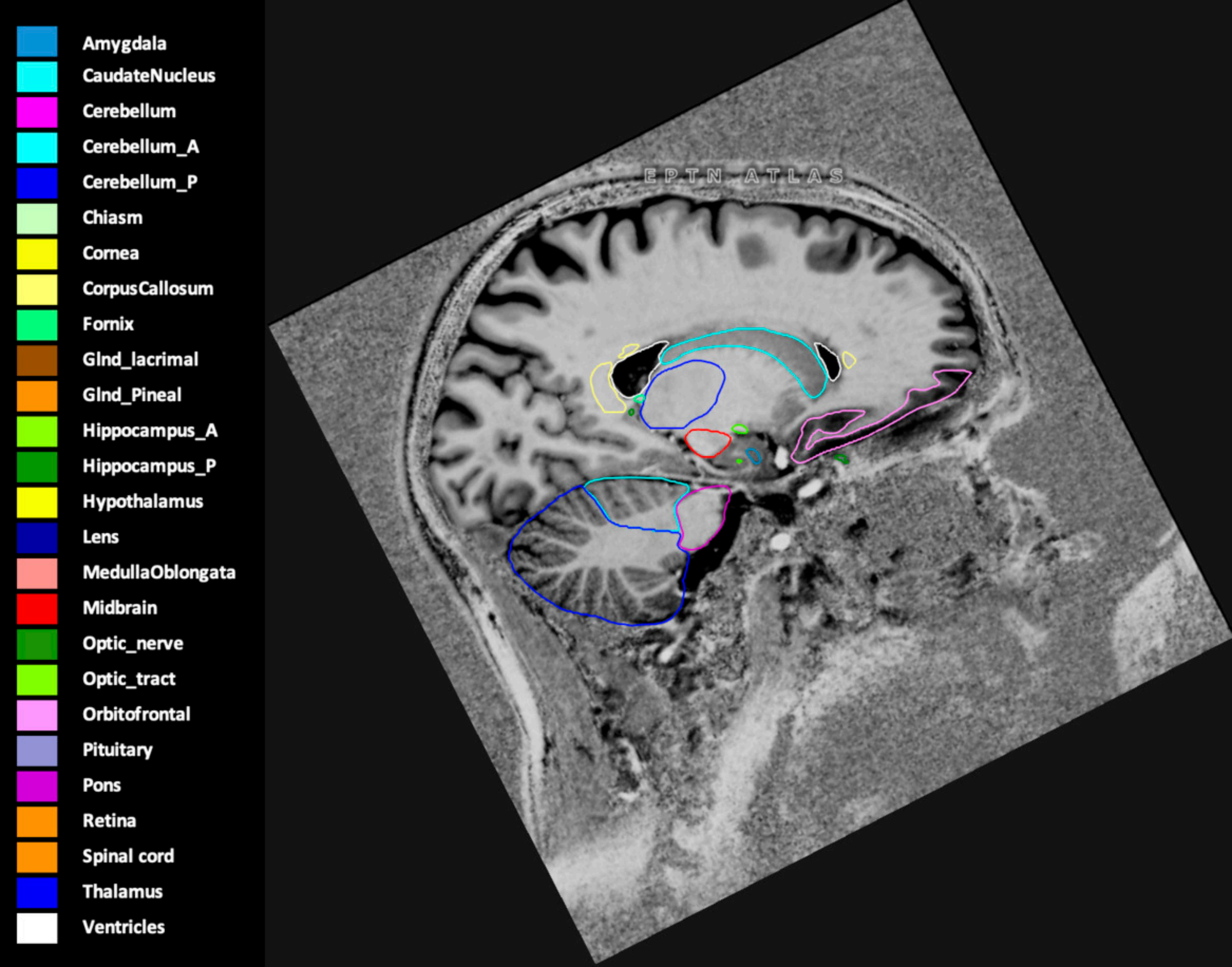

Amygdala
CaudateNucleus
Cerebellum
Cerebellum_A
Cerebellum_P
Chiasm
Cornea
CorpusCallosum
Fornix
Glnd_lacrimal
Glnd_Pineal
Hippocampus_A
Hippocampus_P
Hypothalamus
Lens
MedullaOblongata
Midbrain
Optic_nerve
Optic_tract
Orbitofrontal
Pituitary
Pons
Retina
Spinal cord
Thalamus
Ventricles
EPTN ATLAS

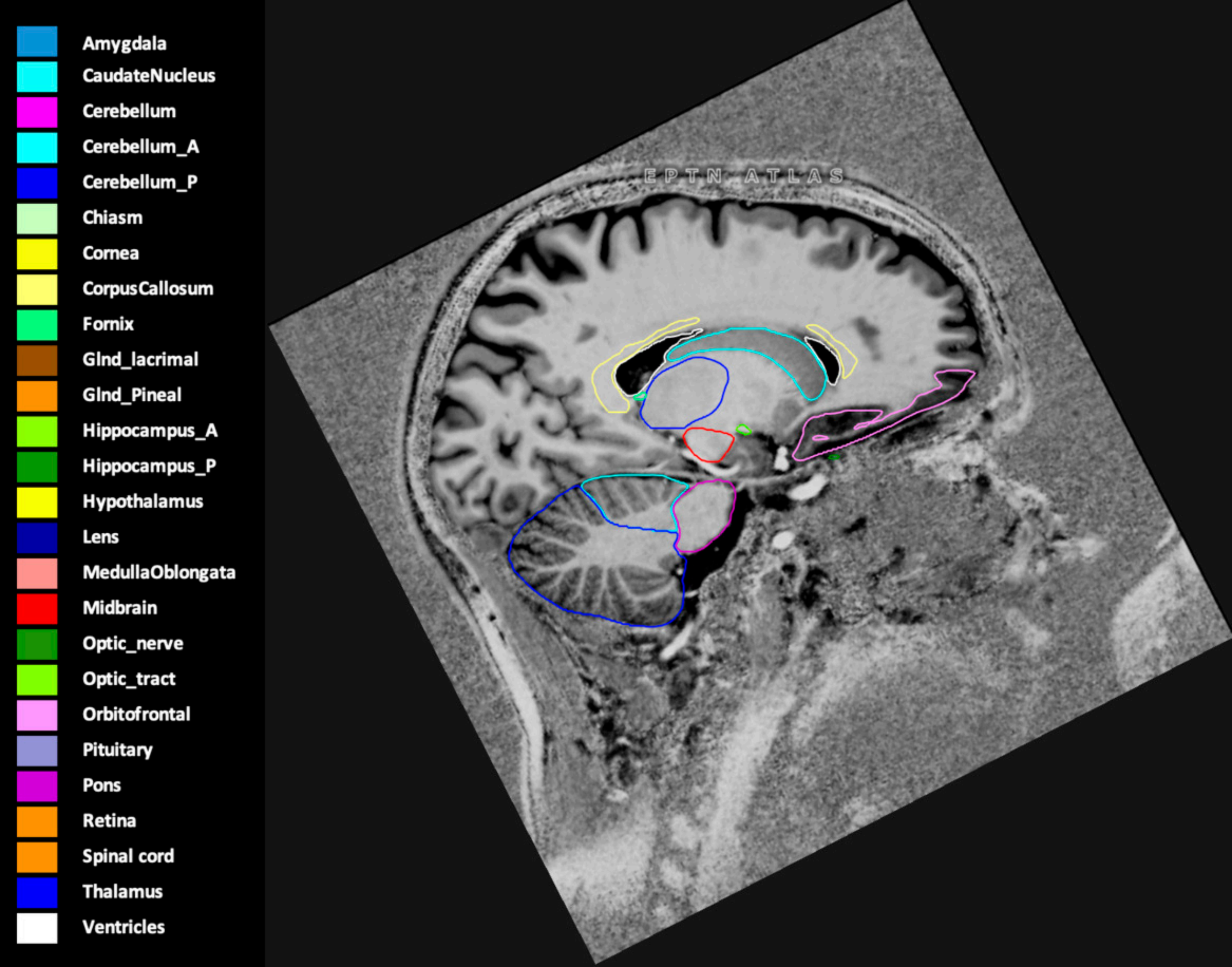

Amygdala
CaudateNucleus
Cerebellum
Cerebellum_A
Cerebellum_P
Chiasm
Cornea
CorpusCallosum
Fornix
Glnd_lacrimal
Glnd_Pineal
Hippocampus_A
Hippocampus_P
Hypothalamus
Lens
MedullaOblongata
Midbrain
Optic_nerve
Optic_tract
Orbitofrontal
Pituitary
Pons
Retina
Spinal cord
Thalamus
Ventricles
EPTN ATLAS

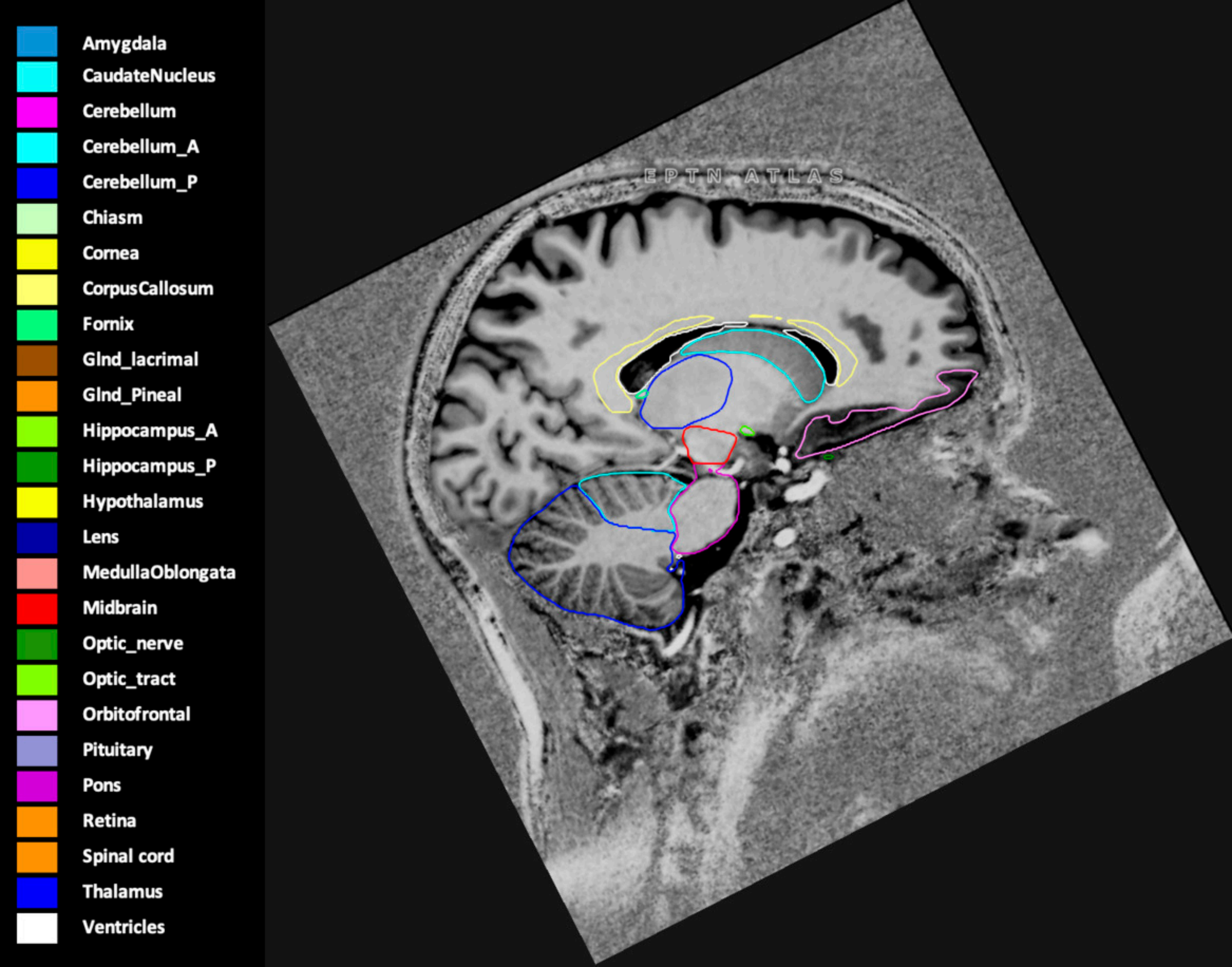

EPTN ATLAS
Amygdala
CaudateNucleus
Cerebellum
Cerebellum_A
Cerebellum_P
Chiasm
Cornea
CorpusCallosum
Fornix
Glnd_lacrimal
Glnd_Pineal
Hippocampus_A
Hippocampus_P
Hypothalamus
Lens
MedullaOblongata
Midbrain
Optic_nerve
Optic_tract
Orbitofrontal
Pituitary
Pons
Retina
Spinal cord
Thalamus
Ventricles

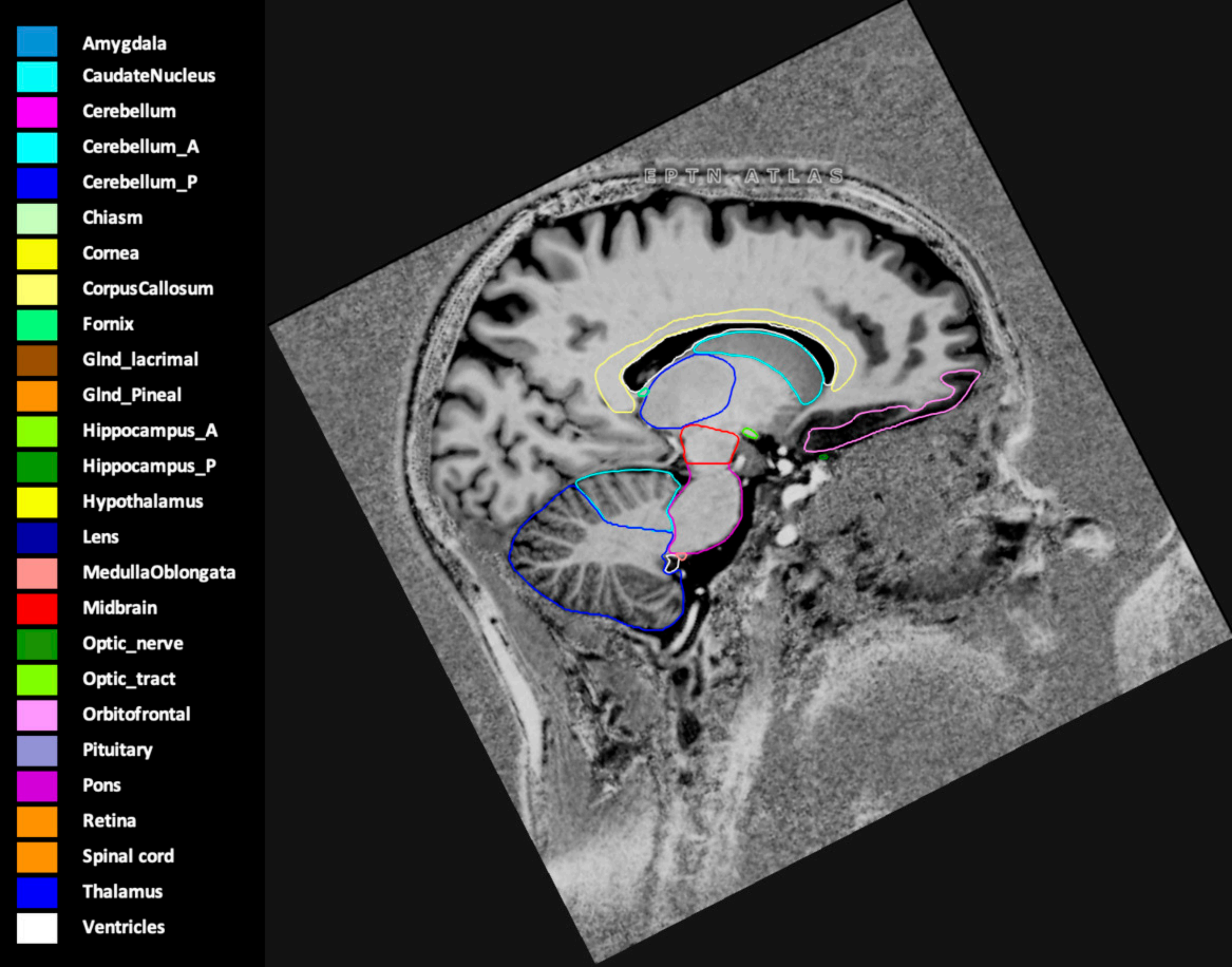

EPTN ATLAS
Amygdala
CaudateNucleus
Cerebellum
Cerebellum_A
Cerebellum_P
Chiasm
Cornea
CorpusCallosum
Fornix
Glnd_lacrimal
Glnd_Pineal
Hippocampus_A
Hippocampus_P
Hypothalamus
Lens
MedullaOblongata
Midbrain
Optic_nerve
Optic_tract
Orbitofrontal
Pituitary
Pons
Retina
Spinal cord
Thalamus
Ventricles

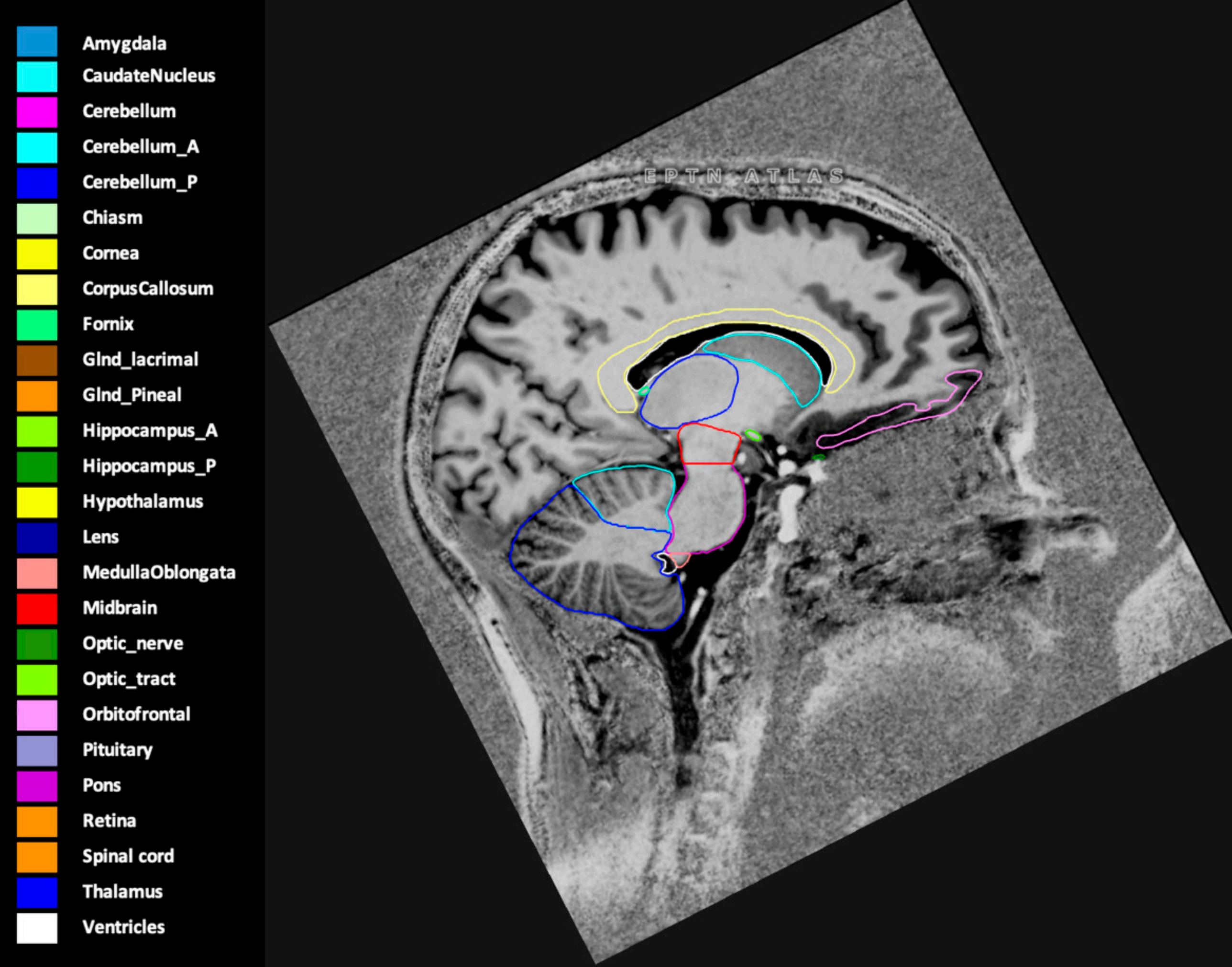

EPTN ATLAS
Amygdala
CaudateNucleus
Cerebellum
Cerebellum_A
Cerebellum_P
Chiasm
Cornea
CorpusCallosum
Fornix
Glnd_lacrimal
Glnd_Pineal
Hippocampus_A
Hippocampus_P
Hypothalamus
Lens
MedullaOblongata
Midbrain
Optic_nerve
Optic_tract
Orbitofrontal
Pituitary
Pons
Retina
Spinal cord
Thalamus
Ventricles


Amygdala
CaudateNucleus
Cerebellum
Cerebellum_A
Cerebellum_P
Chiasm
Cornea
CorpusCallosum
Fornix
Glnd_lacrimal
Glnd_Pineal
Hippocampus_A
Hippocampus_P
Hypothalamus
Lens
MedullaOblongata
Midbrain
Optic_nerve
Optic_tract
Orbitofrontal
Pituitary
Pons
Retina
Spinal cord
Thalamus
Ventricles
EPTN ATLAS

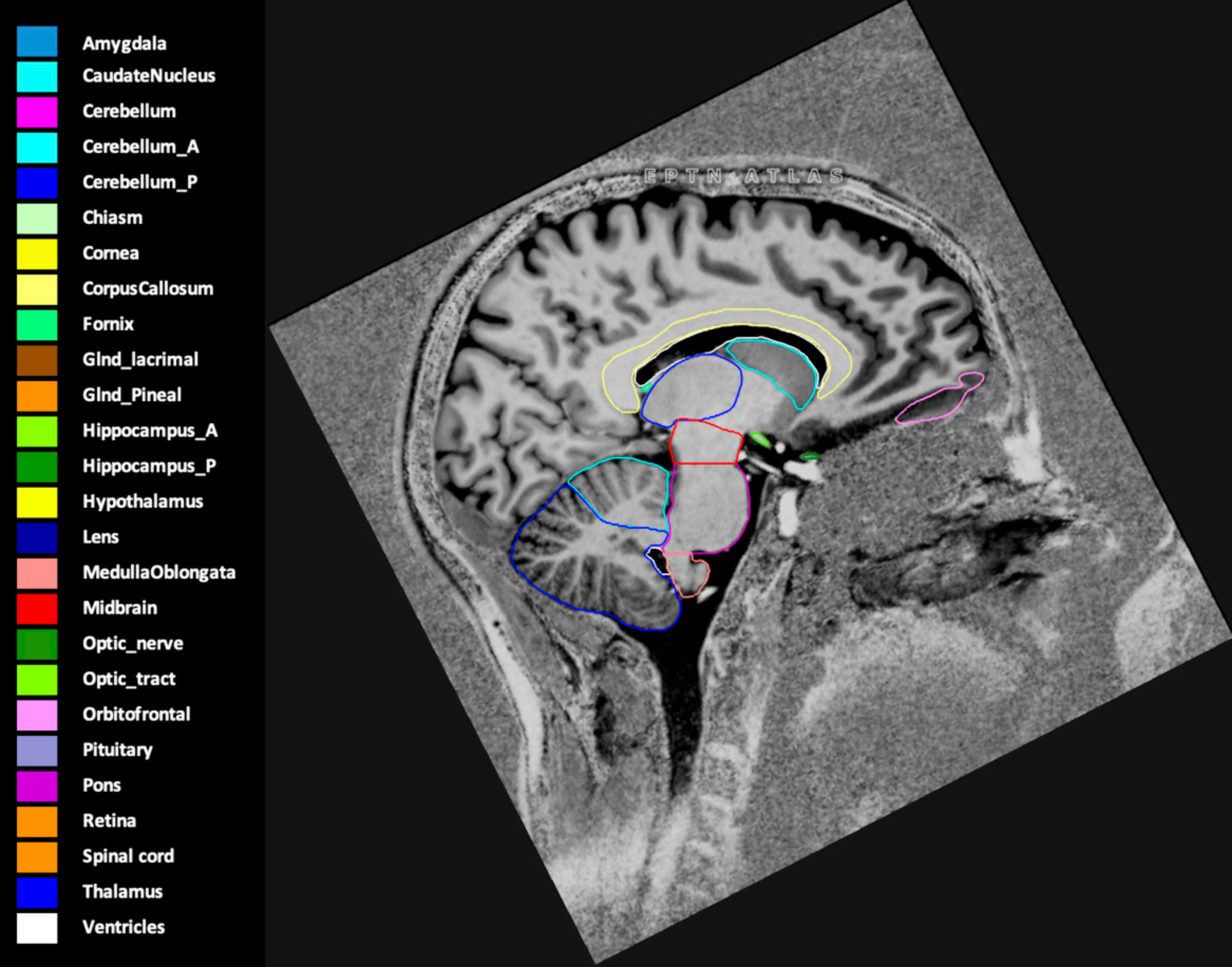

EPTN ATLAS
Amygdala
CaudateNucleus
Cerebellum
Cerebellum_A
Cerebellum_P
Chiasm
Cornea
CorpusCallosum
Fornix
Glnd_lacrimal
Glnd_Pineal
Hippocampus_A
Hippocampus_P
Hypothalamus
Lens
MedullaOblongata
Midbrain
Optic_nerve
Optic_tract
Orbitofrontal
Pituitary
Pons
Retina
Spinal cord
Thalamus
Ventricles


EPTN ATLAS
Amygdala
CaudateNucleus
Cerebellum
Cerebellum_A
Cerebellum_P
Chiasm
Cornea
CorpusCallosum
Fornix
Glnd_lacrimal
Glnd_Pineal
Hippocampus_A
Hippocampus_P
Hypothalamus
Lens
MedullaOblongata
Midbrain
Optic_nerve
Optic_tract
Orbitofrontal
Pituitary
Pons
Retina
Spinal cord
Thalamus
Ventricles

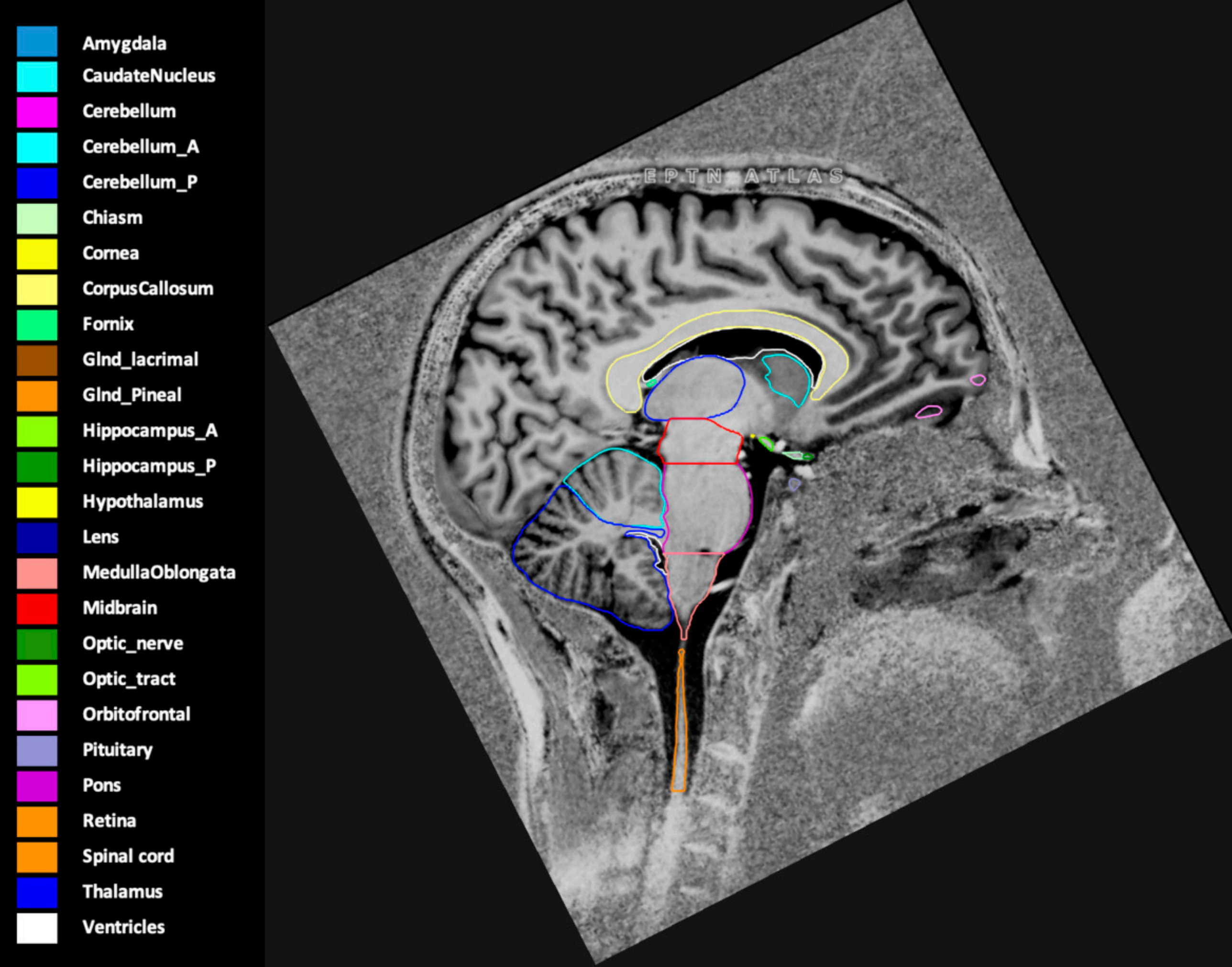

Amygdala
CaudateNucleus
Cerebellum
Cerebellum_A
Cerebellum_P
Chiasm
Cornea
CorpusCallosum
Fornix
Glnd_lacrimal
Glnd_Pineal
Hippocampus_A
Hippocampus_P
Hypothalamus
Lens
MedullaOblongata
Midbrain
Optic_nerve
Optic_tract
Orbitofrontal
Pituitary
Pons
Retina
Spinal cord
Thalamus
Ventricles
EPTN ATLAS


Amygdala
CaudateNucleus
Cerebellum
Cerebellum_A
Cerebellum_P
Chiasm
Cornea
CorpusCallosum
Fornix
Glnd_lacrimal
Glnd_Pineal
Hippocampus_A
Hippocampus_P
Hypothalamus
Lens
MedullaOblongata
Midbrain
Optic_nerve
Optic_tract
Orbitofrontal
Pituitary
Pons
Retina
Spinal cord
Thalamus
Ventricles
EPTN ATLAS

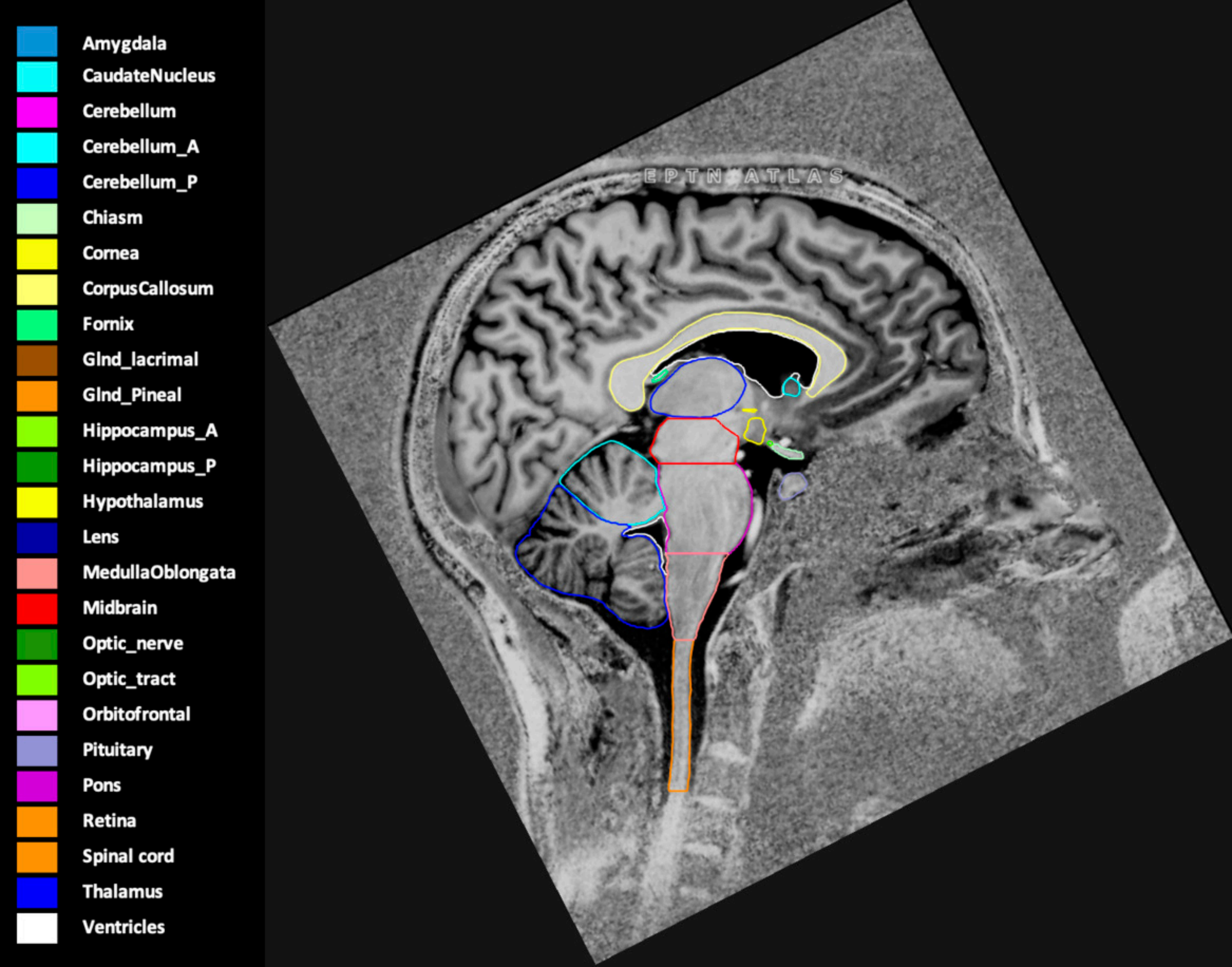

EPTN ATLAS
Amygdala
CaudateNucleus
Cerebellum
Cerebellum_A
Cerebellum_P
Chiasm
Cornea
CorpusCallosum
Fornix
Glnd_lacrimal
Glnd_Pineal
Hippocampus_A
Hippocampus_P
Hypothalamus
Lens
MedullaOblongata
Midbrain
Optic_nerve
Optic_tract
Orbitofrontal
Pituitary
Pons
Retina
Spinal cord
Thalamus
Ventricles

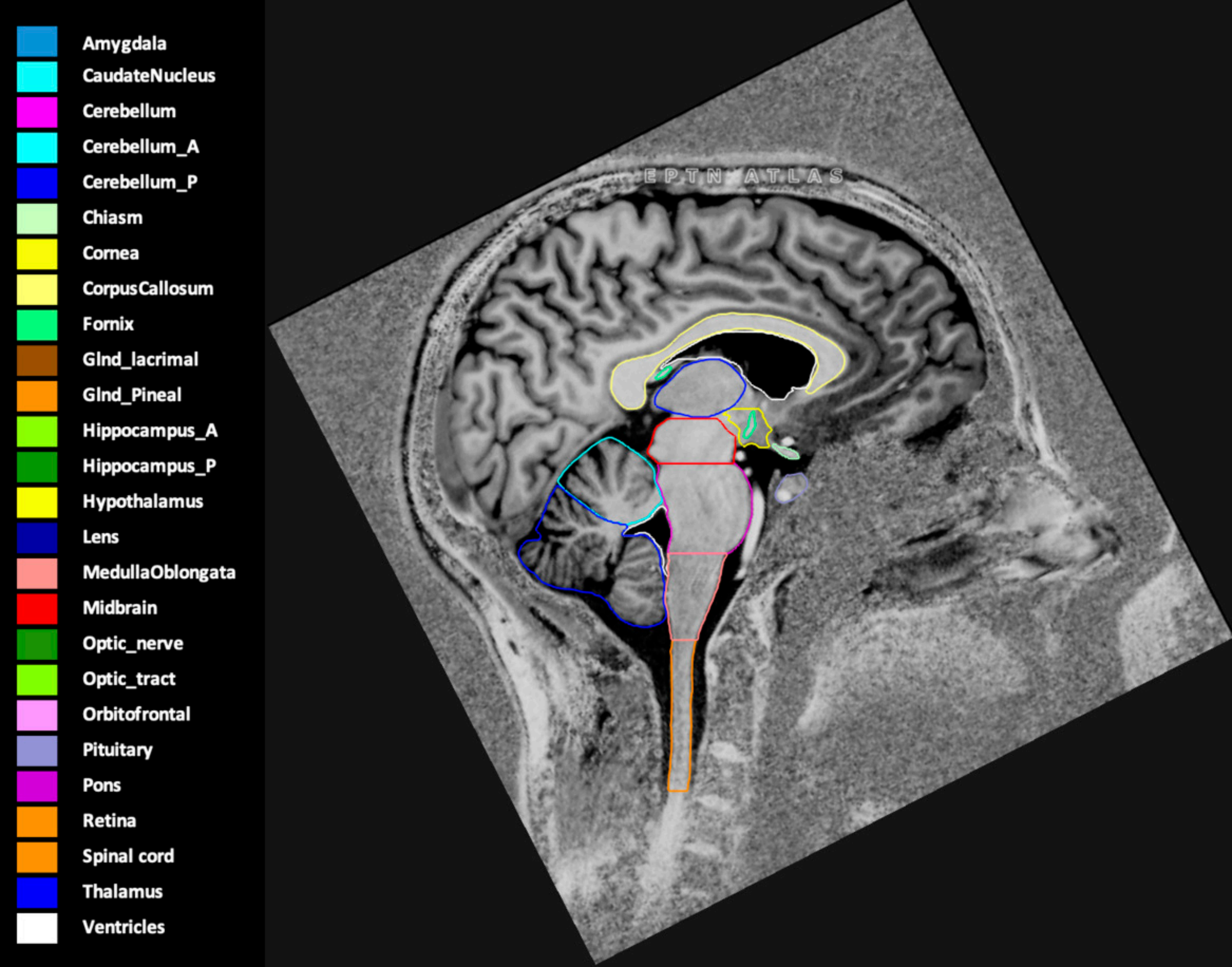

EPTN ATLAS
Amygdala
CaudateNucleus
Cerebellum
Cerebellum_A
Cerebellum_P
Chiasm
Cornea
CorpusCallosum
Fornix
Glnd_lacrimal
Glnd_Pineal
Hippocampus_A
Hippocampus_P
Hypothalamus
Lens
MedullaOblongata
Midbrain
Optic_nerve
Optic_tract
Orbitofrontal
Pituitary
Pons
Retina
Spinal cord
Thalamus
Ventricles

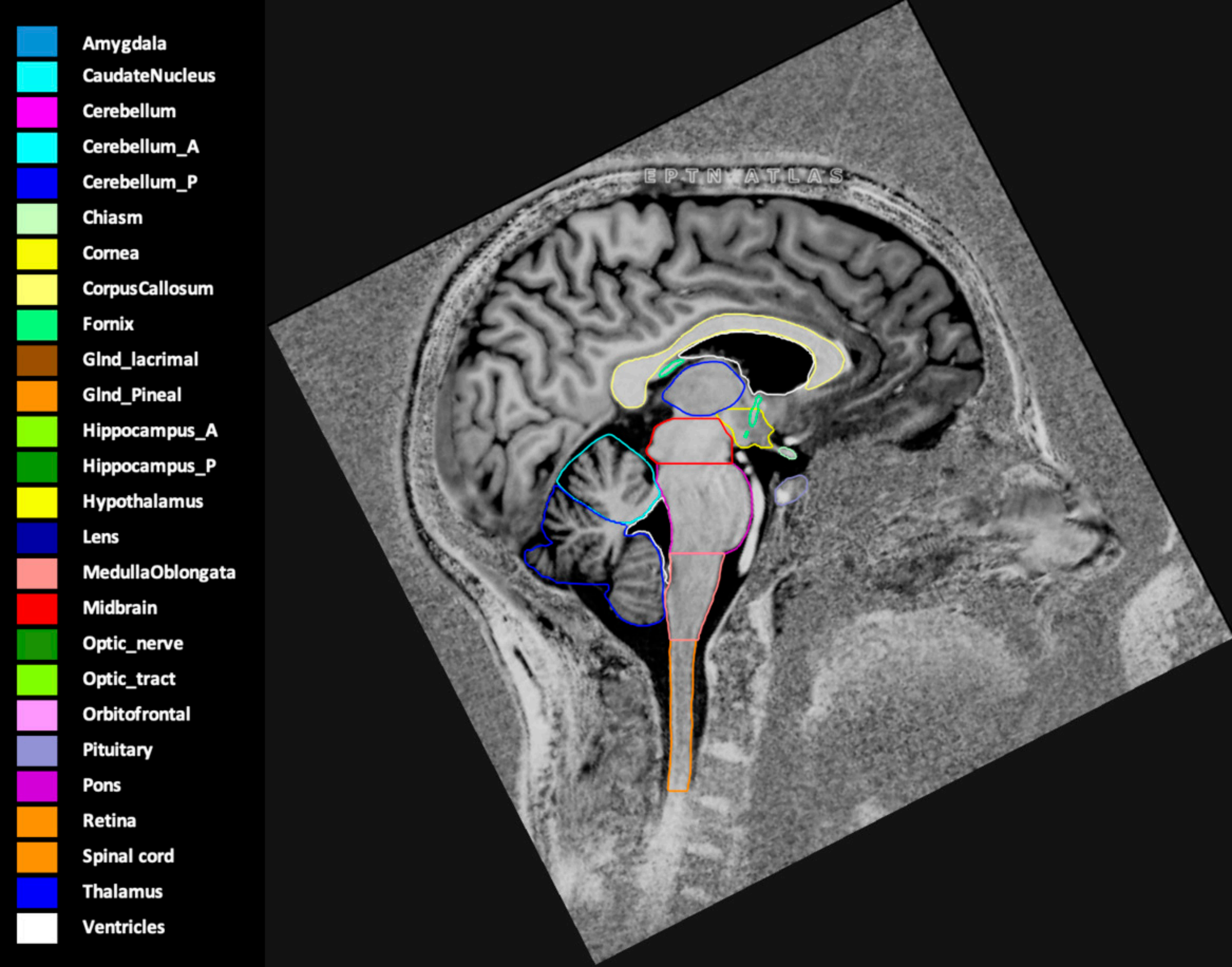

Amygdala
CaudateNucleus
Cerebellum
Cerebellum_A
Cerebellum_P
Chiasm
Cornea
CorpusCallosum
Fornix
Glnd_lacrimal
Glnd_Pineal
Hippocampus_A
Hippocampus_P
Hypothalamus
Lens
MedullaOblongata
Midbrain
Optic_nerve
Optic_tract
Orbitofrontal
Pituitary
Pons
Retina
Spinal cord
Thalamus
Ventricles
EPTN ATLAS

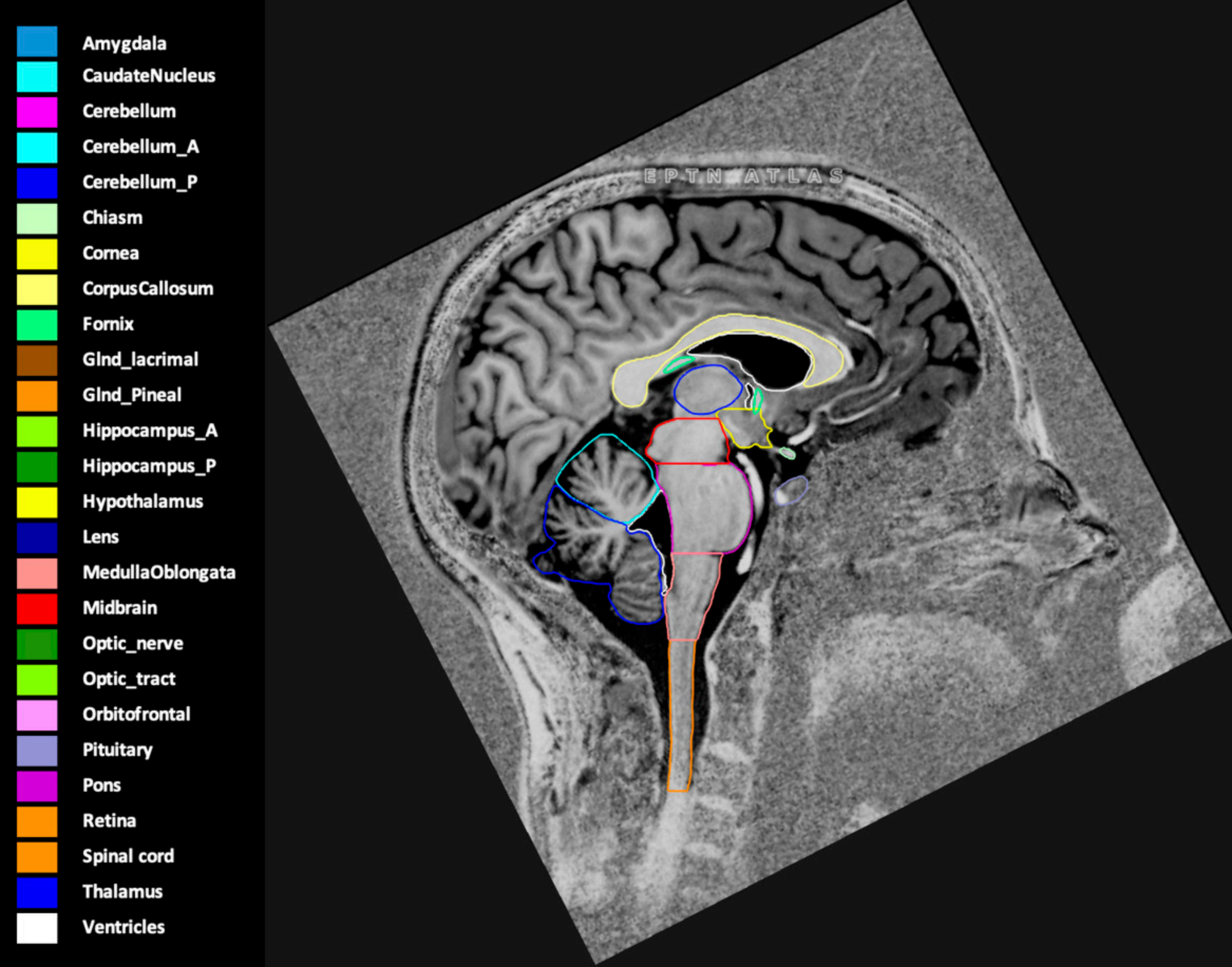

EPTN ATLAS
Amygdala
CaudateNucleus
Cerebellum
Cerebellum_A
Cerebellum_P
Chiasm
Cornea
CorpusCallosum
Fornix
Glnd_lacrimal
Glnd_Pineal
Hippocampus_A
Hippocampus_P
Hypothalamus
Lens
MedullaOblongata
Midbrain
Optic_nerve
Optic_tract
Orbitofrontal
Pituitary
Pons
Retina
Spinal cord
Thalamus
Ventricles

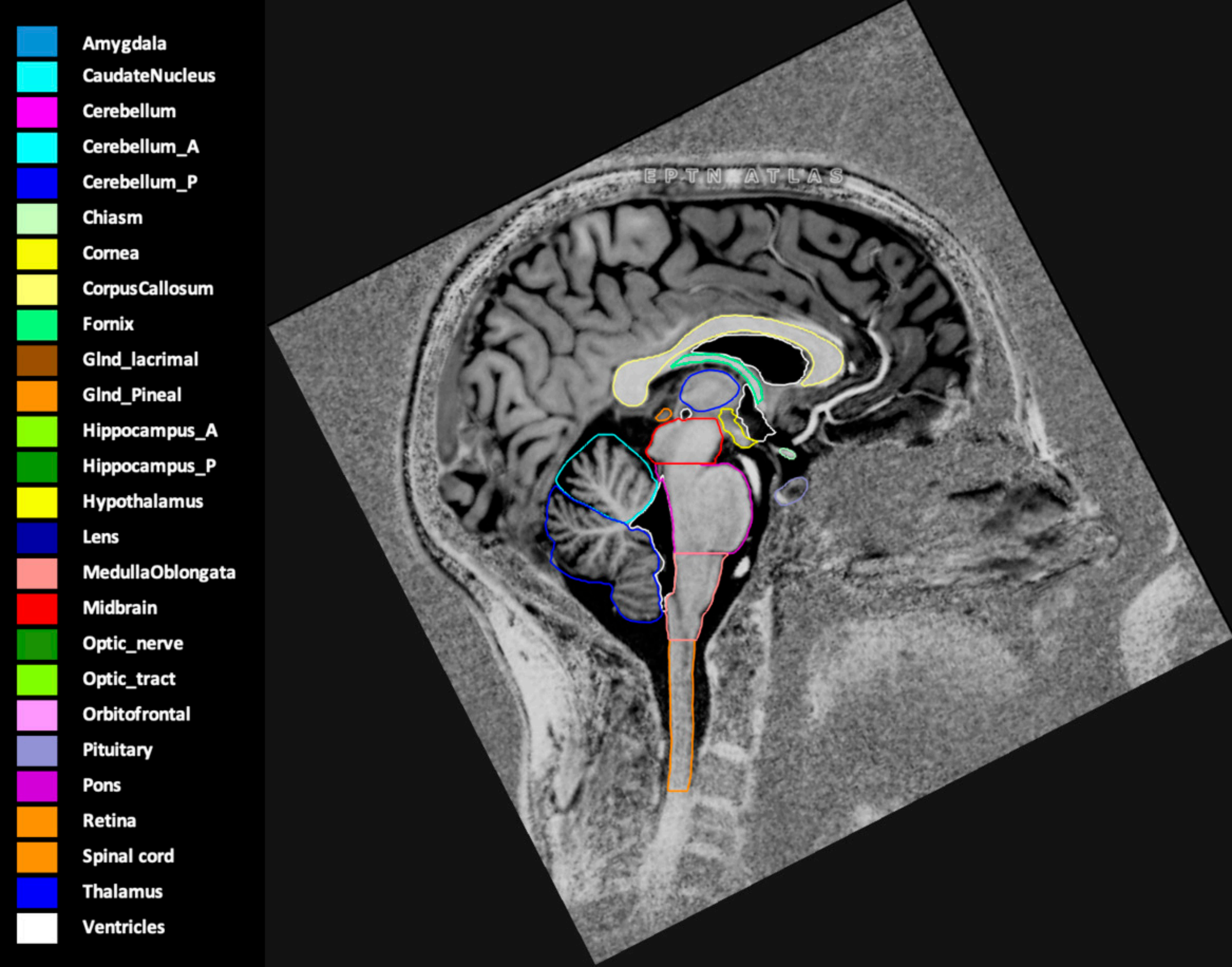

EPTN ATLAS
Amygdala
CaudateNucleus
Cerebellum
Cerebellum_A
Cerebellum_P
Chiasm
Cornea
CorpusCallosum
Fornix
Glnd_lacrimal
Glnd_Pineal
Hippocampus_A
Hippocampus_P
Hypothalamus
Lens
MedullaOblongata
Midbrain
Optic_nerve
Optic_tract
Orbitofrontal
Pituitary
Pons
Retina
Spinal cord
Thalamus
Ventricles

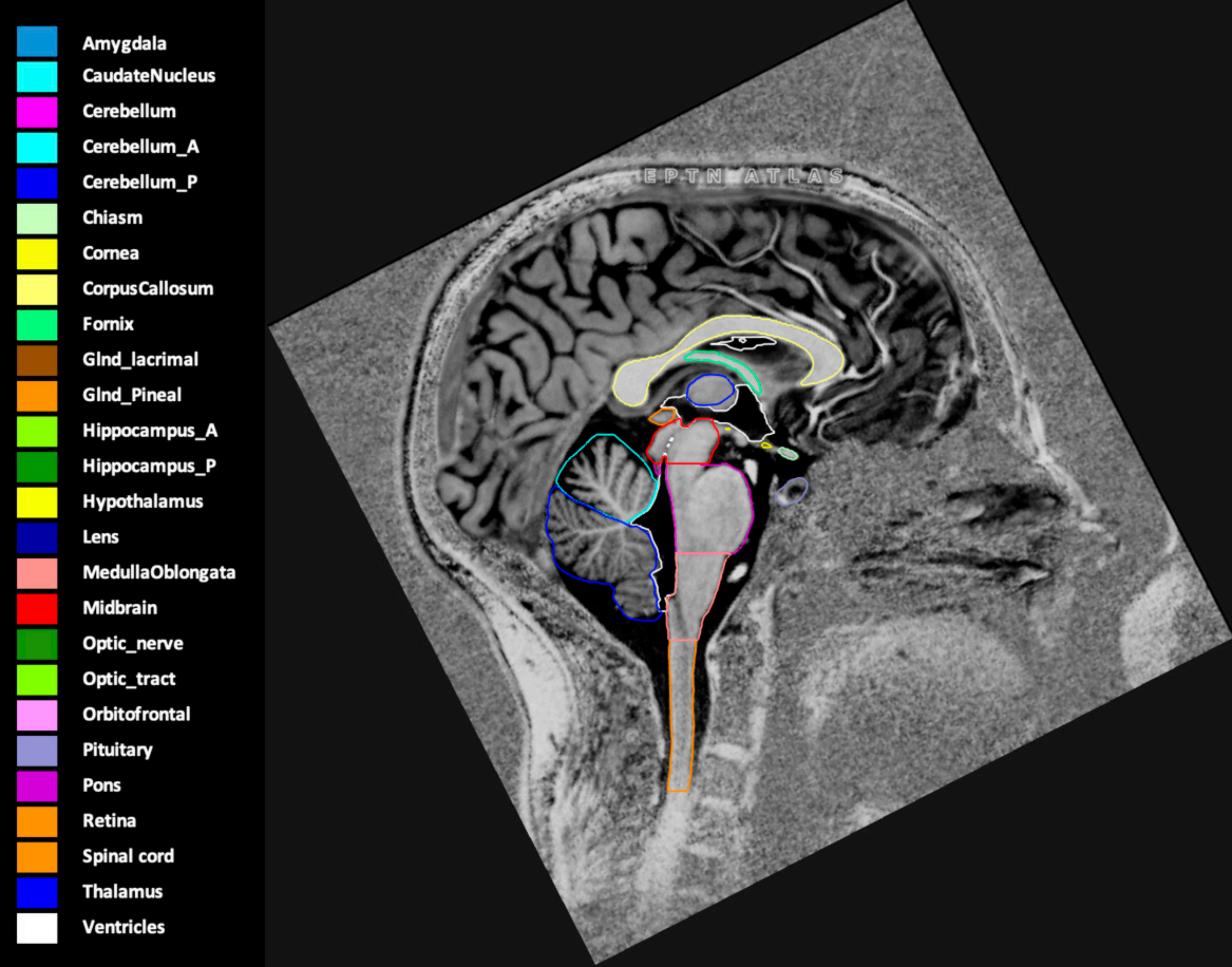

Amygdala
CaudateNucleus
Cerebellum
Cerebellum_A
Cerebellum_P
Chiasm
Cornea
CorpusCallosum
Fornix
Glnd_lacrimal
Glnd_Pineal
Hippocampus_A
Hippocampus_P
Hypothalamus
Lens
MedullaOblongata
Midbrain
Optic_nerve
Optic_tract
Orbitofrontal
Pituitary
Pons
Retina
Spinal cord
Thalamus
Ventricles
EPTN ATLAS

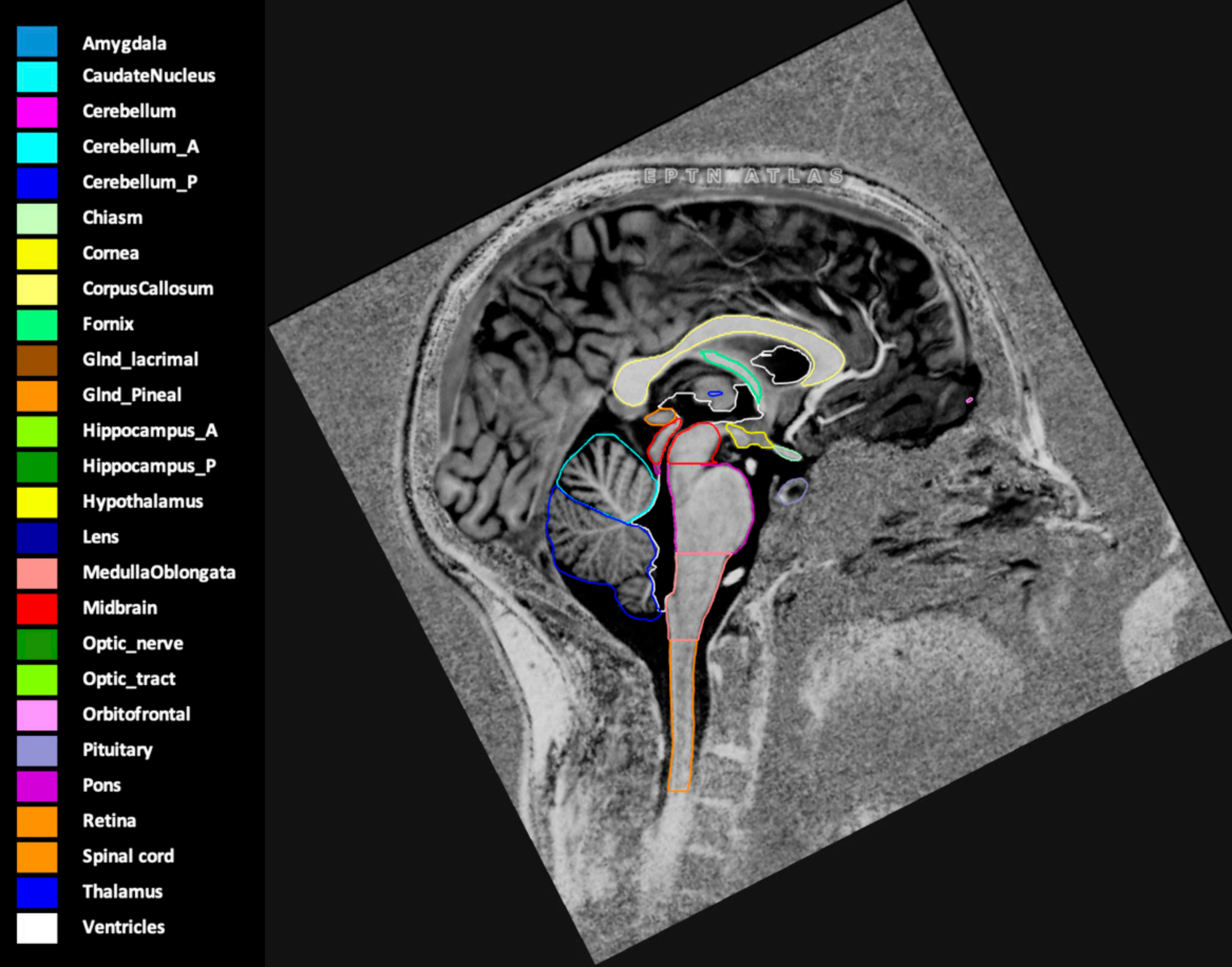

EPTN ATLAS
Amygdala
CaudateNucleus
Cerebellum
Cerebellum_A
Cerebellum_P
Chiasm
Cornea
CorpusCallosum
Fornix
Glnd_lacrimal
Glnd_Pineal
Hippocampus_A
Hippocampus_P
Hypothalamus
Lens
MedullaOblongata
Midbrain
Optic_nerve
Optic_tract
Orbitofrontal
Pituitary
Pons
Retina
Spinal cord
Thalamus
Ventricles

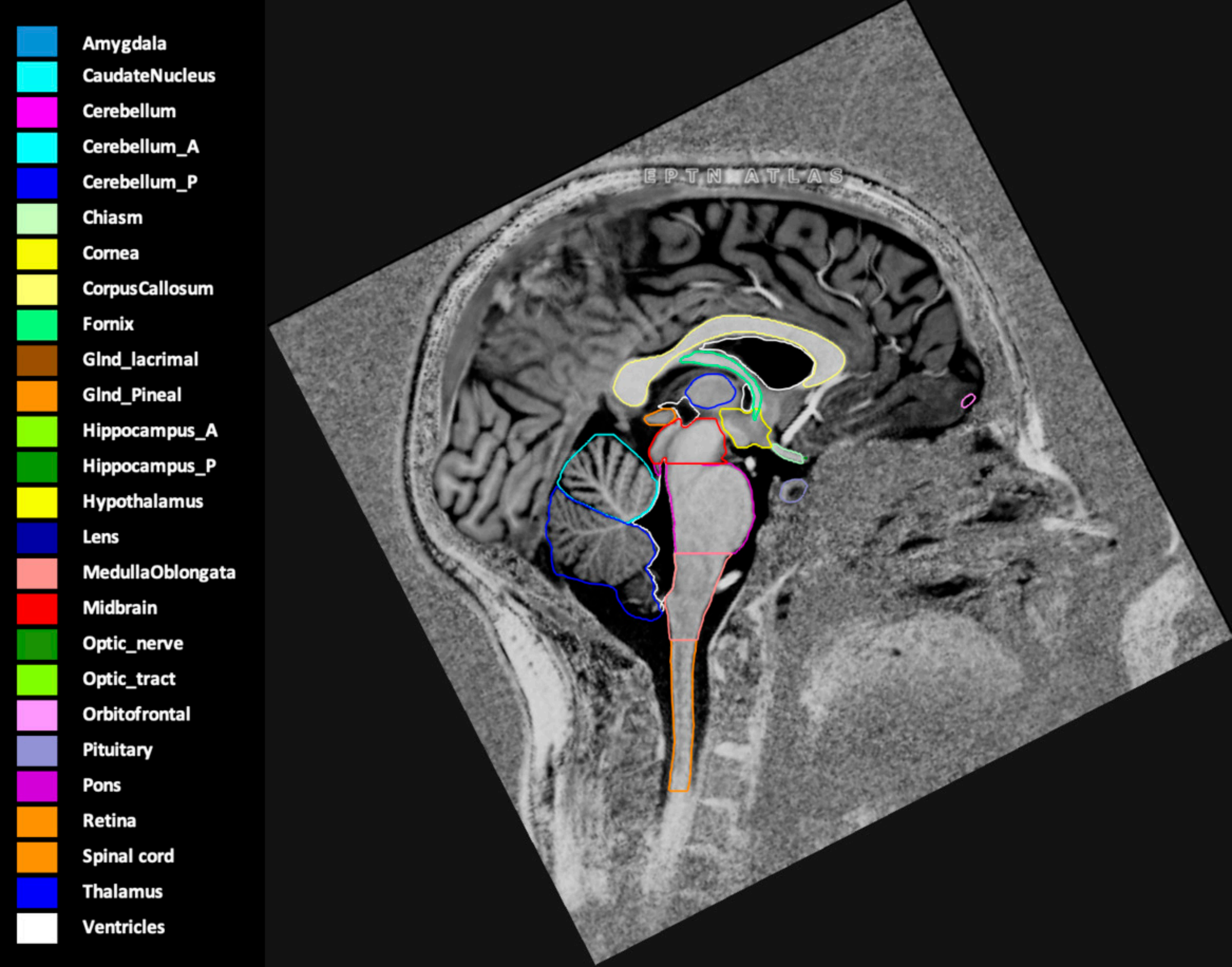

EPTN ATLAS
Amygdala
CaudateNucleus
Cerebellum
Cerebellum_A
Cerebellum_P
Chiasm
Cornea
CorpusCallosum
Fornix
Glnd_lacrimal
Glnd_Pineal
Hippocampus_A
Hippocampus_P
Hypothalamus
Lens
MedullaOblongata
Midbrain
Optic_nerve
Optic_tract
Orbitofrontal
Pituitary
Pons
Retina
Spinal cord
Thalamus
Ventricles

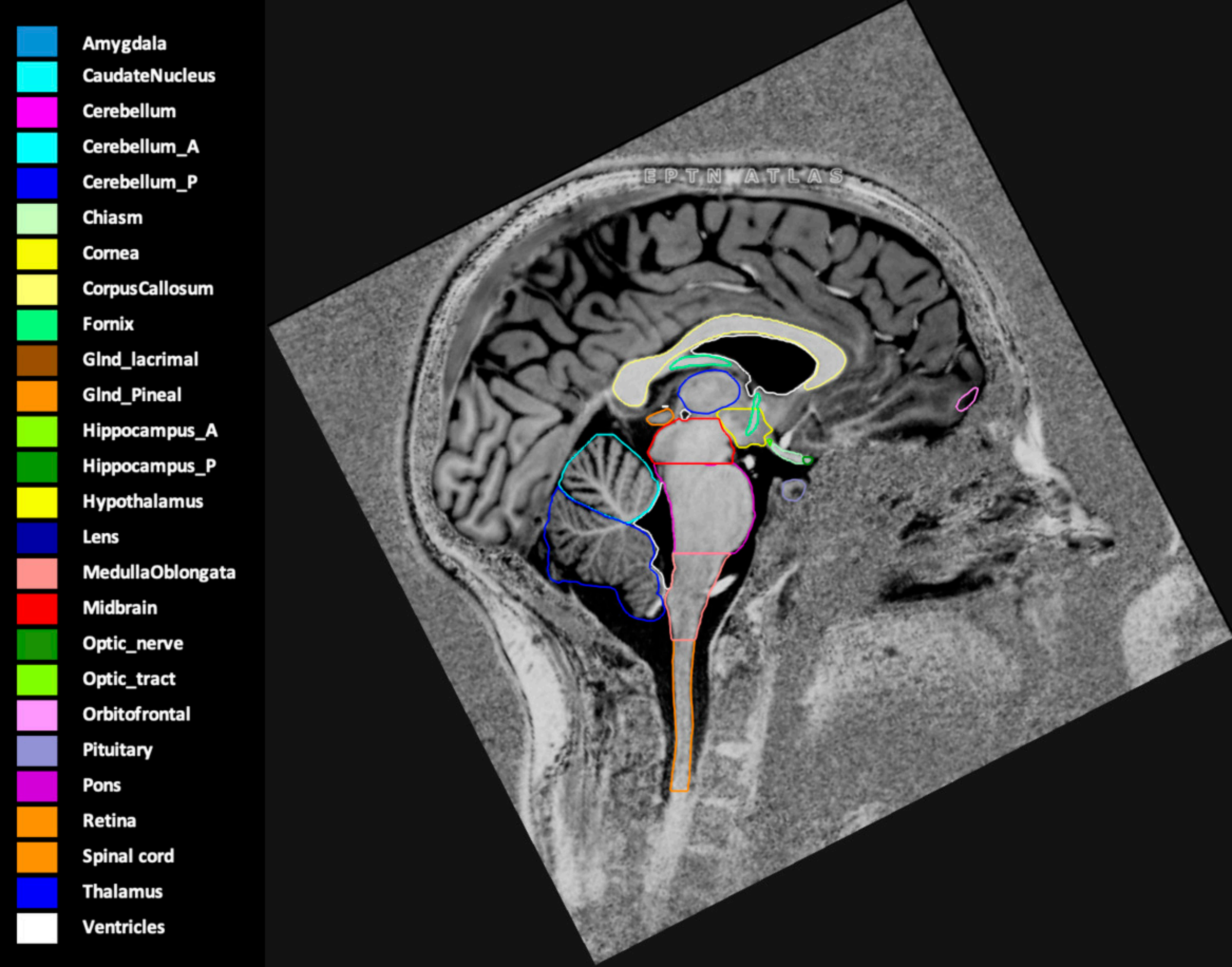

EPTN ATLAS
Amygdala
CaudateNucleus
Cerebellum
Cerebellum_A
Cerebellum_P
Chiasm
Cornea
CorpusCallosum
Fornix
Glnd_lacrimal
Glnd_Pineal
Hippocampus_A
Hippocampus_P
Hypothalamus
Lens
MedullaOblongata
Midbrain
Optic_nerve
Optic_tract
Orbitofrontal
Pituitary
Pons
Retina
Spinal cord
Thalamus
Ventricles


EPTN ATLAS
Amygdala
CaudateNucleus
Cerebellum
Cerebellum_A
Cerebellum_P
Chiasm
Cornea
CorpusCallosum
Fornix
Glnd_lacrimal
Glnd_Pineal
Hippocampus_A
Hippocampus_P
Hypothalamus
Lens
MedullaOblongata
Midbrain
Optic_nerve
Optic_tract
Orbitofrontal
Pituitary
Pons
Retina
Spinal cord
Thalamus
Ventricles


EPTN ATLAS
Amygdala
CaudateNucleus
Cerebellum
Cerebellum_A
Cerebellum_P
Chiasm
Cornea
CorpusCallosum
Fornix
Glnd_lacrimal
Glnd_Pineal
Hippocampus_A
Hippocampus_P
Hypothalamus
Lens
MedullaOblongata
Midbrain
Optic_nerve
Optic_tract
Orbitofrontal
Pituitary
Pons
Retina
Spinal cord
Thalamus
Ventricles


EPTN ATLAS
Amygdala
CaudateNucleus
Cerebellum
Cerebellum_A
Cerebellum_P
Chiasm
Cornea
CorpusCallosum
Fornix
Glnd_lacrimal
Glnd_Pineal
Hippocampus_A
Hippocampus_P
Hypothalamus
Lens
MedullaOblongata
Midbrain
Optic_nerve
Optic_tract
Orbitofrontal
Pituitary
Pons
Retina
Spinal cord
Thalamus
Ventricles

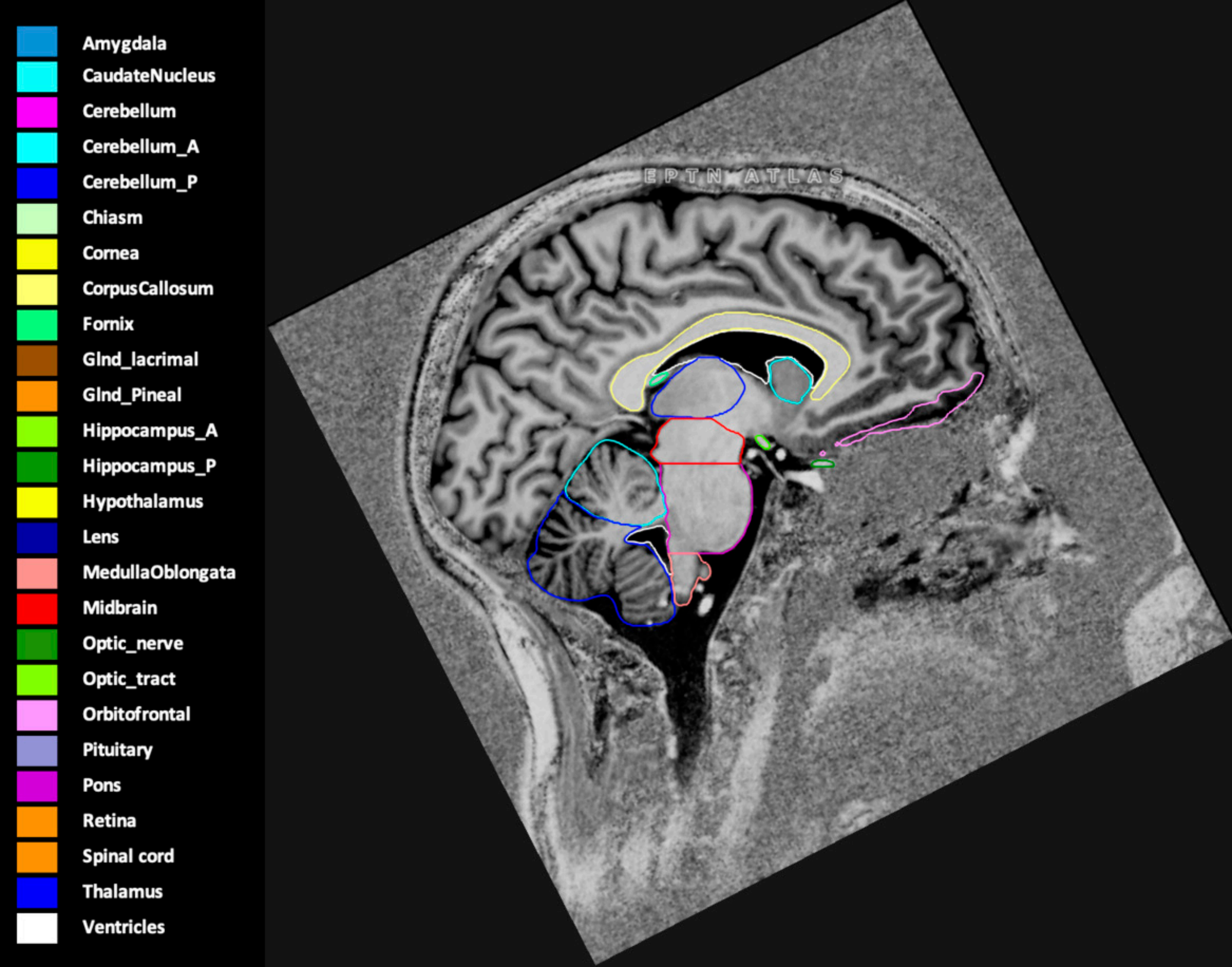

EPTN ATLAS
Amygdala
CaudateNucleus
Cerebellum
Cerebellum_A
Cerebellum_P
Chiasm
Cornea
CorpusCallosum
Fornix
Glnd_lacrimal
Glnd_Pineal
Hippocampus_A
Hippocampus_P
Hypothalamus
Lens
MedullaOblongata
Midbrain
Optic_nerve
Optic_tract
Orbitofrontal
Pituitary
Pons
Retina
Spinal cord
Thalamus
Ventricles


EPTN ATLAS
Amygdala
CaudateNucleus
Cerebellum
Cerebellum_A
Cerebellum_P
Chiasm
Cornea
CorpusCallosum
Fornix
Glnd_lacrimal
Glnd_Pineal
Hippocampus_A
Hippocampus_P
Hypothalamus
Lens
MedullaOblongata
Midbrain
Optic_nerve
Optic_tract
Orbitofrontal
Pituitary
Pons
Retina
Spinal cord
Thalamus
Ventricles


EPTN ATLAS
Amygdala
CaudateNucleus
Cerebellum
Cerebellum_A
Cerebellum_P
Chiasm
Cornea
CorpusCallosum
Fornix
Glnd_lacrimal
Glnd_Pineal
Hippocampus_A
Hippocampus_P
Hypothalamus
Lens
MedullaOblongata
Midbrain
Optic_nerve
Optic_tract
Orbitofrontal
Pituitary
Pons
Retina
Spinal cord
Thalamus
Ventricles


EPTN ATLAS
Amygdala
CaudateNucleus
Cerebellum
Cerebellum_A
Cerebellum_P
Chiasm
Cornea
CorpusCallosum
Fornix
Glnd_lacrimal
Glnd_Pineal
Hippocampus_A
Hippocampus_P
Hypothalamus
Lens
MedullaOblongata
Midbrain
Optic_nerve
Optic_tract
Orbitofrontal
Pituitary
Pons
Retina
Spinal cord
Thalamus
Ventricles

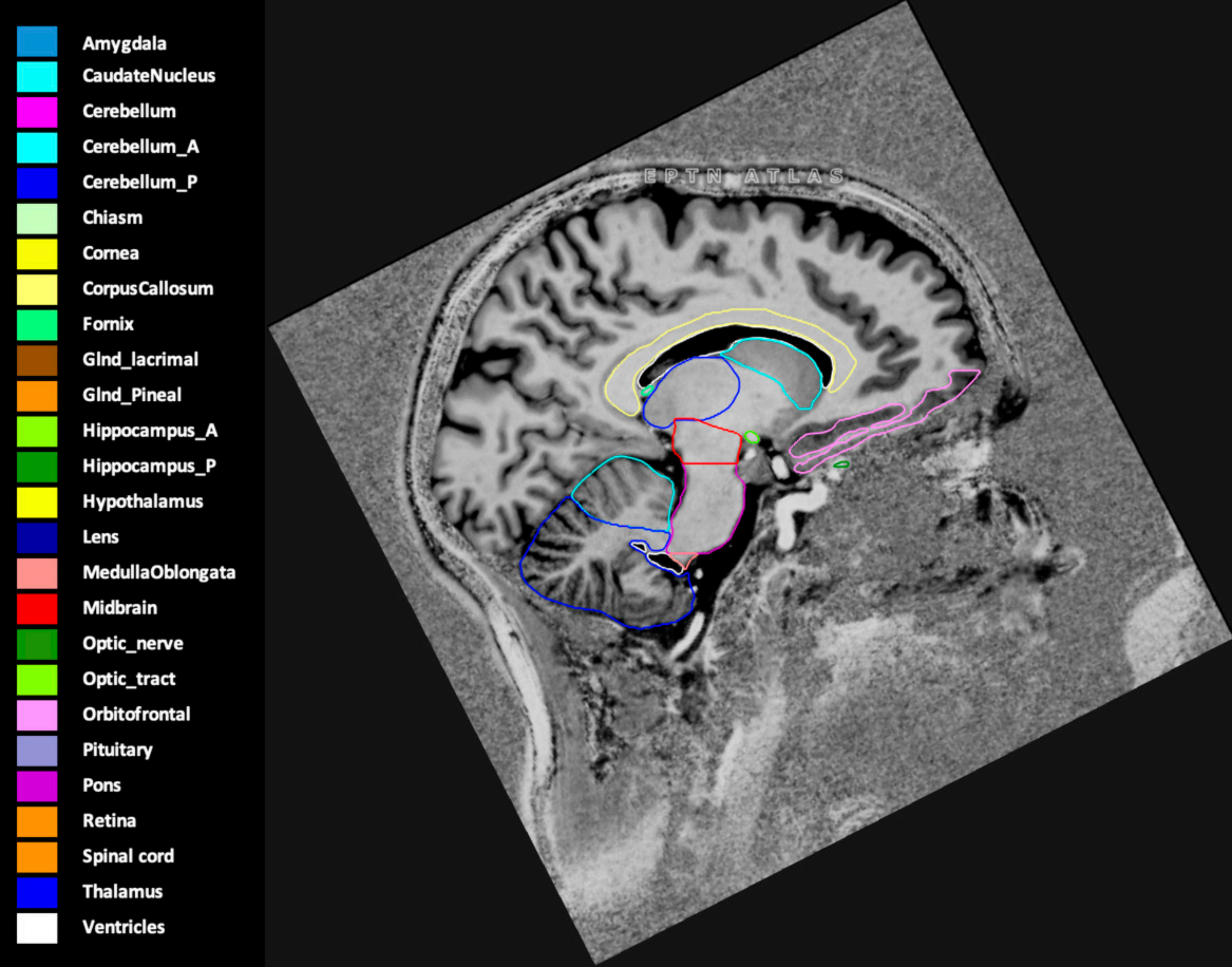

EPTN ATLAS
Amygdala
CaudateNucleus
Cerebellum
Cerebellum_A
Cerebellum_P
Chiasm
Cornea
CorpusCallosum
Fornix
Glnd_lacrimal
Glnd_Pineal
Hippocampus_A
Hippocampus_P
Hypothalamus
Lens
MedullaOblongata
Midbrain
Optic_nerve
Optic_tract
Orbitofrontal
Pituitary
Pons
Retina
Spinal cord
Thalamus
Ventricles

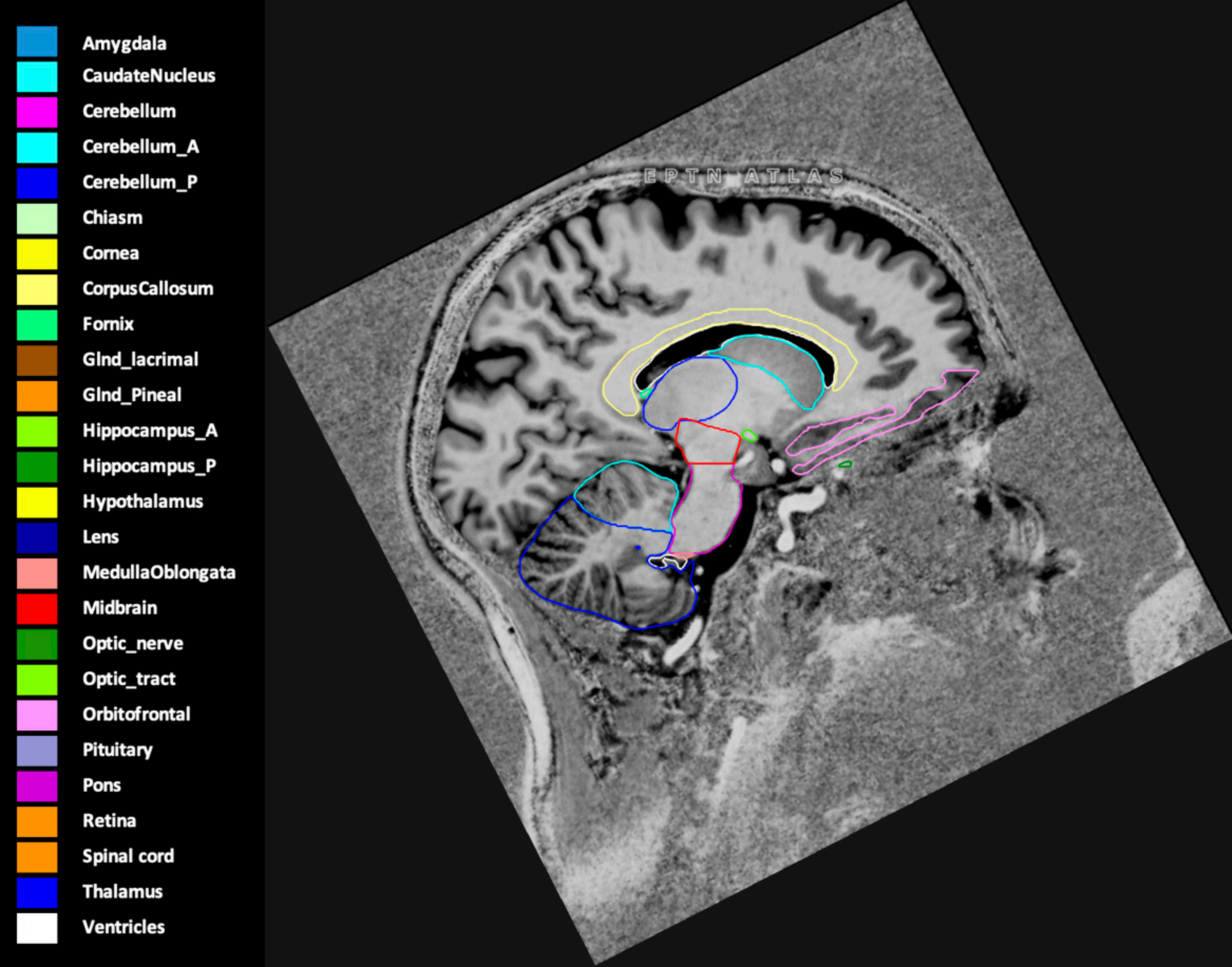

EPTN ATLAS
Amygdala
CaudateNucleus
Cerebellum
Cerebellum_A
Cerebellum_P
Chiasm
Cornea
CorpusCallosum
Fornix
Glnd_lacrimal
Glnd_Pineal
Hippocampus_A
Hippocampus_P
Hypothalamus
Lens
MedullaOblongata
Midbrain
Optic_nerve
Optic_tract
Orbitofrontal
Pituitary
Pons
Retina
Spinal cord
Thalamus
Ventricles

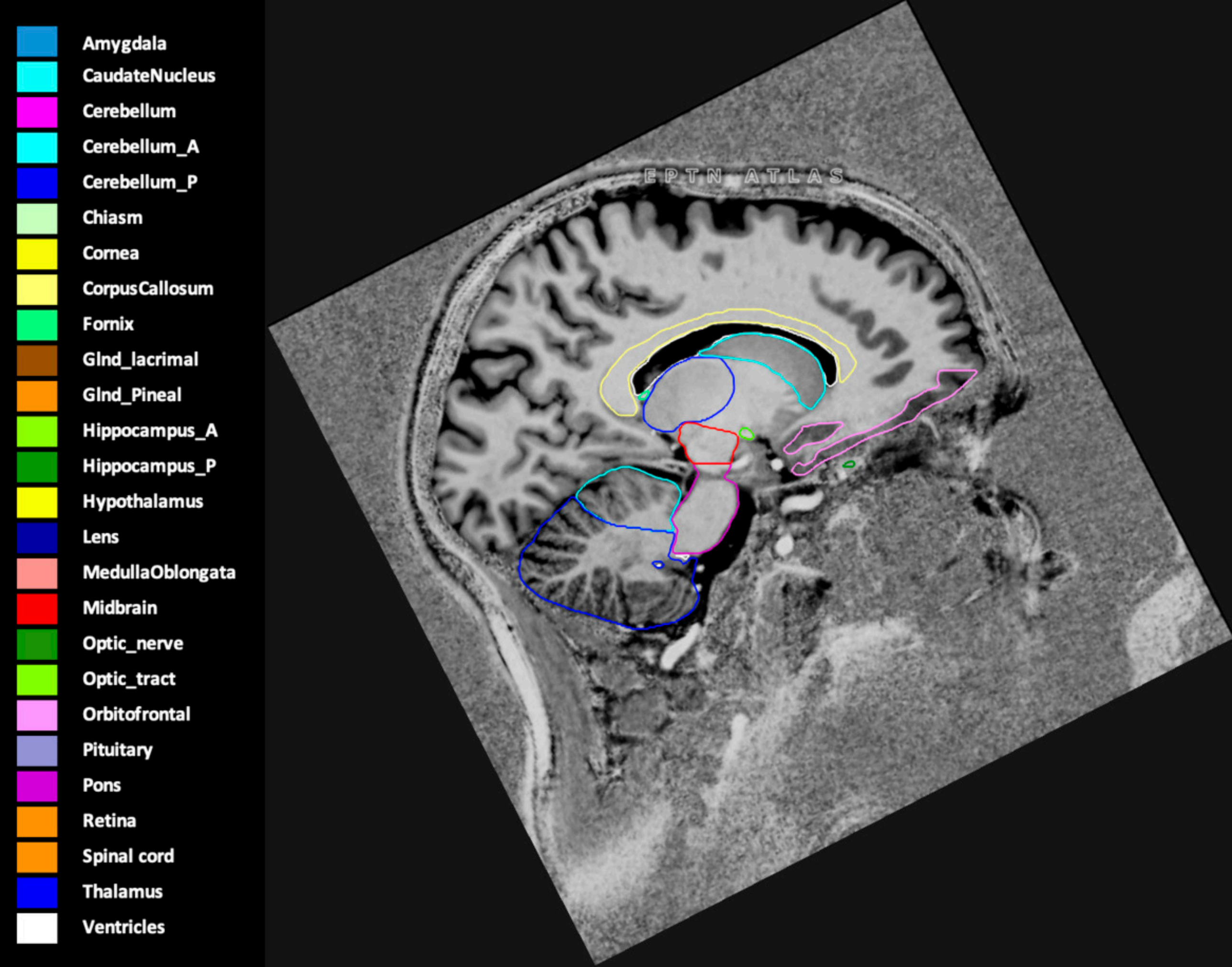

EPTN ATLAS
Amygdala
CaudateNucleus
Cerebellum
Cerebellum_A
Cerebellum_P
Chiasm
Cornea
CorpusCallosum
Fornix
Glnd_lacrimal
Glnd_Pineal
Hippocampus_A
Hippocampus_P
Hypothalamus
Lens
MedullaOblongata
Midbrain
Optic_nerve
Optic_tract
Orbitofrontal
Pituitary
Pons
Retina
Spinal cord
Thalamus
Ventricles

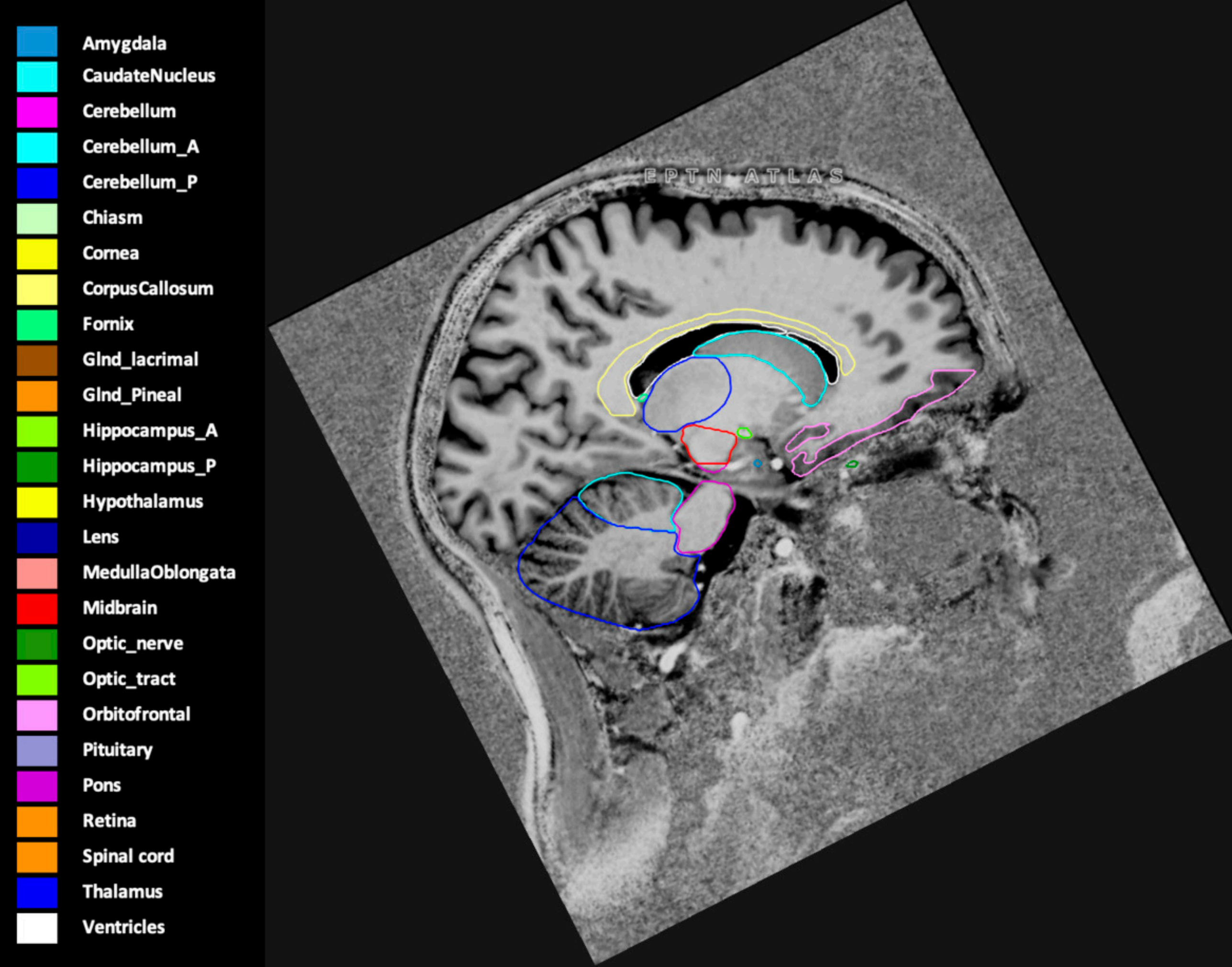

EPTN ATLAS
Amygdala
CaudateNucleus
Cerebellum
Cerebellum_A
Cerebellum_P
Chiasm
Cornea
CorpusCallosum
Fornix
Glnd_lacrimal
Glnd_Pineal
Hippocampus_A
Hippocampus_P
Hypothalamus
Lens
MedullaOblongata
Midbrain
Optic_nerve
Optic_tract
Orbitofrontal
Pituitary
Pons
Retina
Spinal cord
Thalamus
Ventricles

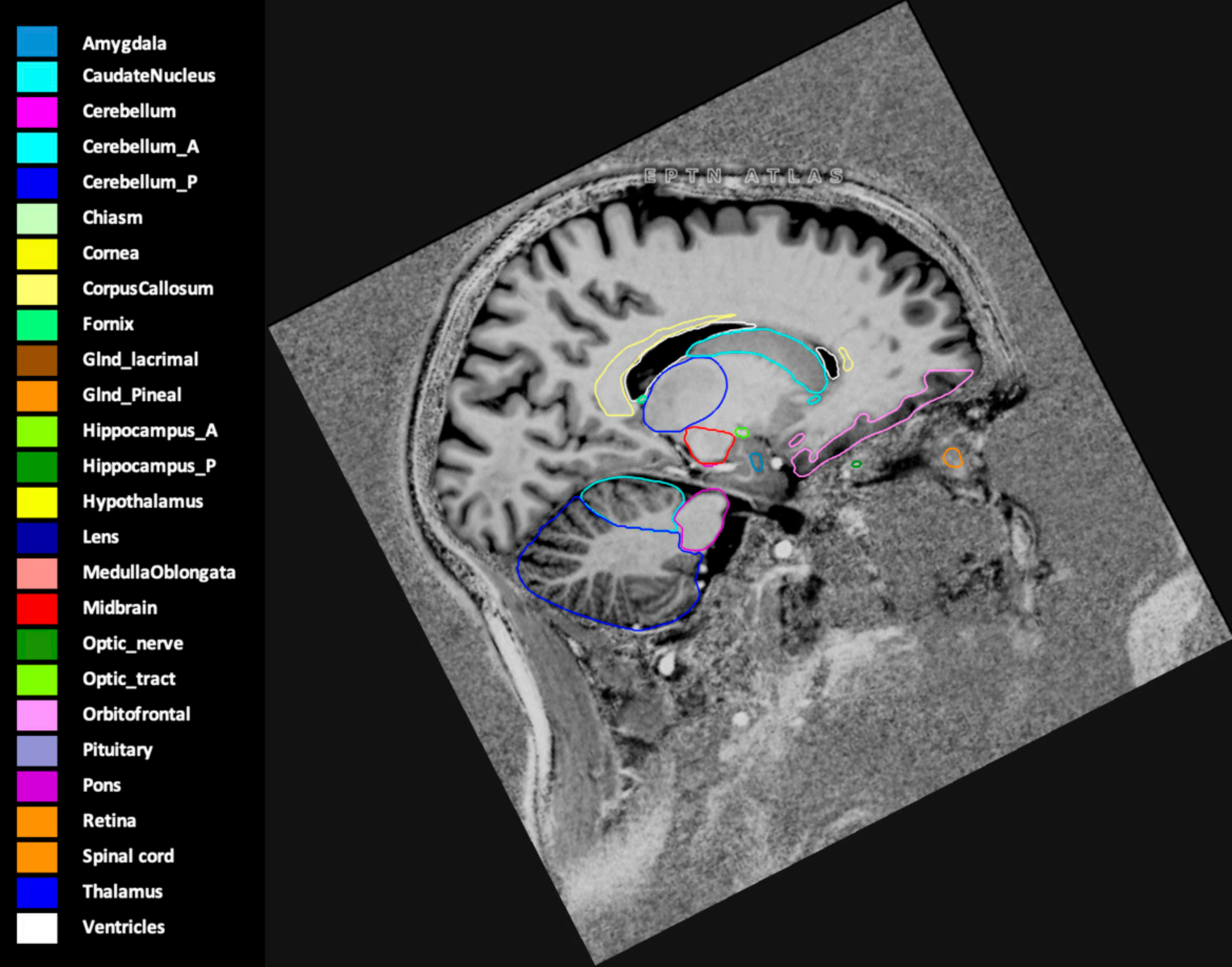

EPTN ATLAS
Amygdala
CaudateNucleus
Cerebellum
Cerebellum_A
Cerebellum_P
Chiasm
Cornea
CorpusCallosum
Fornix
Glnd_lacrimal
Glnd_Pineal
Hippocampus_A
Hippocampus_P
Hypothalamus
Lens
MedullaOblongata
Midbrain
Optic_nerve
Optic_tract
Orbitofrontal
Pituitary
Pons
Retina
Spinal cord
Thalamus
Ventricles

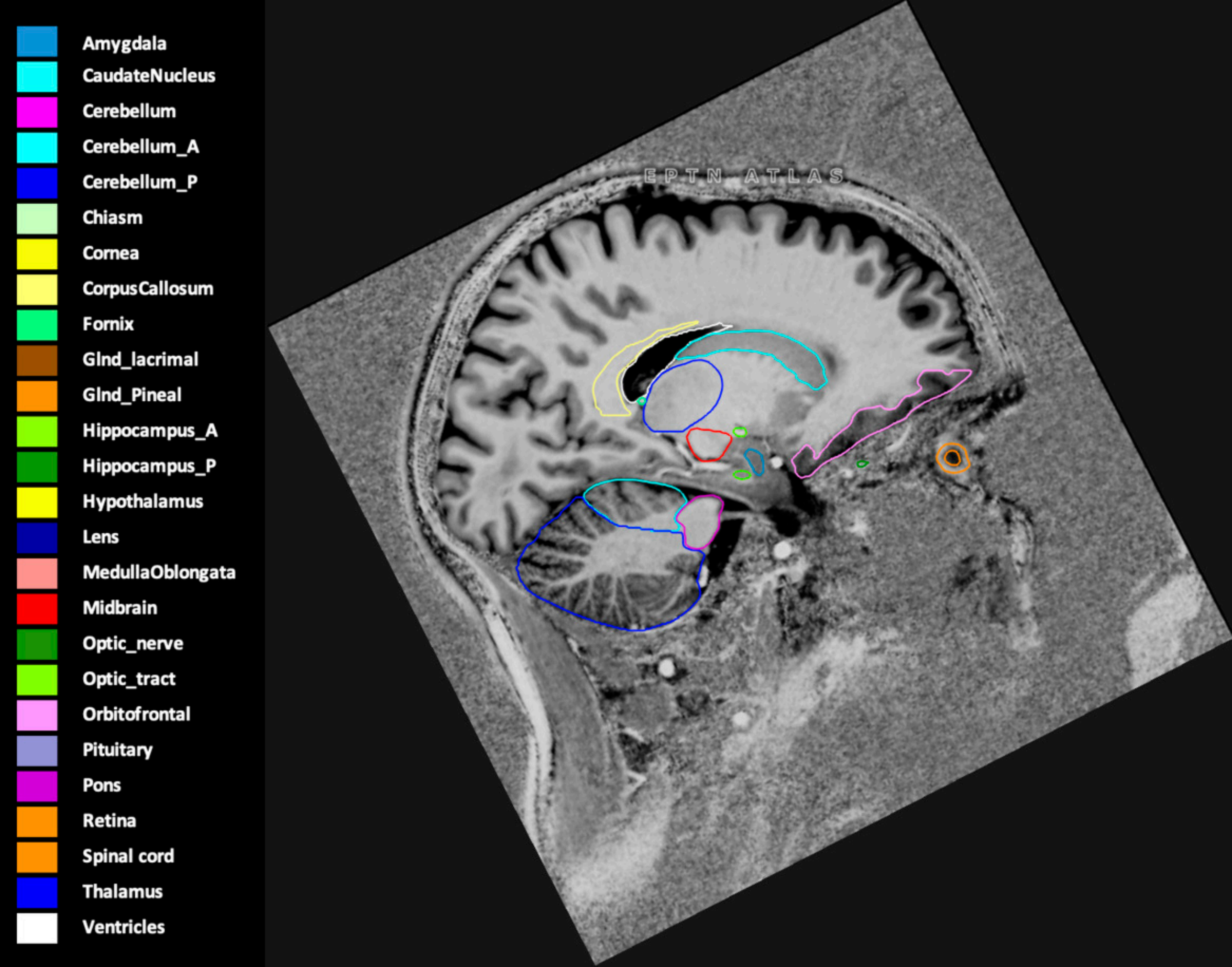

Amygdala
CaudateNucleus
Cerebellum
Cerebellum_A
Cerebellum_P
Chiasm
Cornea
CorpusCallosum
Fornix
Glnd_lacrimal
Glnd_Pineal
Hippocampus_A
Hippocampus_P
Hypothalamus
Lens
MedullaOblongata
Midbrain
Optic_nerve
Optic_tract
Orbitofrontal
Pituitary
Pons
Retina
Spinal cord
Thalamus
Ventricles
EPTN ATLAS


EPTN ATLAS
Amygdala
CaudateNucleus
Cerebellum
Cerebellum_A
Cerebellum_P
Chiasm
Cornea
CorpusCallosum
Fornix
Glnd_lacrimal
Glnd_Pineal
Hippocampus_A
Hippocampus_P
Hypothalamus
Lens
MedullaOblongata
Midbrain
Optic_nerve
Optic_tract
Orbitofrontal
Pituitary
Pons
Retina
Spinal cord
Thalamus
Ventricles

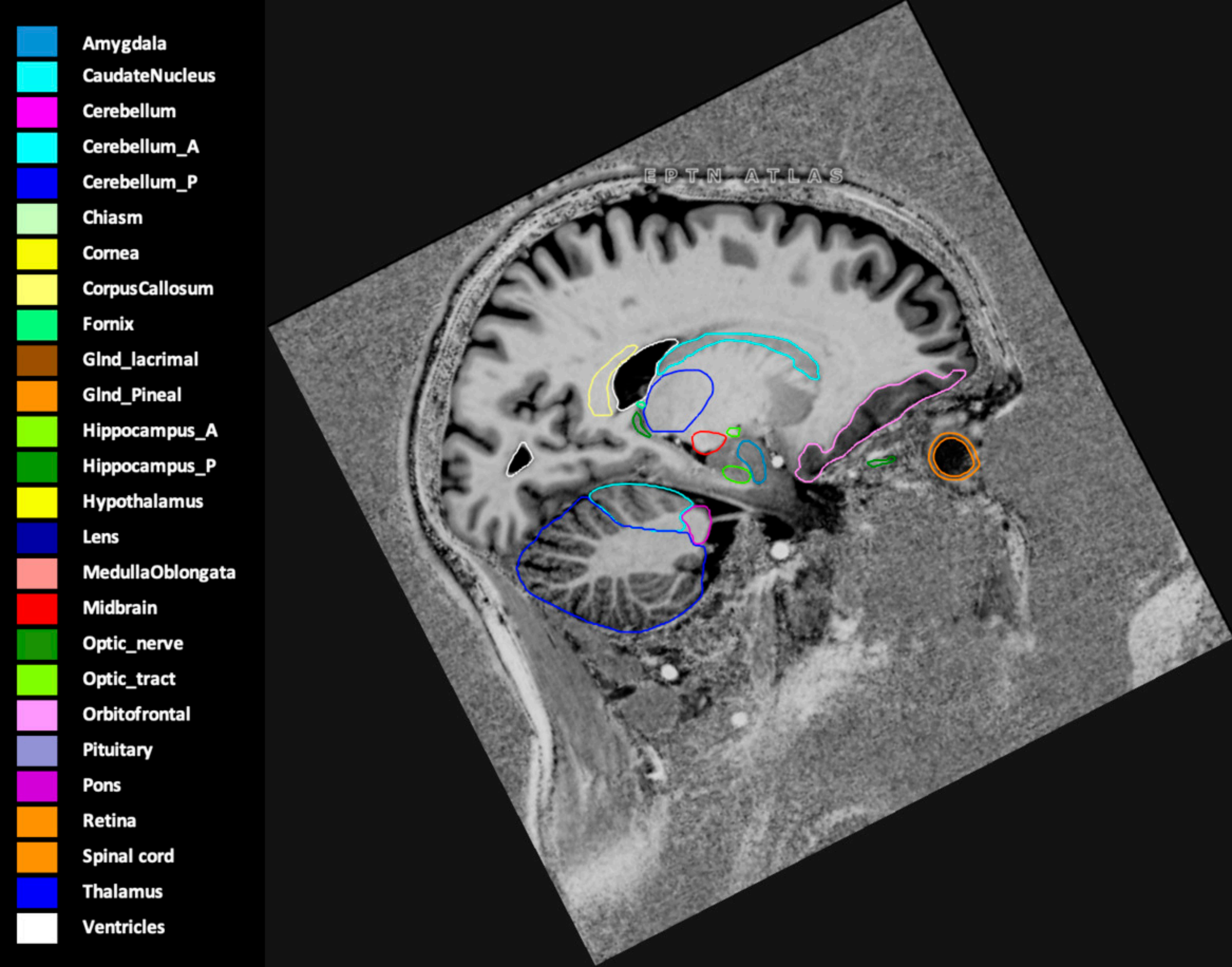

EPTN ATLAS
Amygdala
CaudateNucleus
Cerebellum
Cerebellum_A
Cerebellum_P
Chiasm
Cornea
CorpusCallosum
Fornix
Glnd_lacrimal
Glnd_Pineal
Hippocampus_A
Hippocampus_P
Hypothalamus
Lens
MedullaOblongata
Midbrain
Optic_nerve
Optic_tract
Orbitofrontal
Pituitary
Pons
Retina
Spinal cord
Thalamus
Ventricles

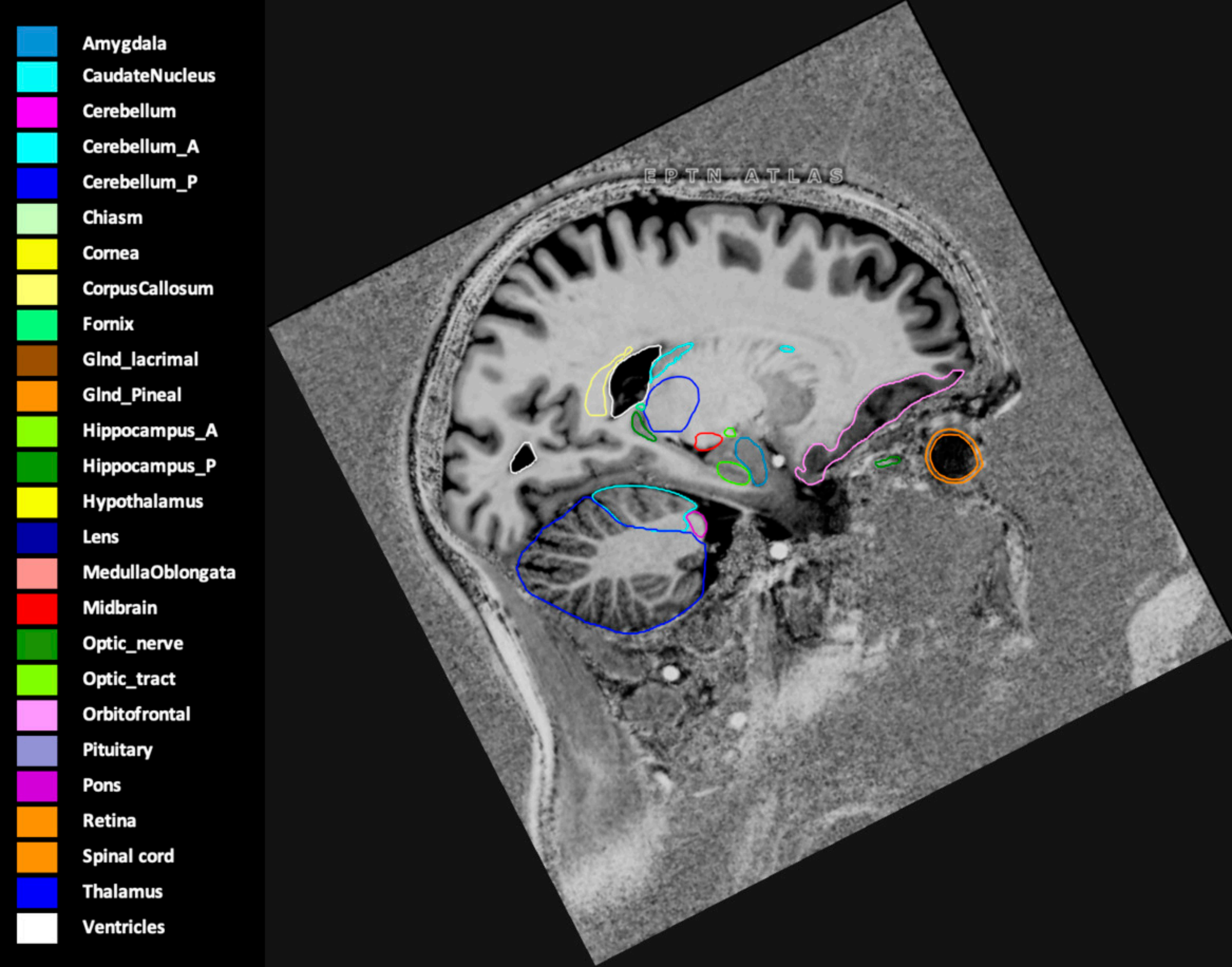

Amygdala
CaudateNucleus
Cerebellum
Cerebellum_A
Cerebellum_P
Chiasm
Cornea
CorpusCallosum
Fornix
Glnd_lacrimal
Glnd_Pineal
Hippocampus_A
Hippocampus_P
Hypothalamus
Lens
MedullaOblongata
Midbrain
Optic_nerve
Optic_tract
Orbitofrontal
Pituitary
Pons
Retina
Spinal cord
Thalamus
Ventricles
EPTN ATLAS

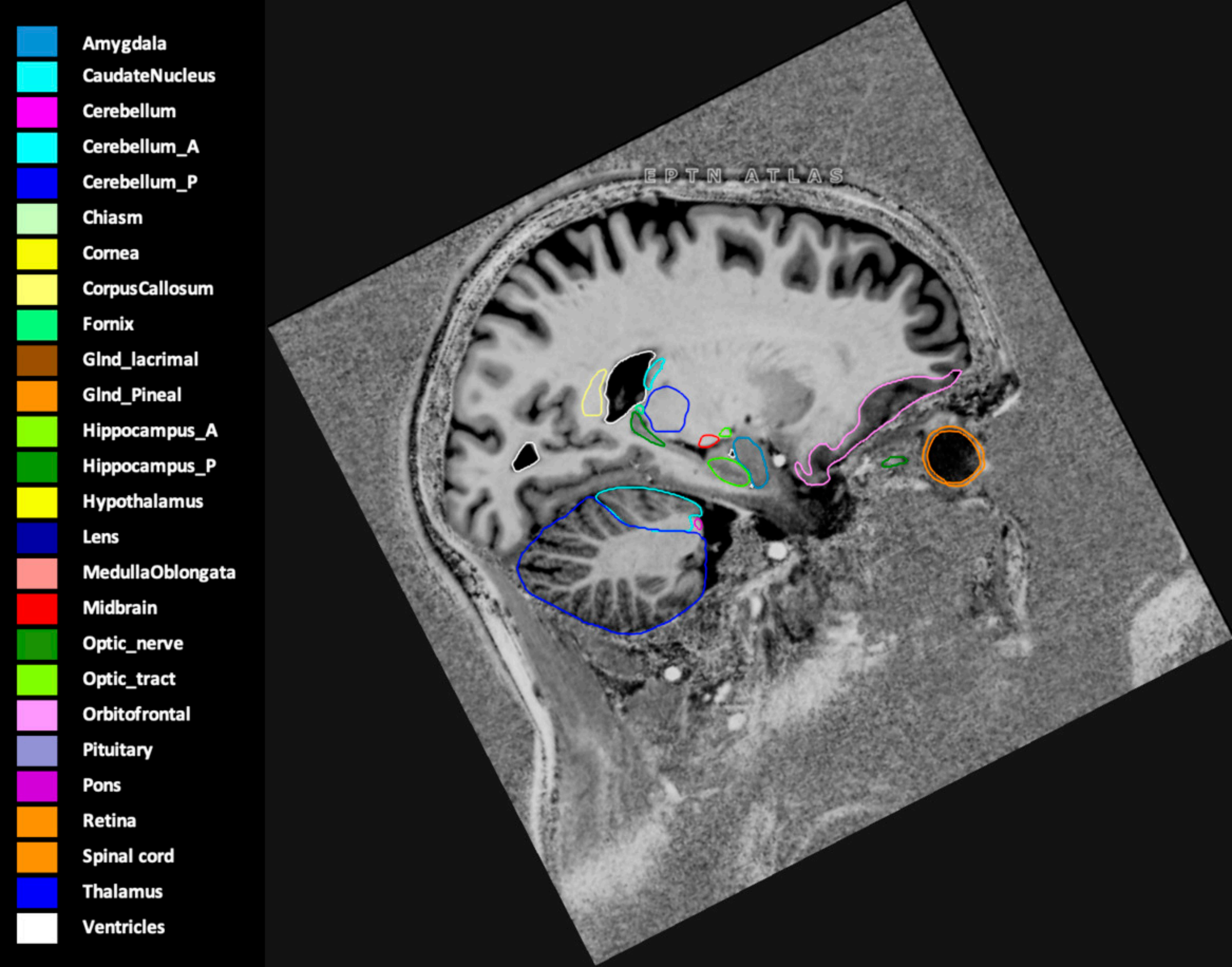

EPTN ATLAS
Amygdala
CaudateNucleus
Cerebellum
Cerebellum_A
Cerebellum_P
Chiasm
Cornea
CorpusCallosum
Fornix
Glnd_lacrimal
Glnd_Pineal
Hippocampus_A
Hippocampus_P
Hypothalamus
Lens
MedullaOblongata
Midbrain
Optic_nerve
Optic_tract
Orbitofrontal
Pituitary
Pons
Retina
Spinal cord
Thalamus
Ventricles

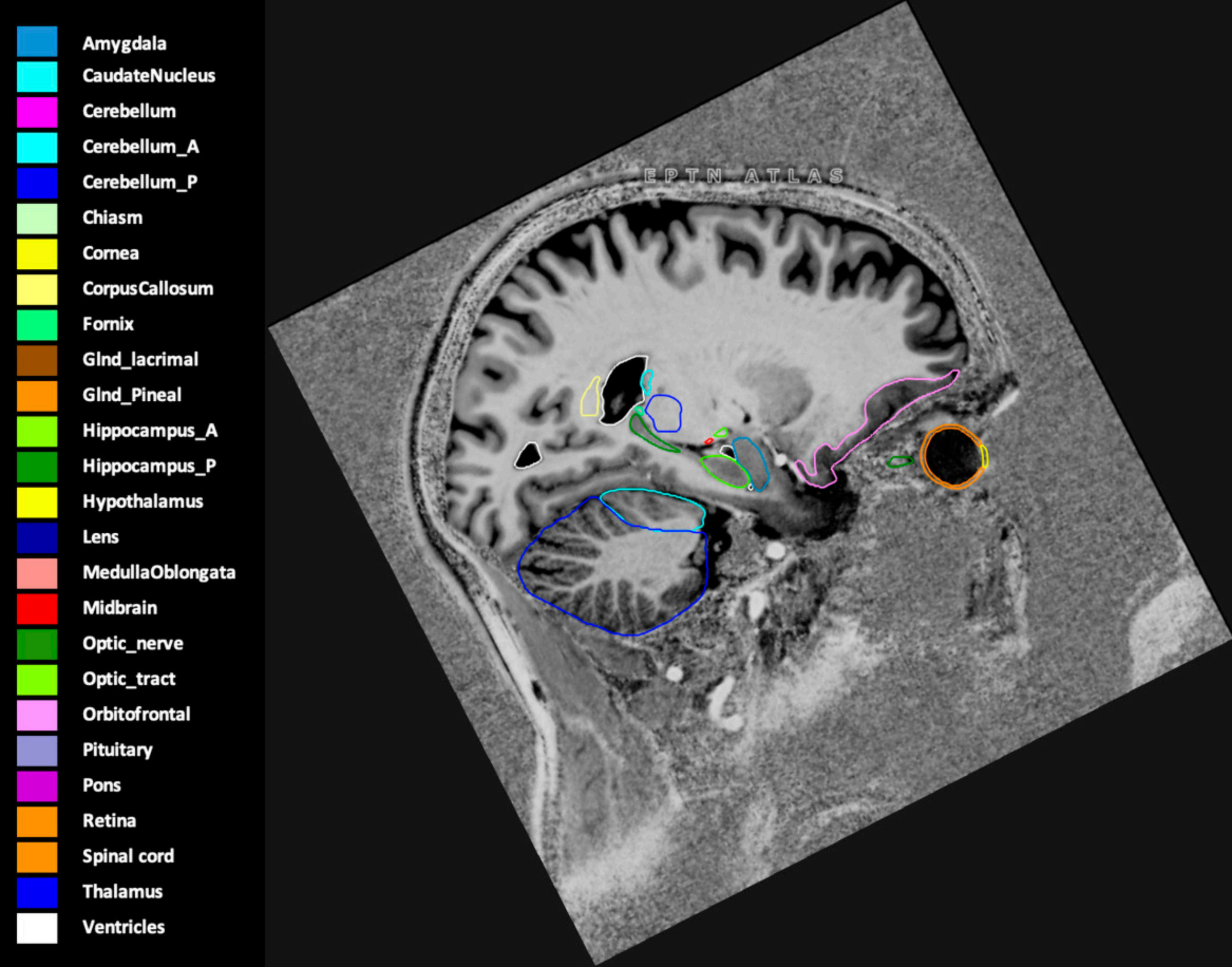

EPTN ATLAS
Amygdala
CaudateNucleus
Cerebellum
Cerebellum_A
Cerebellum_P
Chiasm
Cornea
CorpusCallosum
Fornix
Glnd_lacrimal
Glnd_Pineal
Hippocampus_A
Hippocampus_P
Hypothalamus
Lens
MedullaOblongata
Midbrain
Optic_nerve
Optic_tract
Orbitofrontal
Pituitary
Pons
Retina
Spinal cord
Thalamus
Ventricles

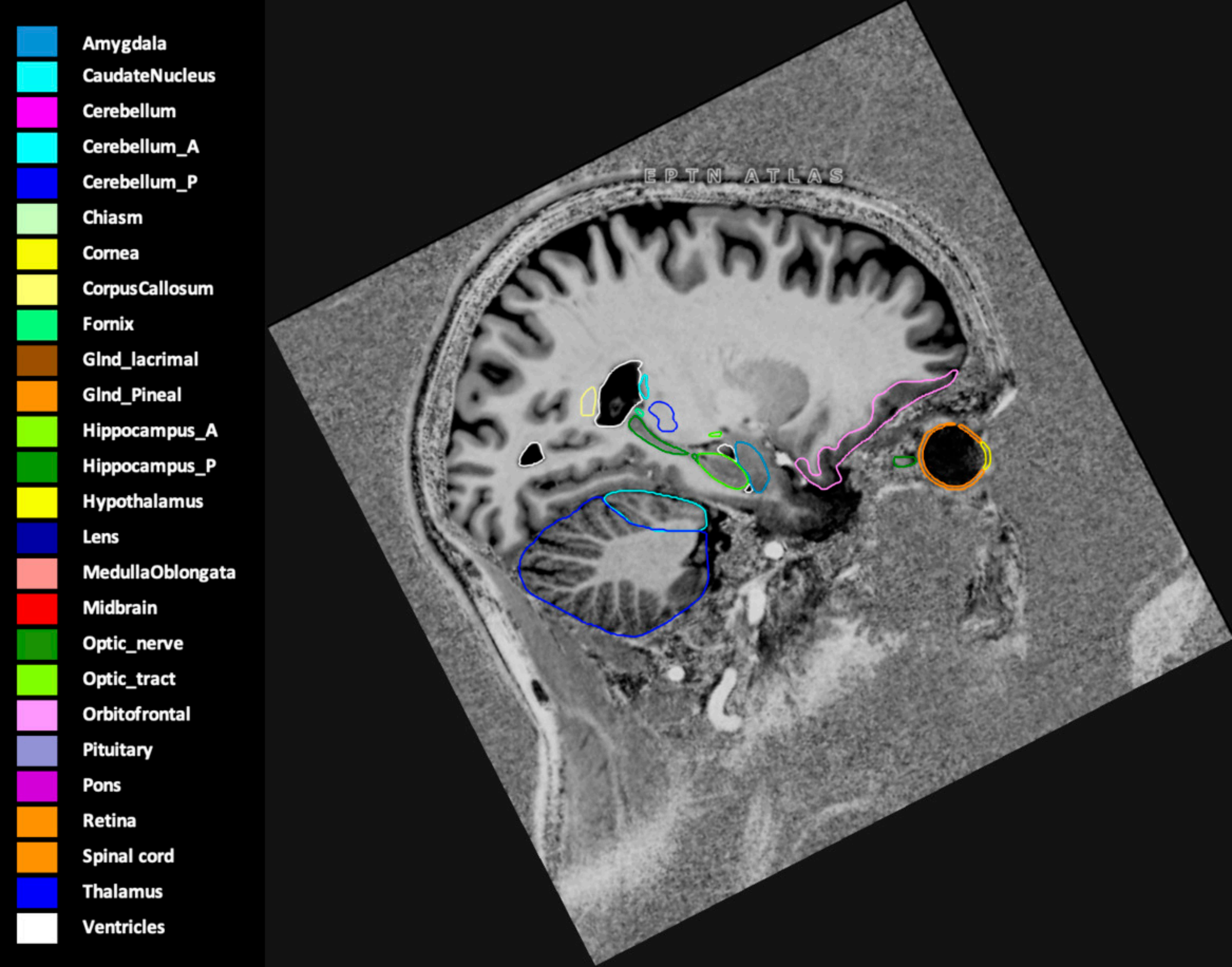

EPTN ATLAS
Amygdala
CaudateNucleus
Cerebellum
Cerebellum_A
Cerebellum_P
Chiasm
Cornea
CorpusCallosum
Fornix
Glnd_lacrimal
Glnd_Pineal
Hippocampus_A
Hippocampus_P
Hypothalamus
Lens
MedullaOblongata
Midbrain
Optic_nerve
Optic_tract
Orbitofrontal
Pituitary
Pons
Retina
Spinal cord
Thalamus
Ventricles

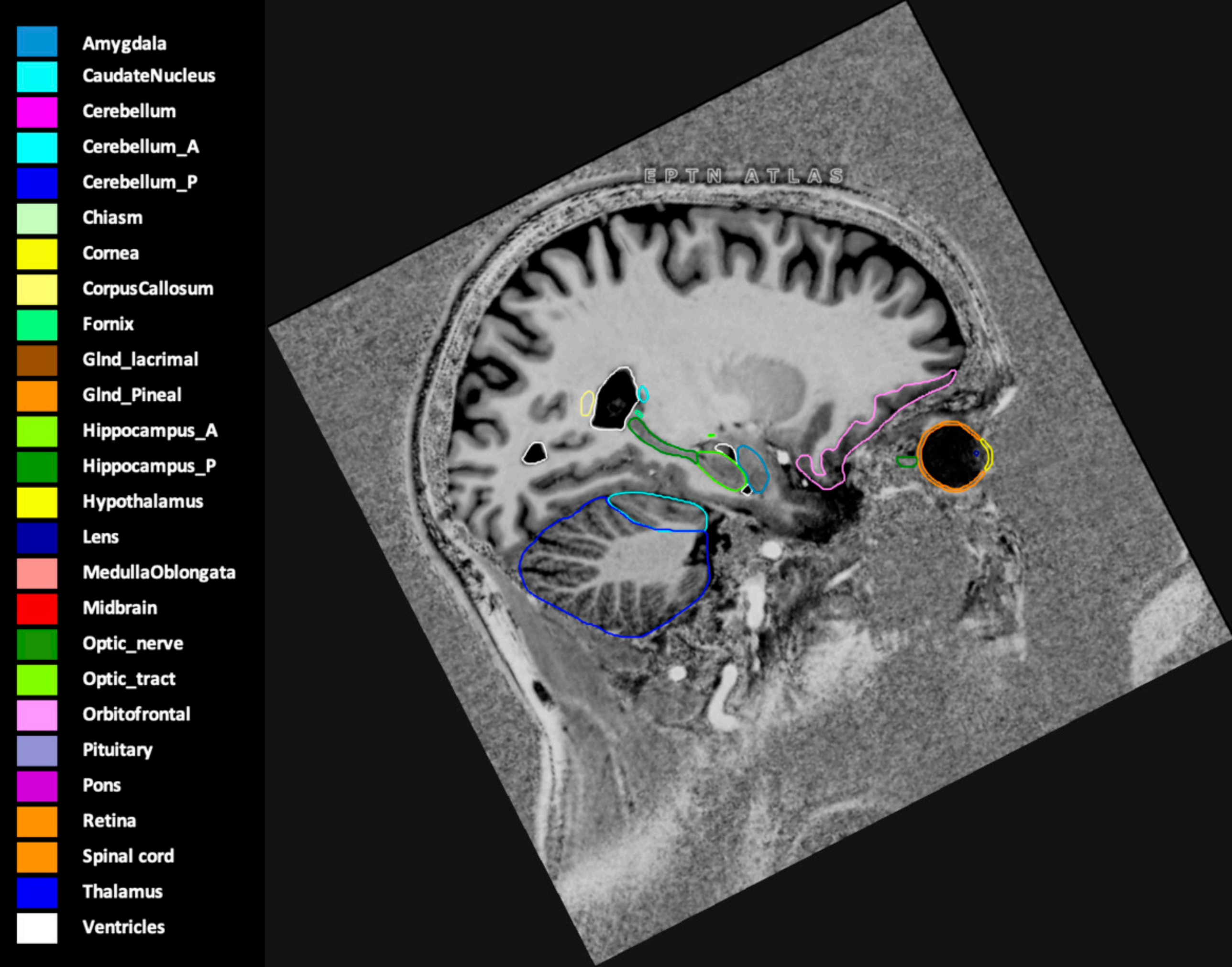

EPTN ATLAS
Amygdala
CaudateNucleus
Cerebellum
Cerebellum_A
Cerebellum_P
Chiasm
Cornea
CorpusCallosum
Fornix
Glnd_lacrimal
Glnd_Pineal
Hippocampus_A
Hippocampus_P
Hypothalamus
Lens
MedullaOblongata
Midbrain
Optic_nerve
Optic_tract
Orbitofrontal
Pituitary
Pons
Retina
Spinal cord
Thalamus
Ventricles

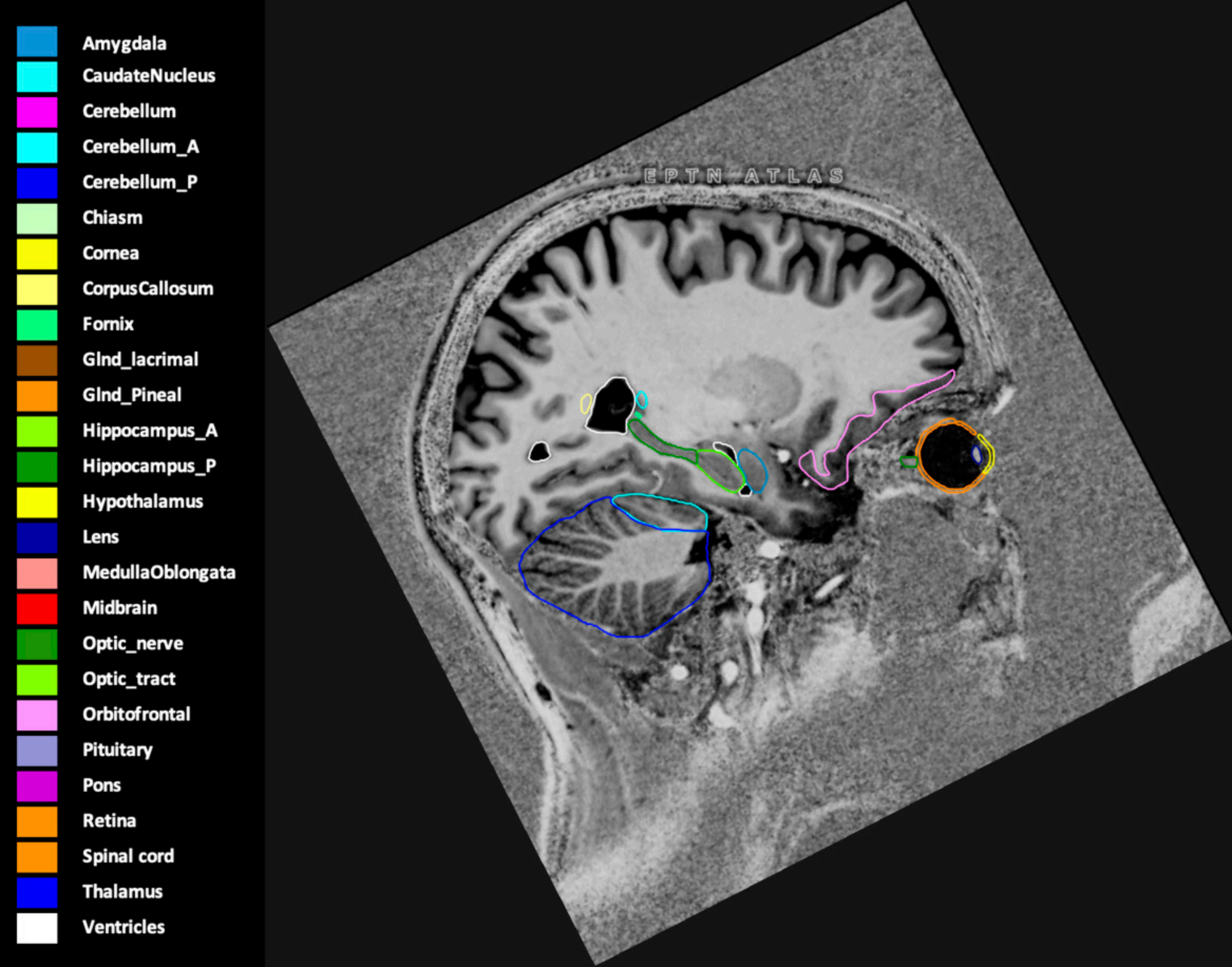

Amygdala
CaudateNucleus
Cerebellum
Cerebellum_A
Cerebellum_P
Chiasm
Cornea
CorpusCallosum
Fornix
Glnd_lacrimal
Glnd_Pineal
Hippocampus_A
Hippocampus_P
Hypothalamus
Lens
MedullaOblongata
Midbrain
Optic_nerve
Optic_tract
Orbitofrontal
Pituitary
Pons
Retina
Spinal cord
Thalamus
Ventricles
EPTN ATLAS

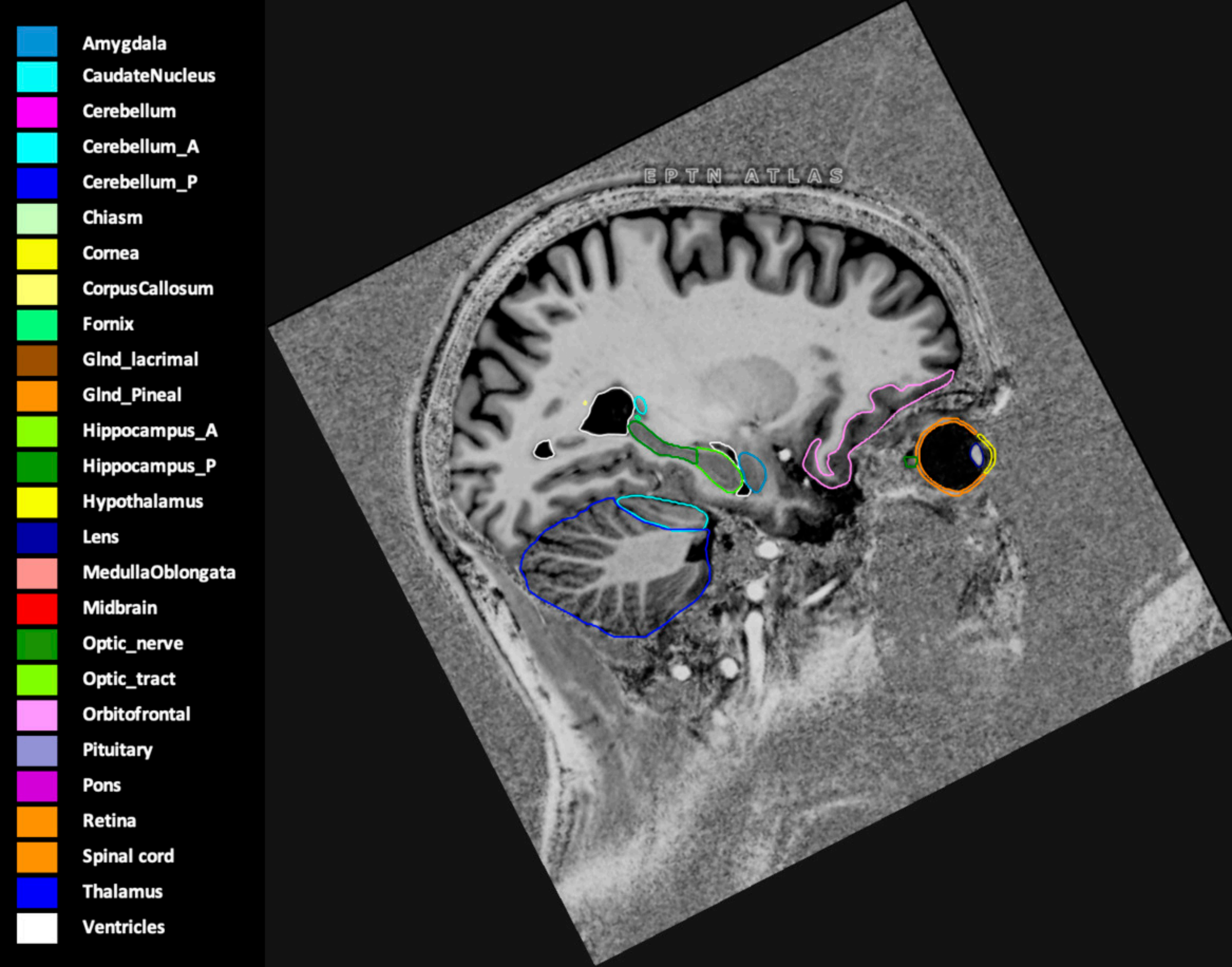

Amygdala
CaudateNucleus
Cerebellum
Cerebellum_A
Cerebellum_P
Chiasm
Cornea
CorpusCallosum
Fornix
Glnd_lacrimal
Glnd_Pineal
Hippocampus_A
Hippocampus_P
Hypothalamus
Lens
MedullaOblongata
Midbrain
Optic_nerve
Optic_tract
Orbitofrontal
Pituitary
Pons
Retina
Spinal cord
Thalamus
Ventricles
EPTN ATLAS

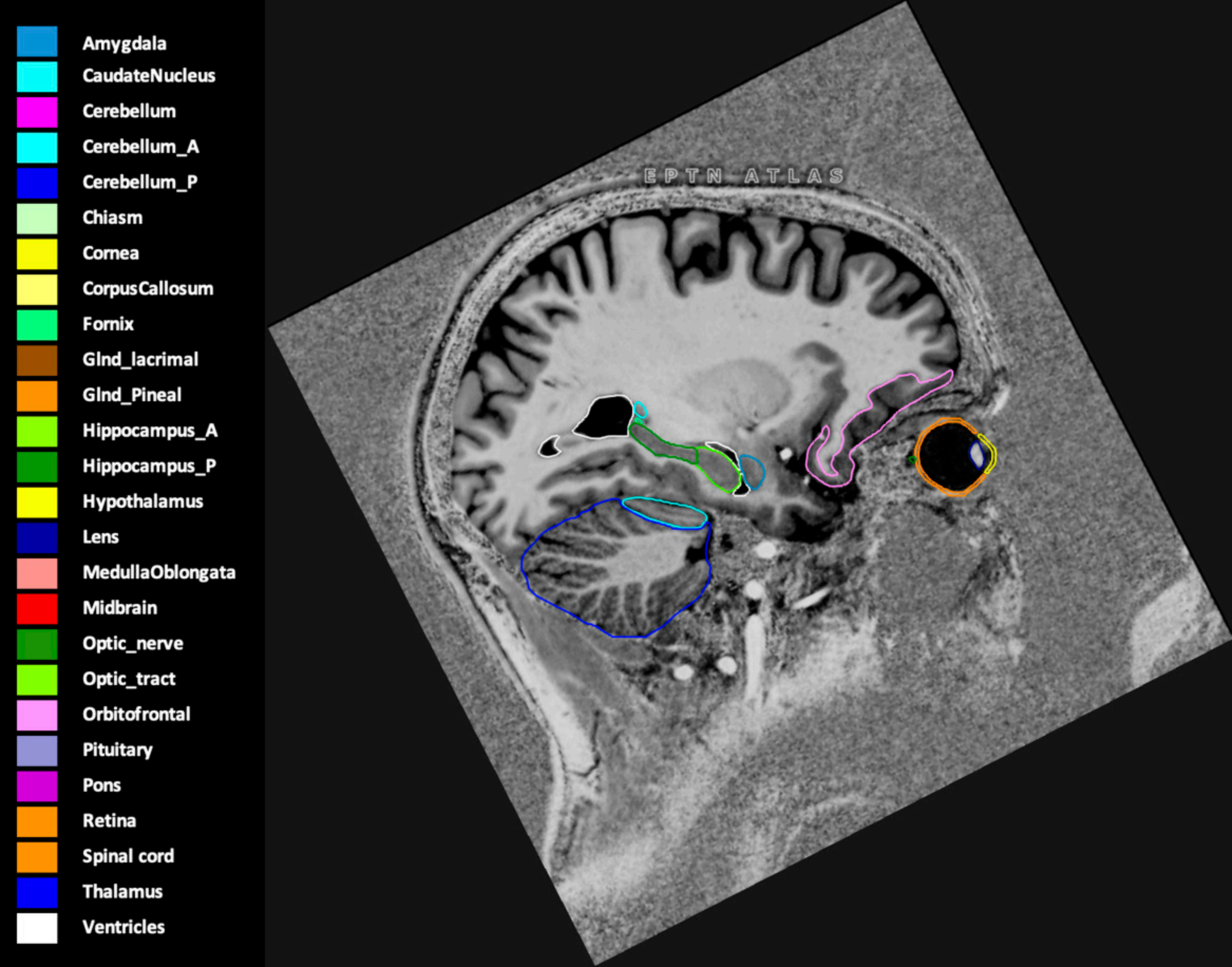

Amygdala
CaudateNucleus
Cerebellum
Cerebellum_A
Cerebellum_P
Chiasm
Cornea
CorpusCallosum
Fornix
Glnd_lacrimal
Glnd_Pineal
Hippocampus_A
Hippocampus_P
Hypothalamus
Lens
MedullaOblongata
Midbrain
Optic_nerve
Optic_tract
Orbitofrontal
Pituitary
Pons
Retina
Spinal cord
Thalamus
Ventricles
EPTN ATLAS

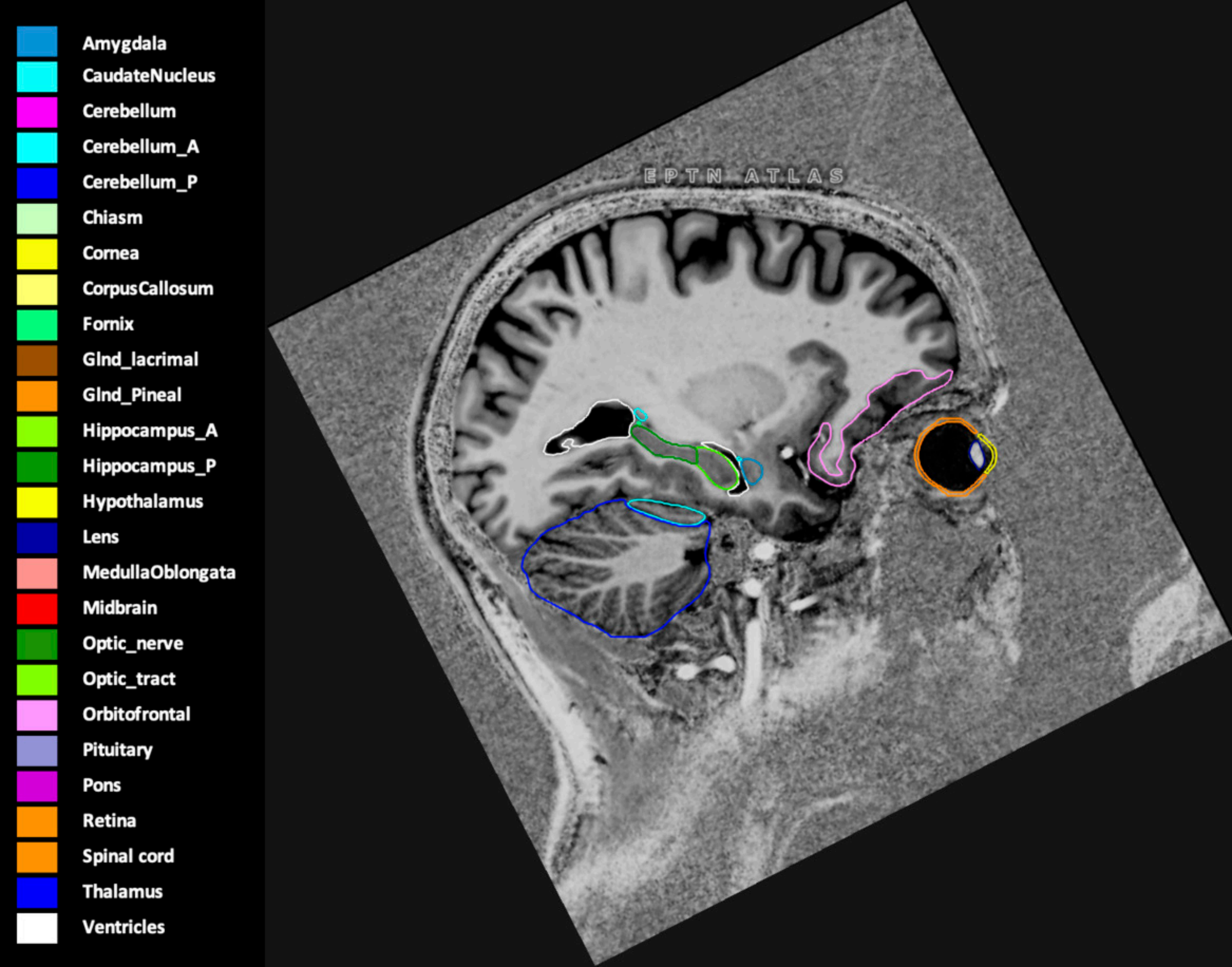

EPTN ATLAS
Amygdala
CaudateNucleus
Cerebellum
Cerebellum_A
Cerebellum_P
Chiasm
Cornea
CorpusCallosum
Fornix
Glnd_lacrimal
Glnd_Pineal
Hippocampus_A
Hippocampus_P
Hypothalamus
Lens
MedullaOblongata
Midbrain
Optic_nerve
Optic_tract
Orbitofrontal
Pituitary
Pons
Retina
Spinal cord
Thalamus
Ventricles

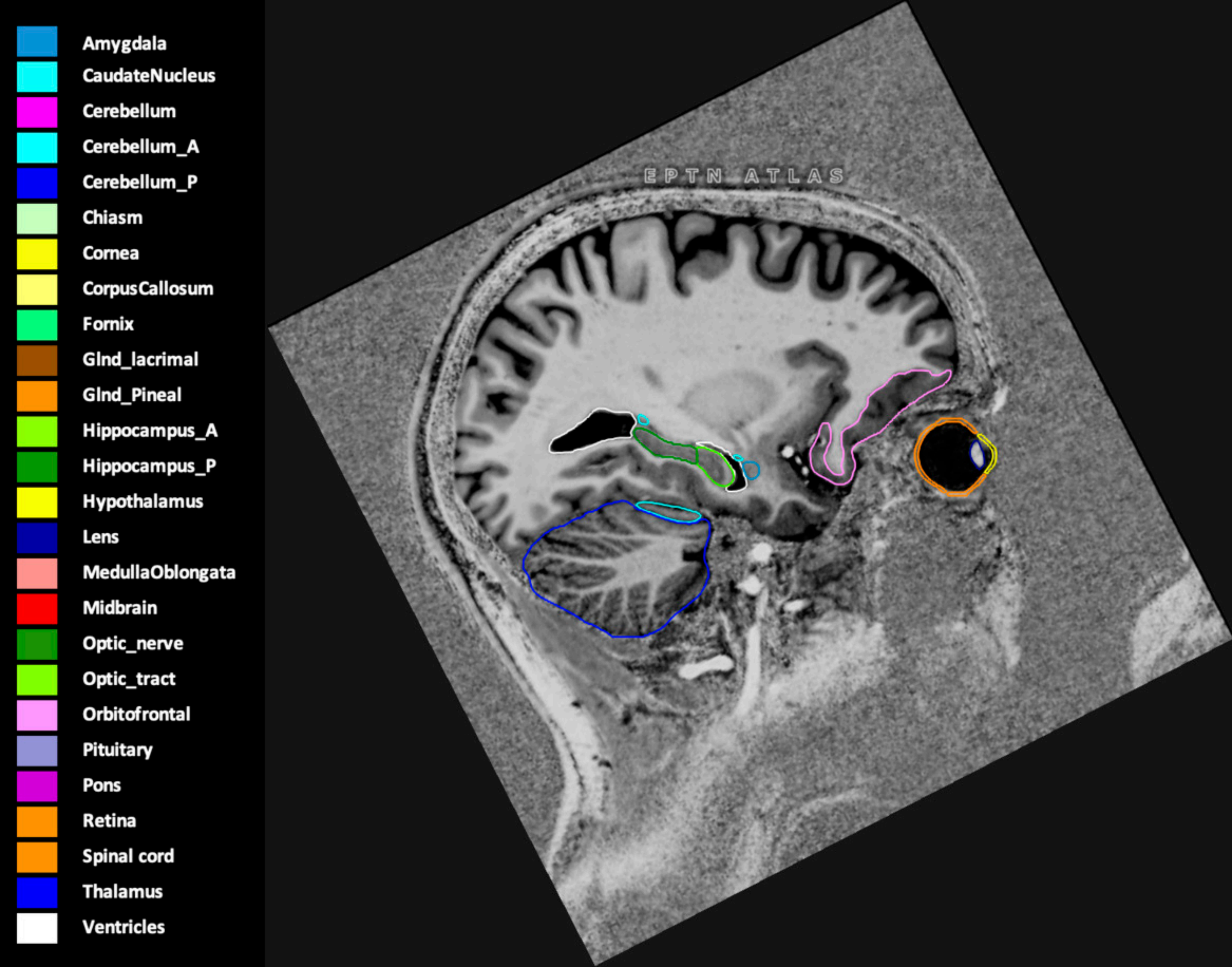

EPTN ATLAS
Amygdala
CaudateNucleus
Cerebellum
Cerebellum_A
Cerebellum_P
Chiasm
Cornea
CorpusCallosum
Fornix
Glnd_lacrimal
Glnd_Pineal
Hippocampus_A
Hippocampus_P
Hypothalamus
Lens
MedullaOblongata
Midbrain
Optic_nerve
Optic_tract
Orbitofrontal
Pituitary
Pons
Retina
Spinal cord
Thalamus
Ventricles

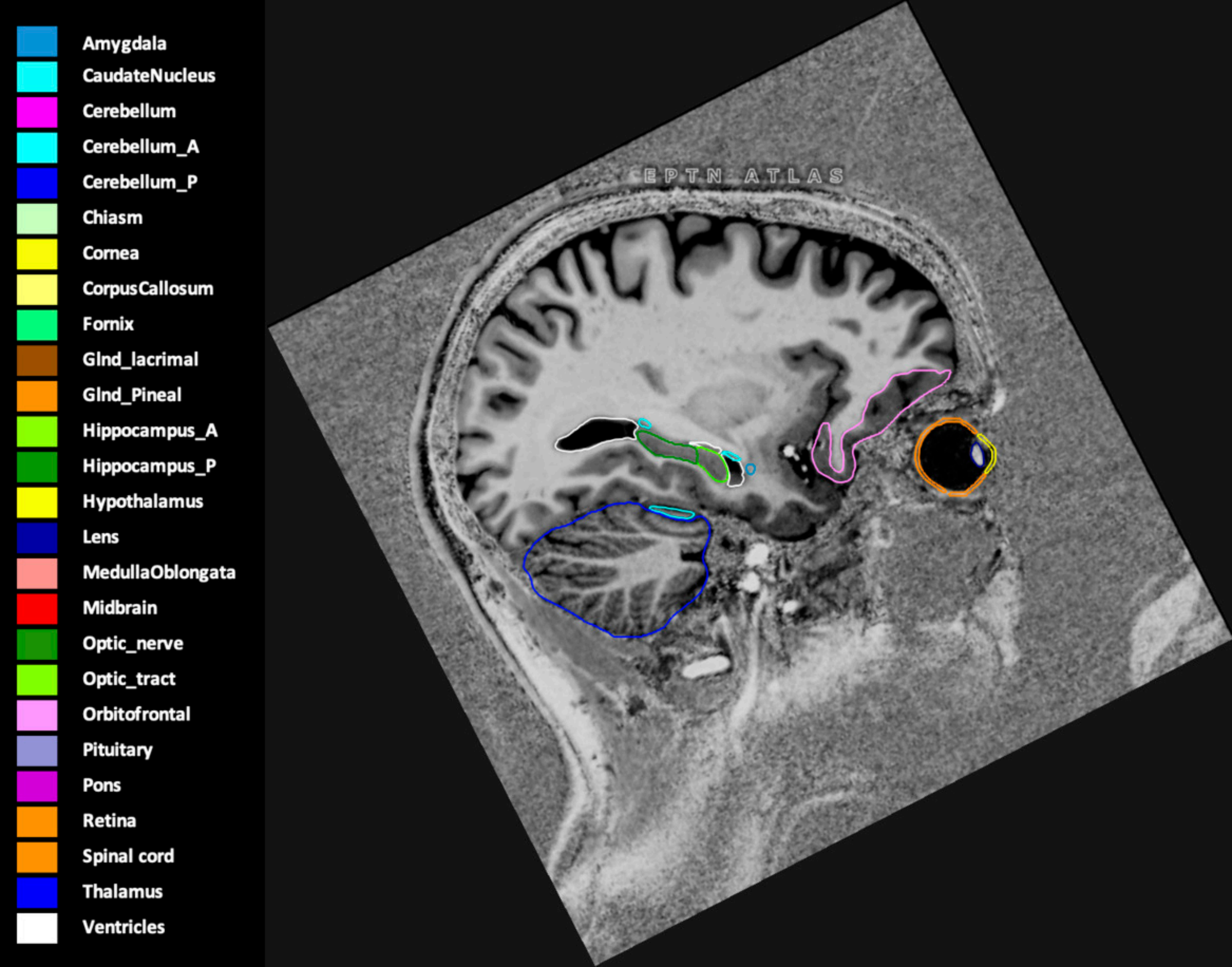

Amygdala
CaudateNucleus
Cerebellum
Cerebellum_A
Cerebellum_P
Chiasm
Cornea
CorpusCallosum
Fornix
Glnd_lacrimal
Glnd_Pineal
Hippocampus_A
Hippocampus_P
Hypothalamus
Lens
MedullaOblongata
Midbrain
Optic_nerve
Optic_tract
Orbitofrontal
Pituitary
Pons
Retina
Spinal cord
Thalamus
Ventricles
EPTN ATLAS


EPTN ATLAS
Amygdala
CaudateNucleus
Cerebellum
Cerebellum_A
Cerebellum_P
Chiasm
Cornea
CorpusCallosum
Fornix
Glnd_lacrimal
Glnd_Pineal
Hippocampus_A
Hippocampus_P
Hypothalamus
Lens
MedullaOblongata
Midbrain
Optic_nerve
Optic_tract
Orbitofrontal
Pituitary
Pons
Retina
Spinal cord
Thalamus
Ventricles

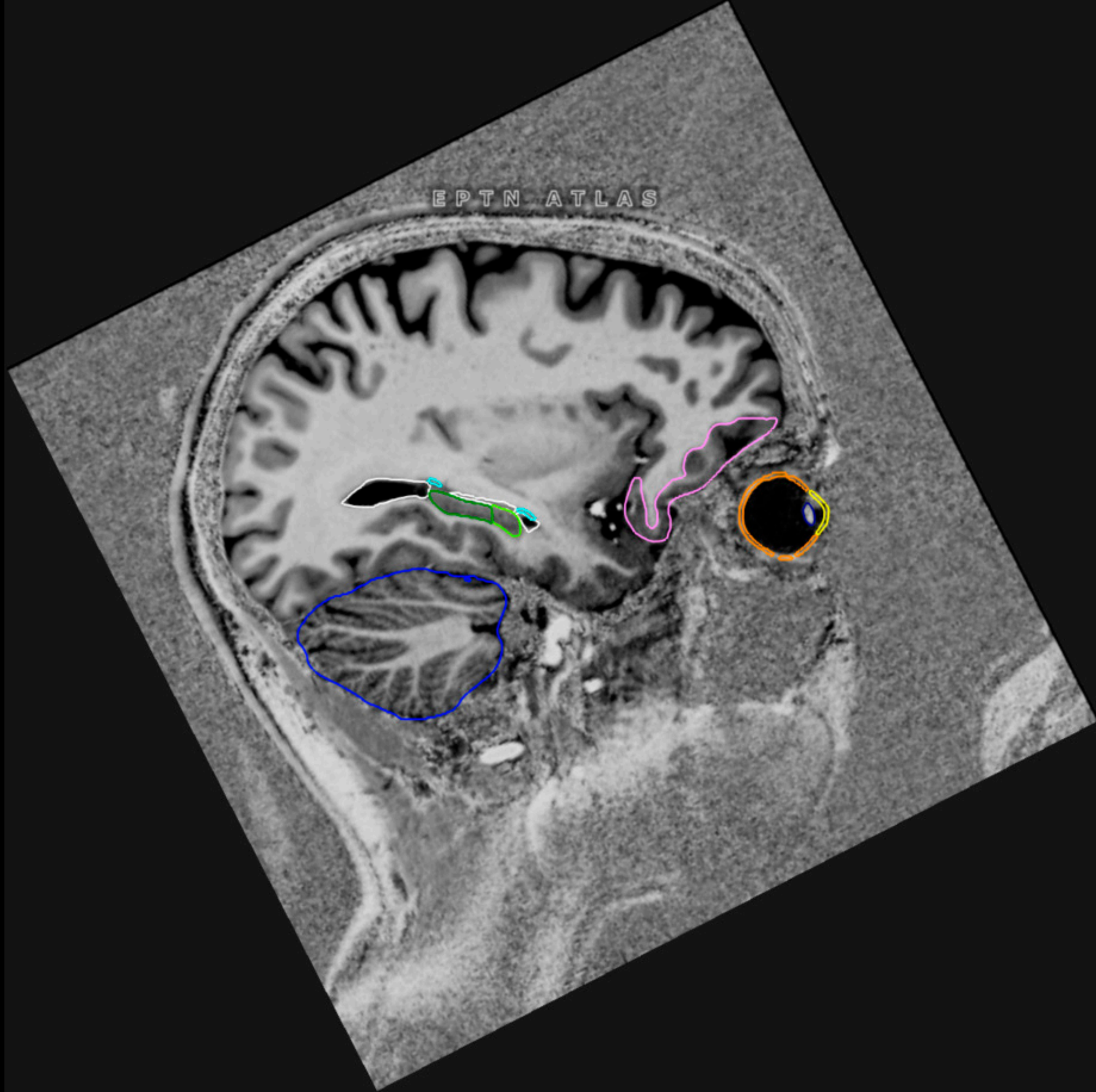

EPTN ATLAS
Amygdala
CaudateNucleus
Cerebellum
Cerebellum_A
Cerebellum_P
Chiasm
Cornea
CorpusCallosum
Fornix
Glnd_lacrimal
Glnd_Pineal
Hippocampus_A
Hippocampus_P
Hypothalamus
Lens
MedullaOblongata
Midbrain
Optic_nerve
Optic_tract
Orbitofrontal
Pituitary
Pons
Retina
Spinal cord
Thalamus
Ventricles

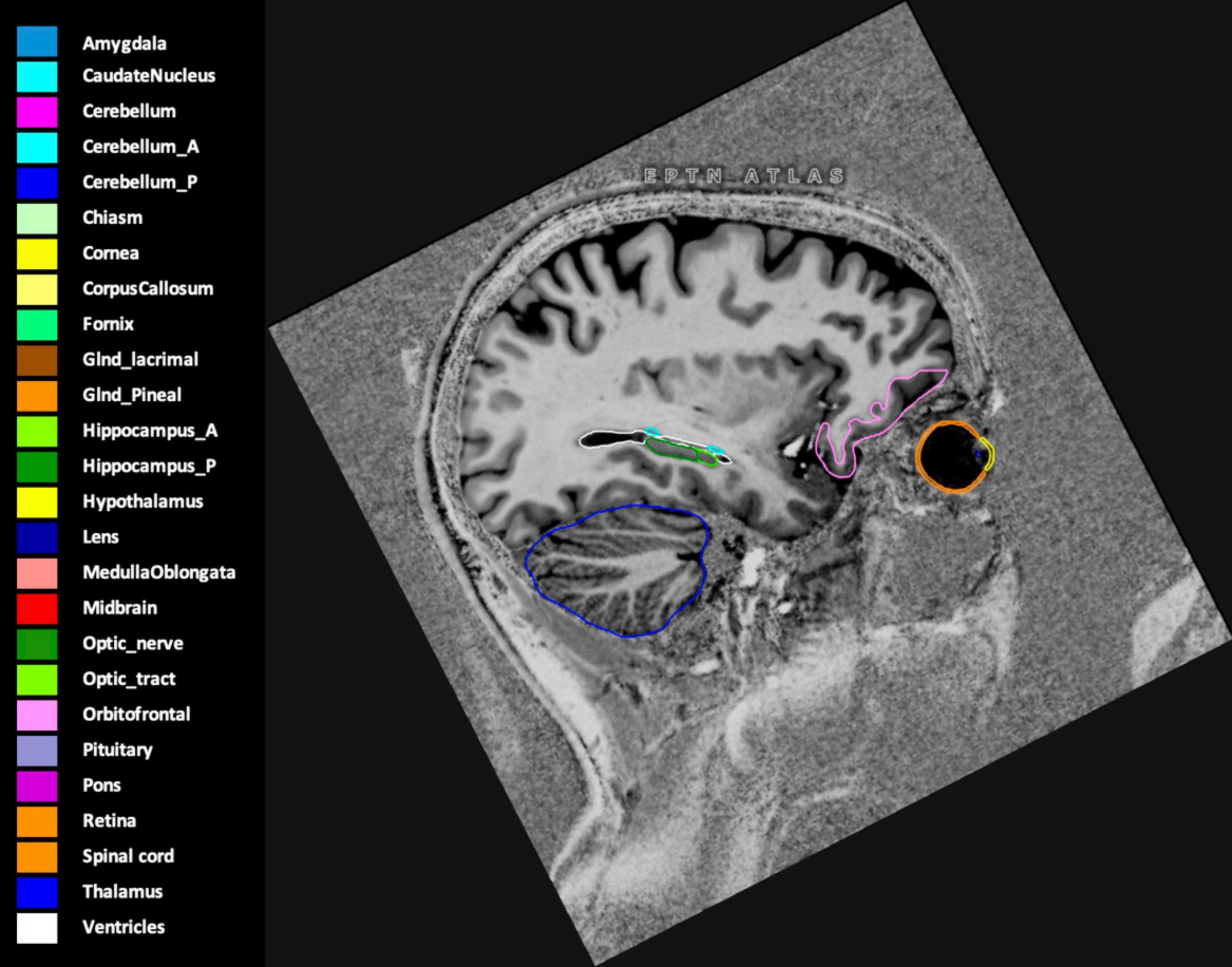

EPTN ATLAS
Amygdala
CaudateNucleus
Cerebellum
Cerebellum_A
Cerebellum_P
Chiasm
Cornea
CorpusCallosum
Fornix
Glnd_lacrimal
Glnd_Pineal
Hippocampus_A
Hippocampus_P
Hypothalamus
Lens
MedullaOblongata
Midbrain
Optic_nerve
Optic_tract
Orbitofrontal
Pituitary
Pons
Retina
Spinal cord
Thalamus
Ventricles

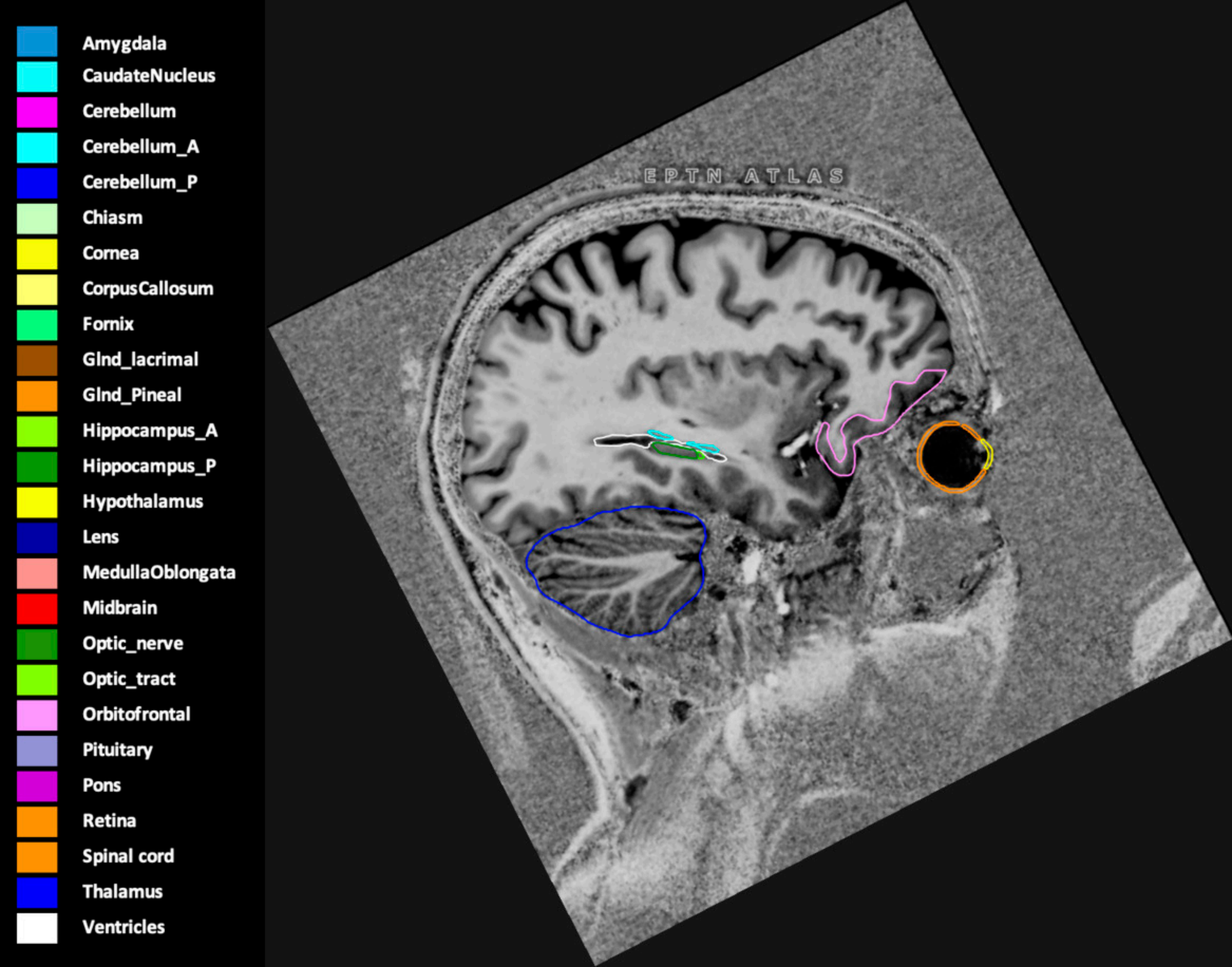

EPTN ATLAS
Amygdala
CaudateNucleus
Cerebellum
Cerebellum_A
Cerebellum_P
Chiasm
Cornea
CorpusCallosum
Fornix
Glnd_lacrimal
Glnd_Pineal
Hippocampus_A
Hippocampus_P
Hypothalamus
Lens
MedullaOblongata
Midbrain
Optic_nerve
Optic_tract
Orbitofrontal
Pituitary
Pons
Retina
Spinal cord
Thalamus
Ventricles

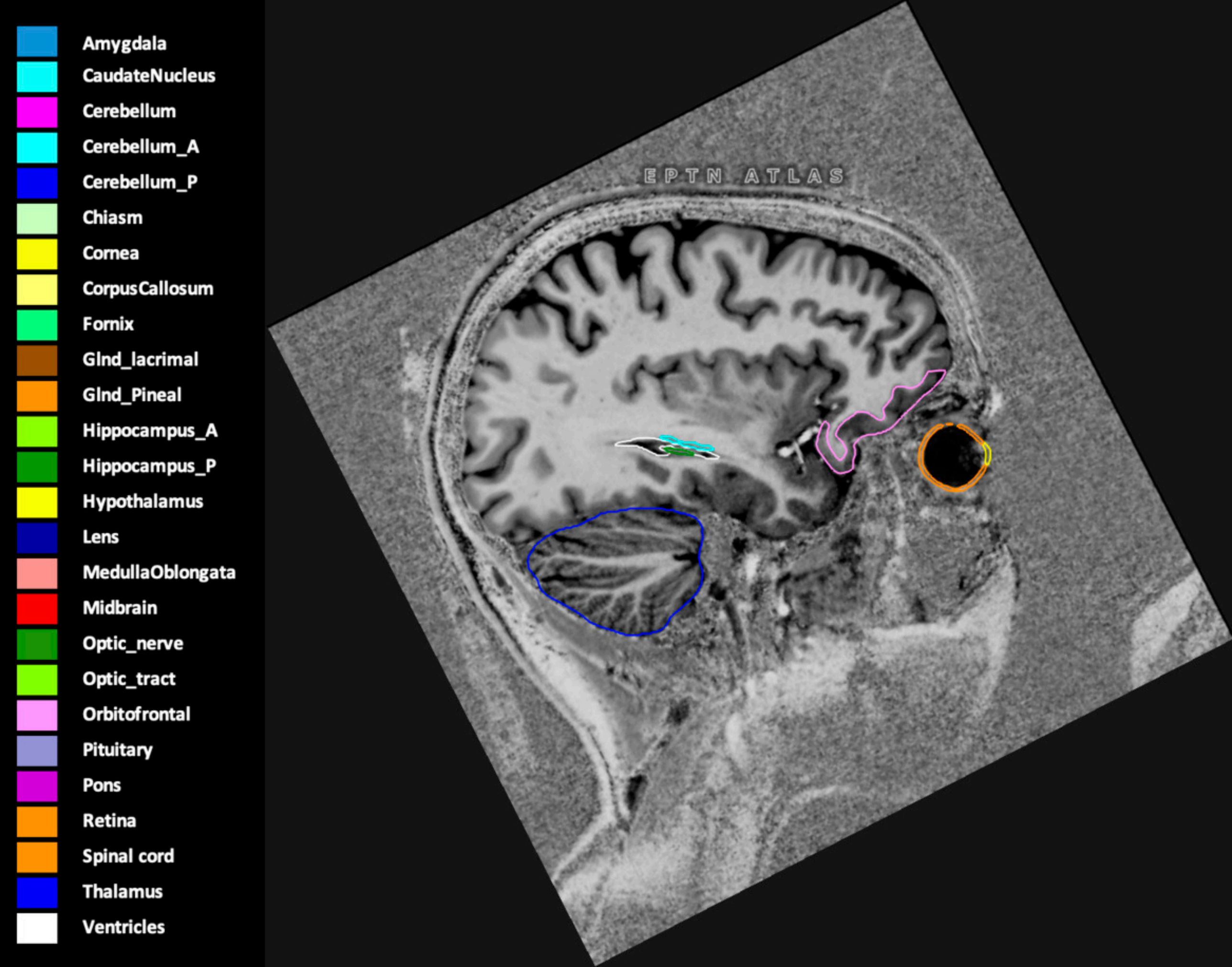

EPTN ATLAS
Amygdala
CaudateNucleus
Cerebellum
Cerebellum_A
Cerebellum_P
Chiasm
Cornea
CorpusCallosum
Fornix
Glnd_lacrimal
Glnd_Pineal
Hippocampus_A
Hippocampus_P
Hypothalamus
Lens
MedullaOblongata
Midbrain
Optic_nerve
Optic_tract
Orbitofrontal
Pituitary
Pons
Retina
Spinal cord
Thalamus
Ventricles

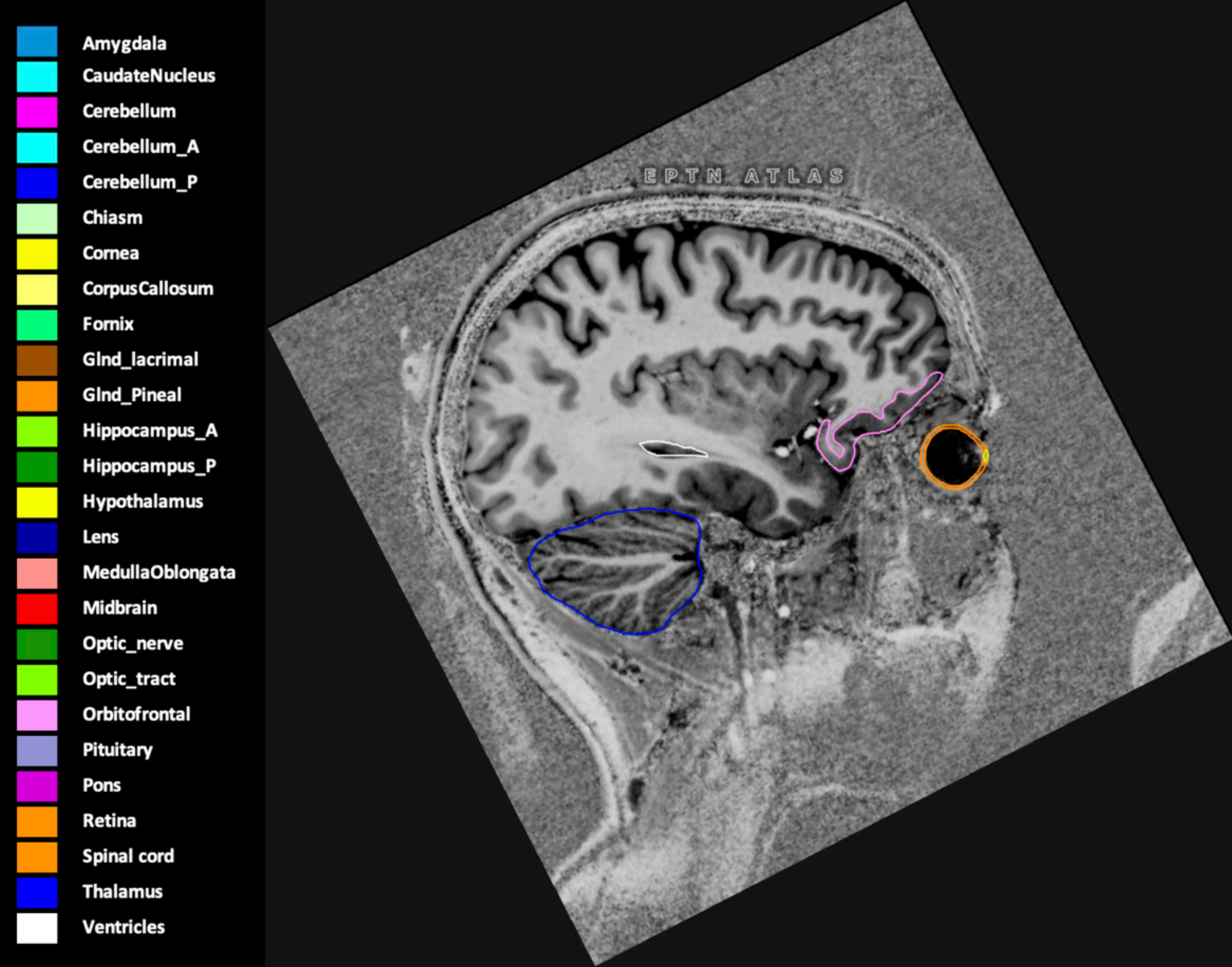
- Amygdala
- CaudateNucleus
- Cerebellum
- Cerebellum_A
- Cerebellum_P
- Chiasm
- Cornea
- CorpusCallosum
- Fornix
- Glnd_lacrimal
- Glnd_Pineal
- Hippocampus_A
- Hippocampus_P
- Hypothalamus
- Lens
- MedullaOblongata
- Midbrain
- Optic_nerve
- Optic_tract
- Orbitofrontal
- Pituitary
- Pons
- Retina
- Spinal cord
- Thalamus
- Ventricles

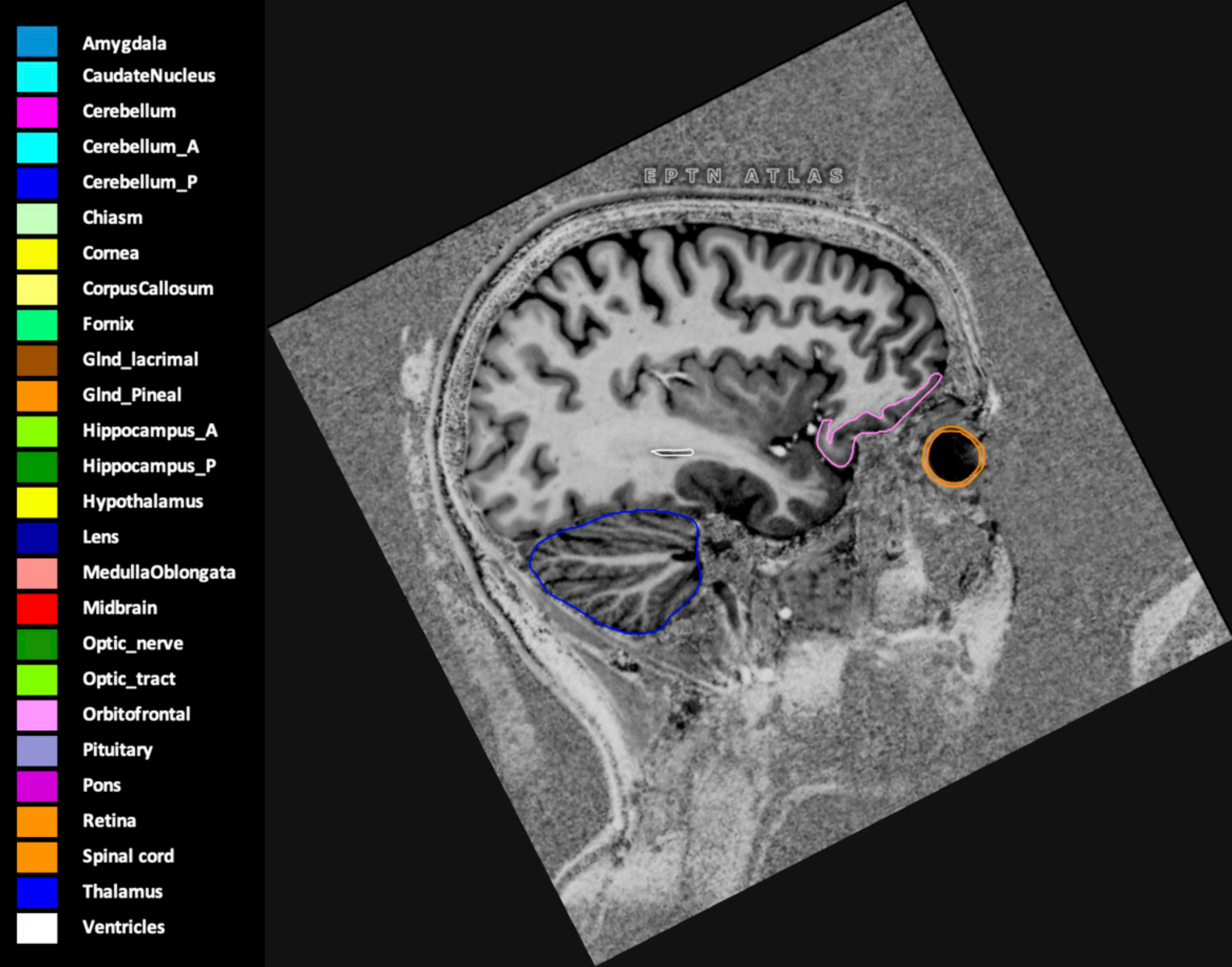


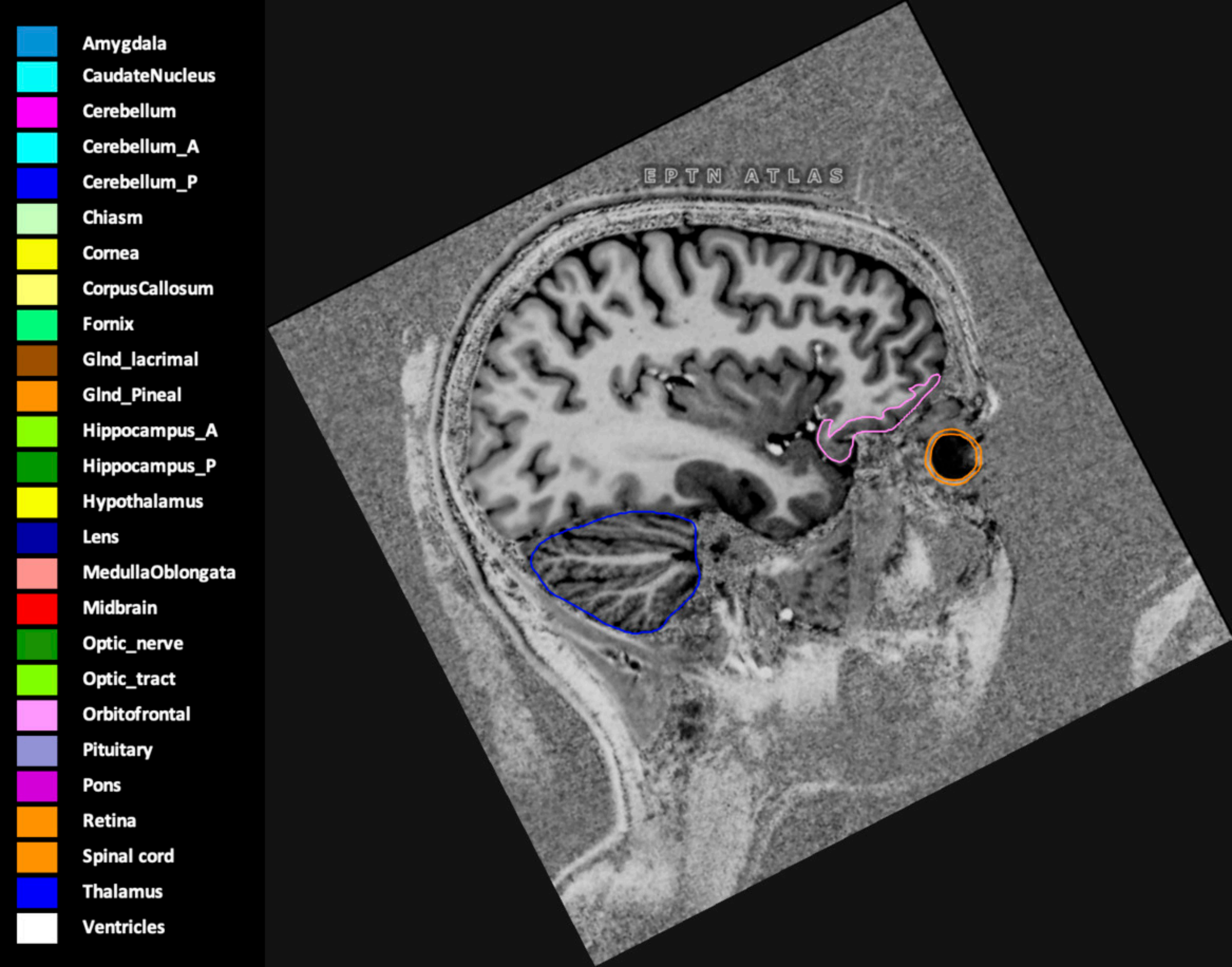

Amygdala
CaudateNucleus
Cerebellum
Cerebellum_A
Cerebellum_P
Chiasm
Cornea
CorpusCallosum
Fornix
Glnd_lacrimal
Glnd_Pineal
Hippocampus_A
Hippocampus_P
Hypothalamus
Lens
MedullaOblongata
Midbrain
Optic_nerve
Optic_tract
Orbitofrontal
Pituitary
Pons
Retina
Spinal cord
Thalamus
Ventricles
EPTN ATLAS


EPTN ATLAS
Amygdala
CaudateNucleus
Cerebellum
Cerebellum_A
Cerebellum_P
Chiasm
Cornea
CorpusCallosum
Fornix
Glnd_lacrimal
Glnd_Pineal
Hippocampus_A
Hippocampus_P
Hypothalamus
Lens
MedullaOblongata
Midbrain
Optic_nerve
Optic_tract
Orbitofrontal
Pituitary
Pons
Retina
Spinal cord
Thalamus
Ventricles


EPTN ATLAS
Amygdala
CaudateNucleus
Cerebellum
Cerebellum_A
Cerebellum_P
Chiasm
Cornea
CorpusCallosum
Fornix
Glnd_lacrimal
Glnd_Pineal
Hippocampus_A
Hippocampus_P
Hypothalamus
Lens
MedullaOblongata
Midbrain
Optic_nerve
Optic_tract
Orbitofrontal
Pituitary
Pons
Retina
Spinal cord
Thalamus
Ventricles

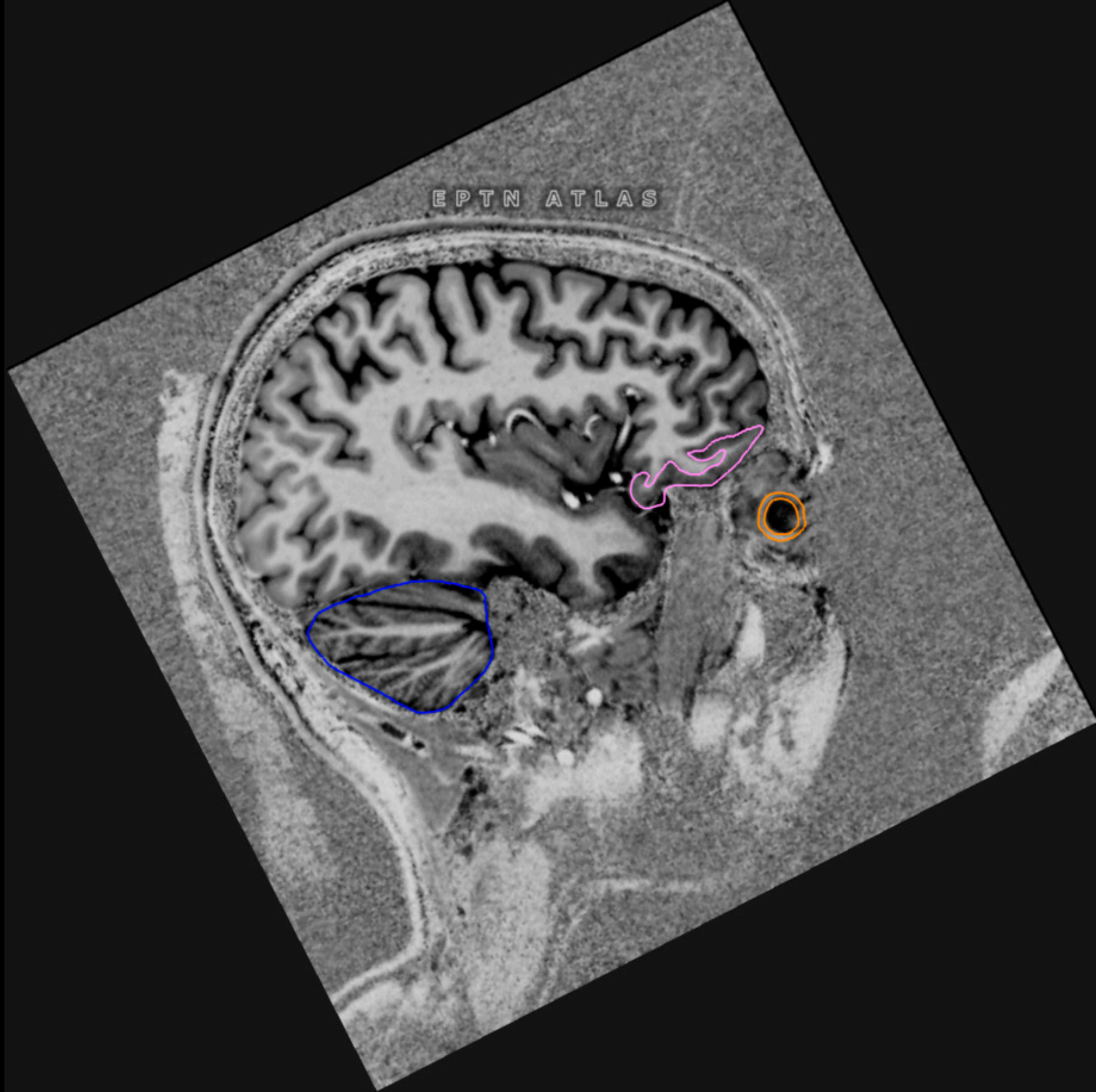

EPTN ATLAS
Amygdala
CaudateNucleus
Cerebellum
Cerebellum_A
Cerebellum_P
Chiasm
Cornea
CorpusCallosum
Fornix
Glnd_lacrimal
Glnd_Pineal
Hippocampus_A
Hippocampus_P
Hypothalamus
Lens
MedullaOblongata
Midbrain
Optic_nerve
Optic_tract
Orbitofrontal
Pituitary
Pons
Retina
Spinal cord
Thalamus
Ventricles

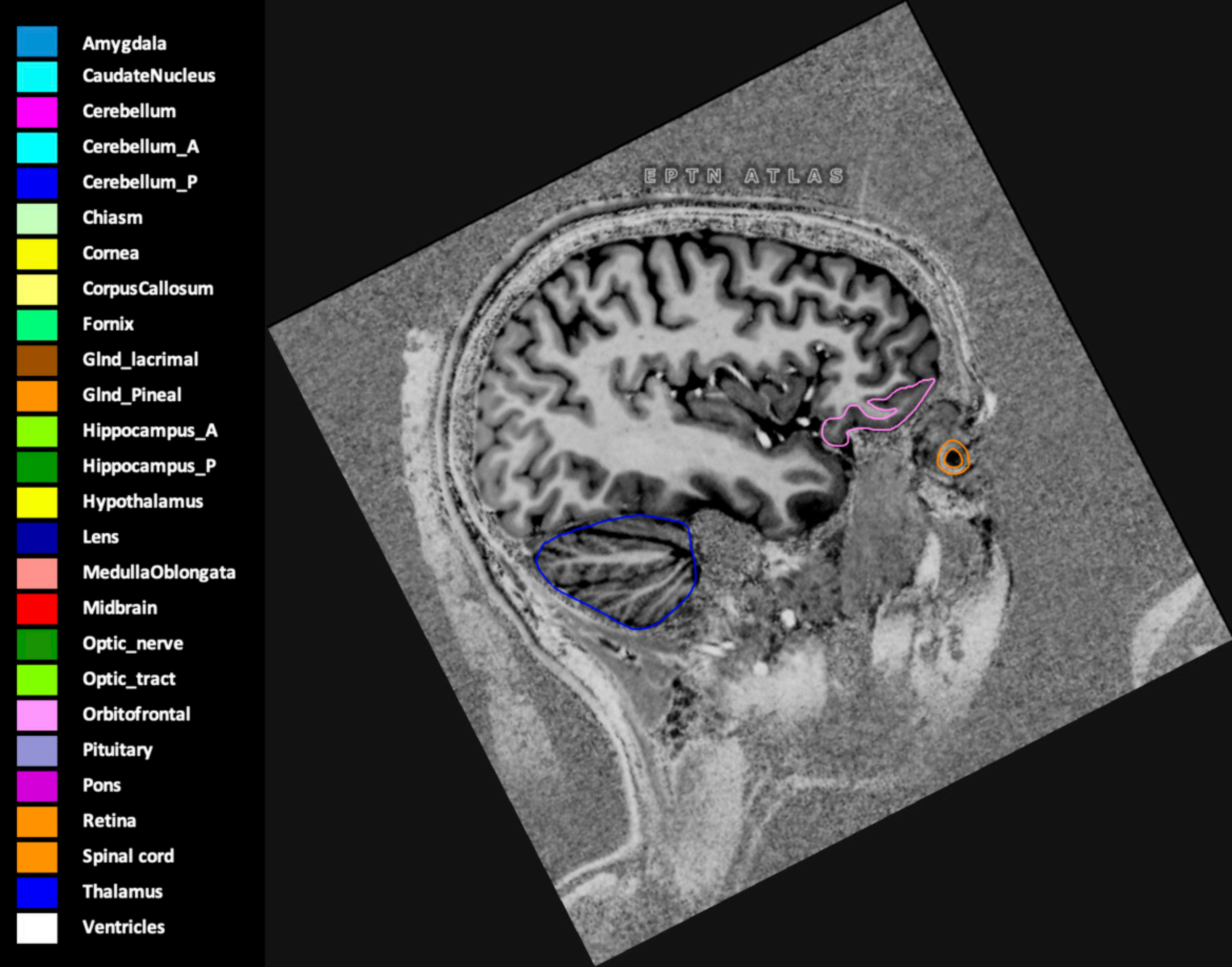

Amygdala
CaudateNucleus
Cerebellum
Cerebellum_A
Cerebellum_P
Chiasm
Cornea
CorpusCallosum
Fornix
Glnd_lacrimal
Glnd_Pineal
Hippocampus_A
Hippocampus_P
Hypothalamus
Lens
MedullaOblongata
Midbrain
Optic_nerve
Optic_tract
Orbitofrontal
Pituitary
Pons
Retina
Spinal cord
Thalamus
Ventricles
EPTN ATLAS


Amygdala
CaudateNucleus
Cerebellum
Cerebellum_A
Cerebellum_P
Chiasm
Cornea
CorpusCallosum
Fornix
Glnd_lacrimal
Glnd_Pineal
Hippocampus_A
Hippocampus_P
Hypothalamus
Lens
MedullaOblongata
Midbrain
Optic_nerve
Optic_tract
Orbitofrontal
Pituitary
Pons
Retina
Spinal cord
Thalamus
Ventricles
EPTN ATLAS

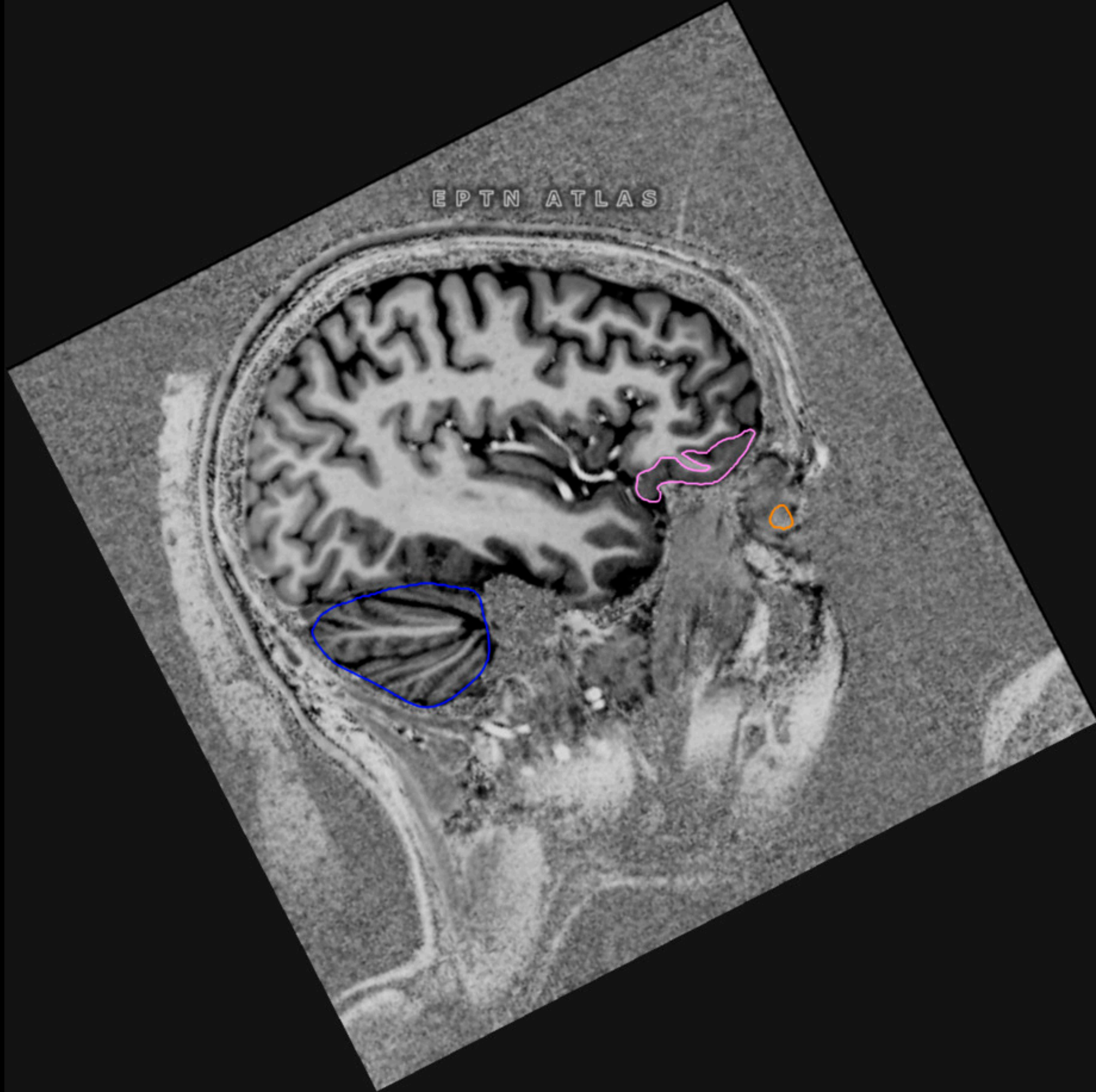

Amygdala
CaudateNucleus
Cerebellum
Cerebellum_A
Cerebellum_P
Chiasm
Cornea
CorpusCallosum
Fornix
Glnd_lacrimal
Glnd_Pineal
Hippocampus_A
Hippocampus_P
Hypothalamus
Lens
MedullaOblongata
Midbrain
Optic_nerve
Optic_tract
Orbitofrontal
Pituitary
Pons
Retina
Spinal cord
Thalamus
Ventricles
EPTN ATLAS

- Amygdala
- CaudateNucleus
- Cerebellum
- Cerebellum_A
- Cerebellum_P
- Chiasm
- Cornea
- CorpusCallosum
- Fornix
- Glnd_lacrimal
- Glnd_Pineal
- Hippocampus_A
- Hippocampus_P
- Hypothalamus
- Lens
- MedullaOblongata
- Midbrain
- Optic_nerve
- Optic_tract
- Orbitofrontal
- Pituitary
- Pons
- Retina
- Spinal cord
- Thalamus
- Ventricles

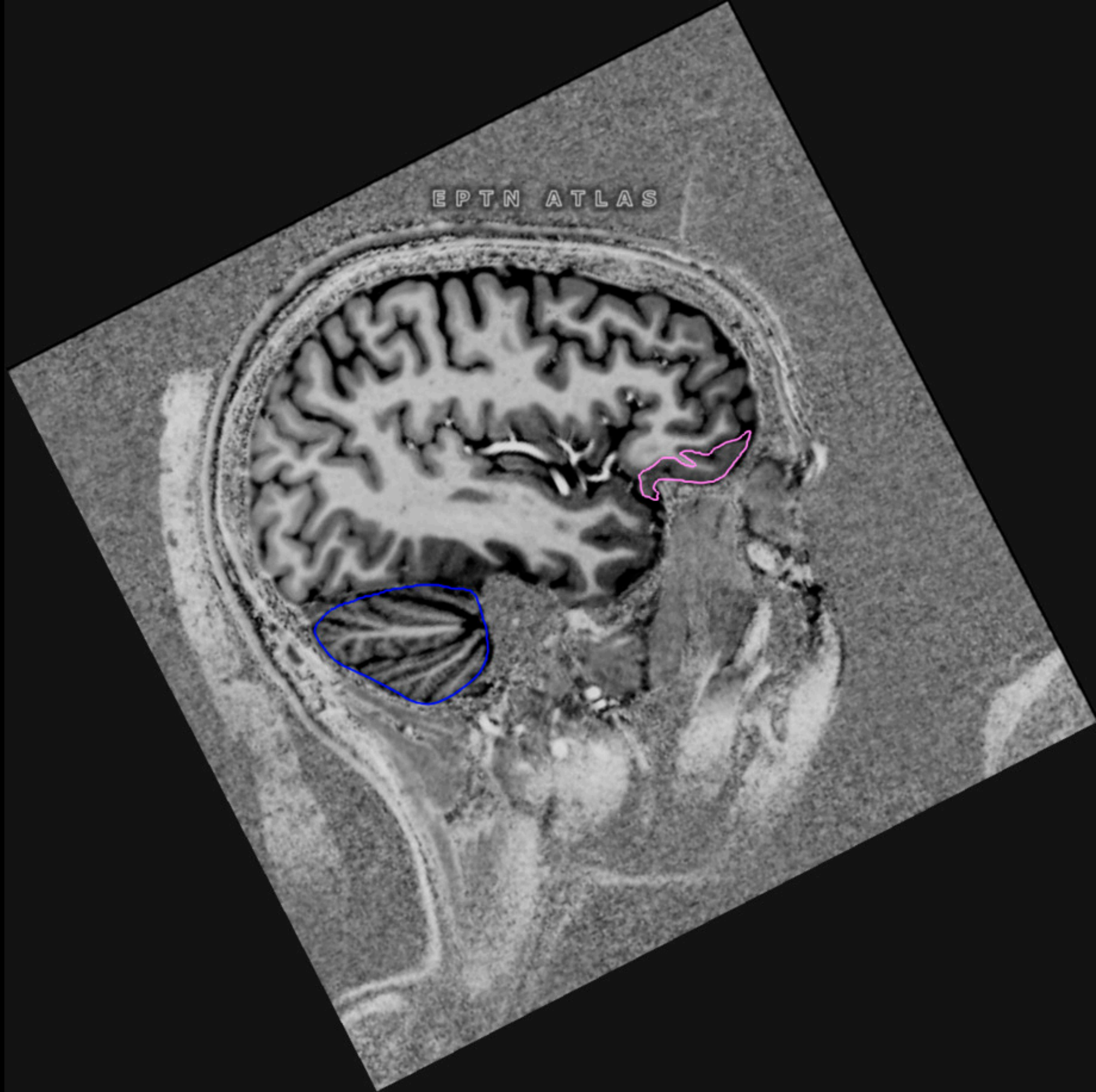



EPTN ATLAS
Amygdala
CaudateNucleus
Cerebellum
Cerebellum_A
Cerebellum_P
Chiasm
Cornea
CorpusCallosum
Fornix
Glnd_lacrimal
Glnd_Pineal
Hippocampus_A
Hippocampus_P
Hypothalamus
Lens
MedullaOblongata
Midbrain
Optic_nerve
Optic_tract
Orbitofrontal
Pituitary
Pons
Retina
Spinal cord
Thalamus
Ventricles

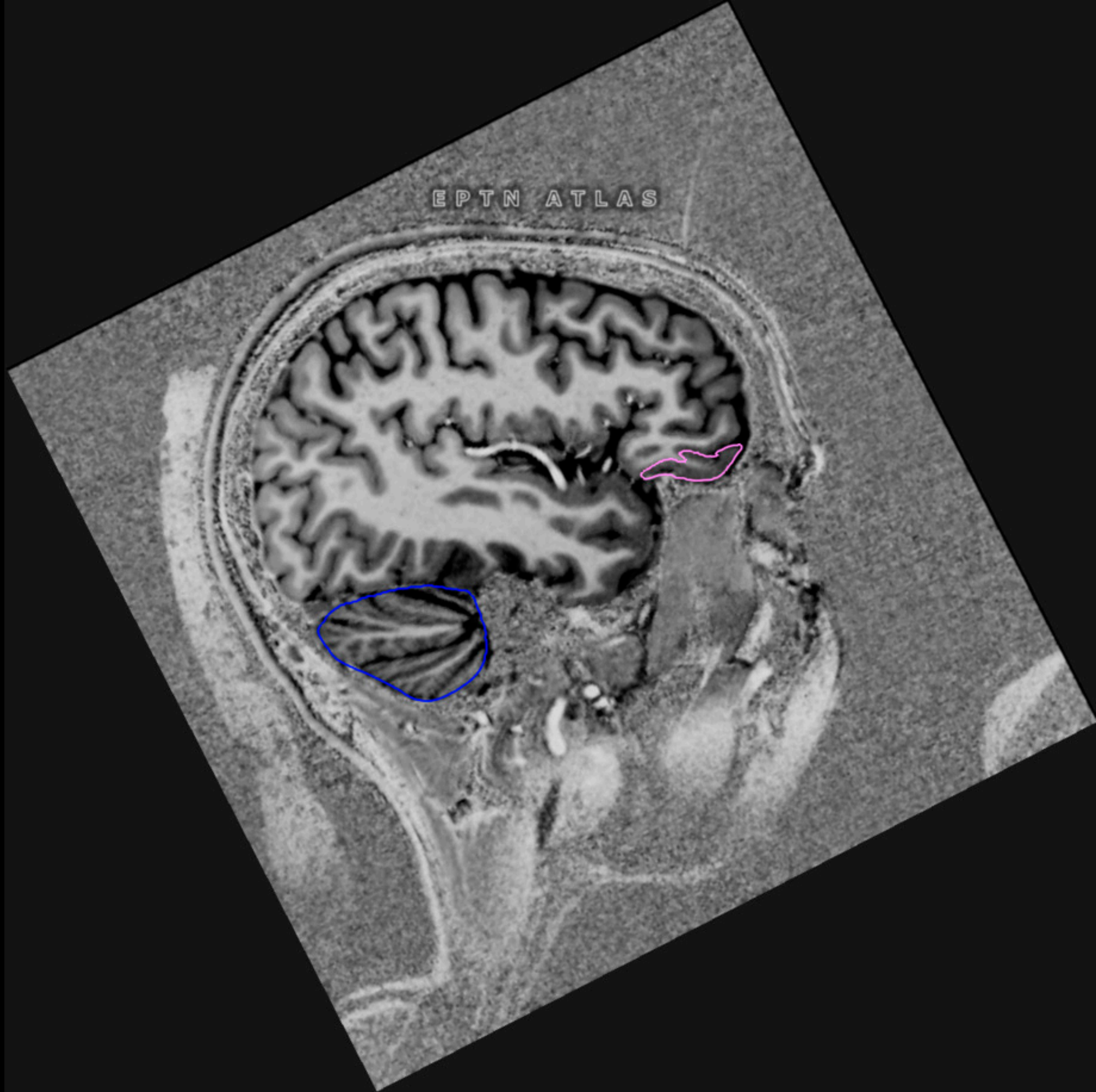
- Amygdala
- CaudateNucleus
- Cerebellum
- Cerebellum_A
- Cerebellum_P
- Chiasm
- Cornea
- CorpusCallosum
- Fornix
- Glnd_lacrimal
- Glnd_Pineal
- Hippocampus_A
- Hippocampus_P
- Hypothalamus
- Lens
- MedullaOblongata
- Midbrain
- Optic_nerve
- Optic_tract
- Orbitofrontal
- Pituitary
- Pons
- Retina
- Spinal cord
- Thalamus
- Ventricles



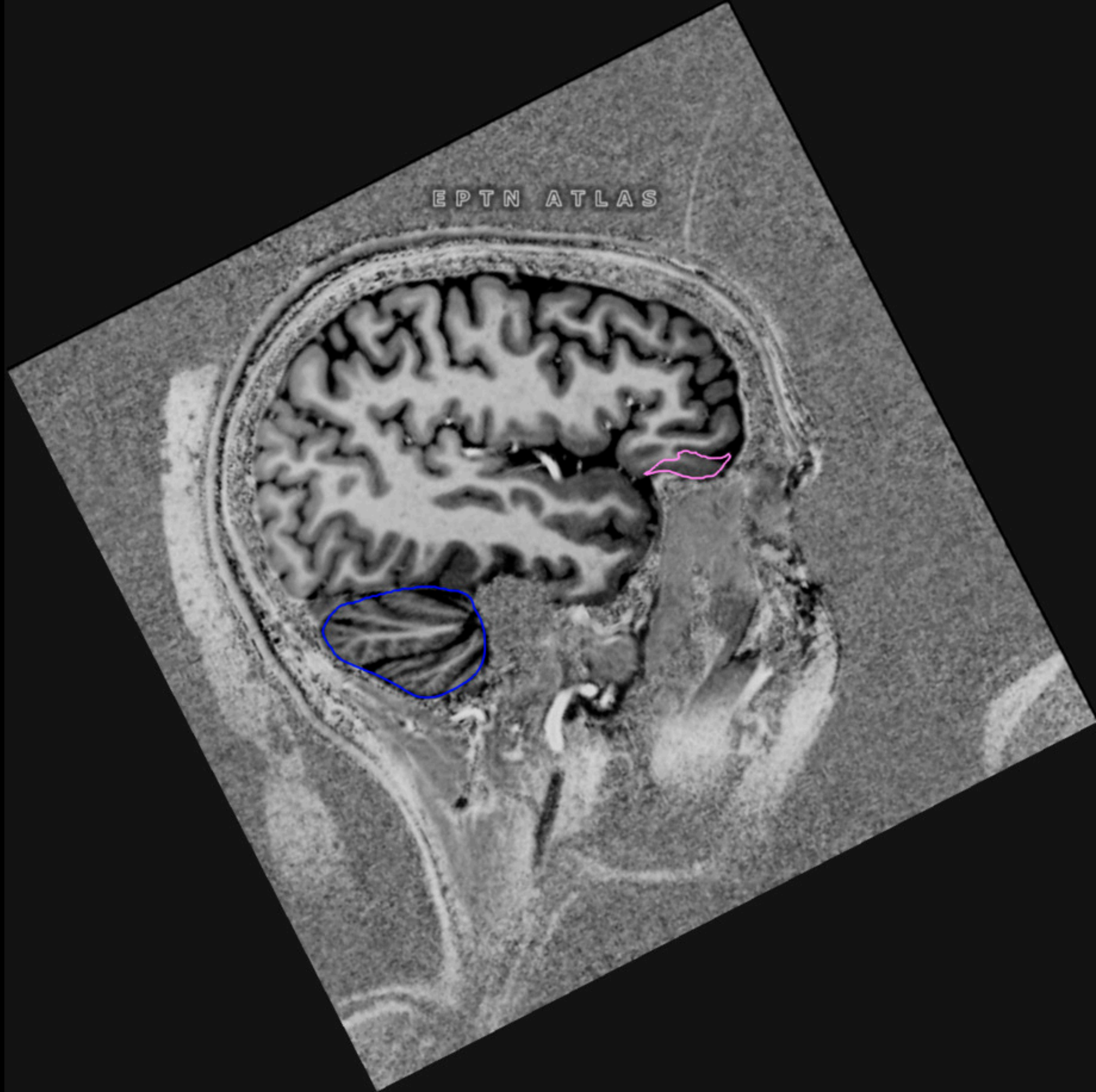
- Amygdala
- CaudateNucleus
- Cerebellum
- Cerebellum_A
- Cerebellum_P
- Chiasm
- Cornea
- CorpusCallosum
- Fornix
- Glnd_lacrimal
- Glnd_Pineal
- Hippocampus_A
- Hippocampus_P
- Hypothalamus
- Lens
- MedullaOblongata
- Midbrain
- Optic_nerve
- Optic_tract
- Orbitofrontal
- Pituitary
- Pons
- Retina
- Spinal cord
- Thalamus
- Ventricles

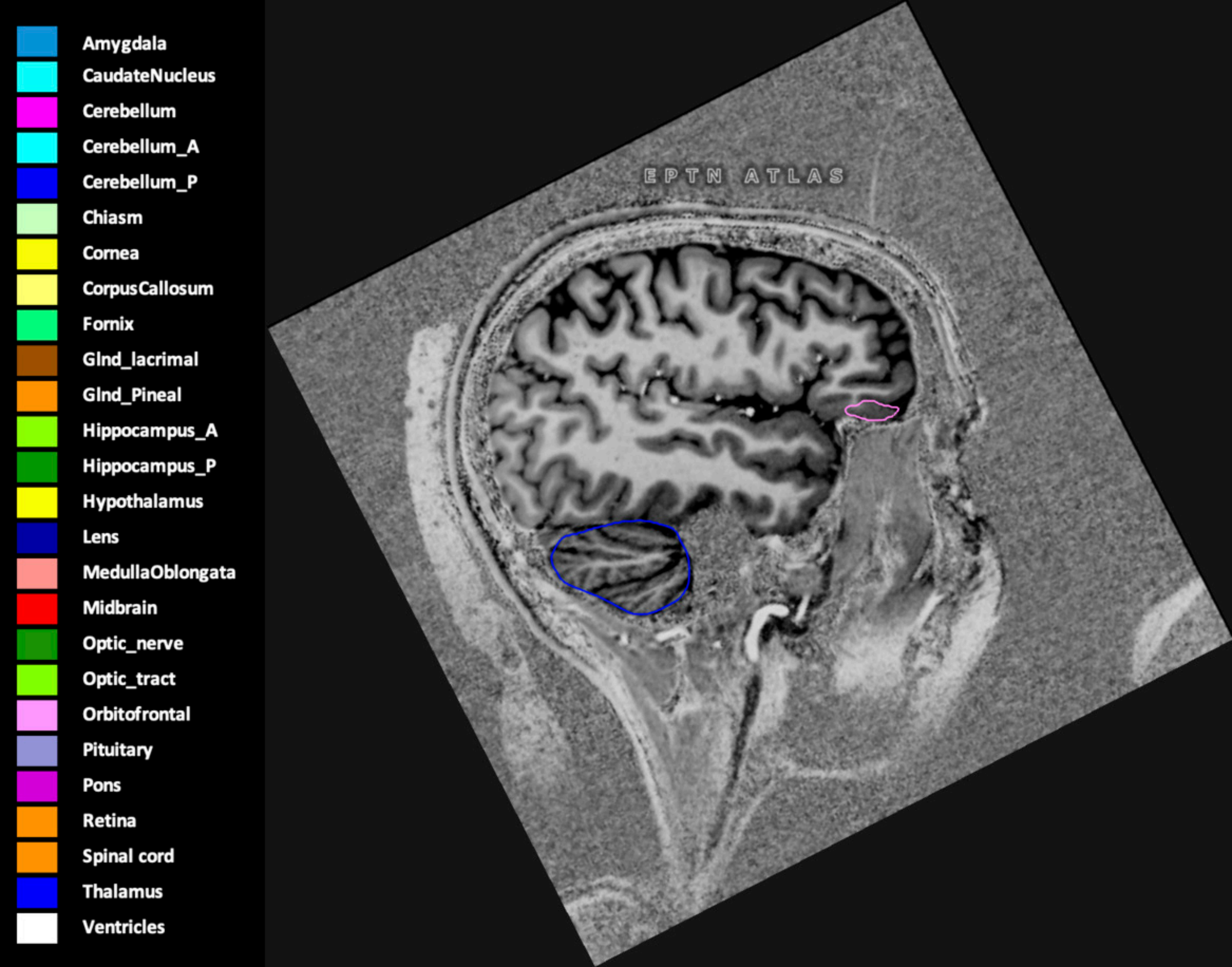


- Amygdala
- CaudateNucleus
- Cerebellum
- Cerebellum_A
- Cerebellum_P
- Chiasm
- Cornea
- CorpusCallosum
- Fornix
- Glnd_lacrimal
- Glnd_Pineal
- Hippocampus_A
- Hippocampus_P
- Hypothalamus
- Lens
- MedullaOblongata
- Midbrain
- Optic_nerve
- Optic_tract
- Orbitofrontal
- Pituitary
- Pons
- Retina
- Spinal cord
- Thalamus
- Ventricles

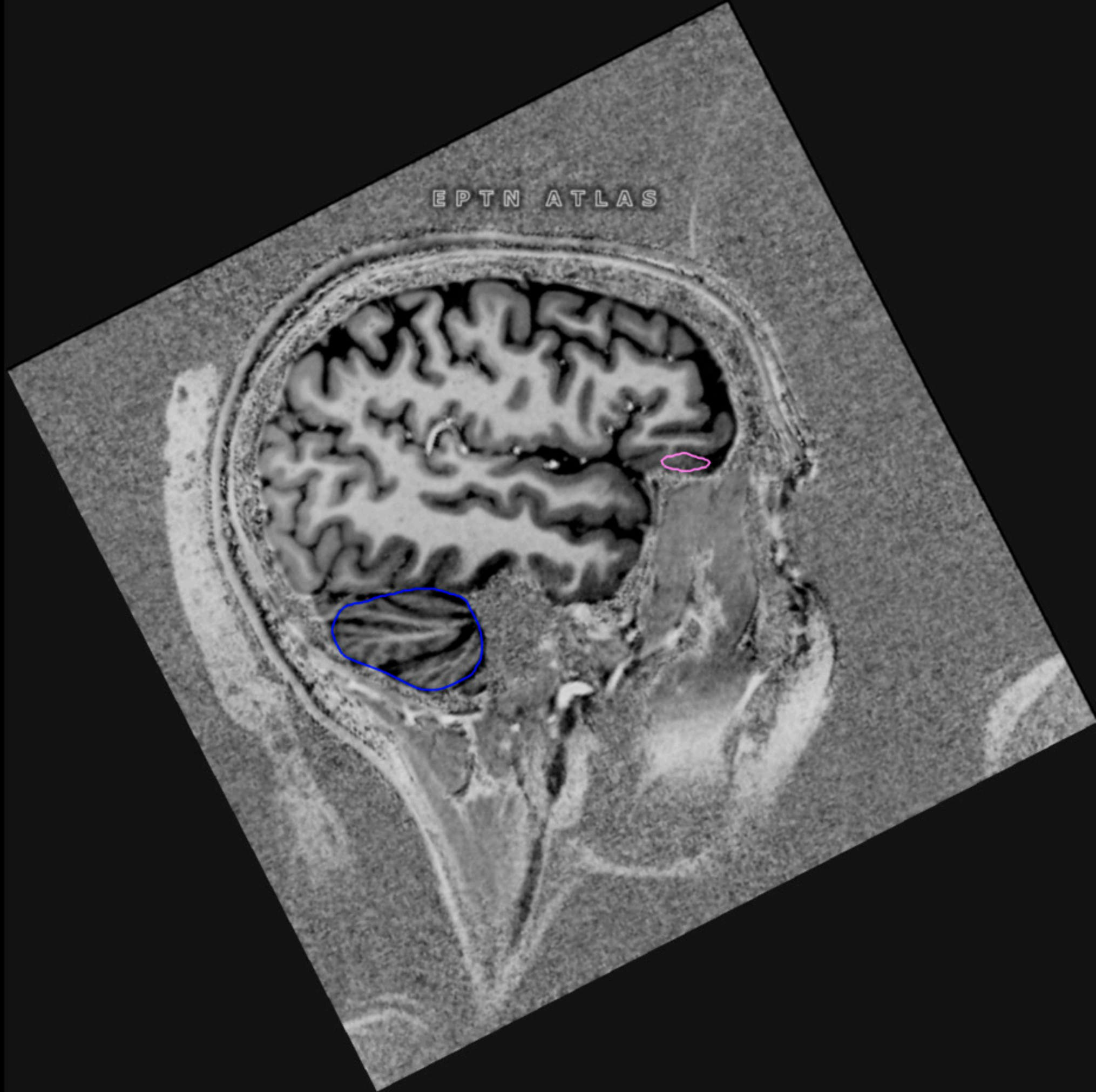


- Amygdala
- CaudateNucleus
- Cerebellum
- Cerebellum_A
- Cerebellum_P
- Chiasm
- Cornea
- CorpusCallosum
- Fornix
- Glnd_lacrimal
- Glnd_Pineal
- Hippocampus_A
- Hippocampus_P
- Hypothalamus
- Lens
- MedullaOblongata
- Midbrain
- Optic_nerve
- Optic_tract
- Orbitofrontal
- Pituitary
- Pons
- Retina
- Spinal cord
- Thalamus
- Ventricles

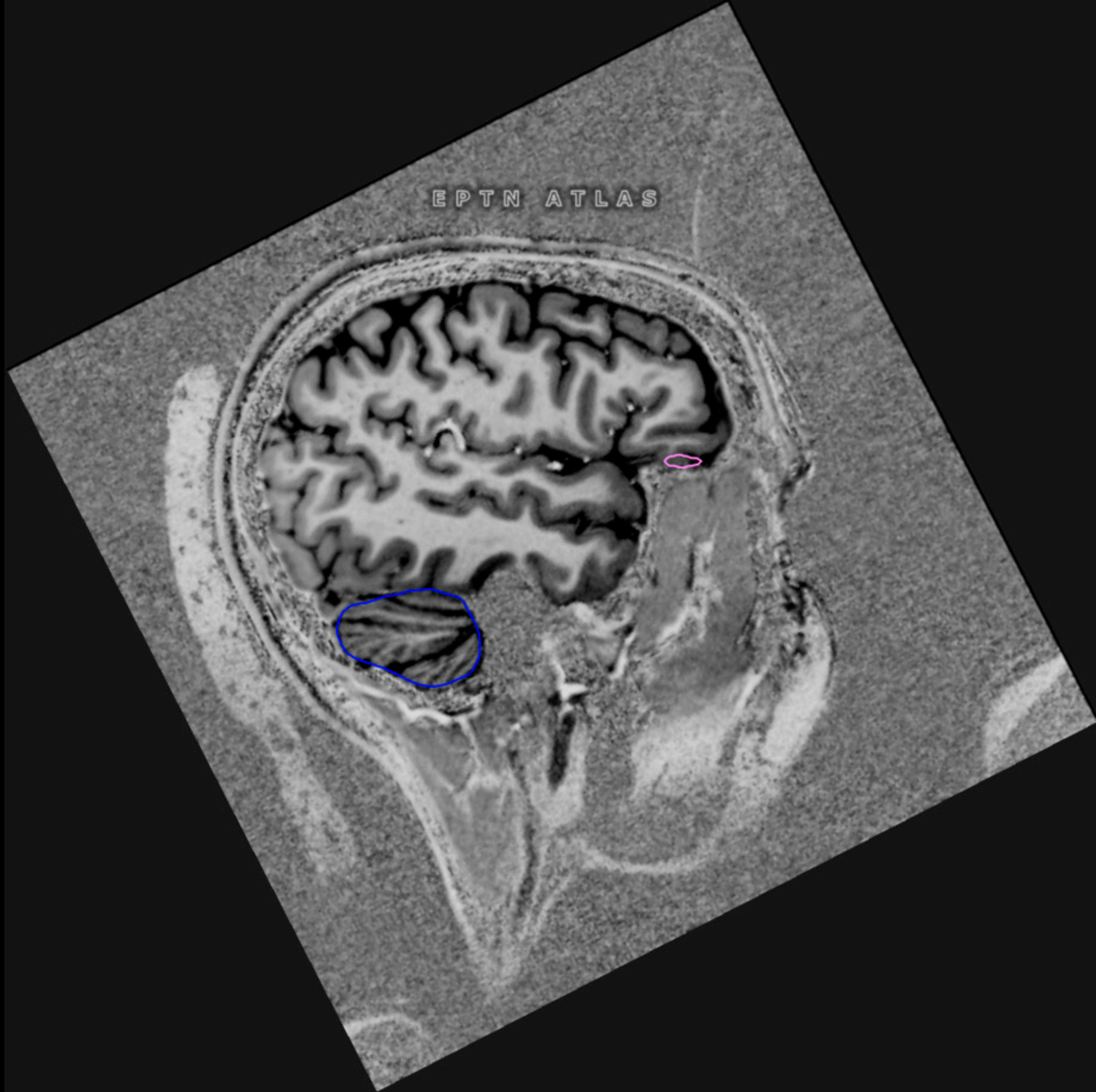


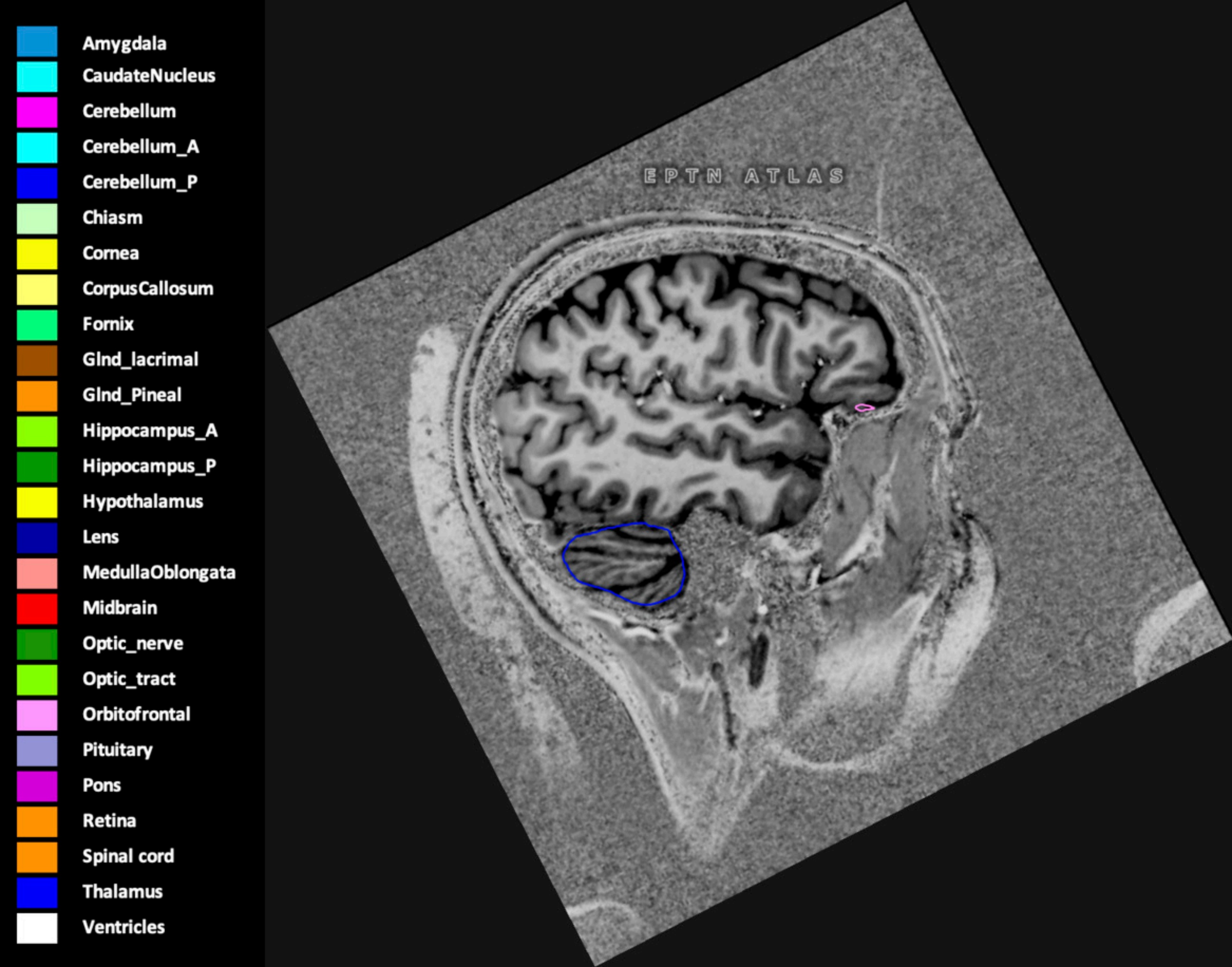

EPTN ATLAS
Amygdala
CaudateNucleus
Cerebellum
Cerebellum_A
Cerebellum_P
Chiasm
Cornea
CorpusCallosum
Fornix
Glnd_lacrimal
Glnd_Pineal
Hippocampus_A
Hippocampus_P
Hypothalamus
Lens
MedullaOblongata
Midbrain
Optic_nerve
Optic_tract
Orbitofrontal
Pituitary
Pons
Retina
Spinal cord
Thalamus
Ventricles

- Amygdala
- CaudateNucleus
- Cerebellum
- Cerebellum_A
- Cerebellum_P
- Chiasm
- Cornea
- CorpusCallosum
- Fornix
- Glnd_lacrimal
- Glnd_Pineal
- Hippocampus_A
- Hippocampus_P
- Hypothalamus
- Lens
- MedullaOblongata
- Midbrain
- Optic_nerve
- Optic_tract
- Orbitofrontal
- Pituitary
- Pons
- Retina
- Spinal cord
- Thalamus
- Ventricles

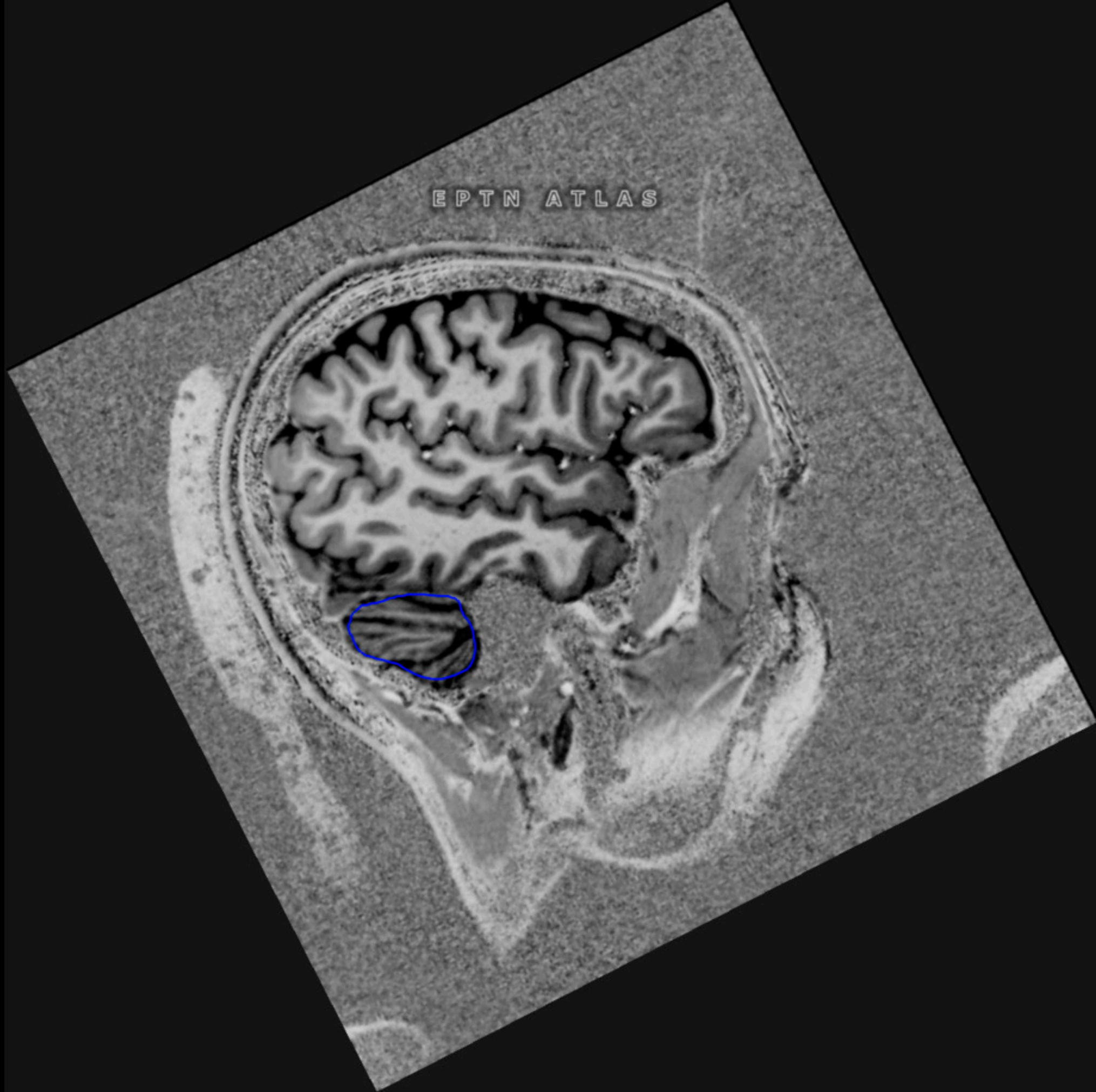


- Amygdala
- CaudateNucleus
- Cerebellum
- Cerebellum_A
- Cerebellum_P
- Chiasm
- Cornea
- CorpusCallosum
- Fornix
- Glnd_lacrimal
- Glnd_Pineal
- Hippocampus_A
- Hippocampus_P
- Hypothalamus
- Lens
- MedullaOblongata
- Midbrain
- Optic_nerve
- Optic_tract
- Orbitofrontal
- Pituitary
- Pons
- Retina
- Spinal cord
- Thalamus
- Ventricles

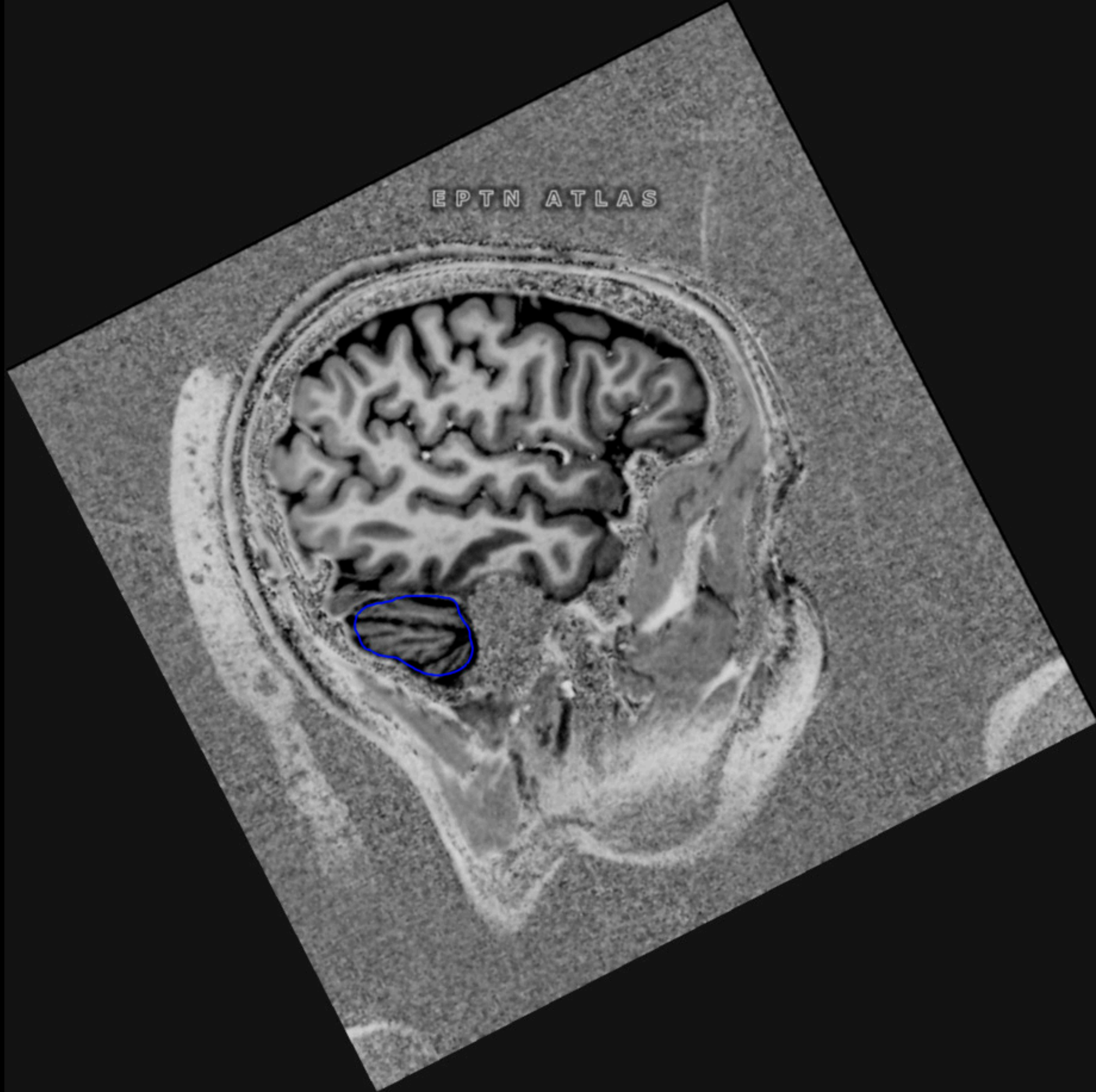



EPTN ATLAS
Amygdala
CaudateNucleus
Cerebellum
Cerebellum_A
Cerebellum_P
Chiasm
Cornea
CorpusCallosum
Fornix
Glnd_lacrimal
Glnd_Pineal
Hippocampus_A
Hippocampus_P
Hypothalamus
Lens
MedullaOblongata
Midbrain
Optic_nerve
Optic_tract
Orbitofrontal
Pituitary
Pons
Retina
Spinal cord
Thalamus
Ventricles

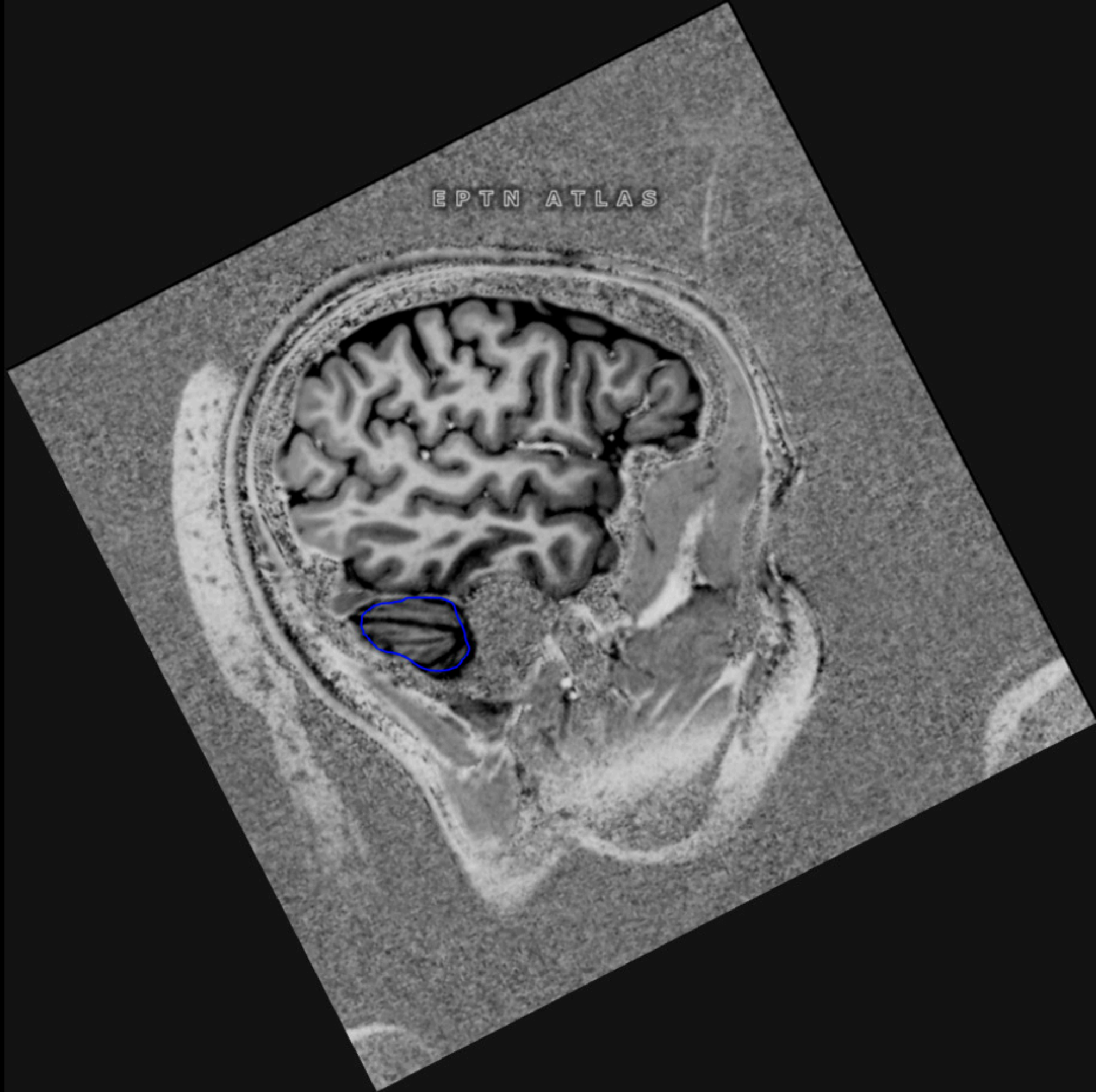
- Amygdala
- CaudateNucleus
- Cerebellum
- Cerebellum_A
- Cerebellum_P
- Chiasm
- Cornea
- CorpusCallosum
- Fornix
- Glnd_lacrimal
- Glnd_Pineal
- Hippocampus_A
- Hippocampus_P
- Hypothalamus
- Lens
- MedullaOblongata
- Midbrain
- Optic_nerve
- Optic_tract
- Orbitofrontal
- Pituitary
- Pons
- Retina
- Spinal cord
- Thalamus
- Ventricles



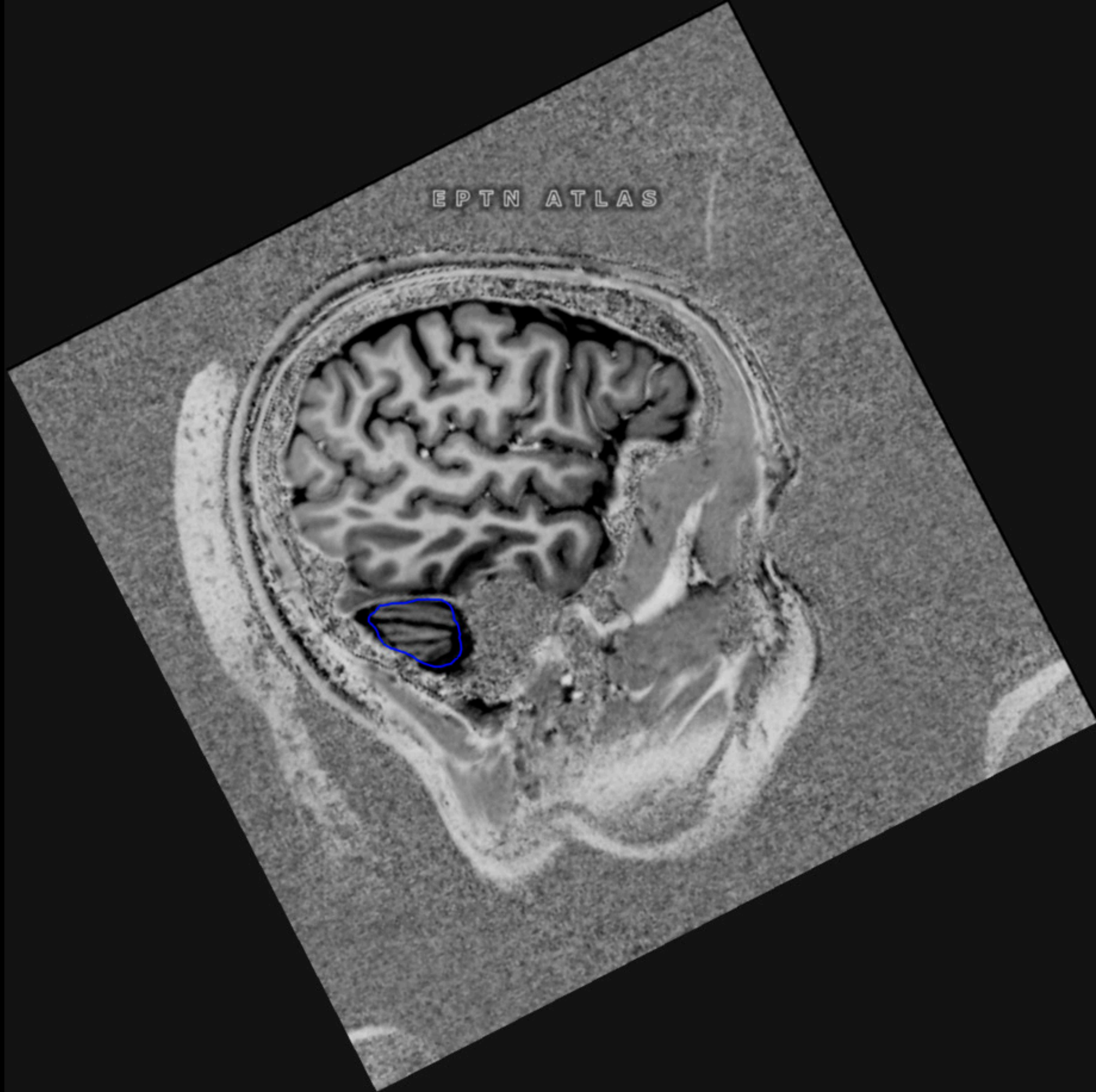
- Amygdala
- CaudateNucleus
- Cerebellum
- Cerebellum_A
- Cerebellum_P
- Chiasm
- Cornea
- CorpusCallosum
- Fornix
- Glnd_lacrimal
- Glnd_Pineal
- Hippocampus_A
- Hippocampus_P
- Hypothalamus
- Lens
- MedullaOblongata
- Midbrain
- Optic_nerve
- Optic_tract
- Orbitofrontal
- Pituitary
- Pons
- Retina
- Spinal cord
- Thalamus
- Ventricles

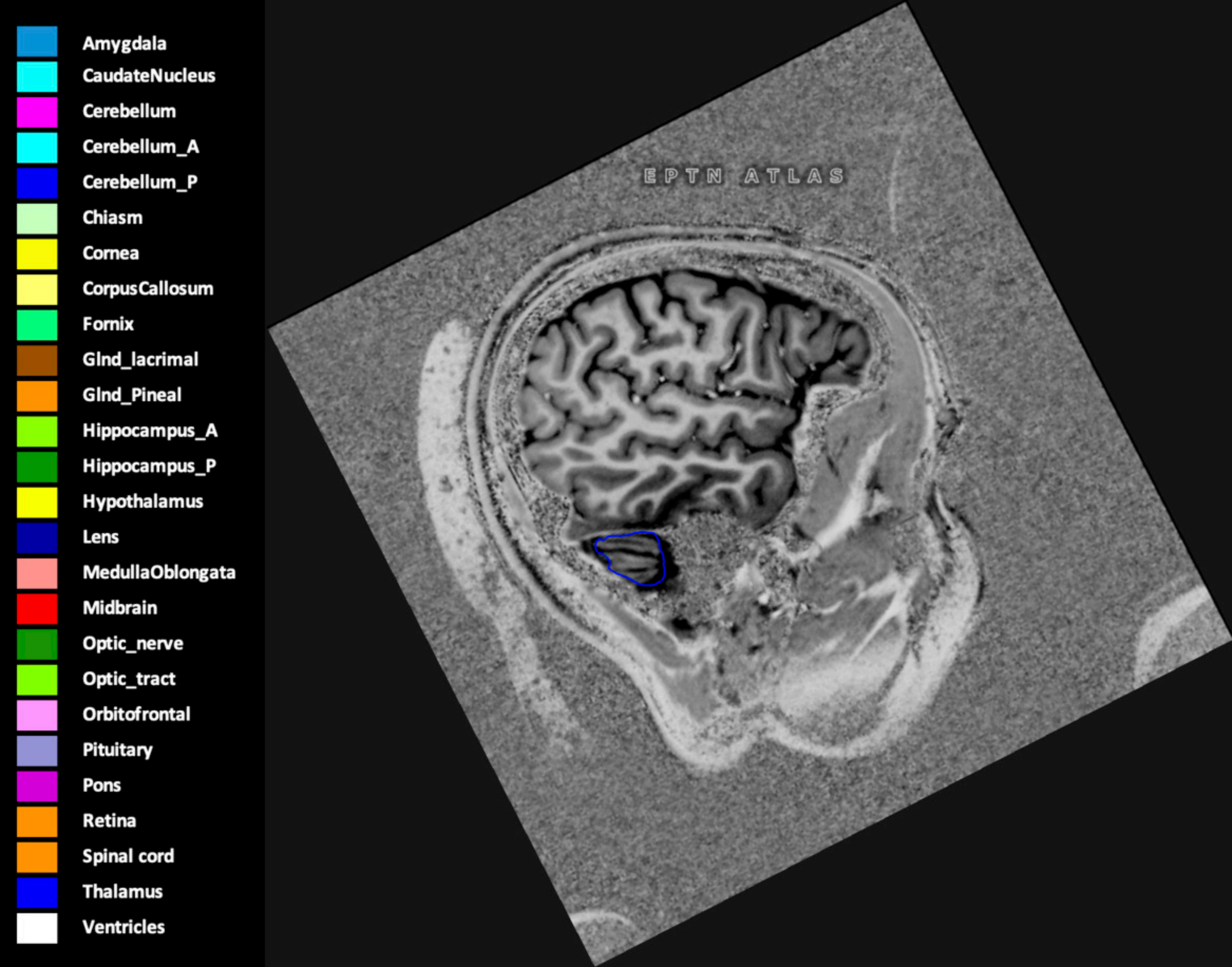


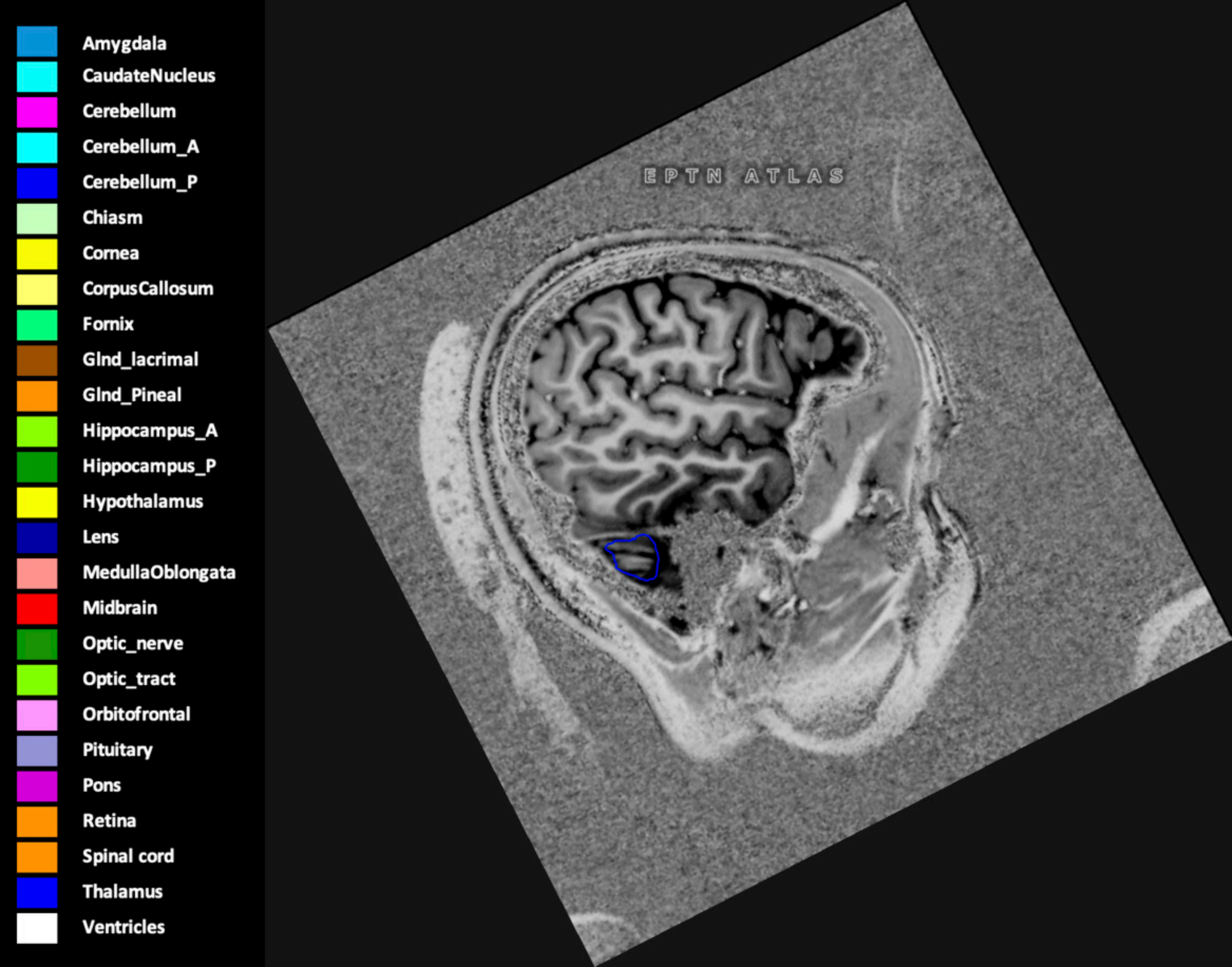
Amygdala
CaudateNucleus
Cerebellum
Cerebellum_A
Cerebellum_P
Chiasm
Cornea
CorpusCallosum
Fornix
Glnd_lacrimal
Glnd_Pineal
Hippocampus_A
Hippocampus_P
Hypothalamus
Lens
MedullaOblongata
Midbrain
Optic_nerve
Optic_tract
Orbitofrontal
Pituitary
Pons
Retina
Spinal cord
Thalamus
Ventricles

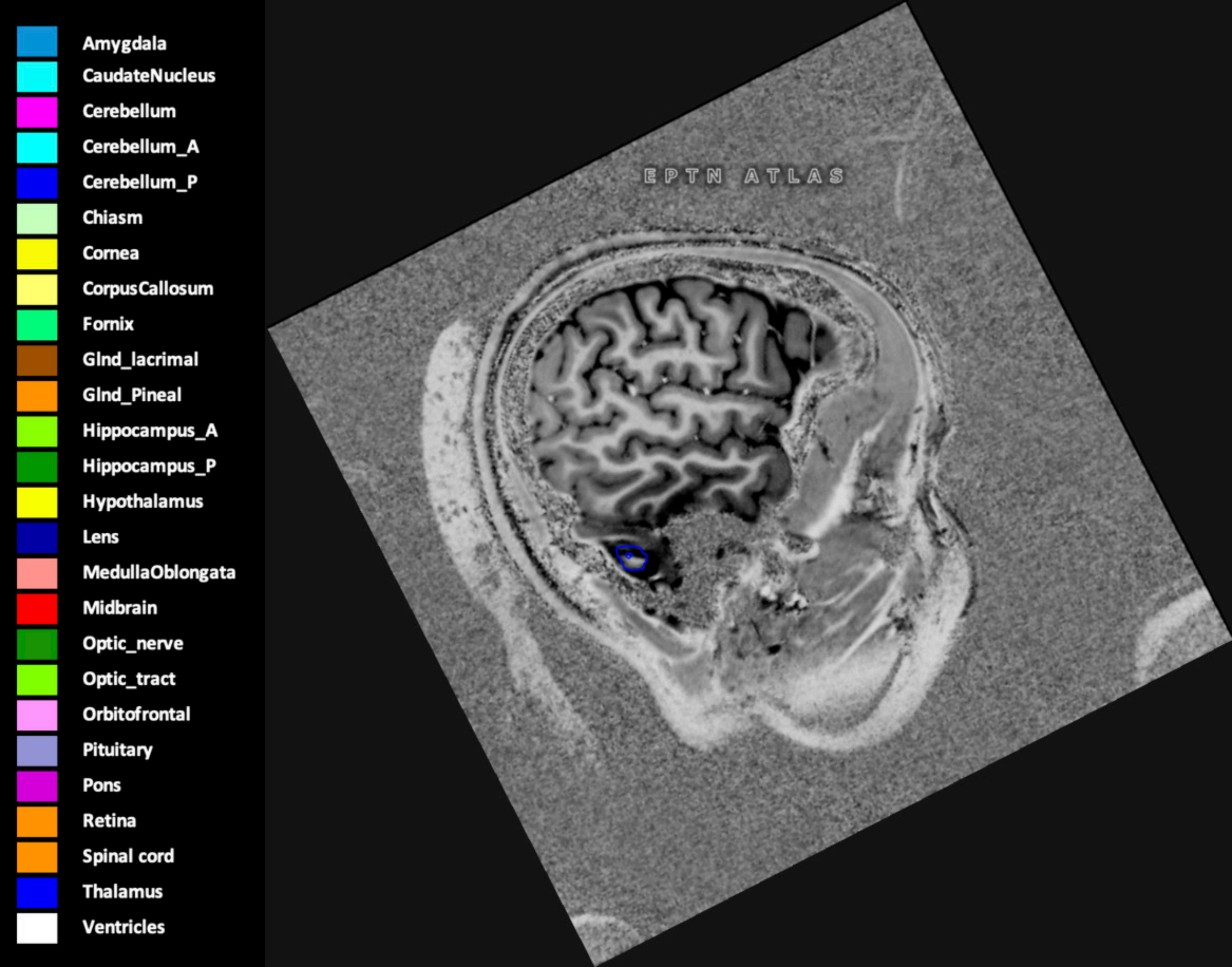


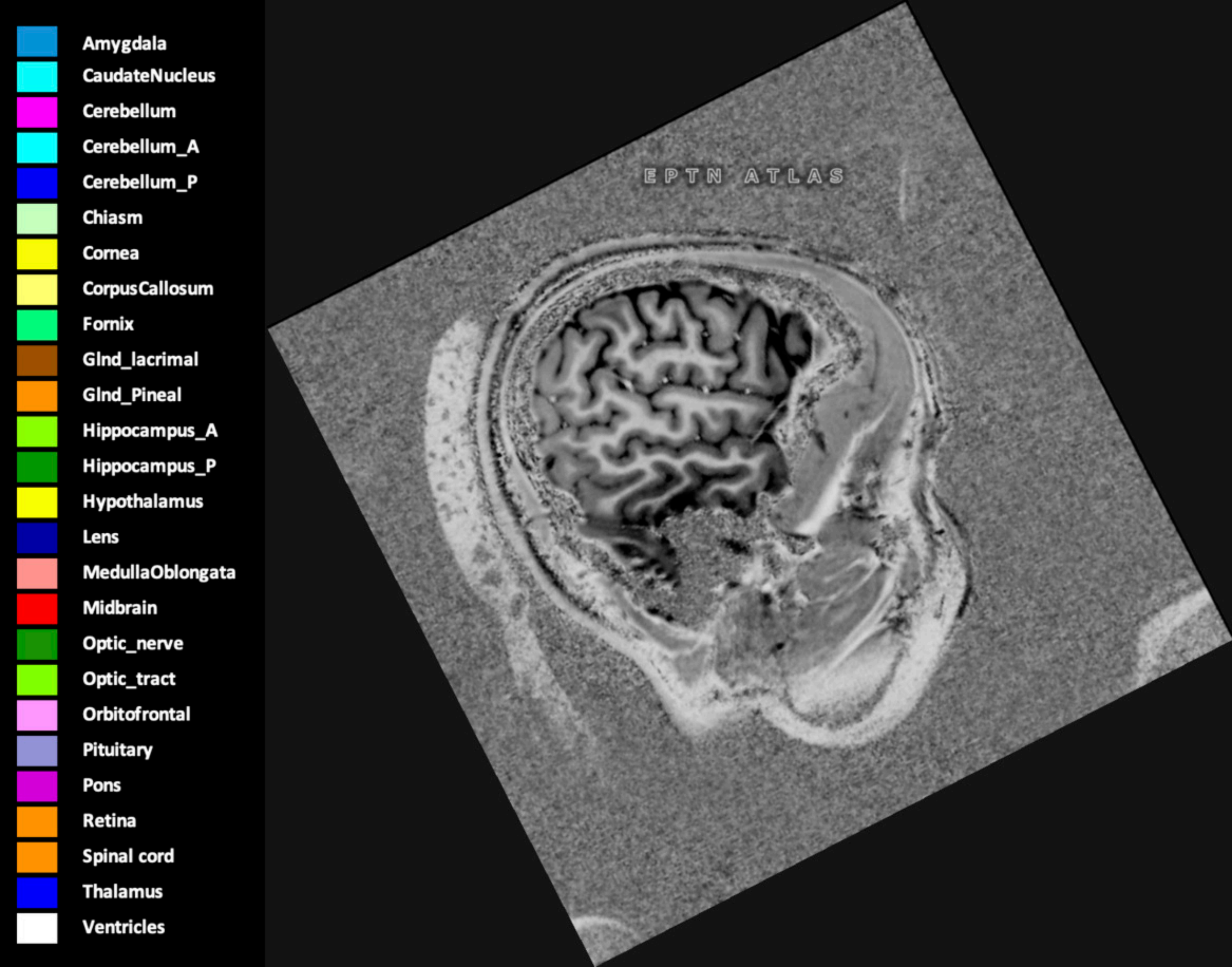
- Amygdala
- CaudateNucleus
- Cerebellum
- Cerebellum_A
- Cerebellum_P
- Chiasm
- Cornea
- CorpusCallosum
- Fornix
- Glnd_lacrimal
- Glnd_Pineal
- Hippocampus_A
- Hippocampus_P
- Hypothalamus
- Lens
- MedullaOblongata
- Midbrain
- Optic_nerve
- Optic_tract
- Orbitofrontal
- Pituitary
- Pons
- Retina
- Spinal cord
- Thalamus
- Ventricles

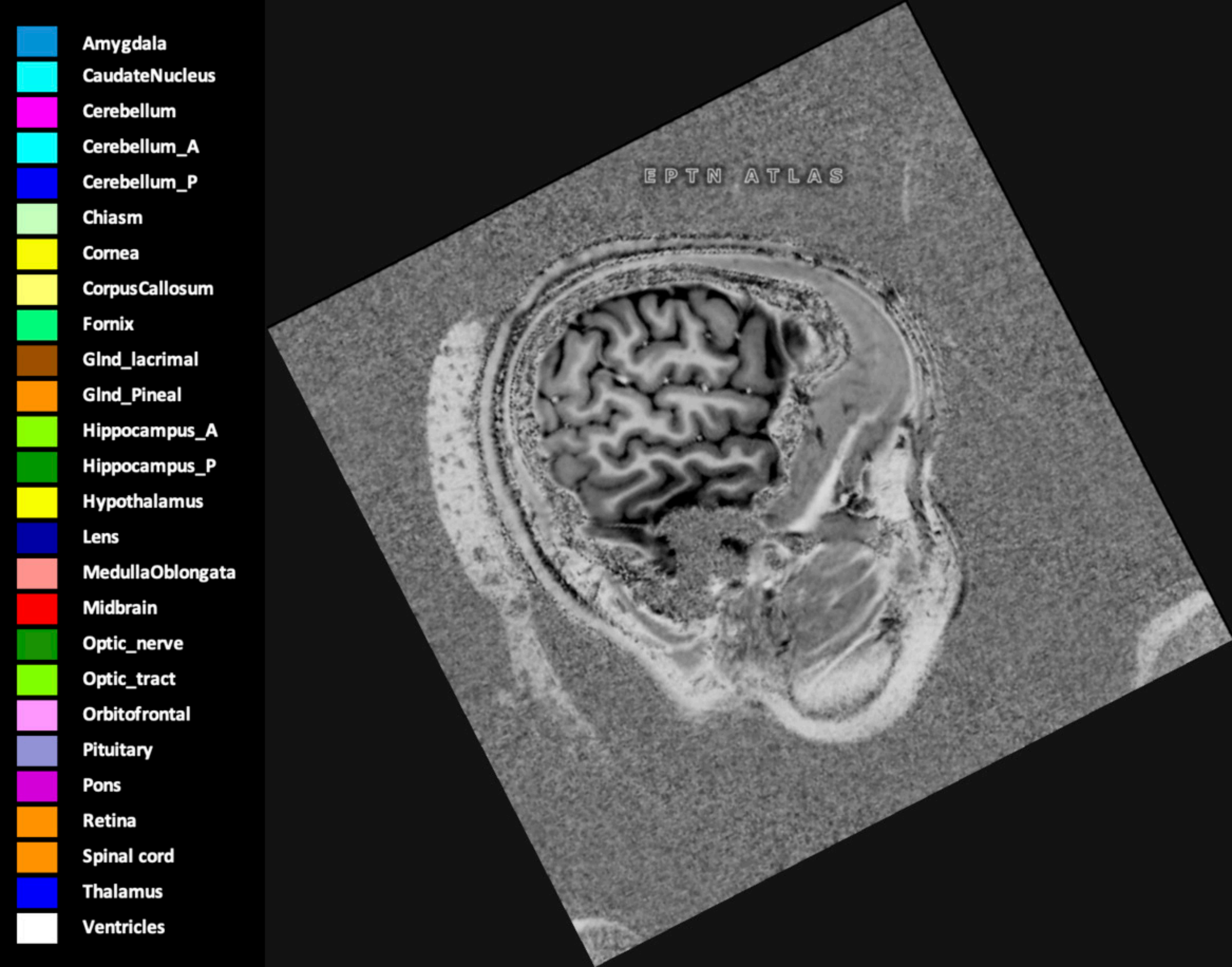


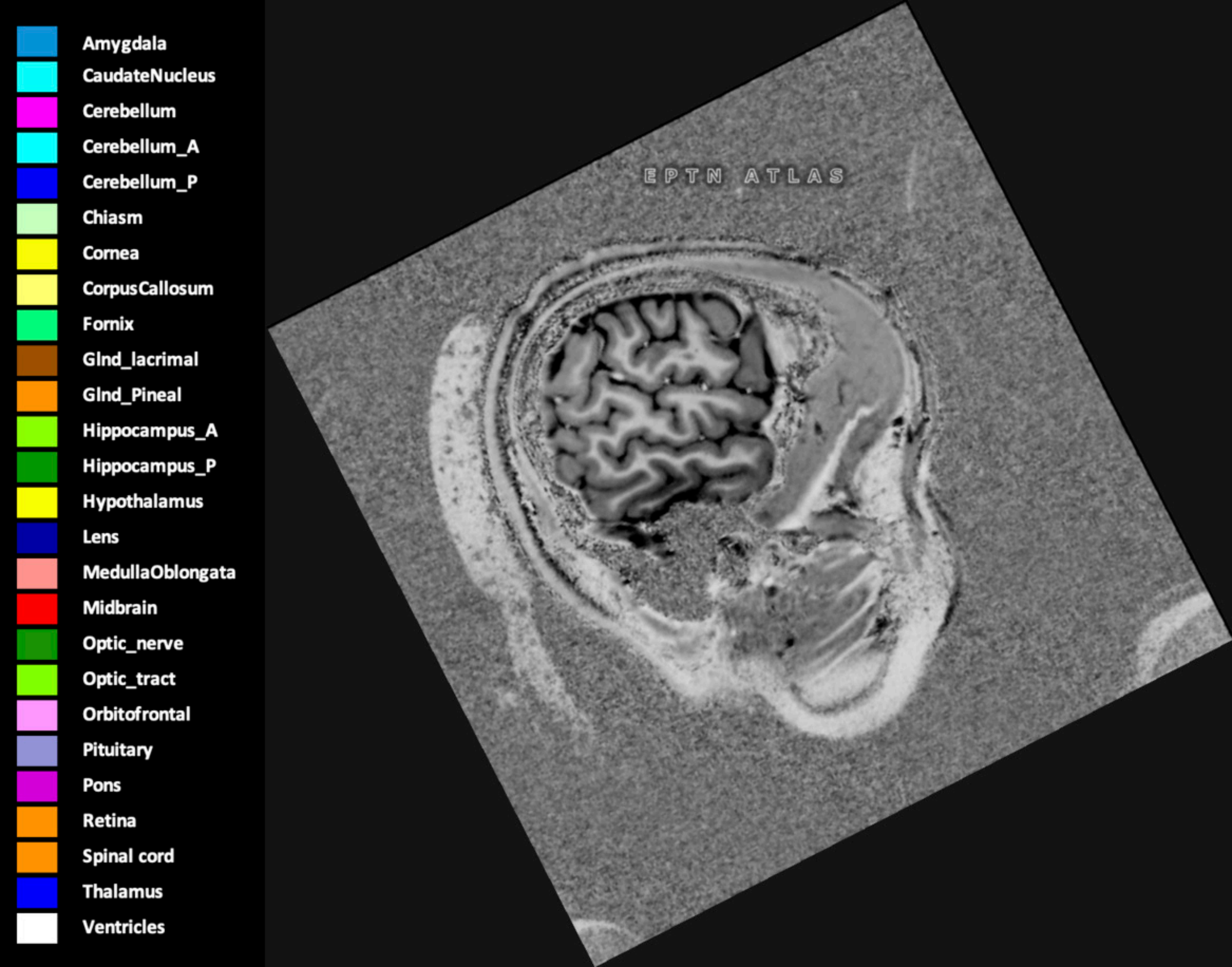

EPTN ATLAS
Amygdala
CaudateNucleus
Cerebellum
Cerebellum_A
Cerebellum_P
Chiasm
Cornea
CorpusCallosum
Fornix
Glnd_lacrimal
Glnd_Pineal
Hippocampus_A
Hippocampus_P
Hypothalamus
Lens
MedullaOblongata
Midbrain
Optic_nerve
Optic_tract
Orbitofrontal
Pituitary
Pons
Retina
Spinal cord
Thalamus
Ventricles


Amygdala
CaudateNucleus
Cerebellum
Cerebellum_A
Cerebellum_P
Chiasm
Cornea
CorpusCallosum
Fornix
Glnd_lacrimal
Glnd_Pineal
Hippocampus_A
Hippocampus_P
Hypothalamus
Lens
MedullaOblongata
Midbrain
Optic_nerve
Optic_tract
Orbitofrontal
Pituitary
Pons
Retina
Spinal cord
Thalamus
Ventricles
EPTN ATLAS

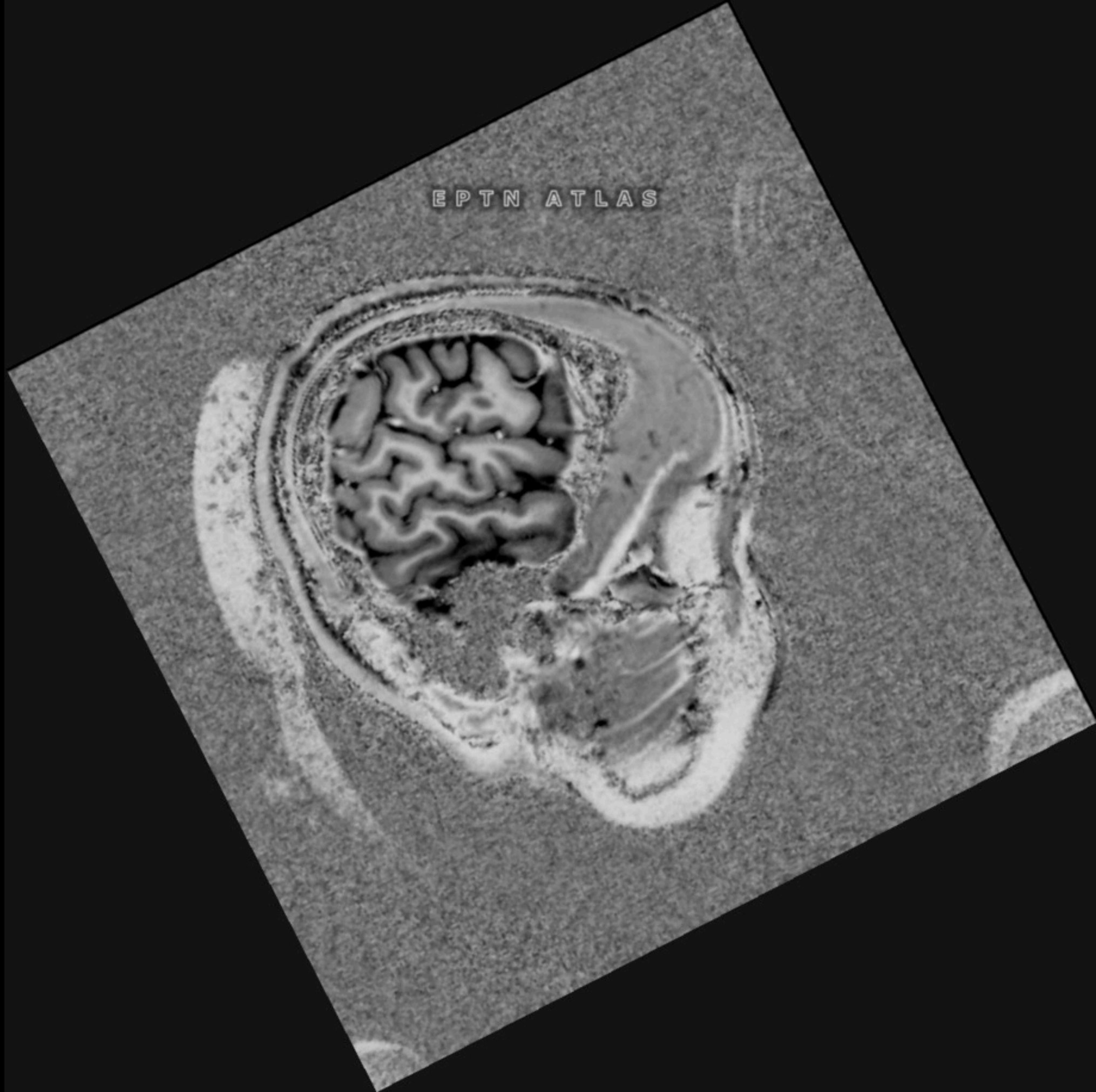

Amygdala
CaudateNucleus
Cerebellum
Cerebellum_A
Cerebellum_P
Chiasm
Cornea
CorpusCallosum
Fornix
Glnd_lacrimal
Glnd_Pineal
Hippocampus_A
Hippocampus_P
Hypothalamus
Lens
MedullaOblongata
Midbrain
Optic_nerve
Optic_tract
Orbitofrontal
Pituitary
Pons
Retina
Spinal cord
Thalamus
Ventricles
EPTN ATLAS


EPTN ATLAS
Amygdala
CaudateNucleus
Cerebellum
Cerebellum_A
Cerebellum_P
Chiasm
Cornea
CorpusCallosum
Fornix
Glnd_lacrimal
Glnd_Pineal
Hippocampus_A
Hippocampus_P
Hypothalamus
Lens
MedullaOblongata
Midbrain
Optic_nerve
Optic_tract
Orbitofrontal
Pituitary
Pons
Retina
Spinal cord
Thalamus
Ventricles

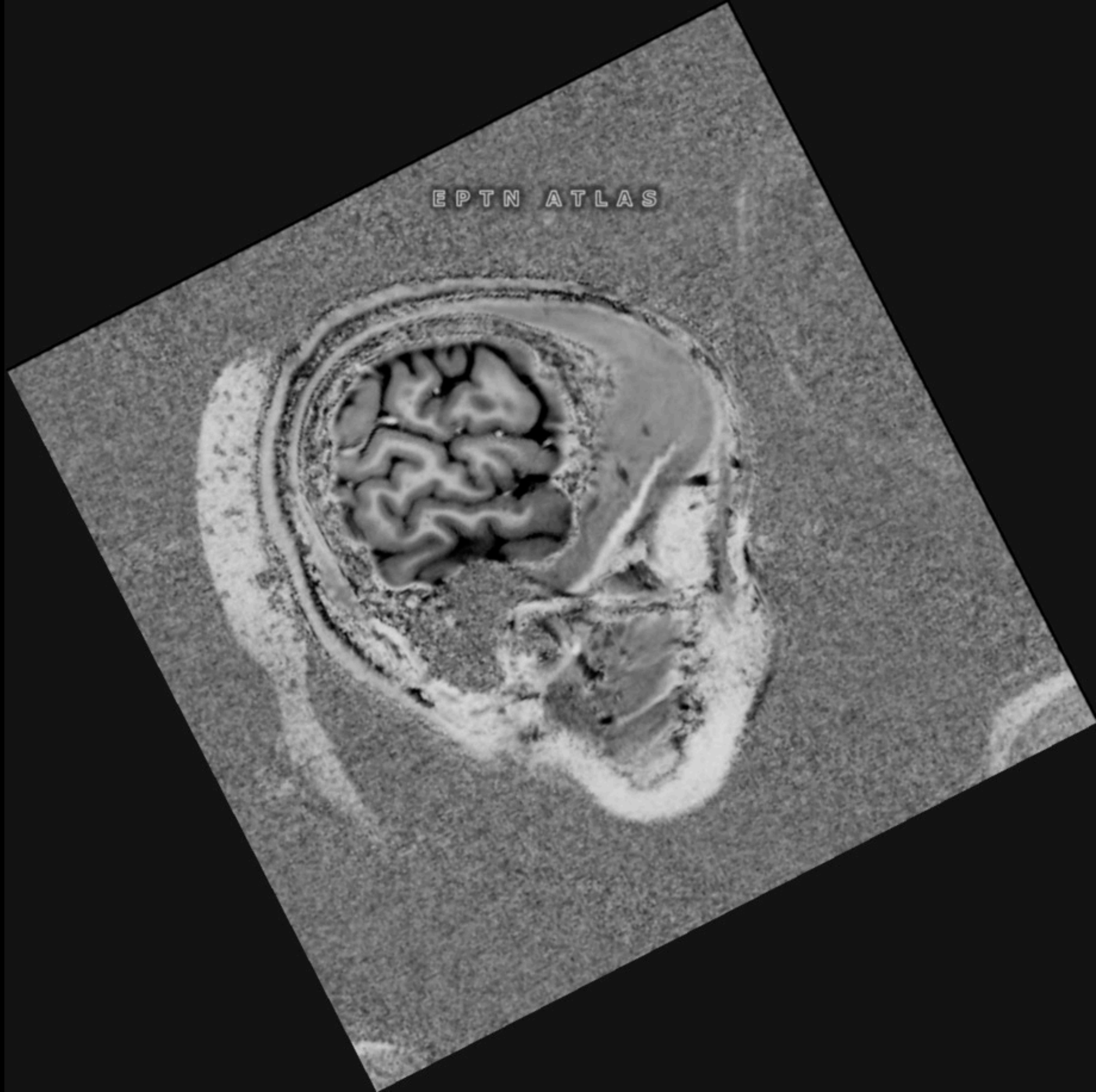

EPTN ATLAS
Amygdala
CaudateNucleus
Cerebellum
Cerebellum_A
Cerebellum_P
Chiasm
Cornea
CorpusCallosum
Fornix
Glnd_lacrimal
Glnd_Pineal
Hippocampus_A
Hippocampus_P
Hypothalamus
Lens
MedullaOblongata
Midbrain
Optic_nerve
Optic_tract
Orbitofrontal
Pituitary
Pons
Retina
Spinal cord
Thalamus
Ventricles

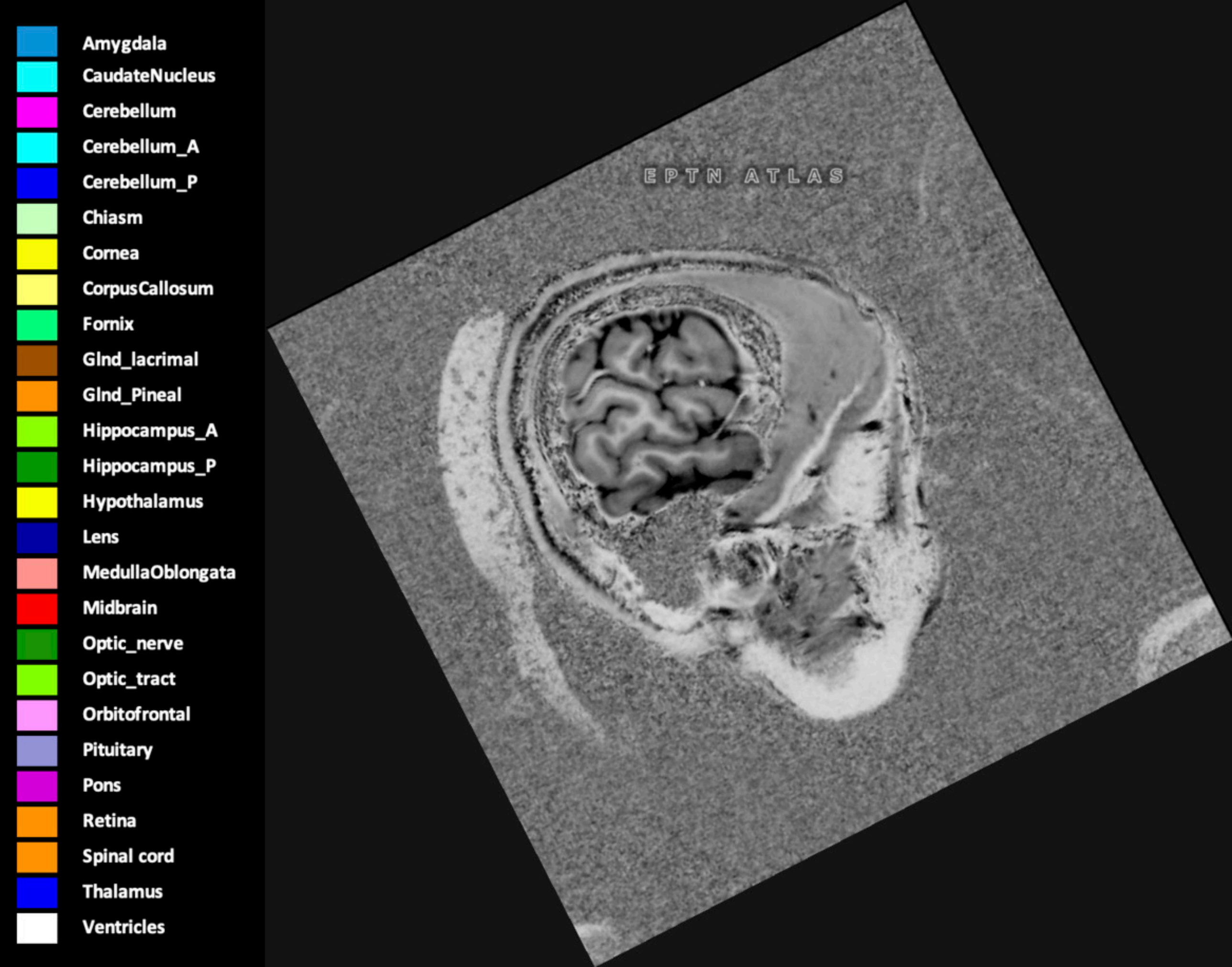

EPTN ATLAS
Amygdala
CaudateNucleus
Cerebellum
Cerebellum_A
Cerebellum_P
Chiasm
Cornea
CorpusCallosum
Fornix
Glnd_lacrimal
Glnd_Pineal
Hippocampus_A
Hippocampus_P
Hypothalamus
Lens
MedullaOblongata
Midbrain
Optic_nerve
Optic_tract
Orbitofrontal
Pituitary
Pons
Retina
Spinal cord
Thalamus
Ventricles

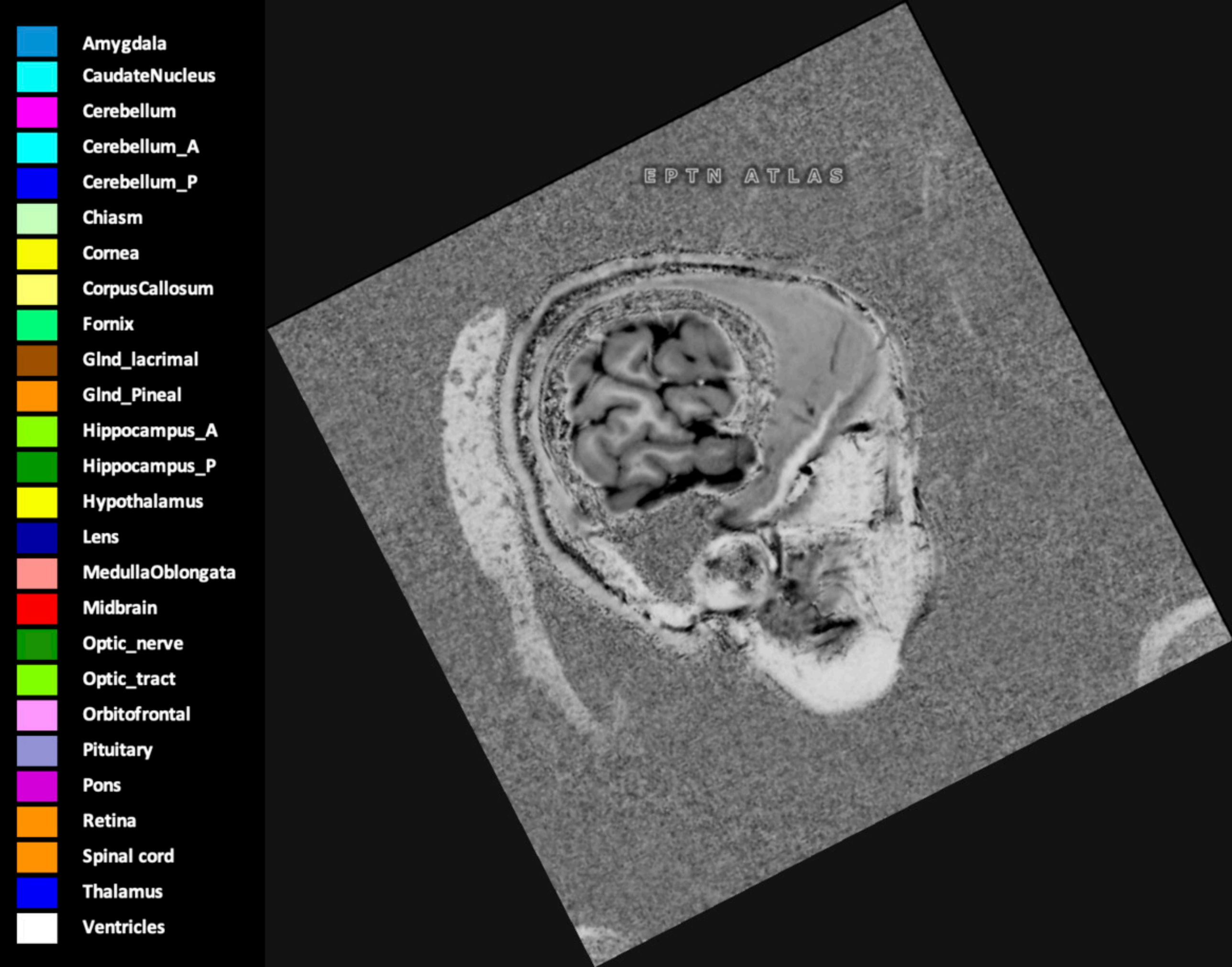
- Amygdala
- CaudateNucleus
- Cerebellum
- Cerebellum_A
- Cerebellum_P
- Chiasm
- Cornea
- CorpusCallosum
- Fornix
- Glnd_lacrimal
- Glnd_Pineal
- Hippocampus_A
- Hippocampus_P
- Hypothalamus
- Lens
- MedullaOblongata
- Midbrain
- Optic_nerve
- Optic_tract
- Orbitofrontal
- Pituitary
- Pons
- Retina
- Spinal cord
- Thalamus
- Ventricles

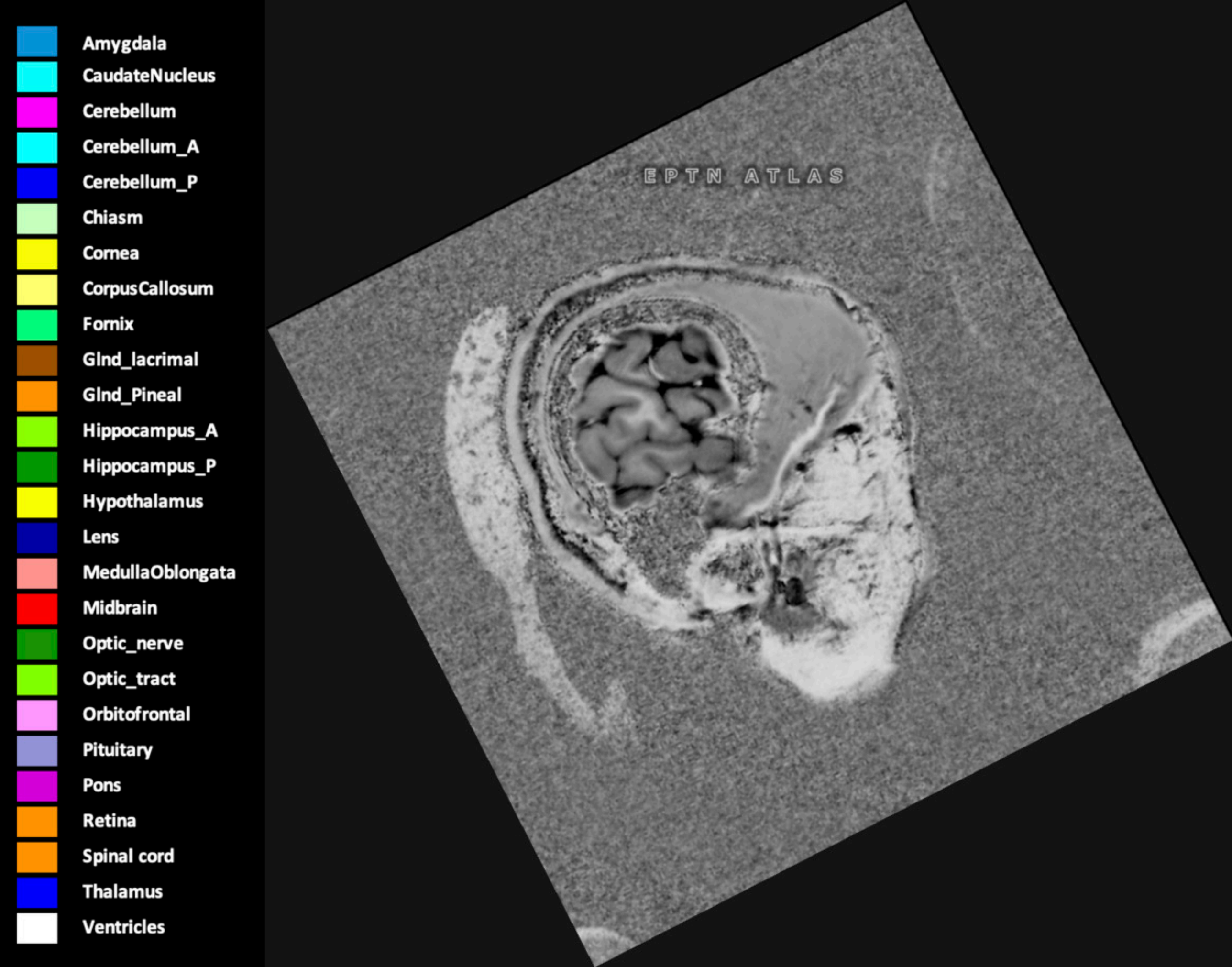


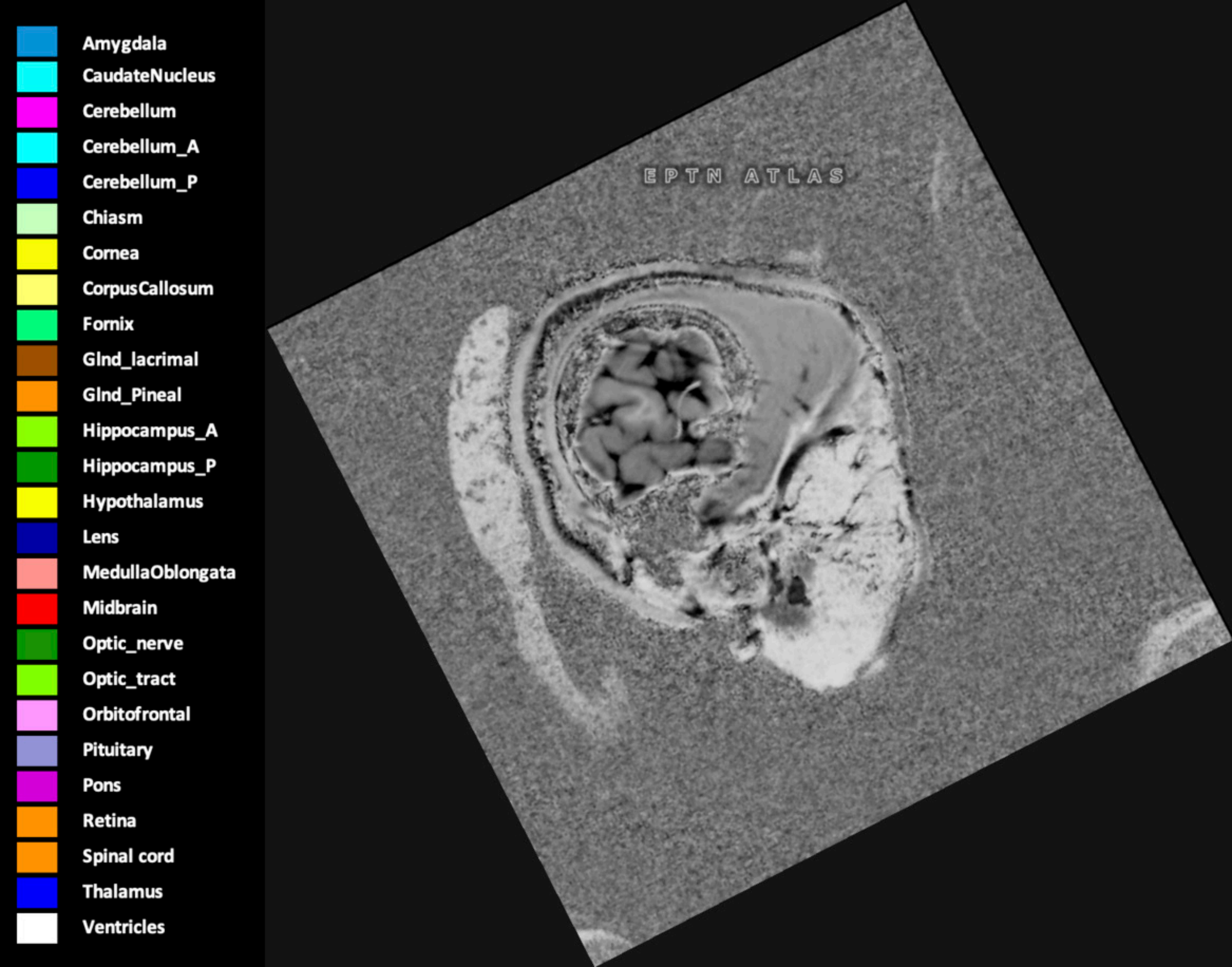
- Amygdala
- CaudateNucleus
- Cerebellum
- Cerebellum_A
- Cerebellum_P
- Chiasm
- Cornea
- CorpusCallosum
- Fornix
- Glnd_lacrimal
- Glnd_Pineal
- Hippocampus_A
- Hippocampus_P
- Hypothalamus
- Lens
- MedullaOblongata
- Midbrain
- Optic_nerve
- Optic_tract
- Orbitofrontal
- Pituitary
- Pons
- Retina
- Spinal cord
- Thalamus
- Ventricles

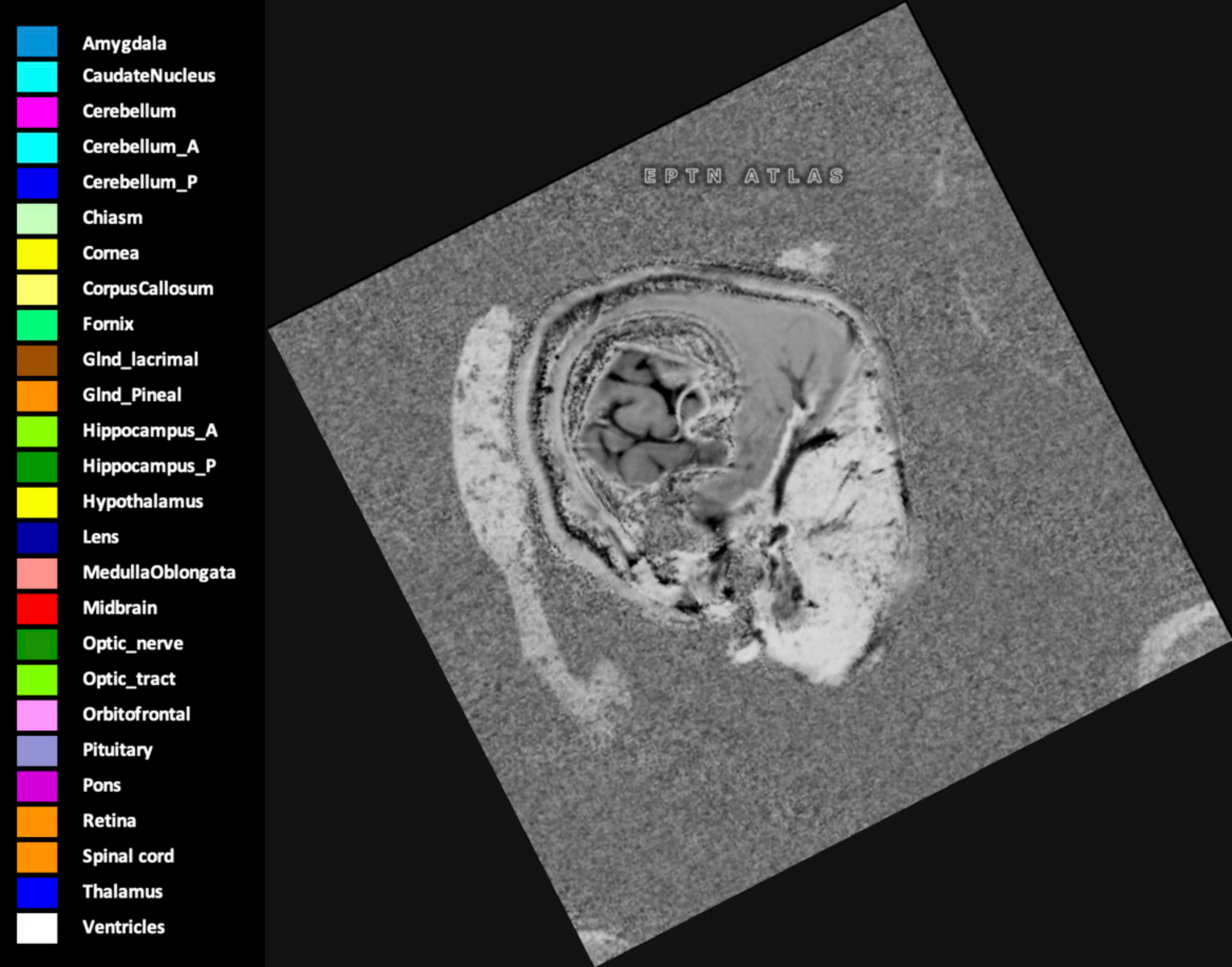


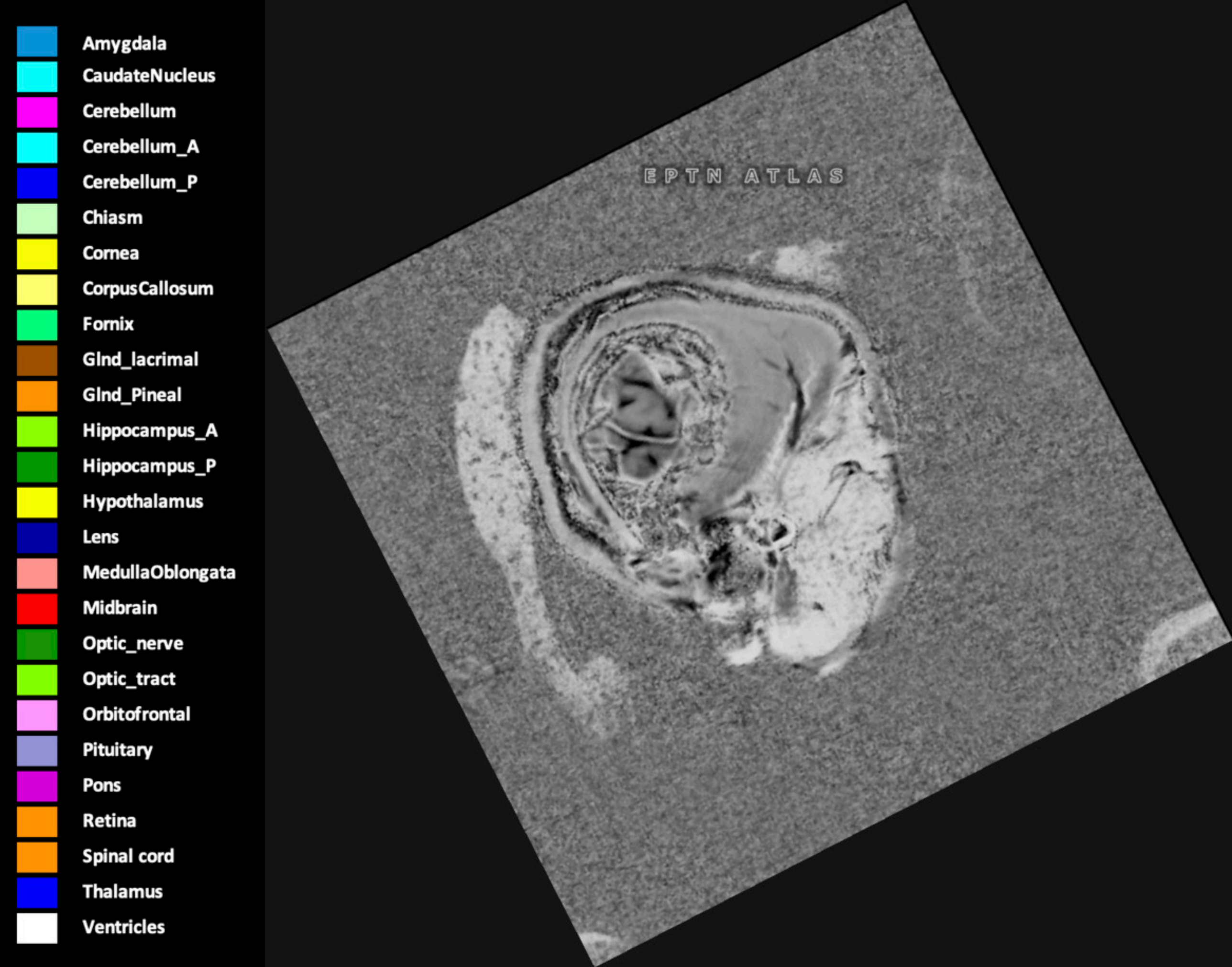

EPTN ATLAS
Amygdala
CaudateNucleus
Cerebellum
Cerebellum_A
Cerebellum_P
Chiasm
Cornea
CorpusCallosum
Fornix
Glnd_lacrimal
Glnd_Pineal
Hippocampus_A
Hippocampus_P
Hypothalamus
Lens
MedullaOblongata
Midbrain
Optic_nerve
Optic_tract
Orbitofrontal
Pituitary
Pons
Retina
Spinal cord
Thalamus
Ventricles


EPTN ATLAS
Amygdala
CaudateNucleus
Cerebellum
Cerebellum_A
Cerebellum_P
Chiasm
Cornea
CorpusCallosum
Fornix
Glnd_lacrimal
Glnd_Pineal
Hippocampus_A
Hippocampus_P
Hypothalamus
Lens
MedullaOblongata
Midbrain
Optic_nerve
Optic_tract
Orbitofrontal
Pituitary
Pons
Retina
Spinal cord
Thalamus
Ventricles


EPTN ATLAS
Amygdala
CaudateNucleus
Cerebellum
Cerebellum_A
Cerebellum_P
Chiasm
Cornea
CorpusCallosum
Fornix
Glnd_lacrimal
Glnd_Pineal
Hippocampus_A
Hippocampus_P
Hypothalamus
Lens
MedullaOblongata
Midbrain
Optic_nerve
Optic_tract
Orbitofrontal
Pituitary
Pons
Retina
Spinal cord
Thalamus
Ventricles


EPTN ATLAS
Amygdala
CaudateNucleus
Cerebellum
Cerebellum_A
Cerebellum_P
Chiasm
Cornea
CorpusCallosum
Fornix
Glnd_lacrimal
Glnd_Pineal
Hippocampus_A
Hippocampus_P
Hypothalamus
Lens
MedullaOblongata
Midbrain
Optic_nerve
Optic_tract
Orbitofrontal
Pituitary
Pons
Retina
Spinal cord
Thalamus
Ventricles


EPTN ATLAS
Amygdala
CaudateNucleus
Cerebellum
Cerebellum_A
Cerebellum_P
Chiasm
Cornea
CorpusCallosum
Fornix
Glnd_lacrimal
Glnd_Pineal
Hippocampus_A
Hippocampus_P
Hypothalamus
Lens
MedullaOblongata
Midbrain
Optic_nerve
Optic_tract
Orbitofrontal
Pituitary
Pons
Retina
Spinal cord
Thalamus
Ventricles


EPTN ATLAS
Amygdala
CaudateNucleus
Cerebellum
Cerebellum_A
Cerebellum_P
Chiasm
Cornea
CorpusCallosum
Fornix
Glnd_lacrimal
Glnd_Pineal
Hippocampus_A
Hippocampus_P
Hypothalamus
Lens
MedullaOblongata
Midbrain
Optic_nerve
Optic_tract
Orbitofrontal
Pituitary
Pons
Retina
Spinal cord
Thalamus
Ventricles

- Amygdala
- CaudateNucleus
- Cerebellum
- Cerebellum_A
- Cerebellum_P
- Chiasm
- Cornea
- CorpusCallosum
- Fornix
- Glnd_lacrimal
- Glnd_Pineal
- Hippocampus_A
- Hippocampus_P
- Hypothalamus
- Lens
- MedullaOblongata
- Midbrain
- Optic_nerve
- Optic_tract
- Orbitofrontal
- Pituitary
- Pons
- Retina
- Spinal cord
- Thalamus
- Ventricles

