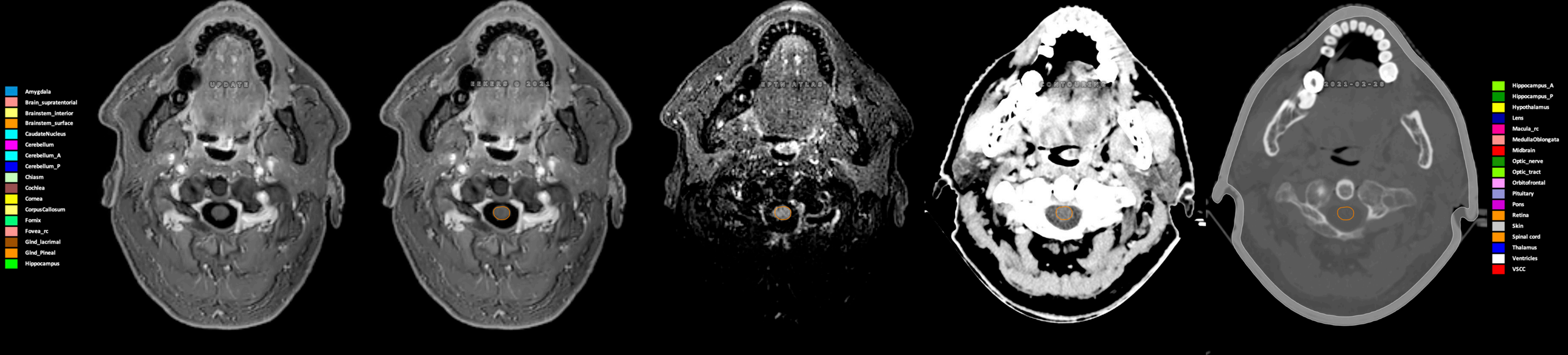
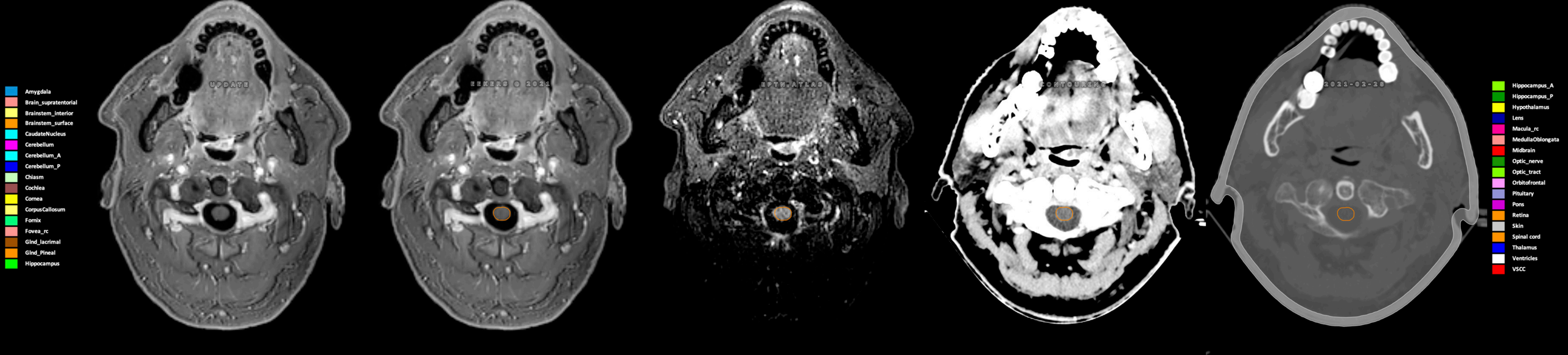
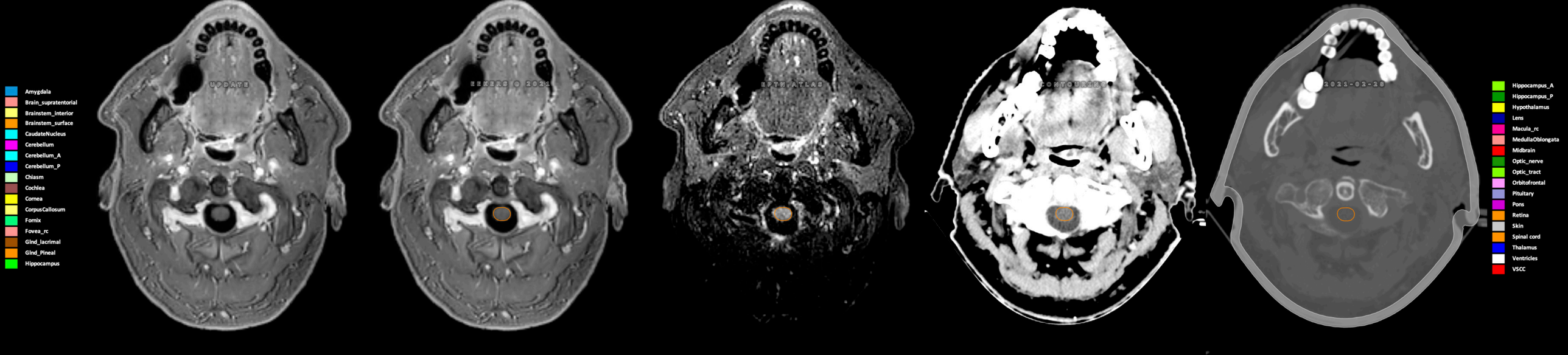
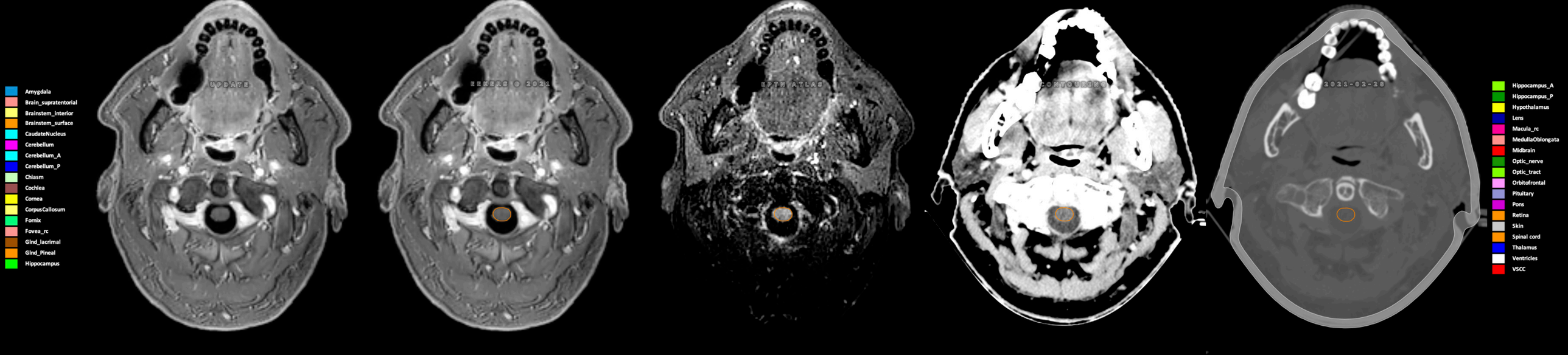
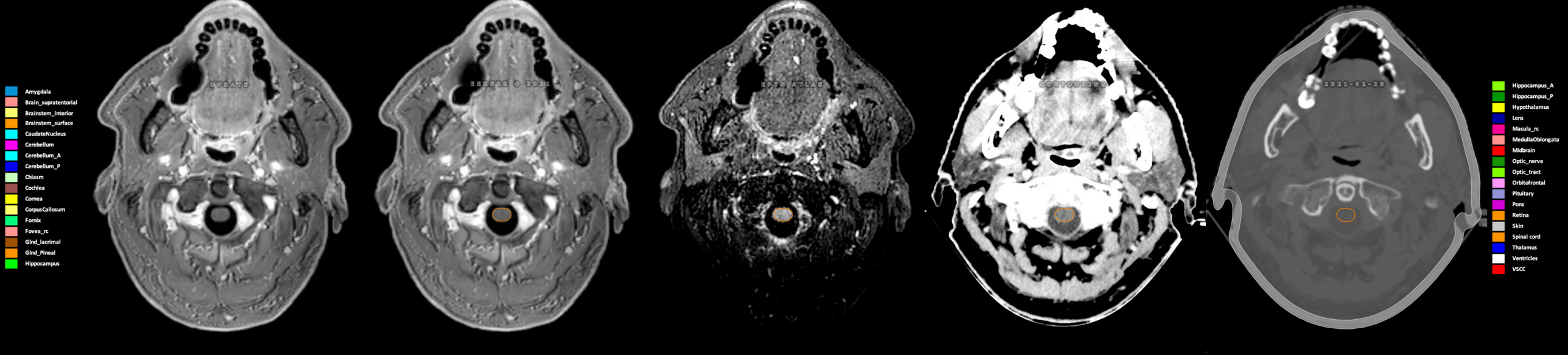
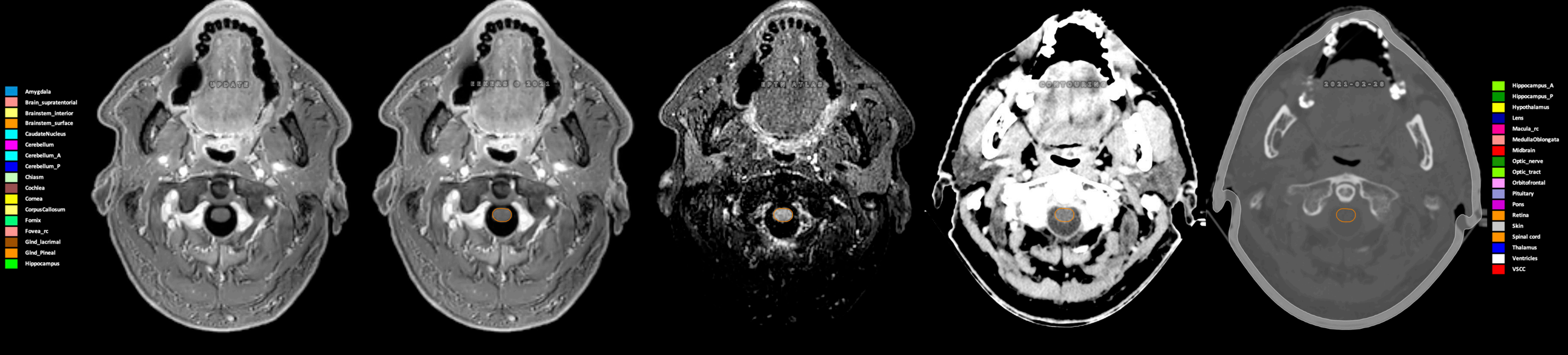

Amygdala
Brain_supratentorial
Brainstem_interior
Brainstem_surface
CaudateNucleus
Cerebellum
Cerebellum_A
Cerebellum_P
Chiasm
Cochlea
Cornea
CorpusCallosum
Fornix
Fovea_rc
Glnd_lacrimal
Glnd_Pineal
Hippocampus
UPDATE
EKEKERS © 2021
EPTN-ATLAS
CONTOURING
2021-02-25
Hippocampus_A
Hippocampus_P
Hypothalamus
Lens
Macula_rc
MedullaOblongata
Midbrain
Optic_nerve
Optic_tract
Orbitofrontal
Pituitary
Pons
Retina
Skin
Spinal cord
Thalamus
Ventricles
VSCC

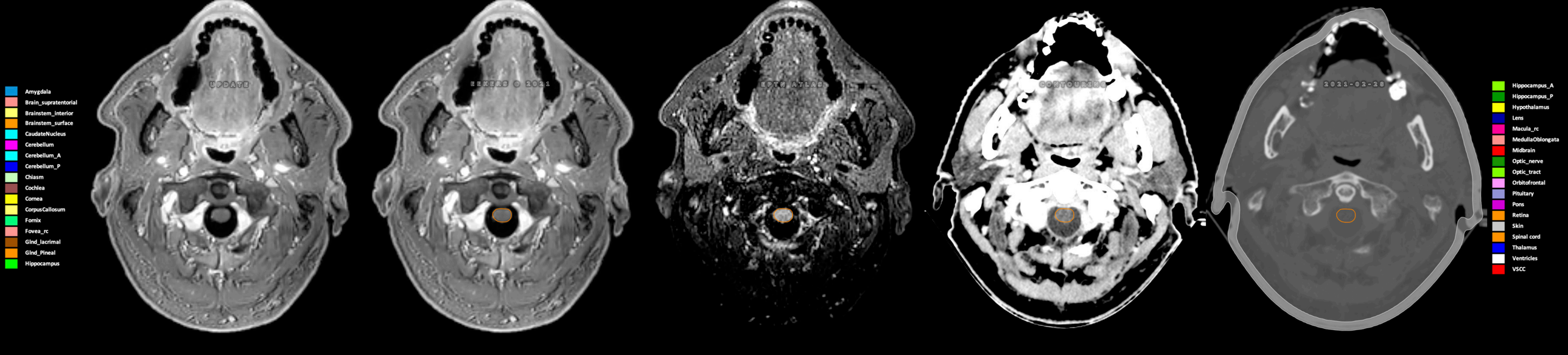

Amygdala
Brain_supratentorial
Brainstem_interior
Brainstem_surface
CaudateNucleus
Cerebellum
Cerebellum_A
Cerebellum_P
Chiasm
Cochlea
Cornea
CorpusCallosum
Fornix
Fovea_rc
Gland_lacrimal
Gland_Pineal
Hippocampus
UPDATE
EEKERS © 2021
EPTH: ATLAS
CONTOURING
2021-02-25
Hippocampus_A
Hippocampus_P
Hypothalamus
Lens
Macula_rc
MedullaOblongata
Midbrain
Optic_nerve
Optic_tract
Orbitofrontal
Pituitary
Pons
Retina
Skin
Spinal cord
Thalamus
Ventricles
VSCC

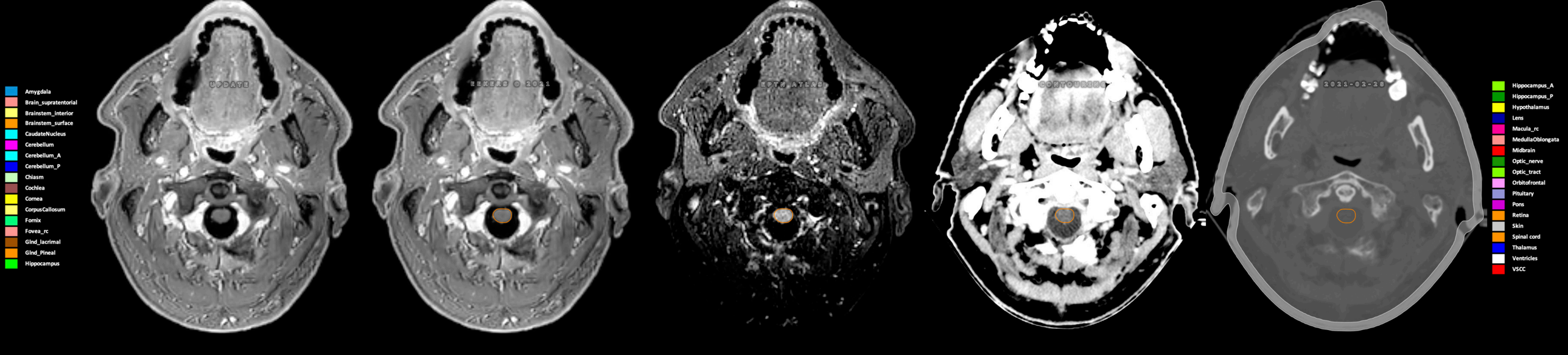

Amygdala
Brain_supratentorial
Brainstem_interior
Brainstem_surface
CaudateNucleus
Cerebellum
Cerebellum_A
Cerebellum_P
Chiasm
Cochlea
Cornea
CorpusCallosum
Fornix
Fovea_rc
Gland_lacrimal
Gland_Pineal
Hippocampus
UPDATE
EKEKEKS © 2021
EPTH_ATLAS
CONTOURING
2021-02-25
Hippocampus_A
Hippocampus_P
Hypothalamus
Lens
Macula_rc
MedullaOblongata
Midbrain
Optic_nerve
Optic_tract
Orbitofrontal
Pituitary
Pons
Retina
Skin
Spinal cord
Thalamus
Ventricles
VSCC

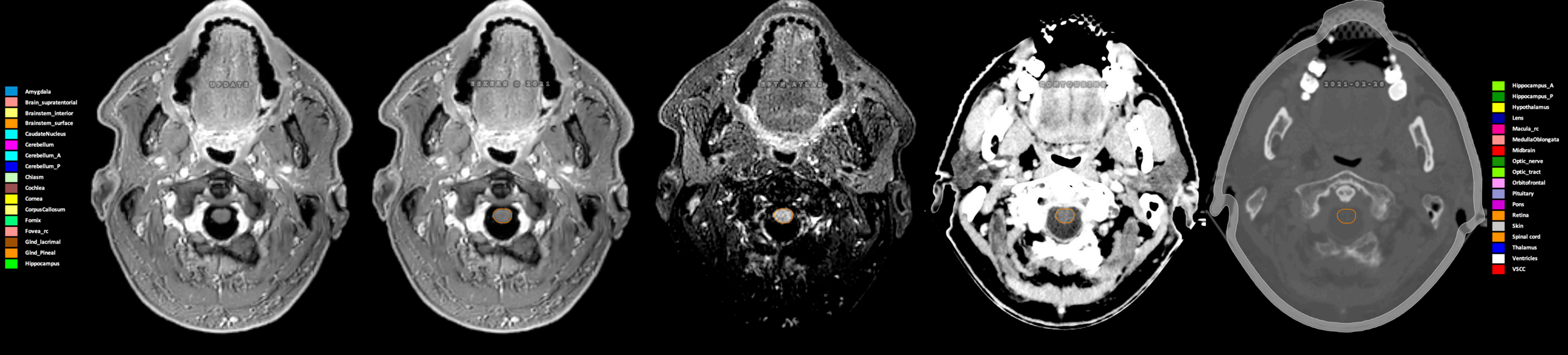

Amygdala
Brain_supratentorial
Brainstem_interior
Brainstem_surface
CaudateNucleus
Cerebellum
Cerebellum_A
Cerebellum_P
Chiasm
Cochlea
Cornea
CorpusCallosum
Fornix
Fovea_rc
Gland_lacrimal
Gland_Pineal
Hippocampus
UPDATE
EKEKEKE © 2021
EPTH ATLAS
CONTOURING
2021-02-25
Hippocampus_A
Hippocampus_P
Hypothalamus
Lens
Macula_rc
MedullaOblongata
Midbrain
Optic_nerve
Optic_tract
Orbitofrontal
Pituitary
Pons
Retina
Skin
Spinal cord
Thalamus
Ventricles
VSCC

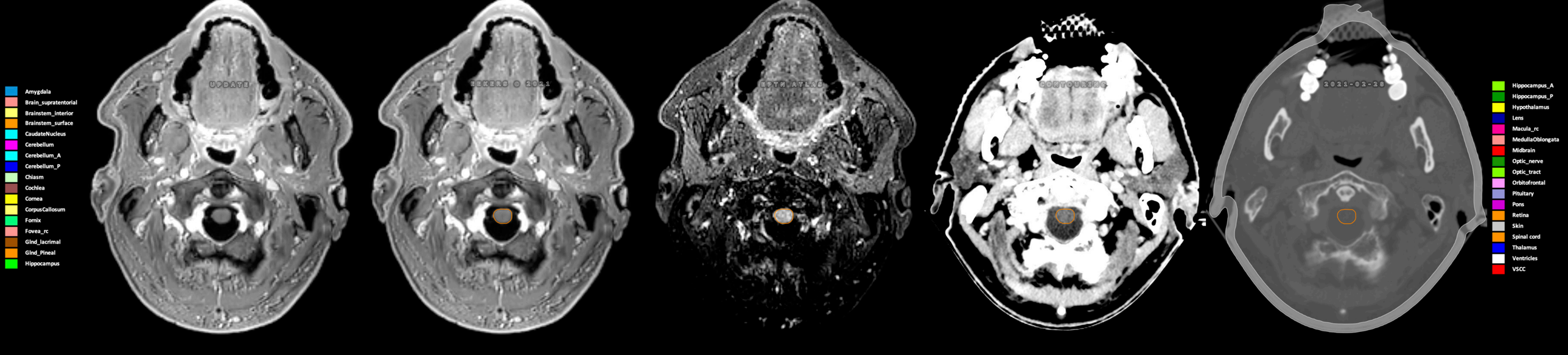

Amygdala
Brain_supratentorial
Brainstem_interior
Brainstem_surface
CaudateNucleus
Cerebellum
Cerebellum_A
Cerebellum_P
Chiasm
Cochlea
Cornea
CorpusCallosum
Fornix
Fovea_rc
Glnd_lacrimal
Glnd_Pineal
Hippocampus
UPDATE
EKEKEKE © 2021
EPTH ATLAS
CONTOURING
2021-02-28
Hippocampus_A
Hippocampus_P
Hypothalamus
Lens
Macula_rc
MedullaOblongata
Midbrain
Optic_nerve
Optic_tract
Orbitofrontal
Pituitary
Pons
Retina
Skin
Spinal cord
Thalamus
Ventricles
VSCC

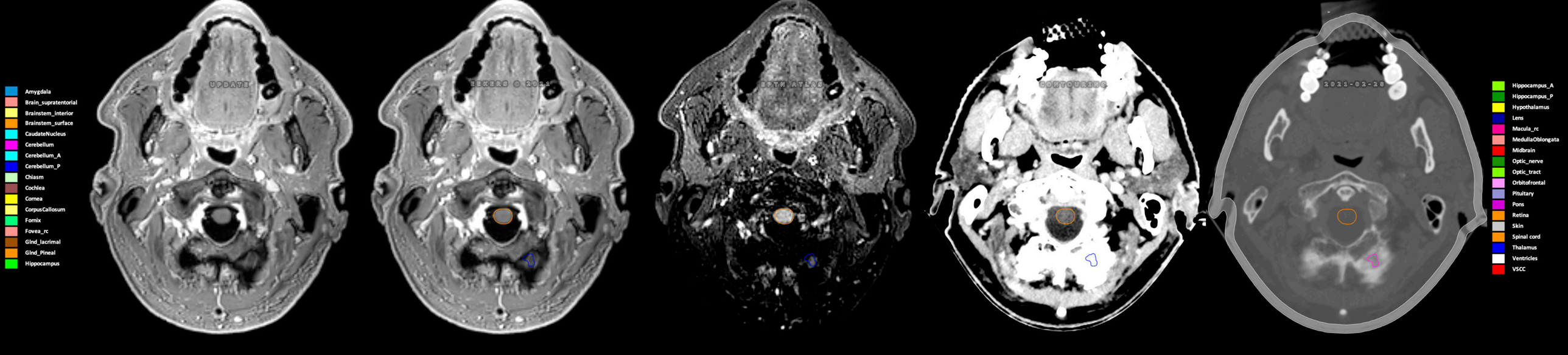

Amygdala
Brain_supratentorial
Brainstem_interior
Brainstem_surface
CaudateNucleus
Cerebellum
Cerebellum_A
Cerebellum_P
Chiasm
Cochlea
Cornea
CorpusCallosum
Fornix
Fovea_rc
Gland_lacrimal
Gland_Pineal
Hippocampus
UPDATE
EKEKEKE © 2021
EPTH ATLAS
CONTOURING
2021-02-28
Hippocampus_A
Hippocampus_P
Hypothalamus
Lens
Macula_rc
MedullaOblongata
Midbrain
Optic_nerve
Optic_tract
Orbitofrontal
Pituitary
Pons
Retina
Skin
Spinal cord
Thalamus
Ventricles
VSCC

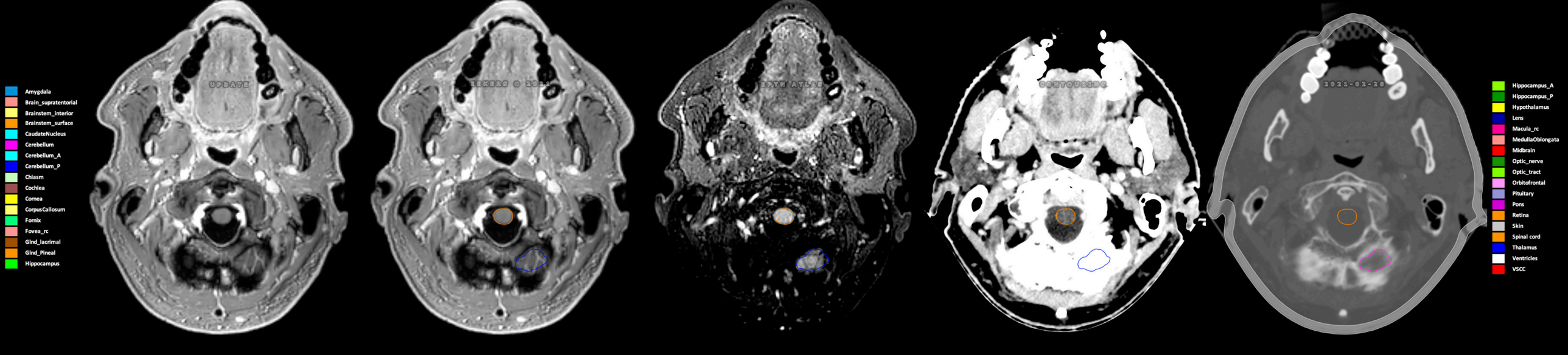

Amygdala
Brain_supratentorial
Brainstem_interior
Brainstem_surface
CaudateNucleus
Cerebellum
Cerebellum_A
Cerebellum_P
Chiasm
Cochlea
Cornea
CorpusCallosum
Fornix
Fovea_rc
Gland_lacrimal
Gland_Pineal
Hippocampus
UPDATE
EKEKAR © 2021
EDEN ATLAS
CONTOURING
2021-02-28
Hippocampus_A
Hippocampus_P
Hypothalamus
Lens
Macula_rc
MedullaOblongata
Midbrain
Optic_nerve
Optic_tract
Orbitofrontal
Pituitary
Pons
Retina
Skin
Spinal cord
Thalamus
Ventricles
VSCC

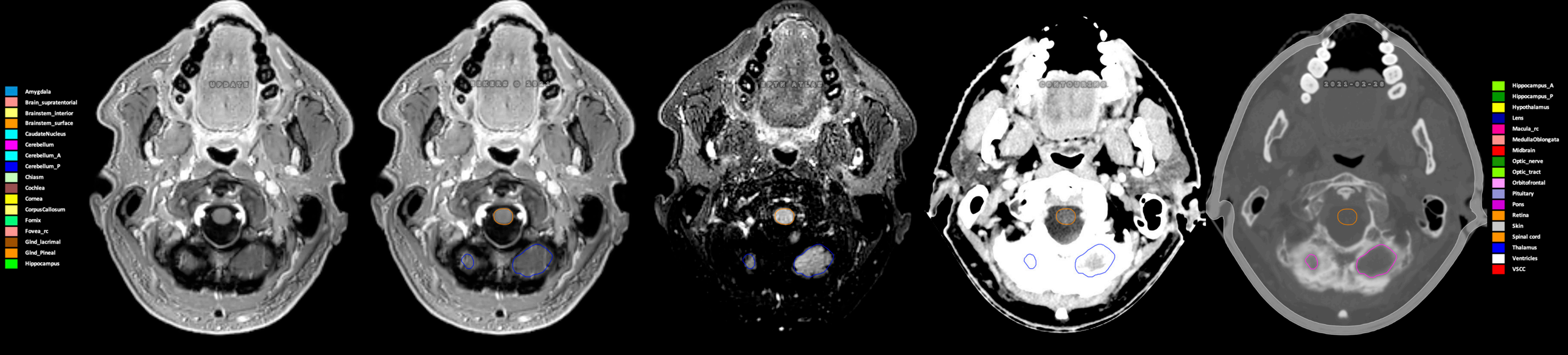

Amygdala
Brain_supratentorial
Brainstem_interior
Brainstem_surface
CaudateNucleus
Cerebellum
Cerebellum_A
Cerebellum_P
Chiasm
Cochlea
Cornea
CorpusCallosum
Fornix
Fovea_rc
Gland_lacrimal
Gland_Pineal
Hippocampus
UPDATE
EKEKE © 2021
EDTA ATLAS
CONTOURING
2021-02-23
Hippocampus_A
Hippocampus_P
Hypothalamus
Lens
Macula_rc
MedullaOblongata
Midbrain
Optic_nerve
Optic_tract
Orbitofrontal
Pituitary
Pons
Retina
Skin
Spinal cord
Thalamus
Ventricles
VSCC

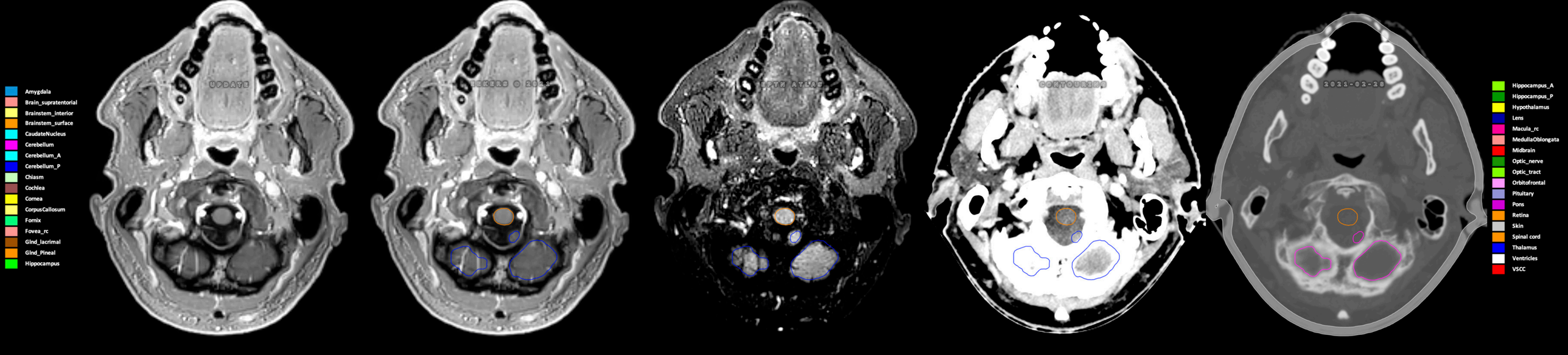

Amygdala
Brain_supratentorial
Brainstem_interior
Brainstem_surface
CaudateNucleus
Cerebellum
Cerebellum_A
Cerebellum_P
Chiasm
Cochlea
Cornea
CorpusCallosum
Fornix
Fovea_rc
Gland_lacrimal
Gland_Pineal
Hippocampus
UPDATE
EEKERS © 2021
EPTH ATLAS
CONTOURING
2021-02-23
Hippocampus_A
Hippocampus_P
Hypothalamus
Lens
Macula_rc
MedullaOblongata
Midbrain
Optic_nerve
Optic_tract
Orbitofrontal
Pituitary
Pons
Retina
Skin
Spinal cord
Thalamus
Ventricles
VSCC

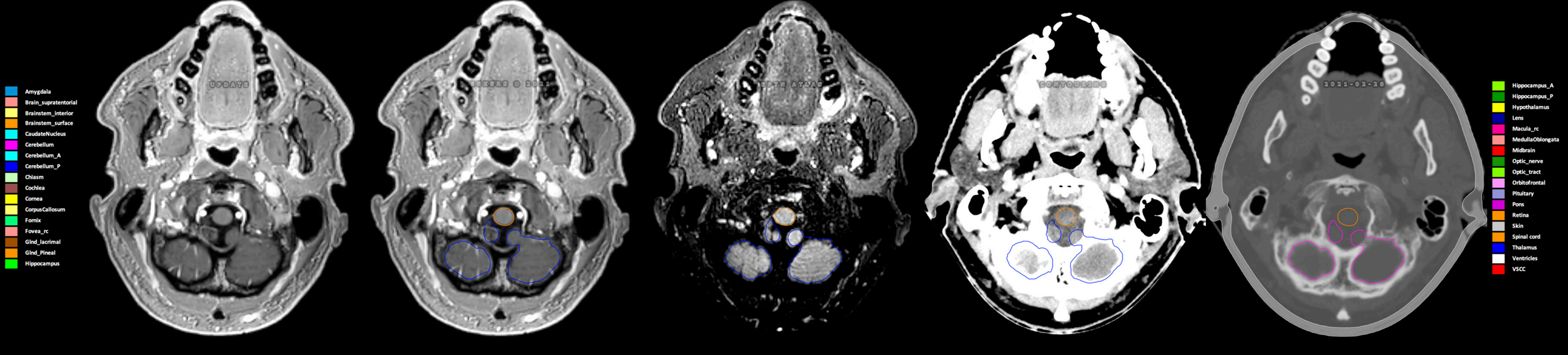

Amygdala
Brain_supratentorial
Brainstem_interior
Brainstem_surface
CaudateNucleus
Cerebellum
Cerebellum_A
Cerebellum_P
Chiasm
Cochlea
Cornea
CorpusCallosum
Fornix
Fovea_rc
Gland_lacrimal
Gland_Pineal
Hippocampus
UPDATE
BEKERS © 2021
EPTN ATLAS
CONTOURING
2021-02-28
Hippocampus_A
Hippocampus_P
Hypothalamus
Lens
Macula_rc
MedullaOblongata
Midbrain
Optic_nerve
Optic_tract
Orbitofrontal
Pituitary
Pons
Retina
Skin
Spinal cord
Thalamus
Ventricles
VSCC

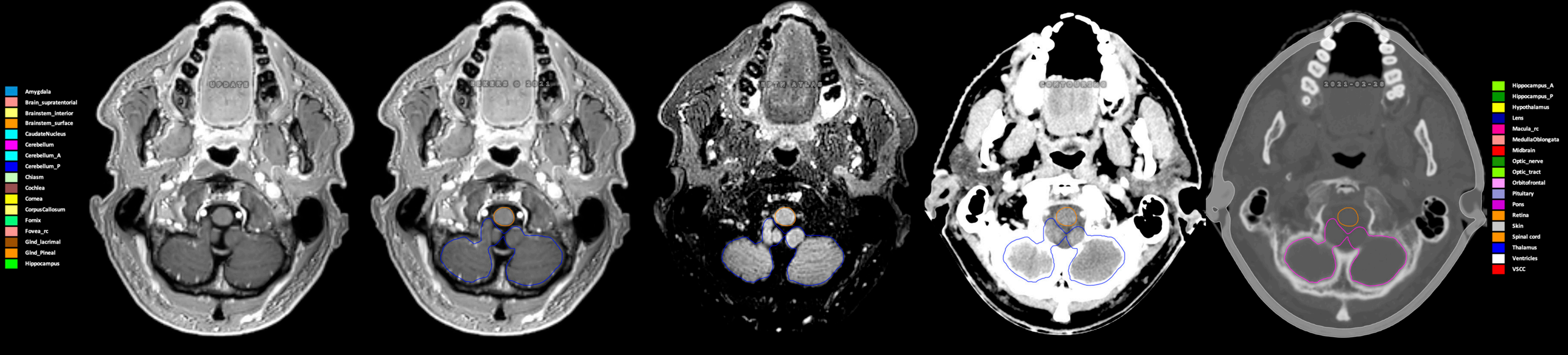

Amygdala
Brain_supratentorial
Brainstem_interior
Brainstem_surface
CaudateNucleus
Cerebellum
Cerebellum_A
Cerebellum_P
Chiasm
Cochlea
Cornea
CorpusCallosum
Fornix
Fovea_rc
Gland_lacrimal
Gland_Pineal
Hippocampus
UPDATE
EKERS © 2021
EPTH ATLAS
CONTOURING
2021-02-28
Hippocampus_A
Hippocampus_P
Hypothalamus
Lens
Macula_rc
MedullaOblongata
Midbrain
Optic_nerve
Optic_tract
Orbitofrontal
Pituitary
Pons
Retina
Skin
Spinal cord
Thalamus
Ventricles
VSCC

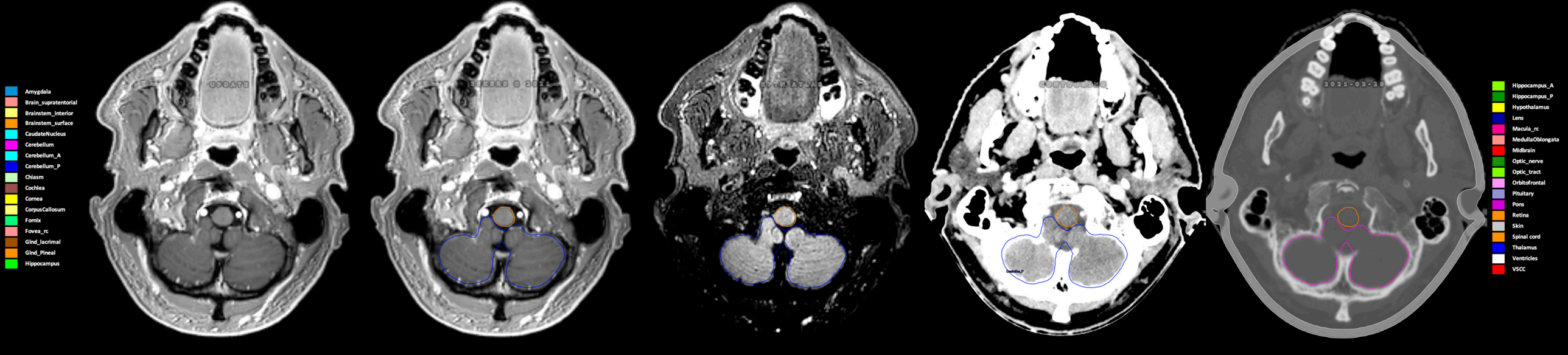

Amygdala
Brain_supratentorial
Brainstem_interior
Brainstem_surface
CaudateNucleus
Cerebellum
Cerebellum_A
Cerebellum_P
Chiasm
Cochlea
Cornea
CorpusCallosum
Fornix
Fovea_rc
Gland_lacrimal
Gland_Pineal
Hippocampus
UPDATE
BERKERS © 2021
DEPTH ATLAS
CONTOURING
2021-02-28
Hippocampus_A
Hippocampus_P
Hypothalamus
Lens
Macula_rc
MedullaOblongata
Midbrain
Optic_nerve
Optic_tract
Orbitofrontal
Pituitary
Pons
Retina
Skin
Spinal cord
Thalamus
Ventricles
VSCC

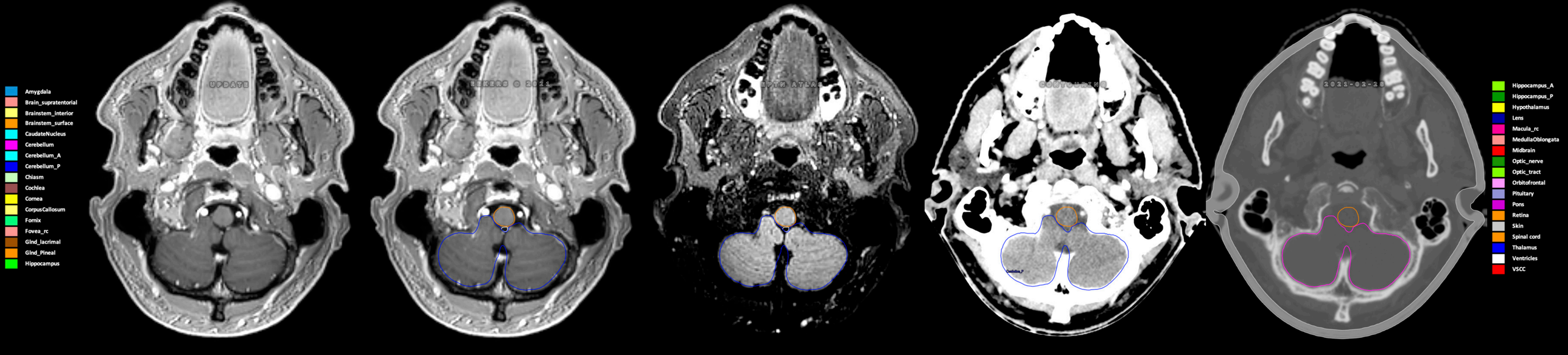

Amygdala
Brain_supratentorial
Brainstem_interior
Brainstem_surface
CaudateNucleus
Cerebellum
Cerebellum_A
Cerebellum_P
Chiasm
Cochlea
Cornea
CorpusCallosum
Fornix
Fovea_rc
Gland_lacrimal
Gland_Pineal
Hippocampus
UPDATE
MEKERS © 2021
EPTH ATLAS
CONTOURING
2021-02-23
Hippocampus_A
Hippocampus_P
Hypothalamus
Lens
Macula_rc
MedullaOblongata
Midbrain
Optic_nerve
Optic_tract
Orbitofrontal
Pituitary
Pons
Retina
Skin
Spinal cord
Thalamus
Ventricles
VSCC

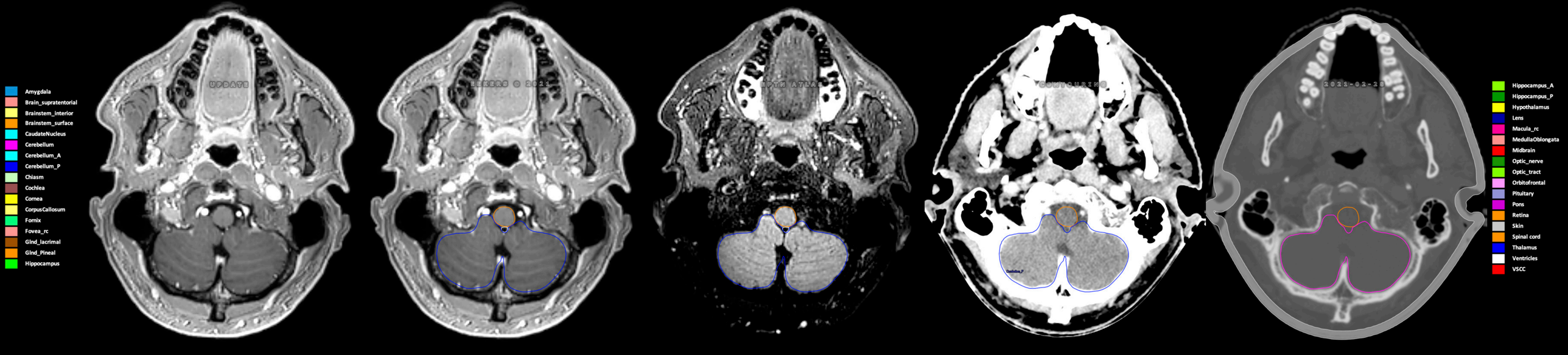

Amygdala
Brain_supratentorial
Brainstem_interior
Brainstem_surface
CaudateNucleus
Cerebellum
Cerebellum_A
Cerebellum_P
Chiasm
Cochlea
Cornea
CorpusCallosum
Fornix
Fovea_rc
Gland_lacrimal
Gland_Pineal
Hippocampus
UPDATE
2021-02-23
Hippocampus_A
Hippocampus_P
Hypothalamus
Lens
Macula_rc
MedullaOblongata
Midbrain
Optic_nerve
Optic_tract
Orbitofrontal
Pituitary
Pons
Retina
Skin
Spinal cord
Thalamus
Ventricles
VSCC

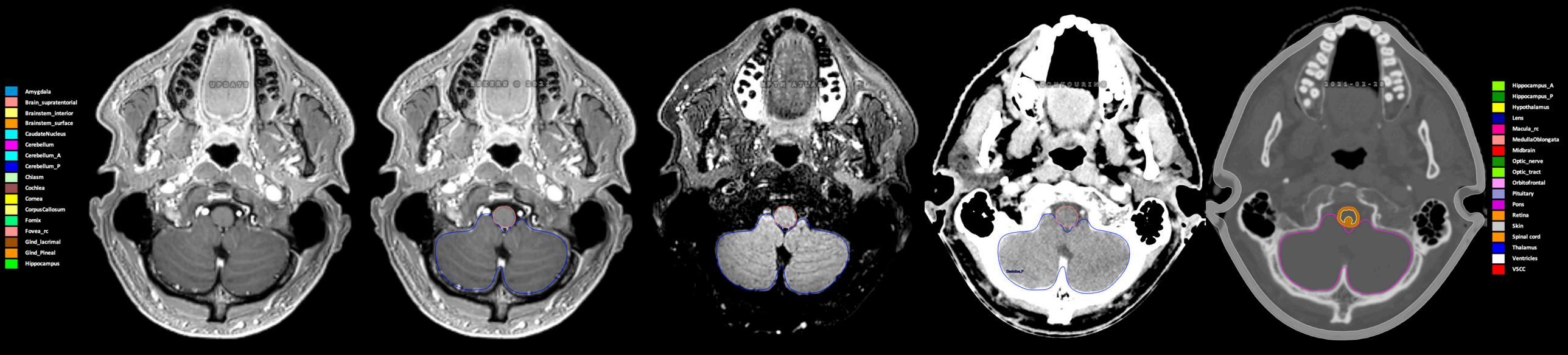

Amygdala
Brain_supratentorial
Brainstem_interior
Brainstem_surface
CaudateNucleus
Cerebellum
Cerebellum_A
Cerebellum_P
Chiasm
Cochlea
Cornea
CorpusCallosum
Fornix
Fovea_rc
Gland_lacrimal
Gland_Pineal
Hippocampus
UPDATE
MUKERS © 2021
MPTH ATLAS
CONTOURING
2021-02-23
Hippocampus_A
Hippocampus_P
Hypothalamus
Lens
Macula_rc
MedullaOblongata
Midbrain
Optic_nerve
Optic_tract
Orbitofrontal
Pituitary
Pons
Retina
Skin
Spinal cord
Thalamus
Ventricles
VSCC

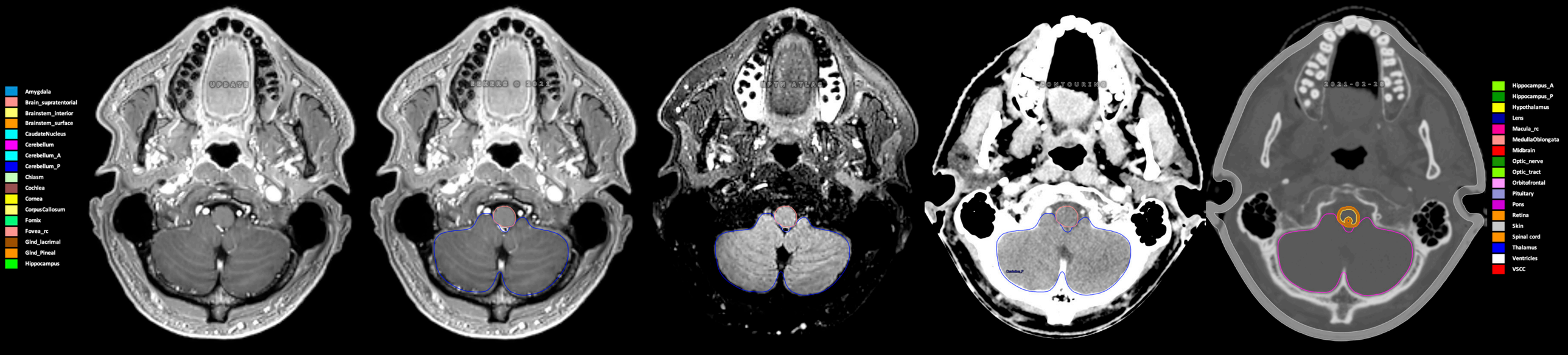

Amygdala
Brain_supratentorial
Brainstem_interior
Brainstem_surface
CaudateNucleus
Cerebellum
Cerebellum_A
Cerebellum_P
Chiasm
Cochlea
Cornea
CorpusCallosum
Fornix
Fovea_rc
Gland_lacrimal
Gland_Pineal
Hippocampus
UPDATE
BUKERS © 2021
UPTZ ATLAS
CONTOURING
2021-02-23
Hippocampus_A
Hippocampus_P
Hypothalamus
Lens
Macula_rc
MedullaOblongata
Midbrain
Optic_nerve
Optic_tract
Orbitofrontal
Pituitary
Pons
Retina
Skin
Spinal cord
Thalamus
Ventricles
VSCC

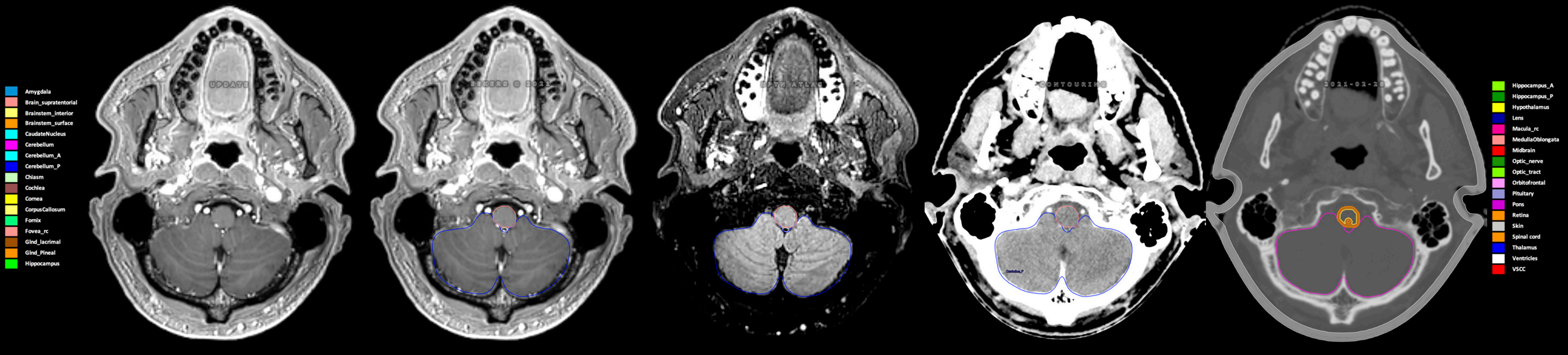

Amygdala
Brain_supratentorial
Brainstem_interior
Brainstem_surface
CaudateNucleus
Cerebellum
Cerebellum_A
Cerebellum_P
Chiasm
Cochlea
Cornea
CorpusCallosum
Fornix
Fovea_rc
Gland_lacrimal
Gland_Pineal
Hippocampus
UPDATE
BUKERS © 2021
Cerebellum_P
2021-02-23
Hippocampus_A
Hippocampus_P
Hypothalamus
Lens
Macula_rc
MedullaOblongata
Midbrain
Optic_nerve
Optic_tract
Orbitofrontal
Pituitary
Pons
Retina
Skin
Spinal cord
Thalamus
Ventricles
VSCC

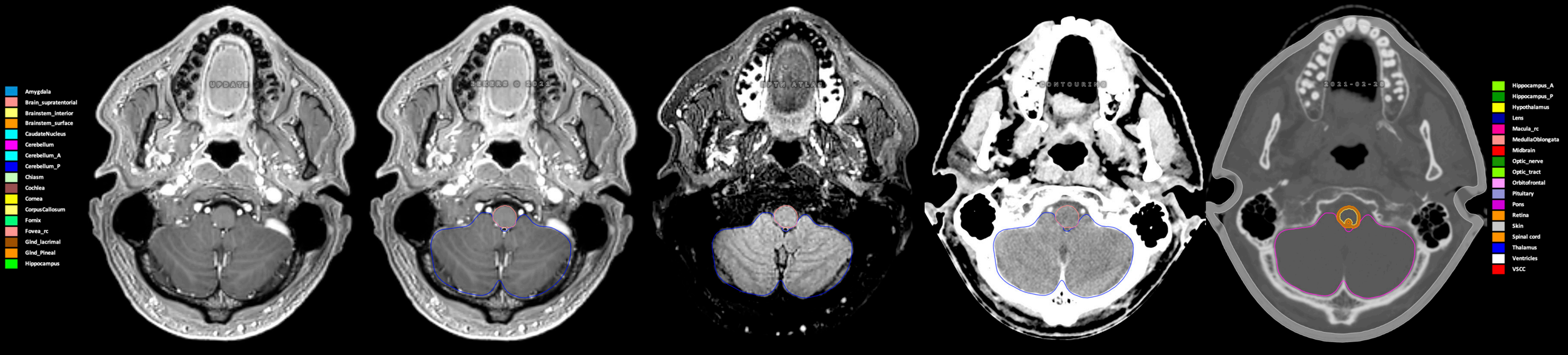

Amygdala
Brain_supratentorial
Brainstem_interior
Brainstem_surface
CaudateNucleus
Cerebellum
Cerebellum_A
Cerebellum_P
Chiasm
Cochlea
Cornea
CorpusCallosum
Fornix
Fovea_rc
Gland_lacrimal
Gland_Pineal
Hippocampus
UPDATE
BRIERS © 2021
UPMC ATLAS
CONTOURING
Cerebellum_P
2021-02-23
Hippocampus_A
Hippocampus_P
Hypothalamus
Lens
Macula_rc
MedullaOblongata
Midbrain
Optic_nerve
Optic_tract
Orbitofrontal
Pituitary
Pons
Retina
Skin
Spinal cord
Thalamus
Ventricles
VSCC

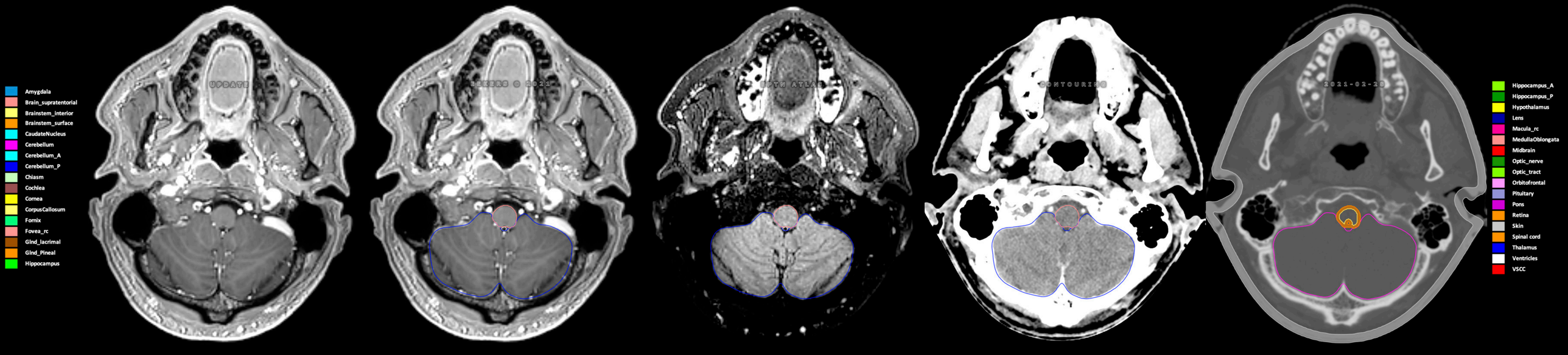

Amygdala
Brain_supratentorial
Brainstem_interior
Brainstem_surface
CaudateNucleus
Cerebellum
Cerebellum_A
Cerebellum_P
Chiasm
Cochlea
Cornea
CorpusCallosum
Fornix
Fovea_rc
Glnd_lacrimal
Glnd_Pineal
Hippocampus
Hippocampus_A
Hippocampus_P
Hypothalamus
Lens
Macula_rc
MedullaOblongata
Midbrain
Optic_nerve
Optic_tract
Orbitofrontal
Pituitary
Pons
Retina
Skin
Spinal cord
Thalamus
Ventricles
VSCC

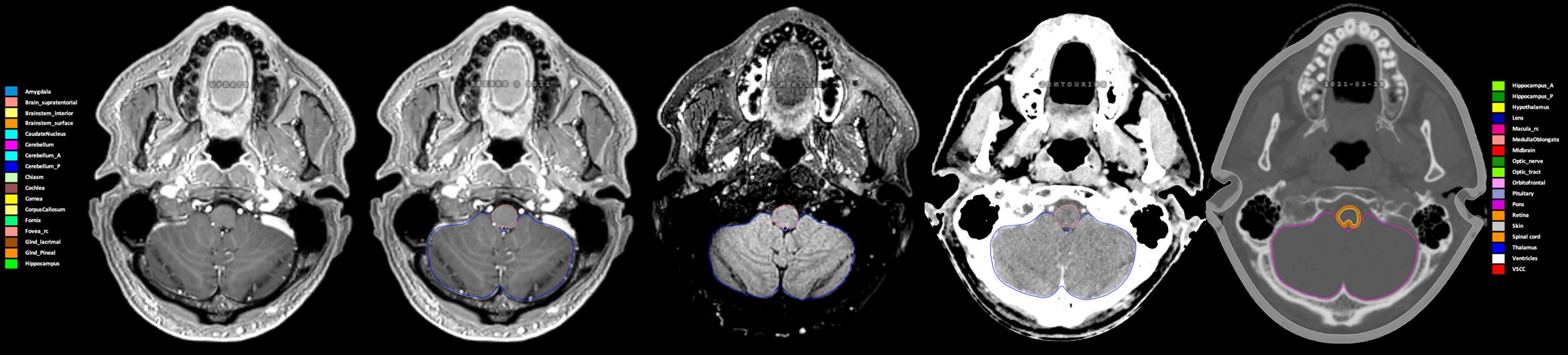

Amygdala
Brain_supratentorial
Brainstem_interior
Brainstem_surface
CaudateNucleus
Cerebellum
Cerebellum_A
Cerebellum_P
Chiasm
Cochlea
Cornea
CorpusCallosum
Fornix
Fovea_rc
Gland_lacrimal
Gland_Pineal
Hippocampus
Hippocampus_A
Hippocampus_P
Hypothalamus
Lens
Macula_rc
MedullaOblongata
Midbrain
Optic_nerve
Optic_tract
Orbitofrontal
Pituitary
Pons
Retina
Skin
Spinal cord
Thalamus
Ventricles
VSCC

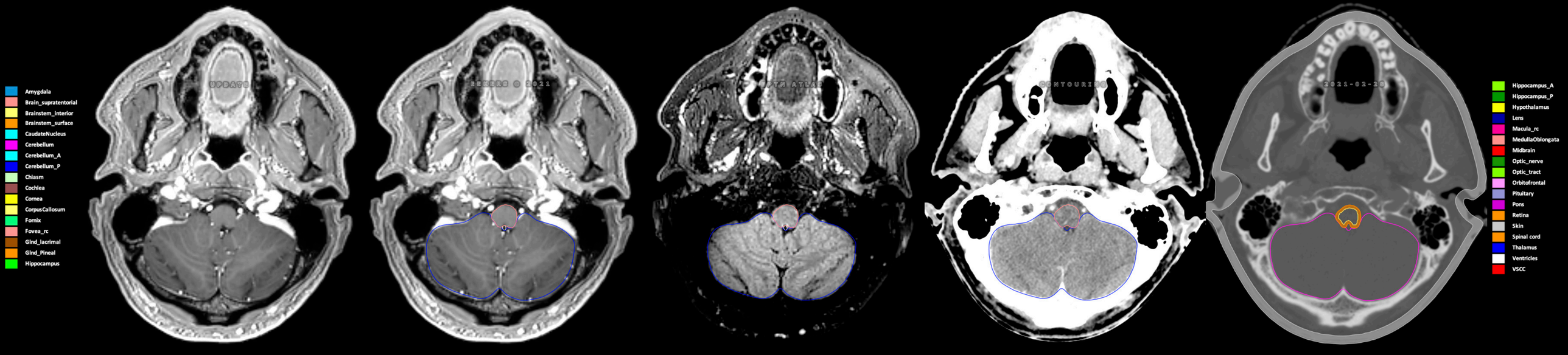

Amygdala
Brain_supratentorial
Brainstem_interior
Brainstem_surface
CaudateNucleus
Cerebellum
Cerebellum_A
Cerebellum_P
Chiasm
Cochlea
Cornea
CorpusCallosum
Fornix
Fovea_rc
Gland_lacrimal
Gland_Pineal
Hippocampus
Hippocampus_A
Hippocampus_P
Hypothalamus
Lens
Macula_rc
MedullaOblongata
Midbrain
Optic_nerve
Optic_tract
Orbitofrontal
Pituitary
Pons
Retina
Skin
Spinal cord
Thalamus
Ventricles
VSCC

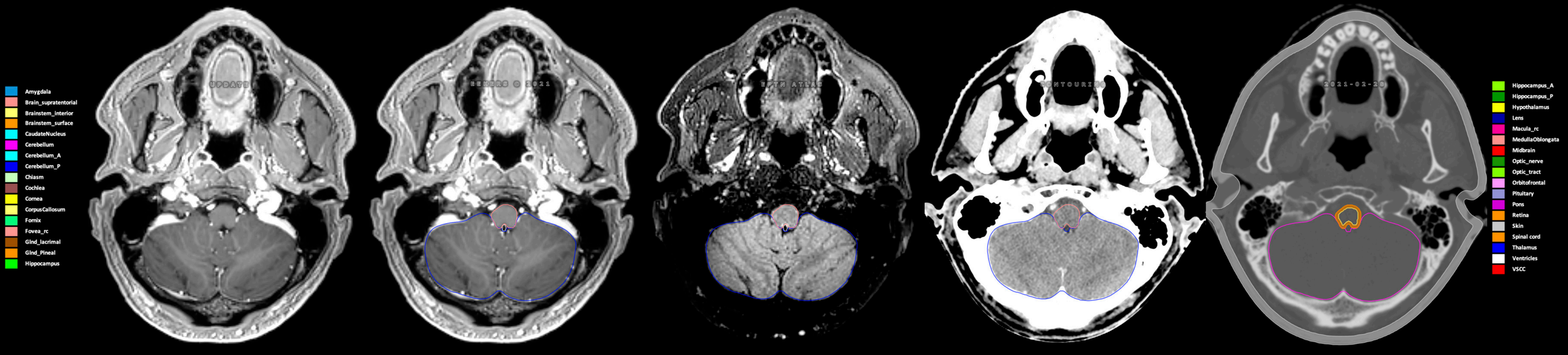

Amygdala
Brain_supratentorial
Brainstem_interior
Brainstem_surface
CaudateNucleus
Cerebellum
Cerebellum_A
Cerebellum_P
Chiasm
Cochlea
Cornea
CorpusCallosum
Fornix
Fovea_rc
Gland_lacrimal
Gland_Pineal
Hippocampus
UPDATE
BIKERS © 2021
BOTH ATLAS
CONTOURING
2021-02-20
Hippocampus_A
Hippocampus_P
Hypothalamus
Lens
Macula_rc
MedullaOblongata
Midbrain
Optic_nerve
Optic_tract
Orbitofrontal
Pituitary
Pons
Retina
Skin
Spinal cord
Thalamus
Ventricles
VSCC

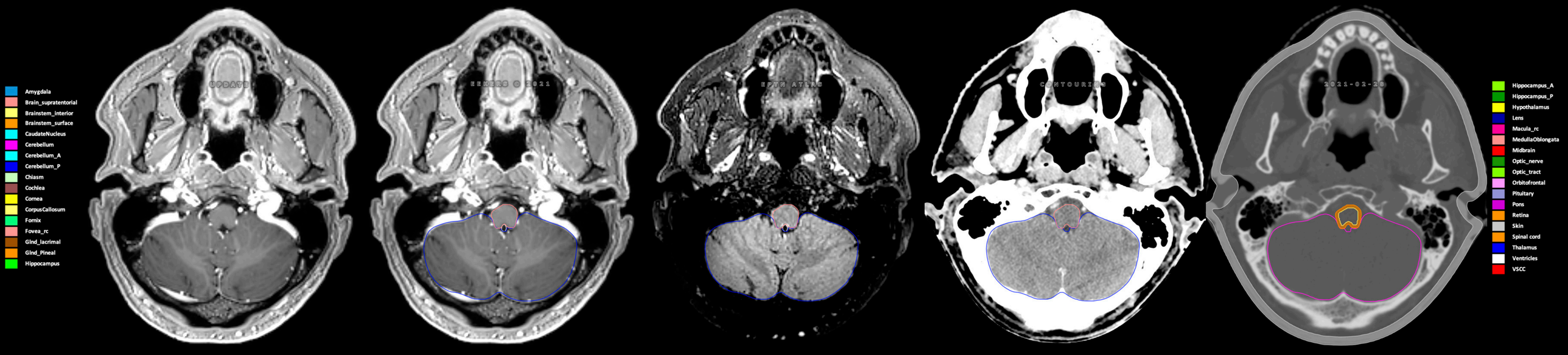

Amygdala
Brain_supratentorial
Brainstem_interior
Brainstem_surface
CaudateNucleus
Cerebellum
Cerebellum_A
Cerebellum_P
Chiasm
Cochlea
Cornea
CorpusCallosum
Fornix
Fovea_rc
Gland_lacrimal
Gland_Pineal
Hippocampus
UPDATE
BERGERS © 2021
BOTH ATLAS
CONTOURING
2021-02-20
Hippocampus_A
Hippocampus_P
Hypothalamus
Lens
Macula_rc
MedullaOblongata
Midbrain
Optic_nerve
Optic_tract
Orbitofrontal
Pituitary
Pons
Retina
Skin
Spinal cord
Thalamus
Ventricles
VSCC

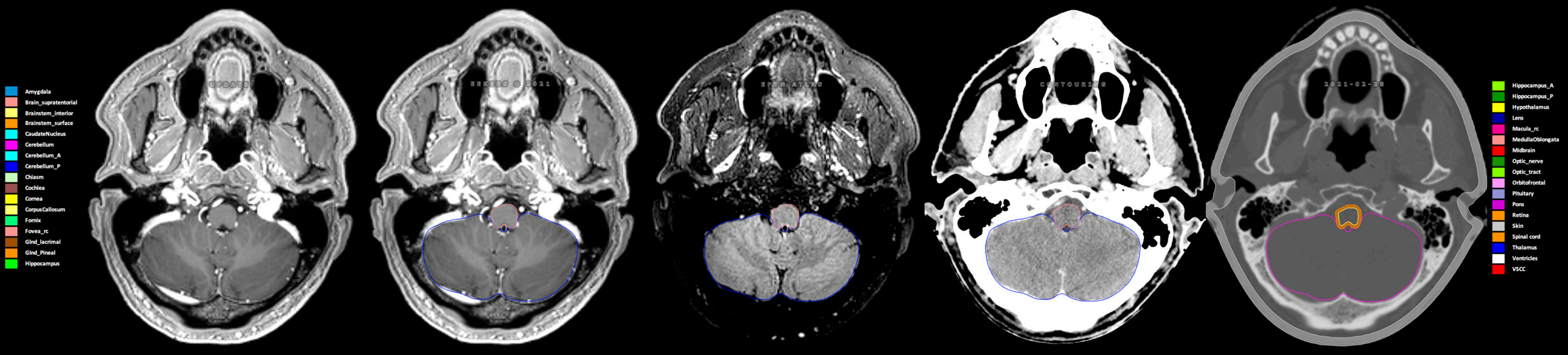

Amygdala
Brain_supratentorial
Brainstem_interior
Brainstem_surface
CaudateNucleus
Cerebellum
Cerebellum_A
Cerebellum_P
Chiasm
Cochlea
Cornea
CorpusCallosum
Fornix
Fovea_rc
Gland_lacrimal
Gland_Pineal
Hippocampus
UPDATE
BUKERS © 2021
CONTOURING
2021-02-23
Hippocampus_A
Hippocampus_P
Hypothalamus
Lens
Macula_rc
MedullaOblongata
Midbrain
Optic_nerve
Optic_tract
Orbitofrontal
Pituitary
Pons
Retina
Skin
Spinal cord
Thalamus
Ventricles
VSCC

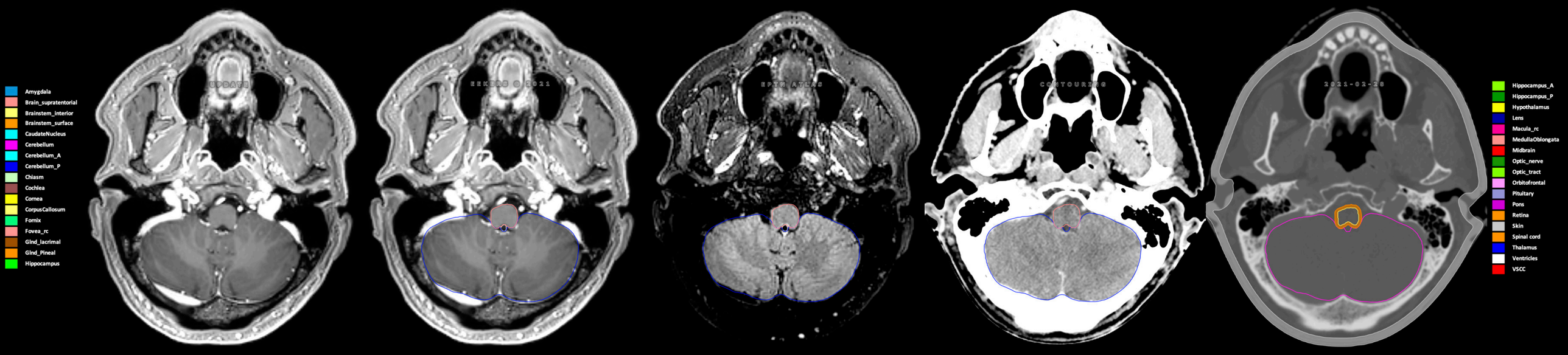

Amygdala
Brain_supratentorial
Brainstem_interior
Brainstem_surface
CaudateNucleus
Cerebellum
Cerebellum_A
Cerebellum_P
Chiasm
Cochlea
Cornea
CorpusCallosum
Fornix
Fovea_rc
Gland_lacrimal
Gland_Pineal
Hippocampus
Hippocampus_A
Hippocampus_P
Hypothalamus
Lens
Macula_rc
MedullaOblongata
Midbrain
Optic_nerve
Optic_tract
Orbitofrontal
Pituitary
Pons
Retina
Skin
Spinal cord
Thalamus
Ventricles
VSCC

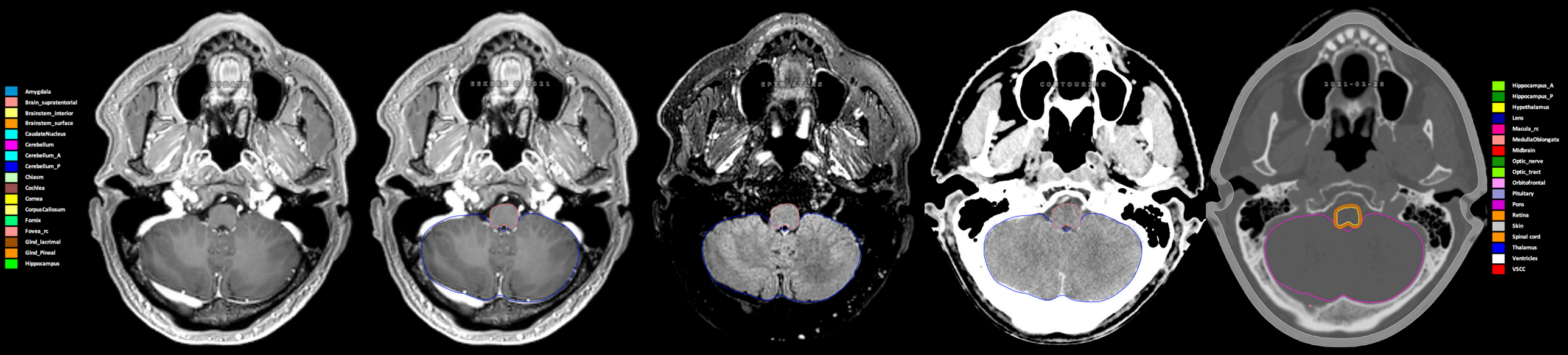

Amygdala
Brain_supratentorial
Brainstem_interior
Brainstem_surface
CaudateNucleus
Cerebellum
Cerebellum_A
Cerebellum_P
Chiasm
Cochlea
Cornea
CorpusCallosum
Fornix
Fovea_rc
Gland_lacrimal
Gland_Pineal
Hippocampus
Hippocampus_A
Hippocampus_P
Hypothalamus
Lens
Macula_rc
MedullaOblongata
Midbrain
Optic_nerve
Optic_tract
Orbitofrontal
Pituitary
Pons
Retina
Skin
Spinal cord
Thalamus
Ventricles
VSCC

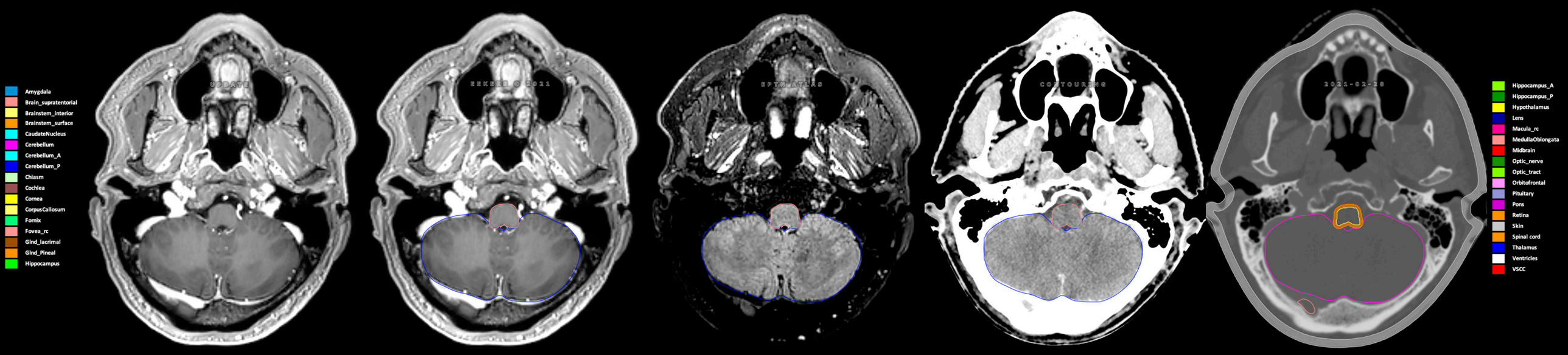

Amygdala
Brain_supratentorial
Brainstem_interior
Brainstem_surface
CaudateNucleus
Cerebellum
Cerebellum_A
Cerebellum_P
Chiasm
Cochlea
Cornea
CorpusCallosum
Fornix
Fovea_rc
Gland_lacrimal
Gland_Pineal
Hippocampus
Hippocampus_A
Hippocampus_P
Hypothalamus
Lens
Macula_rc
MedullaOblongata
Midbrain
Optic_nerve
Optic_tract
Orbitofrontal
Pituitary
Pons
Retina
Skin
Spinal cord
Thalamus
Ventricles
VSCC

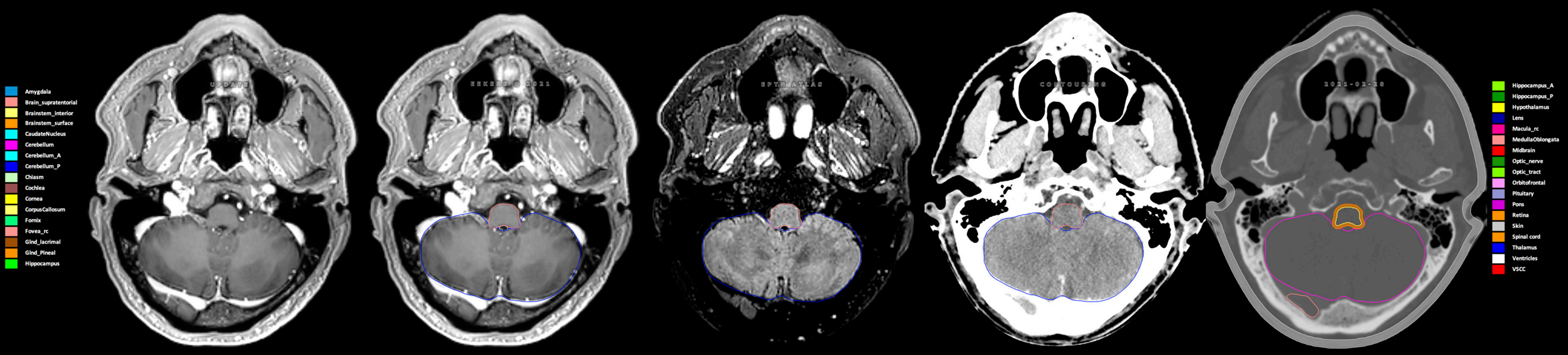

Amygdala
Brain_supratentorial
Brainstem_interior
Brainstem_surface
CaudateNucleus
Cerebellum
Cerebellum_A
Cerebellum_P
Chiasm
Cochlea
Cornea
CorpusCallosum
Fornix
Fovea_rc
Gland_lacrimal
Gland_Pineal
Hippocampus
Hippocampus_A
Hippocampus_P
Hypothalamus
Lens
Macula_rc
MedullaOblongata
Midbrain
Optic_nerve
Optic_tract
Orbitofrontal
Pituitary
Pons
Retina
Skin
Spinal cord
Thalamus
Ventricles
VSCC

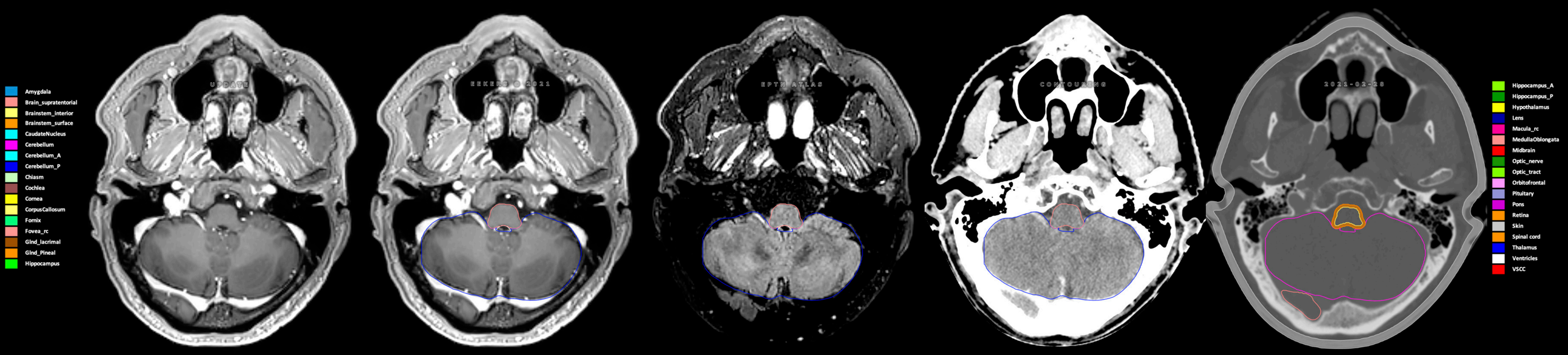

Amygdala
Brain_supratentorial
Brainstem_interior
Brainstem_surface
CaudateNucleus
Cerebellum
Cerebellum_A
Cerebellum_P
Chiasm
Cochlea
Cornea
CorpusCallosum
Fornix
Fovea_rc
Gland_lacrimal
Gland_Pineal
Hippocampus
UPDATE
EEKENS © 2021
EPTE ATLAS
CONTOURING
2021-02-28
Hippocampus_A
Hippocampus_P
Hypothalamus
Lens
Macula_rc
MedullaOblongata
Midbrain
Optic_nerve
Optic_tract
Orbitofrontal
Pituitary
Pons
Retina
Skin
Spinal cord
Thalamus
Ventricles
VSCC

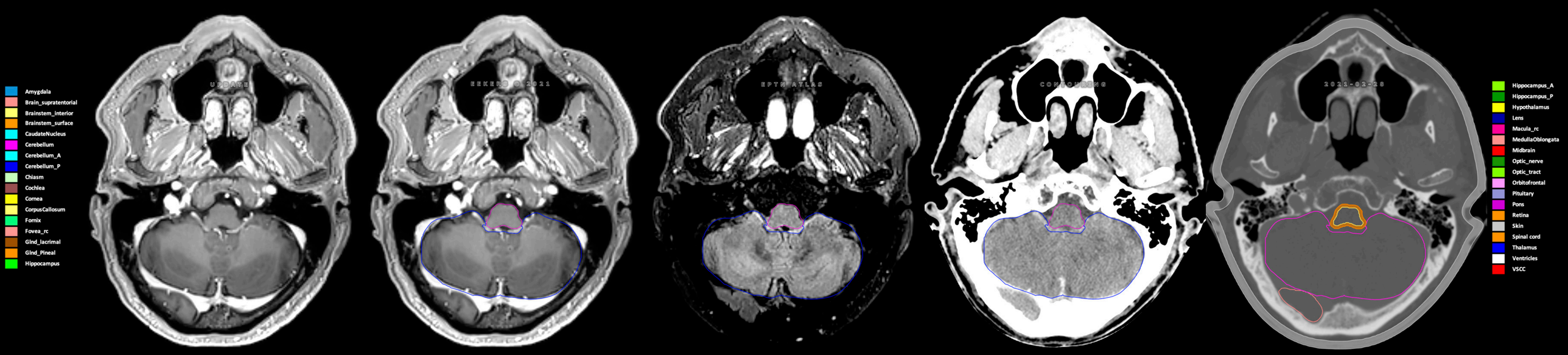

Amygdala
Brain_supratentorial
Brainstem_interior
Brainstem_surface
CaudateNucleus
Cerebellum
Cerebellum_A
Cerebellum_P
Chiasm
Cochlea
Cornea
CorpusCallosum
Fornix
Fovea_rc
Gland_lacrimal
Gland_Pineal
Hippocampus
UPDATE
EPTN ATLAS
CONTOURING
2021-02-28
Hippocampus_A
Hippocampus_P
Hypothalamus
Lens
Macula_rc
MedullaOblongata
Midbrain
Optic_nerve
Optic_tract
Orbitofrontal
Pituitary
Pons
Retina
Skin
Spinal cord
Thalamus
Ventricles
VSCC

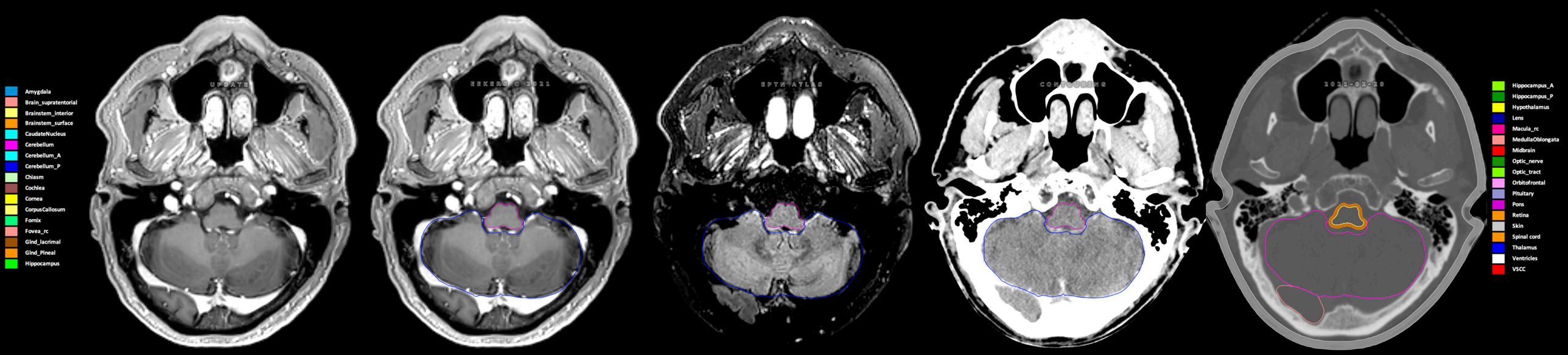

Amygdala
Brain_supratentorial
Brainstem_interior
Brainstem_surface
CaudateNucleus
Cerebellum
Cerebellum_A
Cerebellum_P
Chiasm
Cochlea
Cornea
CorpusCallosum
Fornix
Fovea_rc
Gland_lacrimal
Gland_Pineal
Hippocampus
UPDATE
EPTN ATLAS
CONTOURING
2021-02-28
Hippocampus_A
Hippocampus_P
Hypothalamus
Lens
Macula_rc
MedullaOblongata
Midbrain
Optic_nerve
Optic_tract
Orbitofrontal
Pituitary
Pons
Retina
Skin
Spinal cord
Thalamus
Ventricles
VSCC

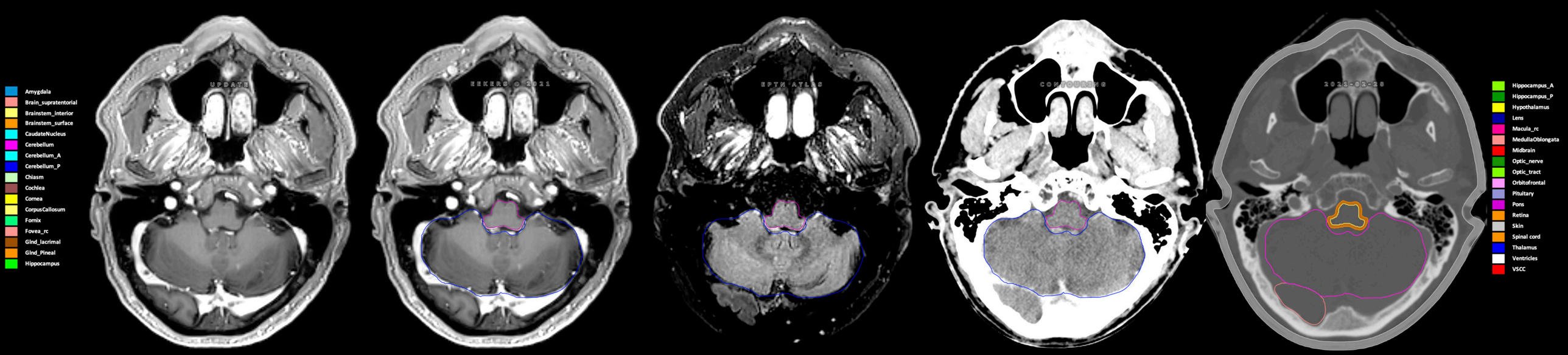

Amygdala
Brain_supratentorial
Brainstem_interior
Brainstem_surface
CaudateNucleus
Cerebellum
Cerebellum_A
Cerebellum_P
Chiasm
Cochlea
Cornea
CorpusCallosum
Fornix
Fovea_rc
Glnd_lacrimal
Glnd_Pineal
Hippocampus
UPDATE
EPTH ATLAS
CONTOURING
2021-02-28
Hippocampus_A
Hippocampus_P
Hypothalamus
Lens
Macula_rc
MedullaOblongata
Midbrain
Optic_nerve
Optic_tract
Orbitofrontal
Pituitary
Pons
Retina
Skin
Spinal cord
Thalamus
Ventricles
VSCC

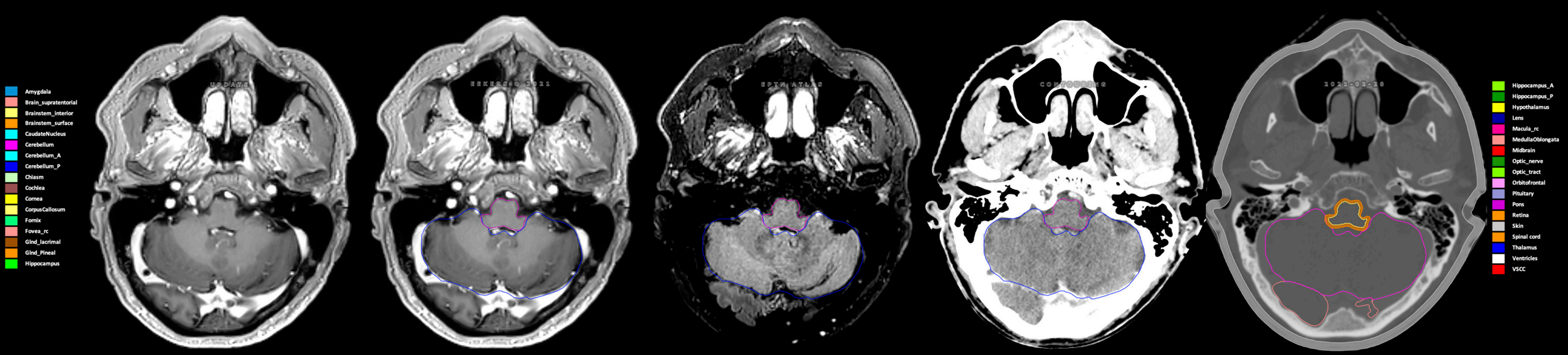

Amygdala
Brain_supratentorial
Brainstem_interior
Brainstem_surface
CaudateNucleus
Cerebellum
Cerebellum_A
Cerebellum_P
Chiasm
Cochlea
Cornea
CorpusCallosum
Fornix
Fovea_rc
Gland_lacrimal
Gland_Pineal
Hippocampus
UPDATE
EPTN ATLAS
CONTOURING
2021-02-28
Hippocampus_A
Hippocampus_P
Hypothalamus
Lens
Macula_rc
MedullaOblongata
Midbrain
Optic_nerve
Optic_tract
Orbitofrontal
Pituitary
Pons
Retina
Skin
Spinal cord
Thalamus
Ventricles
VSCC

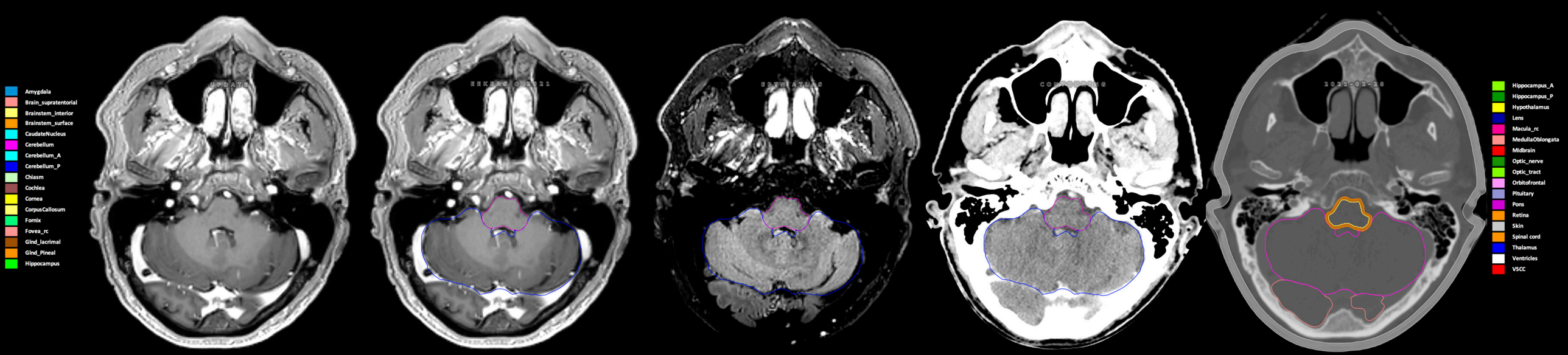

Amygdala
Brain_supratentorial
Brainstem_interior
Brainstem_surface
CaudateNucleus
Cerebellum
Cerebellum_A
Cerebellum_P
Chiasm
Cochlea
Cornea
CorpusCallosum
Fornix
Fovea_rc
Gland_lacrimal
Gland_Pineal
Hippocampus
UPDATE
EEKEMS © 2021
EPTH ATLAS
CONTOURING
2021-02-28
Hippocampus_A
Hippocampus_P
Hypothalamus
Lens
Macula_rc
MedullaOblongata
Midbrain
Optic_nerve
Optic_tract
Orbitofrontal
Pituitary
Pons
Retina
Skin
Spinal cord
Thalamus
Ventricles
VSCC

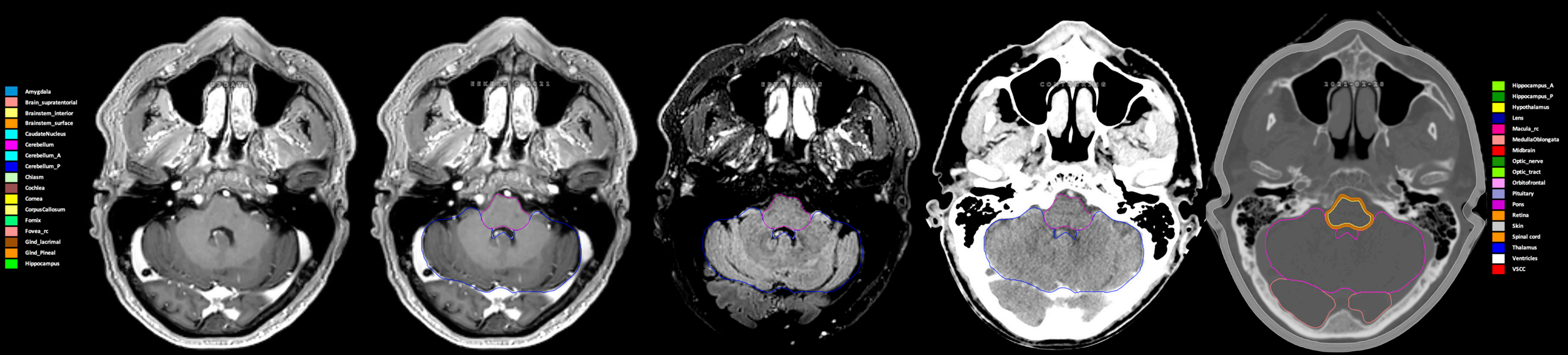

Amygdala
Brain_supratentorial
Brainstem_interior
Brainstem_surface
CaudateNucleus
Cerebellum
Cerebellum_A
Cerebellum_P
Chiasm
Cochlea
Cornea
CorpusCallosum
Fornix
Fovea_rc
Gland_lacrimal
Gland_Pineal
Hippocampus
UNDATE
EEKEND @ 2021
EPTH ATLAS
CONFORMME
2021-02-28
Hippocampus_A
Hippocampus_P
Hypothalamus
Lens
Macula_rc
MedullaOblongata
Midbrain
Optic_nerve
Optic_tract
Orbitofrontal
Pituitary
Pons
Retina
Skin
Spinal cord
Thalamus
Ventricles
VSCC

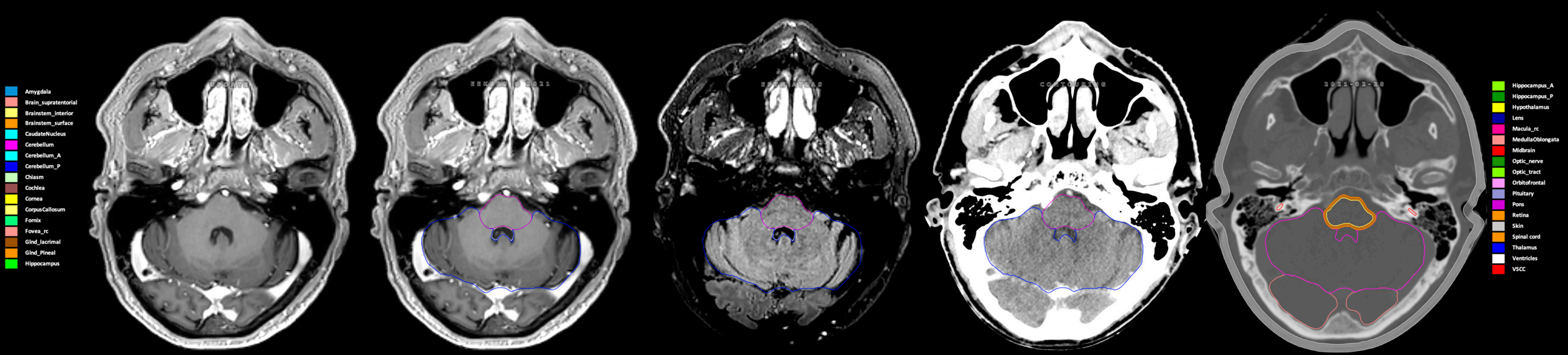

Amygdala
Brain_supratentorial
Brainstem_interior
Brainstem_surface
CaudateNucleus
Cerebellum
Cerebellum_A
Cerebellum_P
Chiasm
Cochlea
Cornea
CorpusCallosum
Fornix
Fovea_rc
Gland_lacrimal
Gland_Pineal
Hippocampus
UPDATE
EEKERS © 2021
EPTH ATLAS
CONSORTIUM
2021-01-28
Hippocampus_A
Hippocampus_P
Hypothalamus
Lens
Macula_rc
MedullaOblongata
Midbrain
Optic_nerve
Optic_tract
Orbitofrontal
Pituitary
Pons
Retina
Skin
Spinal cord
Thalamus
Ventricles
VSCC

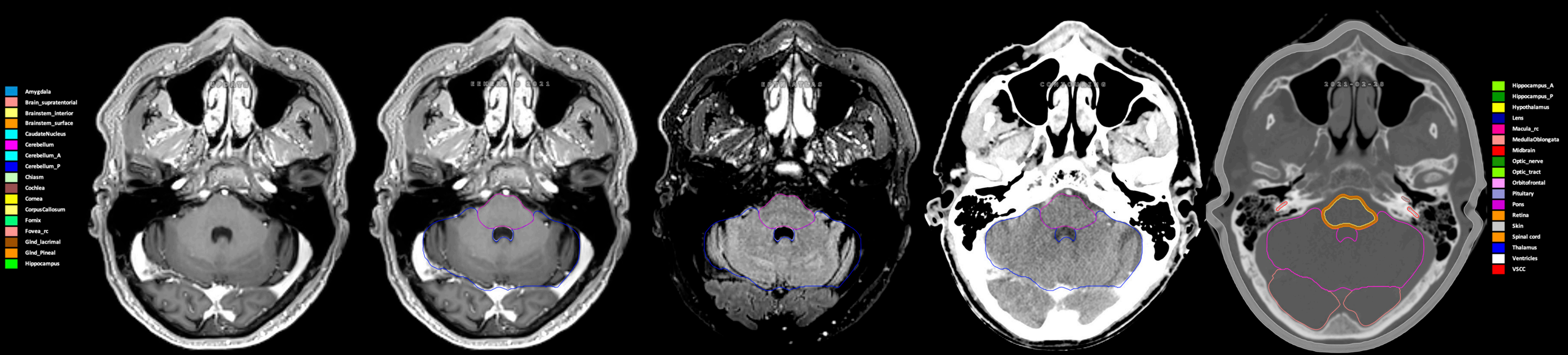

Amygdala
Brain_supratentorial
Brainstem_interior
Brainstem_surface
CaudateNucleus
Cerebellum
Cerebellum_A
Cerebellum_P
Chiasm
Cochlea
Cornea
CorpusCallosum
Fornix
Fovea_rc
Gland_lacrimal
Gland_Pineal
Hippocampus
UPDATE
EEKERS © 2021
EPTH ATLAS
CONFORMME
2021-02-25
Hippocampus_A
Hippocampus_P
Hypothalamus
Lens
Macula_rc
MedullaOblongata
Midbrain
Optic_nerve
Optic_tract
Orbitofrontal
Pituitary
Pons
Retina
Skin
Spinal cord
Thalamus
Ventricles
VSCC

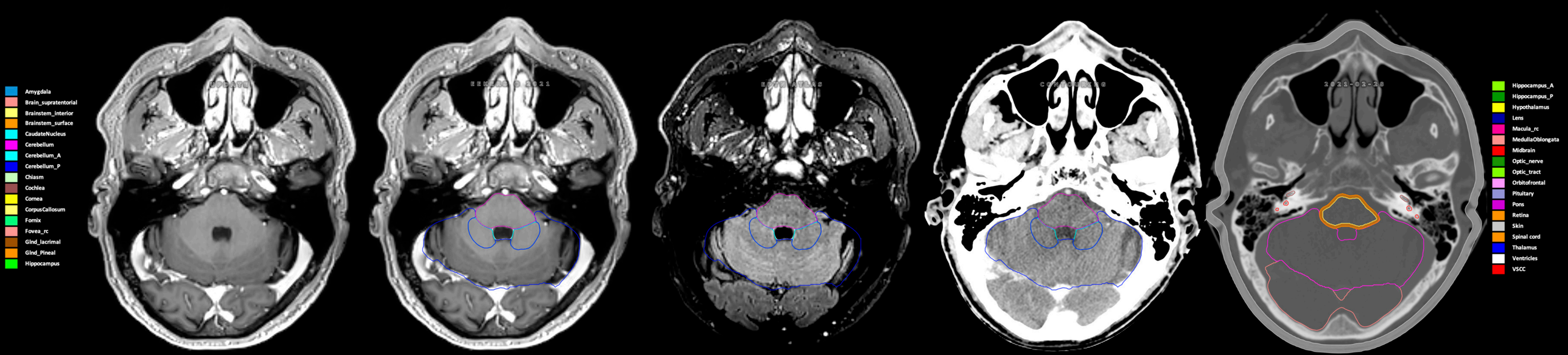

Amygdala
Brain_supratentorial
Brainstem_interior
Brainstem_surface
CaudateNucleus
Cerebellum
Cerebellum_A
Cerebellum_P
Chiasm
Cochlea
Cornea
CorpusCallosum
Fornix
Fovea_rc
Gland_lacrimal
Gland_Pineal
Hippocampus
UPDATED
EKEKERSEO 2021
EPTH ATLAS
CONTOURING
2021-01-25
Hippocampus_A
Hippocampus_P
Hypothalamus
Lens
Macula_rc
MedullaOblongata
Midbrain
Optic_nerve
Optic_tract
Orbitofrontal
Pituitary
Pons
Retina
Skin
Spinal cord
Thalamus
Ventricles
VSCC

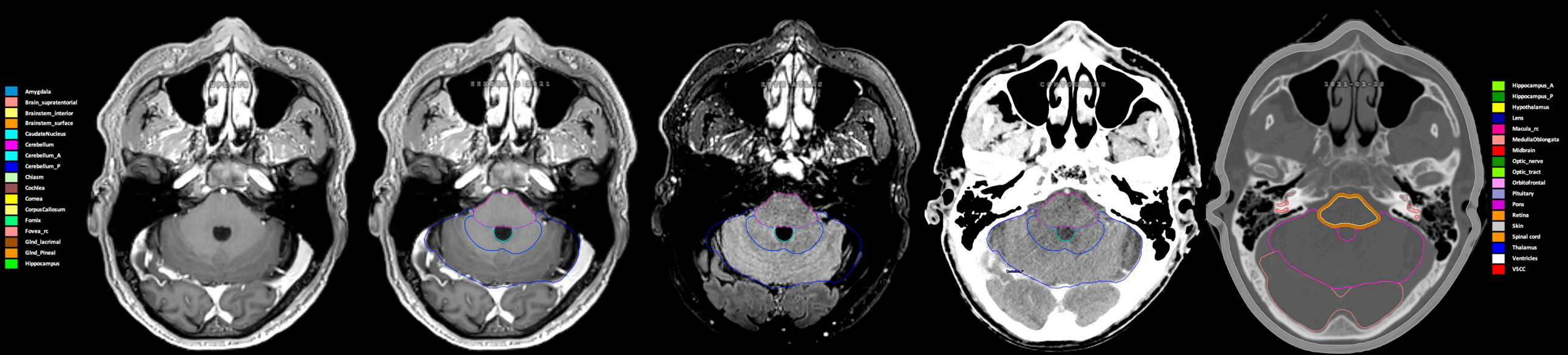

Amygdala
Brain_supratentorial
Brainstem_interior
Brainstem_surface
CaudateNucleus
Cerebellum
Cerebellum_A
Cerebellum_P
Chiasm
Cochlea
Cornea
CorpusCallosum
Fornix
Fovea_rc
Gland_lacrimal
Gland_Pineal
Hippocampus
Hippocampus_A
Hippocampus_P
Hypothalamus
Lens
Macula_rc
MedullaOblongata
Midbrain
Optic_nerve
Optic_tract
Orbitofrontal
Pituitary
Pons
Retina
Skin
Spinal cord
Thalamus
Ventricles
VSCC

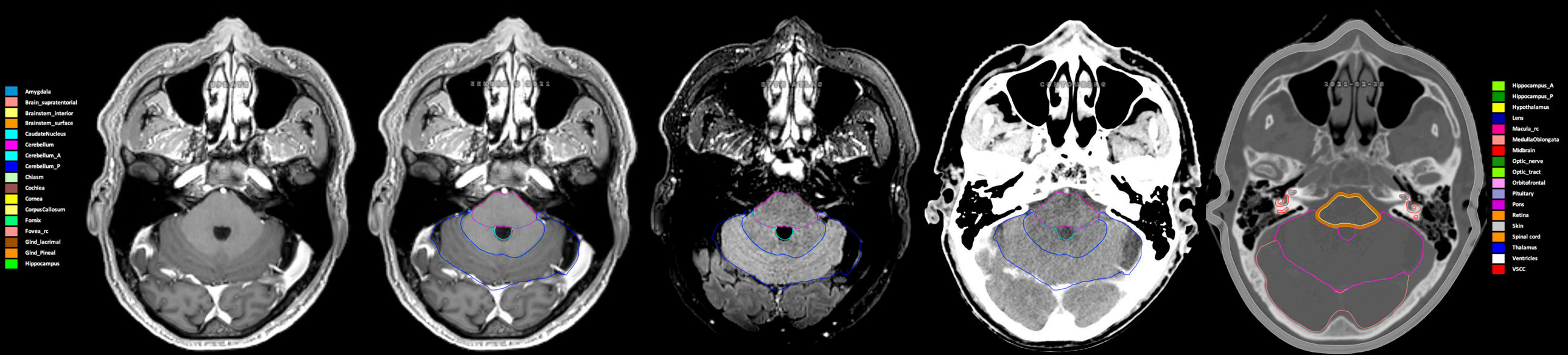

Amygdala
Brain_supratentorial
Brainstem_interior
Brainstem_surface
CaudateNucleus
Cerebellum
Cerebellum_A
Cerebellum_P
Chiasm
Cochlea
Cornea
CorpusCallosum
Fornix
Fovea_rc
Gland_lacrimal
Gland_Pineal
Hippocampus
Hippocampus_A
Hippocampus_P
Hypothalamus
Lens
Macula_rc
MedullaOblongata
Midbrain
Optic_nerve
Optic_tract
Orbitofrontal
Pituitary
Pons
Retina
Skin
Spinal cord
Thalamus
Ventricles
VSCC

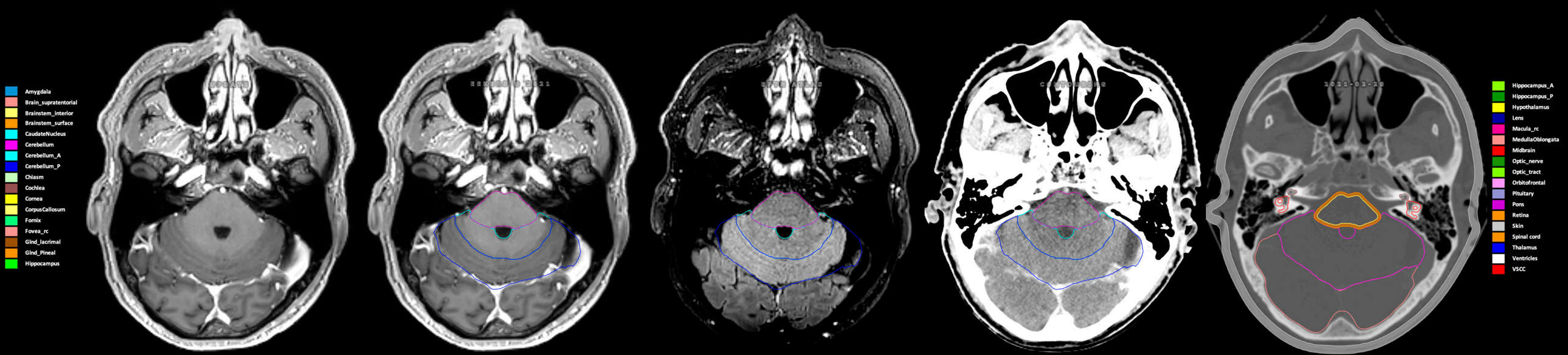

Amygdala
Brain_supratentorial
Brainstem_interior
Brainstem_surface
CaudateNucleus
Cerebellum
Cerebellum_A
Cerebellum_P
Chiasm
Cochlea
Cornea
CorpusCallosum
Fornix
Fovea_rc
Gland_lacrimal
Gland_Pineal
Hippocampus
Hippocampus_A
Hippocampus_P
Hypothalamus
Lens
Macula_rc
MedullaOblongata
Midbrain
Optic_nerve
Optic_tract
Orbitofrontal
Pituitary
Pons
Retina
Skin
Spinal cord
Thalamus
Ventricles
VSCC

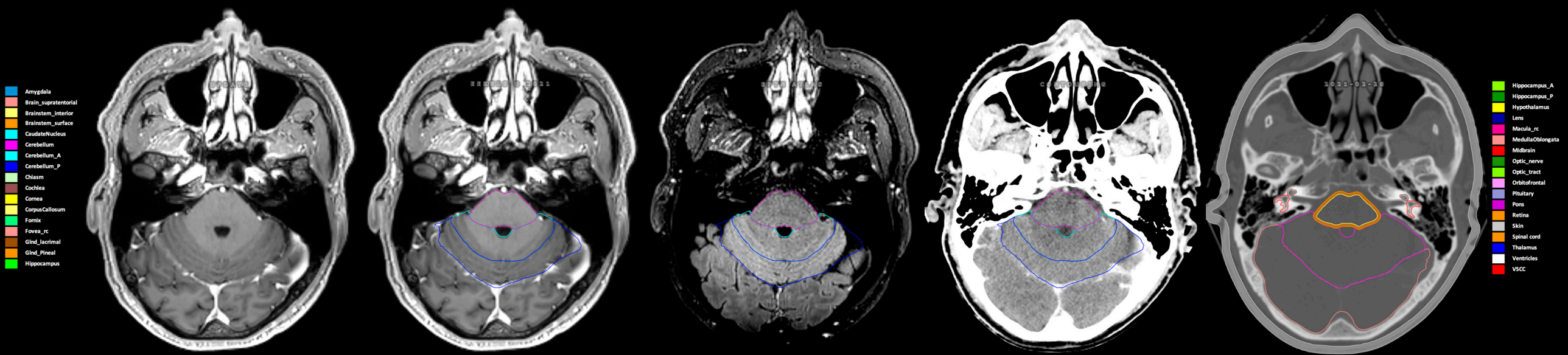

Amygdala
Brain_supratentorial
Brainstem_interior
Brainstem_surface
CaudateNucleus
Cerebellum
Cerebellum_A
Cerebellum_P
Chiasm
Cochlea
Cornea
CorpusCallosum
Fornix
Fovea_rc
Gland_lacrimal
Gland_Pineal
Hippocampus
Hippocampus_A
Hippocampus_P
Hypothalamus
Lens
Macula_rc
MedullaOblongata
Midbrain
Optic_nerve
Optic_tract
Orbitofrontal
Pituitary
Pons
Retina
Skin
Spinal cord
Thalamus
Ventricles
VSCC

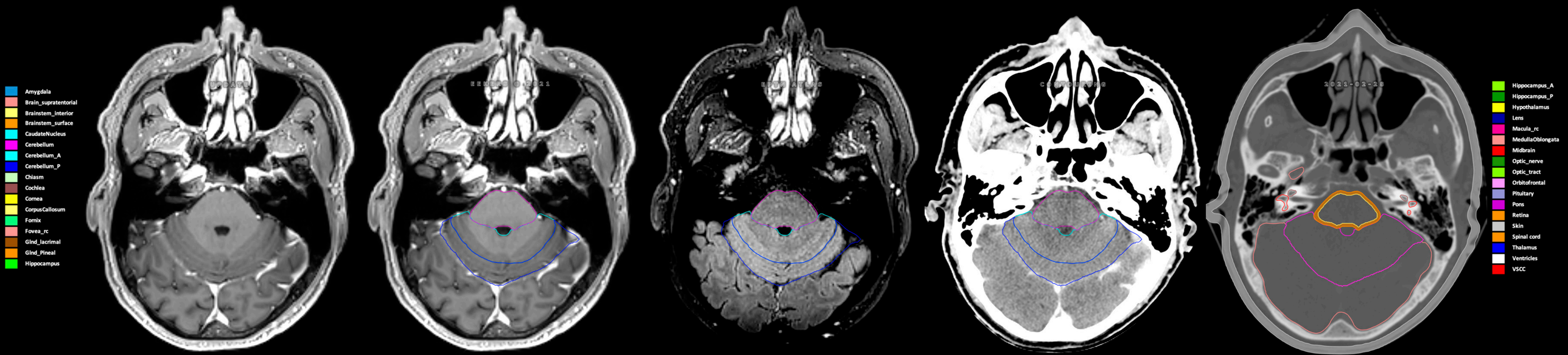

Amygdala
Brain_supratentorial
Brainstem_interior
Brainstem_surface
CaudateNucleus
Cerebellum
Cerebellum_A
Cerebellum_P
Chiasm
Cochlea
Cornea
CorpusCallosum
Fornix
Fovea_rc
Gland_lacrimal
Gland_Pineal
Hippocampus
Hippocampus_A
Hippocampus_P
Hypothalamus
Lens
Macula_rc
MedullaOblongata
Midbrain
Optic_nerve
Optic_tract
Orbitofrontal
Pituitary
Pons
Retina
Skin
Spinal cord
Thalamus
Ventricles
VSCC

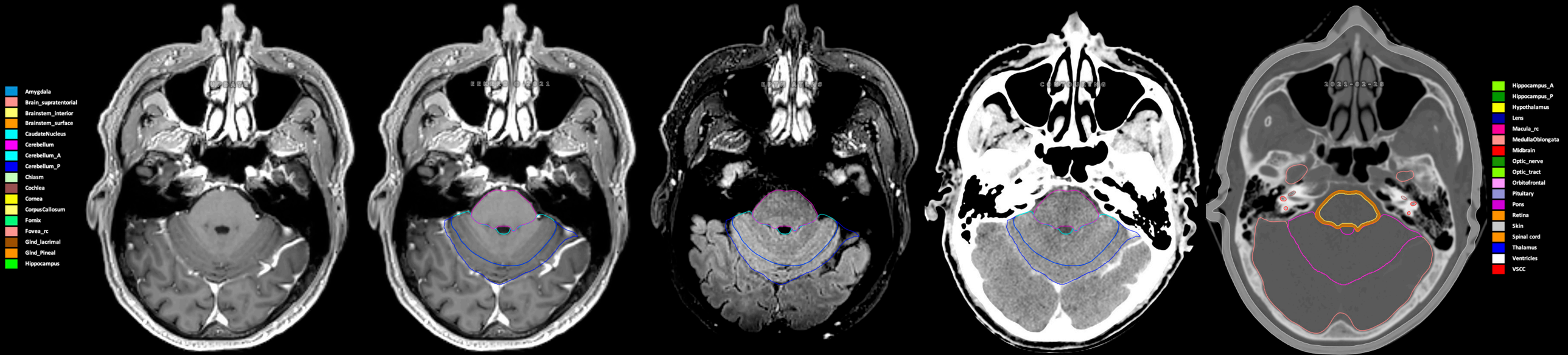

Amygdala
Brain_supratentorial
Brainstem_interior
Brainstem_surface
CaudateNucleus
Cerebellum
Cerebellum_A
Cerebellum_P
Chiasm
Cochlea
Cornea
CorpusCallosum
Fornix
Fovea_rc
Gland_lacrimal
Gland_Pineal
Hippocampus
Hippocampus_A
Hippocampus_P
Hypothalamus
Lens
Macula_rc
MedullaOblongata
Midbrain
Optic_nerve
Optic_tract
Orbitofrontal
Pituitary
Pons
Retina
Skin
Spinal cord
Thalamus
Ventricles
VSCC

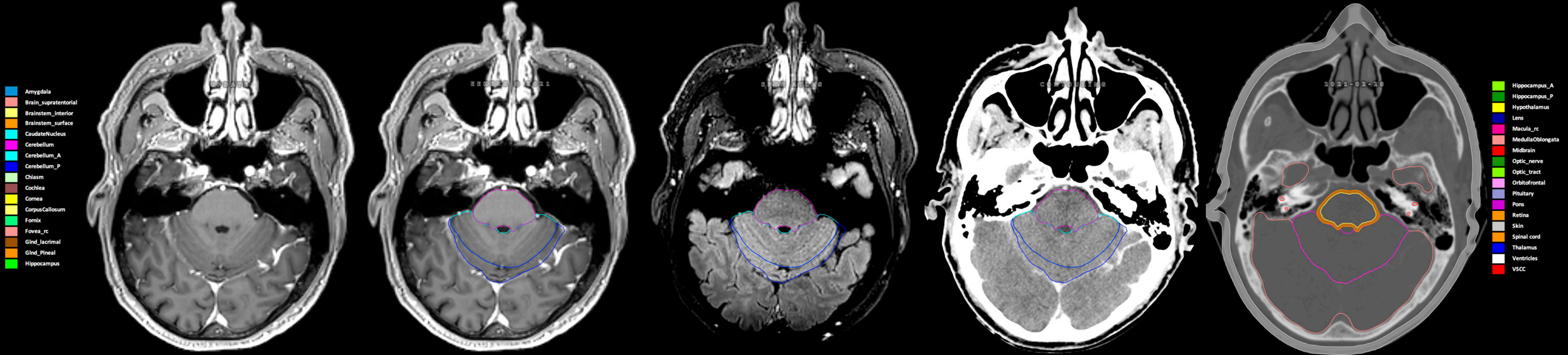

Amygdala
Brain_supratentorial
Brainstem_interior
Brainstem_surface
CaudateNucleus
Cerebellum
Cerebellum_A
Cerebellum_P
Chiasm
Cochlea
Cornea
CorpusCallosum
Fornix
Fovea_rc
Gland_lacrimal
Gland_Pineal
Hippocampus
Hippocampus_A
Hippocampus_P
Hypothalamus
Lens
Macula_rc
MedullaOblongata
Midbrain
Optic_nerve
Optic_tract
Orbitofrontal
Pituitary
Pons
Retina
Skin
Spinal cord
Thalamus
Ventricles
VSCC

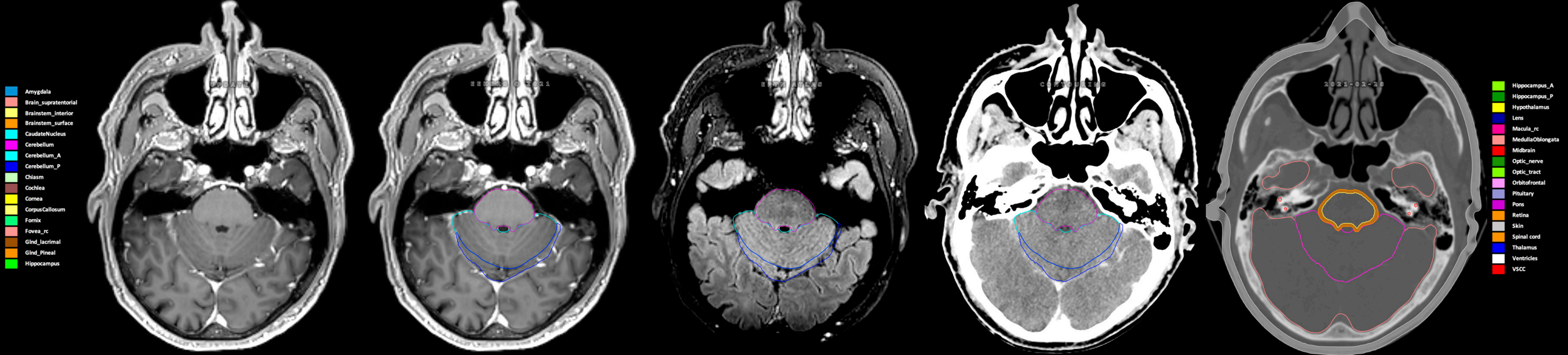

Amygdala
Brain_supratentorial
Brainstem_interior
Brainstem_surface
CaudateNucleus
Cerebellum
Cerebellum_A
Cerebellum_P
Chiasm
Cochlea
Cornea
CorpusCallosum
Fomix
Fovea_rc
Glnd_lacrimal
Glnd_Pineal
Hippocampus
Hippocampus_A
Hippocampus_P
Hypothalamus
Lens
Macula_rc
MedullaOblongata
Midbrain
Optic_nerve
Optic_tract
Orbitofrontal
Pituitary
Pons
Retina
Skin
Spinal cord
Thalamus
Ventricles
VSCC

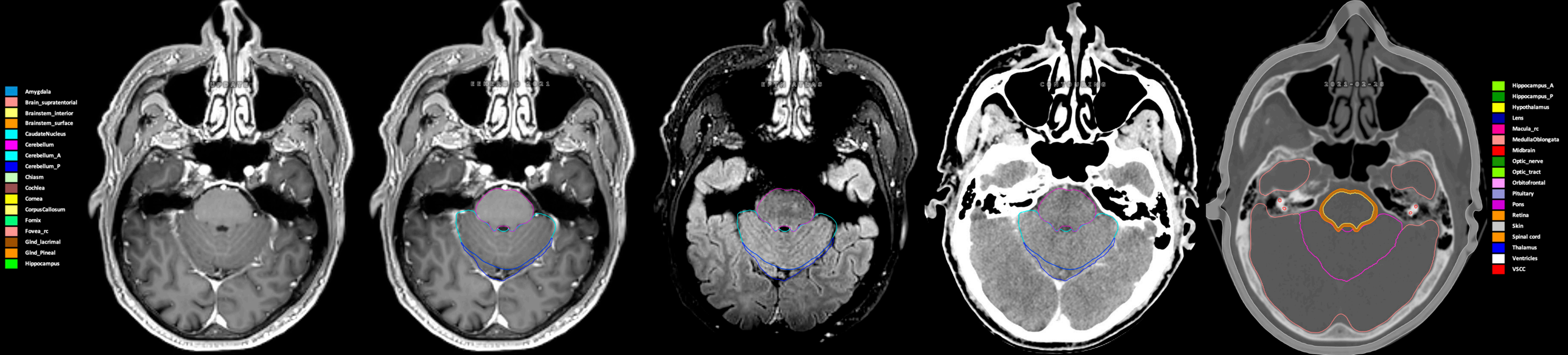

Amygdala
Brain_supratentorial
Brainstem_interior
Brainstem_surface
CaudateNucleus
Cerebellum
Cerebellum_A
Cerebellum_P
Chiasm
Cochlea
Cornea
CorpusCallosum
Fornix
Fovea_rc
Gland_lacrimal
Gland_Pineal
Hippocampus
Hippocampus_A
Hippocampus_P
Hypothalamus
Lens
Macula_rc
MedullaOblongata
Midbrain
Optic_nerve
Optic_tract
Orbitofrontal
Pituitary
Pons
Retina
Skin
Spinal cord
Thalamus
Ventricles
VSCC

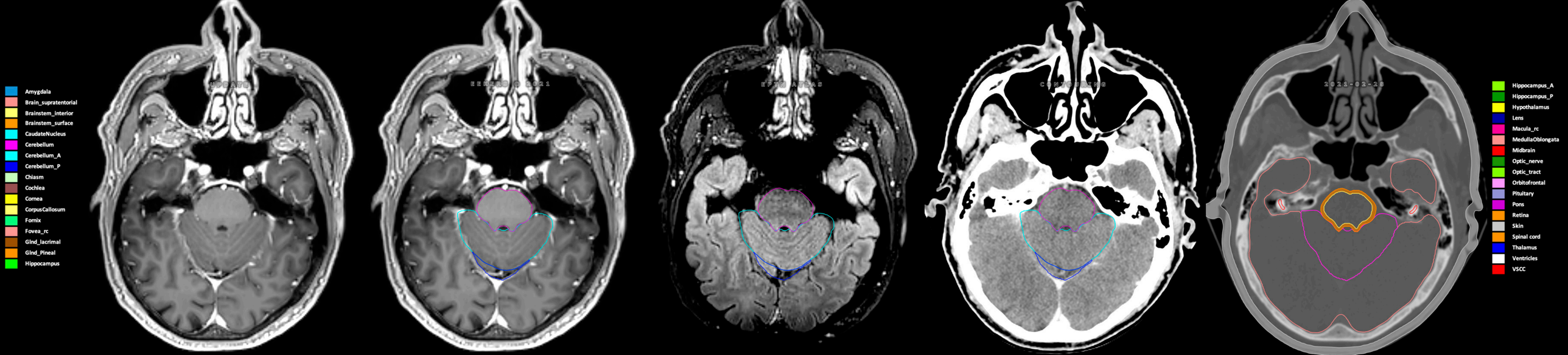

Amygdala
Brain_supratentorial
Brainstem_interior
Brainstem_surface
CaudateNucleus
Cerebellum
Cerebellum_A
Cerebellum_P
Chiasm
Cochlea
Cornea
CorpusCallosum
Fornix
Fovea_rc
Gland_lacrimal
Gland_Pineal
Hippocampus
Hippocampus_A
Hippocampus_P
Hypothalamus
Lens
Macula_rc
MedullaOblongata
Midbrain
Optic_nerve
Optic_tract
Orbitofrontal
Pituitary
Pons
Retina
Skin
Spinal cord
Thalamus
Ventricles
VSCC

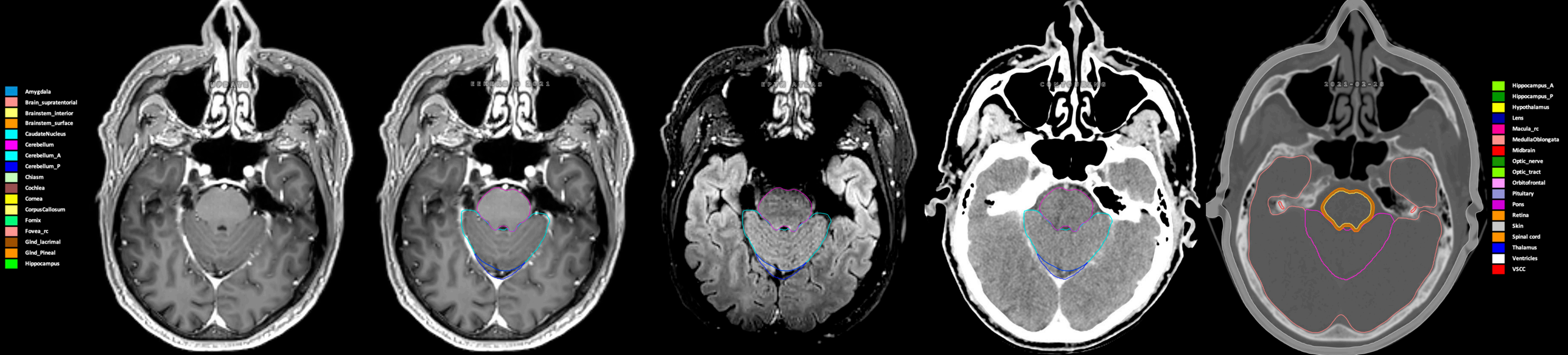

Amygdala
Brain_supratentorial
Brainstem_interior
Brainstem_surface
CaudateNucleus
Cerebellum
Cerebellum_A
Cerebellum_P
Chiasm
Cochlea
Cornea
CorpusCallosum
Fornix
Fovea_rc
Glnd_lacrimal
Glnd_Pineal
Hippocampus
Hippocampus_A
Hippocampus_P
Hypothalamus
Lens
Macula_rc
MedullaOblongata
Midbrain
Optic_nerve
Optic_tract
Orbitofrontal
Pituitary
Pons
Retina
Skin
Spinal cord
Thalamus
Ventricles
VSCC

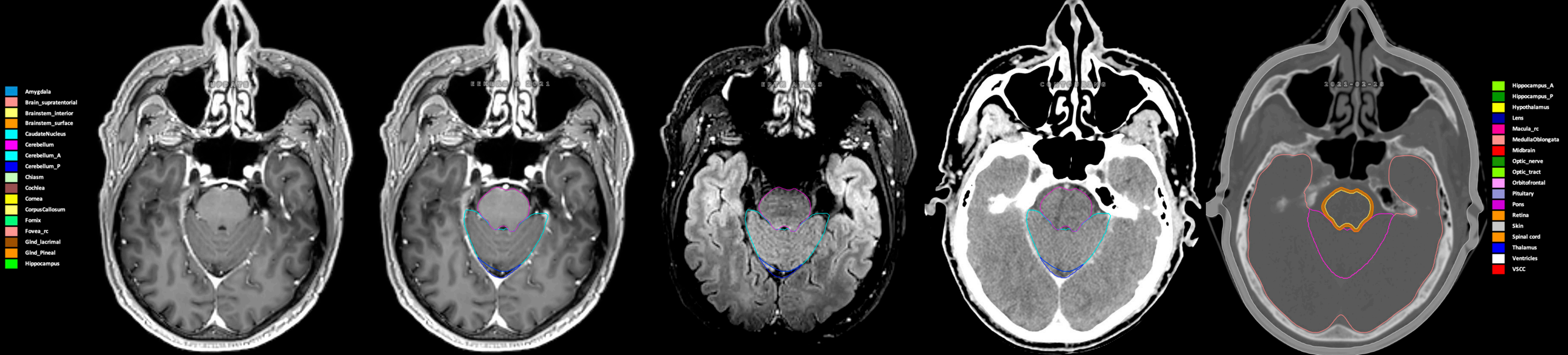

Amygdala
Brain_supratentorial
Brainstem_interior
Brainstem_surface
CaudateNucleus
Cerebellum
Cerebellum_A
Cerebellum_P
Chiasm
Cochlea
Cornea
CorpusCallosum
Fornix
Fovea_rc
Gland_lacrimal
Gland_Pineal
Hippocampus
Hippocampus_A
Hippocampus_P
Hypothalamus
Lens
Macula_rc
MedullaOblongata
Midbrain
Optic_nerve
Optic_tract
Orbitofrontal
Pituitary
Pons
Retina
Skin
Spinal cord
Thalamus
Ventricles
VSCC

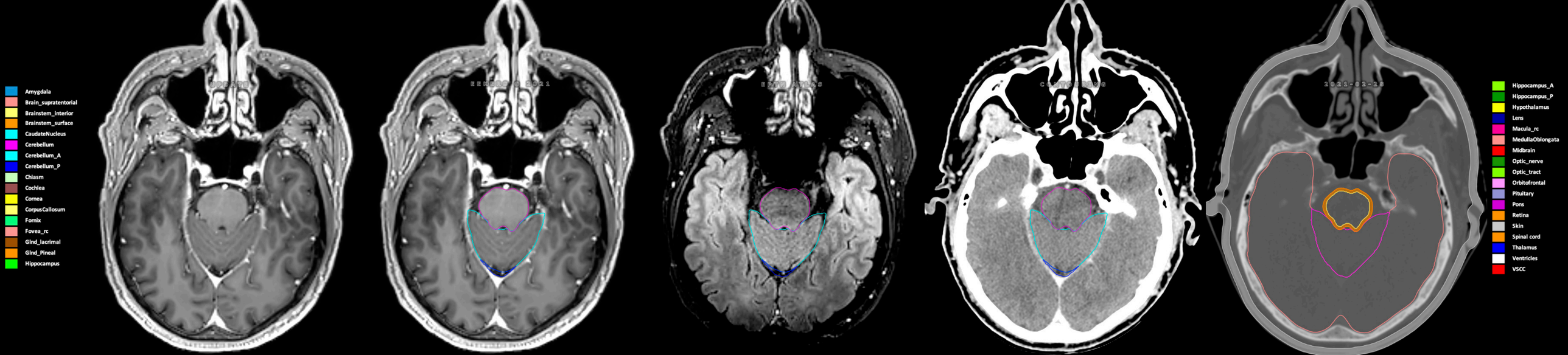

Amygdala
Brain_supratentorial
Brainstem_interior
Brainstem_surface
CaudateNucleus
Cerebellum
Cerebellum_A
Cerebellum_P
Chiasm
Cochlea
Cornea
CorpusCallosum
Fornix
Fovea_rc
Gland_lacrimal
Gland_Pineal
Hippocampus
Hippocampus_A
Hippocampus_P
Hypothalamus
Lens
Macula_rc
MedullaOblongata
Midbrain
Optic_nerve
Optic_tract
Orbitofrontal
Pituitary
Pons
Retina
Skin
Spinal cord
Thalamus
Ventricles
VSCC

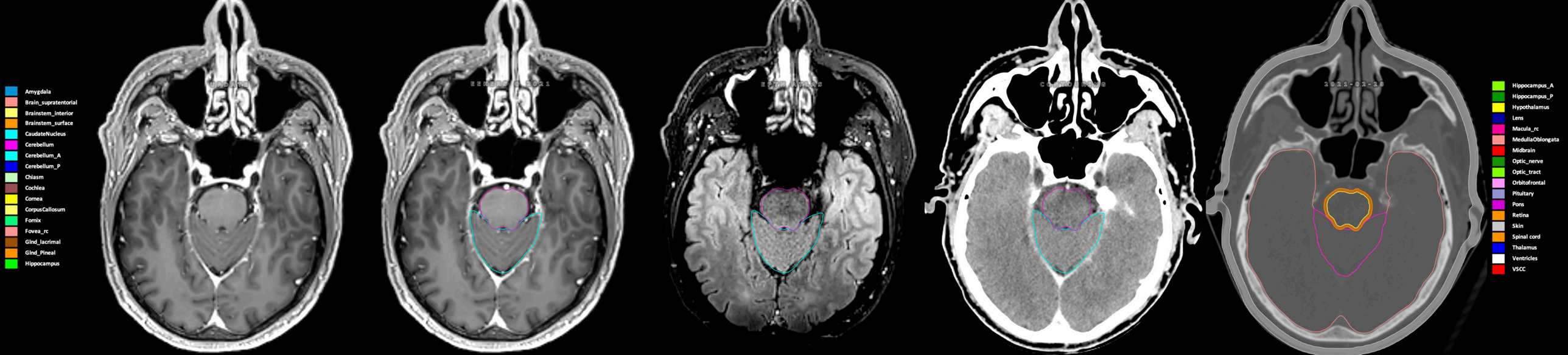

Amygdala
Brain_supratentorial
Brainstem_interior
Brainstem_surface
CaudateNucleus
Cerebellum
Cerebellum_A
Cerebellum_P
Chiasm
Cochlea
Cornea
CorpusCallosum
Fornix
Fovea_rc
Gland_lacrimal
Gland_Pineal
Hippocampus
Hippocampus_A
Hippocampus_P
Hypothalamus
Lens
Macula_rc
MedullaOblongata
Midbrain
Optic_nerve
Optic_tract
Orbitofrontal
Pituitary
Pons
Retina
Skin
Spinal cord
Thalamus
Ventricles
VSCC

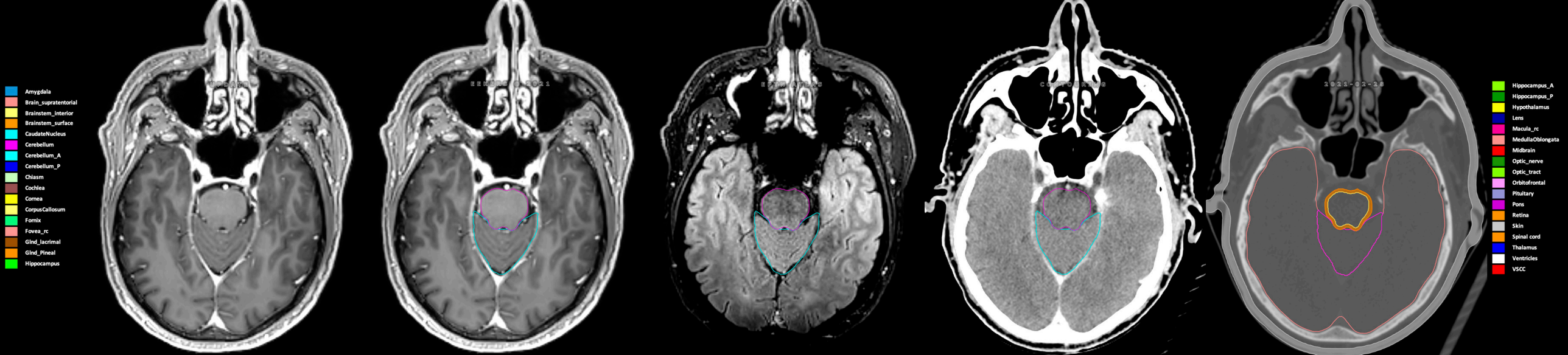

Amygdala
Brain_supratentorial
Brainstem_interior
Brainstem_surface
CaudateNucleus
Cerebellum
Cerebellum_A
Cerebellum_P
Chiasm
Cochlea
Cornea
CorpusCallosum
Fornix
Fovea_rc
Gland_lacrimal
Gland_Pineal
Hippocampus
Hippocampus_A
Hippocampus_P
Hypothalamus
Lens
Macula_rc
MedullaOblongata
Midbrain
Optic_nerve
Optic_tract
Orbitofrontal
Pituitary
Pons
Retina
Skin
Spinal cord
Thalamus
Ventricles
VSCC

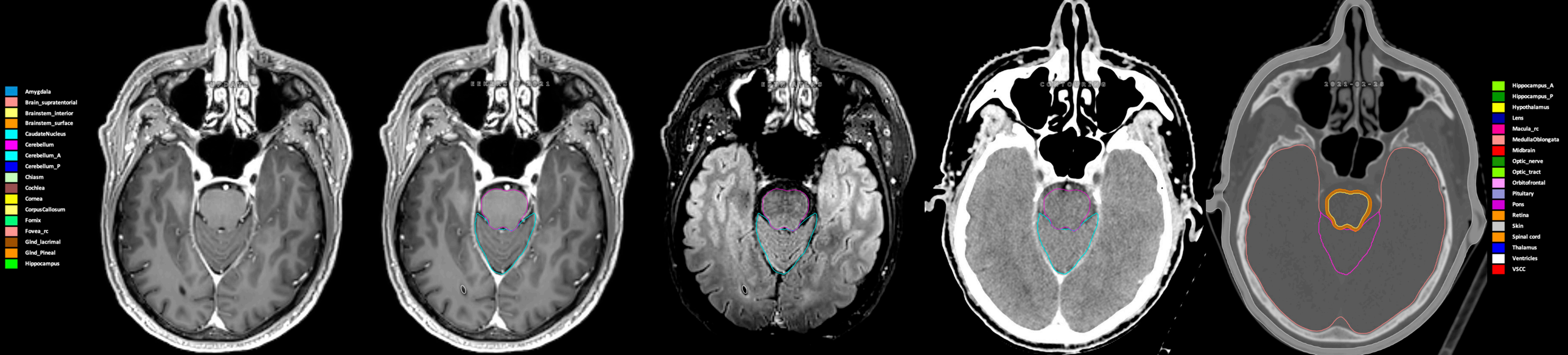

Amygdala
Brain_supratentorial
Brainstem_interior
Brainstem_surface
CaudateNucleus
Cerebellum
Cerebellum_A
Cerebellum_P
Chiasm
Cochlea
Cornea
CorpusCallosum
Fornix
Fovea_rc
Gland_lacrimal
Gland_Pineal
Hippocampus
Hippocampus_A
Hippocampus_P
Hypothalamus
Lens
Macula_rc
MedullaOblongata
Midbrain
Optic_nerve
Optic_tract
Orbitofrontal
Pituitary
Pons
Retina
Skin
Spinal cord
Thalamus
Ventricles
VSCC

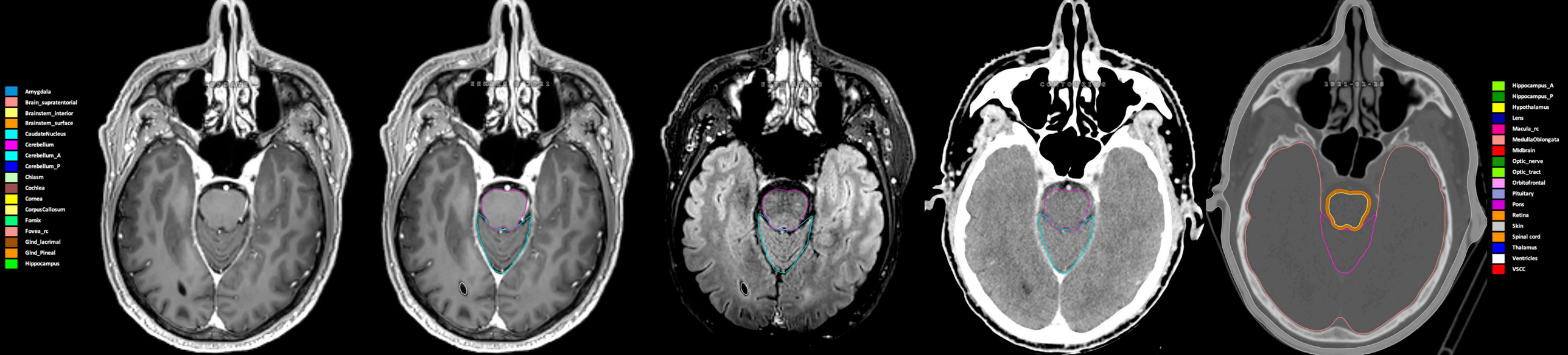

Amygdala
Brain_supratentorial
Brainstem_interior
Brainstem_surface
CaudateNucleus
Cerebellum
Cerebellum_A
Cerebellum_P
Chiasm
Cochlea
Cornea
CorpusCallosum
Fornix
Fovea_rc
Gland_lacrimal
Gland_Pineal
Hippocampus
Hippocampus_A
Hippocampus_P
Hypothalamus
Lens
Macula_rc
MedullaOblongata
Midbrain
Optic_nerve
Optic_tract
Orbitofrontal
Pituitary
Pons
Retina
Skin
Spinal cord
Thalamus
Ventricles
VSCC

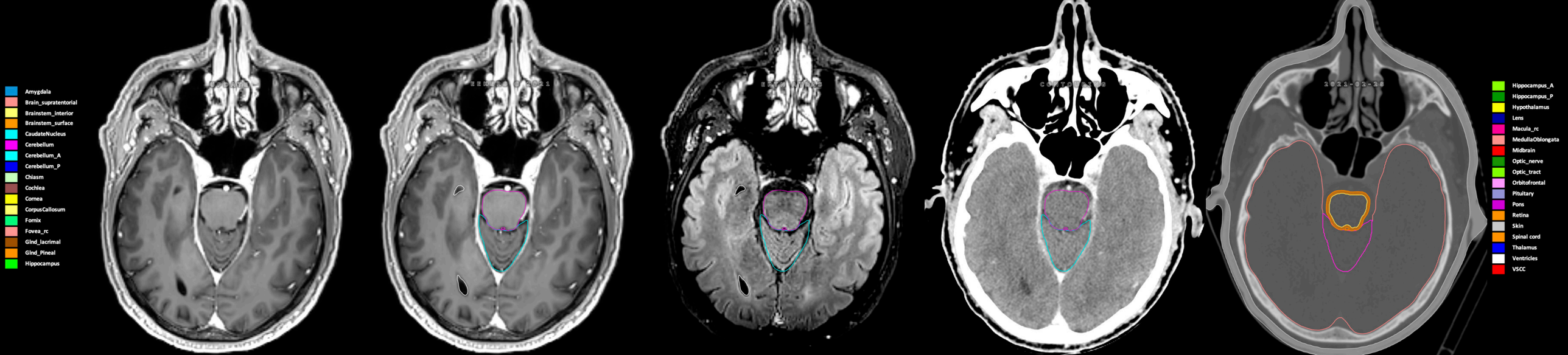

Amygdala
Brain_supratentorial
Brainstem_interior
Brainstem_surface
CaudateNucleus
Cerebellum
Cerebellum_A
Cerebellum_P
Chiasm
Cochlea
Cornea
CorpusCallosum
Fornix
Fovea_rc
Gland_lacrimal
Gland_Pineal
Hippocampus
Hippocampus_A
Hippocampus_P
Hypothalamus
Lens
Macula_rc
MedullaOblongata
Midbrain
Optic_nerve
Optic_tract
Orbitofrontal
Pituitary
Pons
Retina
Skin
Spinal cord
Thalamus
Ventricles
VSCC

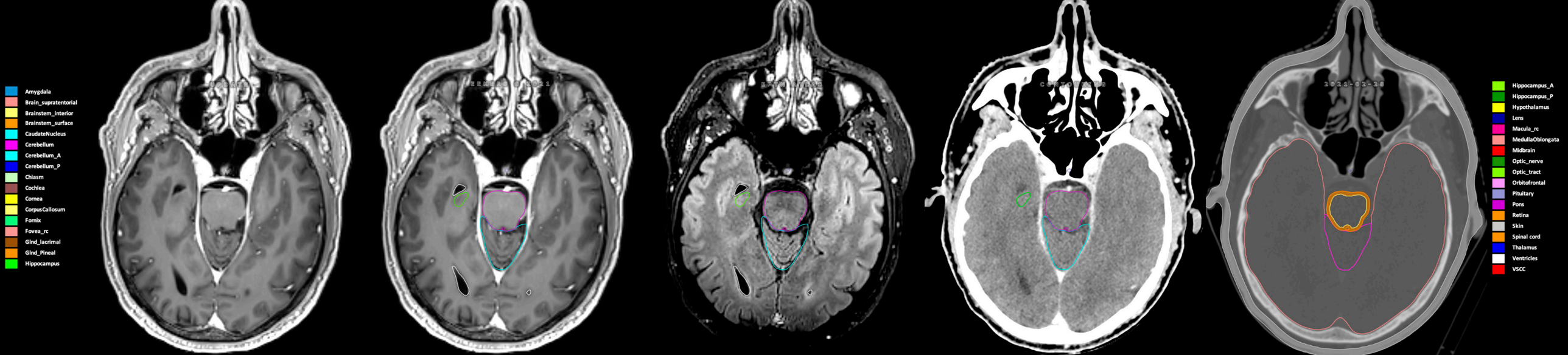

Amygdala
Brain_supratentorial
Brainstem_interior
Brainstem_surface
CaudateNucleus
Cerebellum
Cerebellum_A
Cerebellum_P
Chiasm
Cochlea
Cornea
CorpusCallosum
Fornix
Fovea_rc
Gland_lacrimal
Gland_Pineal
Hippocampus
Hippocampus_A
Hippocampus_P
Hypothalamus
Lens
Macula_rc
MedullaOblongata
Midbrain
Optic_nerve
Optic_tract
Orbitofrontal
Pituitary
Pons
Retina
Skin
Spinal cord
Thalamus
Ventricles
VSCC

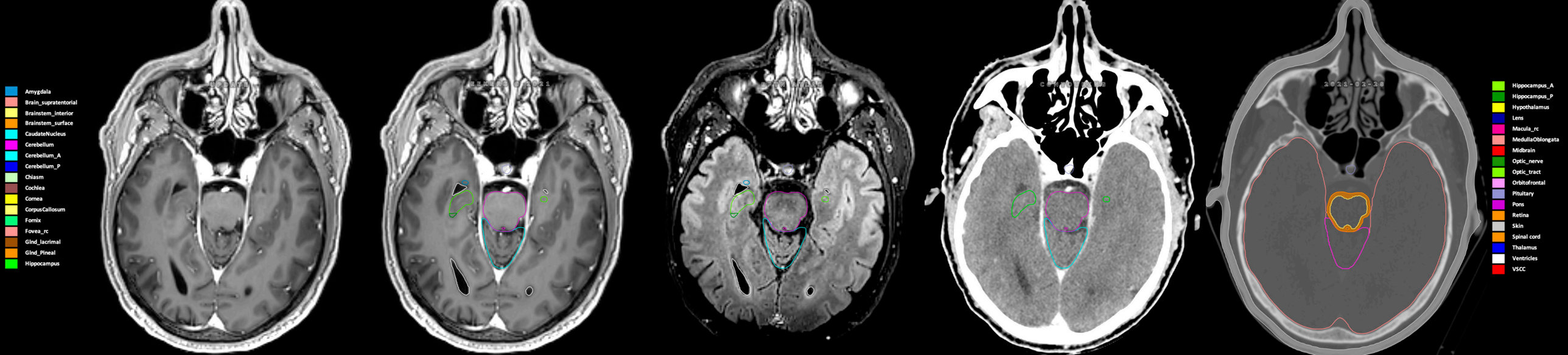

Amygdala
Brain_supratentorial
Brainstem_interior
Brainstem_surface
CaudateNucleus
Cerebellum
Cerebellum_A
Cerebellum_P
Chiasm
Cochlea
Cornea
CorpusCallosum
Fornix
Fovea_rc
Gland_lacrimal
Gland_Pineal
Hippocampus
Hippocampus_A
Hippocampus_P
Hypothalamus
Lens
Macula_rc
MedullaOblongata
Midbrain
Optic_nerve
Optic_tract
Orbitofrontal
Pituitary
Pons
Retina
Skin
Spinal cord
Thalamus
Ventricles
VSCC

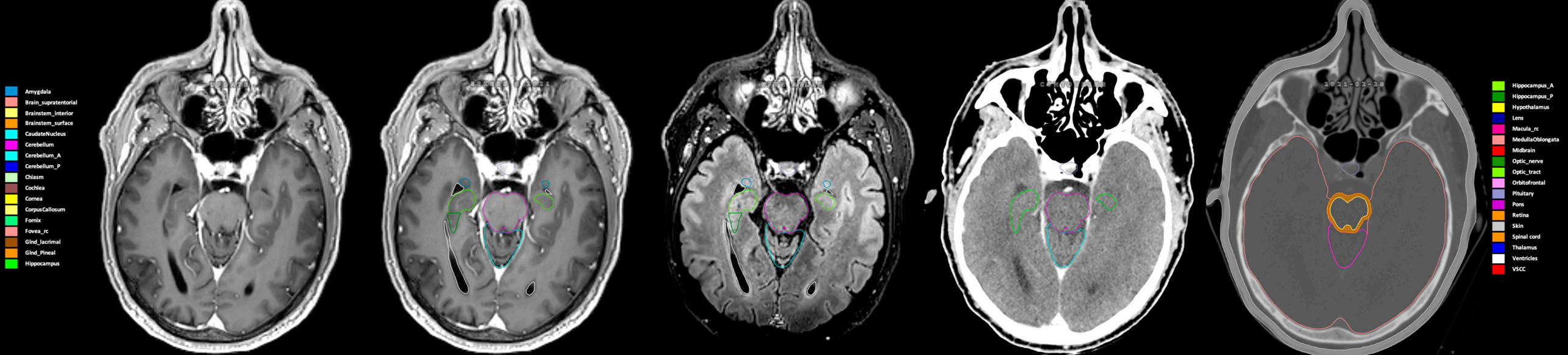

Amygdala
Brain_supratentorial
Brainstem_interior
Brainstem_surface
CaudateNucleus
Cerebellum
Cerebellum_A
Cerebellum_P
Chiasm
Cochlea
Cornea
CorpusCallosum
Fornix
Fovea_rc
Gland_lacrimal
Gland_Pineal
Hippocampus
Hippocampus_A
Hippocampus_P
Hypothalamus
Lens
Macula_rc
MedullaOblongata
Midbrain
Optic_nerve
Optic_tract
Orbitofrontal
Pituitary
Pons
Retina
Skin
Spinal cord
Thalamus
Ventricles
VSCC

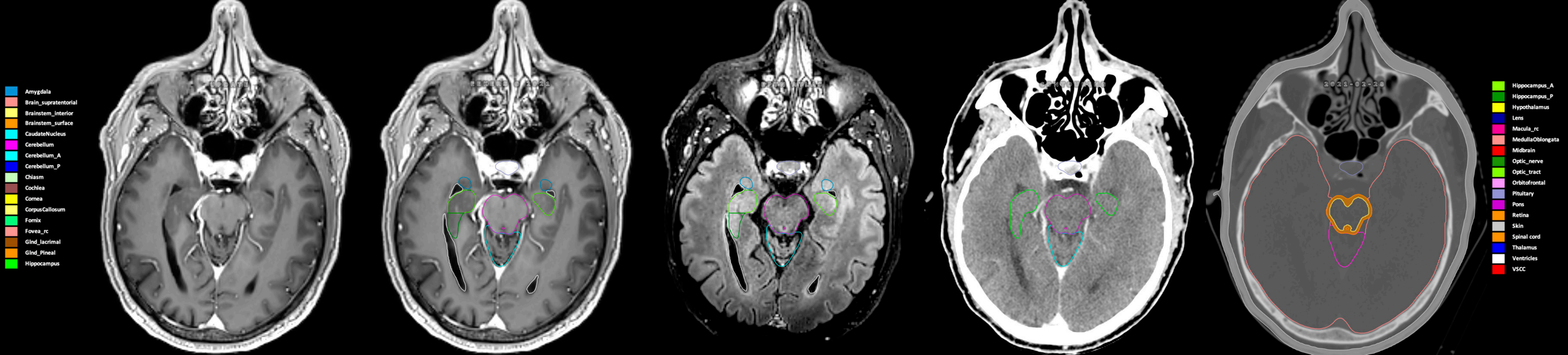

Amygdala
Brain_supratentorial
Brainstem_interior
Brainstem_surface
CaudateNucleus
Cerebellum
Cerebellum_A
Cerebellum_P
Chiasm
Cochlea
Cornea
CorpusCallosum
Fornix
Fovea_rc
Gland_lacrimal
Gland_Pineal
Hippocampus
Hippocampus_A
Hippocampus_P
Hypothalamus
Lens
Macula_rc
MedullaOblongata
Midbrain
Optic_nerve
Optic_tract
Orbitofrontal
Pituitary
Pons
Retina
Skin
Spinal cord
Thalamus
Ventricles
VSCC

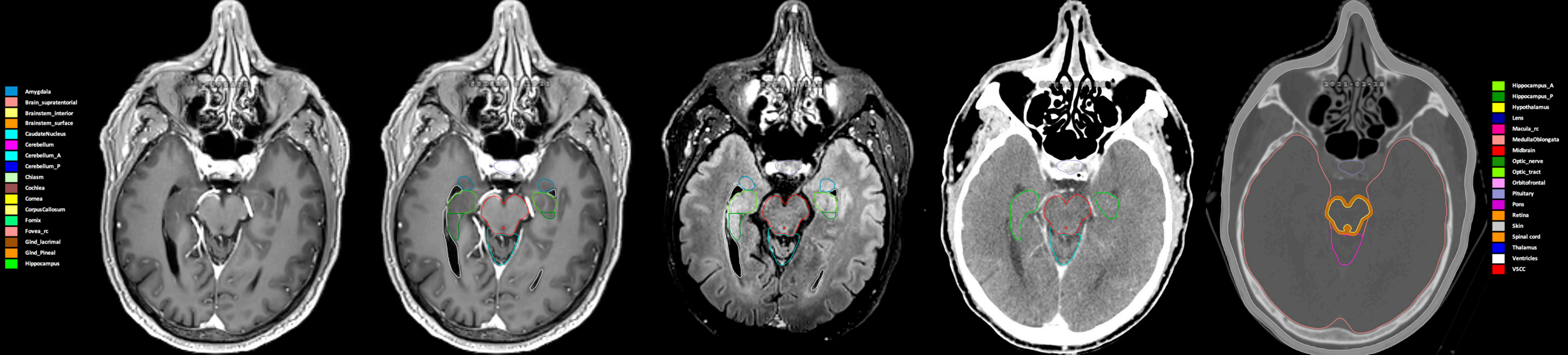

Amygdala
Brain_supratentorial
Brainstem_interior
Brainstem_surface
CaudateNucleus
Cerebellum
Cerebellum_A
Cerebellum_P
Chiasm
Cochlea
Cornea
CorpusCallosum
Fornix
Fovea_rc
Gland_lacrimal
Gland_Pineal
Hippocampus
Hippocampus_A
Hippocampus_P
Hypothalamus
Lens
Macula_rc
MedullaOblongata
Midbrain
Optic_nerve
Optic_tract
Orbitofrontal
Pituitary
Pons
Retina
Skin
Spinal cord
Thalamus
Ventricles
VSCC

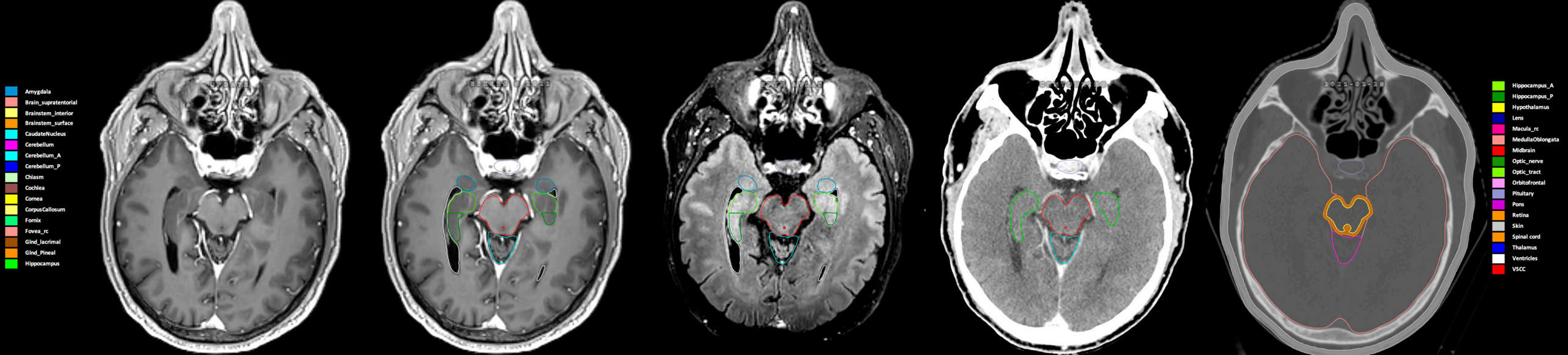

Amygdala
Brain_supratentorial
Brainstem_interior
Brainstem_surface
CaudateNucleus
Cerebellum
Cerebellum_A
Cerebellum_P
Chiasm
Cochlea
Cornea
CorpusCallosum
Fornix
Fovea_rc
Gland_lacrimal
Gland_Pineal
Hippocampus
Hippocampus_A
Hippocampus_P
Hypothalamus
Lens
Macula_rc
MedullaOblongata
Midbrain
Optic_nerve
Optic_tract
Orbitofrontal
Pituitary
Pons
Retina
Skin
Spinal cord
Thalamus
Ventricles
VSCC

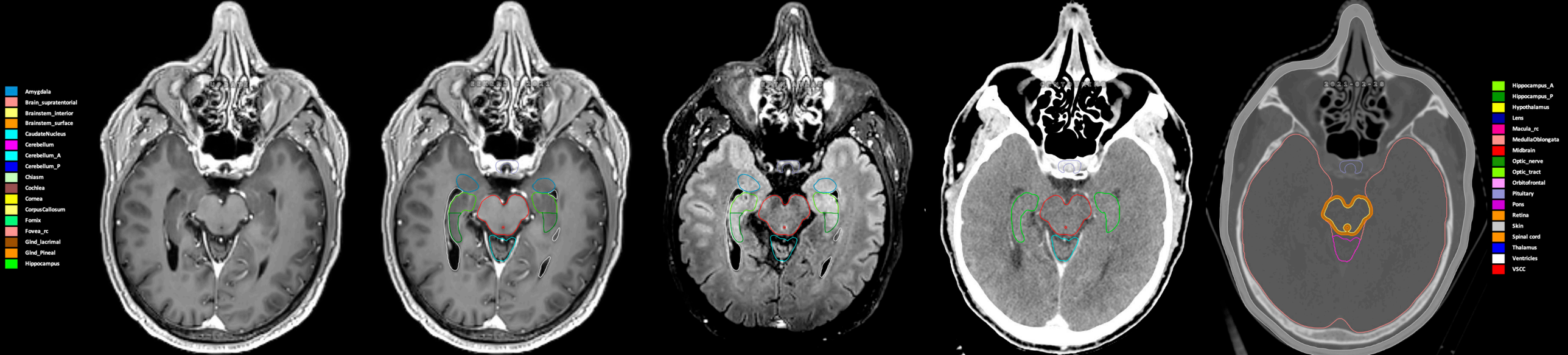

Amygdala
Brain_supratentorial
Brainstem_interior
Brainstem_surface
CaudateNucleus
Cerebellum
Cerebellum_A
Cerebellum_P
Chiasm
Cochlea
Cornea
CorpusCallosum
Fomix
Fovea_rc
Gland_lacrimal
Gland_Pineal
Hippocampus
Hippocampus_A
Hippocampus_P
Hypothalamus
Lens
Macula_rc
MedullaOblongata
Midbrain
Optic_nerve
Optic_tract
Orbitofrontal
Pituitary
Pons
Retina
Skin
Spinal cord
Thalamus
Ventricles
VSCC

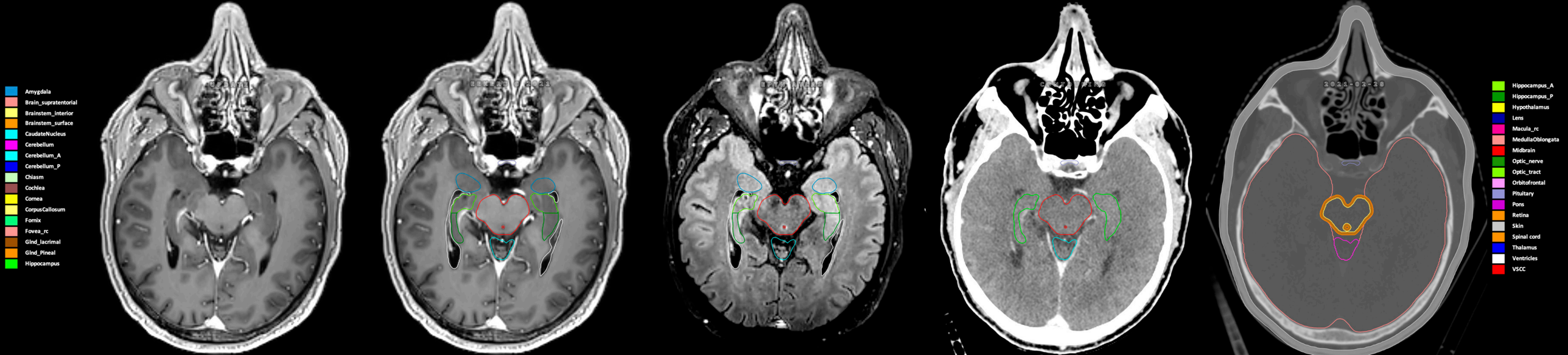

Amygdala
Brain_supratentorial
Brainstem_interior
Brainstem_surface
CaudateNucleus
Cerebellum
Cerebellum_A
Cerebellum_P
Chiasm
Cochlea
Cornea
CorpusCallosum
Fornix
Fovea_rc
Glnd_lacrimal
Glnd_Pineal
Hippocampus
Hippocampus_A
Hippocampus_P
Hypothalamus
Lens
Macula_rc
MedullaOblongata
Midbrain
Optic_nerve
Optic_tract
Orbitofrontal
Pituitary
Pons
Retina
Skin
Spinal cord
Thalamus
Ventricles
VSCC

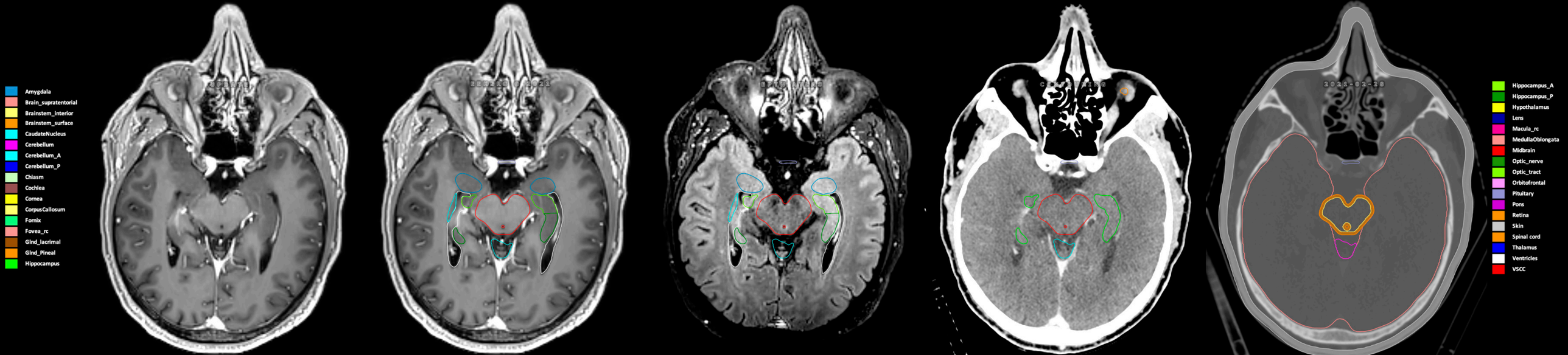

Amygdala
Brain_supratentorial
Brainstem_interior
Brainstem_surface
CaudateNucleus
Cerebellum
Cerebellum_A
Cerebellum_P
Chiasm
Cochlea
Cornea
CorpusCallosum
Fornix
Fovea_rc
Gland_lacrimal
Gland_Pineal
Hippocampus
Hippocampus_A
Hippocampus_P
Hypothalamus
Lens
Macula_rc
MedullaOblongata
Midbrain
Optic_nerve
Optic_tract
Orbitofrontal
Pituitary
Pons
Retina
Skin
Spinal cord
Thalamus
Ventricles
VSCC

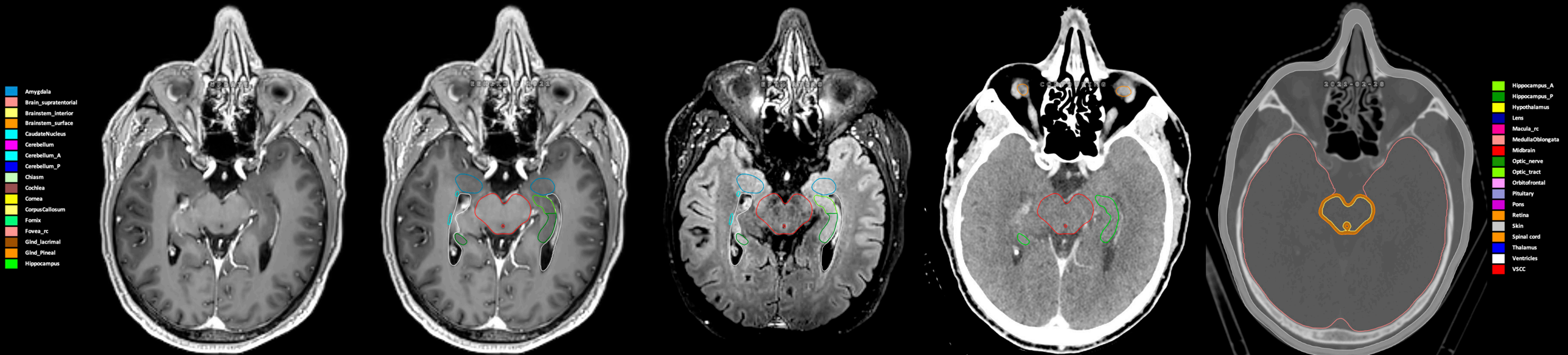

Amygdala
Brain_supratentorial
Brainstem_interior
Brainstem_surface
CaudateNucleus
Cerebellum
Cerebellum_A
Cerebellum_P
Chiasm
Cochlea
Cornea
CorpusCallosum
Fornix
Fovea_rc
Gland_lacrimal
Gland_Pineal
Hippocampus
Hippocampus_A
Hippocampus_P
Hypothalamus
Lens
Macula_rc
MedullaOblongata
Midbrain
Optic_nerve
Optic_tract
Orbitofrontal
Pituitary
Pons
Retina
Skin
Spinal cord
Thalamus
Ventricles
VSCC

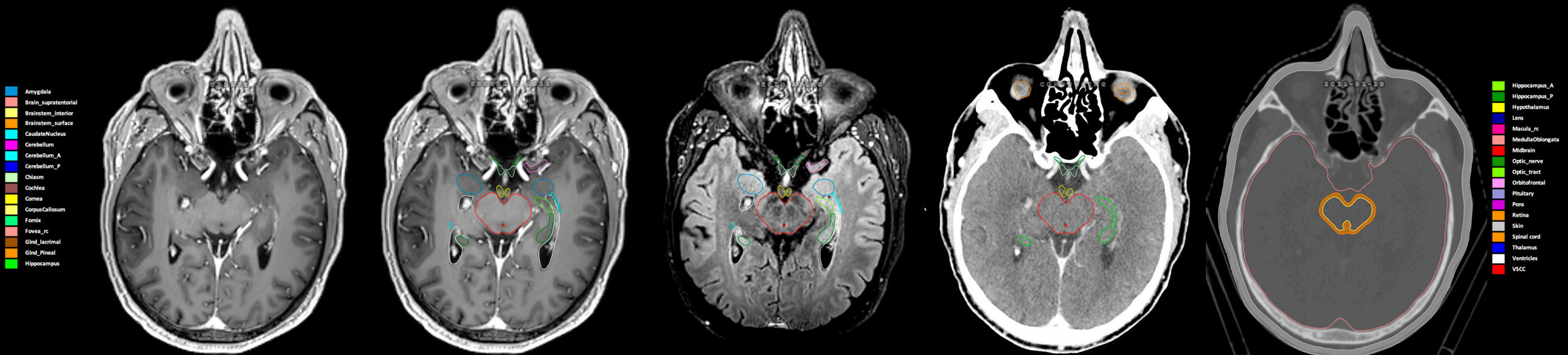

Amygdala
Brain_supratentorial
Brainstem_interior
Brainstem_surface
CaudateNucleus
Cerebellum
Cerebellum_A
Cerebellum_P
Chiasm
Cochlea
Cornea
CorpusCallosum
Fornix
Fovea_rc
Gland_lacrimal
Gland_Pineal
Hippocampus
Hippocampus_A
Hippocampus_P
Hypothalamus
Lens
Macula_rc
MedullaOblongata
Midbrain
Optic_nerve
Optic_tract
Orbitofrontal
Pituitary
Pons
Retina
Skin
Spinal cord
Thalamus
Ventricles
VSCC

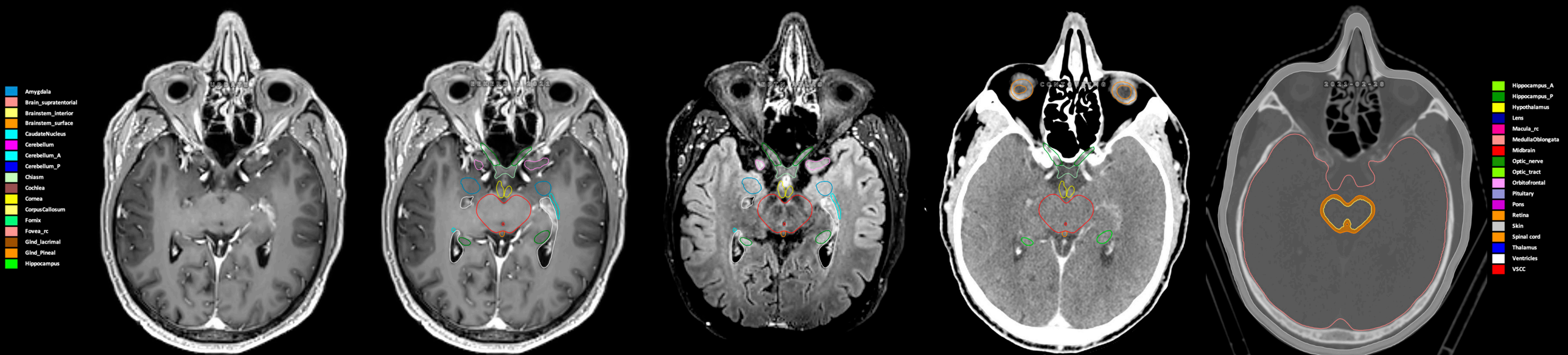

Amygdala
Brain_supratentorial
Brainstem_interior
Brainstem_surface
CaudateNucleus
Cerebellum
Cerebellum_A
Cerebellum_P
Chiasm
Cochlea
Cornea
CorpusCallosum
Fornix
Fovea_rc
Gland_lacrimal
Gland_Pineal
Hippocampus
Hippocampus_A
Hippocampus_P
Hypothalamus
Lens
Macula_rc
MedullaOblongata
Midbrain
Optic_nerve
Optic_tract
Orbitofrontal
Pituitary
Pons
Retina
Skin
Spinal cord
Thalamus
Ventricles
VSCC

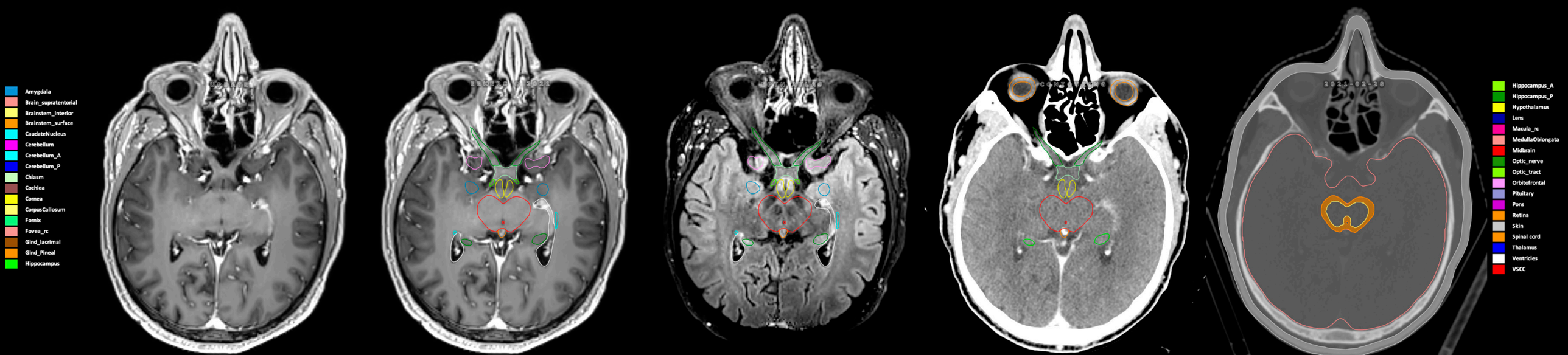

Amygdala
Brain_supratentorial
Brainstem_interior
Brainstem_surface
CaudateNucleus
Cerebellum
Cerebellum_A
Cerebellum_P
Chiasm
Cochlea
Cornea
CorpusCallosum
Fornix
Fovea_rc
Gland_lacrimal
Gland_Pineal
Hippocampus
Hippocampus_A
Hippocampus_P
Hypothalamus
Lens
Macula_rc
MedullaOblongata
Midbrain
Optic_nerve
Optic_tract
Orbitofrontal
Pituitary
Pons
Retina
Skin
Spinal cord
Thalamus
Ventricles
VSCC

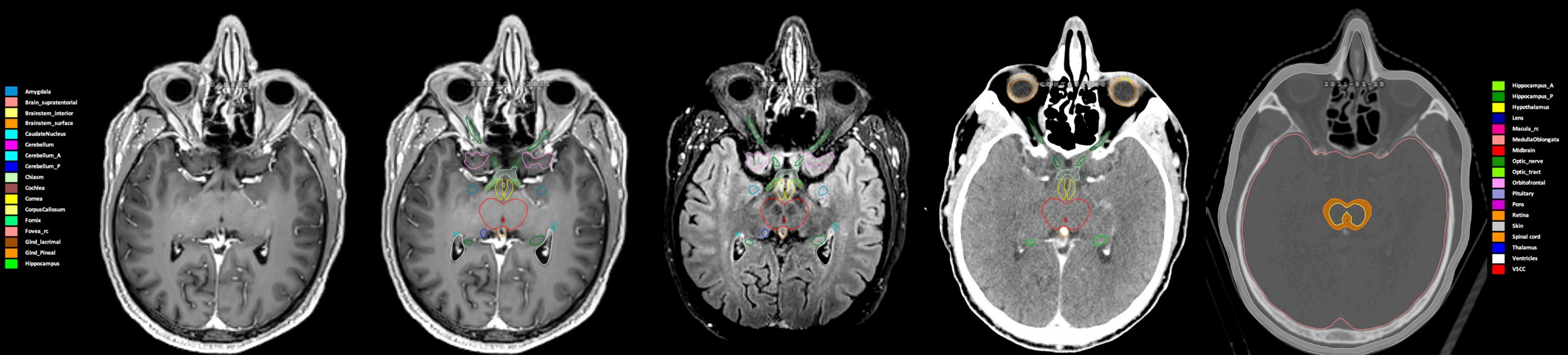

Amygdala
Brain_supratentorial
Brainstem_interior
Brainstem_surface
CaudateNucleus
Cerebellum
Cerebellum_A
Cerebellum_P
Chiasm
Cochlea
Cornea
CorpusCallosum
Fornix
Fovea_rc
Gland_lacrimal
Gland_Pineal
Hippocampus
Hippocampus_A
Hippocampus_P
Hypothalamus
Lens
Macula_rc
MedullaOblongata
Midbrain
Optic_nerve
Optic_tract
Orbitofrontal
Pituitary
Pons
Retina
Skin
Spinal cord
Thalamus
Ventricles
VSCC

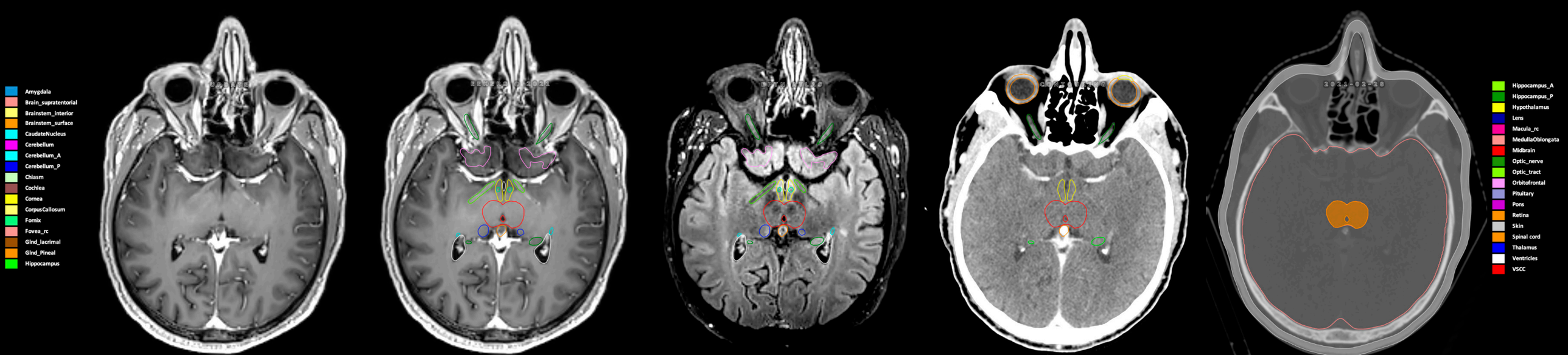

Amygdala
Brain_supratentorial
Brainstem_interior
Brainstem_surface
CaudateNucleus
Cerebellum
Cerebellum_A
Cerebellum_P
Chiasm
Cochlea
Cornea
CorpusCallosum
Fornix
Fovea_rc
Gland_lacrimal
Gland_Pineal
Hippocampus
Hippocampus_A
Hippocampus_P
Hypothalamus
Lens
Macula_rc
MedullaOblongata
Midbrain
Optic_nerve
Optic_tract
Orbitofrontal
Pituitary
Pons
Retina
Skin
Spinal cord
Thalamus
Ventricles
VSCC

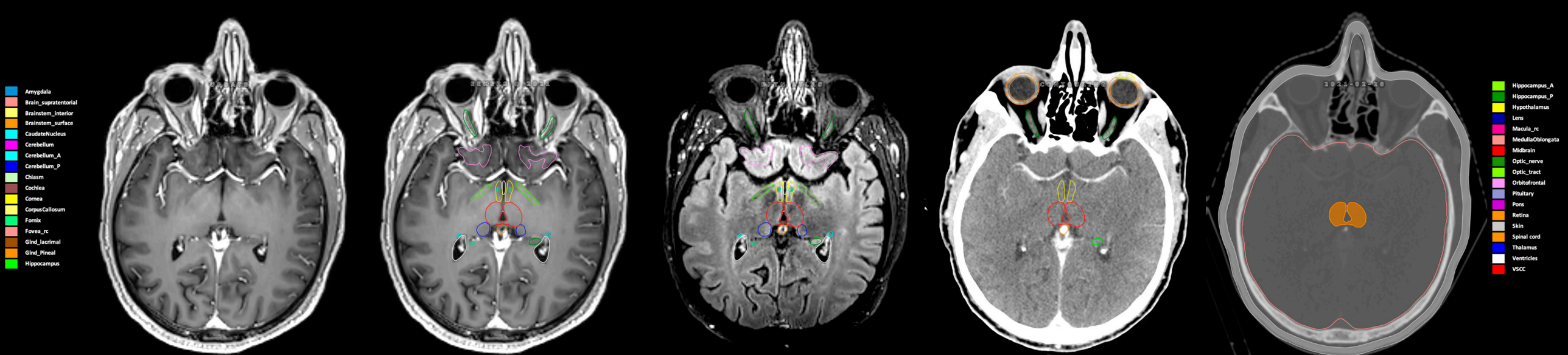

Amygdala
Brain_supratentorial
Brainstem_interior
Brainstem_surface
CaudateNucleus
Cerebellum
Cerebellum_A
Cerebellum_P
Chiasm
Cochlea
Cornea
CorpusCallosum
Fornix
Fovea_rc
Gland_lacrimal
Gland_Pineal
Hippocampus
Hippocampus_A
Hippocampus_P
Hypothalamus
Lens
Macula_rc
MedullaOblongata
Midbrain
Optic_nerve
Optic_tract
Orbitofrontal
Pituitary
Pons
Retina
Skin
Spinal cord
Thalamus
Ventricles
VSCC

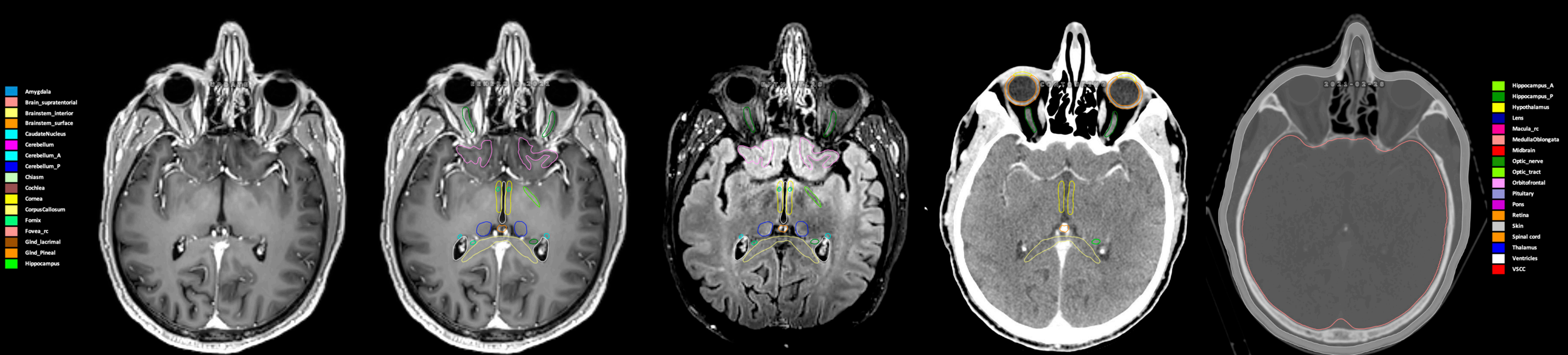

Amygdala
Brain_supratentorial
Brainstem_interior
Brainstem_surface
CaudateNucleus
Cerebellum
Cerebellum_A
Cerebellum_P
Chiasm
Cochlea
Cornea
CorpusCallosum
Fornix
Fovea_rc
Gland_lacrimal
Gland_Pineal
Hippocampus
Hippocampus_A
Hippocampus_P
Hypothalamus
Lens
Macula_rc
MedullaOblongata
Midbrain
Optic_nerve
Optic_tract
Orbitofrontal
Pituitary
Pons
Retina
Skin
Spinal cord
Thalamus
Ventricles
VSCC

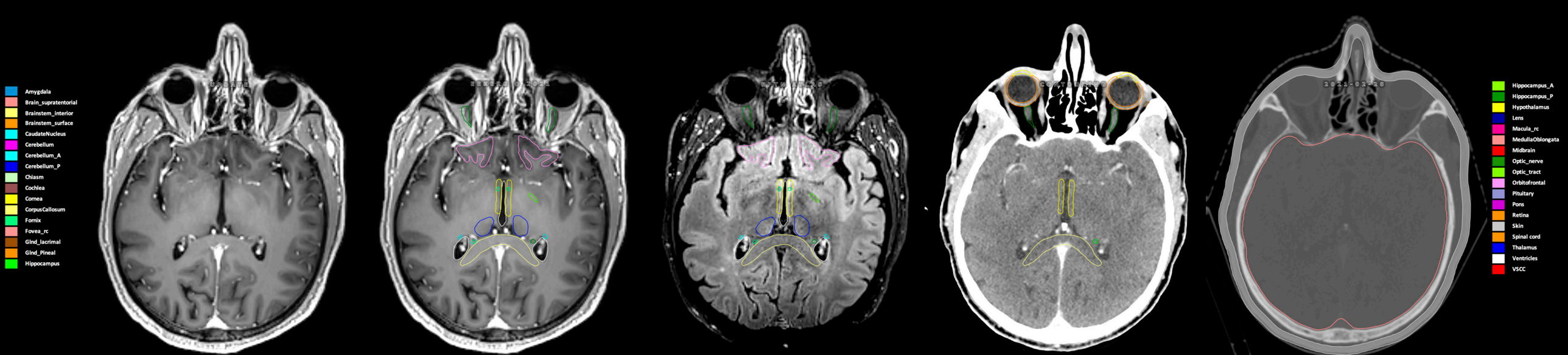

Amygdala
Brain_supratentorial
Brainstem_interior
Brainstem_surface
CaudateNucleus
Cerebellum
Cerebellum_A
Cerebellum_P
Chiasm
Cochlea
Cornea
CorpusCallosum
Fornix
Fovea_rc
Gland_lacrimal
Gland_Pineal
Hippocampus
Hippocampus_A
Hippocampus_P
Hypothalamus
Lens
Macula_rc
MedullaOblongata
Midbrain
Optic_nerve
Optic_tract
Orbitofrontal
Pituitary
Pons
Retina
Skin
Spinal cord
Thalamus
Ventricles
VSCC

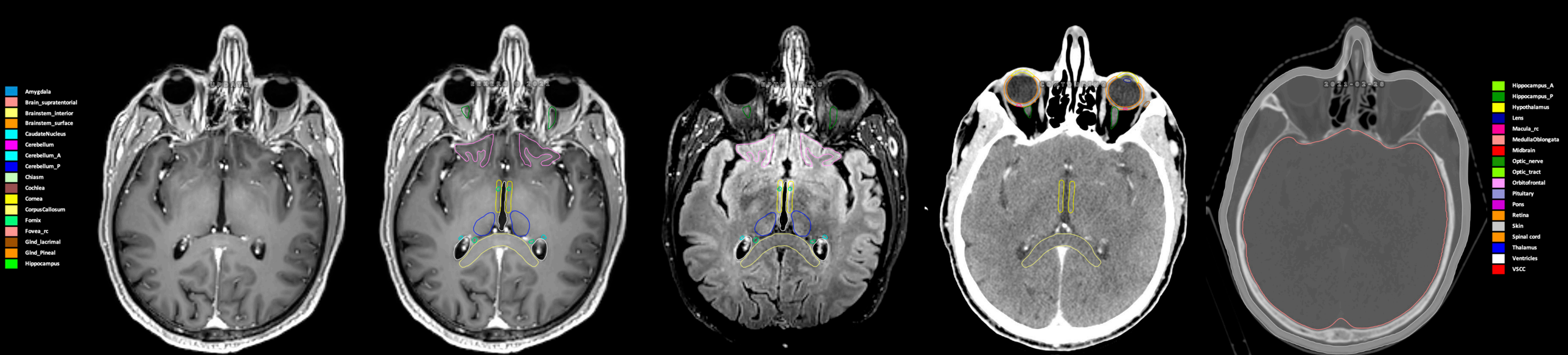

Amygdala
Brain_supratentorial
Brainstem_interior
Brainstem_surface
CaudateNucleus
Cerebellum
Cerebellum_A
Cerebellum_P
Chiasm
Cochlea
Cornea
CorpusCallosum
Fornix
Fovea_rc
Gland_lacrimal
Gland_Pineal
Hippocampus
Hippocampus_A
Hippocampus_P
Hypothalamus
Lens
Macula_rc
MedullaOblongata
Midbrain
Optic_nerve
Optic_tract
Orbitofrontal
Pituitary
Pons
Retina
Skin
Spinal cord
Thalamus
Ventricles
VSCC

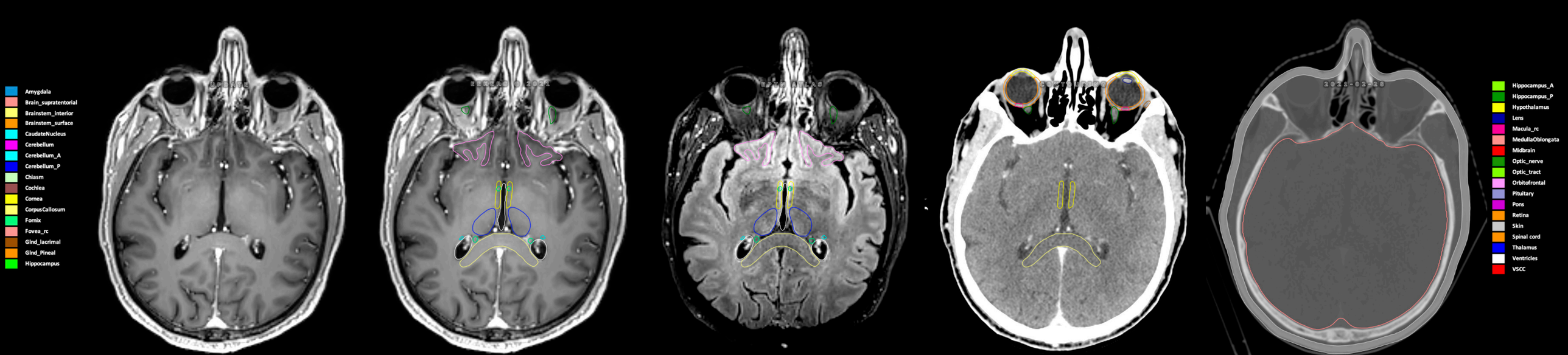

Amygdala
Brain_supratentorial
Brainstem_interior
Brainstem_surface
CaudateNucleus
Cerebellum
Cerebellum_A
Cerebellum_P
Chiasm
Cochlea
Cornea
CorpusCallosum
Fornix
Fovea_rc
Gland_lacrimal
Gland_Pineal
Hippocampus
Hippocampus_A
Hippocampus_P
Hypothalamus
Lens
Macula_rc
MedullaOblongata
Midbrain
Optic_nerve
Optic_tract
Orbitofrontal
Pituitary
Pons
Retina
Skin
Spinal cord
Thalamus
Ventricles
VSCC

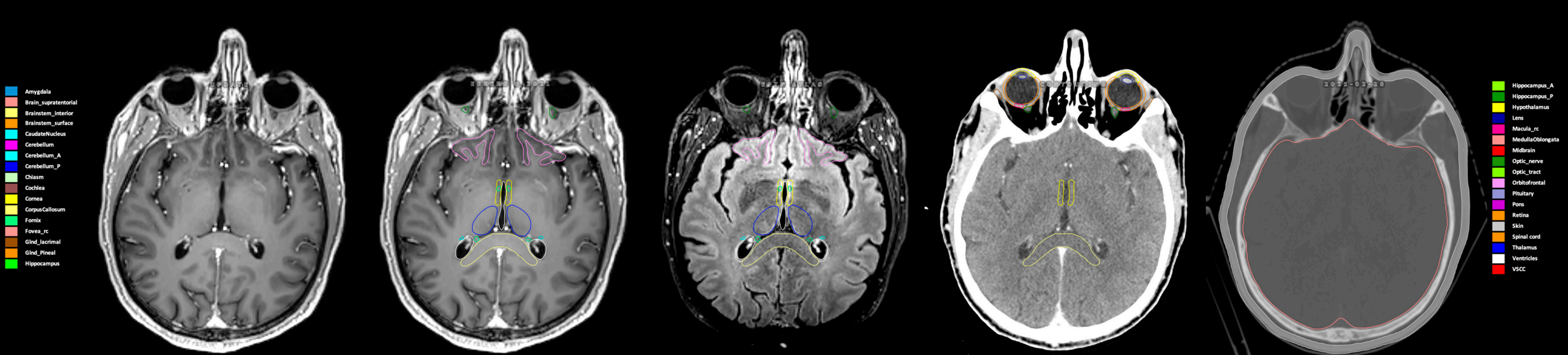

Amygdala
Brain_supratentorial
Brainstem_interior
Brainstem_surface
CaudateNucleus
Cerebellum
Cerebellum_A
Cerebellum_P
Chiasm
Cochlea
Cornea
CorpusCallosum
Fornix
Fovea_rc
Glnd_lacrimal
Glnd_Pineal
Hippocampus
Hippocampus_A
Hippocampus_P
Hypothalamus
Lens
Macula_rc
MedullaOblongata
Midbrain
Optic_nerve
Optic_tract
Orbitofrontal
Pituitary
Pons
Retina
Skin
Spinal cord
Thalamus
Ventricles
VSCC

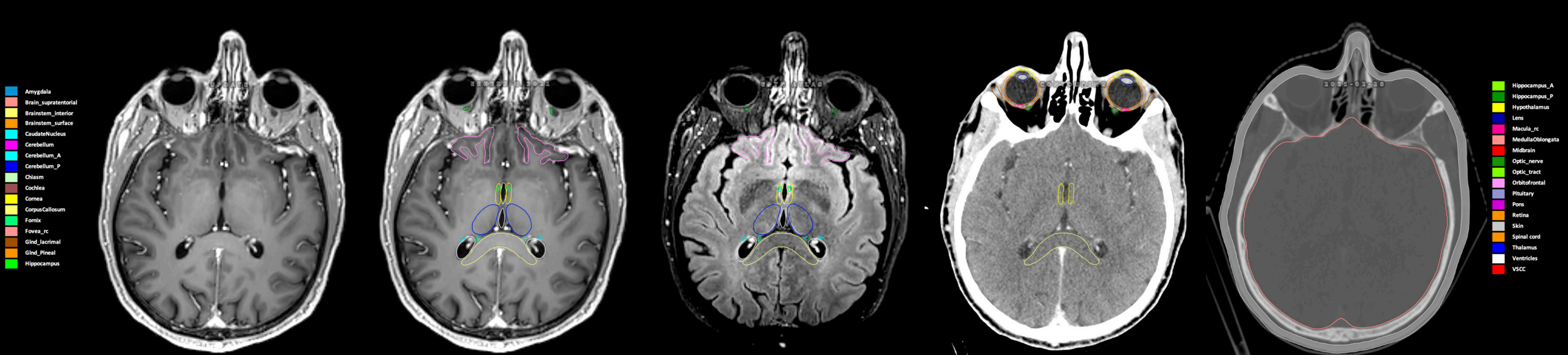

Amygdala
Brain_supratentorial
Brainstem_interior
Brainstem_surface
CaudateNucleus
Cerebellum
Cerebellum_A
Cerebellum_P
Chiasm
Cochlea
Cornea
CorpusCallosum
Fornix
Fovea_rc
Gland_lacrimal
Gland_Pineal
Hippocampus
Hippocampus_A
Hippocampus_P
Hypothalamus
Lens
Macula_rc
MedullaOblongata
Midbrain
Optic_nerve
Optic_tract
Orbitofrontal
Pituitary
Pons
Retina
Skin
Spinal cord
Thalamus
Ventricles
VSCC

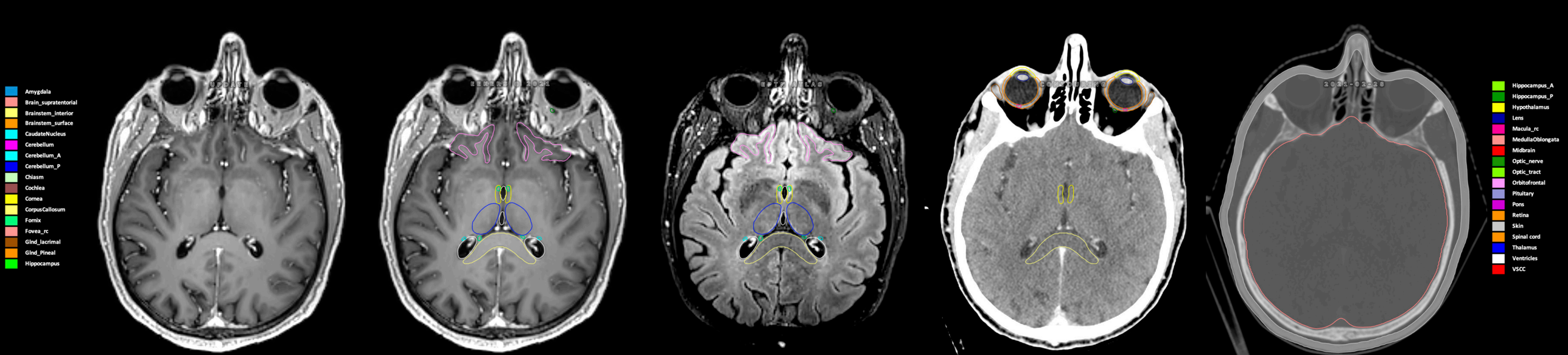

Amygdala
Brain_supratentorial
Brainstem_interior
Brainstem_surface
CaudateNucleus
Cerebellum
Cerebellum_A
Cerebellum_P
Chiasm
Cochlea
Cornea
CorpusCallosum
Fornix
Fovea_rc
Gland_lacrimal
Gland_Pineal
Hippocampus
Hippocampus_A
Hippocampus_P
Hypothalamus
Lens
Macula_rc
MedullaOblongata
Midbrain
Optic_nerve
Optic_tract
Orbitofrontal
Pituitary
Pons
Retina
Skin
Spinal cord
Thalamus
Ventricles
VSCC

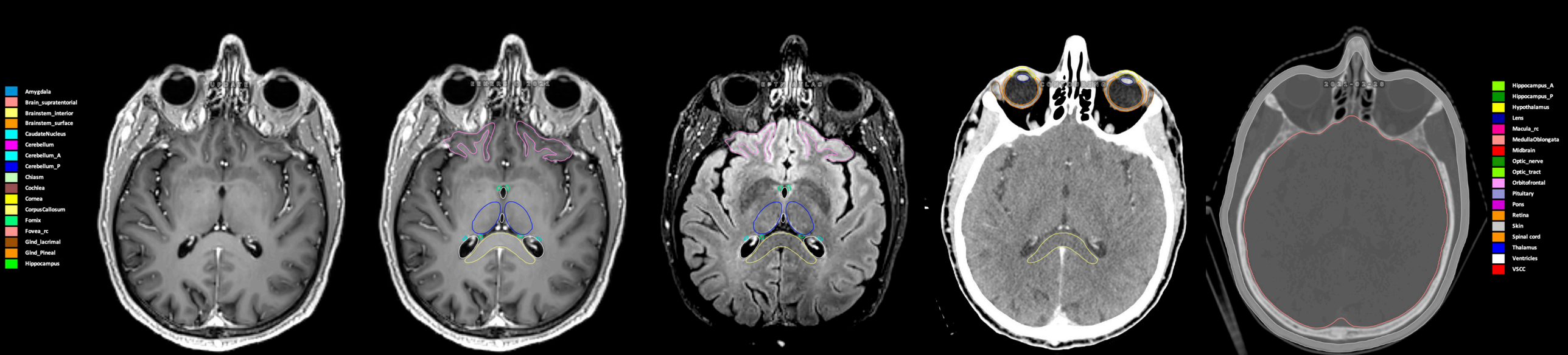

Amygdala
Brain_supratentorial
Brainstem_interior
Brainstem_surface
CaudateNucleus
Cerebellum
Cerebellum_A
Cerebellum_P
Chiasm
Cochlea
Cornea
CorpusCallosum
Fornix
Fovea_rc
Gland_lacrimal
Gland_Pineal
Hippocampus
Hippocampus_A
Hippocampus_P
Hypothalamus
Lens
Macula_rc
MedullaOblongata
Midbrain
Optic_nerve
Optic_tract
Orbitofrontal
Pituitary
Pons
Retina
Skin
Spinal cord
Thalamus
Ventricles
VSCC

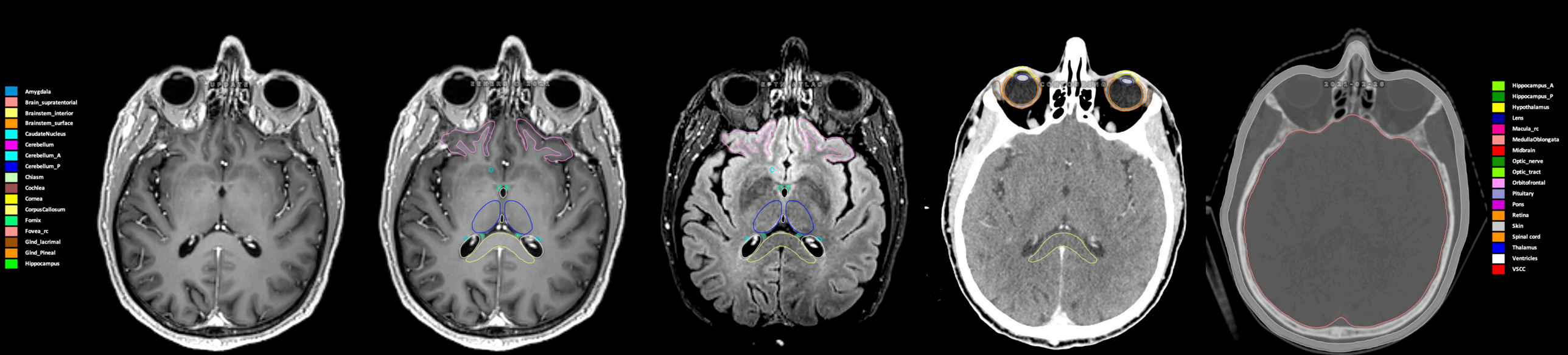

Amygdala
Brain_supratentorial
Brainstem_interior
Brainstem_surface
CaudateNucleus
Cerebellum
Cerebellum_A
Cerebellum_P
Chiasm
Cochlea
Cornea
CorpusCallosum
Fornix
Fovea_rc
Gland_lacrimal
Gland_Pineal
Hippocampus
Hippocampus_A
Hippocampus_P
Hypothalamus
Lens
Macula_rc
MedullaOblongata
Midbrain
Optic_nerve
Optic_tract
Orbitofrontal
Pituitary
Pons
Retina
Skin
Spinal cord
Thalamus
Ventricles
VSCC

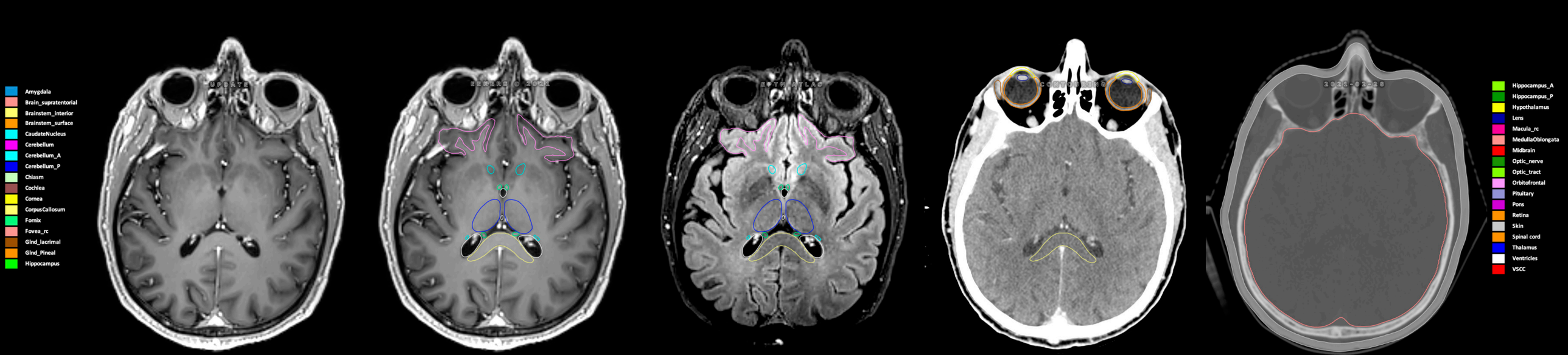

Amygdala
Brain_supratentorial
Brainstem_interior
Brainstem_surface
CaudateNucleus
Cerebellum
Cerebellum_A
Cerebellum_P
Chiasm
Cochlea
Cornea
CorpusCallosum
Fornix
Fovea_rc
Gland_lacrimal
Gland_Pineal
Hippocampus
Hippocampus_A
Hippocampus_P
Hypothalamus
Lens
Macula_rc
MedullaOblongata
Midbrain
Optic_nerve
Optic_tract
Orbitofrontal
Pituitary
Pons
Retina
Skin
Spinal cord
Thalamus
Ventricles
VSCC

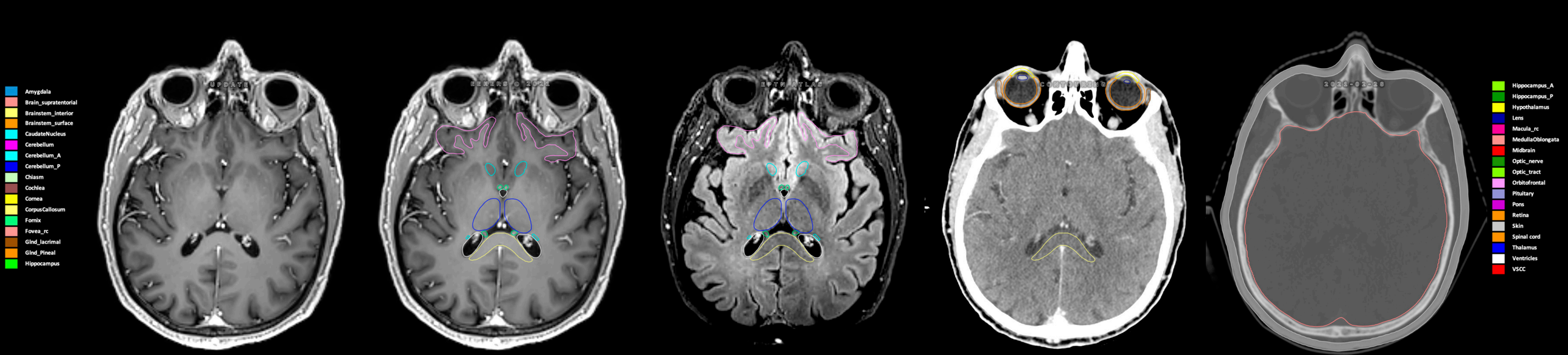

Amygdala
Brain_supratentorial
Brainstem_interior
Brainstem_surface
CaudateNucleus
Cerebellum
Cerebellum_A
Cerebellum_P
Chiasm
Cochlea
Cornea
CorpusCallosum
Fornix
Fovea_rc
Gland_lacrimal
Gland_Pineal
Hippocampus
Hippocampus_A
Hippocampus_P
Hypothalamus
Lens
Macula_rc
MedullaOblongata
Midbrain
Optic_nerve
Optic_tract
Orbitofrontal
Pituitary
Pons
Retina
Skin
Spinal cord
Thalamus
Ventricles
VSCC

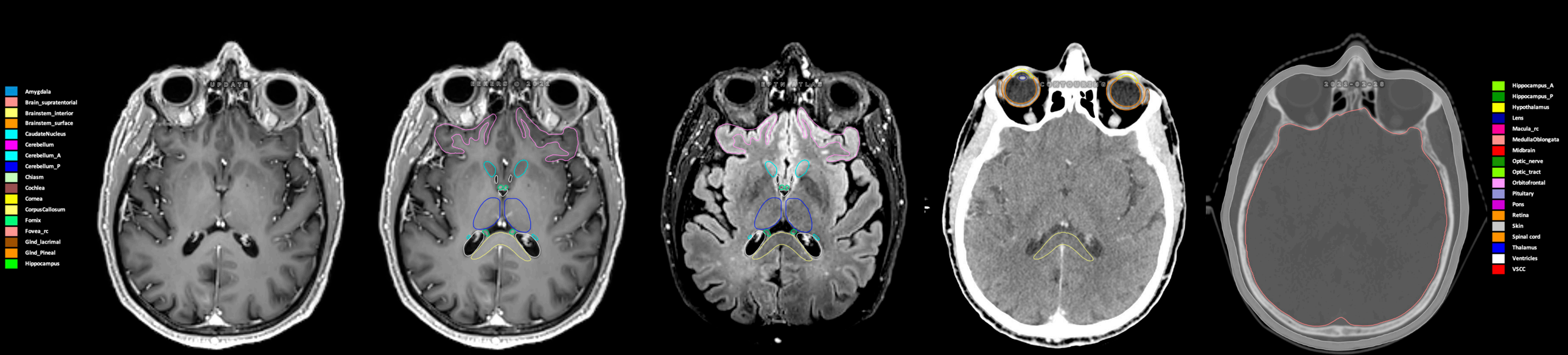

Amygdala
Brain_supratentorial
Brainstem_interior
Brainstem_surface
CaudateNucleus
Cerebellum
Cerebellum_A
Cerebellum_P
Chiasm
Cochlea
Cornea
CorpusCallosum
Fornix
Fovea_rc
Gland_lacrimal
Gland_Pineal
Hippocampus
Hippocampus_A
Hippocampus_P
Hypothalamus
Lens
Macula_rc
MedullaOblongata
Midbrain
Optic_nerve
Optic_tract
Orbitofrontal
Pituitary
Pons
Retina
Skin
Spinal cord
Thalamus
Ventricles
VSCC

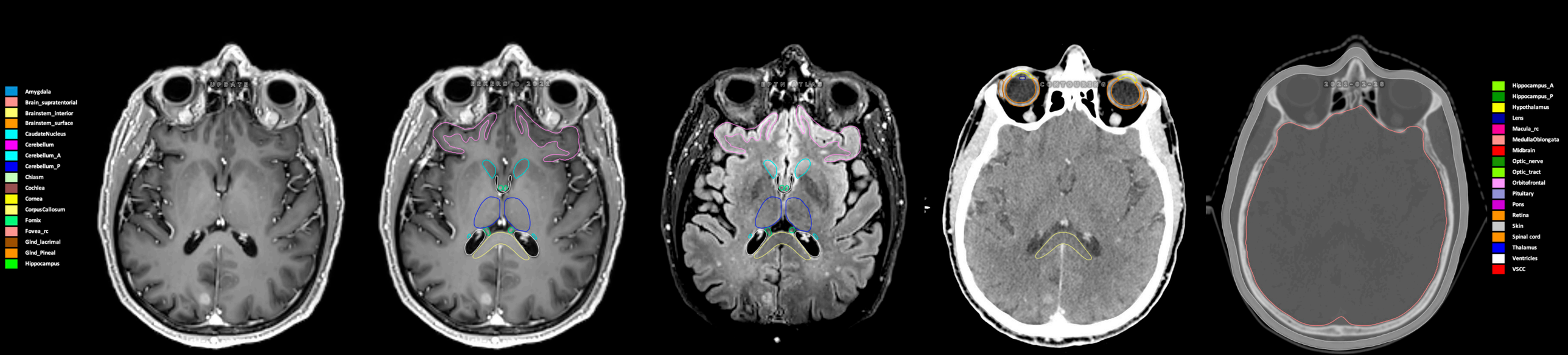

Amygdala
Brain_supratentorial
Brainstem_interior
Brainstem_surface
CaudateNucleus
Cerebellum
Cerebellum_A
Cerebellum_P
Chiasm
Cochlea
Cornea
CorpusCallosum
Fornix
Fovea_rc
Gland_lacrimal
Gland_Pineal
Hippocampus
Hippocampus_A
Hippocampus_P
Hypothalamus
Lens
Macula_rc
MedullaOblongata
Midbrain
Optic_nerve
Optic_tract
Orbitofrontal
Pituitary
Pons
Retina
Skin
Spinal cord
Thalamus
Ventricles
VSCC

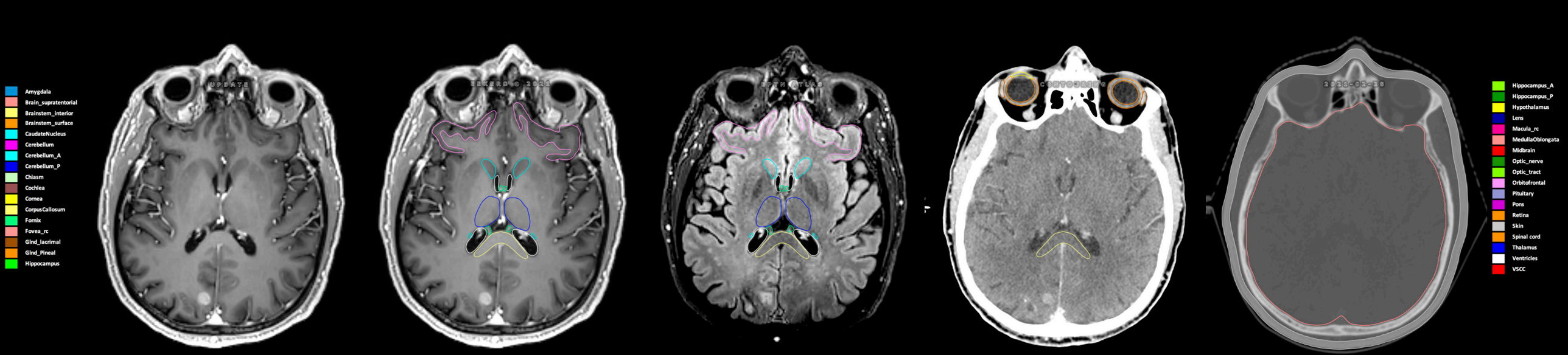

Amygdala
Brain_supratentorial
Brainstem_interior
Brainstem_surface
CaudateNucleus
Cerebellum
Cerebellum_A
Cerebellum_P
Chiasm
Cochlea
Cornea
CorpusCallosum
Fornix
Fovea_rc
Gland_lacrimal
Gland_Pineal
Hippocampus
Hippocampus_A
Hippocampus_P
Hypothalamus
Lens
Macula_rc
MedullaOblongata
Midbrain
Optic_nerve
Optic_tract
Orbitofrontal
Pituitary
Pons
Retina
Skin
Spinal cord
Thalamus
Ventricles
VSCC

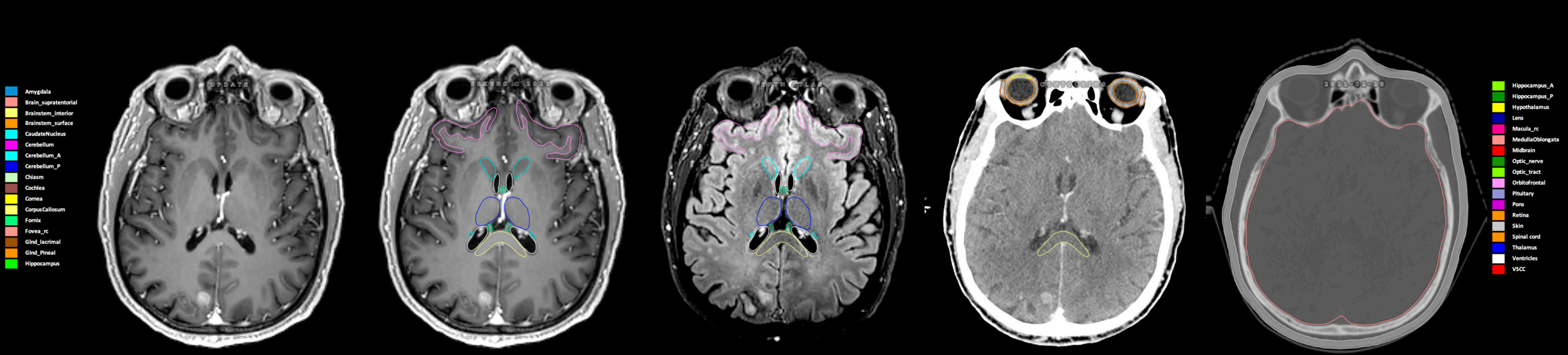

Amygdala
Brain_supratentorial
Brainstem_interior
Brainstem_surface
CaudateNucleus
Cerebellum
Cerebellum_A
Cerebellum_P
Chiasm
Cochlea
Cornea
CorpusCallosum
Fornix
Fovea_rc
Gland_lacrimal
Gland_Pineal
Hippocampus
Hippocampus_A
Hippocampus_P
Hypothalamus
Lens
Macula_rc
MedullaOblongata
Midbrain
Optic_nerve
Optic_tract
Orbitofrontal
Pituitary
Pons
Retina
Skin
Spinal cord
Thalamus
Ventricles
VSCC

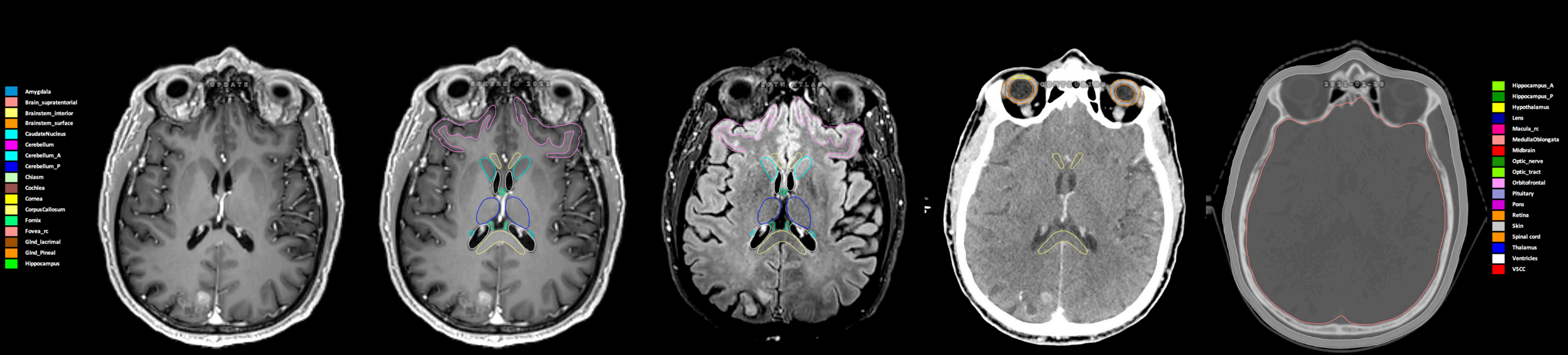

Amygdala
Brain_supratentorial
Brainstem_interior
Brainstem_surface
CaudateNucleus
Cerebellum
Cerebellum_A
Cerebellum_P
Chiasm
Cochlea
Cornea
CorpusCallosum
Fornix
Fovea_rc
Gland_lacrimal
Gland_Pineal
Hippocampus
Hippocampus_A
Hippocampus_P
Hypothalamus
Lens
Macula_rc
MedullaOblongata
Midbrain
Optic_nerve
Optic_tract
Orbitofrontal
Pituitary
Pons
Retina
Skin
Spinal cord
Thalamus
Ventricles
VSCC

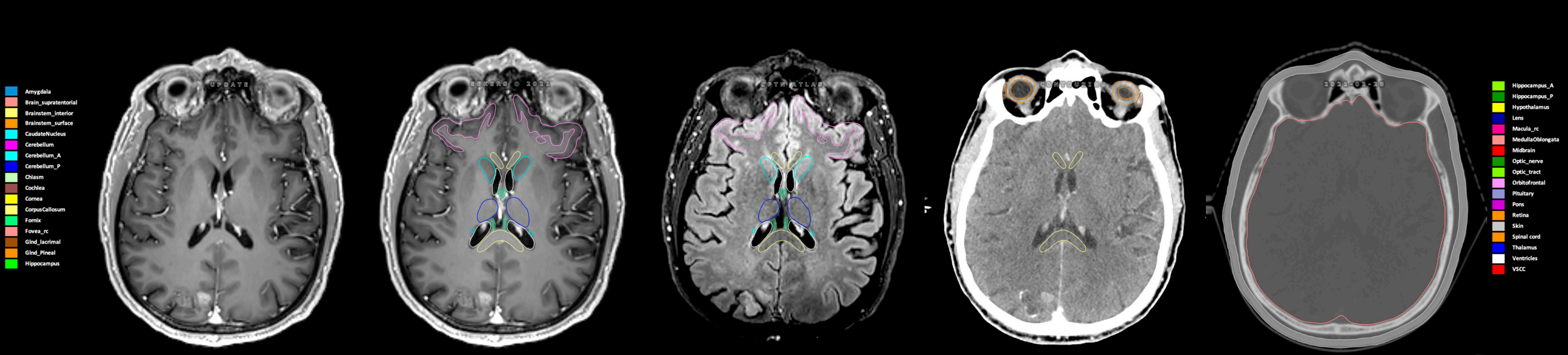

Amygdala
Brain_supratentorial
Brainstem_interior
Brainstem_surface
CaudateNucleus
Cerebellum
Cerebellum_A
Cerebellum_P
Chiasm
Cochlea
Cornea
CorpusCallosum
Fornix
Fovea_rc
Gland_lacrimal
Gland_Pineal
Hippocampus
Hippocampus_A
Hippocampus_P
Hypothalamus
Lens
Macula_rc
MedullaOblongata
Midbrain
Optic_nerve
Optic_tract
Orbitofrontal
Pituitary
Pons
Retina
Skin
Spinal cord
Thalamus
Ventricles
VSCC

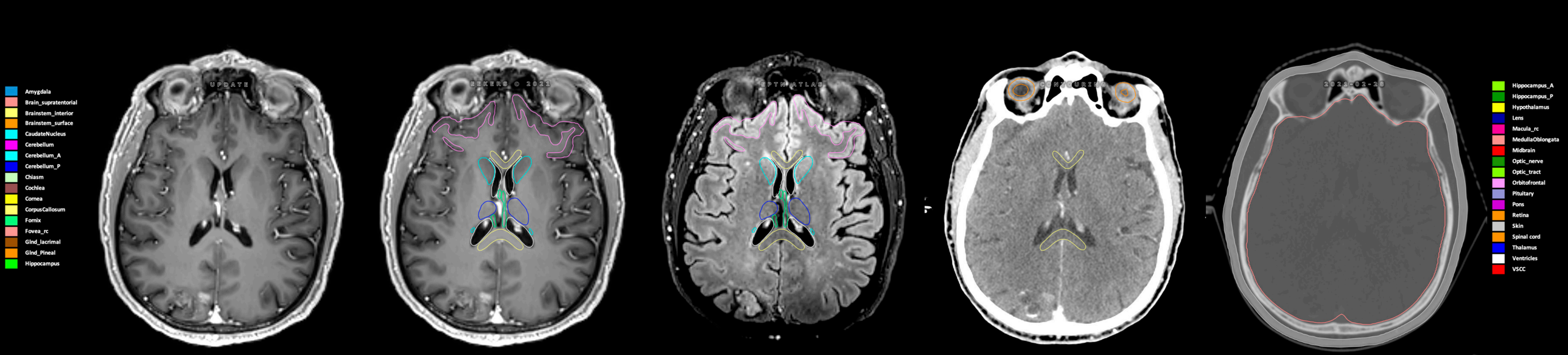

Amygdala
Brain_supratentorial
Brainstem_interior
Brainstem_surface
CaudateNucleus
Cerebellum
Cerebellum_A
Cerebellum_P
Chiasm
Cochlea
Cornea
CorpusCallosum
Fornix
Fovea_rc
Gland_lacrimal
Gland_Pineal
Hippocampus
UPDATE
BEKERS - 2021
BRAINATLAS
CONTOURING
2021-02-25
Hippocampus_A
Hippocampus_P
Hypothalamus
Lens
Macula_rc
MedullaOblongata
Midbrain
Optic_nerve
Optic_tract
Orbitofrontal
Pituitary
Pons
Retina
Skin
Spinal cord
Thalamus
Ventricles
VSCC

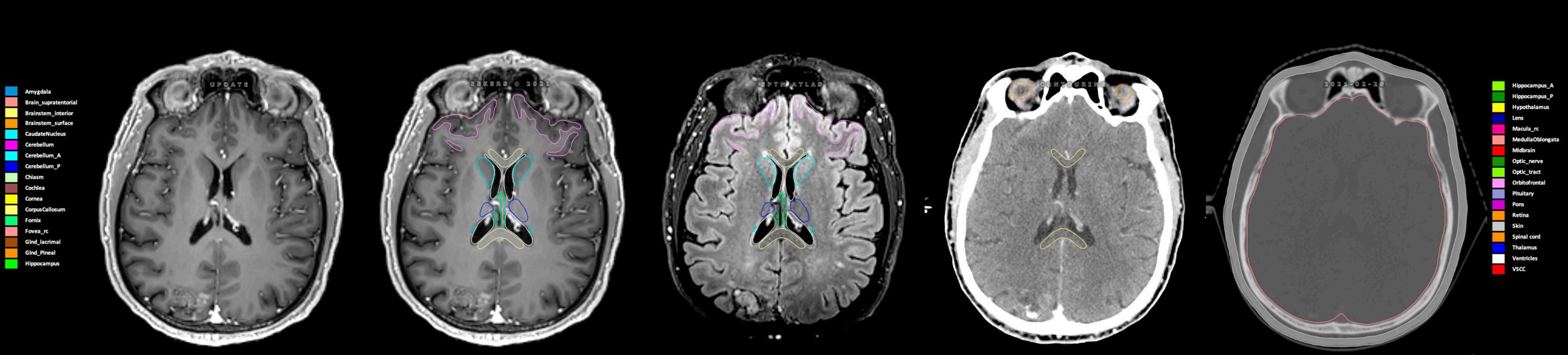

Amygdala
Brain_supratentorial
Brainstem_interior
Brainstem_surface
CaudateNucleus
Cerebellum
Cerebellum_A
Cerebellum_P
Chiasm
Cochlea
Cornea
CorpusCallosum
Fornix
Fovea_rc
Gland_lacrimal
Gland_Pineal
Hippocampus
UPDATE
BEKERS-0-2021
MRN_ATLAS
CONTOURS
2021-02-25
Hippocampus_A
Hippocampus_P
Hypothalamus
Lens
Macula_rc
MedullaOblongata
Midbrain
Optic_nerve
Optic_tract
Orbitofrontal
Pituitary
Pons
Retina
Skin
Spinal cord
Thalamus
Ventricles
VSCC

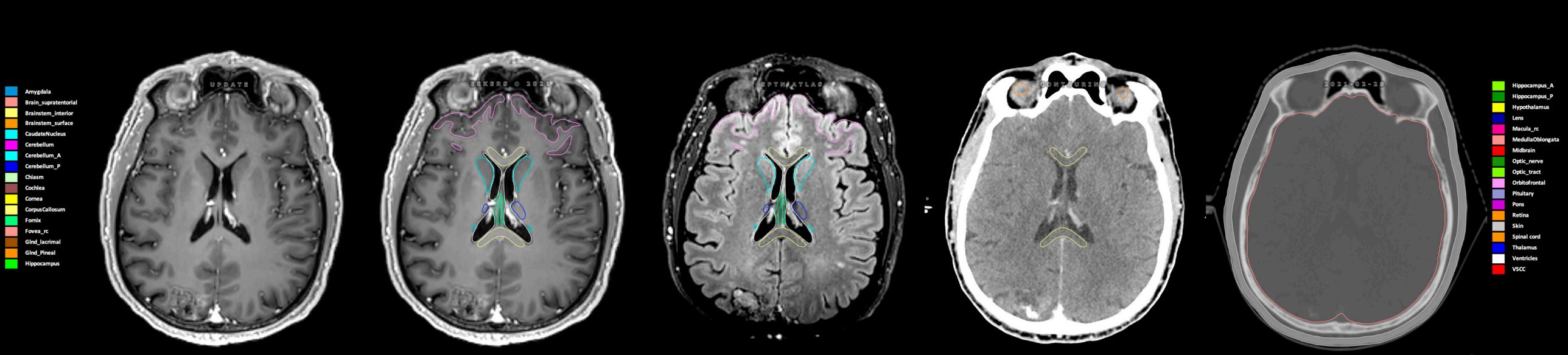

Amygdala
Brain_supratentorial
Brainstem_interior
Brainstem_surface
CaudateNucleus
Cerebellum
Cerebellum_A
Cerebellum_P
Chiasm
Cochlea
Cornea
CorpusCallosum
Fornix
Fovea_rc
Gland_lacrimal
Gland_Pineal
Hippocampus
UPDATE
EIKERS-C 2021
Hippocampus_A
Hippocampus_P
Hypothalamus
Lens
Macula_rc
MedullaOblongata
Midbrain
Optic_nerve
Optic_tract
Orbitofrontal
Pituitary
Pons
Retina
Skin
Spinal cord
Thalamus
Ventricles
VSCC

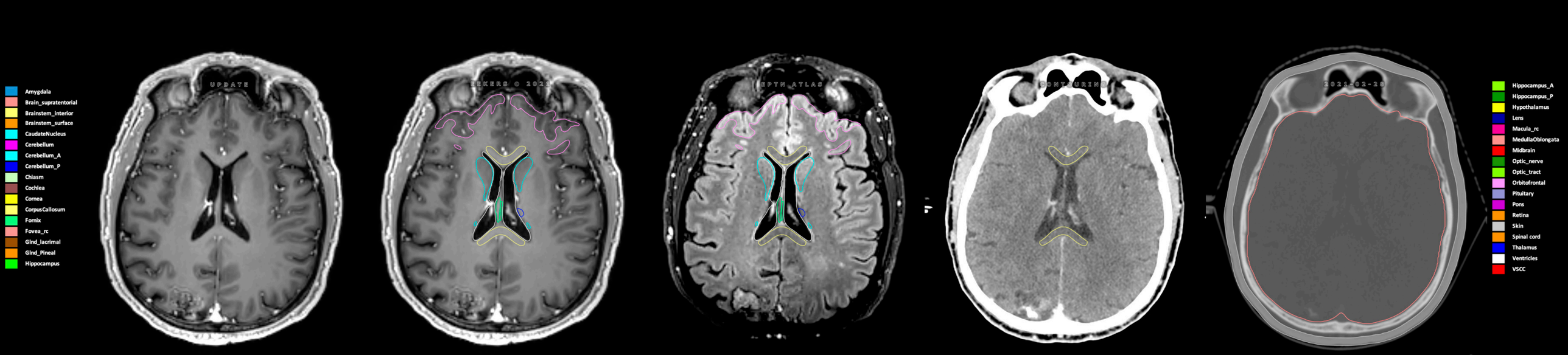

Amygdala
Brain_supratentorial
Brainstem_interior
Brainstem_surface
CaudateNucleus
Cerebellum
Cerebellum_A
Cerebellum_P
Chiasm
Cochlea
Cornea
CorpusCallosum
Fornix
Fovea_rc
Gland_lacrimal
Gland_Pineal
Hippocampus
UPDATE
EINERS © 2021
2021-02-25
Hippocampus_A
Hippocampus_P
Hypothalamus
Lens
Macula_rc
MedullaOblongata
Midbrain
Optic_nerve
Optic_tract
Orbitofrontal
Pituitary
Pons
Retina
Skin
Spinal cord
Thalamus
Ventricles
VSCC

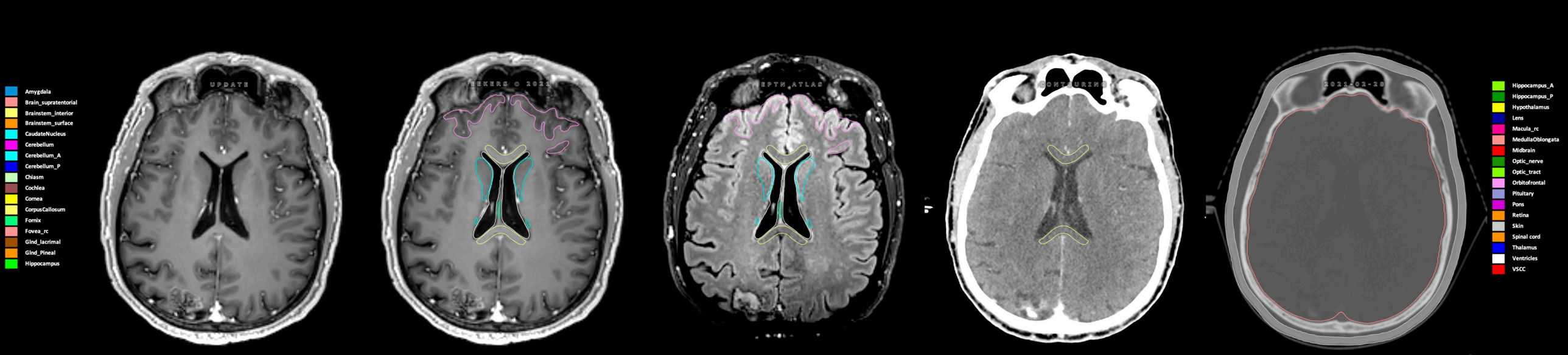

Amygdala
Brain_supratentorial
Brainstem_interior
Brainstem_surface
CaudateNucleus
Cerebellum
Cerebellum_A
Cerebellum_P
Chiasm
Cochlea
Cornea
CorpusCallosum
Fornix
Fovea_rc
Glnd_lacrimal
Glnd_Pineal
Hippocampus
UPDATE
EIBERG © 2021
EPTN ATLAS
2021-01-26
Hippocampus_A
Hippocampus_P
Hypothalamus
Lens
Macula_rc
MedullaOblongata
Midbrain
Optic_nerve
Optic_tract
Orbitofrontal
Pituitary
Pons
Retina
Skin
Spinal cord
Thalamus
Ventricles
VSCC

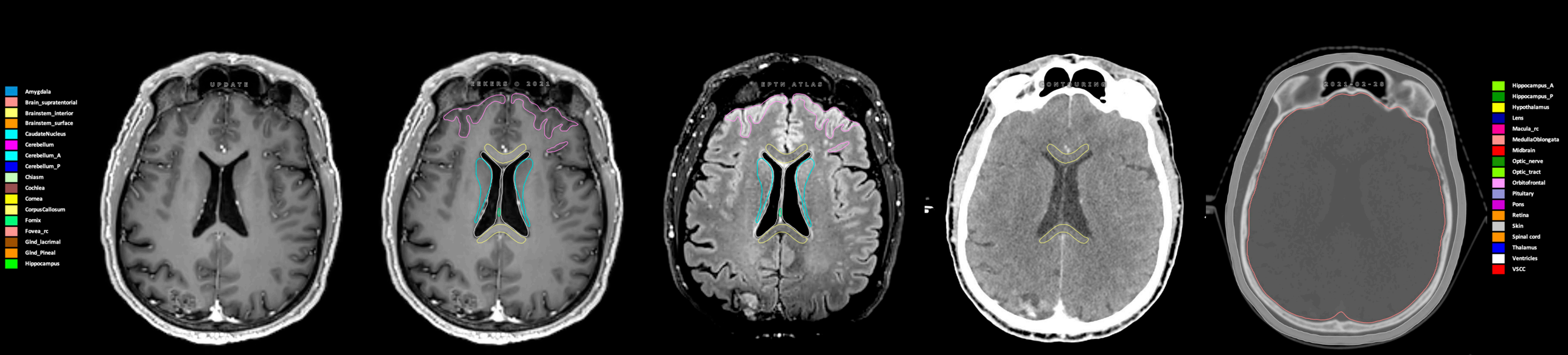

Amygdala
Brain_supratentorial
Brainstem_interior
Brainstem_surface
CaudateNucleus
Cerebellum
Cerebellum_A
Cerebellum_P
Chiasm
Cochlea
Cornea
CorpusCallosum
Fornix
Fovea_rc
Glnd_lacrimal
Glnd_Pineal
Hippocampus
UPDATE
EIKERS © 2021
EPTN ATLAS
2021-02-25
Hippocampus_A
Hippocampus_P
Hypothalamus
Lens
Macula_rc
MedullaOblongata
Midbrain
Optic_nerve
Optic_tract
Orbitofrontal
Pituitary
Pons
Retina
Skin
Spinal cord
Thalamus
Ventricles
VSCC

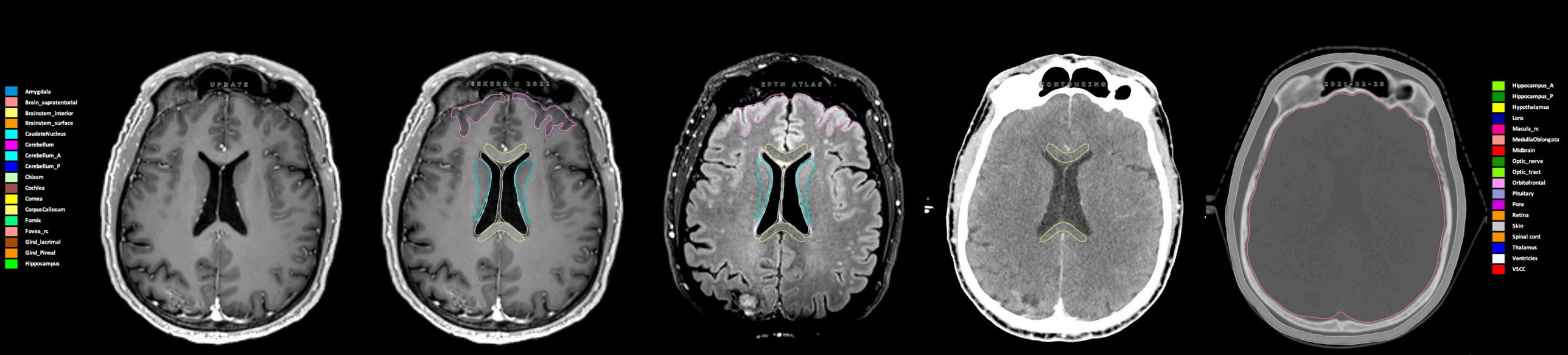

Amygdala
Brain_supratentorial
Brainstem_interior
Brainstem_surface
CaudateNucleus
Cerebellum
Cerebellum_A
Cerebellum_P
Chiasm
Cochlea
Cornea
CorpusCallosum
Fornix
Fovea_rc
Glnd_lacrimal
Glnd_Pineal
Hippocampus
UPDATE
EKERS © 2021
EPTH ATLAS
2021-02-23
Hippocampus_A
Hippocampus_P
Hypothalamus
Lens
Macula_rc
MedullaOblongata
Midbrain
Optic_nerve
Optic_tract
Orbitofrontal
Pituitary
Pons
Retina
Skin
Spinal cord
Thalamus
Ventricles
VSCC

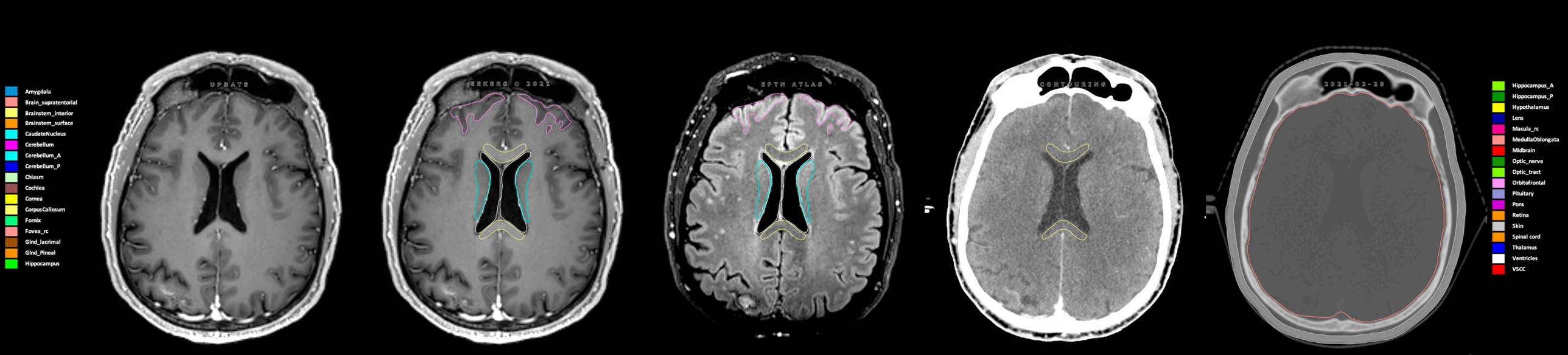

Amygdala
Brain_supratentorial
Brainstem_interior
Brainstem_surface
CaudateNucleus
Cerebellum
Cerebellum_A
Cerebellum_P
Chiasm
Cochlea
Cornea
CorpusCallosum
Fornix
Fovea_rc
Glnd_lacrimal
Glnd_Pineal
Hippocampus
UPDATE
EKERS © 2021
EPTH ATLAS
CONT URINE
2021-02-23
Hippocampus_A
Hippocampus_P
Hypothalamus
Lens
Macula_rc
MedullaOblongata
Midbrain
Optic_nerve
Optic_tract
Orbitofrontal
Pituitary
Pons
Retina
Skin
Spinal cord
Thalamus
Ventricles
VSCC

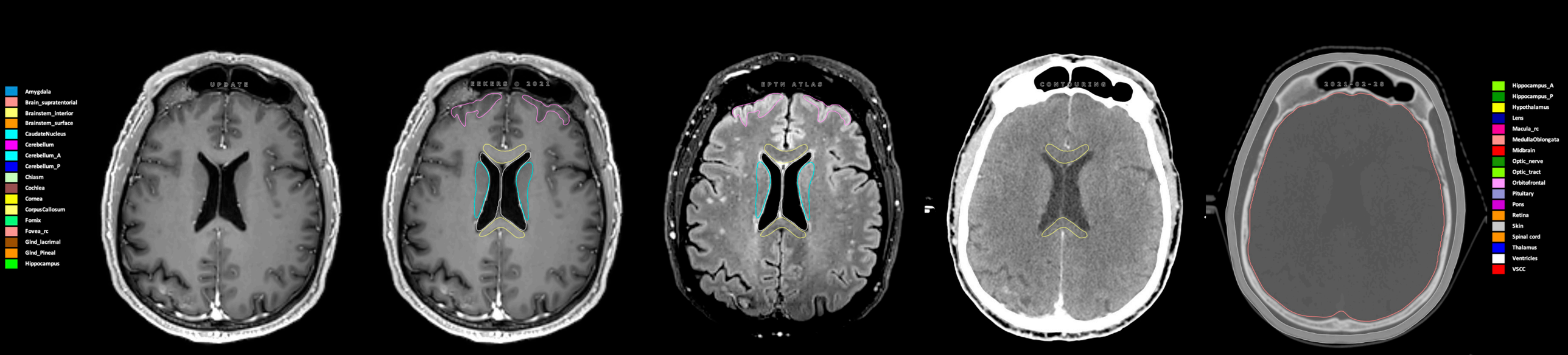

Amygdala
Brain_supratentorial
Brainstem_interior
Brainstem_surface
CaudateNucleus
Cerebellum
Cerebellum_A
Cerebellum_P
Chiasm
Cochlea
Cornea
CorpusCallosum
Fornix
Fovea_rc
Gland_lacrimal
Gland_Pineal
Hippocampus
UPDATE
DEKERS © 2021
DEPTH ATLAS
DONT WORRY
2021-02-23
Hippocampus_A
Hippocampus_P
Hypothalamus
Lens
Macula_rc
MedullaOblongata
Midbrain
Optic_nerve
Optic_tract
Orbitofrontal
Pituitary
Pons
Retina
Skin
Spinal cord
Thalamus
Ventricles
VSCC

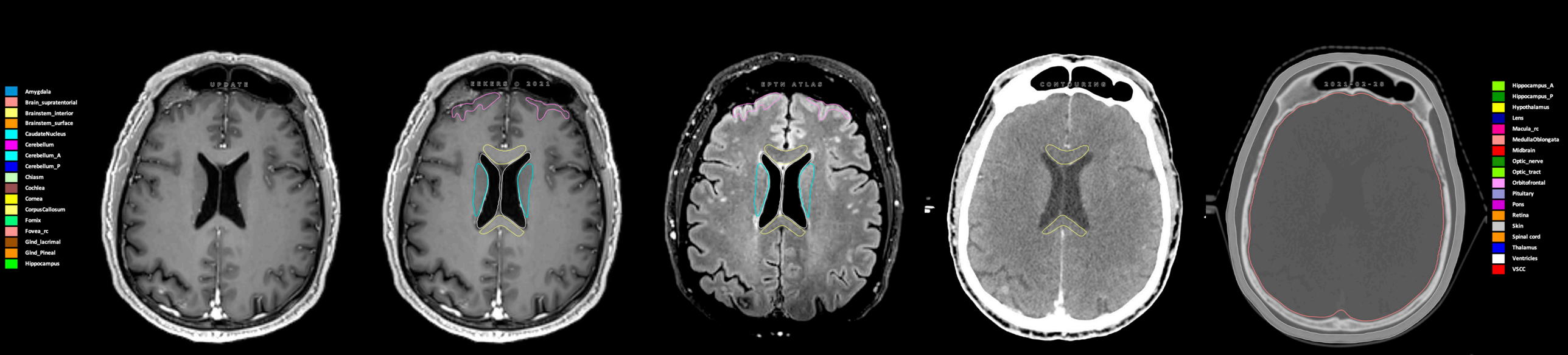

Amygdala
Brain_supratentorial
Brainstem_interior
Brainstem_surface
CaudateNucleus
Cerebellum
Cerebellum_A
Cerebellum_P
Chiasm
Cochlea
Cornea
CorpusCallosum
Fornix
Fovea_rc
Gland_lacrimal
Gland_Pineal
Hippocampus
UPDATE
TEKERS © 2021
EPTH ATLAS
ONT URINE
2021-02-23
Hippocampus_A
Hippocampus_P
Hypothalamus
Lens
Macula_rc
MedullaOblongata
Midbrain
Optic_nerve
Optic_tract
Orbitofrontal
Pituitary
Pons
Retina
Skin
Spinal cord
Thalamus
Ventricles
VSCC

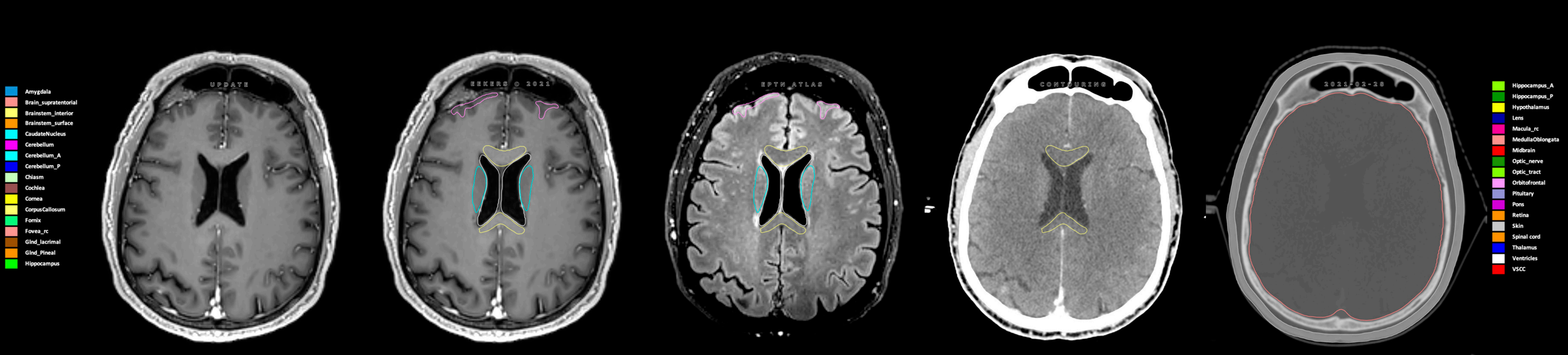

Amygdala
Brain_supratentorial
Brainstem_interior
Brainstem_surface
CaudateNucleus
Cerebellum
Cerebellum_A
Cerebellum_P
Chiasm
Cochlea
Cornea
CorpusCallosum
Fornix
Fovea_rc
Glnd_lacrimal
Glnd_Pineal
Hippocampus
UPDATE
TEKERS © 2021
EPTH ATLAS
ONTOURING
2021-02-25
Hippocampus_A
Hippocampus_P
Hypothalamus
Lens
Macula_rc
MedullaOblongata
Midbrain
Optic_nerve
Optic_tract
Orbitofrontal
Pituitary
Pons
Retina
Skin
Spinal cord
Thalamus
Ventricles
VSCC

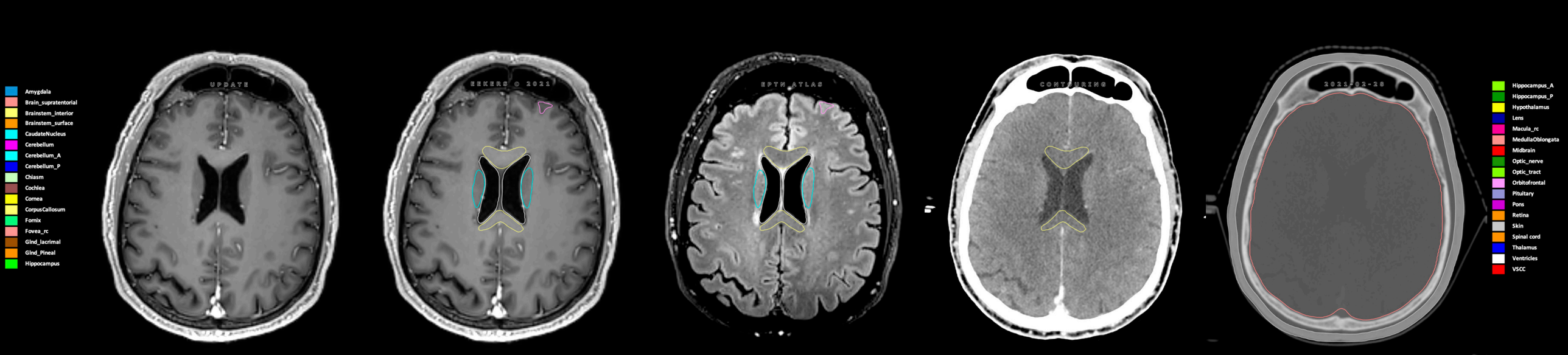

Amygdala
Brain_supratentorial
Brainstem_interior
Brainstem_surface
CaudateNucleus
Cerebellum
Cerebellum_A
Cerebellum_P
Chiasm
Cochlea
Cornea
CorpusCallosum
Fornix
Fovea_rc
Glnd_lacrimal
Glnd_Pineal
Hippocampus
UPDATE
EEKERS © 2021
EPTH ATLAS
ONTOURING
2021-02-25
Hippocampus_A
Hippocampus_P
Hypothalamus
Lens
Macula_rc
MedullaOblongata
Midbrain
Optic_nerve
Optic_tract
Orbitofrontal
Pituitary
Pons
Retina
Skin
Spinal cord
Thalamus
Ventricles
VSCC

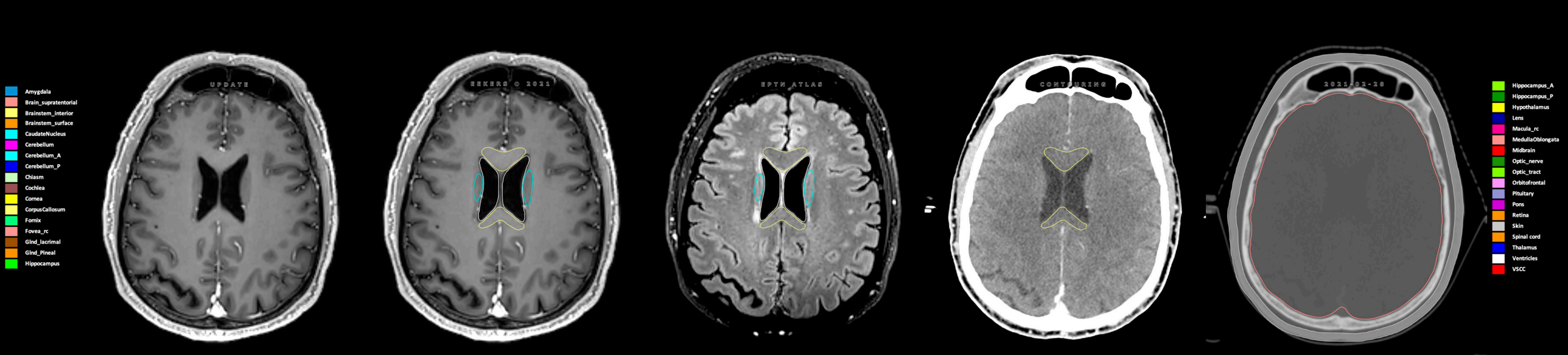

Amygdala
Brain_supratentorial
Brainstem_interior
Brainstem_surface
CaudateNucleus
Cerebellum
Cerebellum_A
Cerebellum_P
Chiasm
Cochlea
Cornea
CorpusCallosum
Fornix
Fovea_rc
Gland_lacrimal
Gland_Pineal
Hippocampus
UPDATE
SEEKERS © 2021
EPTH ATLAS
CONTOURING
2021-02-25
Hippocampus_A
Hippocampus_P
Hypothalamus
Lens
Macula_rc
MedullaOblongata
Midbrain
Optic_nerve
Optic_tract
Orbitofrontal
Pituitary
Pons
Retina
Skin
Spinal cord
Thalamus
Ventricles
VSCC

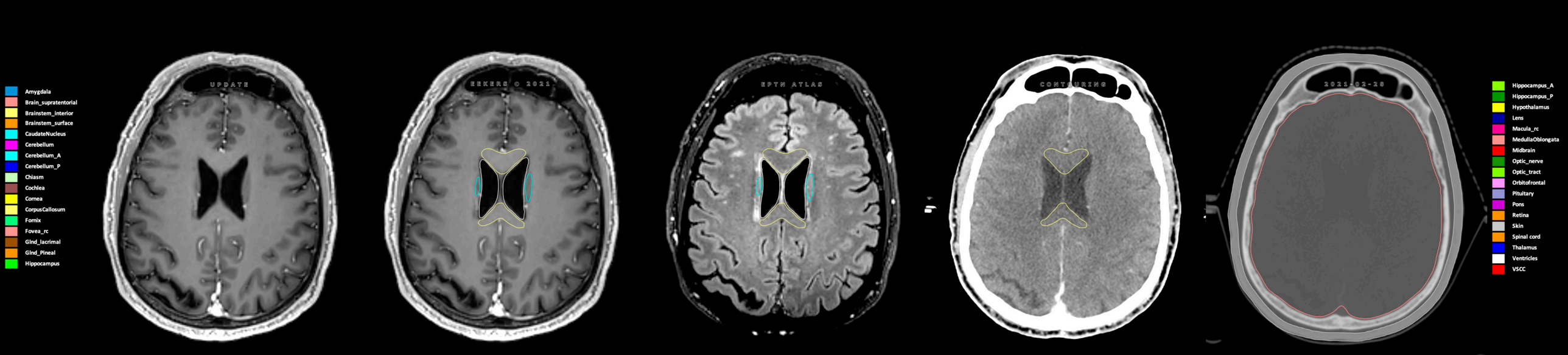

Amygdala
Brain_supratentorial
Brainstem_interior
Brainstem_surface
CaudateNucleus
Cerebellum
Cerebellum_A
Cerebellum_P
Chiasm
Cochlea
Cornea
CorpusCallosum
Fornix
Fovea_rc
Glnd_lacrimal
Glnd_Pineal
Hippocampus
UPDATE
SEEKERS © 2021
EPTH ATLAS
CONTOURING
2021-02-25
Hippocampus_A
Hippocampus_P
Hypothalamus
Lens
Macula_rc
MedullaOblongata
Midbrain
Optic_nerve
Optic_tract
Orbitofrontal
Pituitary
Pons
Retina
Skin
Spinal cord
Thalamus
Ventricles
VSCC

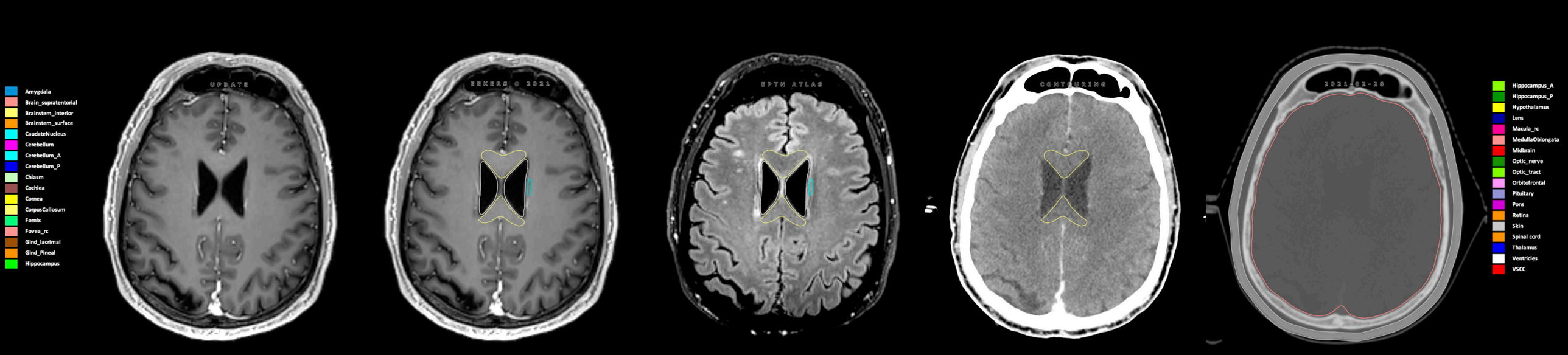

Amygdala
Brain_supratentorial
Brainstem_interior
Brainstem_surface
CaudateNucleus
Cerebellum
Cerebellum_A
Cerebellum_P
Chiasm
Cochlea
Cornea
CorpusCallosum
Fornix
Fovea_rc
Gland_lacrimal
Gland_Pineal
Hippocampus
UPDATE
EEKERS © 2021
EPTH ATLAS
CONTOURING
2021-02-25
Hippocampus_A
Hippocampus_P
Hypothalamus
Lens
Macula_rc
MedullaOblongata
Midbrain
Optic_nerve
Optic_tract
Orbitofrontal
Pituitary
Pons
Retina
Skin
Spinal cord
Thalamus
Ventricles
VSCC

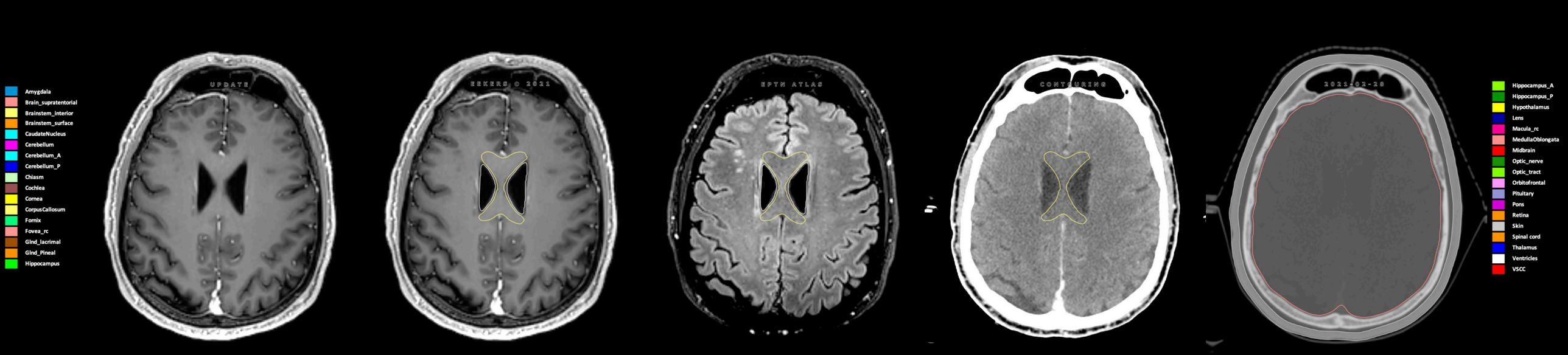

Amygdala
Brain_supratentorial
Brainstem_interior
Brainstem_surface
CaudateNucleus
Cerebellum
Cerebellum_A
Cerebellum_P
Chiasm
Cochlea
Cornea
CorpusCallosum
Fornix
Fovea_rc
Gland_lacrimal
Gland_Pineal
Hippocampus
UPDATE
EEKERS © 2021
EPTH ATLAS
CONTOURING
2021-02-25
Hippocampus_A
Hippocampus_P
Hypothalamus
Lens
Macula_rc
MedullaOblongata
Midbrain
Optic_nerve
Optic_tract
Orbitofrontal
Pituitary
Pons
Retina
Skin
Spinal cord
Thalamus
Ventricles
VSCC

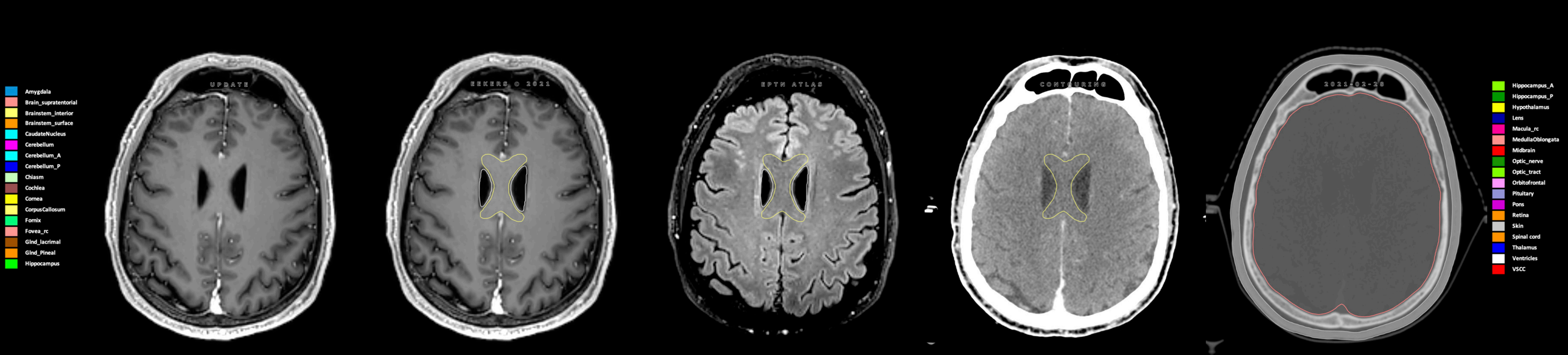

Amygdala
Brain_supratentorial
Brainstem_interior
Brainstem_surface
CaudateNucleus
Cerebellum
Cerebellum_A
Cerebellum_P
Chiasm
Cochlea
Cornea
CorpusCallosum
Fornix
Fovea_rc
Gland_lacrimal
Gland_Pineal
Hippocampus
UPDATE
EEKERS © 2021
EPTH ATLAS
CONTOURING
2021-02-25
Hippocampus_A
Hippocampus_P
Hypothalamus
Lens
Macula_rc
MedullaOblongata
Midbrain
Optic_nerve
Optic_tract
Orbitofrontal
Pituitary
Pons
Retina
Skin
Spinal cord
Thalamus
Ventricles
VSCC

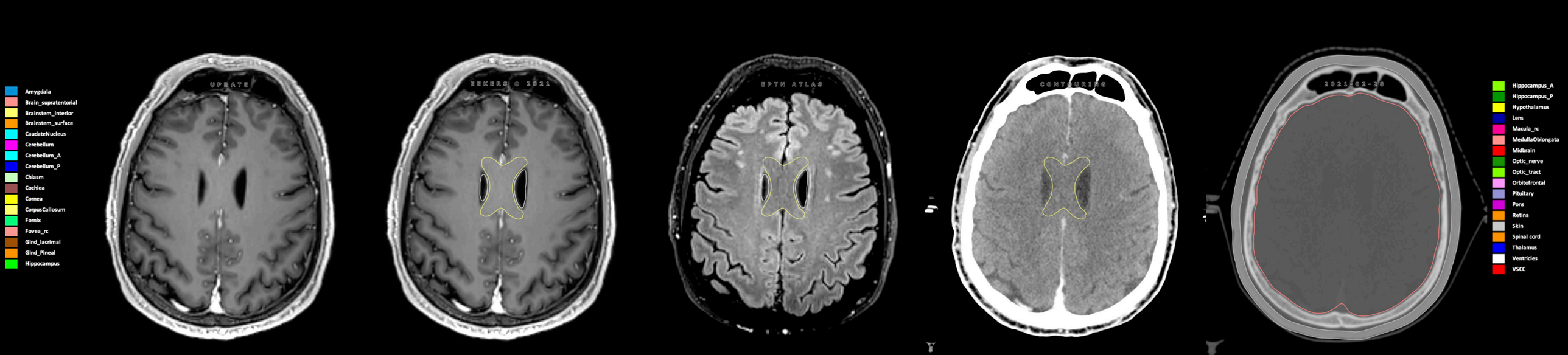

Amygdala
Brain_supratentorial
Brainstem_interior
Brainstem_surface
CaudateNucleus
Cerebellum
Cerebellum_A
Cerebellum_P
Chiasm
Cochlea
Cornea
CorpusCallosum
Fornix
Fovea_rc
Gland_lacrimal
Gland_Pineal
Hippocampus
UPDATE
EEKERS © 2021
EPTH ATLAS
CONTOURING
2021-02-25
Hippocampus_A
Hippocampus_P
Hypothalamus
Lens
Macula_rc
MedullaOblongata
Midbrain
Optic_nerve
Optic_tract
Orbitofrontal
Pituitary
Pons
Retina
Skin
Spinal cord
Thalamus
Ventricles
VSCC

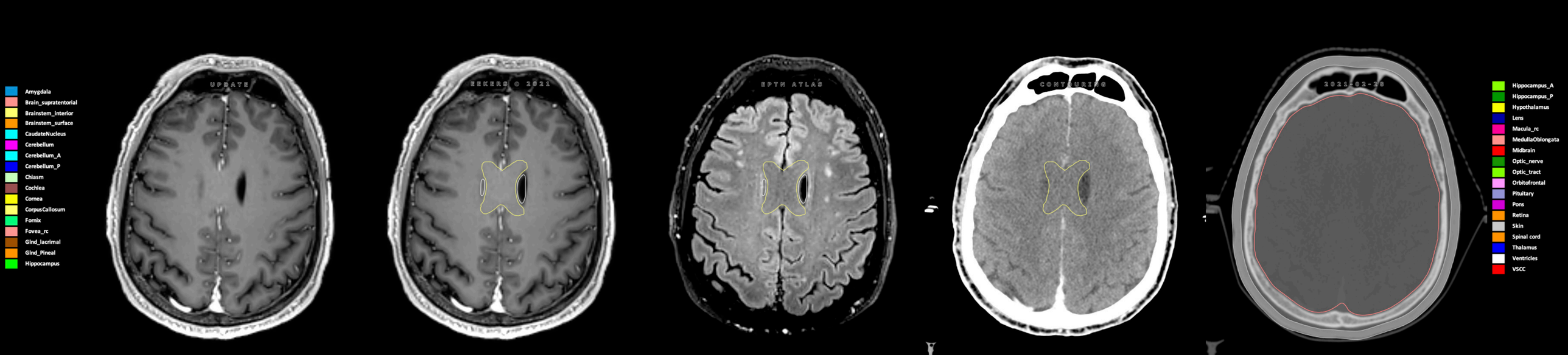

Amygdala
Brain_supratentorial
Brainstem_interior
Brainstem_surface
CaudateNucleus
Cerebellum
Cerebellum_A
Cerebellum_P
Chiasm
Cochlea
Cornea
CorpusCallosum
Fornix
Fovea_rc
Glnd_lacrimal
Glnd_Pineal
Hippocampus
UPDATE
EEKERS © 2021
EPTH ATLAS
CONTOURING
2021-02-25
Hippocampus_A
Hippocampus_P
Hypothalamus
Lens
Macula_rc
MedullaOblongata
Midbrain
Optic_nerve
Optic_tract
Orbitofrontal
Pituitary
Pons
Retina
Skin
Spinal cord
Thalamus
Ventricles
VSCC

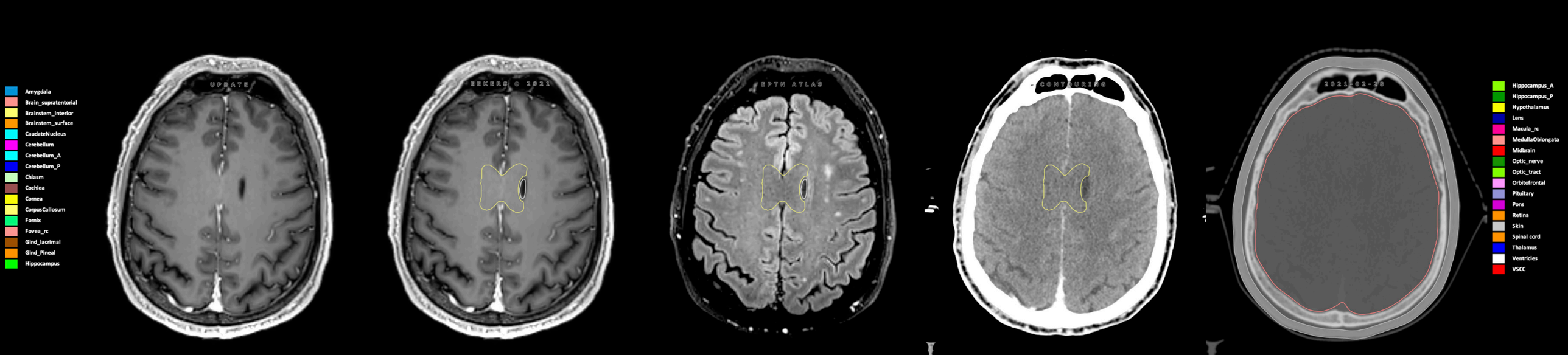

Amygdala
Brain_supratentorial
Brainstem_interior
Brainstem_surface
CaudateNucleus
Cerebellum
Cerebellum_A
Cerebellum_P
Chiasm
Cochlea
Cornea
CorpusCallosum
Fornix
Fovea_rc
Gland_lacrimal
Gland_Pineal
Hippocampus
UPDATE
EEKERS © 2021
EPTH ATLAS
CONTOURING
2021-02-25
Hippocampus_A
Hippocampus_P
Hypothalamus
Lens
Macula_rc
MedullaOblongata
Midbrain
Optic_nerve
Optic_tract
Orbitofrontal
Pituitary
Pons
Retina
Skin
Spinal cord
Thalamus
Ventricles
VSCC

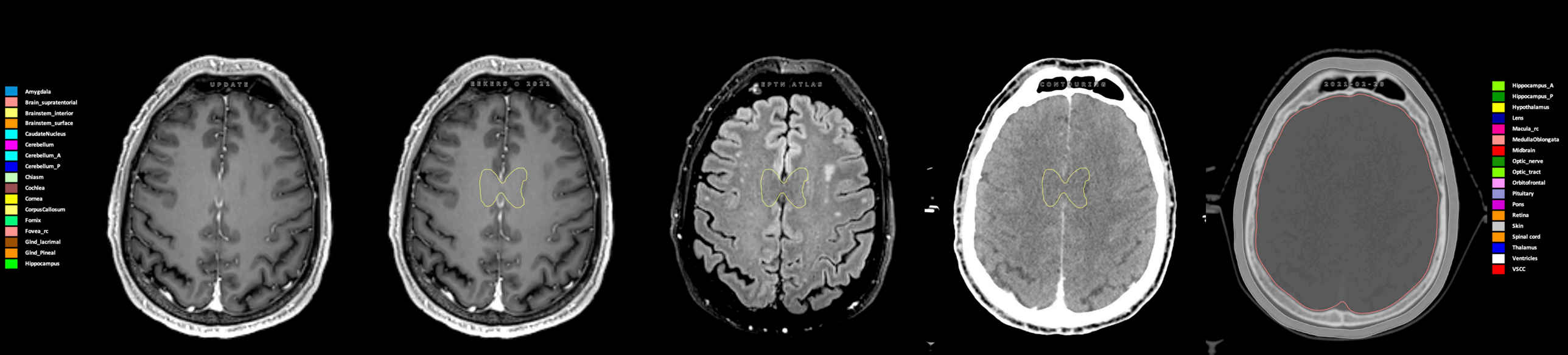

Amygdala
Brain_supratentorial
Brainstem_interior
Brainstem_surface
CaudateNucleus
Cerebellum
Cerebellum_A
Cerebellum_P
Chiasm
Cochlea
Cornea
CorpusCallosum
Fornix
Fovea_rc
Glnd_lacrimal
Glnd_Pineal
Hippocampus
UPDATE
EKERS © 2021
EPTH ATLAS
CONTOURING
2021-02-28
Hippocampus_A
Hippocampus_P
Hypothalamus
Lens
Macula_rc
MedullaOblongata
Midbrain
Optic_nerve
Optic_tract
Orbitofrontal
Pituitary
Pons
Retina
Skin
Spinal cord
Thalamus
Ventricles
VSCC

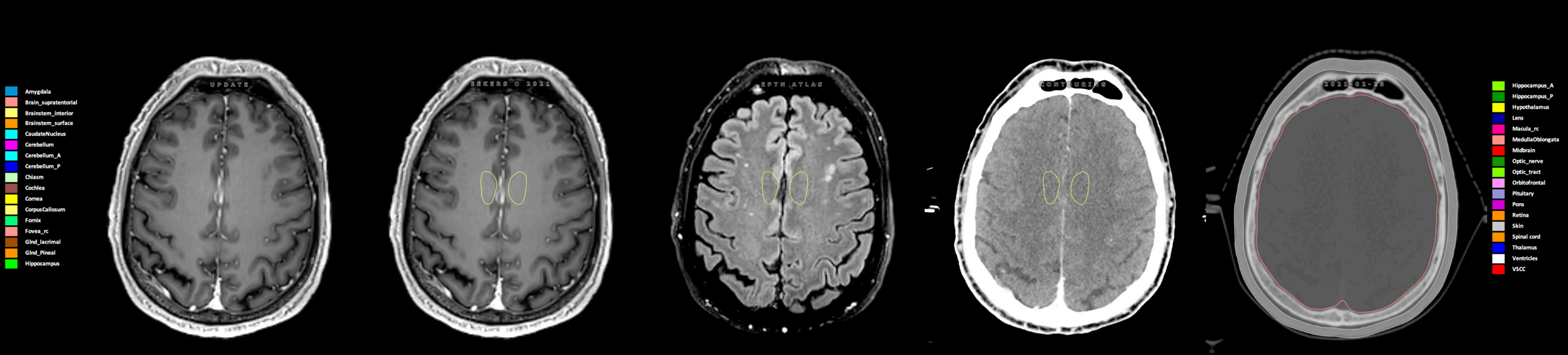

Amygdala
Brain_supratentorial
Brainstem_interior
Brainstem_surface
CaudateNucleus
Cerebellum
Cerebellum_A
Cerebellum_P
Chiasm
Cochlea
Cornea
CorpusCallosum
Fornix
Fovea_rc
Gland_lacrimal
Gland_Pineal
Hippocampus
UPDATE
EEKERS © 2021
EPTH ATLAS
CONTOURING
2021-02-25
Hippocampus_A
Hippocampus_P
Hypothalamus
Lens
Macula_rc
MedullaOblongata
Midbrain
Optic_nerve
Optic_tract
Orbitofrontal
Pituitary
Pons
Retina
Skin
Spinal cord
Thalamus
Ventricles
VSCC

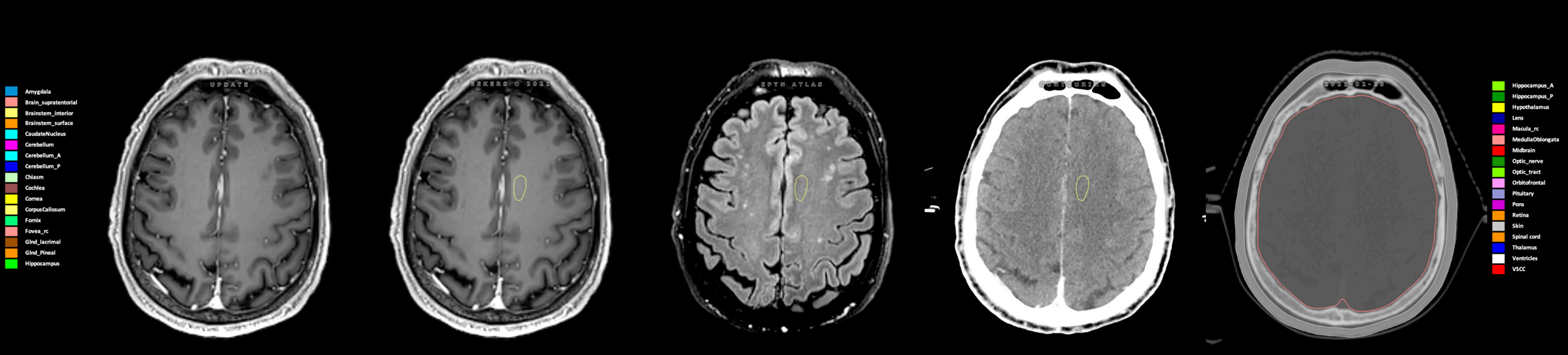

Amygdala
Brain_supratentorial
Brainstem_interior
Brainstem_surface
CaudateNucleus
Cerebellum
Cerebellum_A
Cerebellum_P
Chiasm
Cochlea
Cornea
CorpusCallosum
Fornix
Fovea_rc
Gland_lacrimal
Gland_Pineal
Hippocampus
UPDATE
EEKERS © 2021
EPTH ATLAS
CONTOURING
2021-02-25
Hippocampus_A
Hippocampus_P
Hypothalamus
Lens
Macula_rc
MedullaOblongata
Midbrain
Optic_nerve
Optic_tract
Orbitofrontal
Pituitary
Pons
Retina
Skin
Spinal cord
Thalamus
Ventricles
VSCC

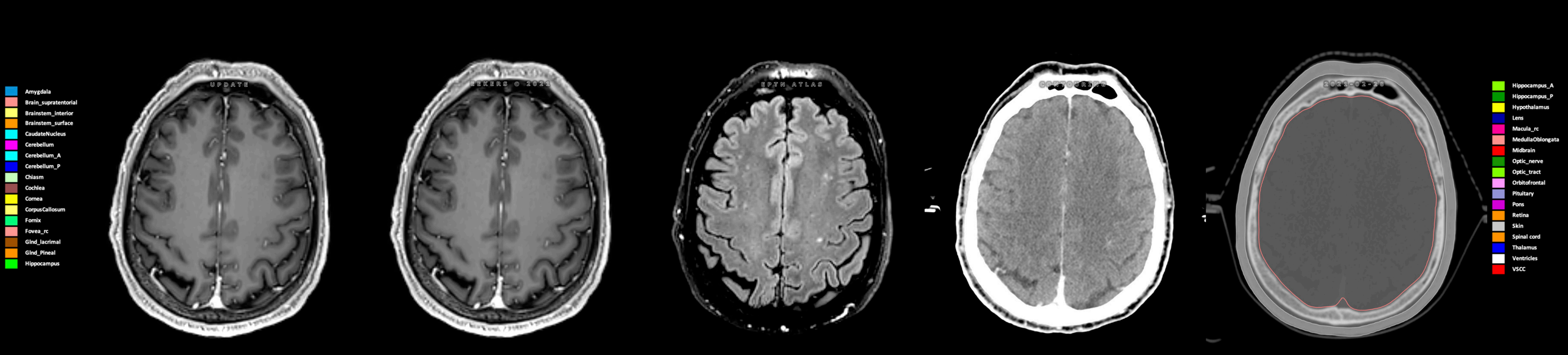

Amygdala
Brain_supratentorial
Brainstem_interior
Brainstem_surface
CaudateNucleus
Cerebellum
Cerebellum_A
Cerebellum_P
Chiasm
Cochlea
Cornea
CorpusCallosum
Fornix
Fovea_rc
Gland_lacrimal
Gland_Pineal
Hippocampus
UPDATE
EEKERS © 2021
EPTH ATLAS
CONTOURING
2021-02-25
Hippocampus_A
Hippocampus_P
Hypothalamus
Lens
Macula_rc
MedullaOblongata
Midbrain
Optic_nerve
Optic_tract
Orbitofrontal
Pituitary
Pons
Retina
Skin
Spinal cord
Thalamus
Ventricles
VSCC

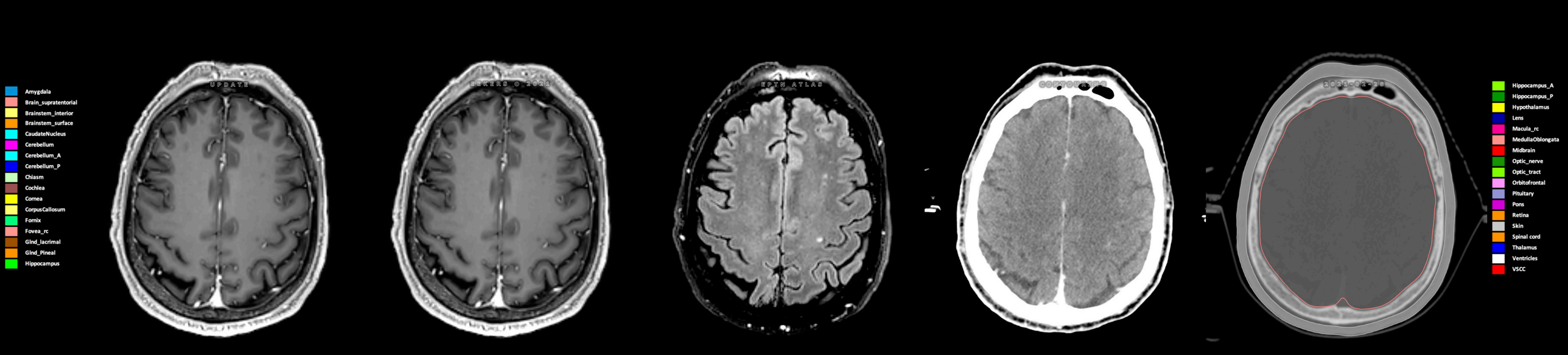

Amygdala
Brain_supratentorial
Brainstem_interior
Brainstem_surface
CaudateNucleus
Cerebellum
Cerebellum_A
Cerebellum_P
Chiasm
Cochlea
Cornea
CorpusCallosum
Fornix
Fovea_rc
Gland_lacrimal
Gland_Pineal
Hippocampus
UPDATE
EEKERS © 2021
EPTH ATLAS
CONTOURING
2021-02-25
Hippocampus_A
Hippocampus_P
Hypothalamus
Lens
Macula_rc
MedullaOblongata
Midbrain
Optic_nerve
Optic_tract
Orbitofrontal
Pituitary
Pons
Retina
Skin
Spinal cord
Thalamus
Ventricles
VSCC

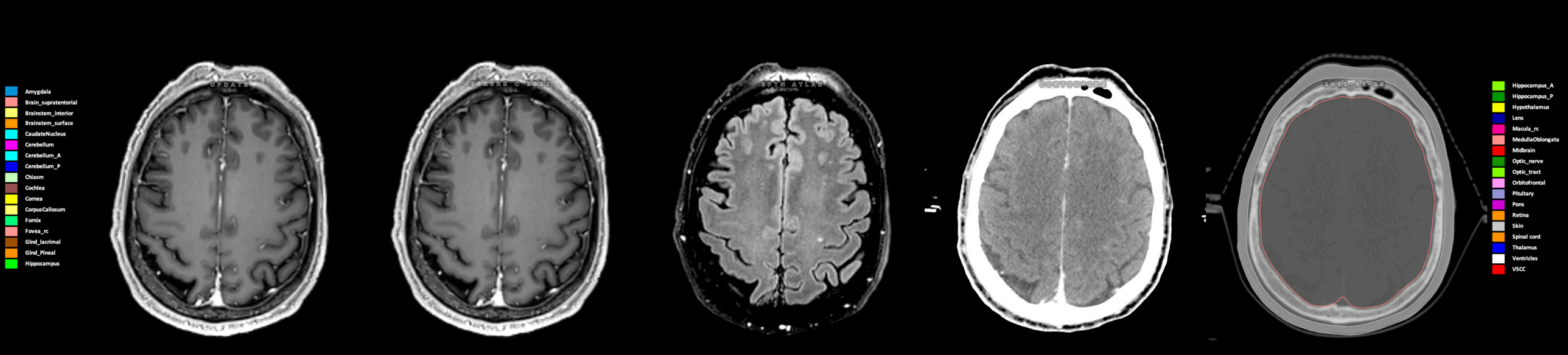

Amygdala
Brain_supratentorial
Brainstem_interior
Brainstem_surface
CaudateNucleus
Cerebellum
Cerebellum_A
Cerebellum_P
Chiasm
Cochlea
Cornea
CorpusCallosum
Fornix
Fovea_rc
Glnd_lacrimal
Glnd_Pineal
Hippocampus
UPDATE
EKERS © 2021
EPTH ATLAS
CONTOURING
2021-02-25
Hippocampus_A
Hippocampus_P
Hypothalamus
Lens
Macula_rc
MedullaOblongata
Midbrain
Optic_nerve
Optic_tract
Orbitofrontal
Pituitary
Pons
Retina
Skin
Spinal cord
Thalamus
Ventricles
VSCC

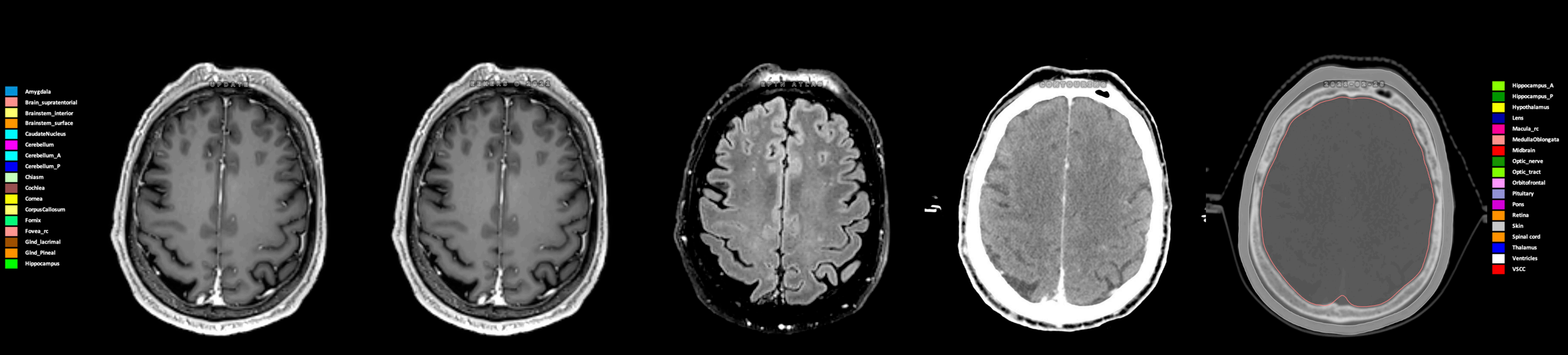

Amygdala
Brain_supratentorial
Brainstem_interior
Brainstem_surface
CaudateNucleus
Cerebellum
Cerebellum_A
Cerebellum_P
Chiasm
Cochlea
Cornea
CorpusCallosum
Fornix
Fovea_rc
Gland_lacrimal
Gland_Pineal
Hippocampus
UPDATE
EKERS © 2021
EPTH ATLAS
CONTOURS
2021-02-25
Hippocampus_A
Hippocampus_P
Hypothalamus
Lens
Macula_rc
MedullaOblongata
Midbrain
Optic_nerve
Optic_tract
Orbitofrontal
Pituitary
Pons
Retina
Skin
Spinal cord
Thalamus
Ventricles
VSCC

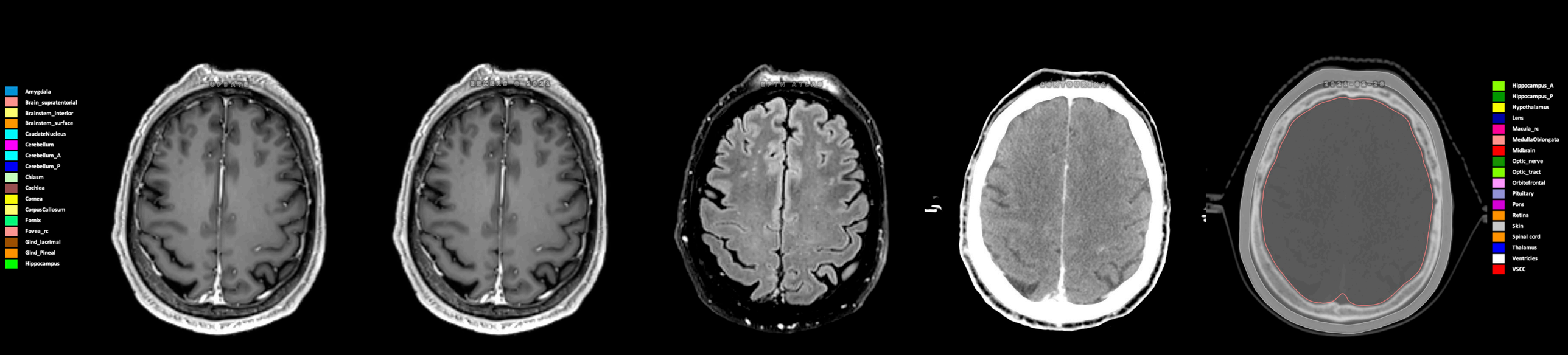

Amygdala
Brain_supratentorial
Brainstem_interior
Brainstem_surface
CaudateNucleus
Cerebellum
Cerebellum_A
Cerebellum_P
Chiasm
Cochlea
Cornea
CorpusCallosum
Fornix
Fovea_rc
Gland_lacrimal
Gland_Pineal
Hippocampus
UPDATE
EKERS © 2021
EPTH ATLAS
2021-02-28
Hippocampus_A
Hippocampus_P
Hypothalamus
Lens
Macula_rc
MedullaOblongata
Midbrain
Optic_nerve
Optic_tract
Orbitofrontal
Pituitary
Pons
Retina
Skin
Spinal cord
Thalamus
Ventricles
VSCC

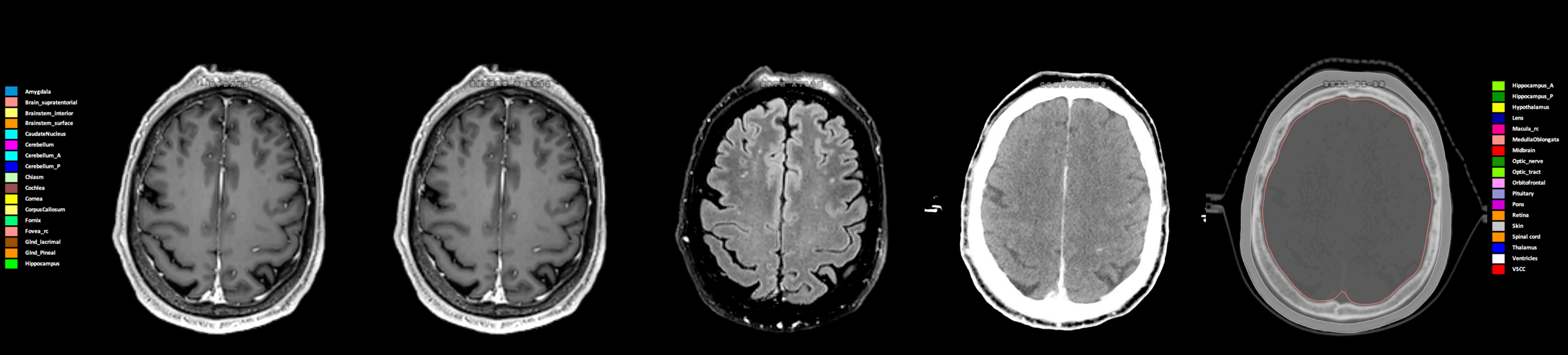

Amygdala
Brain_supratentorial
Brainstem_interior
Brainstem_surface
CaudateNucleus
Cerebellum
Cerebellum_A
Cerebellum_P
Chiasm
Cochlea
Cornea
CorpusCallosum
Fornix
Fovea_rc
Gland_lacrimal
Gland_Pineal
Hippocampus
UPDATE
EKERS © 2021
EPTH ATLAS
2021-02-28
Hippocampus_A
Hippocampus_P
Hypothalamus
Lens
Macula_rc
MedullaOblongata
Midbrain
Optic_nerve
Optic_tract
Orbitofrontal
Pituitary
Pons
Retina
Skin
Spinal cord
Thalamus
Ventricles
VSCC

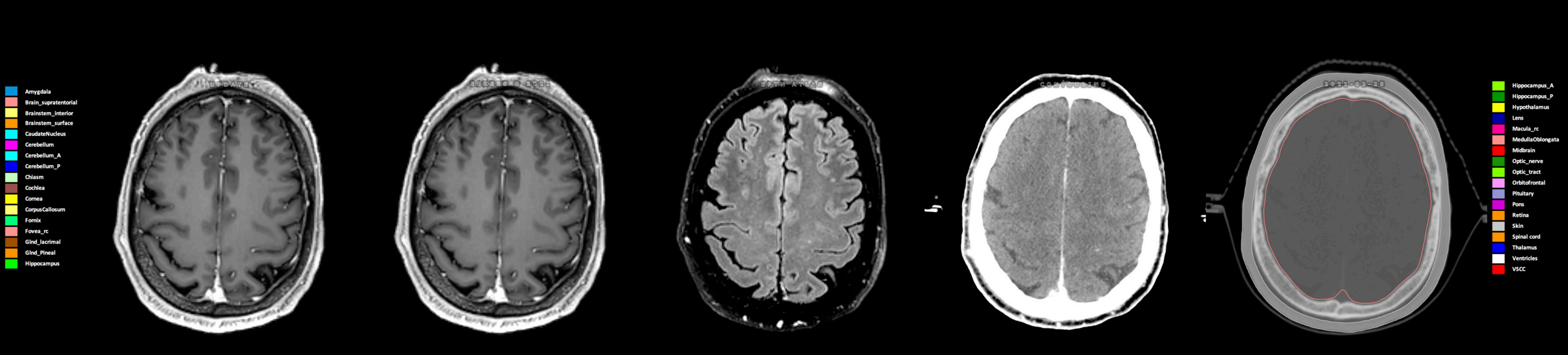

Amygdala
Brain_supratentorial
Brainstem_interior
Brainstem_surface
CaudateNucleus
Cerebellum
Cerebellum_A
Cerebellum_P
Chiasm
Cochlea
Cornea
CorpusCallosum
Fornix
Fovea_rc
Glnd_lacrimal
Glnd_Pineal
Hippocampus
UPDATE
EKERS © 2021
EPTH ATLAS
CONTOURING
2021-02-28
Hippocampus_A
Hippocampus_P
Hypothalamus
Lens
Macula_rc
MedullaOblongata
Midbrain
Optic_nerve
Optic_tract
Orbitofrontal
Pituitary
Pons
Retina
Skin
Spinal cord
Thalamus
Ventricles
VSCC

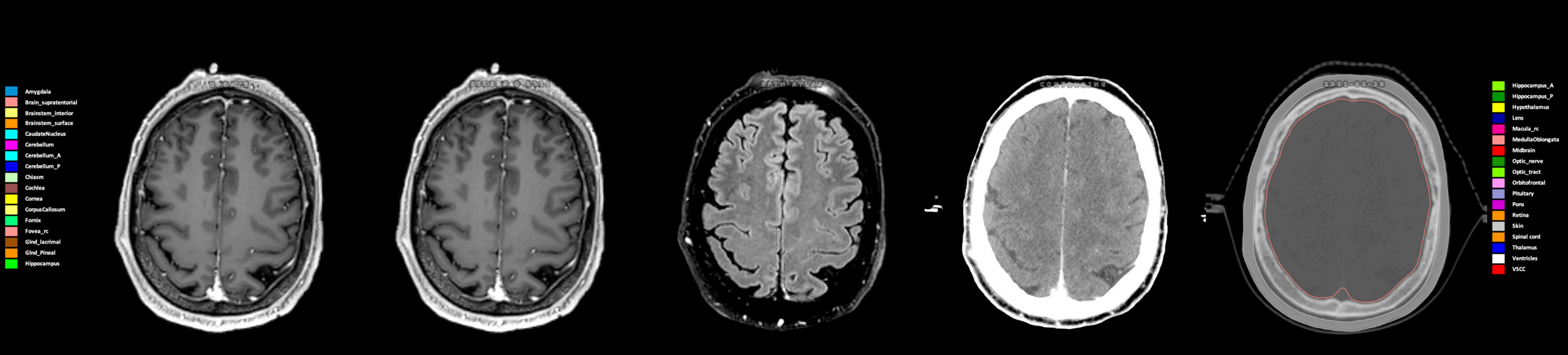

Amygdala
Brain_supratentorial
Brainstem_interior
Brainstem_surface
CaudateNucleus
Cerebellum
Cerebellum_A
Cerebellum_P
Chiasm
Cochlea
Cornea
CorpusCallosum
Fornix
Fovea_rc
Gland_lacrimal
Gland_Pineal
Hippocampus
UPDATE
EIBERS © 2021
EPTH ATLAS
CONTOURING
2021-02-28
Hippocampus_A
Hippocampus_P
Hypothalamus
Lens
Macula_rc
MedullaOblongata
Midbrain
Optic_nerve
Optic_tract
Orbitofrontal
Pituitary
Pons
Retina
Skin
Spinal cord
Thalamus
Ventricles
VSCC

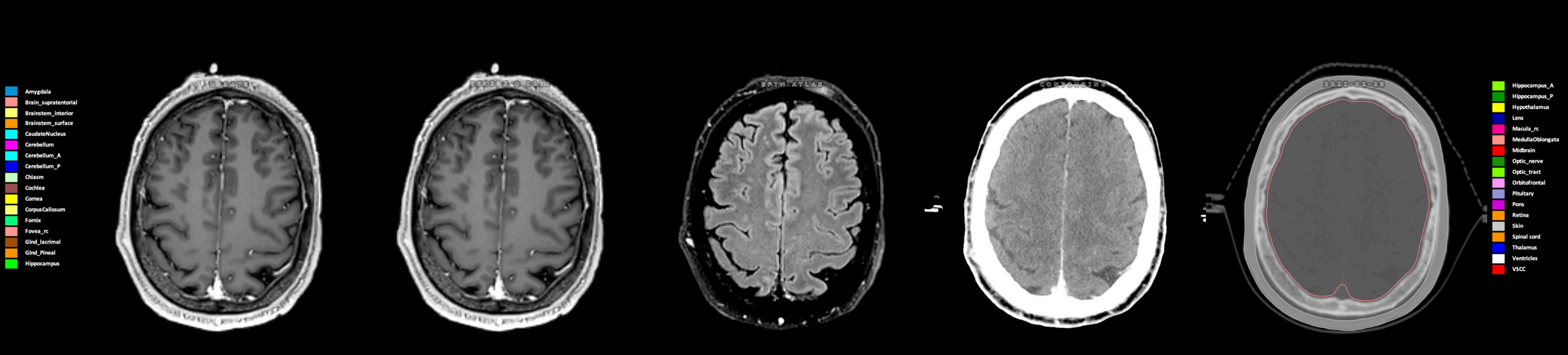

Amygdala
Brain_supratentorial
Brainstem_interior
Brainstem_surface
CaudateNucleus
Cerebellum
Cerebellum_A
Cerebellum_P
Chiasm
Cochlea
Cornea
CorpusCallosum
Fornix
Fovea_rc
Gland_lacrimal
Gland_Pineal
Hippocampus
UPDATE
EINERS - 2024
EPTN ATLAS
CONTOURING
2021-08-23
Hippocampus_A
Hippocampus_P
Hypothalamus
Lens
Macula_rc
MedullaOblongata
Midbrain
Optic_nerve
Optic_tract
Orbitofrontal
Pituitary
Pons
Retina
Skin
Spinal cord
Thalamus
Ventricles
VSCC

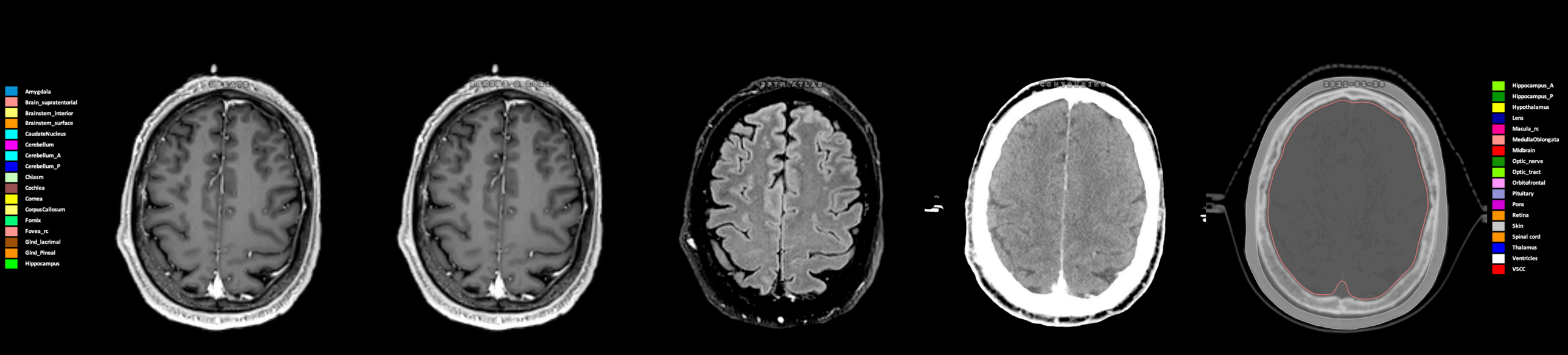

Amygdala
Brain_supratentorial
Brainstem_interior
Brainstem_surface
CaudateNucleus
Cerebellum
Cerebellum_A
Cerebellum_P
Chiasm
Cochlea
Cornea
CorpusCallosum
Fornix
Fovea_rc
Gland_lacrimal
Gland_Pineal
Hippocampus
Hippocampus_A
Hippocampus_P
Hypothalamus
Lens
Macula_rc
MedullaOblongata
Midbrain
Optic_nerve
Optic_tract
Orbitofrontal
Pituitary
Pons
Retina
Skin
Spinal cord
Thalamus
Ventricles
VSCC

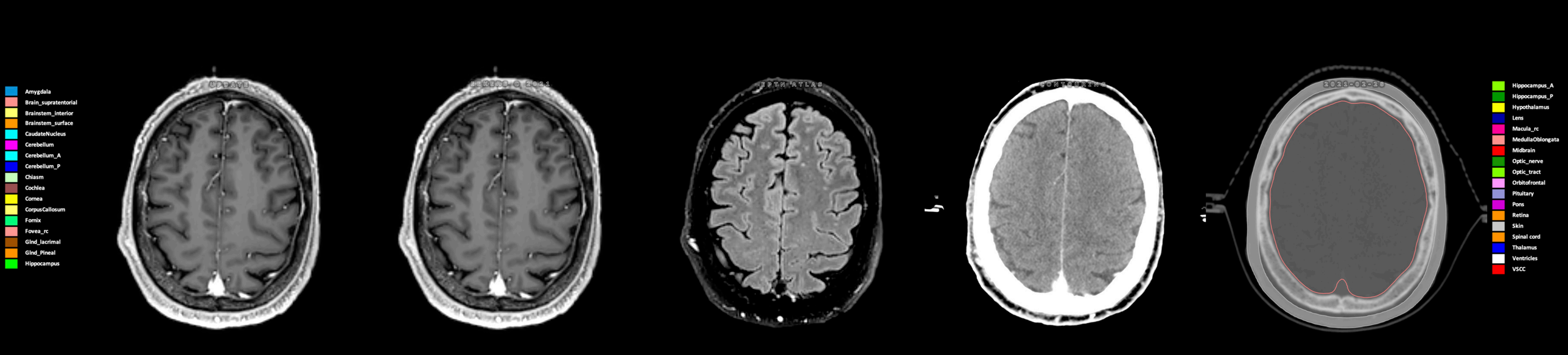

Amygdala
Brain_supratentorial
Brainstem_interior
Brainstem_surface
CaudateNucleus
Cerebellum
Cerebellum_A
Cerebellum_P
Chiasm
Cochlea
Cornea
CorpusCallosum
Fornix
Fovea_rc
Gland_lacrimal
Gland_Pineal
Hippocampus
Hippocampus_A
Hippocampus_P
Hypothalamus
Lens
Macula_rc
MedullaOblongata
Midbrain
Optic_nerve
Optic_tract
Orbitofrontal
Pituitary
Pons
Retina
Skin
Spinal cord
Thalamus
Ventricles
VSCC

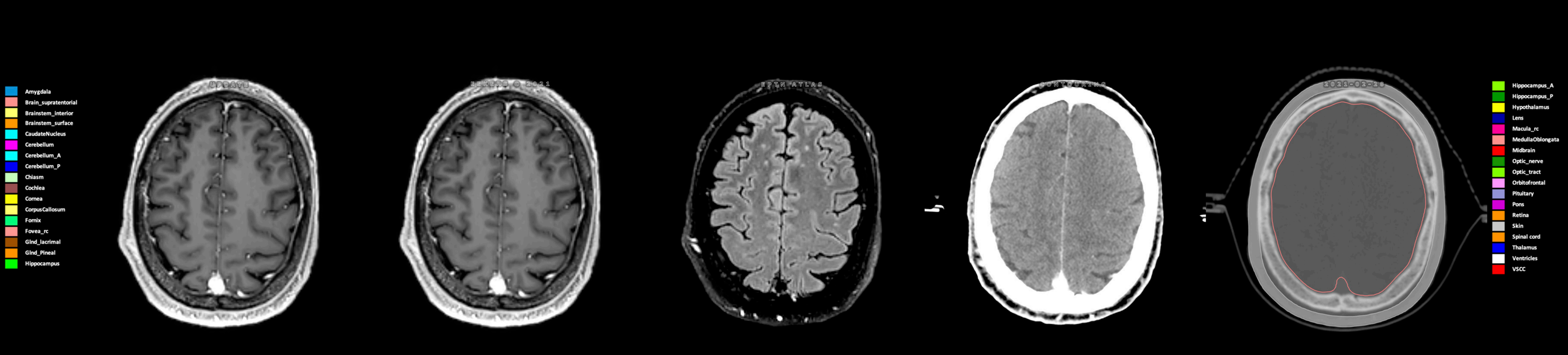

Amygdala
Brain_supratentorial
Brainstem_interior
Brainstem_surface
CaudateNucleus
Cerebellum
Cerebellum_A
Cerebellum_P
Chiasm
Cochlea
Cornea
CorpusCallosum
Fornix
Fovea_rc
Gland_lacrimal
Gland_Pineal
Hippocampus
UPDATED
BERLIN © 2023
EDTH ATLAS
CONTOURING
2023-03-28
Hippocampus_A
Hippocampus_P
Hypothalamus
Lens
Macula_rc
MedullaOblongata
Midbrain
Optic_nerve
Optic_tract
Orbitofrontal
Pituitary
Pons
Retina
Skin
Spinal cord
Thalamus
Ventricles
VSCC

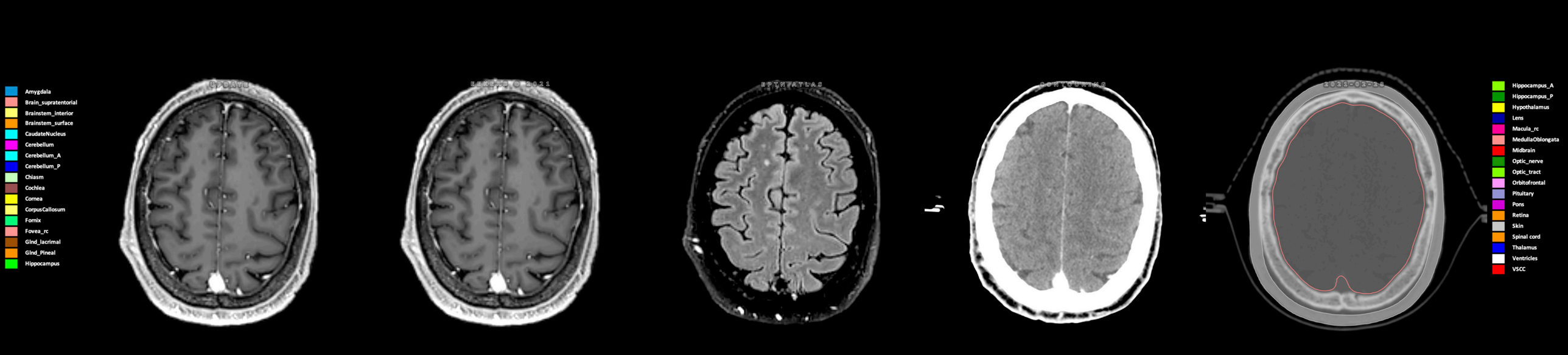

Amygdala
Brain_supratentorial
Brainstem_interior
Brainstem_surface
CaudateNucleus
Cerebellum
Cerebellum_A
Cerebellum_P
Chiasm
Cochlea
Cornea
CorpusCallosum
Fornix
Fovea_rc
Gland_lacrimal
Gland_Pineal
Hippocampus
UPDATE!
EBRAINS © 2023
EPTH ATLAS
CONTOURING
2021-02-25
Hippocampus_A
Hippocampus_P
Hypothalamus
Lens
Macula_rc
MedullaOblongata
Midbrain
Optic_nerve
Optic_tract
Orbitofrontal
Pituitary
Pons
Retina
Skin
Spinal cord
Thalamus
Ventricles
VSCC

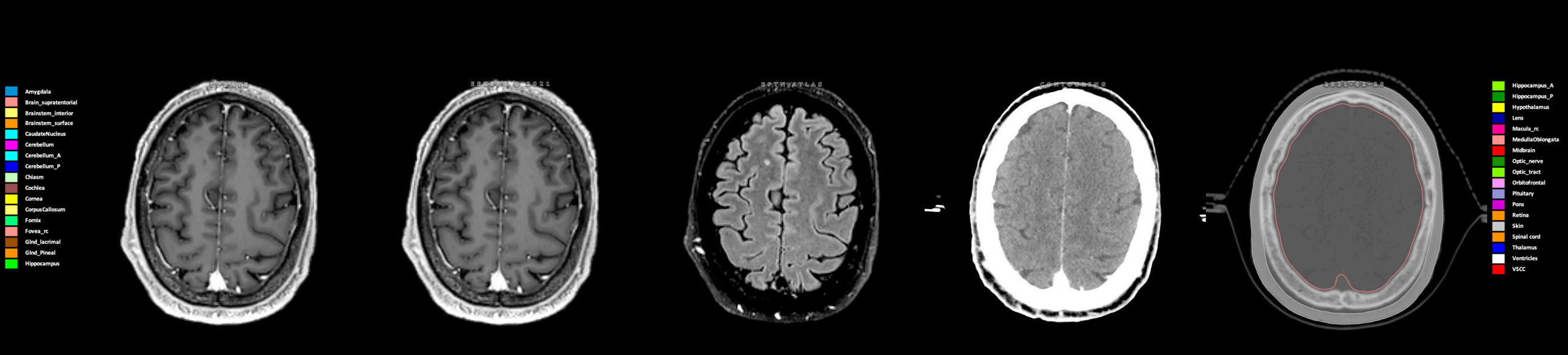

Amygdala
Brain_supratentorial
Brainstem_interior
Brainstem_surface
CaudateNucleus
Cerebellum
Cerebellum_A
Cerebellum_P
Chiasm
Cochlea
Cornea
CorpusCallosum
Fornix
Fovea_rc
Gland_lacrimal
Gland_Pineal
Hippocampus
UPDATED
BPTM ATLAS
CONTOURING
2021-02-25
Hippocampus_A
Hippocampus_P
Hypothalamus
Lens
Macula_rc
MedullaOblongata
Midbrain
Optic_nerve
Optic_tract
Orbitofrontal
Pituitary
Pons
Retina
Skin
Spinal cord
Thalamus
Ventricles
VSCC

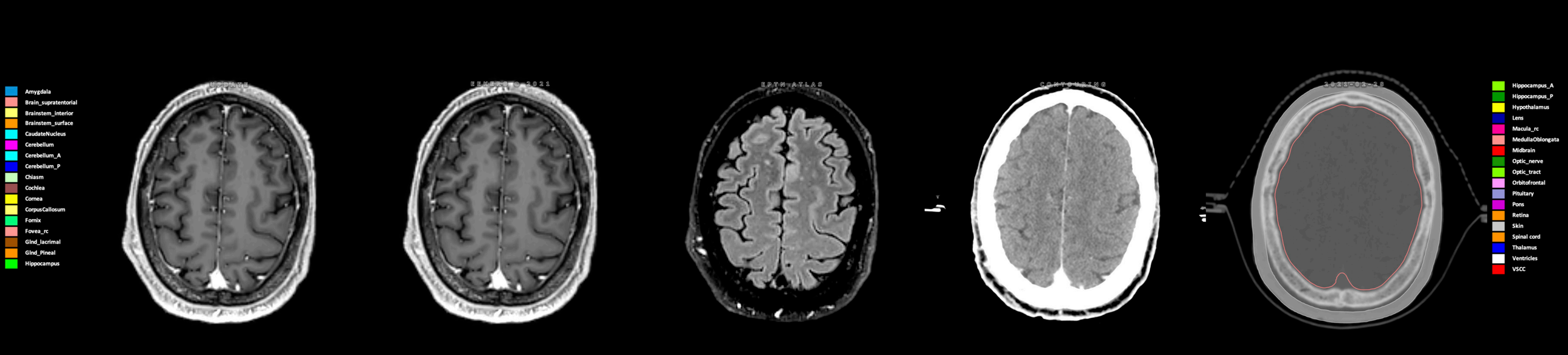

Amygdala
Brain_supratentorial
Brainstem_interior
Brainstem_surface
CaudateNucleus
Cerebellum
Cerebellum_A
Cerebellum_P
Chiasm
Cochlea
Cornea
CorpusCallosum
Fornix
Fovea_rc
Gland_lacrimal
Gland_Pineal
Hippocampus
Hippocampus_A
Hippocampus_P
Hypothalamus
Lens
Macula_rc
MedullaOblongata
Midbrain
Optic_nerve
Optic_tract
Orbitofrontal
Pituitary
Pons
Retina
Skin
Spinal cord
Thalamus
Ventricles
VSCC

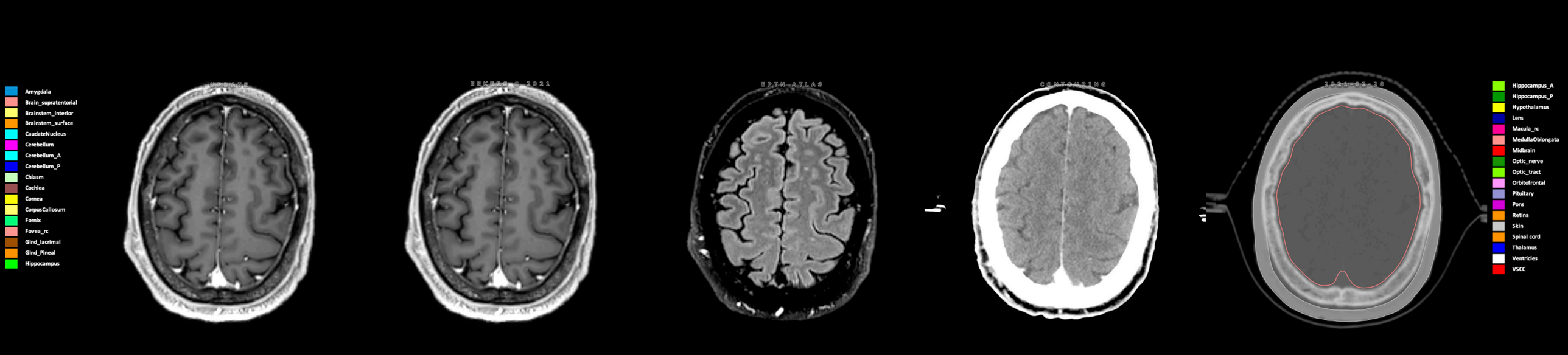

Amygdala
Brain_supratentorial
Brainstem_interior
Brainstem_surface
CaudateNucleus
Cerebellum
Cerebellum_A
Cerebellum_P
Chiasm
Cochlea
Cornea
CorpusCallosum
Fornix
Fovea_rc
Gland_lacrimal
Gland_Pineal
Hippocampus
Hippocampus_A
Hippocampus_P
Hypothalamus
Lens
Macula_rc
MedullaOblongata
Midbrain
Optic_nerve
Optic_tract
Orbitofrontal
Pituitary
Pons
Retina
Skin
Spinal cord
Thalamus
Ventricles
VSCC

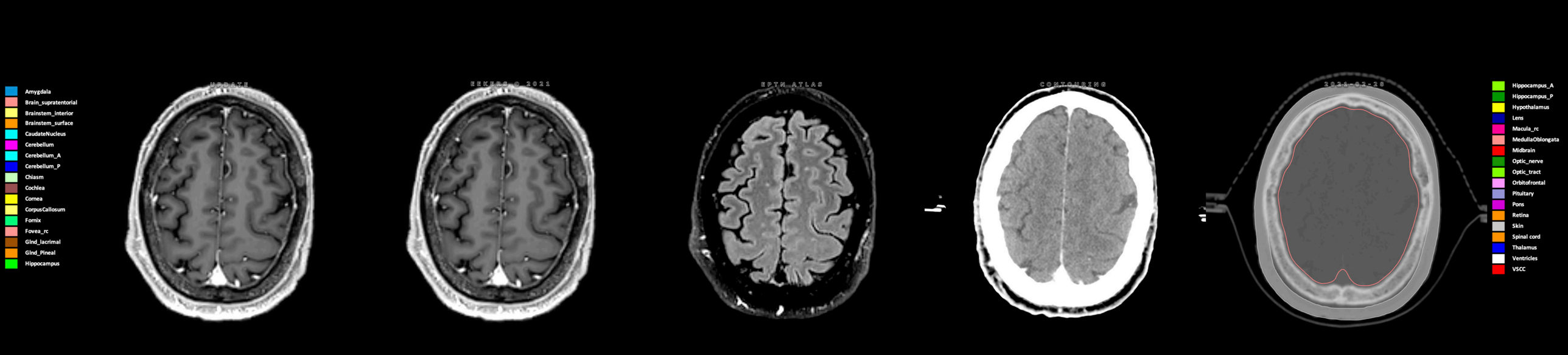

Amygdala
Brain_supratentorial
Brainstem_interior
Brainstem_surface
CaudateNucleus
Cerebellum
Cerebellum_A
Cerebellum_P
Chiasm
Cochlea
Cornea
CorpusCallosum
Fornix
Fovea_rc
Gland_lacrimal
Gland_Pineal
Hippocampus
Hippocampus_A
Hippocampus_P
Hypothalamus
Lens
Macula_rc
MedullaOblongata
Midbrain
Optic_nerve
Optic_tract
Orbitofrontal
Pituitary
Pons
Retina
Skin
Spinal cord
Thalamus
Ventricles
VSCC

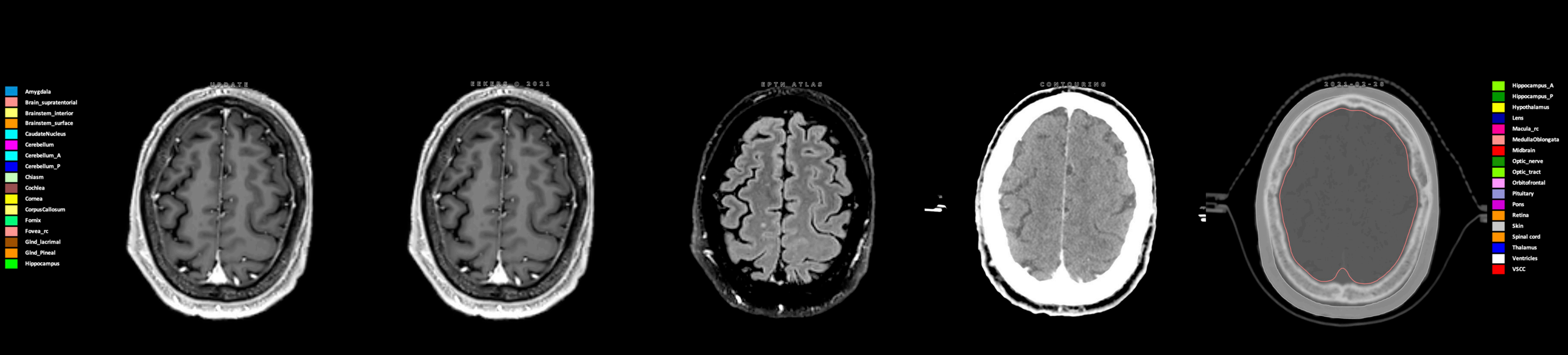

Amygdala
Brain_supratentorial
Brainstem_interior
Brainstem_surface
CaudateNucleus
Cerebellum
Cerebellum_A
Cerebellum_P
Chiasm
Cochlea
Cornea
CorpusCallosum
Fornix
Fovea_rc
Gland_lacrimal
Gland_Pineal
Hippocampus
Hippocampus_A
Hippocampus_P
Hypothalamus
Lens
Macula_rc
MedullaOblongata
Midbrain
Optic_nerve
Optic_tract
Orbitofrontal
Pituitary
Pons
Retina
Skin
Spinal cord
Thalamus
Ventricles
VSCC

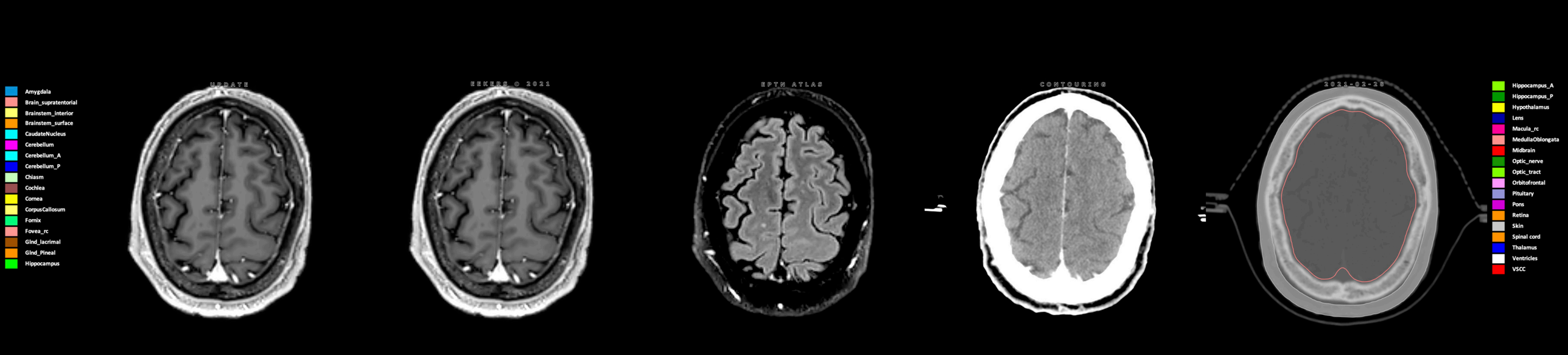

Amygdala
Brain_supratentorial
Brainstem_interior
Brainstem_surface
CaudateNucleus
Cerebellum
Cerebellum_A
Cerebellum_P
Chiasm
Cochlea
Cornea
CorpusCallosum
Fornix
Fovea_rc
Gland_lacrimal
Gland_Pineal
Hippocampus
Hippocampus_A
Hippocampus_P
Hypothalamus
Lens
Macula_rc
MedullaOblongata
Midbrain
Optic_nerve
Optic_tract
Orbitofrontal
Pituitary
Pons
Retina
Skin
Spinal cord
Thalamus
Ventricles
VSCC

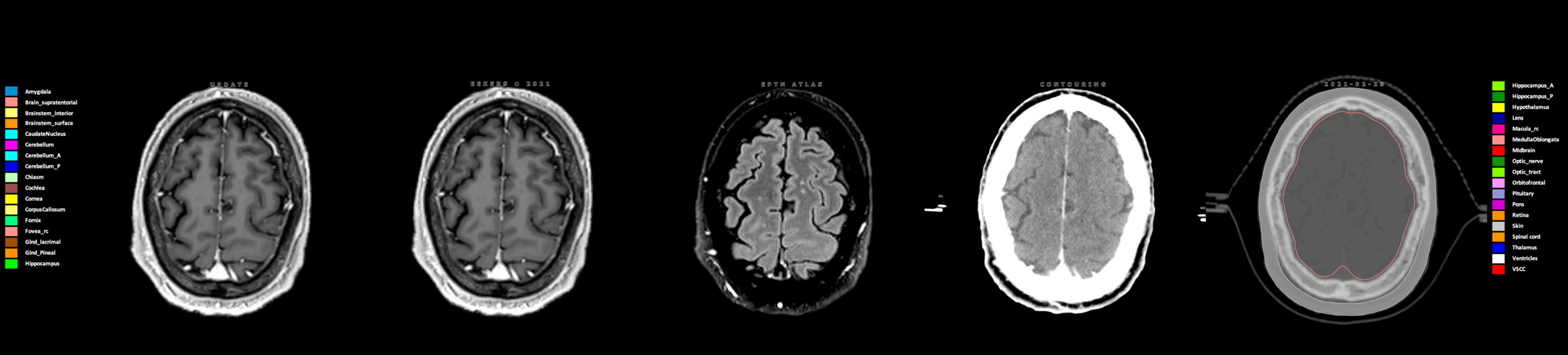

Amygdala
Brain_supratentorial
Brainstem_interior
Brainstem_surface
CaudateNucleus
Cerebellum
Cerebellum_A
Cerebellum_P
Chiasm
Cochlea
Cornea
CorpusCallosum
Fornix
Fovea_rc
Gland_lacrimal
Gland_Pineal
Hippocampus
UPDATE
EPVM ATLAS
CONTOURING
Hippocampus_A
Hippocampus_P
Hypothalamus
Lens
Macula_rc
MedullaOblongata
Midbrain
Optic_nerve
Optic_tract
Orbitofrontal
Pituitary
Pons
Retina
Skin
Spinal cord
Thalamus
Ventricles
VSCC

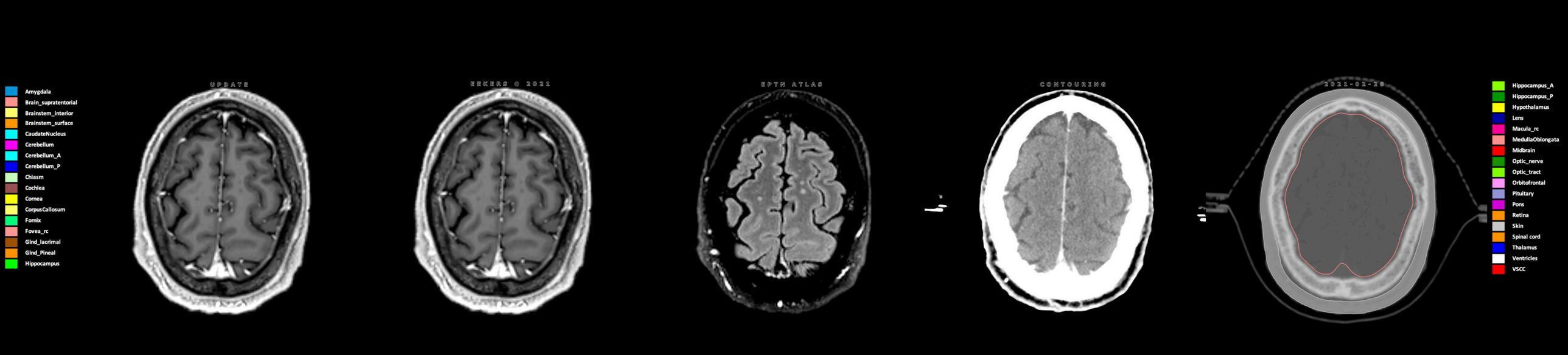

UPDATE
EKEKRSC 2021
EPTN ATLAS
CONTOURING
2021-03-25
Amygdala
Brain_supratentorial
Brainstem_interior
Brainstem_surface
CaudateNucleus
Cerebellum
Cerebellum_A
Cerebellum_P
Chiasm
Cochlea
Cornea
CorpusCallosum
Fornix
Fovea_rc
Glnd_lacrimal
Glnd_Pineal
Hippocampus
Hippocampus_A
Hippocampus_P
Hypothalamus
Lens
Macula_rc
MedullaOblongata
Midbrain
Optic_nerve
Optic_tract
Orbitofrontal
Pituitary
Pons
Retina
Skin
Spinal cord
Thalamus
Ventricles
VSCC

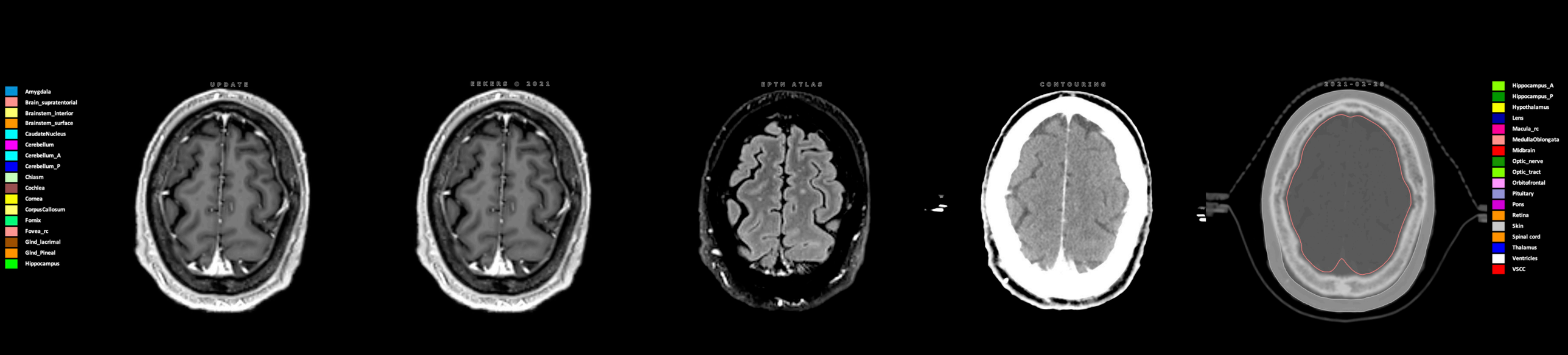

Amygdala
Brain_supratentorial
Brainstem_interior
Brainstem_surface
CaudateNucleus
Cerebellum
Cerebellum_A
Cerebellum_P
Chiasm
Cochlea
Cornea
CorpusCallosum
Fornix
Fovea_rc
Gland_lacrimal
Gland_Pineal
Hippocampus
UPDATE
EEKERS © 2021
EPTN ATLAS
CONTOURING
2021-02-25
Hippocampus_A
Hippocampus_P
Hypothalamus
Lens
Macula_rc
MedullaOblongata
Midbrain
Optic_nerve
Optic_tract
Orbitofrontal
Pituitary
Pons
Retina
Skin
Spinal cord
Thalamus
Ventricles
VSCC

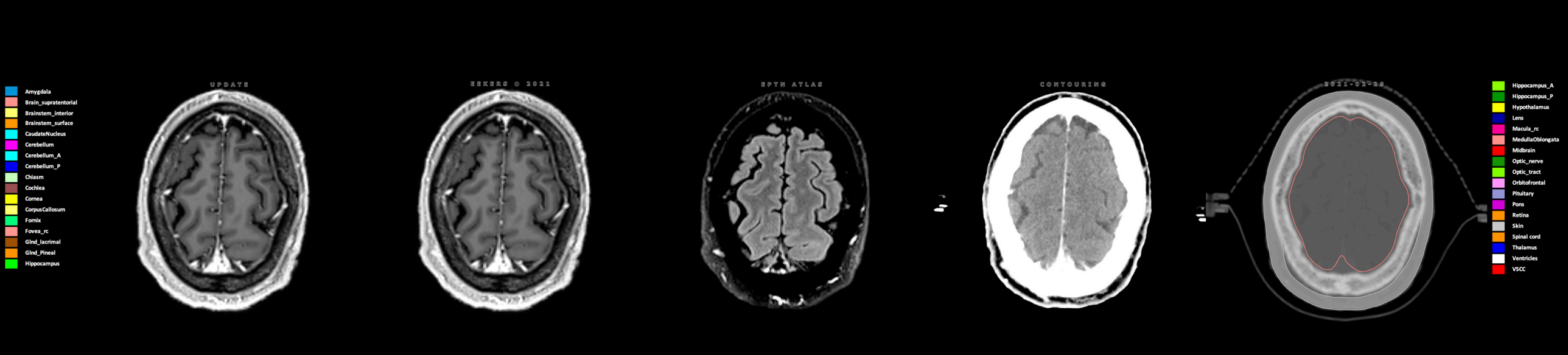

UPDATE
EEKERS © 2021
EPTN ATLAS
CONTOURING
2021-03-25
Amygdala
Brain_supratentorial
Brainstem_interior
Brainstem_surface
CaudateNucleus
Cerebellum
Cerebellum_A
Cerebellum_P
Chiasm
Cochlea
Cornea
CorpusCallosum
Fornix
Fovea_rc
Gland_lacrimal
Gland_Pineal
Hippocampus
Hippocampus_A
Hippocampus_P
Hypothalamus
Lens
Macula_rc
MedullaOblongata
Midbrain
Optic_nerve
Optic_tract
Orbitofrontal
Pituitary
Pons
Retina
Skin
Spinal cord
Thalamus
Ventricles
VSCC

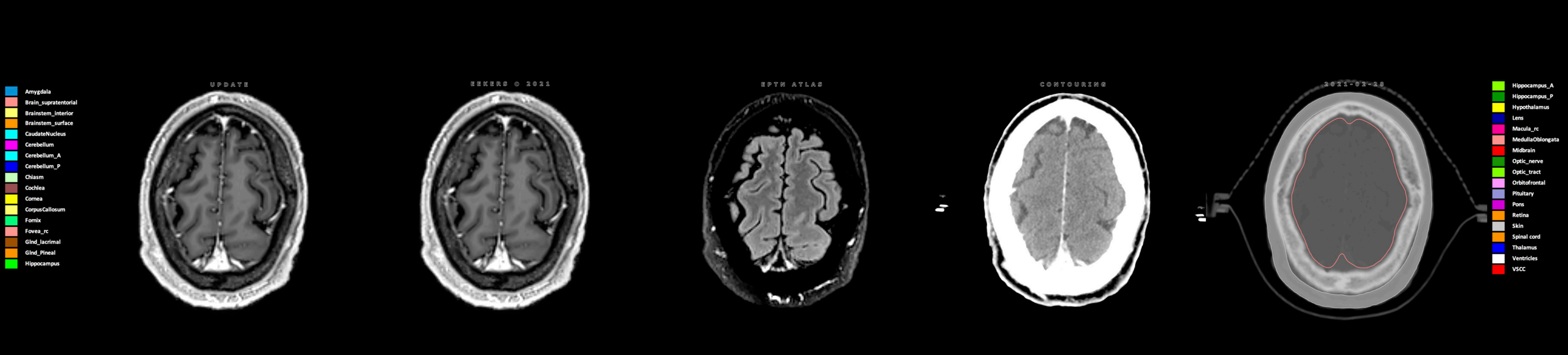

Amygdala
Brain_supratentorial
Brainstem_interior
Brainstem_surface
CaudateNucleus
Cerebellum
Cerebellum_A
Cerebellum_P
Chiasm
Cochlea
Cornea
CorpusCallosum
Fornix
Fovea_rc
Gland_lacrimal
Gland_Pineal
Hippocampus
UPDATE
EEKERS © 2021
EPTN ATLAS
CONTOURING
2021-02-25
Hippocampus_A
Hippocampus_P
Hypothalamus
Lens
Macula_rc
MedullaOblongata
Midbrain
Optic_nerve
Optic_tract
Orbitofrontal
Pituitary
Pons
Retina
Skin
Spinal cord
Thalamus
Ventricles
VSCC

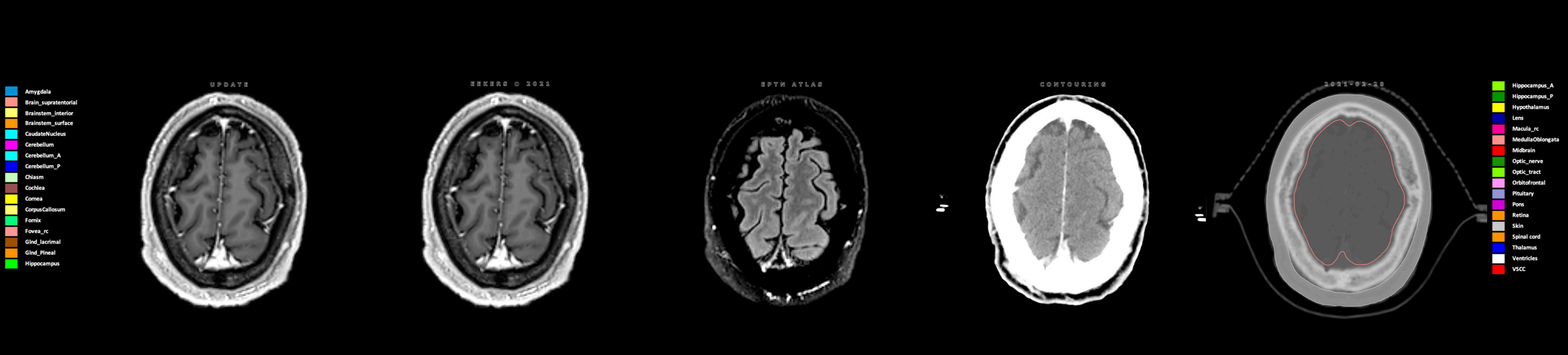

Amygdala
Brain_supratentorial
Brainstem_interior
Brainstem_surface
CaudateNucleus
Cerebellum
Cerebellum_A
Cerebellum_P
Chiasm
Cochlea
Cornea
CorpusCallosum
Fornix
Fovea_rc
Gland_lacrimal
Gland_Pineal
Hippocampus
UPDATE
EEKERS © 2021
EPTN ATLAS
CONTOURING
2021-02-25
Hippocampus_A
Hippocampus_P
Hypothalamus
Lens
Macula_rc
MedullaOblongata
Midbrain
Optic_nerve
Optic_tract
Orbitofrontal
Pituitary
Pons
Retina
Skin
Spinal cord
Thalamus
Ventricles
VSCC

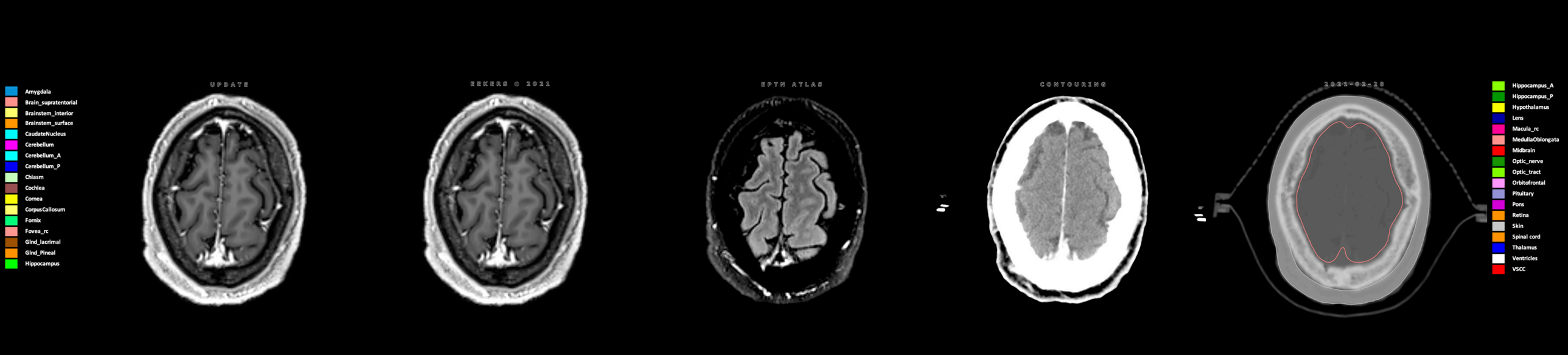

Amygdala
Brain_supratentorial
Brainstem_interior
Brainstem_surface
CaudateNucleus
Cerebellum
Cerebellum_A
Cerebellum_P
Chiasm
Cochlea
Cornea
CorpusCallosum
Fornix
Fovea_rc
Gland_lacrimal
Gland_Pineal
Hippocampus
UPDATE
EEKERS © 2021
EPTN ATLAS
CONTOURING
2021-02-26
Hippocampus_A
Hippocampus_P
Hypothalamus
Lens
Macula_rc
MedullaOblongata
Midbrain
Optic_nerve
Optic_tract
Orbitofrontal
Pituitary
Pons
Retina
Skin
Spinal cord
Thalamus
Ventricles
VSCC

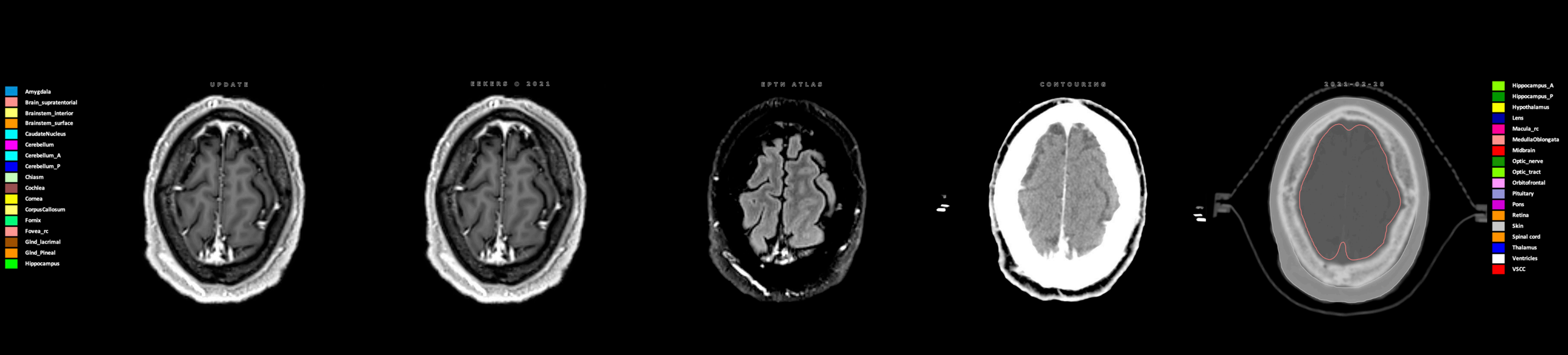

Amygdala
Brain_supratentorial
Brainstem_interior
Brainstem_surface
CaudateNucleus
Cerebellum
Cerebellum_A
Cerebellum_P
Chiasm
Cochlea
Cornea
CorpusCallosum
Fornix
Fovea_rc
Gland_lacrimal
Gland_Pineal
Hippocampus
UPDATE
EEKERS © 2021
EPTN ATLAS
CONTOURING
2021-02-26
Hippocampus_A
Hippocampus_P
Hypothalamus
Lens
Macula_rc
MedullaOblongata
Midbrain
Optic_nerve
Optic_tract
Orbitofrontal
Pituitary
Pons
Retina
Skin
Spinal cord
Thalamus
Ventricles
VSCC

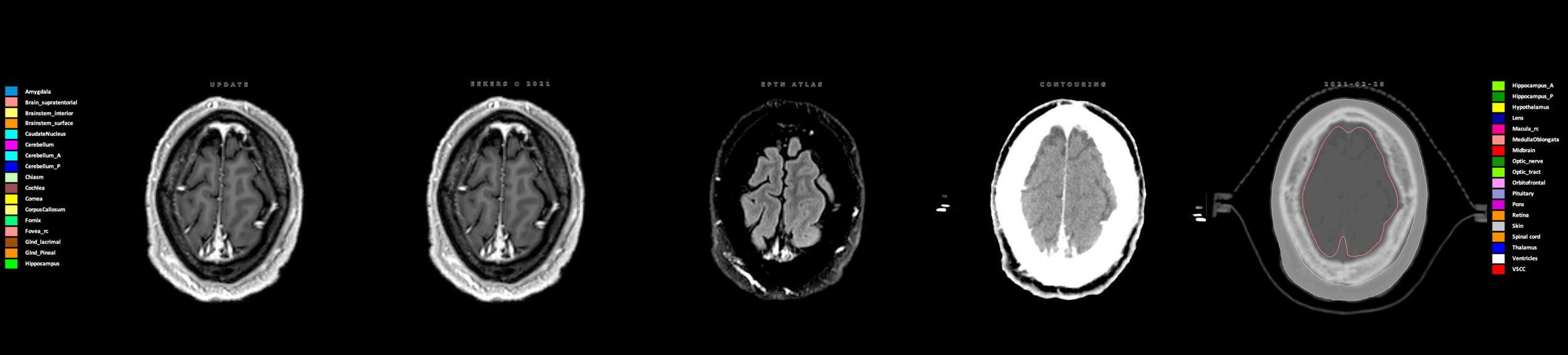

Amygdala
Brain_supratentorial
Brainstem_interior
Brainstem_surface
CaudateNucleus
Cerebellum
Cerebellum_A
Cerebellum_P
Chiasm
Cochlea
Cornea
CorpusCallosum
Fornix
Fovea_rc
Gland_lacrimal
Gland_Pineal
Hippocampus
UPDATE
EEKERS © 2021
EPTH ATLAS
CONTOURING
2021-02-25
Hippocampus_A
Hippocampus_P
Hypothalamus
Lens
Macula_rc
MedullaOblongata
Midbrain
Optic_nerve
Optic_tract
Orbitofrontal
Pituitary
Pons
Retina
Skin
Spinal cord
Thalamus
Ventricles
VSCC


Amygdala
Brain_supratentorial
Brainstem_interior
Brainstem_surface
CaudateNucleus
Cerebellum
Cerebellum_A
Cerebellum_P
Chiasm
Cochlea
Cornea
CorpusCallosum
Fornix
Fovea_rc
Gland_lacrimal
Gland_Pineal
Hippocampus
UPDATE
EEKERS © 2021
EPTH ATLAS
CONTOURING
2021-02-25
Hippocampus_A
Hippocampus_P
Hypothalamus
Lens
Macula_rc
MedullaOblongata
Midbrain
Optic_nerve
Optic_tract
Orbitofrontal
Pituitary
Pons
Retina
Skin
Spinal cord
Thalamus
Ventricles
VSCC

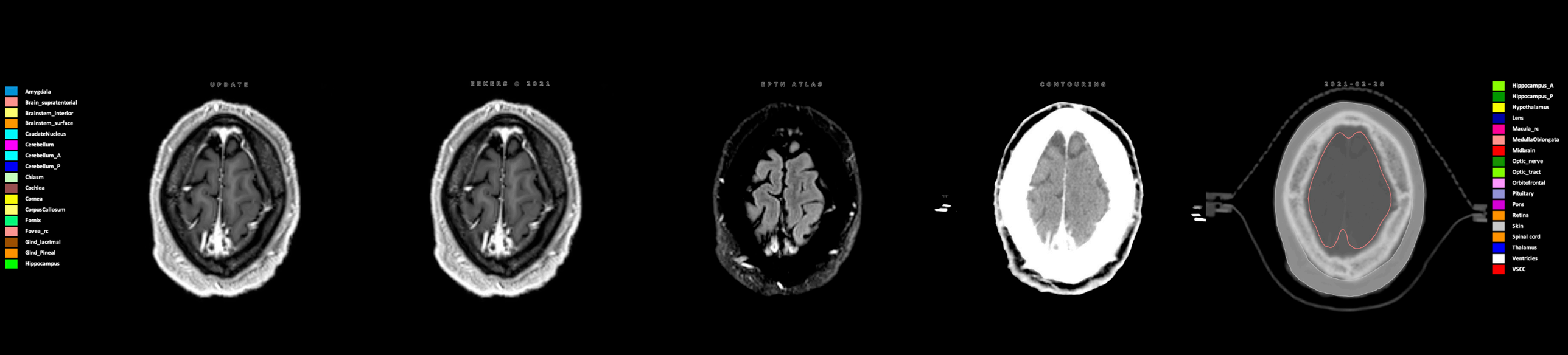

Amygdala
Brain_supratentorial
Brainstem_interior
Brainstem_surface
CaudateNucleus
Cerebellum
Cerebellum_A
Cerebellum_P
Chiasm
Cochlea
Cornea
CorpusCallosum
Fornix
Fovea_rc
Gland_lacrimal
Gland_Pineal
Hippocampus
UPDATE
EEKERS © 2021
EPTN ATLAS
CONTOURING
2021-02-25
Hippocampus_A
Hippocampus_P
Hypothalamus
Lens
Macula_rc
MedullaOblongata
Midbrain
Optic_nerve
Optic_tract
Orbitofrontal
Pituitary
Pons
Retina
Skin
Spinal cord
Thalamus
Ventricles
VSCC


Amygdala
Brain_supratentorial
Brainstem_interior
Brainstem_surface
CaudateNucleus
Cerebellum
Cerebellum_A
Cerebellum_P
Chiasm
Cochlea
Cornea
CorpusCallosum
Fornix
Fovea_rc
Gland_lacrimal
Gland_Pineal
Hippocampus
UPDATE
EEKERS © 2021
EPTH ATLAS
CONTOURING
2021-02-25
Hippocampus_A
Hippocampus_P
Hypothalamus
Lens
Macula_rc
MedullaOblongata
Midbrain
Optic_nerve
Optic_tract
Orbitofrontal
Pituitary
Pons
Retina
Skin
Spinal cord
Thalamus
Ventricles
VSCC


Amygdala
Brain_supratentorial
Brainstem_interior
Brainstem_surface
CaudateNucleus
Cerebellum
Cerebellum_A
Cerebellum_P
Chiasm
Cochlea
Cornea
CorpusCallosum
Fornix
Fovea_rc
Gland_lacrimal
Gland_Pineal
Hippocampus
UPDATE
EEKERS © 2021
EPTH ATLAS
CONTOURING
2021-02-25
Hippocampus_A
Hippocampus_P
Hypothalamus
Lens
Macula_rc
MedullaOblongata
Midbrain
Optic_nerve
Optic_tract
Orbitofrontal
Pituitary
Pons
Retina
Skin
Spinal cord
Thalamus
Ventricles
VSCC


Amygdala
Brain_supratentorial
Brainstem_interior
Brainstem_surface
CaudateNucleus
Cerebellum
Cerebellum_A
Cerebellum_P
Chiasm
Cochlea
Cornea
CorpusCallosum
Fornix
Fovea_rc
Gland_lacrimal
Gland_Pineal
Hippocampus
UPDATE
EEKERS © 2021
EPTH ATLAS
CONTOURING
2021-02-25
Hippocampus_A
Hippocampus_P
Hypothalamus
Lens
Macula_rc
MedullaOblongata
Midbrain
Optic_nerve
Optic_tract
Orbitofrontal
Pituitary
Pons
Retina
Skin
Spinal cord
Thalamus
Ventricles
VSCC


Amygdala
Brain_supratentorial
Brainstem_interior
Brainstem_surface
CaudateNucleus
Cerebellum
Cerebellum_A
Cerebellum_P
Chiasm
Cochlea
Cornea
CorpusCallosum
Fornix
Fovea_rc
Gland_lacrimal
Gland_Pineal
Hippocampus
UPDATE
EEKERS © 2021
EPTH ATLAS
CONTOURING
2021-02-25
Hippocampus_A
Hippocampus_P
Hypothalamus
Lens
Macula_rc
MedullaOblongata
Midbrain
Optic_nerve
Optic_tract
Orbitofrontal
Pituitary
Pons
Retina
Skin
Spinal cord
Thalamus
Ventricles
VSCC


Amygdala
Brain_supratentorial
Brainstem_interior
Brainstem_surface
CaudateNucleus
Cerebellum
Cerebellum_A
Cerebellum_P
Chiasm
Cochlea
Cornea
CorpusCallosum
Fornix
Fovea_rc
Gland_lacrimal
Gland_Pineal
Hippocampus
UPDATE
EEKERS © 2021
EPTN ATLAS
CONTOURING
2021-02-25
Hippocampus_A
Hippocampus_P
Hypothalamus
Lens
Macula_rc
MedullaOblongata
Midbrain
Optic_nerve
Optic_tract
Orbitofrontal
Pituitary
Pons
Retina
Skin
Spinal cord
Thalamus
Ventricles
VSCC


Amygdala
Brain_supratentorial
Brainstem_interior
Brainstem_surface
CaudateNucleus
Cerebellum
Cerebellum_A
Cerebellum_P
Chiasm
Cochlea
Cornea
CorpusCallosum
Fornix
Fovea_rc
Gland_lacrimal
Gland_Pineal
Hippocampus
UPDATE
EEKERS © 2021
EPTH ATLAS
CONTOURING
2021-02-28
Hippocampus_A
Hippocampus_P
Hypothalamus
Lens
Macula_rc
MedullaOblongata
Midbrain
Optic_nerve
Optic_tract
Orbitofrontal
Pituitary
Pons
Retina
Skin
Spinal cord
Thalamus
Ventricles
VSCC


Amygdala
Brain_supratentorial
Brainstem_interior
Brainstem_surface
CaudateNucleus
Cerebellum
Cerebellum_A
Cerebellum_P
Chiasm
Cochlea
Cornea
CorpusCallosum
Fornix
Fovea_rc
Gland_lacrimal
Gland_Pineal
Hippocampus
UPDATE
EEKERS © 2021
EPTH ATLAS
CONTOURING
2021-02-28
Hippocampus_A
Hippocampus_P
Hypothalamus
Lens
Macula_rc
MedullaOblongata
Midbrain
Optic_nerve
Optic_tract
Orbitofrontal
Pituitary
Pons
Retina
Skin
Spinal cord
Thalamus
Ventricles
VSCC


Amygdala
Brain_supratentorial
Brainstem_interior
Brainstem_surface
CaudateNucleus
Cerebellum
Cerebellum_A
Cerebellum_P
Chiasm
Cochlea
Cornea
CorpusCallosum
Fornix
Fovea_rc
Gland_lacrimal
Gland_Pineal
Hippocampus
UPDATE
EEKERS © 2021
EPTH ATLAS
CONTOURING
2021-02-28
Hippocampus_A
Hippocampus_P
Hypothalamus
Lens
Macula_rc
MedullaOblongata
Midbrain
Optic_nerve
Optic_tract
Orbitofrontal
Pituitary
Pons
Retina
Skin
Spinal cord
Thalamus
Ventricles
VSCC


Amygdala
Brain_supratentorial
Brainstem_interior
Brainstem_surface
CaudateNucleus
Cerebellum
Cerebellum_A
Cerebellum_P
Chiasm
Cochlea
Cornea
CorpusCallosum
Fornix
Fovea_rc
Gland_lacrimal
Gland_Pineal
Hippocampus
UPDATE
EEKERS © 2021
EPTH ATLAS
CONTOURING
2021-02-28
Hippocampus_A
Hippocampus_P
Hypothalamus
Lens
Macula_rc
MedullaOblongata
Midbrain
Optic_nerve
Optic_tract
Orbitofrontal
Pituitary
Pons
Retina
Skin
Spinal cord
Thalamus
Ventricles
VSCC


UPDATE
EEKERS © 2021
EPTN ATLAS
CONTOURING
2021-02-28
Amygdala
Brain_supratentorial
Brainstem_interior
Brainstem_surface
CaudateNucleus
Cerebellum
Cerebellum_A
Cerebellum_P
Chiasm
Cochlea
Cornea
CorpusCallosum
Fornix
Fovea_rc
Gland_lacrimal
Gland_Pineal
Hippocampus
Hippocampus_A
Hippocampus_P
Hypothalamus
Lens
Macula_rc
MedullaOblongata
Midbrain
Optic_nerve
Optic_tract
Orbitofrontal
Pituitary
Pons
Retina
Skin
Spinal cord
Thalamus
Ventricles
VSCC


UPDATE
EEKERS © 2021
EPTH ATLAS
CONTOURING
2021-02-28
Amygdala
Brain_supratentorial
Brainstem_interior
Brainstem_surface
CaudateNucleus
Cerebellum
Cerebellum_A
Cerebellum_P
Chiasm
Cochlea
Cornea
CorpusCallosum
Fornix
Fovea_rc
Gland_lacrimal
Gland_Pineal
Hippocampus
Hippocampus_A
Hippocampus_P
Hypothalamus
Lens
Macula_rc
MedullaOblongata
Midbrain
Optic_nerve
Optic_tract
Orbitofrontal
Pituitary
Pons
Retina
Skin
Spinal cord
Thalamus
Ventricles
VSCC


Amygdala
Brain_supratentorial
Brainstem_interior
Brainstem_surface
CaudateNucleus
Cerebellum
Cerebellum_A
Cerebellum_P
Chiasm
Cochlea
Cornea
CorpusCallosum
Fornix
Fovea_rc
Gland_lacrimal
Gland_Pineal
Hippocampus
UPDATE
EEKERS © 2021
EPTH ATLAS
CONTOURING
2021-02-28
Hippocampus_A
Hippocampus_P
Hypothalamus
Lens
Macula_rc
MedullaOblongata
Midbrain
Optic_nerve
Optic_tract
Orbitofrontal
Pituitary
Pons
Retina
Skin
Spinal cord
Thalamus
Ventricles
VSCC


UPDATE
EEKERS © 2021
EPTH ATLAS
CONTOURING
2021-02-28
Amygdala
Brain_supratentorial
Brainstem_interior
Brainstem_surface
CaudateNucleus
Cerebellum
Cerebellum_A
Cerebellum_P
Chiasm
Cochlea
Cornea
CorpusCallosum
Fornix
Fovea_rc
Glnd_lacrimal
Glnd_Pineal
Hippocampus
Hippocampus_A
Hippocampus_P
Hypothalamus
Lens
Macula_rc
MedullaOblongata
Midbrain
Optic_nerve
Optic_tract
Orbitofrontal
Pituitary
Pons
Retina
Skin
Spinal cord
Thalamus
Ventricles
VSCC