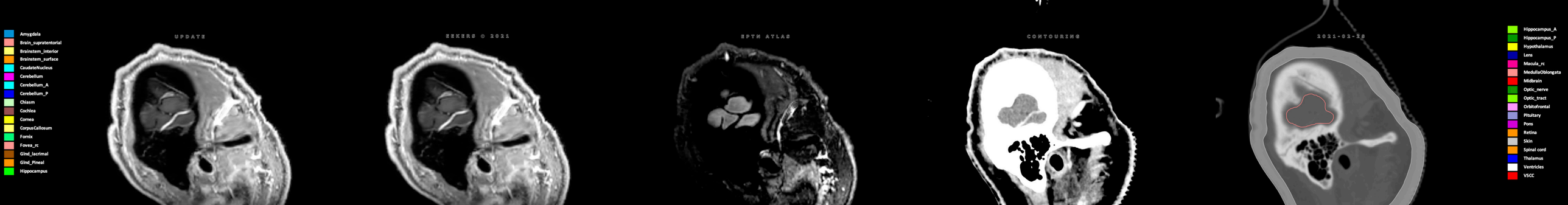
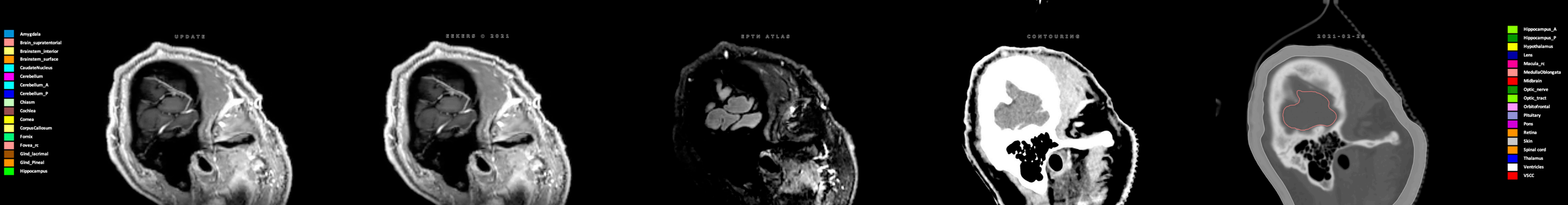
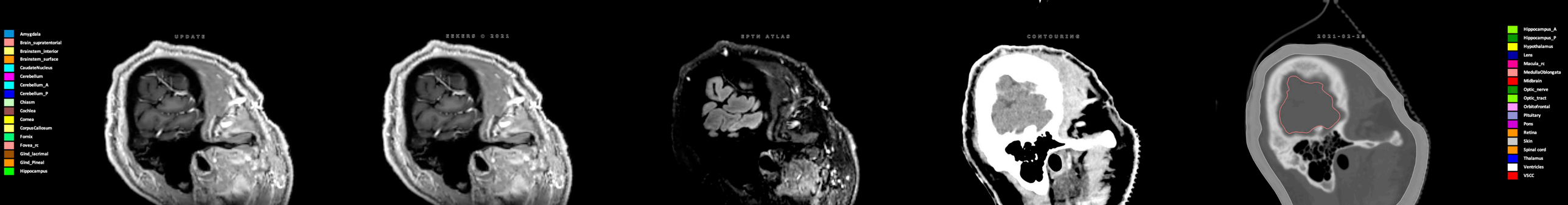
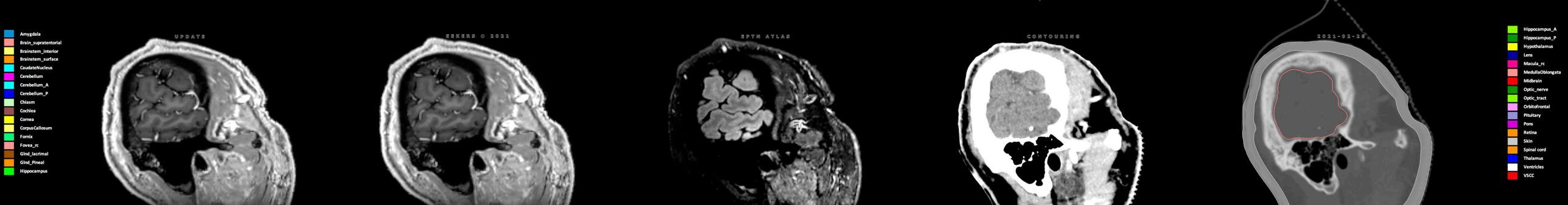

Amygdala
Brain_supratentorial
Brainstem_interior
Brainstem_surface
CaudateNucleus
Cerebellum
Cerebellum_A
Cerebellum_P
Chiasm
Cochlea
Cornea
CorpusCallosum
Fornix
Fovea_rc
Gland_lacrimal
Gland_Pineal
Hippocampus
UPDATE
HEKERS © 2021
EPTH ATLAS
CONTOURING
2021-02-26
Hippocampus_A
Hippocampus_P
Hypothalamus
Lens
Macula_rc
MedullaOblongata
Midbrain
Optic_nerve
Optic_tract
Orbitofrontal
Pituitary
Pons
Retina
Skin
Spinal cord
Thalamus
Ventricles
VSCC

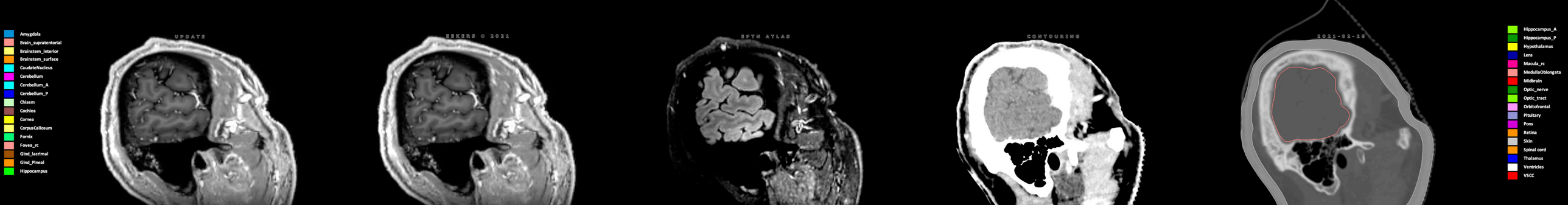

Amygdala
Brain_supratentorial
Brainstem_interior
Brainstem_surface
CaudateNucleus
Cerebellum
Cerebellum_A
Cerebellum_P
Chiasm
Cochlea
Cornea
CorpusCallosum
Fornix
Fovea_rc
Gland_lacrimal
Gland_Pineal
Hippocampus
UPDATE
HEKERS © 2021
EPTN ATLAS
CONTOURING
2021-02-28
Hippocampus_A
Hippocampus_P
Hypothalamus
Lens
Macula_rc
MedullaOblongata
Midbrain
Optic_nerve
Optic_tract
Orbitofrontal
Pituitary
Pons
Retina
Skin
Spinal cord
Thalamus
Ventricles
VSCC

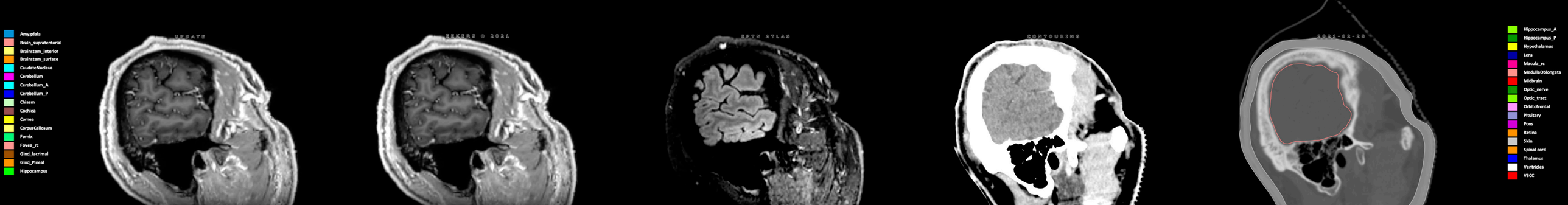

Amygdala
Brain_supratentorial
Brainstem_interior
Brainstem_surface
CaudateNucleus
Cerebellum
Cerebellum_A
Cerebellum_P
Chiasm
Cochlea
Cornea
CorpusCallosum
Fornix
Fovea_rc
Gland_lacrimal
Gland_Pineal
Hippocampus
UPDATE
HEKERS © 2021
EPTH ATLAS
CONTOURING
2021-02-26
Hippocampus_A
Hippocampus_P
Hypothalamus
Lens
Macula_rc
MedullaOblongata
Midbrain
Optic_nerve
Optic_tract
Orbitofrontal
Pituitary
Pons
Retina
Skin
Spinal cord
Thalamus
Ventricles
VSCC

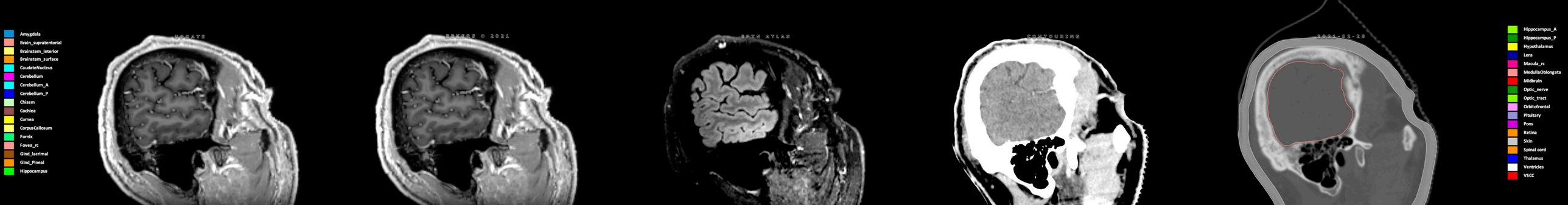

Amygdala
Brain_supratentorial
Brainstem_interior
Brainstem_surface
CaudateNucleus
Cerebellum
Cerebellum_A
Cerebellum_P
Chiasm
Cochlea
Cornea
CorpusCallosum
Fornix
Fovea_rc
Gland_lacrimal
Gland_Pineal
Hippocampus
UPDATE
EKKERS © 2021
EPTN ATLAS
CONTOURING
2021-02-26
Hippocampus_A
Hippocampus_P
Hypothalamus
Lens
Macula_rc
MedullaOblongata
Midbrain
Optic_nerve
Optic_tract
Orbitofrontal
Pituitary
Pons
Retina
Skin
Spinal cord
Thalamus
Ventricles
VSCC

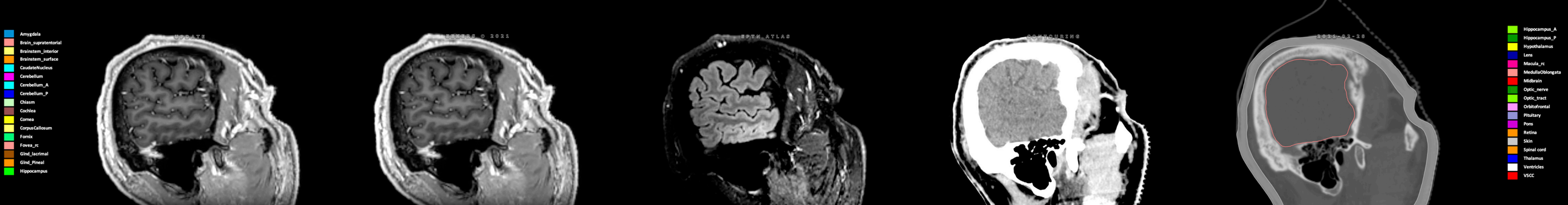

Amygdala
Brain_supratentorial
Brainstem_interior
Brainstem_surface
CaudateNucleus
Cerebellum
Cerebellum_A
Cerebellum_P
Chiasm
Cochlea
Cornea
CorpusCallosum
Fornix
Fovea_rc
Gland_lacrimal
Gland_Pineal
Hippocampus
UPDATE
HEKERS © 2021
EPTN ATLAS
CONTOURING
2021-02-28
Hippocampus_A
Hippocampus_P
Hypothalamus
Lens
Macula_rc
MedullaOblongata
Midbrain
Optic_nerve
Optic_tract
Orbitofrontal
Pituitary
Pons
Retina
Skin
Spinal cord
Thalamus
Ventricles
VSCC

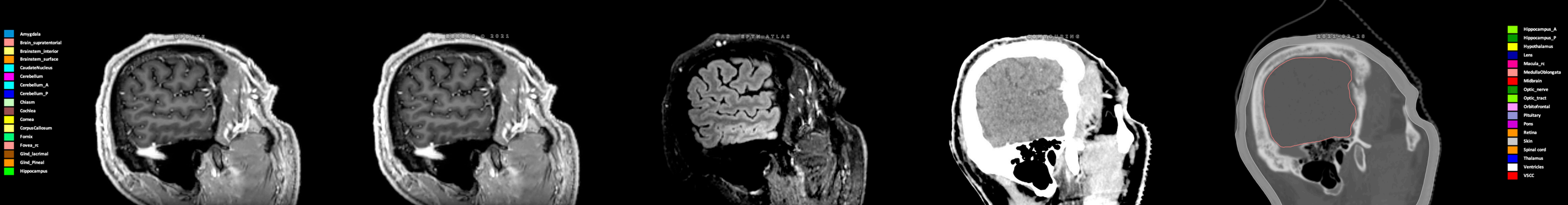

Amygdala
Brain_supratentorial
Brainstem_interior
Brainstem_surface
CaudateNucleus
Cerebellum
Cerebellum_A
Cerebellum_P
Chiasm
Cochlea
Cornea
CorpusCallosum
Fornix
Fovea_rc
Gland_lacrimal
Gland_Pineal
Hippocampus
UPDATE
SEKERS © 2021
EPTN ATLAS
CONTOURING
2021-02-25
Hippocampus_A
Hippocampus_P
Hypothalamus
Lens
Macula_rc
MedullaOblongata
Midbrain
Optic_nerve
Optic_tract
Orbitofrontal
Pituitary
Pons
Retina
Skin
Spinal cord
Thalamus
Ventricles
VSCC

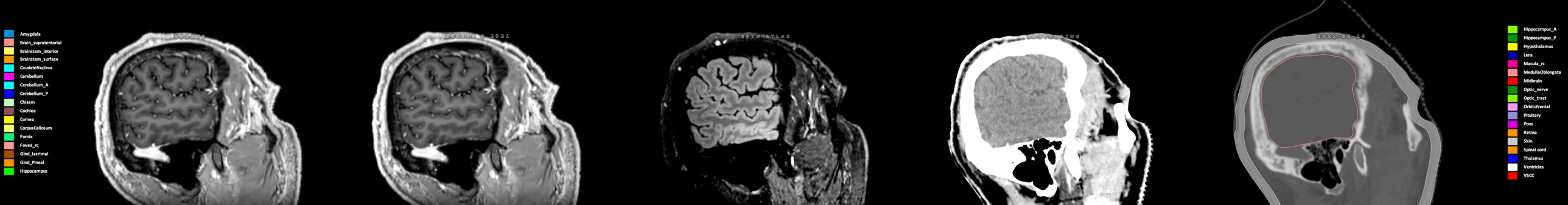

Amygdala
Brain_supratentorial
Brainstem_interior
Brainstem_surface
CaudateNucleus
Cerebellum
Cerebellum_A
Cerebellum_P
Chiasm
Cochlea
Cornea
CorpusCallosum
Fornix
Fovea_rc
Gland_lacrimal
Gland_Pineal
Hippocampus
UPDATE
REKERS © 2021
EPTH ATLAS
CONTOURING
2021-02-28
Hippocampus_A
Hippocampus_P
Hypothalamus
Lens
Macula_rc
MedullaOblongata
Midbrain
Optic_nerve
Optic_tract
Orbitofrontal
Pituitary
Pons
Retina
Skin
Spinal cord
Thalamus
Ventricles
VSCC

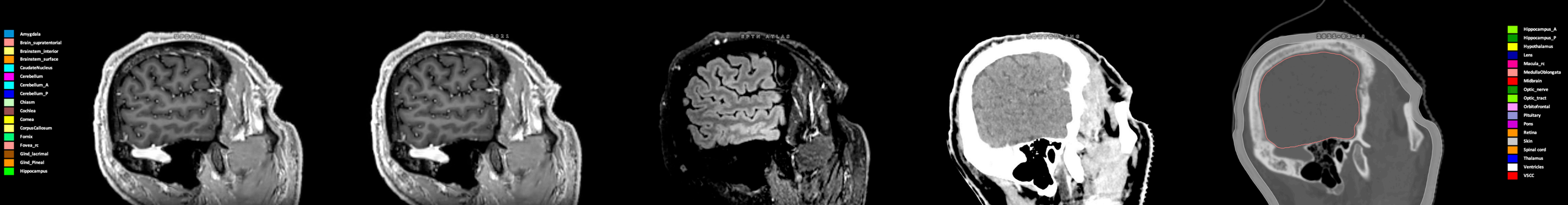

Amygdala
Brain_supratentorial
Brainstem_interior
Brainstem_surface
CaudateNucleus
Cerebellum
Cerebellum_A
Cerebellum_P
Chiasm
Cochlea
Cornea
CorpusCallosum
Fornix
Fovea_rc
Gland_lacrimal
Gland_Pineal
Hippocampus
UPDATE
BEKKERS © 2021
EPTN ATLAS
CONTOURING
2021-02-28
Hippocampus_A
Hippocampus_P
Hypothalamus
Lens
Macula_rc
MedullaOblongata
Midbrain
Optic_nerve
Optic_tract
Orbitofrontal
Pituitary
Pons
Retina
Skin
Spinal cord
Thalamus
Ventricles
VSCC

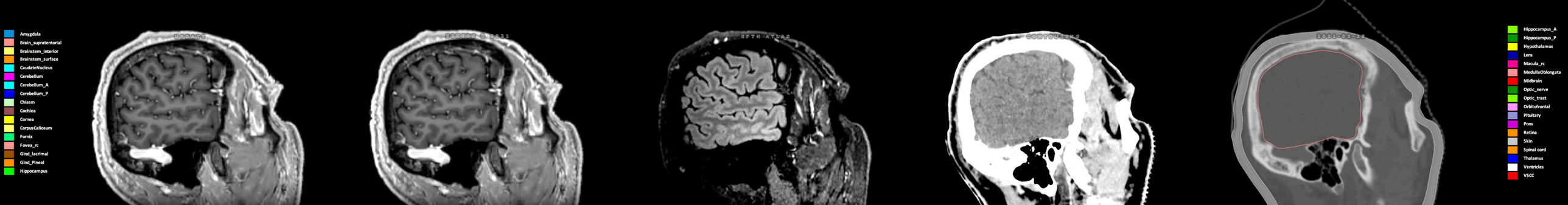

Amygdala
Brain_supratentorial
Brainstem_interior
Brainstem_surface
CaudateNucleus
Cerebellum
Cerebellum_A
Cerebellum_P
Chiasm
Cochlea
Cornea
CorpusCallosum
Fornix
Fovea_rc
Gland_lacrimal
Gland_Pineal
Hippocampus
UPDATE
BRAINS © 2021
EPTN ATLAS
CONTOURING
2021-02-28
Hippocampus_A
Hippocampus_P
Hypothalamus
Lens
Macula_rc
MedullaOblongata
Midbrain
Optic_nerve
Optic_tract
Orbitofrontal
Pituitary
Pons
Retina
Skin
Spinal cord
Thalamus
Ventricles
VSCC

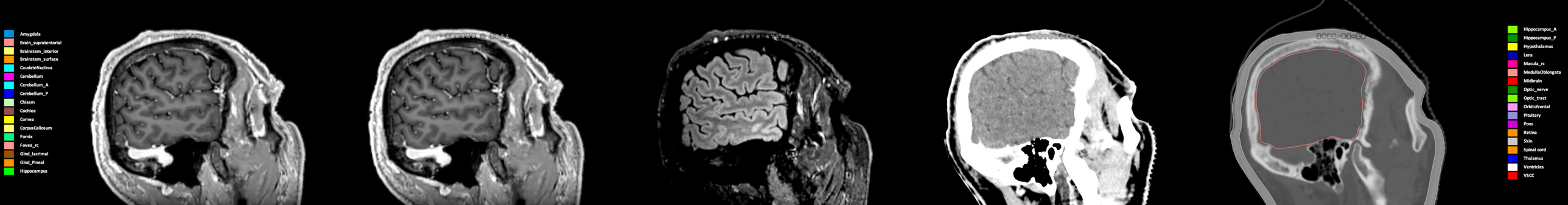

UPDATE
MRHEAD © 2021
SPTH ATLAS
CONTOURING
2021-02-28
Amygdala
Brain_supratentorial
Brainstem_interior
Brainstem_surface
CaudateNucleus
Cerebellum
Cerebellum_A
Cerebellum_P
Chiasm
Cochlea
Cornea
CorpusCallosum
Fornix
Fovea_rc
Glnd_lacrimal
Glnd_Pineal
Hippocampus
Hippocampus_A
Hippocampus_P
Hypothalamus
Lens
Macula_rc
MedullaOblongata
Midbrain
Optic_nerve
Optic_tract
Orbitofrontal
Pituitary
Pons
Retina
Skin
Spinal cord
Thalamus
Ventricles
VSCC

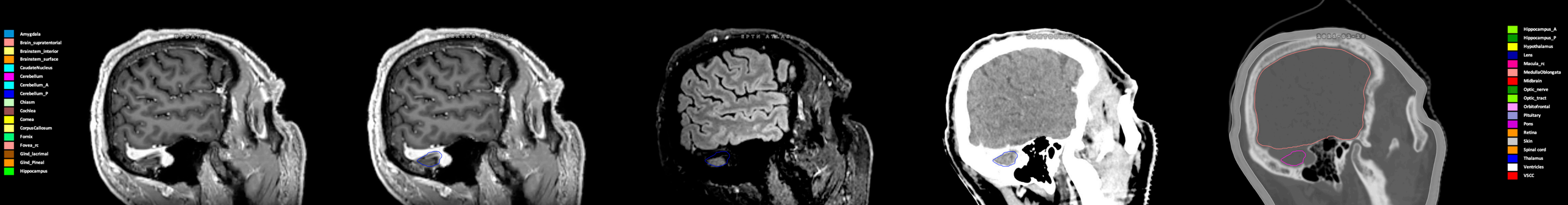

Amygdala
Brain_supratentorial
Brainstem_interior
Brainstem_surface
CaudateNucleus
Cerebellum
Cerebellum_A
Cerebellum_P
Chiasm
Cochlea
Cornea
CorpusCallosum
Fornix
Fovea_rc
Gland_lacrimal
Gland_Pineal
Hippocampus
Hippocampus_A
Hippocampus_P
Hypothalamus
Lens
Macula_rc
MedullaOblongata
Midbrain
Optic_nerve
Optic_tract
Orbitofrontal
Pituitary
Pons
Retina
Skin
Spinal cord
Thalamus
Ventricles
VSCC

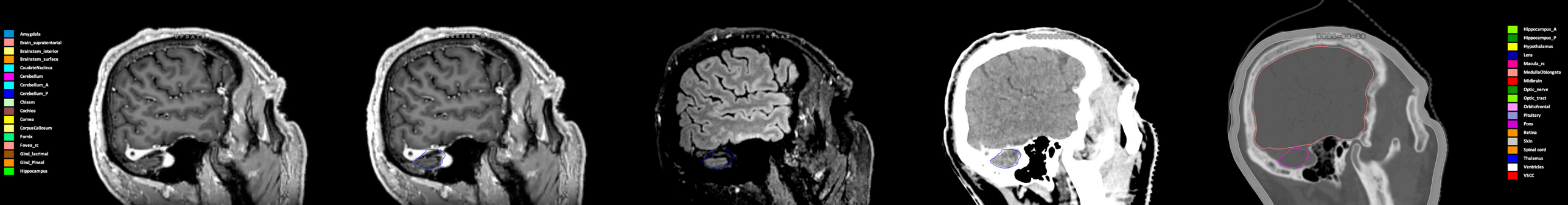

Amygdala
Brain_supratentorial
Brainstem_interior
Brainstem_surface
CaudateNucleus
Cerebellum
Cerebellum_A
Cerebellum_P
Chiasm
Cochlea
Cornea
CorpusCallosum
Fornix
Fovea_rc
Gland_lacrimal
Gland_Pineal
Hippocampus
Hippocampus_A
Hippocampus_P
Hypothalamus
Lens
Macula_rc
MedullaOblongata
Midbrain
Optic_nerve
Optic_tract
Orbitofrontal
Pituitary
Pons
Retina
Skin
Spinal cord
Thalamus
Ventricles
VSCC

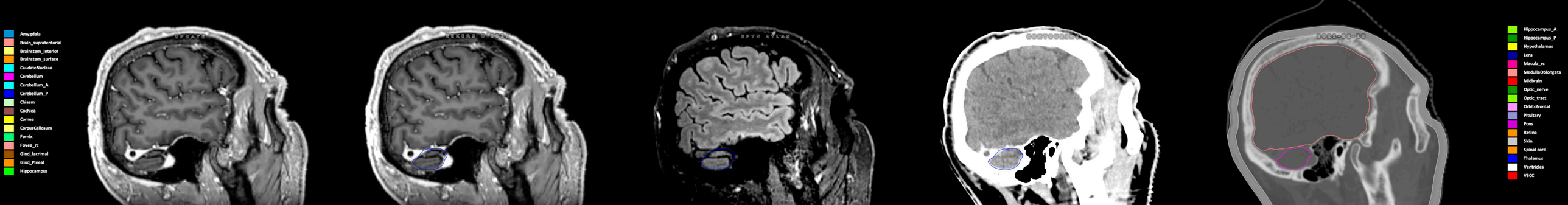

Amygdala
Brain_supratentorial
Brainstem_interior
Brainstem_surface
CaudateNucleus
Cerebellum
Cerebellum_A
Cerebellum_P
Chiasm
Cochlea
Cornea
CorpusCallosum
Fornix
Fovea_rc
Gland_lacrimal
Gland_Pineal
Hippocampus
Hippocampus_A
Hippocampus_P
Hypothalamus
Lens
Macula_rc
MedullaOblongata
Midbrain
Optic_nerve
Optic_tract
Orbitofrontal
Pituitary
Pons
Retina
Skin
Spinal cord
Thalamus
Ventricles
VSCC

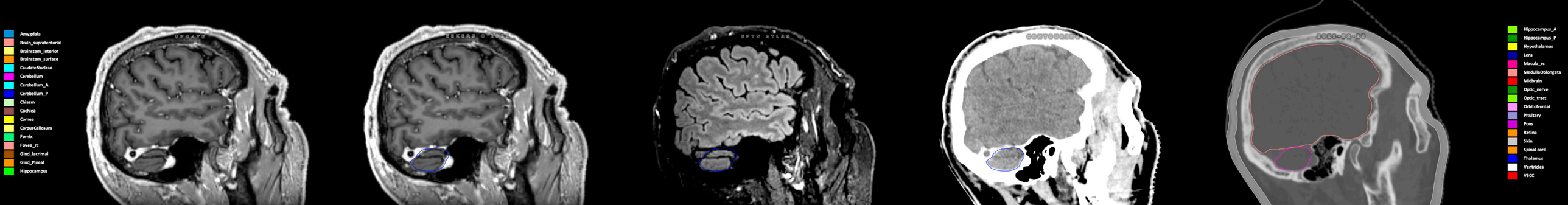

Amygdala
Brain_supratentorial
Brainstem_interior
Brainstem_surface
CaudateNucleus
Cerebellum
Cerebellum_A
Cerebellum_P
Chiasm
Cochlea
Cornea
CorpusCallosum
Fornix
Fovea_rc
Gland_lacrimal
Gland_Pineal
Hippocampus
Hippocampus_A
Hippocampus_P
Hypothalamus
Lens
Macula_rc
MedullaOblongata
Midbrain
Optic_nerve
Optic_tract
Orbitofrontal
Pituitary
Pons
Retina
Skin
Spinal cord
Thalamus
Ventricles
VSCC

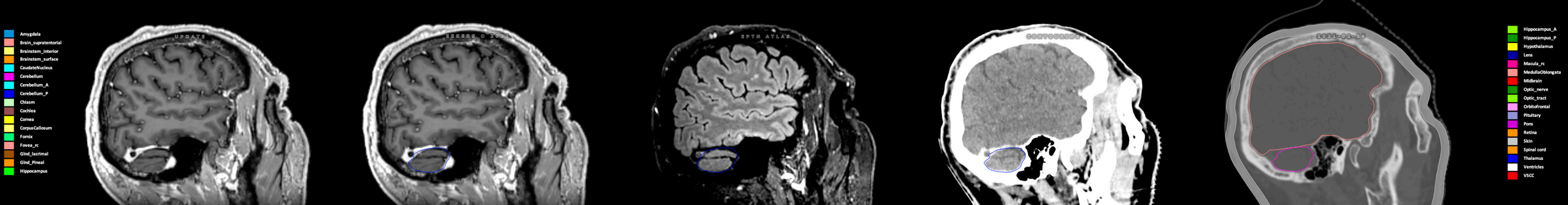

Amygdala
Brain_supratentorial
Brainstem_interior
Brainstem_surface
CaudateNucleus
Cerebellum
Cerebellum_A
Cerebellum_P
Chiasm
Cochlea
Cornea
CorpusCallosum
Fornix
Fovea_rc
Gland_lacrimal
Gland_Pineal
Hippocampus
Hippocampus_A
Hippocampus_P
Hypothalamus
Lens
Macula_rc
MedullaOblongata
Midbrain
Optic_nerve
Optic_tract
Orbitofrontal
Pituitary
Pons
Retina
Skin
Spinal cord
Thalamus
Ventricles
VSCC

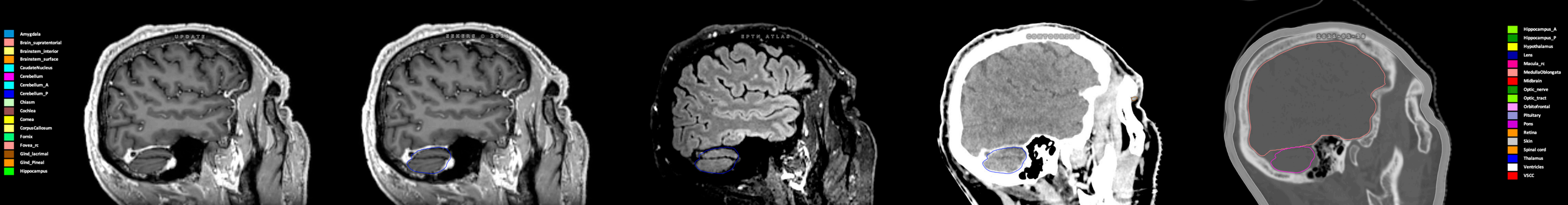

Amygdala
Brain_supratentorial
Brainstem_interior
Brainstem_surface
CaudateNucleus
Cerebellum
Cerebellum_A
Cerebellum_P
Chiasm
Cochlea
Cornea
CorpusCallosum
Fornix
Fovea_rc
Gland_lacrimal
Gland_Pineal
Hippocampus
Hippocampus_A
Hippocampus_P
Hypothalamus
Lens
Macula_rc
MedullaOblongata
Midbrain
Optic_nerve
Optic_tract
Orbitofrontal
Pituitary
Pons
Retina
Skin
Spinal cord
Thalamus
Ventricles
VSCC

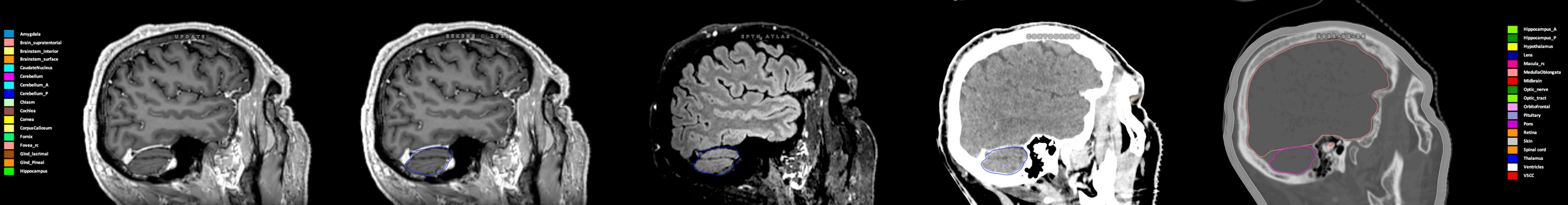

Amygdala
Brain_supratentorial
Brainstem_interior
Brainstem_surface
CaudateNucleus
Cerebellum
Cerebellum_A
Cerebellum_P
Chiasm
Cochlea
Cornea
CorpusCallosum
Fornix
Fovea_rc
Gland_lacrimal
Gland_Pineal
Hippocampus
Hippocampus_A
Hippocampus_P
Hypothalamus
Lens
Macula_rc
MedullaOblongata
Midbrain
Optic_nerve
Optic_tract
Orbitofrontal
Pituitary
Pons
Retina
Skin
Spinal cord
Thalamus
Ventricles
VSCC

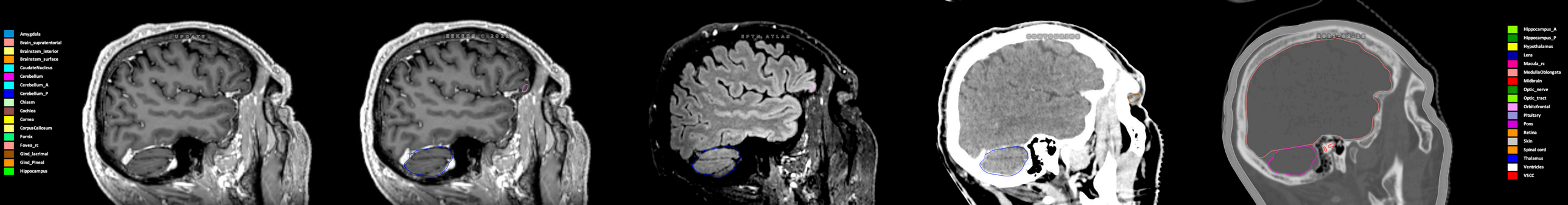

Amygdala
Brain_supratentorial
Brainstem_interior
Brainstem_surface
CaudateNucleus
Cerebellum
Cerebellum_A
Cerebellum_P
Chiasm
Cochlea
Cornea
CorpusCallosum
Fornix
Fovea_rc
Gland_lacrimal
Gland_Pineal
Hippocampus
Hippocampus_A
Hippocampus_P
Hypothalamus
Lens
Macula_rc
MedullaOblongata
Midbrain
Optic_nerve
Optic_tract
Orbitofrontal
Pituitary
Pons
Retina
Skin
Spinal cord
Thalamus
Ventricles
VSCC

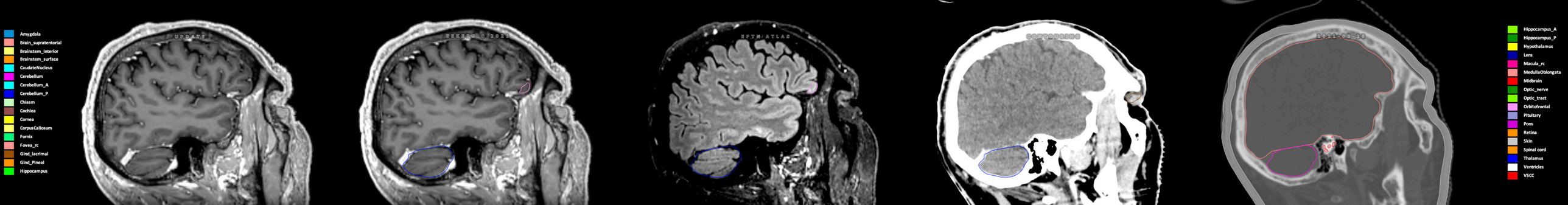

Amygdala
Brain_supratentorial
Brainstem_interior
Brainstem_surface
CaudateNucleus
Cerebellum
Cerebellum_A
Cerebellum_P
Chiasm
Cochlea
Cornea
CorpusCallosum
Fornix
Fovea_rc
Gland_lacrimal
Gland_Pineal
Hippocampus
Hippocampus_A
Hippocampus_P
Hypothalamus
Lens
Macula_rc
MedullaOblongata
Midbrain
Optic_nerve
Optic_tract
Orbitofrontal
Pituitary
Pons
Retina
Skin
Spinal cord
Thalamus
Ventricles
VSCC

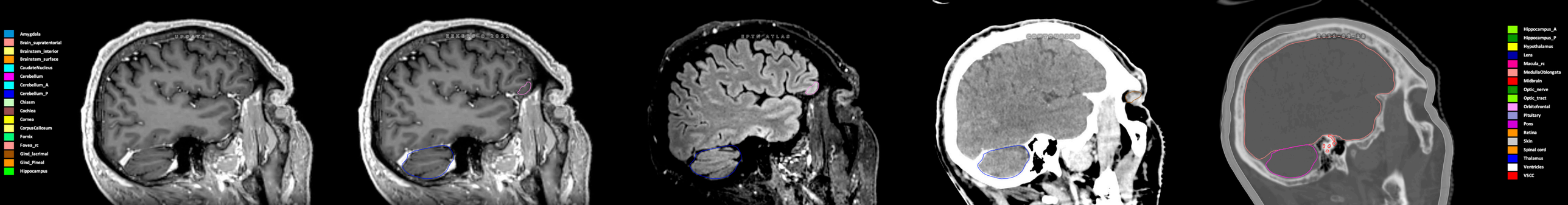

Amygdala
Brain_supratentorial
Brainstem_interior
Brainstem_surface
CaudateNucleus
Cerebellum
Cerebellum_A
Cerebellum_P
Chiasm
Cochlea
Cornea
CorpusCallosum
Fornix
Fovea_rc
Gland_lacrimal
Gland_Pineal
Hippocampus
Hippocampus_A
Hippocampus_P
Hypothalamus
Lens
Macula_rc
MedullaOblongata
Midbrain
Optic_nerve
Optic_tract
Orbitofrontal
Pituitary
Pons
Retina
Skin
Spinal cord
Thalamus
Ventricles
VSCC

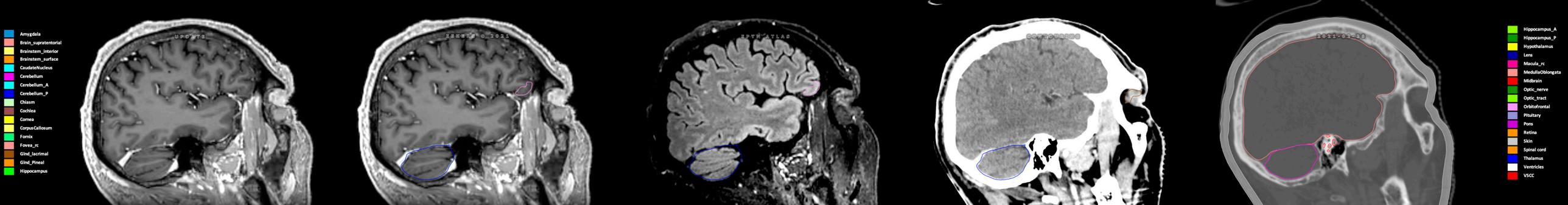

Amygdala
Brain_supratentorial
Brainstem_interior
Brainstem_surface
CaudateNucleus
Cerebellum
Cerebellum_A
Cerebellum_P
Chiasm
Cochlea
Cornea
CorpusCallosum
Fornix
Fovea_rc
Gland_lacrimal
Gland_Pineal
Hippocampus
UPDATE
EPTH ATLAS
CONTOURING
2021-03-20
Hippocampus_A
Hippocampus_P
Hypothalamus
Lens
Macula_rc
MedullaOblongata
Midbrain
Optic_nerve
Optic_tract
Orbitofrontal
Pituitary
Pons
Retina
Skin
Spinal cord
Thalamus
Ventricles
VSCC

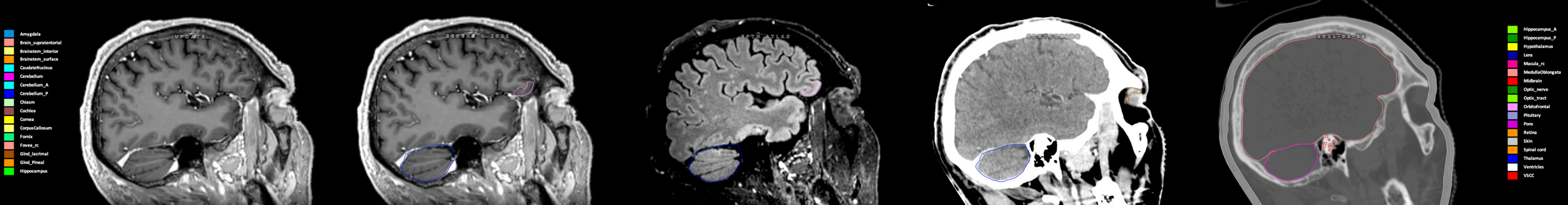

Amygdala
Brain_supratentorial
Brainstem_interior
Brainstem_surface
CaudateNucleus
Cerebellum
Cerebellum_A
Cerebellum_P
Chiasm
Cochlea
Cornea
CorpusCallosum
Fornix
Fovea_rc
Gland_lacrimal
Gland_Pineal
Hippocampus
Hippocampus_A
Hippocampus_P
Hypothalamus
Lens
Macula_rc
MedullaOblongata
Midbrain
Optic_nerve
Optic_tract
Orbitofrontal
Pituitary
Pons
Retina
Skin
Spinal cord
Thalamus
Ventricles
VSCC

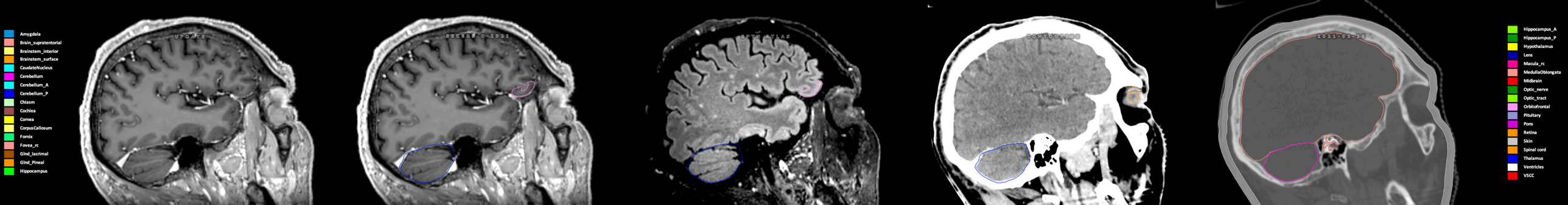

Amygdala
Brain_supratentorial
Brainstem_interior
Brainstem_surface
CaudateNucleus
Cerebellum
Cerebellum_A
Cerebellum_P
Chiasm
Cochlea
Cornea
CorpusCallosum
Fornix
Fovea_rc
Gland_lacrimal
Gland_Pineal
Hippocampus
Hippocampus_A
Hippocampus_P
Hypothalamus
Lens
Macula_rc
MedullaOblongata
Midbrain
Optic_nerve
Optic_tract
Orbitofrontal
Pituitary
Pons
Retina
Skin
Spinal cord
Thalamus
Ventricles
VSCC

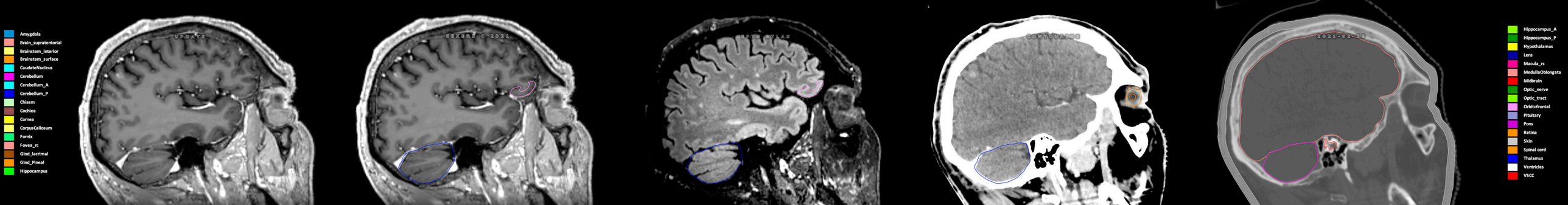

Amygdala
Brain_supratentorial
Brainstem_interior
Brainstem_surface
CaudateNucleus
Cerebellum
Cerebellum_A
Cerebellum_P
Chiasm
Cochlea
Cornea
CorpusCallosum
Fornix
Fovea_rc
Gland_lacrimal
Gland_Pineal
Hippocampus
Hippocampus_A
Hippocampus_P
Hypothalamus
Lens
Macula_rc
MedullaOblongata
Midbrain
Optic_nerve
Optic_tract
Orbitofrontal
Pituitary
Pons
Retina
Skin
Spinal cord
Thalamus
Ventricles
VSCC

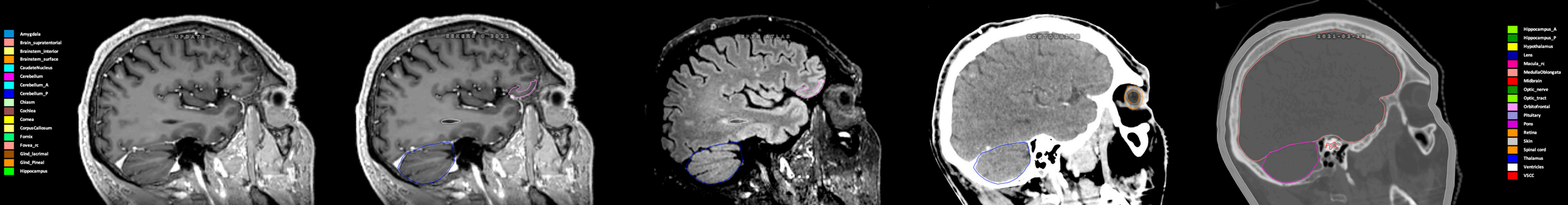

Amygdala
Brain_supratentorial
Brainstem_interior
Brainstem_surface
CaudateNucleus
Cerebellum
Cerebellum_A
Cerebellum_P
Chiasm
Cochlea
Cornea
CorpusCallosum
Fornix
Fovea_rc
Glnd_lacrimal
Glnd_Pineal
Hippocampus
UPDATE
ERKENCO 2021
EPTN ATLAS
DOMOSOMO
Hippocampus_A
Hippocampus_P
Hypothalamus
Lens
Macula_rc
MedullaOblongata
Midbrain
Optic_nerve
Optic_tract
Orbitofrontal
Pituitary
Pons
Retina
Skin
Spinal cord
Thalamus
Ventricles
VSCC

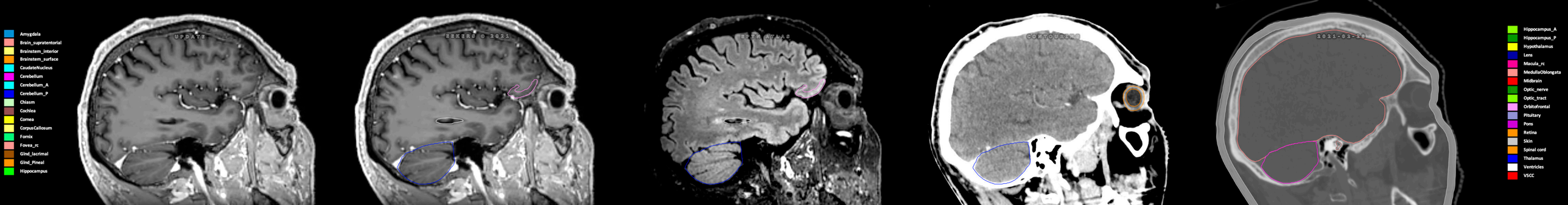

Amygdala
Brain_supratentorial
Brainstem_interior
Brainstem_surface
CaudateNucleus
Cerebellum
Cerebellum_A
Cerebellum_P
Chiasm
Cochlea
Cornea
CorpusCallosum
Fornix
Fovea_rc
Gland_lacrimal
Gland_Pineal
Hippocampus
Hippocampus_A
Hippocampus_P
Hypothalamus
Lens
Macula_rc
MedullaOblongata
Midbrain
Optic_nerve
Optic_tract
Orbitofrontal
Pituitary
Pons
Retina
Skin
Spinal cord
Thalamus
Ventricles
VSCC

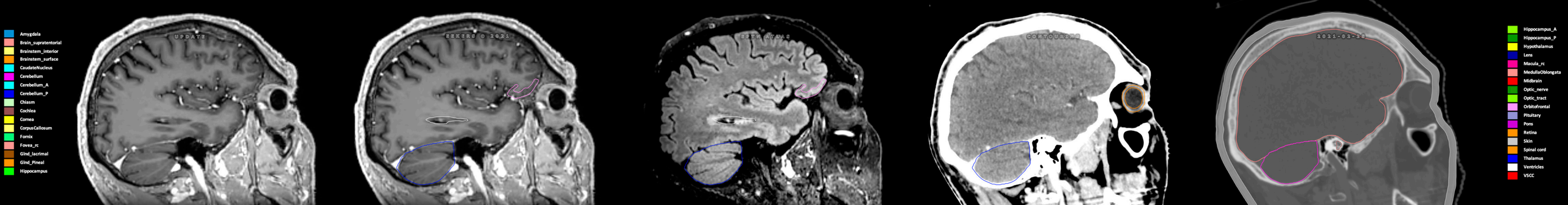

Amygdala
Brain_supratentorial
Brainstem_interior
Brainstem_surface
CaudateNucleus
Cerebellum
Cerebellum_A
Cerebellum_P
Chiasm
Cochlea
Cornea
CorpusCallosum
Fornix
Fovea_rc
Gland_lacrimal
Gland_Pineal
Hippocampus
UPDATE
SEPT ATLAS
CONTOURING
2021-04-20
Hippocampus_A
Hippocampus_P
Hypothalamus
Lens
Macula_rc
MedullaOblongata
Midbrain
Optic_nerve
Optic_tract
Orbitofrontal
Pituitary
Pons
Retina
Skin
Spinal cord
Thalamus
Ventricles
VSCC

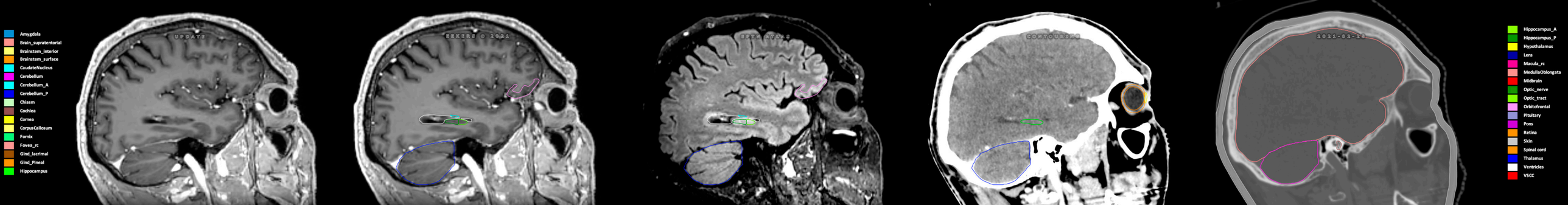

Amygdala
Brain_supratentorial
Brainstem_interior
Brainstem_surface
CaudateNucleus
Cerebellum
Cerebellum_A
Cerebellum_P
Chiasm
Cochlea
Cornea
CorpusCallosum
Fornix
Fovea_rc
Gland_lacrimal
Gland_Pineal
Hippocampus
UPDATE
NEURAL C 2021
NEW ATLAS
CONTOURING
2021-03-30
Hippocampus_A
Hippocampus_P
Hypothalamus
Lens
Macula_rc
MedullaOblongata
Midbrain
Optic_nerve
Optic_tract
Orbitofrontal
Pituitary
Pons
Retina
Skin
Spinal cord
Thalamus
Ventricles
VSCC

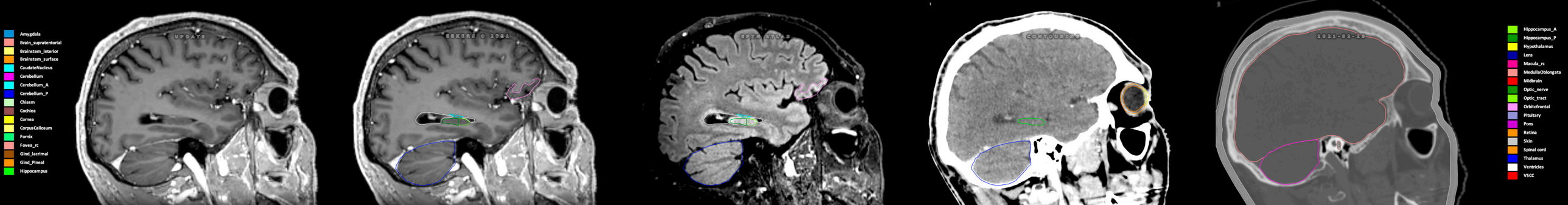

Amygdala
Brain_supratentorial
Brainstem_interior
Brainstem_surface
CaudateNucleus
Cerebellum
Cerebellum_A
Cerebellum_P
Chiasm
Cochlea
Cornea
CorpusCallosum
Fornix
Fovea_rc
Gland_lacrimal
Gland_Pineal
Hippocampus
UPDATE
BRAINS © 2021
EPIC ATLAS
CONTOURING
2021-03-20
Hippocampus_A
Hippocampus_P
Hypothalamus
Lens
Macula_rc
MedullaOblongata
Midbrain
Optic_nerve
Optic_tract
Orbitofrontal
Pituitary
Pons
Retina
Skin
Spinal cord
Thalamus
Ventricles
VSCC

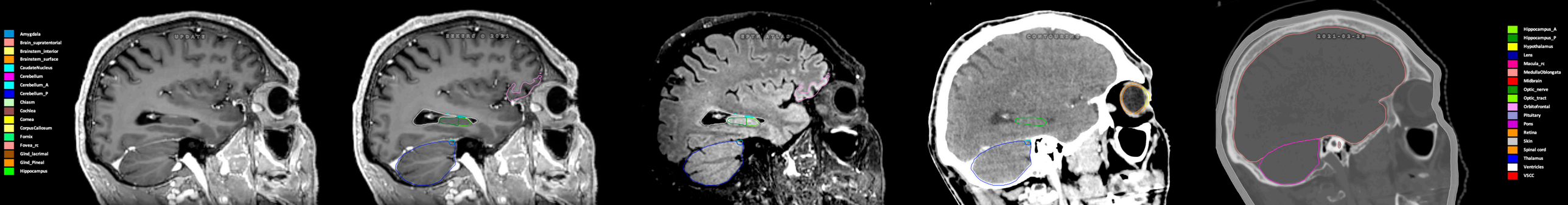

Amygdala
Brain_supratentorial
Brainstem_interior
Brainstem_surface
CaudateNucleus
Cerebellum
Cerebellum_A
Cerebellum_P
Chiasm
Cochlea
Cornea
CorpusCallosum
Fornix
Fovea_rc
Gland_lacrimal
Gland_Pineal
Hippocampus
UPDATE
HEMERS © 2021
EPTN ATLAS
CONTOURING
2021-03-20
Hippocampus_A
Hippocampus_P
Hypothalamus
Lens
Macula_rc
MedullaOblongata
Midbrain
Optic_nerve
Optic_tract
Orbitofrontal
Pituitary
Pons
Retina
Skin
Spinal cord
Thalamus
Ventricles
VSCC


Amygdala
Brain_supratentorial
Brainstem_interior
Brainstem_surface
CaudateNucleus
Cerebellum
Cerebellum_A
Cerebellum_P
Chiasm
Cochlea
Cornea
CorpusCallosum
Fornix
Fovea_rc
Gland_lacrimal
Gland_Pineal
Hippocampus
UPDATE
BEKKER © 2021
EPTA ATLAS
CONTOURING
2021-02-20
Hippocampus_A
Hippocampus_P
Hypothalamus
Lens
Macula_rc
MedullaOblongata
Midbrain
Optic_nerve
Optic_tract
Orbitofrontal
Pituitary
Pons
Retina
Skin
Spinal cord
Thalamus
Ventricles
VSCC

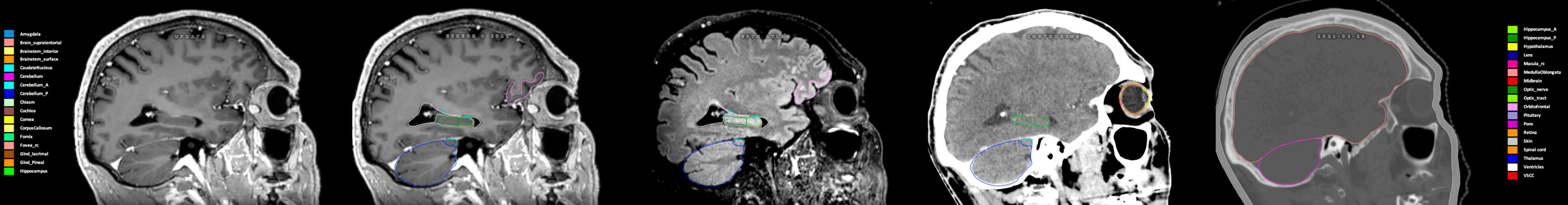

Amygdala
Brain_supratentorial
Brainstem_interior
Brainstem_surface
CaudateNucleus
Cerebellum
Cerebellum_A
Cerebellum_P
Chiasm
Cochlea
Cornea
CorpusCallosum
Fornix
Fovea_rc
Gland_lacrimal
Gland_Pineal
Hippocampus
UPDATE
HEKERS © 2021
EPIC ATLAS
CONTOURING
2021-02-26
Hippocampus_A
Hippocampus_P
Hypothalamus
Lens
Macula_rc
MedullaOblongata
Midbrain
Optic_nerve
Optic_tract
Orbitofrontal
Pituitary
Pons
Retina
Skin
Spinal cord
Thalamus
Ventricles
VSCC

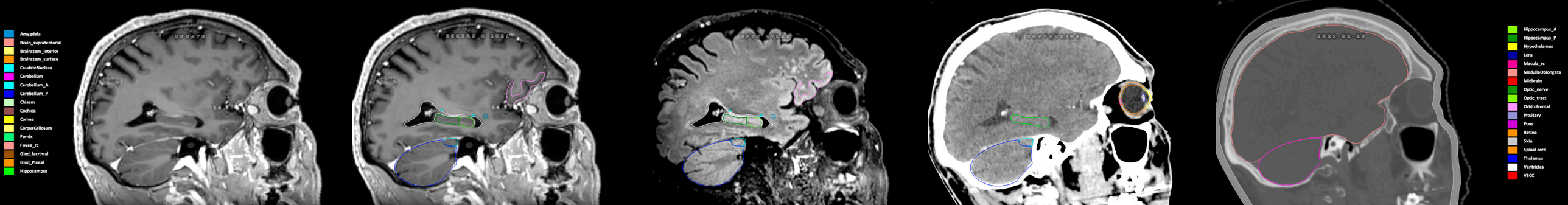

Amygdala
Brain_supratentorial
Brainstem_interior
Brainstem_surface
CaudateNucleus
Cerebellum
Cerebellum_A
Cerebellum_P
Chiasm
Cochlea
Cornea
CorpusCallosum
Fornix
Fovea_rc
Gland_lacrimal
Gland_Pineal
Hippocampus
UPDATE
EKEKES © 2021
EPTS ATLAS
CONTOURING
2021-02-26
Hippocampus_A
Hippocampus_P
Hypothalamus
Lens
Macula_rc
MedullaOblongata
Midbrain
Optic_nerve
Optic_tract
Orbitofrontal
Pituitary
Pons
Retina
Skin
Spinal cord
Thalamus
Ventricles
VSCC

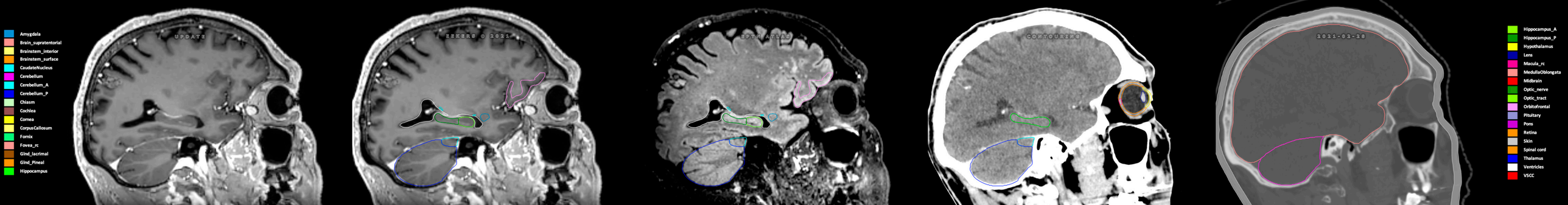

Amygdala
Brain_supratentorial
Brainstem_interior
Brainstem_surface
CaudateNucleus
Cerebellum
Cerebellum_A
Cerebellum_P
Chiasm
Cochlea
Cornea
CorpusCallosum
Fornix
Fovea_rc
Gland_lacrimal
Gland_Pineal
Hippocampus
UPDATE
EKERS © 2021
EPTN ATLAS
CONTOURING
2021-02-26
Hippocampus_A
Hippocampus_P
Hypothalamus
Lens
Macula_rc
MedullaOblongata
Midbrain
Optic_nerve
Optic_tract
Orbitofrontal
Pituitary
Pons
Retina
Skin
Spinal cord
Thalamus
Ventricles
VSCC

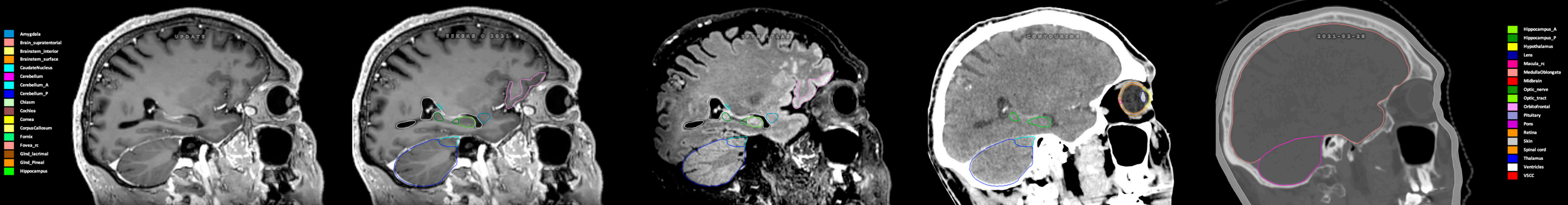

Amygdala
Brain_supratentorial
Brainstem_interior
Brainstem_surface
CaudateNucleus
Cerebellum
Cerebellum_A
Cerebellum_P
Chiasm
Cochlea
Cornea
CorpusCallosum
Fornix
Fovea_rc
Gland_lacrimal
Gland_Pineal
Hippocampus
UPDATE
EKEKE © 2021
EPTA ATLAS
CONTOURING
2021-02-26
Hippocampus_A
Hippocampus_P
Hypothalamus
Lens
Macula_rc
MedullaOblongata
Midbrain
Optic_nerve
Optic_tract
Orbitofrontal
Pituitary
Pons
Retina
Skin
Spinal cord
Thalamus
Ventricles
VSCC

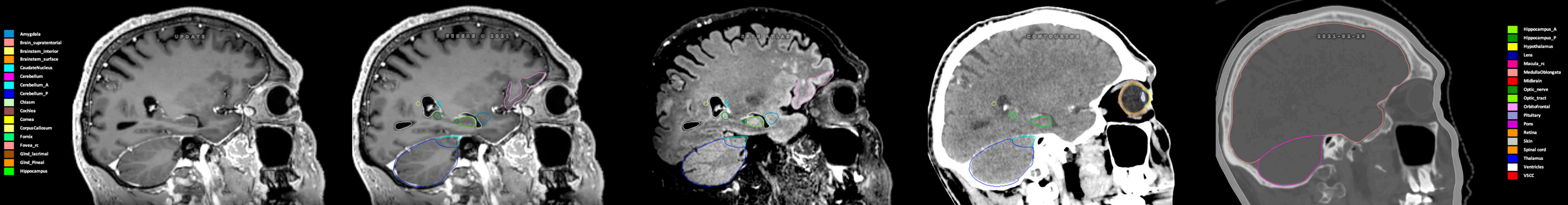

Amygdala
Brain_supratentorial
Brainstem_interior
Brainstem_surface
CaudateNucleus
Cerebellum
Cerebellum_A
Cerebellum_P
Chiasm
Cochlea
Cornea
CorpusCallosum
Fornix
Fovea_rc
Gland_lacrimal
Gland_Pineal
Hippocampus
UPDATE
EKEKE © 2021
EPTH ATLAS
CONTOURING
2021-02-26
Hippocampus_A
Hippocampus_P
Hypothalamus
Lens
Macula_rc
MedullaOblongata
Midbrain
Optic_nerve
Optic_tract
Orbitofrontal
Pituitary
Pons
Retina
Skin
Spinal cord
Thalamus
Ventricles
VSCC

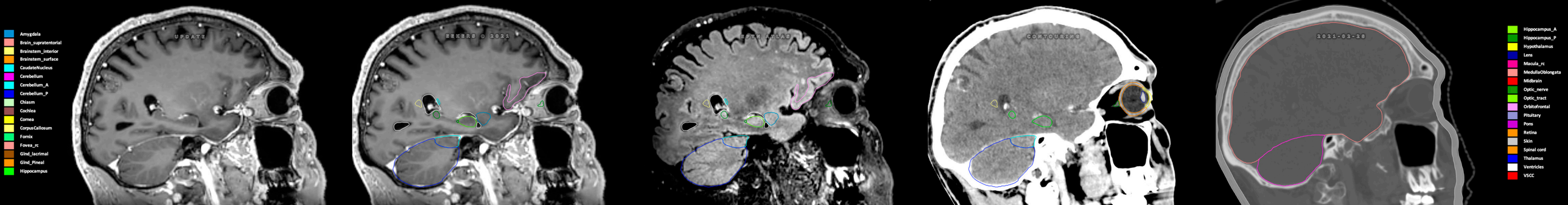

Amygdala
Brain_supratentorial
Brainstem_interior
Brainstem_surface
CaudateNucleus
Cerebellum
Cerebellum_A
Cerebellum_P
Chiasm
Cochlea
Cornea
CorpusCallosum
Fornix
Fovea_rc
Gland_lacrimal
Gland_Pineal
Hippocampus
UPDATE
EEKERS © 2021
EPTN ATLAS
CONTOUREKE
2021-02-26
Hippocampus_A
Hippocampus_P
Hypothalamus
Lens
Macula_rc
MedullaOblongata
Midbrain
Optic_nerve
Optic_tract
Orbitofrontal
Pituitary
Pons
Retina
Skin
Spinal cord
Thalamus
Ventricles
VSCC

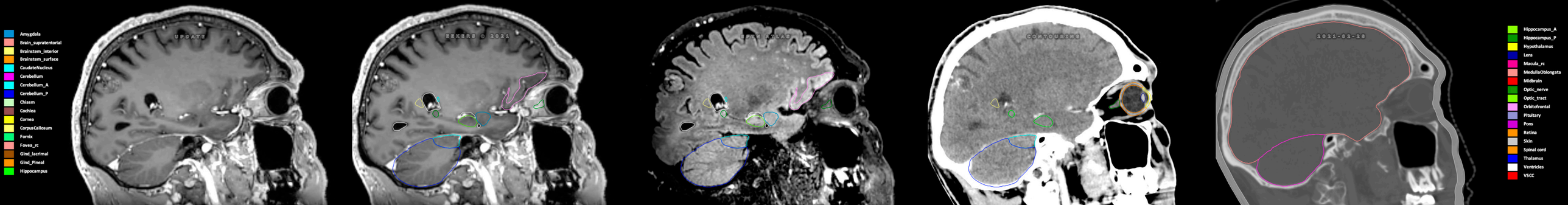

Amygdala
Brain_supratentorial
Brainstem_interior
Brainstem_surface
CaudateNucleus
Cerebellum
Cerebellum_A
Cerebellum_P
Chiasm
Cochlea
Cornea
CorpusCallosum
Fornix
Fovea_rc
Gland_lacrimal
Gland_Pineal
Hippocampus
UPDATE
EKEKES © 2021
EPTN ATLAS
CONTOURER®
2021-02-28
Hippocampus_A
Hippocampus_P
Hypothalamus
Lens
Macula_rc
MedullaOblongata
Midbrain
Optic_nerve
Optic_tract
Orbitofrontal
Pituitary
Pons
Retina
Skin
Spinal cord
Thalamus
Ventricles
VSCC

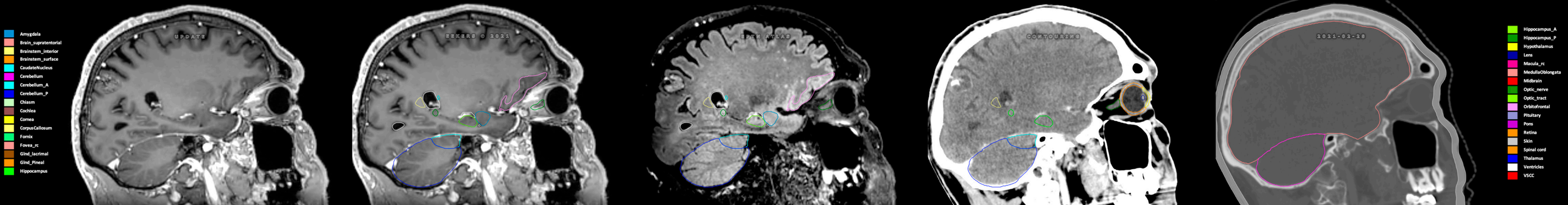

Amygdala
Brain_supratentorial
Brainstem_interior
Brainstem_surface
CaudateNucleus
Cerebellum
Cerebellum_A
Cerebellum_P
Chiasm
Cochlea
Cornea
CorpusCallosum
Fornix
Fovea_rc
Gland_lacrimal
Gland_Pineal
Hippocampus
UPDATE
EBRAINS © 2021
EPTN ATLAS
CONTOURING
2021-02-28
Hippocampus_A
Hippocampus_P
Hypothalamus
Lens
Macula_rc
MedullaOblongata
Midbrain
Optic_nerve
Optic_tract
Orbitofrontal
Pituitary
Pons
Retina
Skin
Spinal cord
Thalamus
Ventricles
VSCC

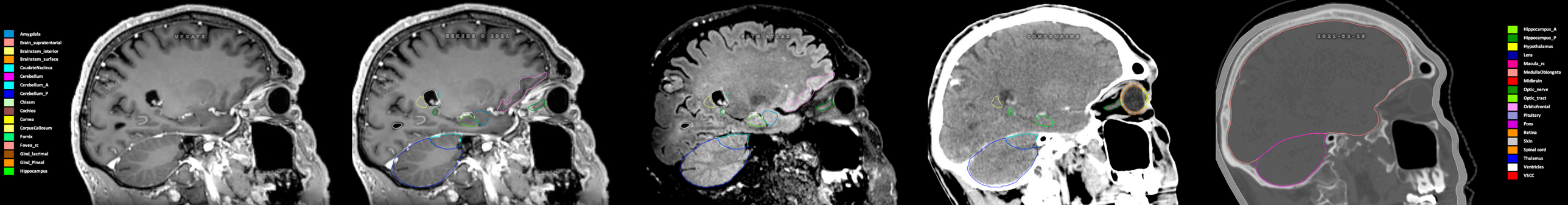

Amygdala
Brain_supratentorial
Brainstem_interior
Brainstem_surface
CaudateNucleus
Cerebellum
Cerebellum_A
Cerebellum_P
Chiasm
Cochlea
Cornea
CorpusCallosum
Fornix
Fovea_rc
Gland_lacrimal
Gland_Pineal
Hippocampus
UPDATE
EKERS © 2021
EPTA ATLAS
CONTOUREKS
2021-02-28
Hippocampus_A
Hippocampus_P
Hypothalamus
Lens
Macula_rc
MedullaOblongata
Midbrain
Optic_nerve
Optic_tract
Orbitofrontal
Pituitary
Pons
Retina
Skin
Spinal cord
Thalamus
Ventricles
VSCC

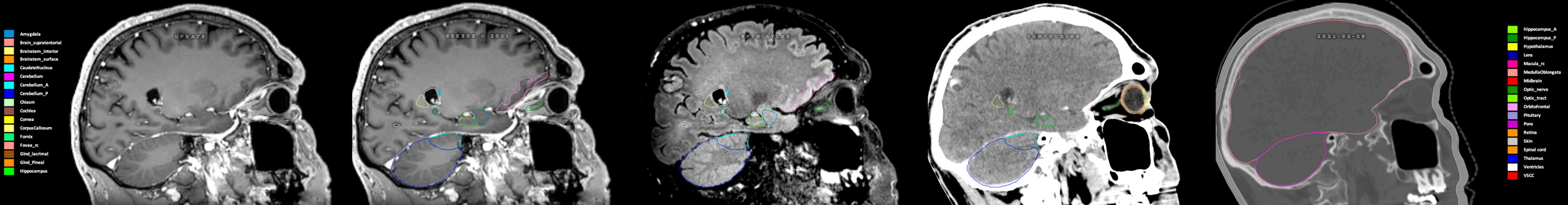

Amygdala
Brain_supratentorial
Brainstem_interior
Brainstem_surface
CaudateNucleus
Cerebellum
Cerebellum_A
Cerebellum_P
Chiasm
Cochlea
Cornea
CorpusCallosum
Fornix
Fovea_rc
Gland_lacrimal
Gland_Pineal
Hippocampus
UPDATE
EIKERS © 2021
EPTH ATLAS
CONTOURING
2021-02-28
Hippocampus_A
Hippocampus_P
Hypothalamus
Lens
Macula_rc
MedullaOblongata
Midbrain
Optic_nerve
Optic_tract
Orbitofrontal
Pituitary
Pons
Retina
Skin
Spinal cord
Thalamus
Ventricles
VSCC

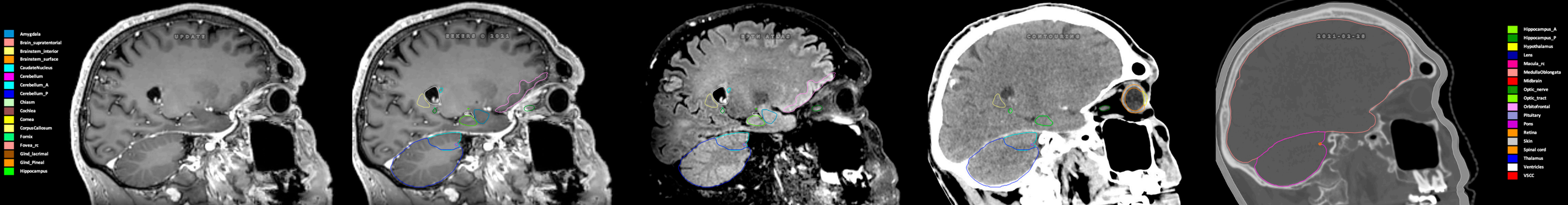

Amygdala
Brain_supratentorial
Brainstem_interior
Brainstem_surface
CaudateNucleus
Cerebellum
Cerebellum_A
Cerebellum_P
Chiasm
Cochlea
Cornea
CorpusCallosum
Fornix
Fovea_rc
Gland_lacrimal
Gland_Pineal
Hippocampus
UPDATE
EKERS © 2021
CONTOURING
2021-02-28
Hippocampus_A
Hippocampus_P
Hypothalamus
Lens
Macula_rc
MedullaOblongata
Midbrain
Optic_nerve
Optic_tract
Orbitofrontal
Pituitary
Pons
Retina
Skin
Spinal cord
Thalamus
Ventricles
VSCC

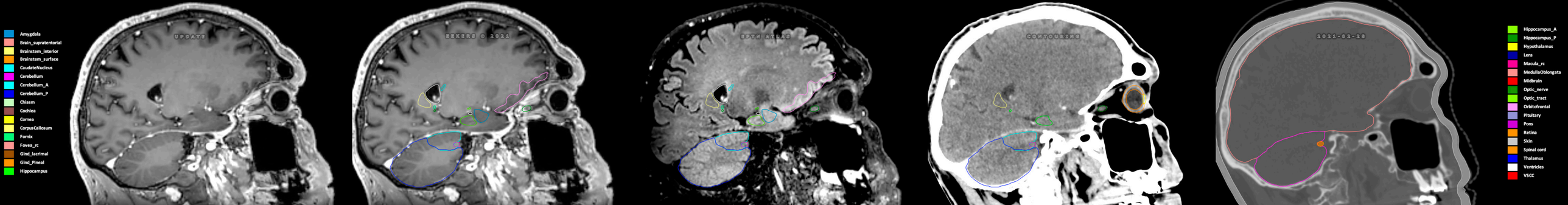

Amygdala
Brain_supratentorial
Brainstem_interior
Brainstem_surface
CaudateNucleus
Cerebellum
Cerebellum_A
Cerebellum_P
Chiasm
Cochlea
Cornea
CorpusCallosum
Fornix
Fovea_rc
Gland_lacrimal
Gland_Pineal
Hippocampus
UPDATE
EKERS © 2021
CONTOURERS
2021-02-28
Hippocampus_A
Hippocampus_P
Hypothalamus
Lens
Macula_rc
MedullaOblongata
Midbrain
Optic_nerve
Optic_tract
Orbitofrontal
Pituitary
Pons
Retina
Skin
Spinal cord
Thalamus
Ventricles
VSCC

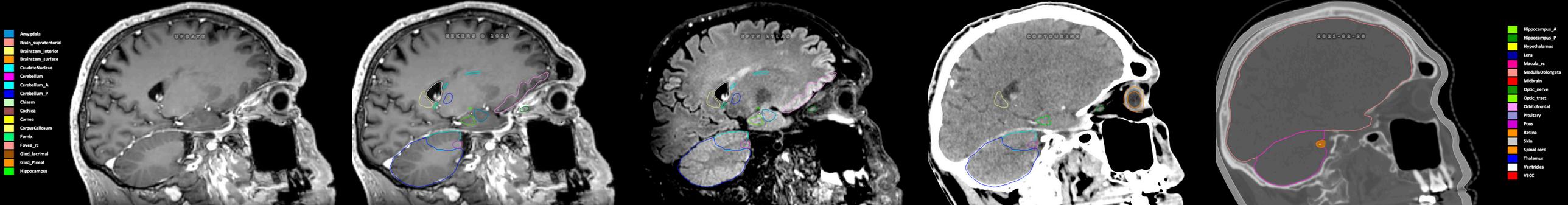

Amygdala
Brain_supratentorial
Brainstem_interior
Brainstem_surface
CaudateNucleus
Cerebellum
Cerebellum_A
Cerebellum_P
Chiasm
Cochlea
Cornea
CorpusCallosum
Fornix
Fovea_rc
Gland_lacrimal
Gland_Pineal
Hippocampus
UPDATE
EKERS © 2021
EKER ATLAS
CONTOURERS
2021-02-28
Hippocampus_A
Hippocampus_P
Hypothalamus
Lens
Macula_rc
MedullaOblongata
Midbrain
Optic_nerve
Optic_tract
Orbitofrontal
Pituitary
Pons
Retina
Skin
Spinal cord
Thalamus
Ventricles
VSCC

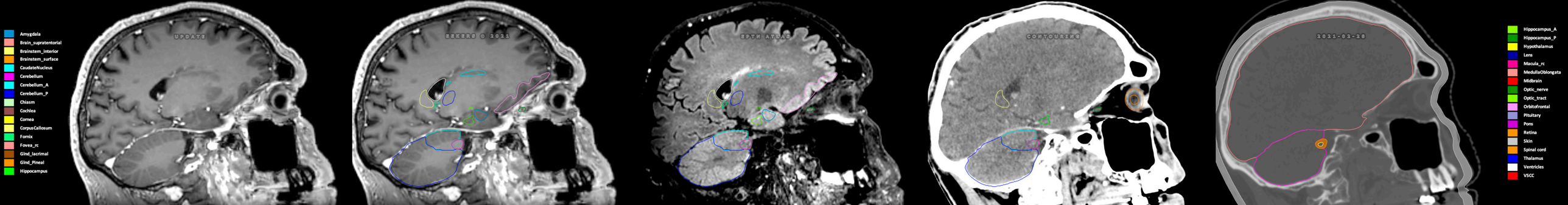

Amygdala
Brain_supratentorial
Brainstem_interior
Brainstem_surface
CaudateNucleus
Cerebellum
Cerebellum_A
Cerebellum_P
Chiasm
Cochlea
Cornea
CorpusCallosum
Fornix
Fovea_rc
Gland_lacrimal
Gland_Pineal
Hippocampus
UPDATE
EKHEB © 2021
EKH ATLAS
CONTOURER
2021-02-28
Hippocampus_A
Hippocampus_P
Hypothalamus
Lens
Macula_rc
MedullaOblongata
Midbrain
Optic_nerve
Optic_tract
Orbitofrontal
Pituitary
Pons
Retina
Skin
Spinal cord
Thalamus
Ventricles
VSCC

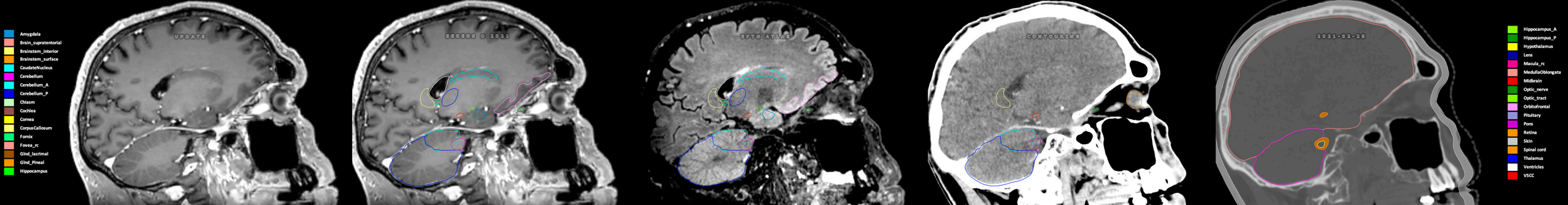

Amygdala
Brain_supratentorial
Brainstem_interior
Brainstem_surface
CaudateNucleus
Cerebellum
Cerebellum_A
Cerebellum_P
Chiasm
Cochlea
Cornea
CorpusCallosum
Fornix
Fovea_rc
Gland_lacrimal
Gland_Pineal
Hippocampus
UPDATE
EKERS © 2021
CONTOURING
2021-02-28
Hippocampus_A
Hippocampus_P
Hypothalamus
Lens
Macula_rc
MedullaOblongata
Midbrain
Optic_nerve
Optic_tract
Orbitofrontal
Pituitary
Pons
Retina
Skin
Spinal cord
Thalamus
Ventricles
VSCC

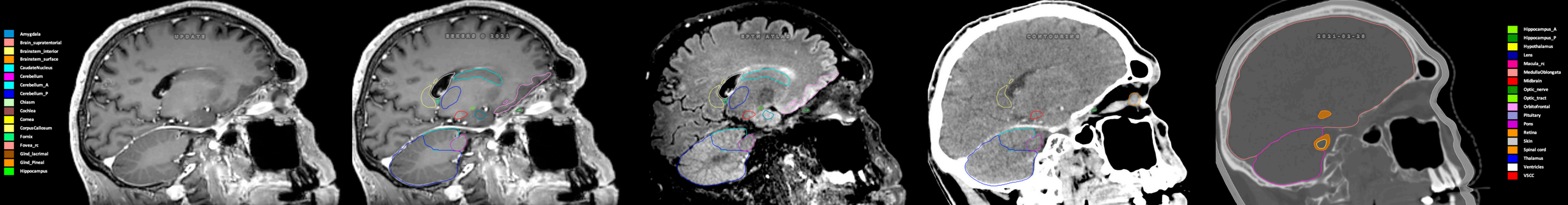

Amygdala
Brain_supratentorial
Brainstem_interior
Brainstem_surface
CaudateNucleus
Cerebellum
Cerebellum_A
Cerebellum_P
Chiasm
Cochlea
Cornea
CorpusCallosum
Fornix
Fovea_rc
Gland_lacrimal
Gland_Pineal
Hippocampus
UPDATE
EKEKES © 2021
EPTH ATLAS
CONTOUREKE
2021-02-28
Hippocampus_A
Hippocampus_P
Hypothalamus
Lens
Macula_rc
MedullaOblongata
Midbrain
Optic_nerve
Optic_tract
Orbitofrontal
Pituitary
Pons
Retina
Skin
Spinal cord
Thalamus
Ventricles
VSCC

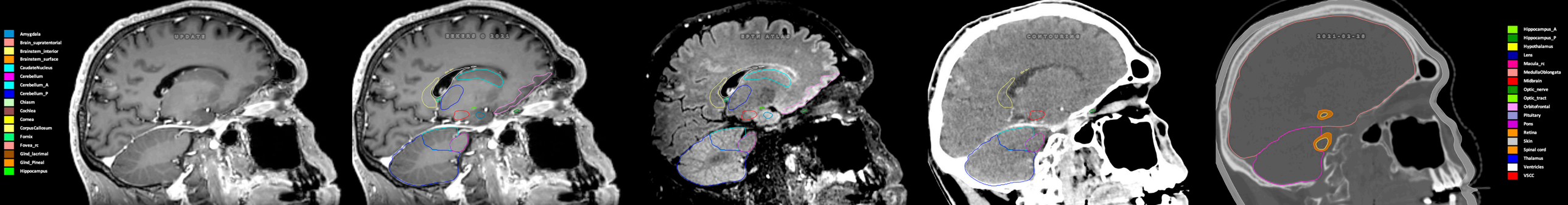

Amygdala
Brain_supratentorial
Brainstem_interior
Brainstem_surface
CaudateNucleus
Cerebellum
Cerebellum_A
Cerebellum_P
Chiasm
Cochlea
Cornea
CorpusCallosum
Fornix
Fovea_rc
Gland_lacrimal
Gland_Pineal
Hippocampus
UPDATE
EKEKES © 2021
EPTH ATLAS
CONTOUREKE
2021-02-28
Hippocampus_A
Hippocampus_P
Hypothalamus
Lens
Macula_rc
MedullaOblongata
Midbrain
Optic_nerve
Optic_tract
Orbitofrontal
Pituitary
Pons
Retina
Skin
Spinal cord
Thalamus
Ventricles
VSCC

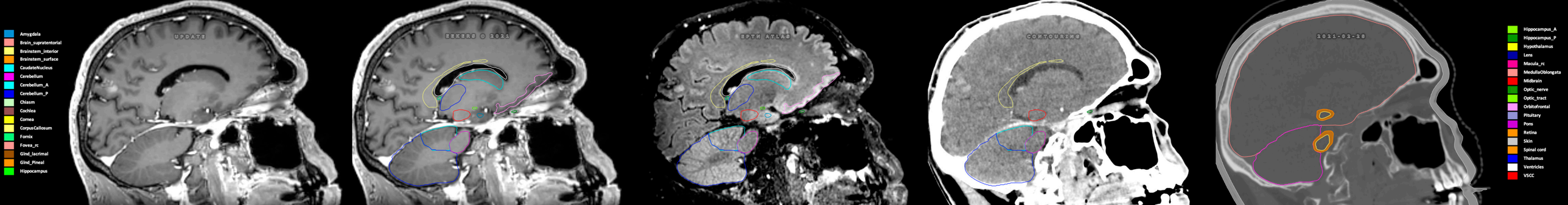

Amygdala
Brain_supratentorial
Brainstem_interior
Brainstem_surface
CaudateNucleus
Cerebellum
Cerebellum_A
Cerebellum_P
Chiasm
Cochlea
Cornea
CorpusCallosum
Fornix
Fovea_rc
Gland_lacrimal
Gland_Pineal
Hippocampus
UPDATE
EKEKES © 2021
EPTH ATLAS
CONTOURING
2021-02-28
Hippocampus_A
Hippocampus_P
Hypothalamus
Lens
Macula_rc
MedullaOblongata
Midbrain
Optic_nerve
Optic_tract
Orbitofrontal
Pituitary
Pons
Retina
Skin
Spinal cord
Thalamus
Ventricles
VSCC

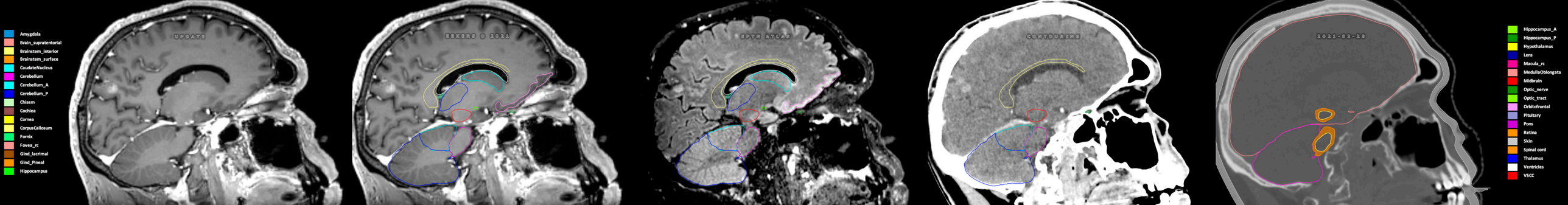

Amygdala
Brain_supratentorial
Brainstem_interior
Brainstem_surface
CaudateNucleus
Cerebellum
Cerebellum_A
Cerebellum_P
Chiasm
Cochlea
Cornea
CorpusCallosum
Fornix
Fovea_rc
Gland_lacrimal
Gland_Pineal
Hippocampus
UPDATE
EKEKES © 2021
EPTH ATLAS
CONTOUREKS
2021-02-28
Hippocampus_A
Hippocampus_P
Hypothalamus
Lens
Macula_rc
MedullaOblongata
Midbrain
Optic_nerve
Optic_tract
Orbitofrontal
Pituitary
Pons
Retina
Skin
Spinal cord
Thalamus
Ventricles
VSCC

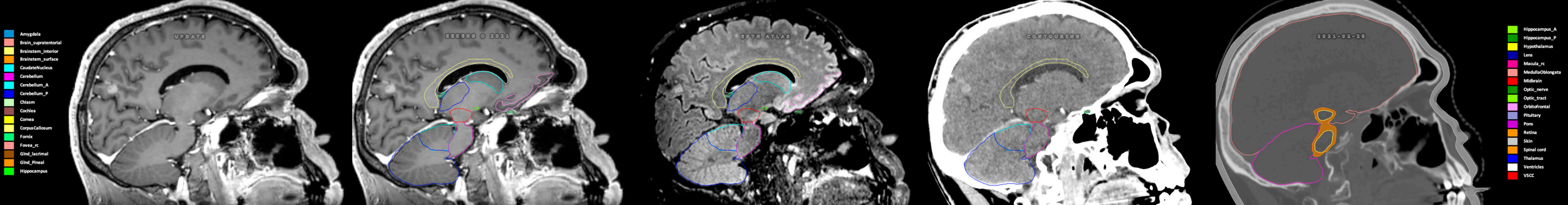

Amygdala
Brain_supratentorial
Brainstem_interior
Brainstem_surface
CaudateNucleus
Cerebellum
Cerebellum_A
Cerebellum_P
Chiasm
Cochlea
Cornea
CorpusCallosum
Fornix
Fovea_rc
Gland_lacrimal
Gland_Pineal
Hippocampus
UPDATE
EKEKES © 2021
EPTH ATLAS
CONTOUREKE
2021-02-28
Hippocampus_A
Hippocampus_P
Hypothalamus
Lens
Macula_rc
MedullaOblongata
Midbrain
Optic_nerve
Optic_tract
Orbitofrontal
Pituitary
Pons
Retina
Skin
Spinal cord
Thalamus
Ventricles
VSCC

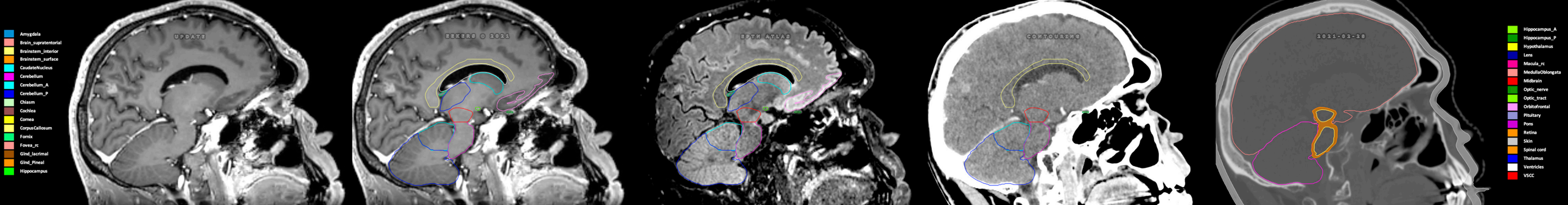

Amygdala
Brain_supratentorial
Brainstem_interior
Brainstem_surface
CaudateNucleus
Cerebellum
Cerebellum_A
Cerebellum_P
Chiasm
Cochlea
Cornea
CorpusCallosum
Fornix
Fovea_rc
Gland_lacrimal
Gland_Pineal
Hippocampus
UPDATE
EKEKES © 2021
EPTH ATLAS
CONTOURER4
2021-02-28
Hippocampus_A
Hippocampus_P
Hypothalamus
Lens
Macula_rc
MedullaOblongata
Midbrain
Optic_nerve
Optic_tract
Orbitofrontal
Pituitary
Pons
Retina
Skin
Spinal cord
Thalamus
Ventricles
VSCC

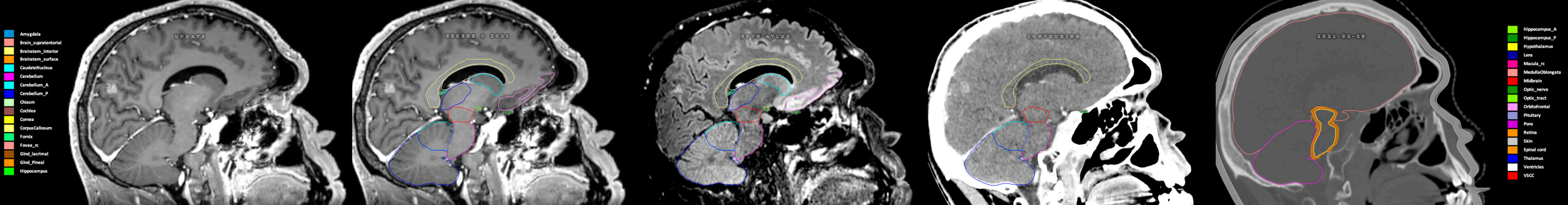

Amygdala
Brain_supratentorial
Brainstem_interior
Brainstem_surface
CaudateNucleus
Cerebellum
Cerebellum_A
Cerebellum_P
Chiasm
Cochlea
Cornea
CorpusCallosum
Fornix
Fovea_rc
Gland_lacrimal
Gland_Pineal
Hippocampus
UPDATE
EKEKE8 © 2021
EPTH ATLAS
CONTOUREK8
2021-02-28
Hippocampus_A
Hippocampus_P
Hypothalamus
Lens
Macula_rc
MedullaOblongata
Midbrain
Optic_nerve
Optic_tract
Orbitofrontal
Pituitary
Pons
Retina
Skin
Spinal cord
Thalamus
Ventricles
VSCC

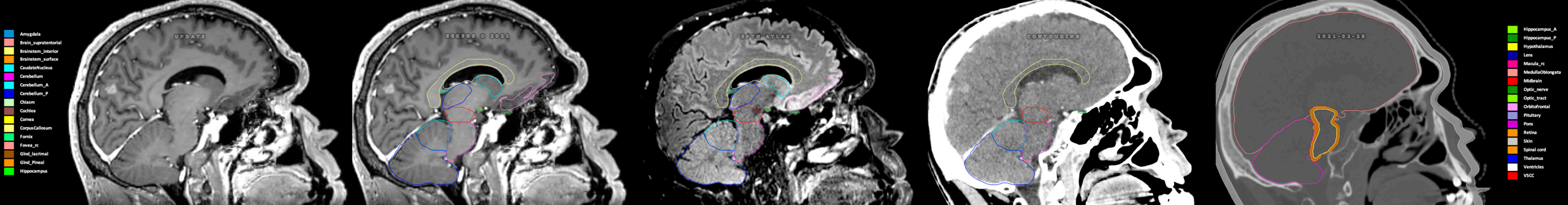

Amygdala
Brain_supratentorial
Brainstem_interior
Brainstem_surface
CaudateNucleus
Cerebellum
Cerebellum_A
Cerebellum_P
Chiasm
Cochlea
Cornea
CorpusCallosum
Fornix
Fovea_rc
Gland_lacrimal
Gland_Pineal
Hippocampus
UPDATE
EKEKES © 2021
EPTH ATLAS
CONTOURING
2021-02-28
Hippocampus_A
Hippocampus_P
Hypothalamus
Lens
Macula_rc
MedullaOblongata
Midbrain
Optic_nerve
Optic_tract
Orbitofrontal
Pituitary
Pons
Retina
Skin
Spinal cord
Thalamus
Ventricles
VSCC

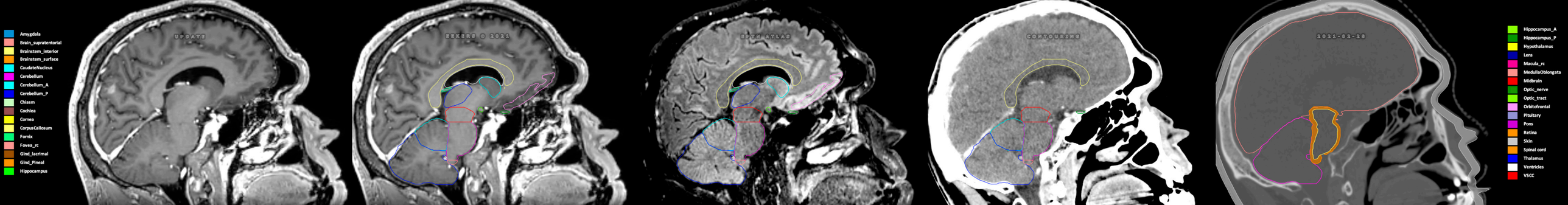

Amygdala
Brain_supratentorial
Brainstem_interior
Brainstem_surface
CaudateNucleus
Cerebellum
Cerebellum_A
Cerebellum_P
Chiasm
Cochlea
Cornea
CorpusCallosum
Fornix
Fovea_rc
Gland_lacrimal
Gland_Pineal
Hippocampus
UPDATE
EEKERS © 2021
EPTH ATLAS
CONTOUREKS
2021-02-28
Hippocampus_A
Hippocampus_P
Hypothalamus
Lens
Macula_rc
MedullaOblongata
Midbrain
Optic_nerve
Optic_tract
Orbitofrontal
Pituitary
Pons
Retina
Skin
Spinal cord
Thalamus
Ventricles
VSCC

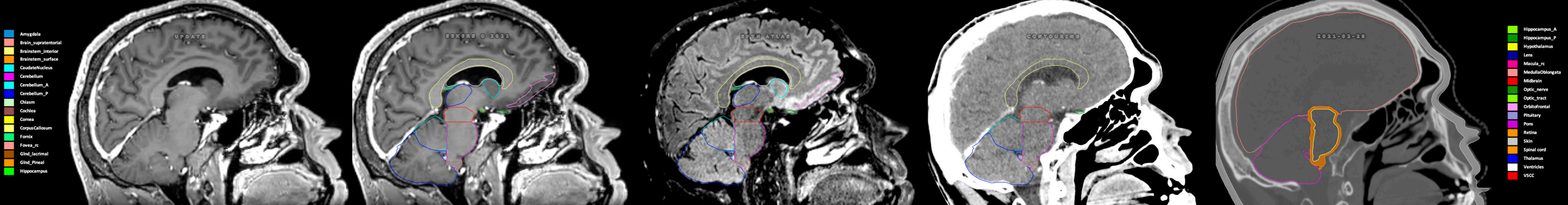

Amygdala
Brain_supratentorial
Brainstem_interior
Brainstem_surface
CaudateNucleus
Cerebellum
Cerebellum_A
Cerebellum_P
Chiasm
Cochlea
Cornea
CorpusCallosum
Fornix
Fovea_rc
Gland_lacrimal
Gland_Pineal
Hippocampus
UPDATE
EKERS © 2021
EPTH ATLAS
CONTOUREKS
2021-02-28
Hippocampus_A
Hippocampus_P
Hypothalamus
Lens
Macula_rc
MedullaOblongata
Midbrain
Optic_nerve
Optic_tract
Orbitofrontal
Pituitary
Pons
Retina
Skin
Spinal cord
Thalamus
Ventricles
VSCC

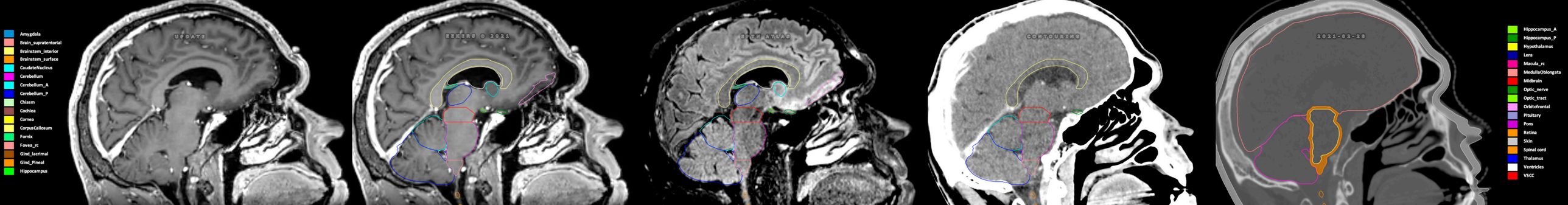

Amygdala
Brain_supratentorial
Brainstem_interior
Brainstem_surface
CaudateNucleus
Cerebellum
Cerebellum_A
Cerebellum_P
Chiasm
Cochlea
Cornea
CorpusCallosum
Fornix
Fovea_rc
Gland_lacrimal
Gland_Pineal
Hippocampus
UPDATE
EKEKES © 2021
EPTH ATLAS
CONTOURING
2021-02-28
Hippocampus_A
Hippocampus_P
Hypothalamus
Lens
Macula_rc
MedullaOblongata
Midbrain
Optic_nerve
Optic_tract
Orbitofrontal
Pituitary
Pons
Retina
Skin
Spinal cord
Thalamus
Ventricles
VSCC

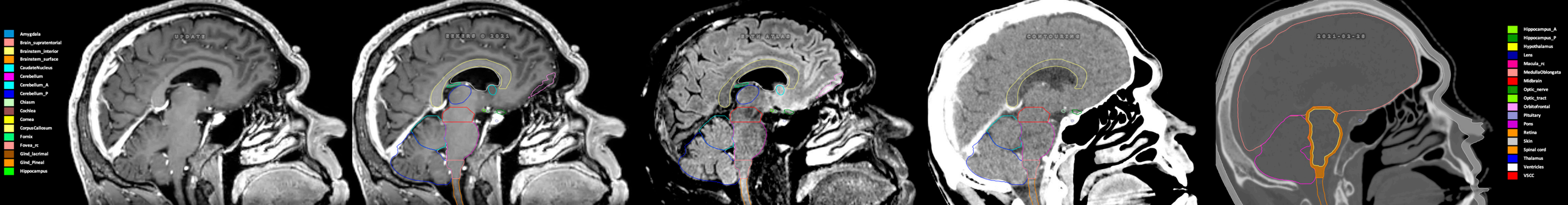

Amygdala
Brain_supratentorial
Brainstem_interior
Brainstem_surface
CaudateNucleus
Cerebellum
Cerebellum_A
Cerebellum_P
Chiasm
Cochlea
Cornea
CorpusCallosum
Fornix
Fovea_rc
Gland_lacrimal
Gland_Pineal
Hippocampus
UPDATE
EKEKES © 2021
EPTH ATLAS
CONTOURING
2021-02-28
Hippocampus_A
Hippocampus_P
Hypothalamus
Lens
Macula_rc
MedullaOblongata
Midbrain
Optic_nerve
Optic_tract
Orbitofrontal
Pituitary
Pons
Retina
Skin
Spinal cord
Thalamus
Ventricles
VSCC

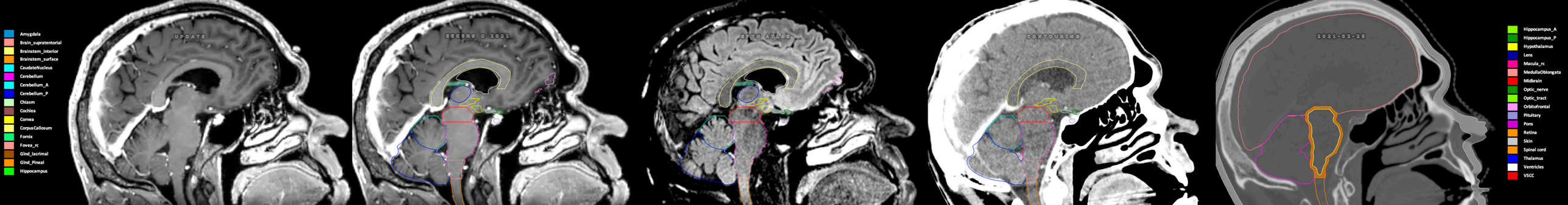

Amygdala
Brain_supratentorial
Brainstem_interior
Brainstem_surface
CaudateNucleus
Cerebellum
Cerebellum_A
Cerebellum_P
Chiasm
Cochlea
Cornea
CorpusCallosum
Fornix
Fovea_rc
Gland_lacrimal
Gland_Pineal
Hippocampus
UPDATE
EKERS © 2021
EPTH ATLAS
CONTOURING
2021-02-28
Hippocampus_A
Hippocampus_P
Hypothalamus
Lens
Macula_rc
MedullaOblongata
Midbrain
Optic_nerve
Optic_tract
Orbitofrontal
Pituitary
Pons
Retina
Skin
Spinal cord
Thalamus
Ventricles
VSCC

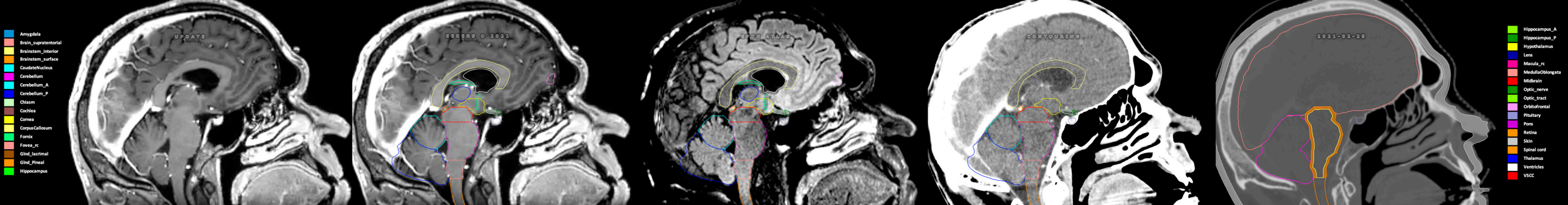

Amygdala
Brain_supratentorial
Brainstem_interior
Brainstem_surface
CaudateNucleus
Cerebellum
Cerebellum_A
Cerebellum_P
Chiasm
Cochlea
Cornea
CorpusCallosum
Fornix
Fovea_rc
Gland_lacrimal
Gland_Pineal
Hippocampus
UPDATE
EKEKEB © 2021
EPTU ATLAS
CONTOUREKE
2021-02-28
Hippocampus_A
Hippocampus_P
Hypothalamus
Lens
Macula_rc
MedullaOblongata
Midbrain
Optic_nerve
Optic_tract
Orbitofrontal
Pituitary
Pons
Retina
Skin
Spinal cord
Thalamus
Ventricles
VSCC

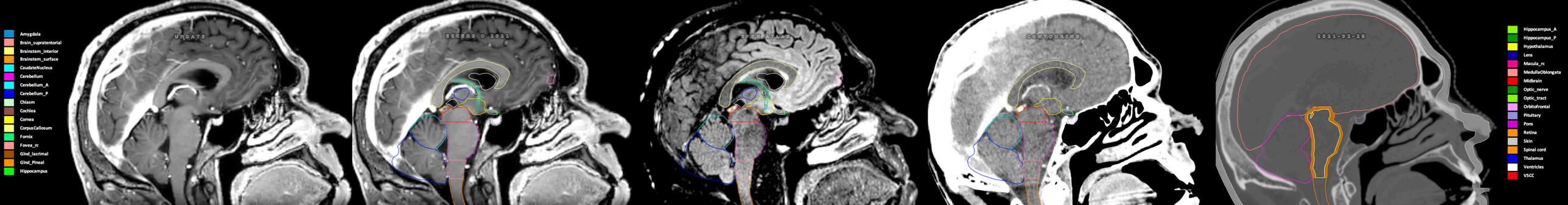

Amygdala
Brain_supratentorial
Brainstem_interior
Brainstem_surface
CaudateNucleus
Cerebellum
Cerebellum_A
Cerebellum_P
Chiasm
Cochlea
Cornea
CorpusCallosum
Fornix
Fovea_rc
Gland_lacrimal
Gland_Pineal
Hippocampus
UPDATE
EKKERS © 2021
EPTN ATLAS
CONTOUREKS
2021-02-28
Hippocampus_A
Hippocampus_P
Hypothalamus
Lens
Macula_rc
MedullaOblongata
Midbrain
Optic_nerve
Optic_tract
Orbitofrontal
Pituitary
Pons
Retina
Skin
Spinal cord
Thalamus
Ventricles
VSCC

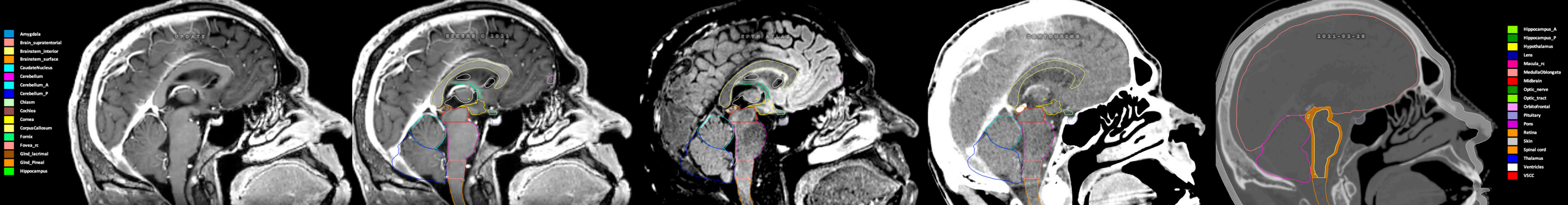

Amygdala
Brain_supratentorial
Brainstem_interior
Brainstem_surface
CaudateNucleus
Cerebellum
Cerebellum_A
Cerebellum_P
Chiasm
Cochlea
Cornea
CorpusCallosum
Fornix
Fovea_rc
Gland_lacrimal
Gland_Pineal
Hippocampus
UPDATE
EMERIS © 2021
EPTN ATLAS
CONTOURER®
2021-02-28
Hippocampus_A
Hippocampus_P
Hypothalamus
Lens
Macula_rc
MedullaOblongata
Midbrain
Optic_nerve
Optic_tract
Orbitofrontal
Pituitary
Pons
Retina
Skin
Spinal cord
Thalamus
Ventricles
VSCC

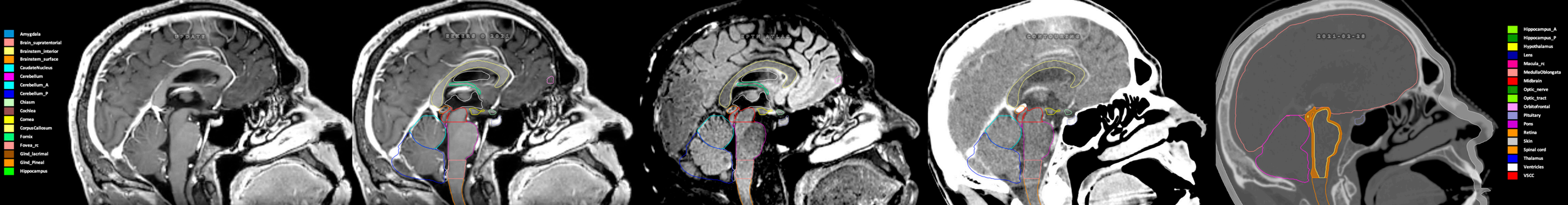

Amygdala
Brain_supratentorial
Brainstem_interior
Brainstem_surface
CaudateNucleus
Cerebellum
Cerebellum_A
Cerebellum_P
Chiasm
Cochlea
Cornea
CorpusCallosum
Fornix
Fovea_rc
Gland_lacrimal
Gland_Pineal
Hippocampus
UPDATE
EEKERS © 2021
JHTH ATLAS
CONTOURING
2021-02-28
Hippocampus_A
Hippocampus_P
Hypothalamus
Lens
Macula_rc
MedullaOblongata
Midbrain
Optic_nerve
Optic_tract
Orbitofrontal
Pituitary
Pons
Retina
Skin
Spinal cord
Thalamus
Ventricles
VSCC

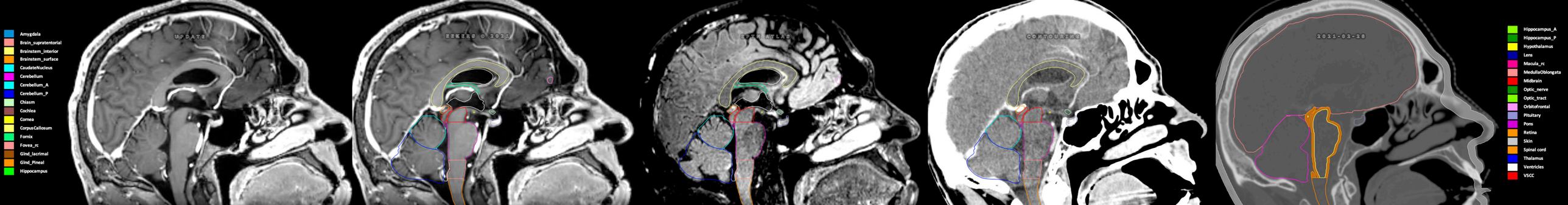

Amygdala
Brain_supratentorial
Brainstem_interior
Brainstem_surface
CaudateNucleus
Cerebellum
Cerebellum_A
Cerebellum_P
Chiasm
Cochlea
Cornea
CorpusCallosum
Fornix
Fovea_rc
Gland_lacrimal
Gland_Pineal
Hippocampus
UPDATE
EEKERS © 2021
JHTH ATLAS
CONTOUREME
2021-02-28
Hippocampus_A
Hippocampus_P
Hypothalamus
Lens
Macula_rc
MedullaOblongata
Midbrain
Optic_nerve
Optic_tract
Orbitofrontal
Pituitary
Pons
Retina
Skin
Spinal cord
Thalamus
Ventricles
VSCC

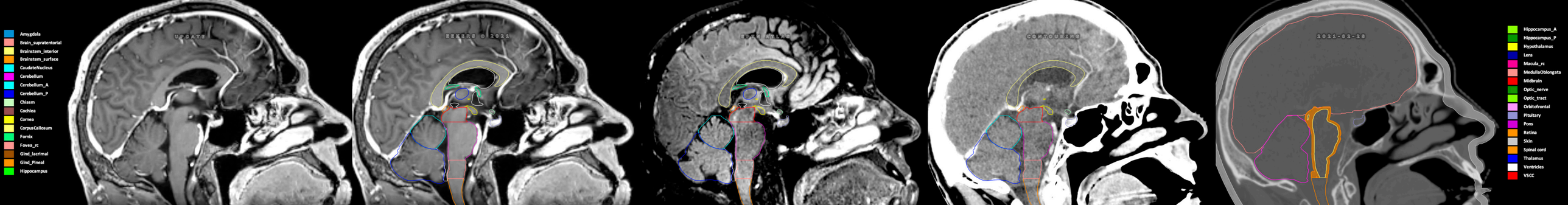

Amygdala
Brain_supratentorial
Brainstem_interior
Brainstem_surface
CaudateNucleus
Cerebellum
Cerebellum_A
Cerebellum_P
Chiasm
Cochlea
Cornea
CorpusCallosum
Fornix
Fovea_rc
Gland_lacrimal
Gland_Pineal
Hippocampus
UPDATE
EEKERS © 2021
2021-02-28
Hippocampus_A
Hippocampus_P
Hypothalamus
Lens
Macula_rc
MedullaOblongata
Midbrain
Optic_nerve
Optic_tract
Orbitofrontal
Pituitary
Pons
Retina
Skin
Spinal cord
Thalamus
Ventricles
VSCC

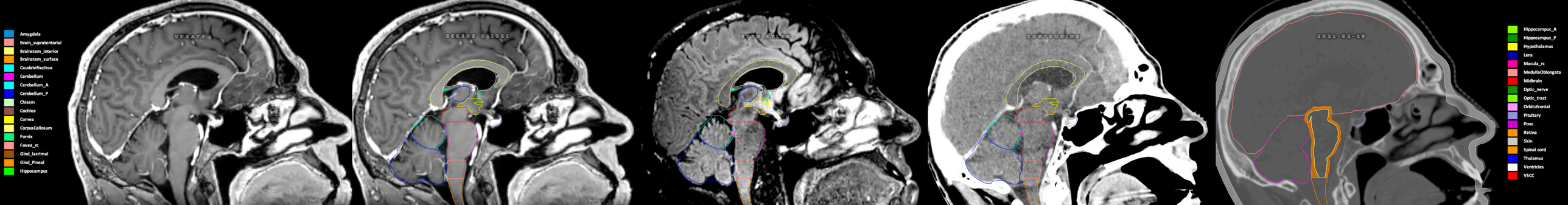

Amygdala
Brain_supratentorial
Brainstem_interior
Brainstem_surface
CaudateNucleus
Cerebellum
Cerebellum_A
Cerebellum_P
Chiasm
Cochlea
Cornea
CorpusCallosum
Fornix
Fovea_rc
Gland_lacrimal
Gland_Pineal
Hippocampus
UPDATE
EEKERS © 2021
CONTOUREKS
2021-02-28
Hippocampus_A
Hippocampus_P
Hypothalamus
Lens
Macula_rc
MedullaOblongata
Midbrain
Optic_nerve
Optic_tract
Orbitofrontal
Pituitary
Pons
Retina
Skin
Spinal cord
Thalamus
Ventricles
VSCC

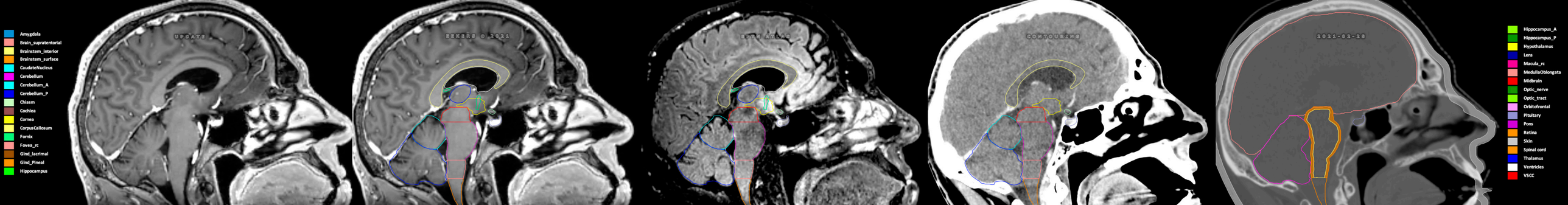

Amygdala
Brain_supratentorial
Brainstem_interior
Brainstem_surface
CaudateNucleus
Cerebellum
Cerebellum_A
Cerebellum_P
Chiasm
Cochlea
Cornea
CorpusCallosum
Fornix
Fovea_rc
Gland_lacrimal
Gland_Pineal
Hippocampus
UPDATE
BERENS © 2021
EPTB ATLAS
CONTOURING
2021-02-28
Hippocampus_A
Hippocampus_P
Hypothalamus
Lens
Macula_rc
MedullaOblongata
Midbrain
Optic_nerve
Optic_tract
Orbitofrontal
Pituitary
Pons
Retina
Skin
Spinal cord
Thalamus
Ventricles
VSCC

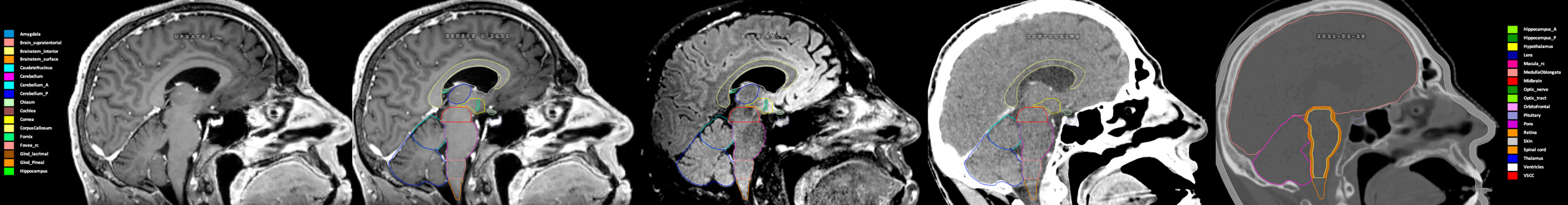

Amygdala
Brain_supratentorial
Brainstem_interior
Brainstem_surface
CaudateNucleus
Cerebellum
Cerebellum_A
Cerebellum_P
Chiasm
Cochlea
Cornea
CorpusCallosum
Fornix
Fovea_rc
Gland_lacrimal
Gland_Pineal
Hippocampus
UPDATE
ELEKTA © 2021
EPYN ATLAS
CONTOURING
2021-02-28
Hippocampus_A
Hippocampus_P
Hypothalamus
Lens
Macula_rc
MedullaOblongata
Midbrain
Optic_nerve
Optic_tract
Orbitofrontal
Pituitary
Pons
Retina
Skin
Spinal cord
Thalamus
Ventricles
VSCC

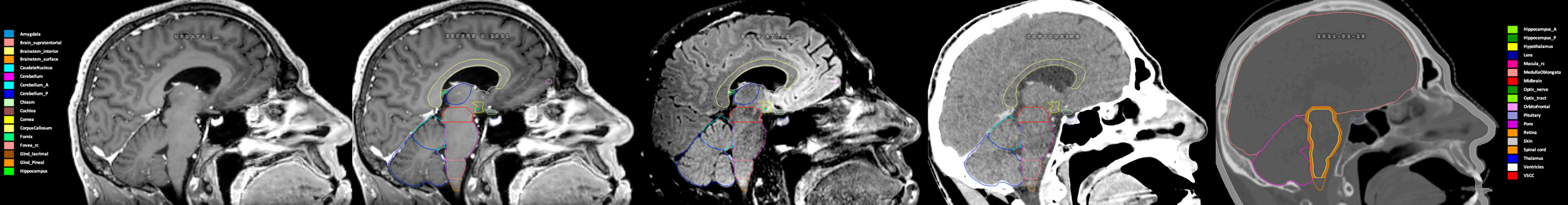

Amygdala
Brain_supratentorial
Brainstem_interior
Brainstem_surface
CaudateNucleus
Cerebellum
Cerebellum_A
Cerebellum_P
Chiasm
Cochlea
Cornea
CorpusCallosum
Fornix
Fovea_rc
Gland_lacrimal
Gland_Pineal
Hippocampus
UPDATE
EEKERS © 2021
EYE ATLAS
CONTOURING
2021-02-28
Hippocampus_A
Hippocampus_P
Hypothalamus
Lens
Macula_rc
MedullaOblongata
Midbrain
Optic_nerve
Optic_tract
Orbitofrontal
Pituitary
Pons
Retina
Skin
Spinal cord
Thalamus
Ventricles
VSCC

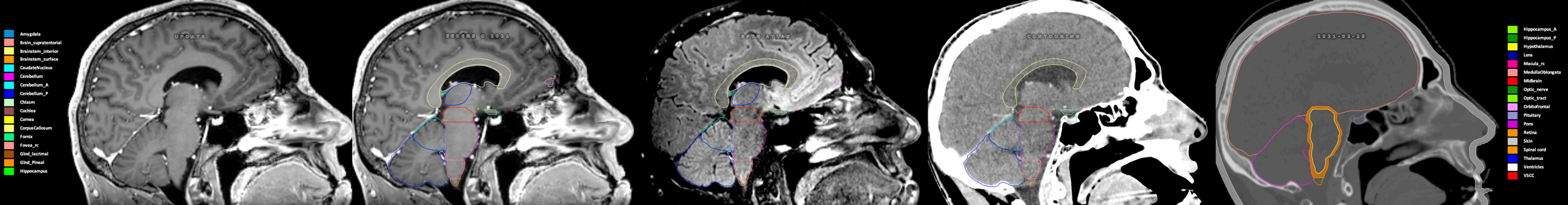

Amygdala
Brain_supratentorial
Brainstem_interior
Brainstem_surface
CaudateNucleus
Cerebellum
Cerebellum_A
Cerebellum_P
Chiasm
Cochlea
Cornea
CorpusCallosum
Fornix
Fovea_rc
Gland_lacrimal
Gland_Pineal
Hippocampus
UPDATE
SEPTEMBER 8 2021
EYES WIDE
CONTOURING
2021-02-28
Hippocampus_A
Hippocampus_P
Hypothalamus
Lens
Macula_rc
MedullaOblongata
Midbrain
Optic_nerve
Optic_tract
Orbitofrontal
Pituitary
Pons
Retina
Skin
Spinal cord
Thalamus
Ventricles
VSCC

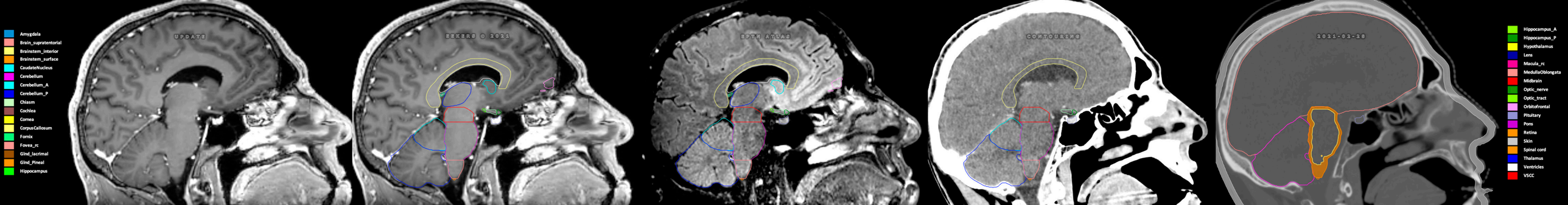

Amygdala
Brain_supratentorial
Brainstem_interior
Brainstem_surface
CaudateNucleus
Cerebellum
Cerebellum_A
Cerebellum_P
Chiasm
Cochlea
Cornea
CorpusCallosum
Fornix
Fovea_rc
Gland_lacrimal
Gland_Pineal
Hippocampus
UPDATE
EEKERS © 2021
EYES AWAY
CONTOURING
2021-02-26
Hippocampus_A
Hippocampus_P
Hypothalamus
Lens
Macula_rc
MedullaOblongata
Midbrain
Optic_nerve
Optic_tract
Orbitofrontal
Pituitary
Pons
Retina
Skin
Spinal cord
Thalamus
Ventricles
VSCC

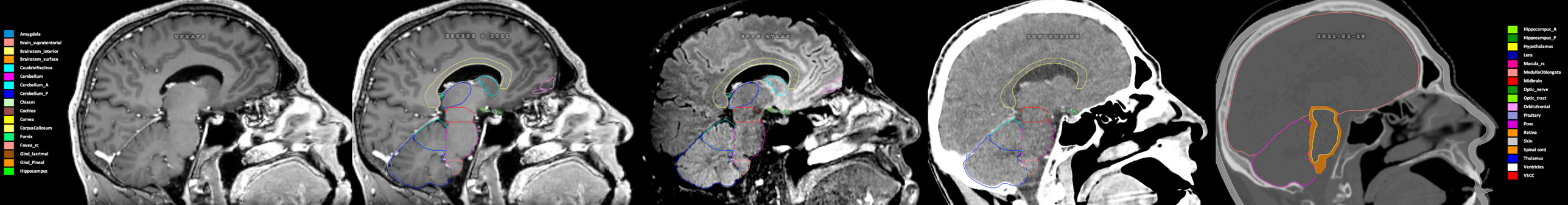

UPDATE
EEKERS © 2021
CONTOUERS
2021-02-26
Amygdala
Brain_supratentorial
Brainstem_interior
Brainstem_surface
CaudateNucleus
Cerebellum
Cerebellum_A
Cerebellum_P
Chiasm
Cochlea
Cornea
CorpusCallosum
Fornix
Fovea_rc
Gland_lacrimal
Gland_Pineal
Hippocampus
Hippocampus_A
Hippocampus_P
Hypothalamus
Lens
Macula_rc
MedullaOblongata
Midbrain
Optic_nerve
Optic_tract
Orbitofrontal
Pituitary
Pons
Retina
Skin
Spinal cord
Thalamus
Ventricles
VSCC

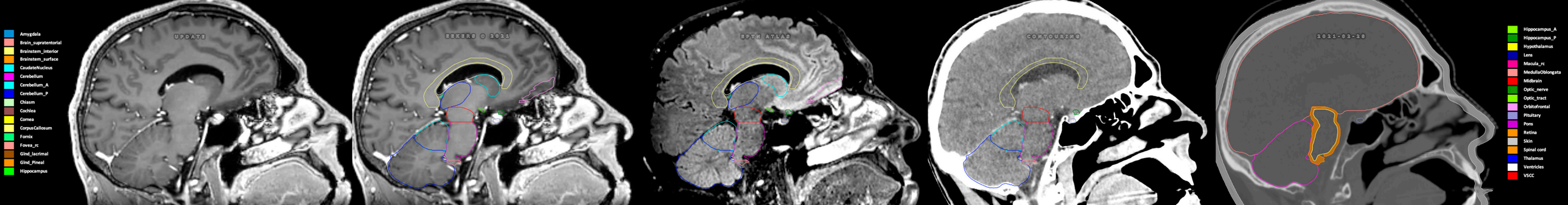

Amygdala
Brain_supratentorial
Brainstem_interior
Brainstem_surface
CaudateNucleus
Cerebellum
Cerebellum_A
Cerebellum_P
Chiasm
Cochlea
Cornea
CorpusCallosum
Fornix
Fovea_rc
Gland_lacrimal
Gland_Pineal
Hippocampus
UPDATE
EEKELS © 2021
EEKELS ATLAS
CONTOUREKE
2021-02-28
Hippocampus_A
Hippocampus_P
Hypothalamus
Lens
Macula_rc
MedullaOblongata
Midbrain
Optic_nerve
Optic_tract
Orbitofrontal
Pituitary
Pons
Retina
Skin
Spinal cord
Thalamus
Ventricles
VSCC

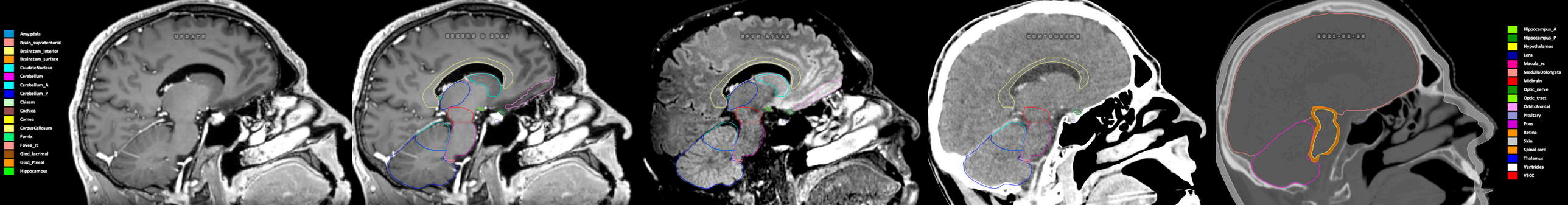

Amygdala
Brain_supratentorial
Brainstem_interior
Brainstem_surface
CaudateNucleus
Cerebellum
Cerebellum_A
Cerebellum_P
Chiasm
Cochlea
Cornea
CorpusCallosum
Fornix
Fovea_rc
Gland_lacrimal
Gland_Pineal
Hippocampus
UPDATE
EEKERS © 2021
EYE ATLAS
CONTOURING
2021-02-28
Hippocampus_A
Hippocampus_P
Hypothalamus
Lens
Macula_rc
MedullaOblongata
Midbrain
Optic_nerve
Optic_tract
Orbitofrontal
Pituitary
Pons
Retina
Skin
Spinal cord
Thalamus
Ventricles
VSCC

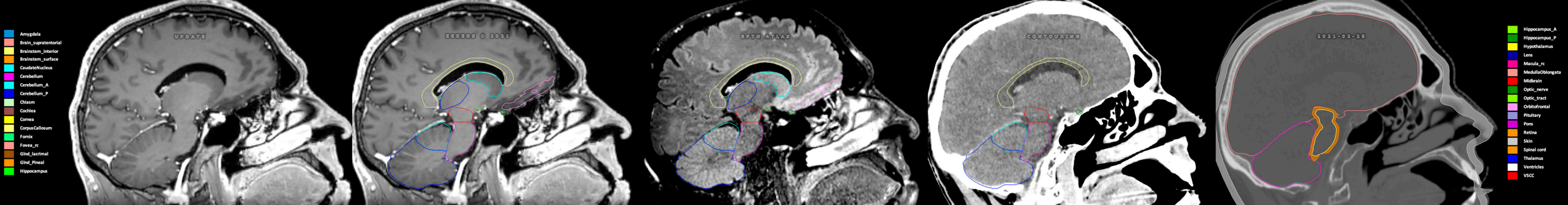

Amygdala
Brain_supratentorial
Brainstem_interior
Brainstem_surface
CaudateNucleus
Cerebellum
Cerebellum_A
Cerebellum_P
Chiasm
Cochlea
Cornea
CorpusCallosum
Fornix
Fovea_rc
Gland_lacrimal
Gland_Pineal
Hippocampus
UPDATE
EKEKES © 2021
EPTH ATLAS
CONTOUREKE
2021-02-28
Hippocampus_A
Hippocampus_P
Hypothalamus
Lens
Macula_rc
MedullaOblongata
Midbrain
Optic_nerve
Optic_tract
Orbitofrontal
Pituitary
Pons
Retina
Skin
Spinal cord
Thalamus
Ventricles
VSCC

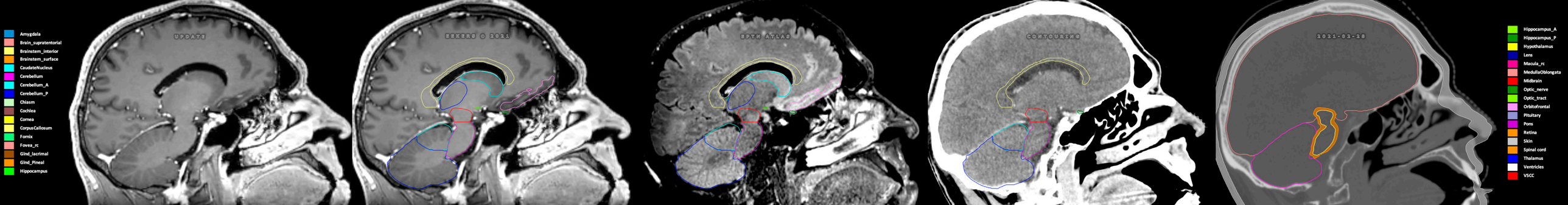

Amygdala
Brain_supratentorial
Brainstem_interior
Brainstem_surface
CaudateNucleus
Cerebellum
Cerebellum_A
Cerebellum_P
Chiasm
Cochlea
Cornea
CorpusCallosum
Fornix
Fovea_rc
Gland_lacrimal
Gland_Pineal
Hippocampus
UPDATE
SEKERS © 2021
EPTN ATLAS
CONTOURING
2021-02-28
Hippocampus_A
Hippocampus_P
Hypothalamus
Lens
Macula_rc
MedullaOblongata
Midbrain
Optic_nerve
Optic_tract
Orbitofrontal
Pituitary
Pons
Retina
Skin
Spinal cord
Thalamus
Ventricles
VSCC

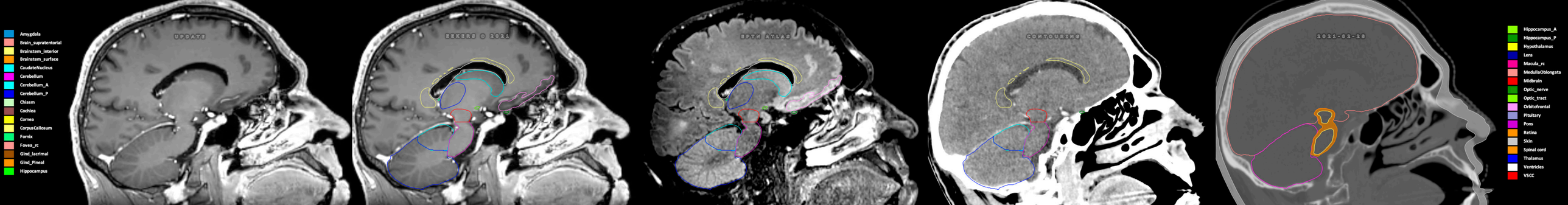

Amygdala
Brain_supratentorial
Brainstem_interior
Brainstem_surface
CaudateNucleus
Cerebellum
Cerebellum_A
Cerebellum_P
Chiasm
Cochlea
Cornea
CorpusCallosum
Fornix
Fovea_rc
Gland_lacrimal
Gland_Pineal
Hippocampus
UPDATE
EKERS © 2021
EPTH ATLAS
CONTOURING
2021-02-28
Hippocampus_A
Hippocampus_P
Hypothalamus
Lens
Macula_rc
MedullaOblongata
Midbrain
Optic_nerve
Optic_tract
Orbitofrontal
Pituitary
Pons
Retina
Skin
Spinal cord
Thalamus
Ventricles
VSCC

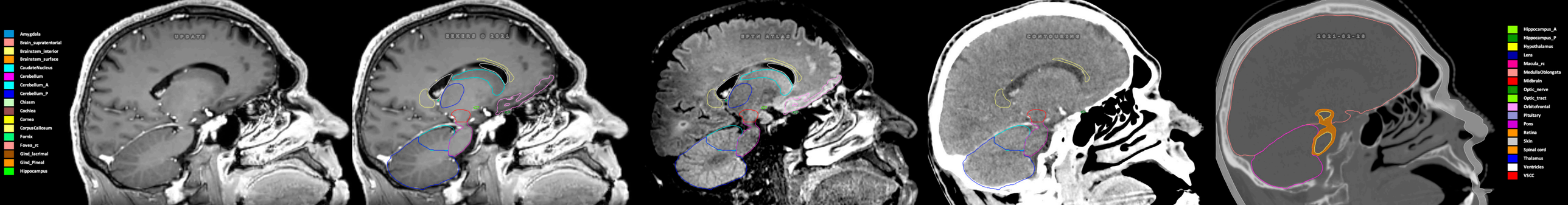

Amygdala
Brain_supratentorial
Brainstem_interior
Brainstem_surface
CaudateNucleus
Cerebellum
Cerebellum_A
Cerebellum_P
Chiasm
Cochlea
Cornea
CorpusCallosum
Fornix
Fovea_rc
Gland_lacrimal
Gland_Pineal
Hippocampus
UPDATE
EKKENS © 2021
EPTH ATLAS
CONTOURING
2021-02-28
Hippocampus_A
Hippocampus_P
Hypothalamus
Lens
Macula_rc
MedullaOblongata
Midbrain
Optic_nerve
Optic_tract
Orbitofrontal
Pituitary
Pons
Retina
Skin
Spinal cord
Thalamus
Ventricles
VSCC

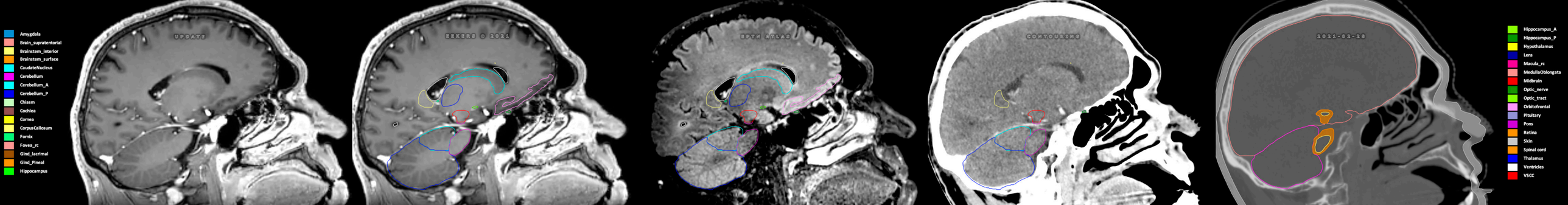

Amygdala
Brain_supratentorial
Brainstem_interior
Brainstem_surface
CaudateNucleus
Cerebellum
Cerebellum_A
Cerebellum_P
Chiasm
Cochlea
Cornea
CorpusCallosum
Fornix
Fovea_rc
Gland_lacrimal
Gland_Pineal
Hippocampus
UPDATE
EEKERS © 2021
EPTH ATLAS
CONTOURING
2021-02-26
Hippocampus_A
Hippocampus_P
Hypothalamus
Lens
Macula_rc
MedullaOblongata
Midbrain
Optic_nerve
Optic_tract
Orbitofrontal
Pituitary
Pons
Retina
Skin
Spinal cord
Thalamus
Ventricles
VSCC

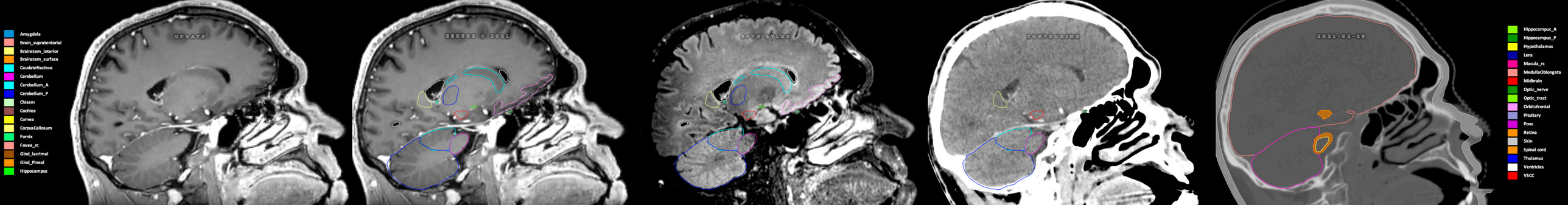

Amygdala
Brain_supratentorial
Brainstem_interior
Brainstem_surface
CaudateNucleus
Cerebellum
Cerebellum_A
Cerebellum_P
Chiasm
Cochlea
Cornea
CorpusCallosum
Fornix
Fovea_rc
Gland_lacrimal
Gland_Pineal
Hippocampus
UPDATE
EKKENS © 2021
EPTH ATLAS
CONTOURING
2021-02-28
Hippocampus_A
Hippocampus_P
Hypothalamus
Lens
Macula_rc
MedullaOblongata
Midbrain
Optic_nerve
Optic_tract
Orbitofrontal
Pituitary
Pons
Retina
Skin
Spinal cord
Thalamus
Ventricles
VSCC

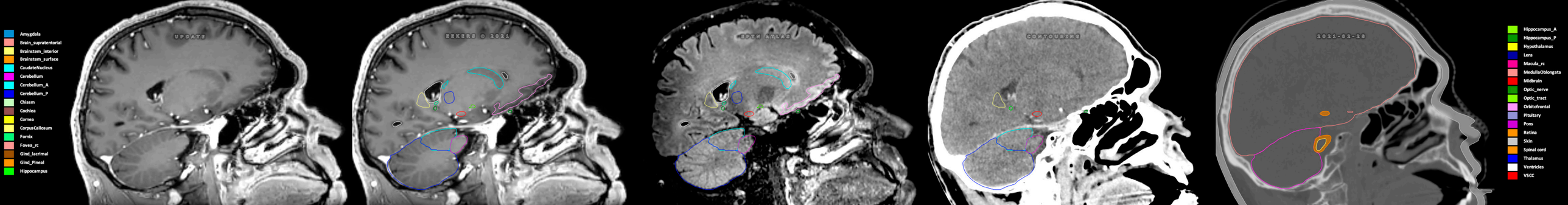

Amygdala
Brain_supratentorial
Brainstem_interior
Brainstem_surface
CaudateNucleus
Cerebellum
Cerebellum_A
Cerebellum_P
Chiasm
Cochlea
Cornea
CorpusCallosum
Fornix
Fovea_rc
Gland_lacrimal
Gland_Pineal
Hippocampus
UPDATE
EEKERS © 2021
EPTH ATLAS
CONTOUREK®
2021-02-28
Hippocampus_A
Hippocampus_P
Hypothalamus
Lens
Macula_rc
MedullaOblongata
Midbrain
Optic_nerve
Optic_tract
Orbitofrontal
Pituitary
Pons
Retina
Skin
Spinal cord
Thalamus
Ventricles
VSCC

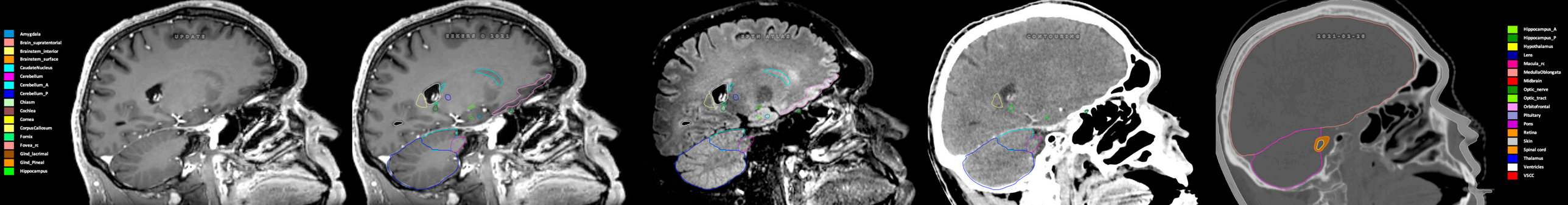

Amygdala
Brain_supratentorial
Brainstem_interior
Brainstem_surface
CaudateNucleus
Cerebellum
Cerebellum_A
Cerebellum_P
Chiasm
Cochlea
Cornea
CorpusCallosum
Fornix
Fovea_rc
Gland_lacrimal
Gland_Pineal
Hippocampus
UPDATE
EEKERS © 2021
EPTH ATLAS
CONTOUREK©
2021-02-26
Hippocampus_A
Hippocampus_P
Hypothalamus
Lens
Macula_rc
MedullaOblongata
Midbrain
Optic_nerve
Optic_tract
Orbitofrontal
Pituitary
Pons
Retina
Skin
Spinal cord
Thalamus
Ventricles
VSCC

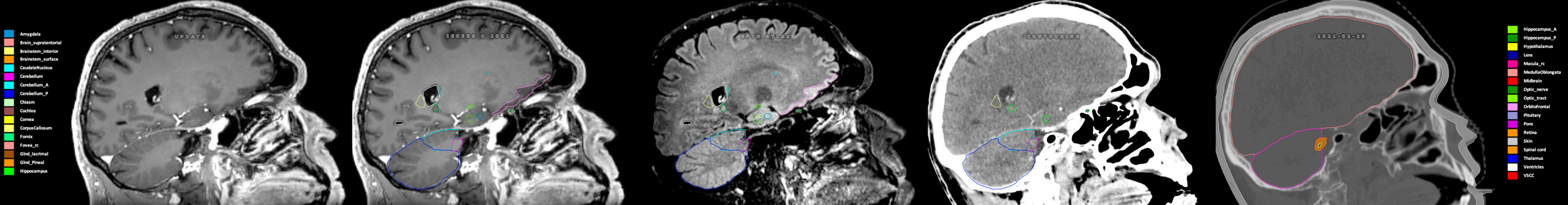

Amygdala
Brain_supratentorial
Brainstem_interior
Brainstem_surface
CaudateNucleus
Cerebellum
Cerebellum_A
Cerebellum_P
Chiasm
Cochlea
Cornea
CorpusCallosum
Fornix
Fovea_rc
Gland_lacrimal
Gland_Pineal
Hippocampus
UPDATE
EKEKE8 © 2021
EPTH ATLAS
CONTOUREKE
2021-02-28
Hippocampus_A
Hippocampus_P
Hypothalamus
Lens
Macula_rc
MedullaOblongata
Midbrain
Optic_nerve
Optic_tract
Orbitofrontal
Pituitary
Pons
Retina
Skin
Spinal cord
Thalamus
Ventricles
VSCC

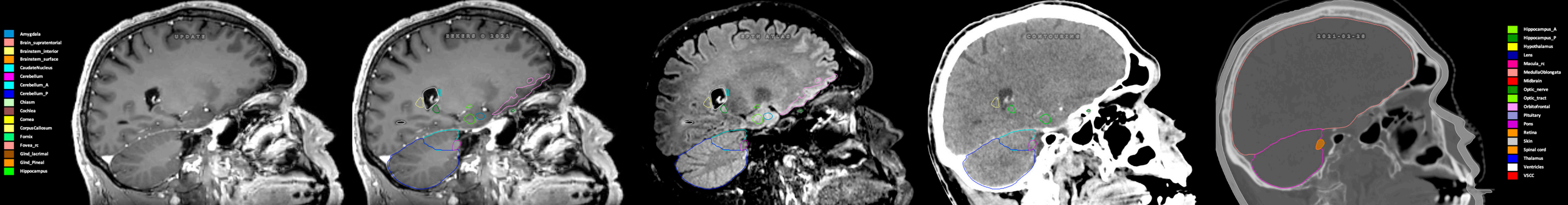

Amygdala
Brain_supratentorial
Brainstem_interior
Brainstem_surface
CaudateNucleus
Cerebellum
Cerebellum_A
Cerebellum_P
Chiasm
Cochlea
Cornea
CorpusCallosum
Fornix
Fovea_rc
Gland_lacrimal
Gland_Pineal
Hippocampus
UPDATE
EPTH ATLAS
CONTOUREK8
2021-02-26
Hippocampus_A
Hippocampus_P
Hypothalamus
Lens
Macula_rc
MedullaOblongata
Midbrain
Optic_nerve
Optic_tract
Orbitofrontal
Pituitary
Pons
Retina
Skin
Spinal cord
Thalamus
Ventricles
VSCC

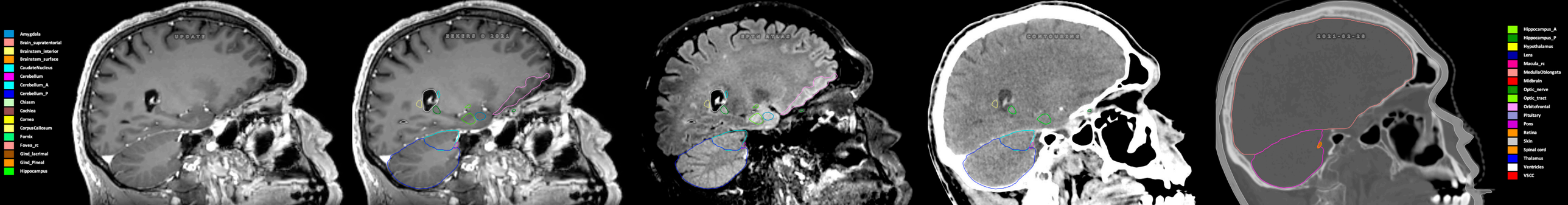

Amygdala
Brain_supratentorial
Brainstem_interior
Brainstem_surface
CaudateNucleus
Cerebellum
Cerebellum_A
Cerebellum_P
Chiasm
Cochlea
Cornea
CorpusCallosum
Fornix
Fovea_rc
Gland_lacrimal
Gland_Pineal
Hippocampus
UPDATE
EBKERS © 2021
EPTH ATLAS
CONTOURING
2021-02-28
Hippocampus_A
Hippocampus_P
Hypothalamus
Lens
Macula_rc
MedullaOblongata
Midbrain
Optic_nerve
Optic_tract
Orbitofrontal
Pituitary
Pons
Retina
Skin
Spinal cord
Thalamus
Ventricles
VSCC

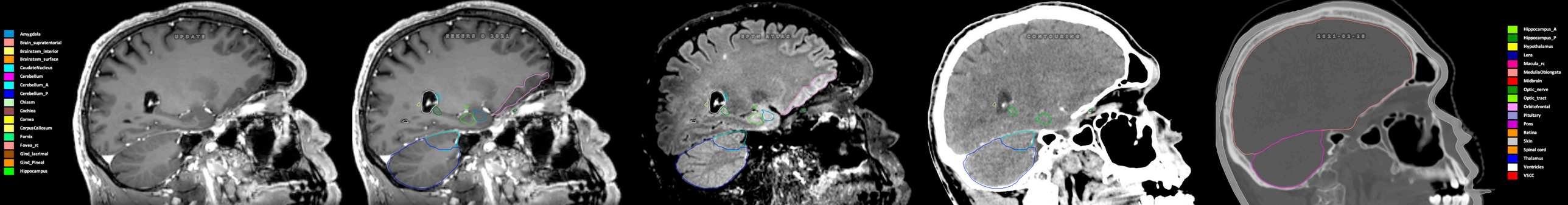

Amygdala
Brain_supratentorial
Brainstem_interior
Brainstem_surface
CaudateNucleus
Cerebellum
Cerebellum_A
Cerebellum_P
Chiasm
Cochlea
Cornea
CorpusCallosum
Fornix
Fovea_rc
Gland_lacrimal
Gland_Pineal
Hippocampus
UPDATE
EEKERS © 2021
EPTH ATLAS
CONTOURERS
2021-02-26
Hippocampus_A
Hippocampus_P
Hypothalamus
Lens
Macula_rc
MedullaOblongata
Midbrain
Optic_nerve
Optic_tract
Orbitofrontal
Pituitary
Pons
Retina
Skin
Spinal cord
Thalamus
Ventricles
VSCC

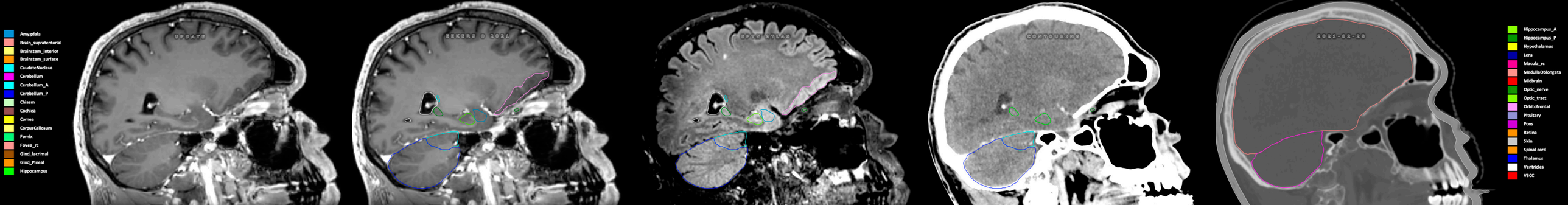

Amygdala
Brain_supratentorial
Brainstem_interior
Brainstem_surface
CaudateNucleus
Cerebellum
Cerebellum_A
Cerebellum_P
Chiasm
Cochlea
Cornea
CorpusCallosum
Fornix
Fovea_rc
Gland_lacrimal
Gland_Pineal
Hippocampus
UPDATE
EBRAINS © 2021
BATH ATLAS
CONTOURING
2021-02-26
Hippocampus_A
Hippocampus_P
Hypothalamus
Lens
Macula_rc
MedullaOblongata
Midbrain
Optic_nerve
Optic_tract
Orbitofrontal
Pituitary
Pons
Retina
Skin
Spinal cord
Thalamus
Ventricles
VSCC

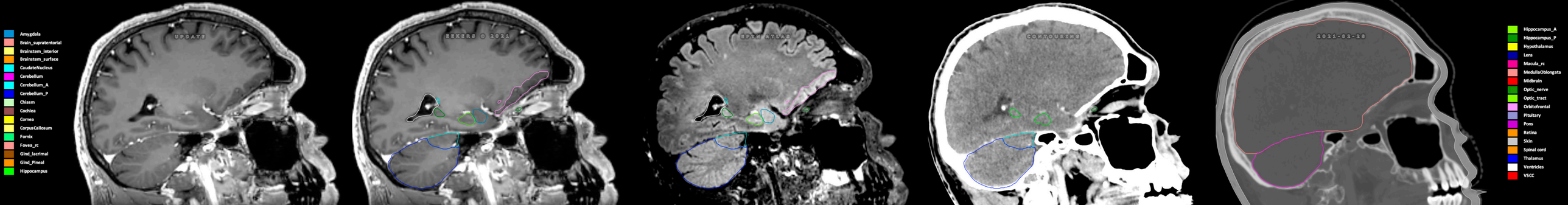

Amygdala
Brain_supratentorial
Brainstem_interior
Brainstem_surface
CaudateNucleus
Cerebellum
Cerebellum_A
Cerebellum_P
Chiasm
Cochlea
Cornea
CorpusCallosum
Fornix
Fovea_rc
Gland_lacrimal
Gland_Pineal
Hippocampus
UPDATE
EKEKES © 2021
EPTH ATLAS
CONTOUREKS
2021-02-28
Hippocampus_A
Hippocampus_P
Hypothalamus
Lens
Macula_rc
MedullaOblongata
Midbrain
Optic_nerve
Optic_tract
Orbitofrontal
Pituitary
Pons
Retina
Skin
Spinal cord
Thalamus
Ventricles
VSCC

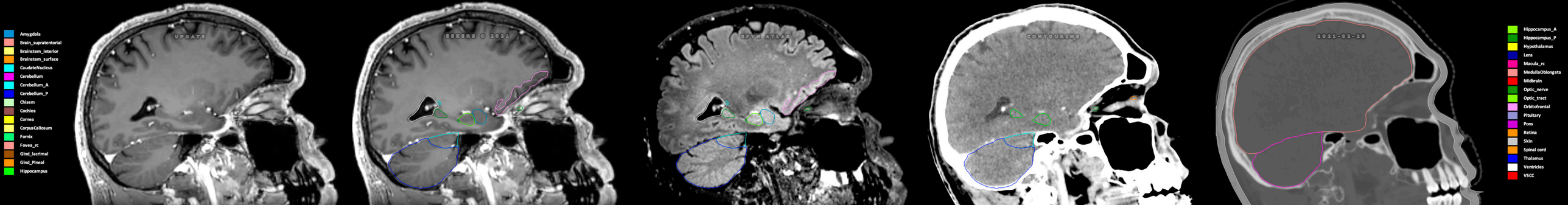

Amygdala
Brain_supratentorial
Brainstem_interior
Brainstem_surface
CaudateNucleus
Cerebellum
Cerebellum_A
Cerebellum_P
Chiasm
Cochlea
Cornea
CorpusCallosum
Fornix
Fovea_rc
Gland_lacrimal
Gland_Pineal
Hippocampus
UPDATE
EKERS © 2021
EPTH ATLAS
CONTOURING
2021-02-26
Hippocampus_A
Hippocampus_P
Hypothalamus
Lens
Macula_rc
MedullaOblongata
Midbrain
Optic_nerve
Optic_tract
Orbitofrontal
Pituitary
Pons
Retina
Skin
Spinal cord
Thalamus
Ventricles
VSCC

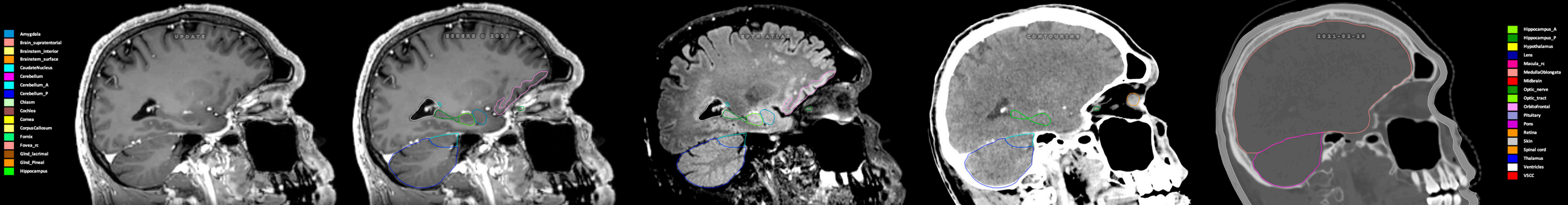

Amygdala
Brain_supratentorial
Brainstem_interior
Brainstem_surface
CaudateNucleus
Cerebellum
Cerebellum_A
Cerebellum_P
Chiasm
Cochlea
Cornea
CorpusCallosum
Fornix
Fovea_rc
Gland_lacrimal
Gland_Pineal
Hippocampus
UPDATE
EKEKES © 2021
EPTH ATLAS
CONTOURING
2021-02-28
Hippocampus_A
Hippocampus_P
Hypothalamus
Lens
Macula_rc
MedullaOblongata
Midbrain
Optic_nerve
Optic_tract
Orbitofrontal
Pituitary
Pons
Retina
Skin
Spinal cord
Thalamus
Ventricles
VSCC

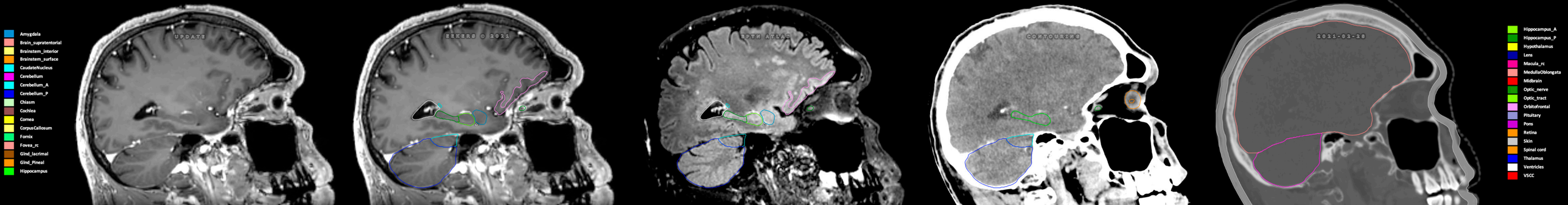

Amygdala
Brain_supratentorial
Brainstem_interior
Brainstem_surface
CaudateNucleus
Cerebellum
Cerebellum_A
Cerebellum_P
Chiasm
Cochlea
Cornea
CorpusCallosum
Fornix
Fovea_rc
Gland_lacrimal
Gland_Pineal
Hippocampus
UPDATE
HEKERS © 2021
EPTN ATLAS
CONTOURING
2021-02-28
Hippocampus_A
Hippocampus_P
Hypothalamus
Lens
Macula_rc
MedullaOblongata
Midbrain
Optic_nerve
Optic_tract
Orbitofrontal
Pituitary
Pons
Retina
Skin
Spinal cord
Thalamus
Ventricles
VSCC

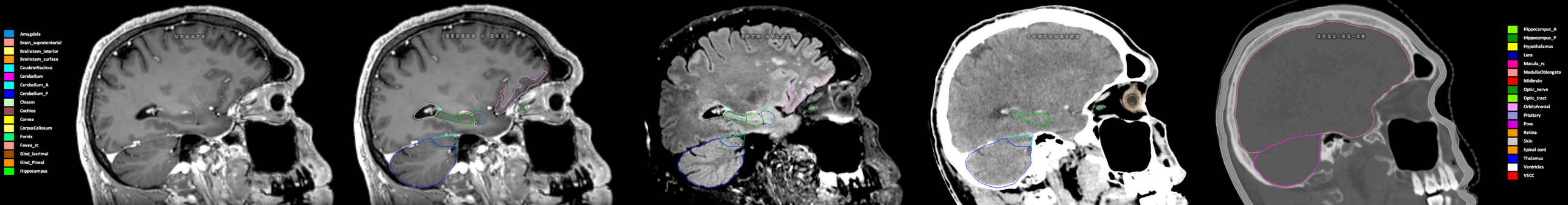

Amygdala
Brain_supratentorial
Brainstem_interior
Brainstem_surface
CaudateNucleus
Cerebellum
Cerebellum_A
Cerebellum_P
Chiasm
Cochlea
Cornea
CorpusCallosum
Fornix
Fovea_rc
Gland_lacrimal
Gland_Pineal
Hippocampus
UPDATE
EEKERS © 2021
EPTH ATLAS
CONTOURING
2021-02-28
Hippocampus_A
Hippocampus_P
Hypothalamus
Lens
Macula_rc
MedullaOblongata
Midbrain
Optic_nerve
Optic_tract
Orbitofrontal
Pituitary
Pons
Retina
Skin
Spinal cord
Thalamus
Ventricles
VSCC

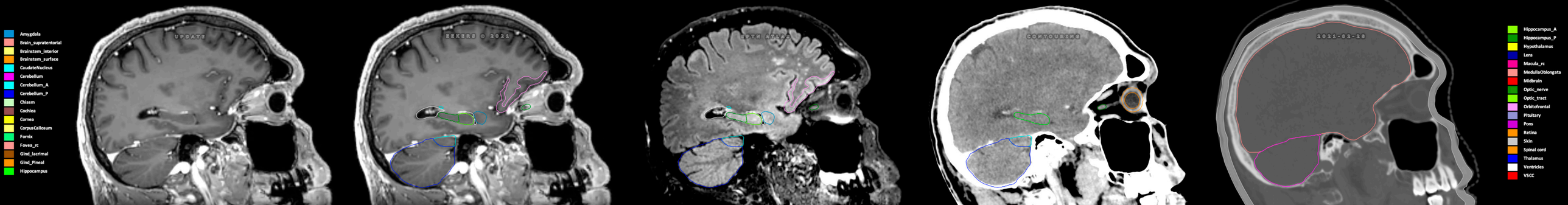

UPDATE
EEKERS © 2021
EPTH ATLAS
CONTOUREKS
2021-02-26
Amygdala
Brain_supratentorial
Brainstem_interior
Brainstem_surface
CaudateNucleus
Cerebellum
Cerebellum_A
Cerebellum_P
Chiasm
Cochlea
Cornea
CorpusCallosum
Fornix
Fovea_rc
Gland_lacrimal
Gland_Pineal
Hippocampus
Hippocampus_A
Hippocampus_P
Hypothalamus
Lens
Macula_rc
MedullaOblongata
Midbrain
Optic_nerve
Optic_tract
Orbitofrontal
Pituitary
Pons
Retina
Skin
Spinal cord
Thalamus
Ventricles
VSCC

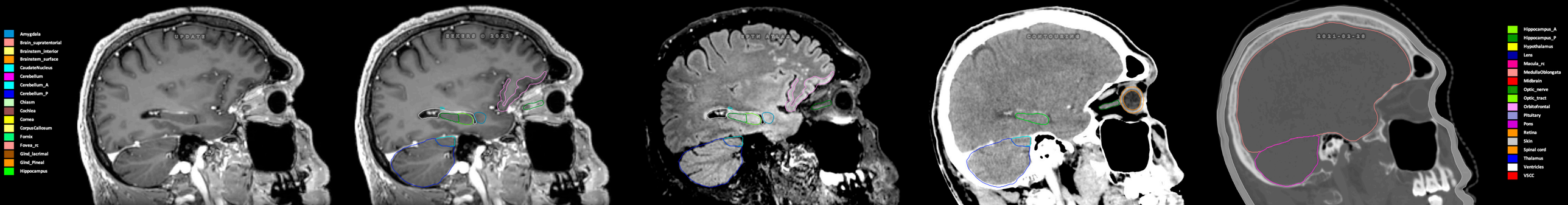

Amygdala
Brain_supratentorial
Brainstem_interior
Brainstem_surface
CaudateNucleus
Cerebellum
Cerebellum_A
Cerebellum_P
Chiasm
Cochlea
Cornea
CorpusCallosum
Fornix
Fovea_rc
Gland_lacrimal
Gland_Pineal
Hippocampus
UPDATE
EEKERS © 2021
EPTN ATLAS
CONTOURING
2021-02-28
Hippocampus_A
Hippocampus_P
Hypothalamus
Lens
Macula_rc
MedullaOblongata
Midbrain
Optic_nerve
Optic_tract
Orbitofrontal
Pituitary
Pons
Retina
Skin
Spinal cord
Thalamus
Ventricles
VSCC

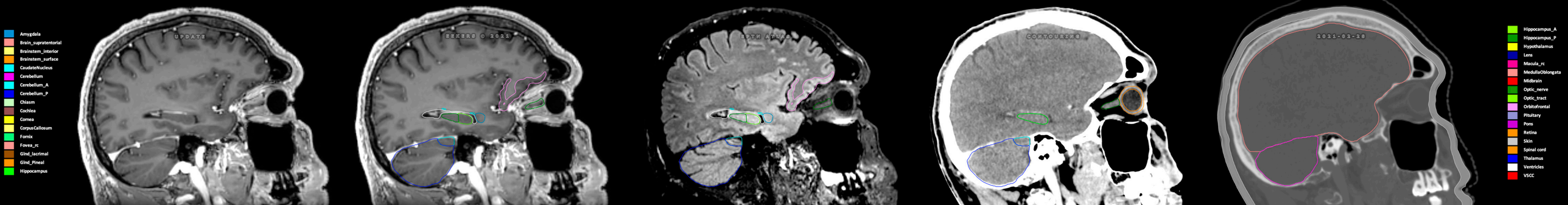

Amygdala
Brain_supratentorial
Brainstem_interior
Brainstem_surface
CaudateNucleus
Cerebellum
Cerebellum_A
Cerebellum_P
Chiasm
Cochlea
Cornea
CorpusCallosum
Fornix
Fovea_rc
Gland_lacrimal
Gland_Pineal
Hippocampus
UPDATE
EEKERS © 2021
EPTH ATLA
CONTOUREKS
2021-02-28
Hippocampus_A
Hippocampus_P
Hypothalamus
Lens
Macula_rc
MedullaOblongata
Midbrain
Optic_nerve
Optic_tract
Orbitofrontal
Pituitary
Pons
Retina
Skin
Spinal cord
Thalamus
Ventricles
VSCC


Amygdala
Brain_supratentorial
Brainstem_interior
Brainstem_surface
CaudateNucleus
Cerebellum
Cerebellum_A
Cerebellum_P
Chiasm
Cochlea
Cornea
CorpusCallosum
Fornix
Fovea_rc
Gland_lacrimal
Gland_Pineal
Hippocampus
UPDATE
EEKERS © 2021
SPTH ATLAS
CONTOUREKS
2021-02-28
Hippocampus_A
Hippocampus_P
Hypothalamus
Lens
Macula_rc
MedullaOblongata
Midbrain
Optic_nerve
Optic_tract
Orbitofrontal
Pituitary
Pons
Retina
Skin
Spinal cord
Thalamus
Ventricles
VSCC

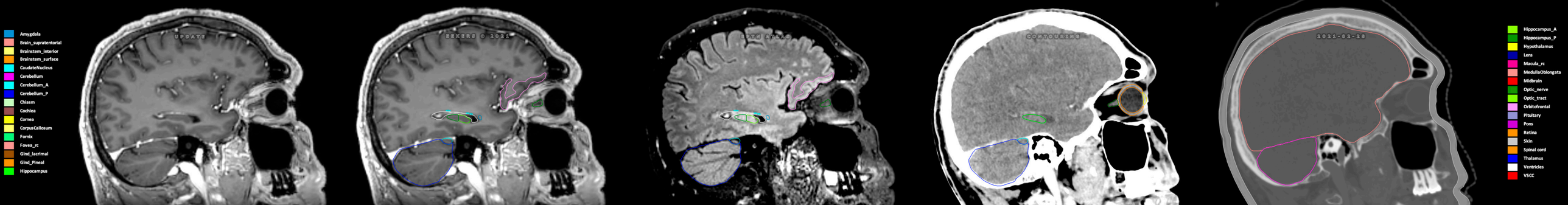

Amygdala
Brain_supratentorial
Brainstem_interior
Brainstem_surface
CaudateNucleus
Cerebellum
Cerebellum_A
Cerebellum_P
Chiasm
Cochlea
Cornea
CorpusCallosum
Fornix
Fovea_rc
Gland_lacrimal
Gland_Pineal
Hippocampus
UPDATE
EKERS © 2021
EPTH ATLAS
CONTOURER4
2021-02-28
Hippocampus_A
Hippocampus_P
Hypothalamus
Lens
Macula_rc
MedullaOblongata
Midbrain
Optic_nerve
Optic_tract
Orbitofrontal
Pituitary
Pons
Retina
Skin
Spinal cord
Thalamus
Ventricles
VSCC

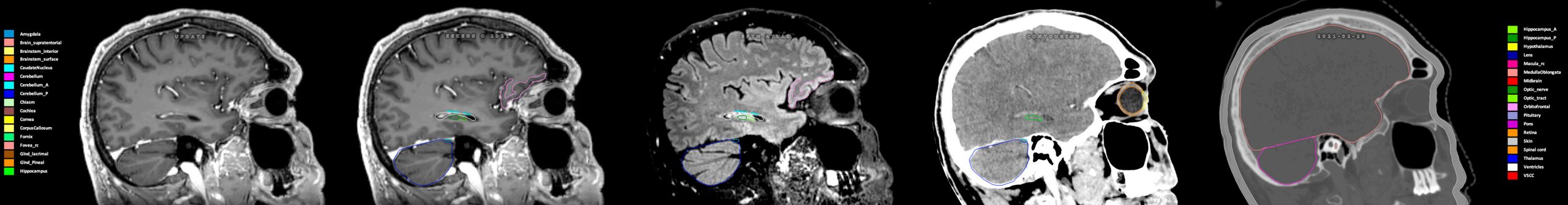

Amygdala
Brain_supratentorial
Brainstem_interior
Brainstem_surface
CaudateNucleus
Cerebellum
Cerebellum_A
Cerebellum_P
Chiasm
Cochlea
Cornea
CorpusCallosum
Fornix
Fovea_rc
Gland_lacrimal
Gland_Pineal
Hippocampus
UPDATE
EKERS © 2021
EPTH ATLAS
CONTOUREKS
2021-02-28
Hippocampus_A
Hippocampus_P
Hypothalamus
Lens
Macula_rc
MedullaOblongata
Midbrain
Optic_nerve
Optic_tract
Orbitofrontal
Pituitary
Pons
Retina
Skin
Spinal cord
Thalamus
Ventricles
VSCC

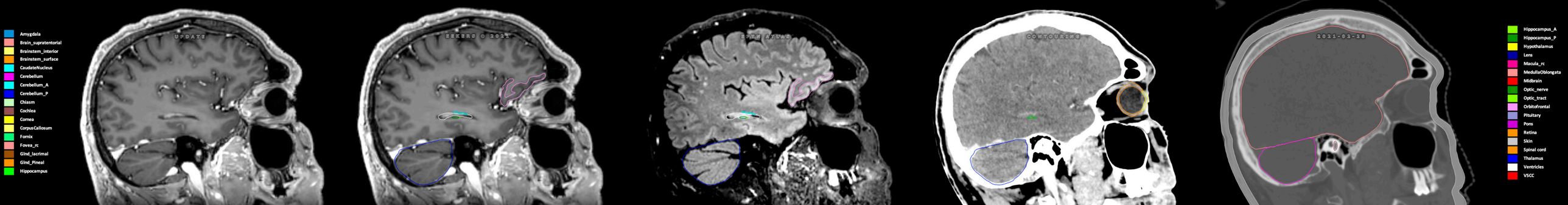

Amygdala
Brain_supratentorial
Brainstem_interior
Brainstem_surface
CaudateNucleus
Cerebellum
Cerebellum_A
Cerebellum_P
Chiasm
Cochlea
Cornea
CorpusCallosum
Fornix
Fovea_rc
Gland_lacrimal
Gland_Pineal
Hippocampus
UPDATE
HEKERS © 2021
EPTH ATLAS
CONTOUREMS
2021-02-28
Hippocampus_A
Hippocampus_P
Hypothalamus
Lens
Macula_rc
MedullaOblongata
Midbrain
Optic_nerve
Optic_tract
Orbitofrontal
Pituitary
Pons
Retina
Skin
Spinal cord
Thalamus
Ventricles
VSCC

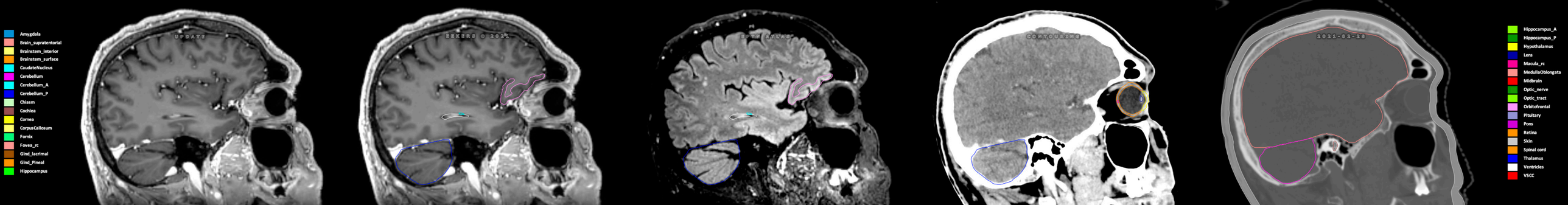

Amygdala
Brain_supratentorial
Brainstem_interior
Brainstem_surface
CaudateNucleus
Cerebellum
Cerebellum_A
Cerebellum_P
Chiasm
Cochlea
Cornea
CorpusCallosum
Fornix
Fovea_rc
Gland_lacrimal
Gland_Pineal
Hippocampus
UPDATE
EKKER © 2021
EPTH ATLAS
CONTOURING
2021-02-28
Hippocampus_A
Hippocampus_P
Hypothalamus
Lens
Macula_rc
MedullaOblongata
Midbrain
Optic_nerve
Optic_tract
Orbitofrontal
Pituitary
Pons
Retina
Skin
Spinal cord
Thalamus
Ventricles
VSCC

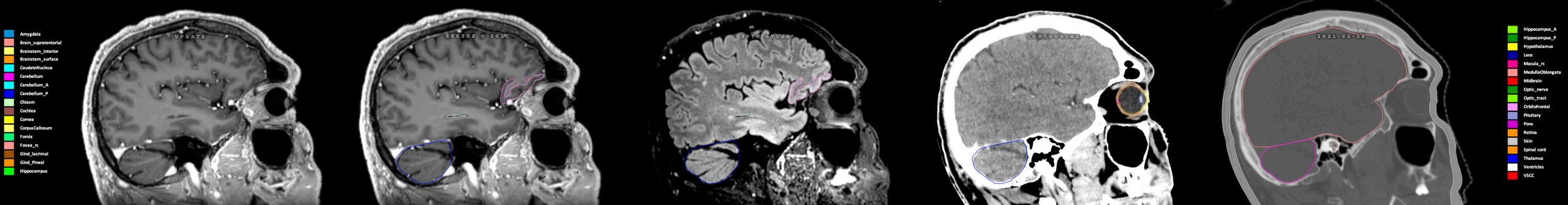

Amygdala
Brain_supratentorial
Brainstem_interior
Brainstem_surface
CaudateNucleus
Cerebellum
Cerebellum_A
Cerebellum_P
Chiasm
Cochlea
Cornea
CorpusCallosum
Fornix
Fovea_rc
Gland_lacrimal
Gland_Pineal
Hippocampus
UPDATE
EKEKES © 2021
EPTH ATLAS
CONTOUREKE
2021-02-28
Hippocampus_A
Hippocampus_P
Hypothalamus
Lens
Macula_rc
MedullaOblongata
Midbrain
Optic_nerve
Optic_tract
Orbitofrontal
Pituitary
Pons
Retina
Skin
Spinal cord
Thalamus
Ventricles
VSCC

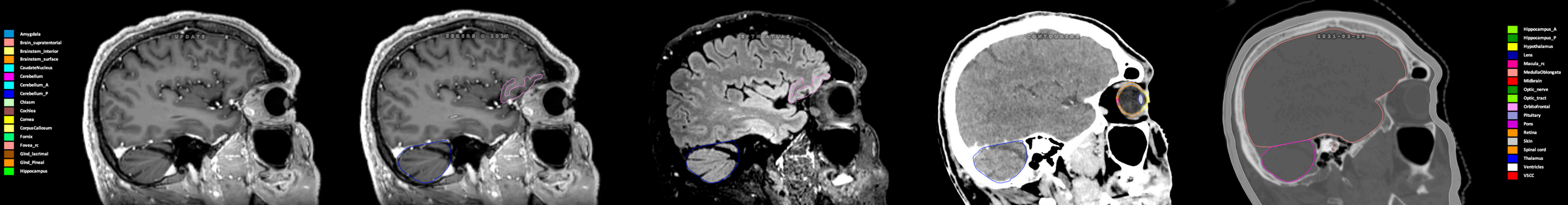

Amygdala
Brain_supratentorial
Brainstem_interior
Brainstem_surface
CaudateNucleus
Cerebellum
Cerebellum_A
Cerebellum_P
Chiasm
Cochlea
Cornea
CorpusCallosum
Fornix
Fovea_rc
Gland_lacrimal
Gland_Pineal
Hippocampus
UPDATE
EKHER © 2021
EKTH ATLAS
CONTOUREKH
2021-02-28
Hippocampus_A
Hippocampus_P
Hypothalamus
Lens
Macula_rc
MedullaOblongata
Midbrain
Optic_nerve
Optic_tract
Orbitofrontal
Pituitary
Pons
Retina
Skin
Spinal cord
Thalamus
Ventricles
VSCC

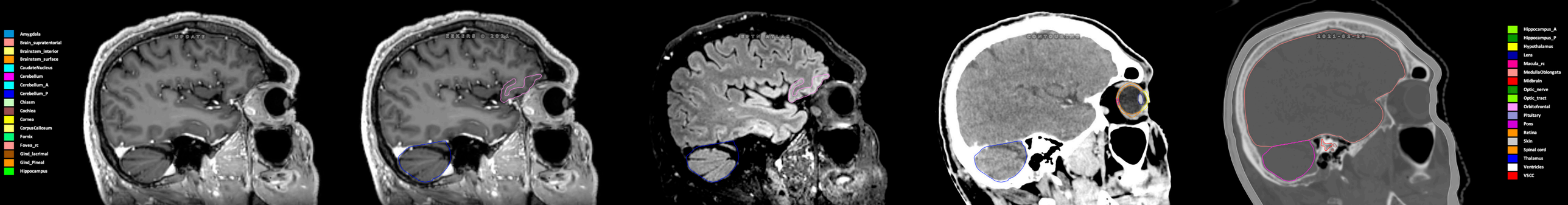

Amygdala
Brain_supratentorial
Brainstem_interior
Brainstem_surface
CaudateNucleus
Cerebellum
Cerebellum_A
Cerebellum_P
Chiasm
Cochlea
Cornea
CorpusCallosum
Fornix
Fovea_rc
Gland_lacrimal
Gland_Pineal
Hippocampus
UPDATE
EKERS © 2021
ROTH ATLAS
CONTOURERS
2021-02-28
Hippocampus_A
Hippocampus_P
Hypothalamus
Lens
Macula_rc
MedullaOblongata
Midbrain
Optic_nerve
Optic_tract
Orbitofrontal
Pituitary
Pons
Retina
Skin
Spinal cord
Thalamus
Ventricles
VSCC

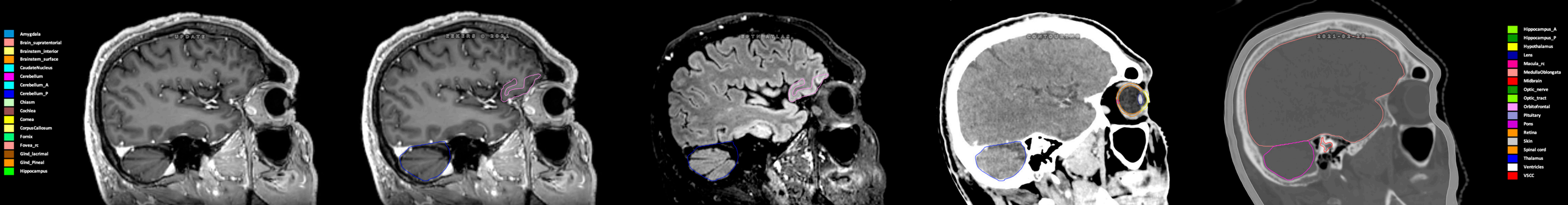

Amygdala
Brain_supratentorial
Brainstem_interior
Brainstem_surface
CaudateNucleus
Cerebellum
Cerebellum_A
Cerebellum_P
Chiasm
Cochlea
Cornea
CorpusCallosum
Fornix
Fovea_rc
Gland_lacrimal
Gland_Pineal
Hippocampus
UPDATE
EKEKEKE

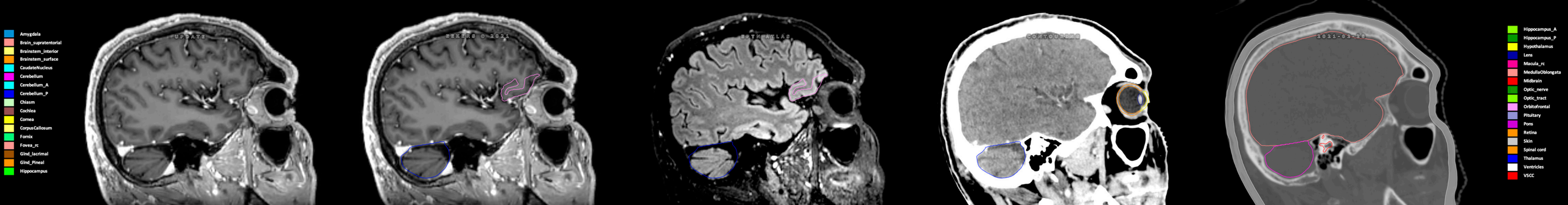

Amygdala
Brain_supratentorial
Brainstem_interior
Brainstem_surface
CaudateNucleus
Cerebellum
Cerebellum_A
Cerebellum_P
Chiasm
Cochlea
Cornea
CorpusCallosum
Fornix
Fovea_rc
Gland_lacrimal
Gland_Pineal
Hippocampus
UPDATE
EKERS © 2021
EPTN ATLAS
CONTOURING
2021-02-28
Hippocampus_A
Hippocampus_P
Hypothalamus
Lens
Macula_rc
MedullaOblongata
Midbrain
Optic_nerve
Optic_tract
Orbitofrontal
Pituitary
Pons
Retina
Skin
Spinal cord
Thalamus
Ventricles
VSCC

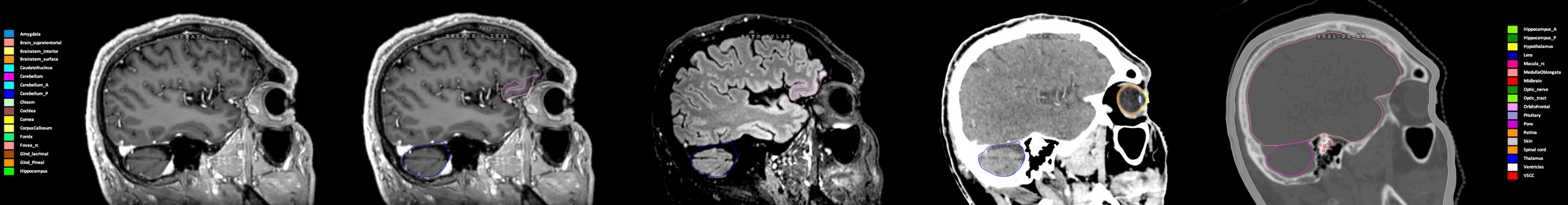

Amygdala
Brain_supratentorial
Brainstem_interior
Brainstem_surface
CaudateNucleus
Cerebellum
Cerebellum_A
Cerebellum_P
Chiasm
Cochlea
Cornea
CorpusCallosum
Fornix
Fovea_rc
Gland_lacrimal
Gland_Pineal
Hippocampus
UPDATE
MEKERS © 2021
EPIC ATLAS
CONTOURING
2021-02-28
Hippocampus_A
Hippocampus_P
Hypothalamus
Lens
Macula_rc
MedullaOblongata
Midbrain
Optic_nerve
Optic_tract
Orbitofrontal
Pituitary
Pons
Retina
Skin
Spinal cord
Thalamus
Ventricles
VSCC

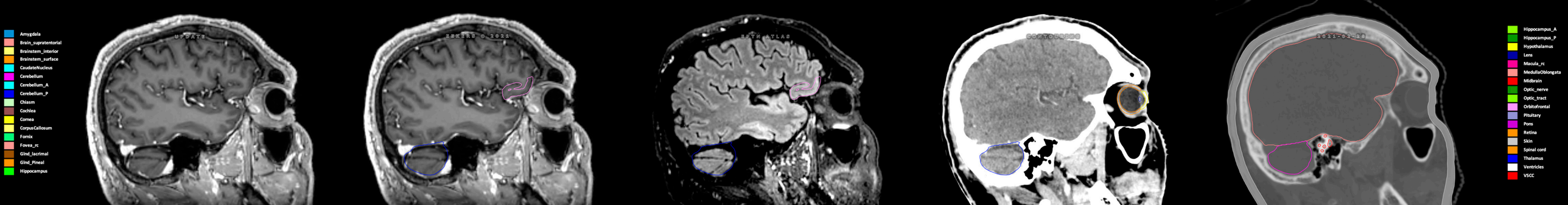

Amygdala
Brain_supratentorial
Brainstem_interior
Brainstem_surface
CaudateNucleus
Cerebellum
Cerebellum_A
Cerebellum_P
Chiasm
Cochlea
Cornea
CorpusCallosum
Fornix
Fovea_rc
Gland_lacrimal
Gland_Pineal
Hippocampus
UPDATE
BENERS © 2021
EPTN ATLAS
CONTOURING
2021-02-26
Hippocampus_A
Hippocampus_P
Hypothalamus
Lens
Macula_rc
MedullaOblongata
Midbrain
Optic_nerve
Optic_tract
Orbitofrontal
Pituitary
Pons
Retina
Skin
Spinal cord
Thalamus
Ventricles
VSCC

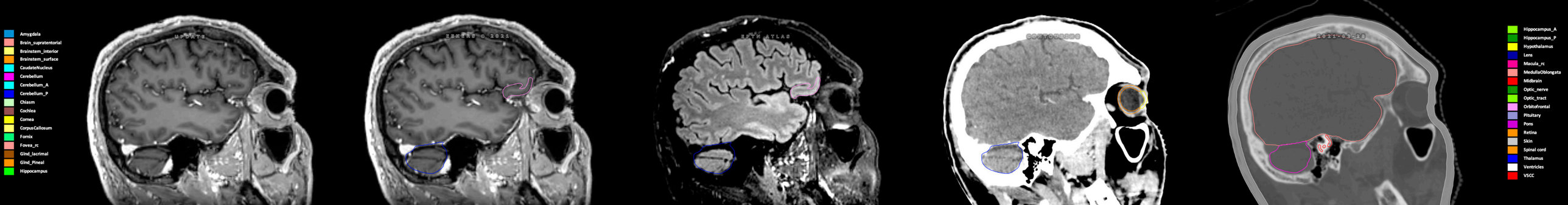

Amygdala
Brain_supratentorial
Brainstem_interior
Brainstem_surface
CaudateNucleus
Cerebellum
Cerebellum_A
Cerebellum_P
Chiasm
Cochlea
Cornea
CorpusCallosum
Fornix
Fovea_rc
Gland_lacrimal
Gland_Pineal
Hippocampus
UPDATE
EMERS © 2021
EMTK ATLAS
CONTOURING
2021-02-26
Hippocampus_A
Hippocampus_P
Hypothalamus
Lens
Macula_rc
MedullaOblongata
Midbrain
Optic_nerve
Optic_tract
Orbitofrontal
Pituitary
Pons
Retina
Skin
Spinal cord
Thalamus
Ventricles
VSCC

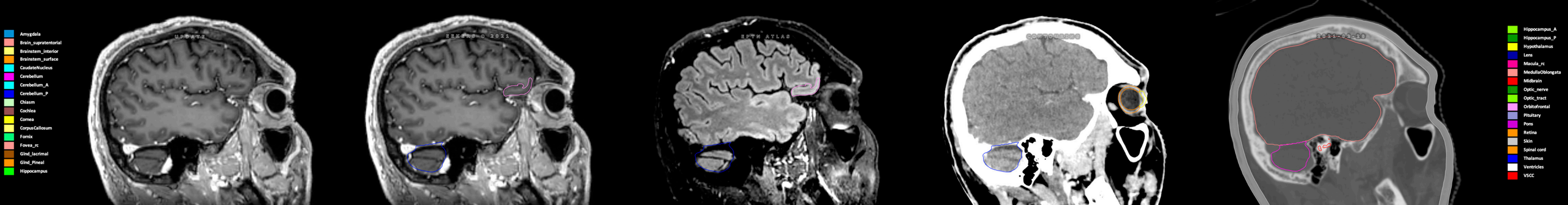

Amygdala
Brain_supratentorial
Brainstem_interior
Brainstem_surface
CaudateNucleus
Cerebellum
Cerebellum_A
Cerebellum_P
Chiasm
Cochlea
Cornea
CorpusCallosum
Fornix
Fovea_rc
Gland_lacrimal
Gland_Pineal
Hippocampus
UPDATE
BRAINS © 2021
SETH ATLAS
CONTOURING
2021-02-20
Hippocampus_A
Hippocampus_P
Hypothalamus
Lens
Macula_rc
MedullaOblongata
Midbrain
Optic_nerve
Optic_tract
Orbitofrontal
Pituitary
Pons
Retina
Skin
Spinal cord
Thalamus
Ventricles
VSCC

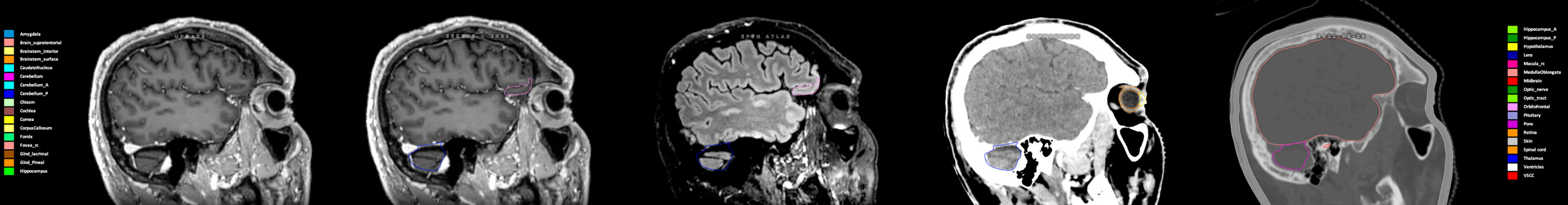

Amygdala
Brain_supratentorial
Brainstem_interior
Brainstem_surface
CaudateNucleus
Cerebellum
Cerebellum_A
Cerebellum_P
Chiasm
Cochlea
Cornea
CorpusCallosum
Fornix
Fovea_rc
Gland_lacrimal
Gland_Pineal
Hippocampus
UPDATE
MENTIS © 2021
BSTX ATLAS
CONTOURING
2021-03-10
Hippocampus_A
Hippocampus_P
Hypothalamus
Lens
Macula_rc
MedullaOblongata
Midbrain
Optic_nerve
Optic_tract
Orbitofrontal
Pituitary
Pons
Retina
Skin
Spinal cord
Thalamus
Ventricles
VSCC

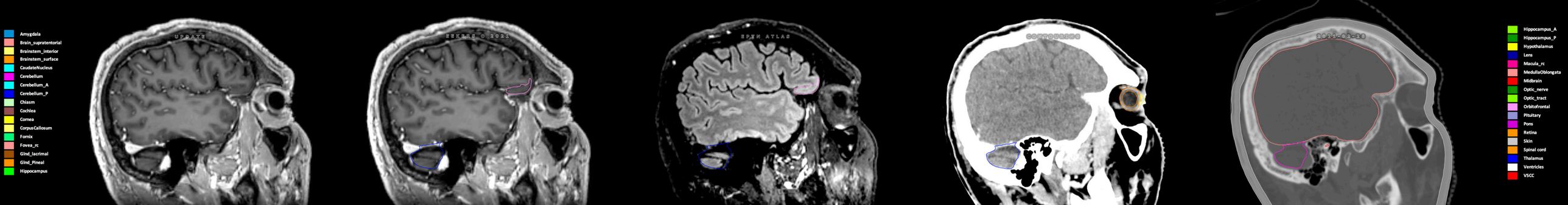

Amygdala
Brain_supratentorial
Brainstem_interior
Brainstem_surface
CaudateNucleus
Cerebellum
Cerebellum_A
Cerebellum_P
Chiasm
Cochlea
Cornea
CorpusCallosum
Fornix
Fovea_rc
Gland_lacrimal
Gland_Pineal
Hippocampus
UPDATE
REVISED 6 2021
SETH ATLAS
CONTOURING
2021-04-20
Hippocampus_A
Hippocampus_P
Hypothalamus
Lens
Macula_rc
MedullaOblongata
Midbrain
Optic_nerve
Optic_tract
Orbitofrontal
Pituitary
Pons
Retina
Skin
Spinal cord
Thalamus
Ventricles
VSCC

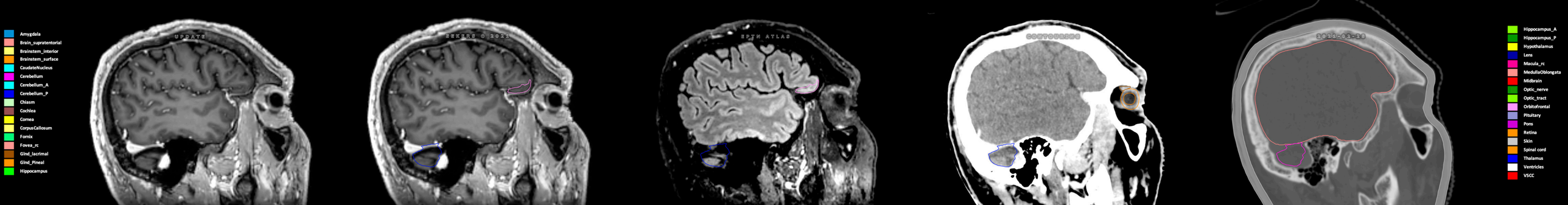

Amygdala
Brain_supratentorial
Brainstem_interior
Brainstem_surface
CaudateNucleus
Cerebellum
Cerebellum_A
Cerebellum_P
Chiasm
Cochlea
Cornea
CorpusCallosum
Fornix
Fovea_rc
Gland_lacrimal
Gland_Pineal
Hippocampus
UPDATE
RSNA © 2021
BETA ATLAS
CONTOURING
2021-02-20
Hippocampus_A
Hippocampus_P
Hypothalamus
Lens
Macula_rc
MedullaOblongata
Midbrain
Optic_nerve
Optic_tract
Orbitofrontal
Pituitary
Pons
Retina
Skin
Spinal cord
Thalamus
Ventricles
VSCC

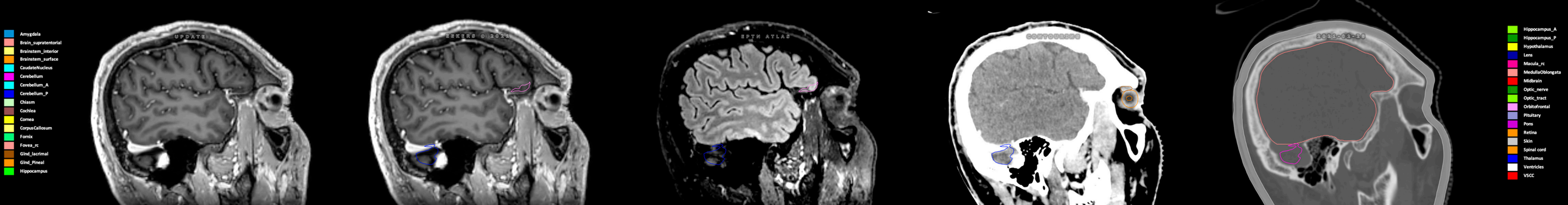

Amygdala
Brain_supratentorial
Brainstem_interior
Brainstem_surface
CaudateNucleus
Cerebellum
Cerebellum_A
Cerebellum_P
Chiasm
Cochlea
Cornea
CorpusCallosum
Fornix
Fovea_rc
Gland_lacrimal
Gland_Pineal
Hippocampus
Hippocampus_A
Hippocampus_P
Hypothalamus
Lens
Macula_rc
MedullaOblongata
Midbrain
Optic_nerve
Optic_tract
Orbitofrontal
Pituitary
Pons
Retina
Skin
Spinal cord
Thalamus
Ventricles
VSCC

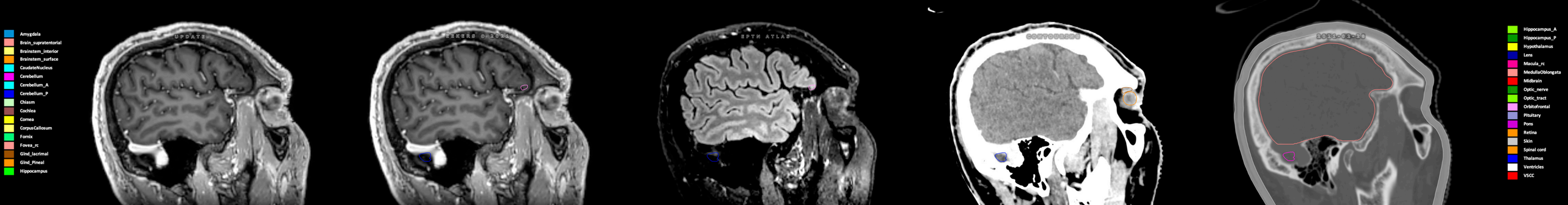

Amygdala
Brain_supratentorial
Brainstem_interior
Brainstem_surface
CaudateNucleus
Cerebellum
Cerebellum_A
Cerebellum_P
Chiasm
Cochlea
Cornea
CorpusCallosum
Fornix
Fovea_rc
Gland_lacrimal
Gland_Pineal
Hippocampus
Hippocampus_A
Hippocampus_P
Hypothalamus
Lens
Macula_rc
MedullaOblongata
Midbrain
Optic_nerve
Optic_tract
Orbitofrontal
Pituitary
Pons
Retina
Skin
Spinal cord
Thalamus
Ventricles
VSCC

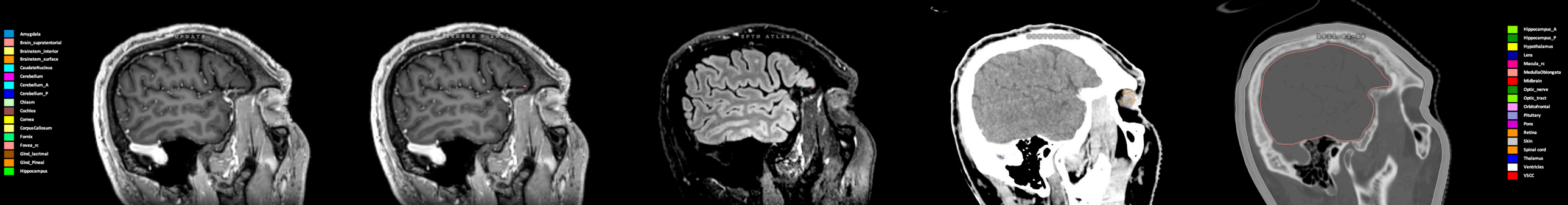

Amygdala
Brain_supratentorial
Brainstem_interior
Brainstem_surface
CaudateNucleus
Cerebellum
Cerebellum_A
Cerebellum_P
Chiasm
Cochlea
Cornea
CorpusCallosum
Fornix
Fovea_rc
Gland_lacrimal
Gland_Pineal
Hippocampus
Hippocampus_A
Hippocampus_P
Hypothalamus
Lens
Macula_rc
MedullaOblongata
Midbrain
Optic_nerve
Optic_tract
Orbitofrontal
Pituitary
Pons
Retina
Skin
Spinal cord
Thalamus
Ventricles
VSCC

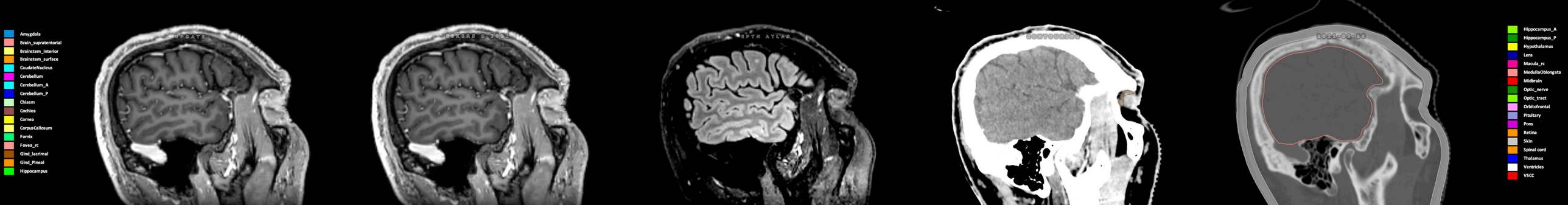

Amygdala
Brain_supratentorial
Brainstem_interior
Brainstem_surface
CaudateNucleus
Cerebellum
Cerebellum_A
Cerebellum_P
Chiasm
Cochlea
Cornea
CorpusCallosum
Fornix
Fovea_rc
Gland_lacrimal
Gland_Pineal
Hippocampus
UPDATE
EPTN ATLAS
CONTOURING
Hippocampus_A
Hippocampus_P
Hypothalamus
Lens
Macula_rc
MedullaOblongata
Midbrain
Optic_nerve
Optic_tract
Orbitofrontal
Pituitary
Pons
Retina
Skin
Spinal cord
Thalamus
Ventricles
VSCC

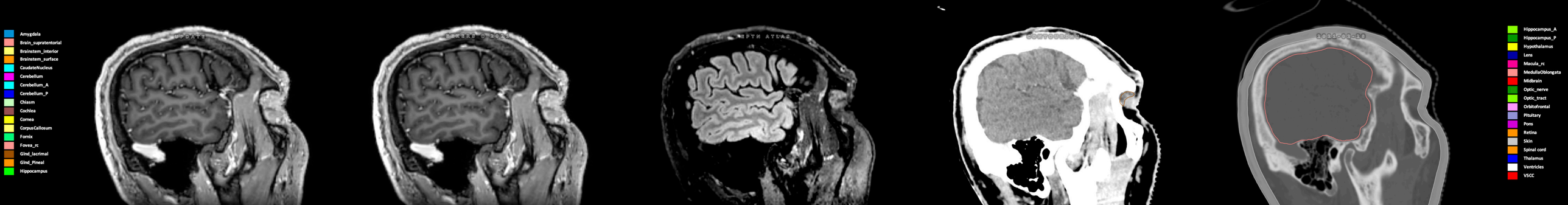

Amygdala
Brain_supratentorial
Brainstem_interior
Brainstem_surface
CaudateNucleus
Cerebellum
Cerebellum_A
Cerebellum_P
Chiasm
Cochlea
Cornea
CorpusCallosum
Fornix
Fovea_rc
Gland_lacrimal
Gland_Pineal
Hippocampus
UPDATE
EKEES © 2021
EPTH ATLAS
CONTOURING
2021-03-30
Hippocampus_A
Hippocampus_P
Hypothalamus
Lens
Macula_rc
MedullaOblongata
Midbrain
Optic_nerve
Optic_tract
Orbitofrontal
Pituitary
Pons
Retina
Skin
Spinal cord
Thalamus
Ventricles
VSCC

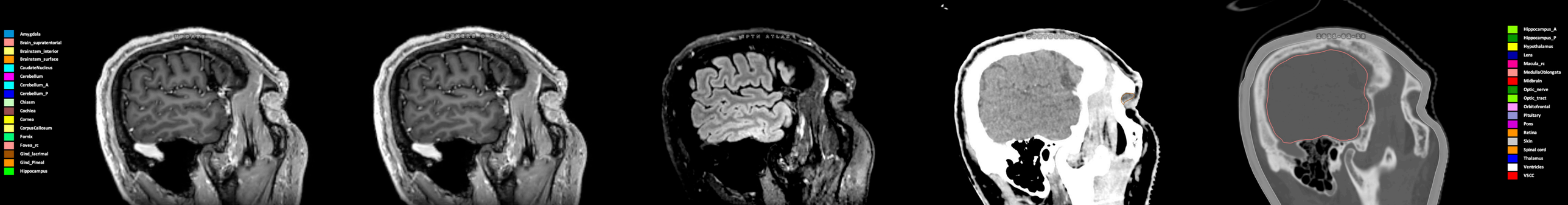

Amygdala
Brain_supratentorial
Brainstem_interior
Brainstem_surface
CaudateNucleus
Cerebellum
Cerebellum_A
Cerebellum_P
Chiasm
Cochlea
Cornea
CorpusCallosum
Fornix
Fovea_rc
Gland_lacrimal
Gland_Pineal
Hippocampus
Hippocampus_A
Hippocampus_P
Hypothalamus
Lens
Macula_rc
MedullaOblongata
Midbrain
Optic_nerve
Optic_tract
Orbitofrontal
Pituitary
Pons
Retina
Skin
Spinal cord
Thalamus
Ventricles
VSCC

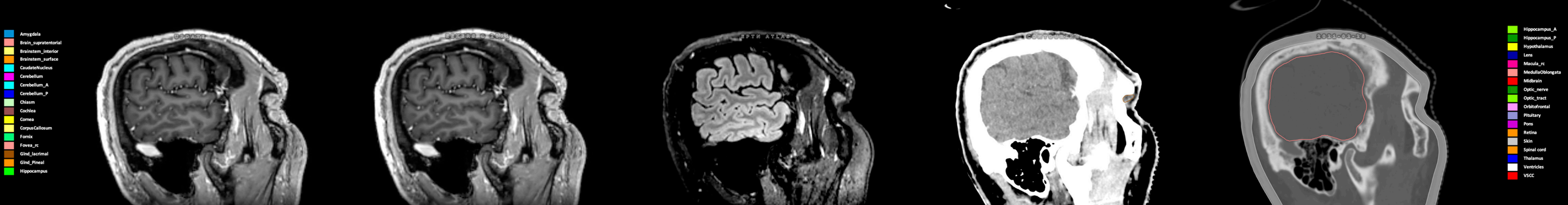

Amygdala
Brain_supratentorial
Brainstem_interior
Brainstem_surface
CaudateNucleus
Cerebellum
Cerebellum_A
Cerebellum_P
Chiasm
Cochlea
Cornea
CorpusCallosum
Fornix
Fovea_rc
Gland_lacrimal
Gland_Pineal
Hippocampus
Hippocampus_A
Hippocampus_P
Hypothalamus
Lens
Macula_rc
MedullaOblongata
Midbrain
Optic_nerve
Optic_tract
Orbitofrontal
Pituitary
Pons
Retina
Skin
Spinal cord
Thalamus
Ventricles
VSCC

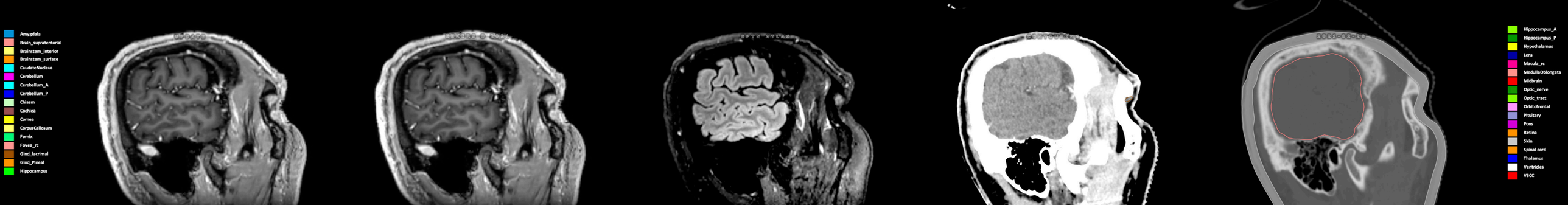

Amygdala
Brain_supratentorial
Brainstem_interior
Brainstem_surface
CaudateNucleus
Cerebellum
Cerebellum_A
Cerebellum_P
Chiasm
Cochlea
Cornea
CorpusCallosum
Fornix
Fovea_rc
Gland_lacrimal
Gland_Pineal
Hippocampus
UPDATE
MARKERS & ZOOM
DEPTH ATLAS
CONTOURING
2021-03-30
Hippocampus_A
Hippocampus_P
Hypothalamus
Lens
Macula_rc
MedullaOblongata
Midbrain
Optic_nerve
Optic_tract
Orbitofrontal
Pituitary
Pons
Retina
Skin
Spinal cord
Thalamus
Ventricles
VSCC

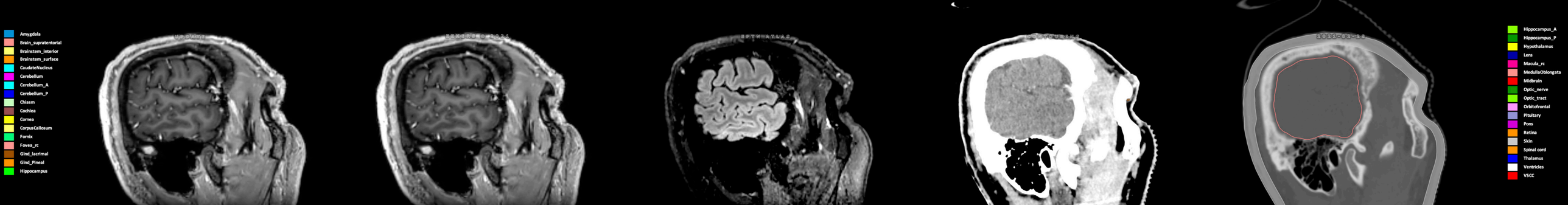

Amygdala
Brain_supratentorial
Brainstem_interior
Brainstem_surface
CaudateNucleus
Cerebellum
Cerebellum_A
Cerebellum_P
Chiasm
Cochlea
Cornea
CorpusCallosum
Fornix
Fovea_rc
Gland_lacrimal
Gland_Pineal
Hippocampus
Hippocampus_A
Hippocampus_P
Hypothalamus
Lens
Macula_rc
MedullaOblongata
Midbrain
Optic_nerve
Optic_tract
Orbitofrontal
Pituitary
Pons
Retina
Skin
Spinal cord
Thalamus
Ventricles
VSCC

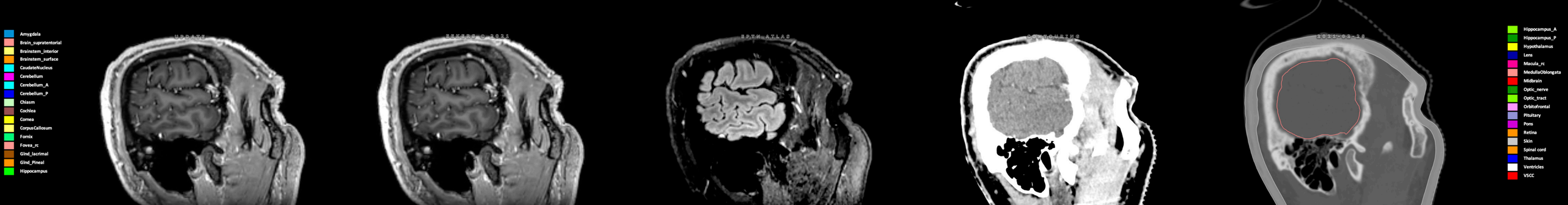

Amygdala
Brain_supratentorial
Brainstem_interior
Brainstem_surface
CaudateNucleus
Cerebellum
Cerebellum_A
Cerebellum_P
Chiasm
Cochlea
Cornea
CorpusCallosum
Fornix
Fovea_rc
Gland_lacrimal
Gland_Pineal
Hippocampus
Hippocampus_A
Hippocampus_P
Hypothalamus
Lens
Macula_rc
MedullaOblongata
Midbrain
Optic_nerve
Optic_tract
Orbitofrontal
Pituitary
Pons
Retina
Skin
Spinal cord
Thalamus
Ventricles
VSCC

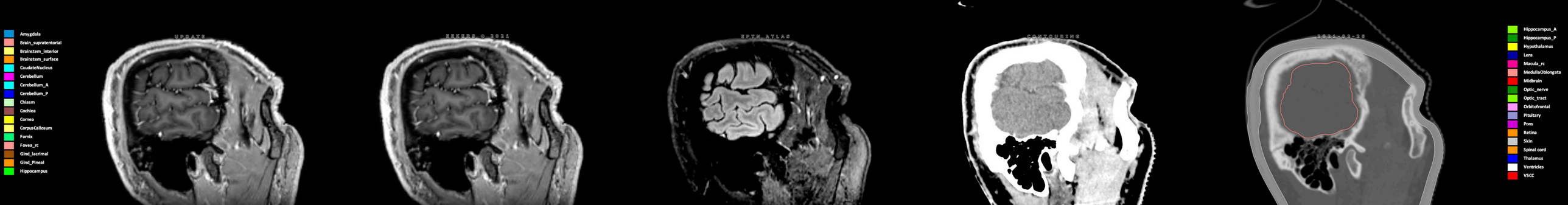

Amygdala
Brain_supratentorial
Brainstem_interior
Brainstem_surface
CaudateNucleus
Cerebellum
Cerebellum_A
Cerebellum_P
Chiasm
Cochlea
Cornea
CorpusCallosum
Fornix
Fovea_rc
Gland_lacrimal
Gland_Pineal
Hippocampus
Hippocampus_A
Hippocampus_P
Hypothalamus
Lens
Macula_rc
MedullaOblongata
Midbrain
Optic_nerve
Optic_tract
Orbitofrontal
Pituitary
Pons
Retina
Skin
Spinal cord
Thalamus
Ventricles
VSCC

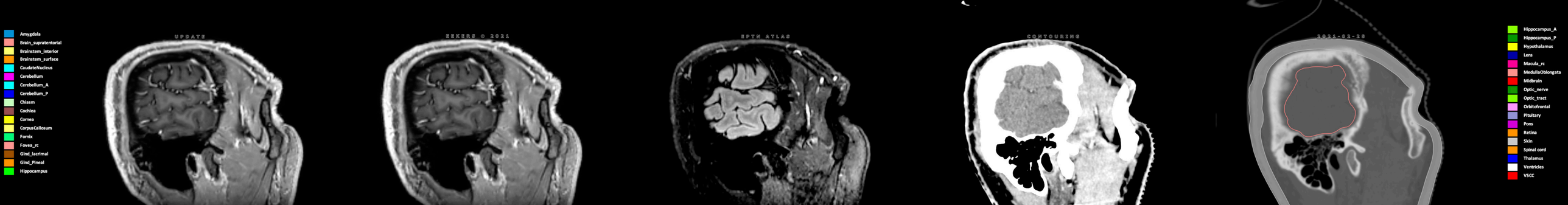

Amygdala
Brain_supratentorial
Brainstem_interior
Brainstem_surface
CaudateNucleus
Cerebellum
Cerebellum_A
Cerebellum_P
Chiasm
Cochlea
Cornea
CorpusCallosum
Fornix
Fovea_rc
Gland_lacrimal
Gland_Pineal
Hippocampus
Hippocampus_A
Hippocampus_P
Hypothalamus
Lens
Macula_rc
MedullaOblongata
Midbrain
Optic_nerve
Optic_tract
Orbitofrontal
Pituitary
Pons
Retina
Skin
Spinal cord
Thalamus
Ventricles
VSCC

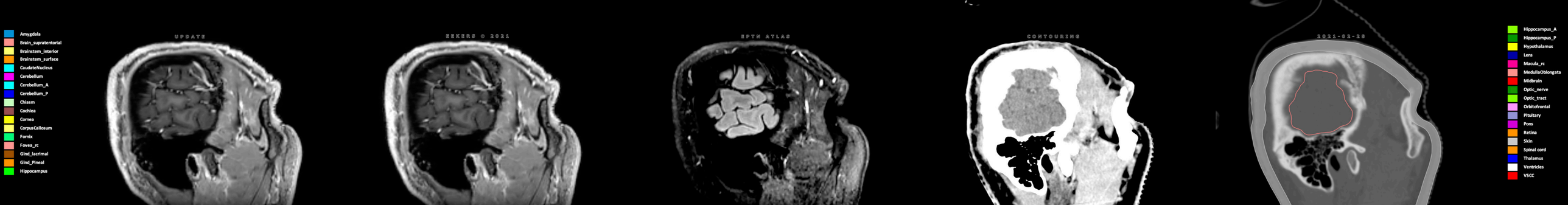

Amygdala
Brain_supratentorial
Brainstem_interior
Brainstem_surface
CaudateNucleus
Cerebellum
Cerebellum_A
Cerebellum_P
Chiasm
Cochlea
Cornea
CorpusCallosum
Fornix
Fovea_rc
Gland_lacrimal
Gland_Pineal
Hippocampus
Hippocampus_A
Hippocampus_P
Hypothalamus
Lens
Macula_rc
MedullaOblongata
Midbrain
Optic_nerve
Optic_tract
Orbitofrontal
Pituitary
Pons
Retina
Skin
Spinal cord
Thalamus
Ventricles
VSCC

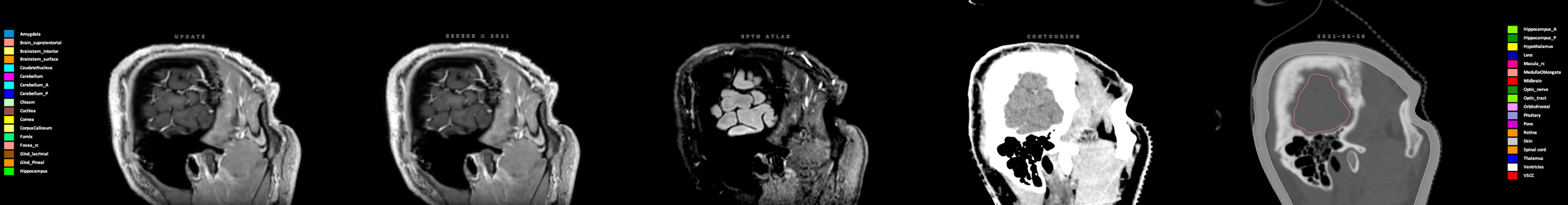

Amygdala
Brain_supratentorial
Brainstem_interior
Brainstem_surface
CaudateNucleus
Cerebellum
Cerebellum_A
Cerebellum_P
Chiasm
Cochlea
Cornea
CorpusCallosum
Fornix
Fovea_rc
Gland_lacrimal
Gland_Pineal
Hippocampus
Hippocampus_A
Hippocampus_P
Hypothalamus
Lens
Macula_rc
MedullaOblongata
Midbrain
Optic_nerve
Optic_tract
Orbitofrontal
Pituitary
Pons
Retina
Skin
Spinal cord
Thalamus
Ventricles
VSCC

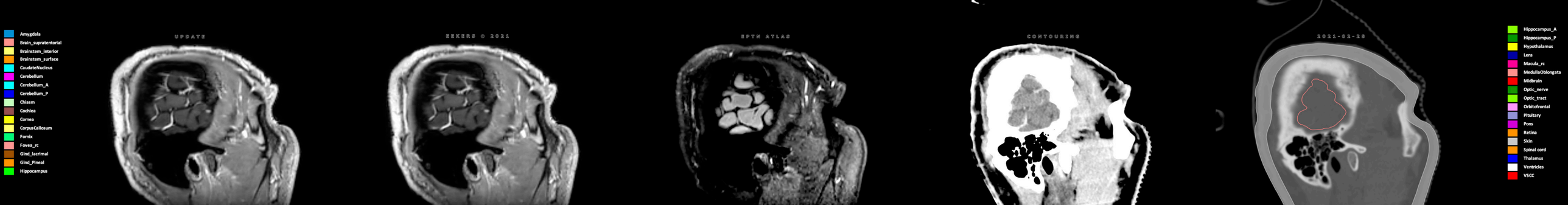

Amygdala
Brain_supratentorial
Brainstem_interior
Brainstem_surface
CaudateNucleus
Cerebellum
Cerebellum_A
Cerebellum_P
Chiasm
Cochlea
Cornea
CorpusCallosum
Fornix
Fovea_rc
Gland_lacrimal
Gland_Pineal
Hippocampus
Hippocampus_A
Hippocampus_P
Hypothalamus
Lens
Macula_rc
MedullaOblongata
Midbrain
Optic_nerve
Optic_tract
Orbitofrontal
Pituitary
Pons
Retina
Skin
Spinal cord
Thalamus
Ventricles
VSCC


Amygdala
Brain_supratentorial
Brainstem_interior
Brainstem_surface
CaudateNucleus
Cerebellum
Cerebellum_A
Cerebellum_P
Chiasm
Cochlea
Cornea
CorpusCallosum
Fornix
Fovea_rc
Gland_lacrimal
Gland_Pineal
Hippocampus
UPDATE
EPTH ATLAS
CONTOURING
2021-02-26
Hippocampus_A
Hippocampus_P
Hypothalamus
Lens
Macula_rc
MedullaOblongata
Midbrain
Optic_nerve
Optic_tract
Orbitofrontal
Pituitary
Pons
Retina
Skin
Spinal cord
Thalamus
Ventricles
VSCC

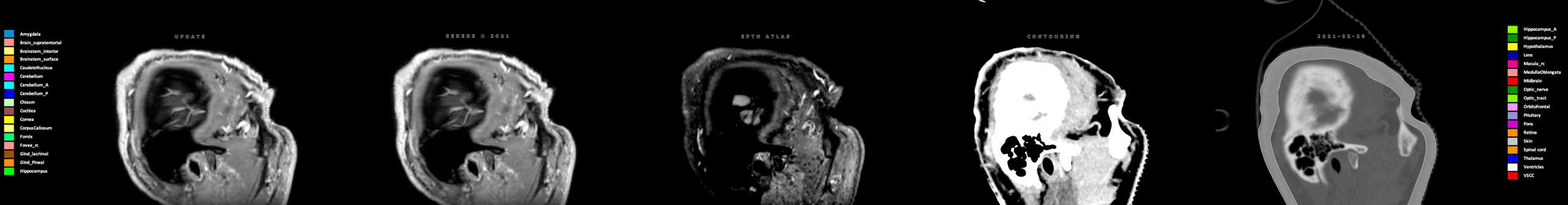

Amygdala
Brain_supratentorial
Brainstem_interior
Brainstem_surface
CaudateNucleus
Cerebellum
Cerebellum_A
Cerebellum_P
Chiasm
Cochlea
Cornea
CorpusCallosum
Fornix
Fovea_rc
Gland_lacrimal
Gland_Pineal
Hippocampus
UPDATE
SEIKERS © 2021
EPTH ATLAS
CONTOURING
2021-02-20
Hippocampus_A
Hippocampus_P
Hypothalamus
Lens
Macula_rc
MedullaOblongata
Midbrain
Optic_nerve
Optic_tract
Orbitofrontal
Pituitary
Pons
Retina
Skin
Spinal cord
Thalamus
Ventricles
VSCC


Amygdala
Brain_supratentorial
Brainstem_interior
Brainstem_surface
CaudateNucleus
Cerebellum
Cerebellum_A
Cerebellum_P
Chiasm
Cochlea
Cornea
CorpusCallosum
Fornix
Fovea_rc
Gland_lacrimal
Gland_Pineal
Hippocampus
UPDATE
EKEKERS © 2021
EPTH ATLAS
CONTOURING
2021-02-28
Hippocampus_A
Hippocampus_P
Hypothalamus
Lens
Macula_rc
MedullaOblongata
Midbrain
Optic_nerve
Optic_tract
Orbitofrontal
Pituitary
Pons
Retina
Skin
Spinal cord
Thalamus
Ventricles
VSCC


Amygdala
Brain_supratentorial
Brainstem_interior
Brainstem_surface
CaudateNucleus
Cerebellum
Cerebellum_A
Cerebellum_P
Chiasm
Cochlea
Cornea
CorpusCallosum
Fornix
Fovea_rc
Gland_lacrimal
Gland_Pineal
Hippocampus
UPDATE
EKKERS © 2021
EPTH ATLAS
CONTOURING
2021-02-28
Hippocampus_A
Hippocampus_P
Hypothalamus
Lens
Macula_rc
MedullaOblongata
Midbrain
Optic_nerve
Optic_tract
Orbitofrontal
Pituitary
Pons
Retina
Skin
Spinal cord
Thalamus
Ventricles
VSCC

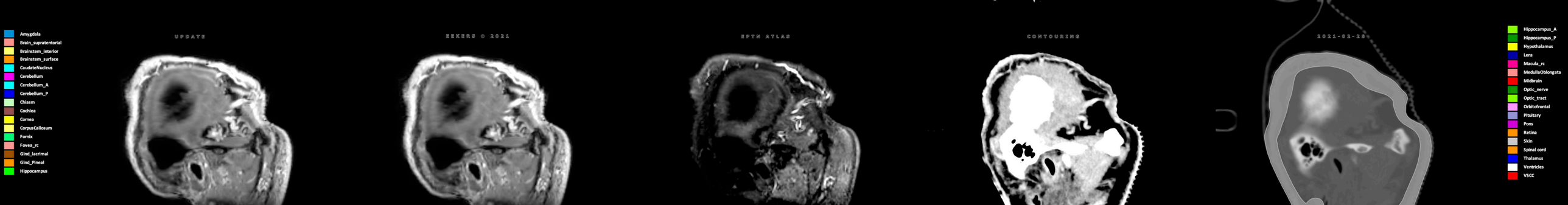

Amygdala
Brain_supratentorial
Brainstem_interior
Brainstem_surface
CaudateNucleus
Cerebellum
Cerebellum_A
Cerebellum_P
Chiasm
Cochlea
Cornea
CorpusCallosum
Fornix
Fovea_rc
Gland_lacrimal
Gland_Pineal
Hippocampus
UPDATE
HEKERS © 2021
EPTH ATLAS
CONTOURING
2021-02-28
Hippocampus_A
Hippocampus_P
Hypothalamus
Lens
Macula_rc
MedullaOblongata
Midbrain
Optic_nerve
Optic_tract
Orbitofrontal
Pituitary
Pons
Retina
Skin
Spinal cord
Thalamus
Ventricles
VSCC

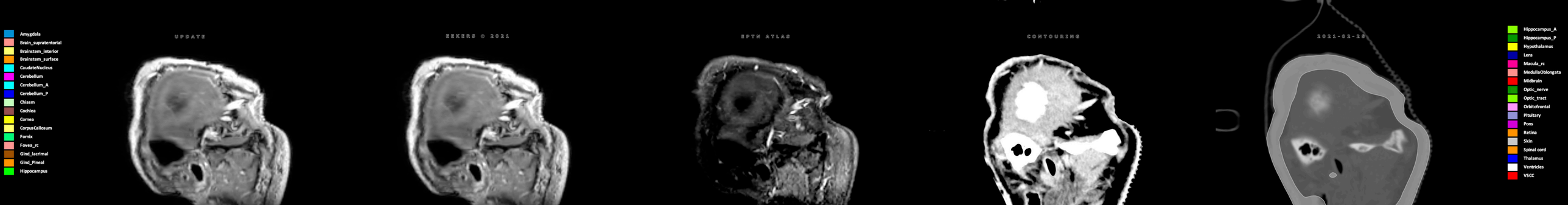

Amygdala
Brain_supratentorial
Brainstem_interior
Brainstem_surface
CaudateNucleus
Cerebellum
Cerebellum_A
Cerebellum_P
Chiasm
Cochlea
Cornea
CorpusCallosum
Fornix
Fovea_rc
Gland_lacrimal
Gland_Pineal
Hippocampus
UPDATE
EKKERS © 2021
EPTH ATLAS
CONTOURING
2021-02-28
Hippocampus_A
Hippocampus_P
Hypothalamus
Lens
Macula_rc
MedullaOblongata
Midbrain
Optic_nerve
Optic_tract
Orbitofrontal
Pituitary
Pons
Retina
Skin
Spinal cord
Thalamus
Ventricles
VSCC


Amygdala
Brain_supratentorial
Brainstem_interior
Brainstem_surface
CaudateNucleus
Cerebellum
Cerebellum_A
Cerebellum_P
Chiasm
Cochlea
Cornea
CorpusCallosum
Fornix
Fovea_rc
Gland_lacrimal
Gland_Pineal
Hippocampus
UPDATE
HEKERS © 2021
EPTH ATLAS
CONTOURING
2021-02-26
Hippocampus_A
Hippocampus_P
Hypothalamus
Lens
Macula_rc
MedullaOblongata
Midbrain
Optic_nerve
Optic_tract
Orbitofrontal
Pituitary
Pons
Retina
Skin
Spinal cord
Thalamus
Ventricles
VSCC


Amygdala
Brain_supratentorial
Brainstem_interior
Brainstem_surface
CaudateNucleus
Cerebellum
Cerebellum_A
Cerebellum_P
Chiasm
Cochlea
Cornea
CorpusCallosum
Fornix
Fovea_rc
Gland_lacrimal
Gland_Pineal
Hippocampus
UPDATE
HEKERS © 2021
EPTH ATLAS
CONTOURING
2021-02-28
Hippocampus_A
Hippocampus_P
Hypothalamus
Lens
Macula_rc
MedullaOblongata
Midbrain
Optic_nerve
Optic_tract
Orbitofrontal
Pituitary
Pons
Retina
Skin
Spinal cord
Thalamus
Ventricles
VSCC


Amygdala
Brain_supratentorial
Brainstem_interior
Brainstem_surface
CaudateNucleus
Cerebellum
Cerebellum_A
Cerebellum_P
Chiasm
Cochlea
Cornea
CorpusCallosum
Fornix
Fovea_rc
Gland_lacrimal
Gland_Pineal
Hippocampus
UPDATE
HEKERS © 2021
EPTH ATLAS
CONTOURING
2021-02-28
Hippocampus_A
Hippocampus_P
Hypothalamus
Lens
Macula_rc
MedullaOblongata
Midbrain
Optic_nerve
Optic_tract
Orbitofrontal
Pituitary
Pons
Retina
Skin
Spinal cord
Thalamus
Ventricles
VSCC


Amygdala
Brain_supratentorial
Brainstem_interior
Brainstem_surface
CaudateNucleus
Cerebellum
Cerebellum_A
Cerebellum_P
Chiasm
Cochlea
Cornea
CorpusCallosum
Fornix
Fovea_rc
Gland_lacrimal
Gland_Pineal
Hippocampus
UPDATE
HEKERS © 2021
EPTH ATLAS
CONTOURING
2021-02-28
Hippocampus_A
Hippocampus_P
Hypothalamus
Lens
Macula_rc
MedullaOblongata
Midbrain
Optic_nerve
Optic_tract
Orbitofrontal
Pituitary
Pons
Retina
Skin
Spinal cord
Thalamus
Ventricles
VSCC


Amygdala
Brain_supratentorial
Brainstem_interior
Brainstem_surface
CaudateNucleus
Cerebellum
Cerebellum_A
Cerebellum_P
Chiasm
Cochlea
Cornea
CorpusCallosum
Fornix
Fovea_rc
Gland_lacrimal
Gland_Pineal
Hippocampus
UPDATE
EEKERS © 2021
EPTH ATLAS
CONTOURING
2021-02-28
Hippocampus_A
Hippocampus_P
Hypothalamus
Lens
Macula_rc
MedullaOblongata
Midbrain
Optic_nerve
Optic_tract
Orbitofrontal
Pituitary
Pons
Retina
Skin
Spinal cord
Thalamus
Ventricles
VSCC